Check for updates

#### **OPEN ACCESS**

EDITED BY Tilman Emrich, Johannes Gutenberg University Mainz, Germany

#### REVIEWED BY

Balint Szilveszter, Semmelweis University, Hungary Milan Vecsey-Nagy, Medical University of South Carolina, United States Moritz Halfmann, Johannes Gutenberg University Mainz, Germany

\*CORRESPONDENCE Victor Mergen victor.mergen@usz.ch

RECEIVED 08 January 2024 ACCEPTED 09 February 2024 PUBLISHED 22 February 2024

#### CITATION

Mergen V, Rusek S, Civaia F, Rossi P, Rajagopal R, Bättig E, Manka R, Candreva A, Eberhard M and Alkadhi H (2024) Virtual calcium removal in calcified coronary arteries with photon-counting detector CT—first *in-vivo* experience.

Front. Cardiovasc. Med. 11:1367463. doi: 10.3389/fcvm.2024.1367463

#### COPYRIGHT

© 2024 Mergen, Rusek, Civaia, Rossi, Rajagopal, Bättig, Manka, Candreva, Eberhard and Alkadhi. This is an open-access article distributed under the terms of the Creative Commons Attribution License (CC BY). The use, distribution or reproduction in other forums is permitted, provided the original author(s) and the copyright owner(s) are credited and that the original publication in this journal is cited, in accordance with accepted academic practice. No use, distribution or reproduction is permitted which does not comply with these terms.

# Virtual calcium removal in calcified coronary arteries with photon-counting detector CT—first *in-vivo* experience

Victor Mergen<sup>1\*</sup>, Stéphane Rusek<sup>2</sup>, Filippo Civaia<sup>2</sup>, Philippe Rossi<sup>2</sup>, Rengarajan Rajagopal<sup>1,3</sup>, Eduardo Bättig<sup>1,4</sup>, Robert Manka<sup>1,5</sup>, Alessandro Candreva<sup>5</sup>, Matthias Eberhard<sup>1,6</sup> and Hatem Alkadhi<sup>1</sup>

<sup>1</sup>Diagnostic and Interventional Radiology, University Hospital Zurich, University of Zurich, Zurich, Switzerland, <sup>2</sup>Monaco Cardiothoracic Center, Monaco, <sup>M</sup>Onaco, <sup>3</sup>Department of Diagnostic and Interventional Radiology, All India Institute of Medical Sciences, Jodhpur, India, <sup>4</sup>Department of Radiology, La Fe University and Polytechnic Hospital, Valencia, Spain, <sup>5</sup>Department of Cardiology, University Heart Center, University Hospital Zurich, University of Zurich, Switzerland, <sup>6</sup>Institute of Radiology, Spitäler fmi AG, Spital Interlaken, Unterseen, Switzerland

**Purpose:** To evaluate the feasibility and accuracy of quantification of calcified coronary stenoses using virtual non-calcium (VNCa) images in coronary CT angiography (CCTA) with photon-counting detector (PCD) CT compared with quantitative coronary angiography (QCA).

**Materials and methods:** This retrospective, institutional-review board approved study included consecutive patients with calcified coronary artery plaques undergoing CCTA with PCD-CT and invasive coronary angiography between July and December 2022. Virtual monoenergetic images (VMI) and VNCa images were reconstructed. Diameter stenoses were quantified on VMI and VNCa images by two readers. 3D-QCA served as the standard of reference. Measurements were compared using Bland-Altman analyses, Wilcoxon tests, and intraclass correlation coefficients (ICC).

**Results:** Thirty patients [mean age, 64 years  $\pm$  8 (standard deviation); 26 men] with 81 coronary stenoses from calcified plaques were included. Ten of the 81 stenoses (12%) had to be excluded because of erroneous plaque subtraction on VNCa images. Median diameter stenosis determined on 3D-QCA was 22% (interquartile range, 11%–35%; total range, 4%–88%). As compared with 3D-QCA, VMI overestimated diameter stenoses (mean differences –10%, *p* < .001, ICC: .87 and –7%, *p* < .001, ICC: .84 for reader 1 and 2, respectively), whereas VNCa images showed similar diameter stenoses (mean differences 0%, *p* = .68, ICC: .94 and 1%, *p* = .07, ICC: .93 for reader 1 and 2, respectively).

**Conclusion:** First experience in mainly minimal to moderate stenoses suggests that virtual calcium removal in CCTA with PCD-CT, when feasible, has the potential to improve the quantification of calcified stenoses.

#### KEYWORDS

coronary CT angiography (CCTA), coronary artery disease, calcified plaque, photoncounting detector CT (PCD-CT), spectral imaging, virtual non-calcium imaging

# Introduction

Coronary computed tomography angiography (CCTA) represents the first-line imaging modality for evaluating coronary artery disease in patients at low to intermediate disease risk (1, 2). In patients with stable chest pain, adding CCTA to conventional testing has shown to reduce the risk of cardiovascular death and future non-fatal myocardial

infarction (3). When used instead of invasive coronary angiography, CCTA is associated with a similar long-term major adverse cardiovascular event rate but with a lower rate of major periprocedural complications (4). However, imaging coronary arteries with CCTA may still be inaccurate particularly in patients with severe calcifications resulting in uninterpretable coronary segments and/or overestimation of coronary stenosis due to the effect of calcium blooming (5–7).

The recently introduced dual-source photon-counting detector CT (PCD-CT) system expands the capabilities of CCTA by enabling the imaging of coronary arteries with either the ultrahigh-resolution (8-11) or the spectral mode at a maintained high temporal resolution of 66 ms (12-16). The ultra-high-resolution mode has shown to reduce blooming artefacts, to improve plaque and coronary stent lumen visualization (9, 17-19), and to provide high accuracy for the diagnosis of coronary artery disease even in high risk patients (20). However, the ultra-highresolution mode currently does not allow image acquisition with spectral resolution (9). The scan mode with spectral image acquisition allows dedicated post-processing with separation of iodine in the vessel lumen from calcified vessel wall plaques vielding virtual non-calcium (VNCa) images (13). In a recent phantom experiment using moving vessels filled with iodinated contrast media, this VNCa algorithm indicated reduced blooming artifacts from calcified plaques compared with virtual monoenergetic images (VMI) (13), the latter representing the standard images for diagnostic reading with PCD-CT (21).

The purpose of this study was to evaluate the feasibility and accuracy of quantification of calcified coronary stenoses using VNCa images in CCTA with PCD-CT compared with quantitative coronary angiography (QCA).

# Materials and methods

### Patients

This retrospective single-center study was conducted at a tertiary care cardiovascular medical center after institutional review board and local ethics committee approval (reference number CCM-2022-11-28-074-FC) was obtained. All patients provided written informed consent to allow inclusion of their anonymized data in retrospective analyses.

Consecutive patients undergoing CCTA with PCD-CT and invasive coronary angiography within 45 days between July and December 2022 for suspected or known coronary artery disease were identified. Exclusion criteria were an extended scan range and altered contrast media protocol, severe motion artifacts because of arrhythmia, lack of coronary calcifications, and coronary stents (Figure 1).

### CT data acquisition and image reconstruction

All scans were performed on a first-generation dual-source PCD-CT system (NAEOTOM Alpha; version syngo CT VA50; Siemens Healthineers AG; Forchheim, Germany) equipped with two cadmium telluride detectors. Patients were pretreated with intravenous beta-blockers for heart rate control if they had an initial heart rate above 70 beats per min (bpm). Sublingual nitroglycerin (2.5 mg isosorbide dinitrate) was administered prior to each scan.

The protocol consisted of an electrocardiography (ECG)-gated non-contrast cardiac scan followed by an ECG-gated CCTA acquisition. The non-contrast scan acted as gatekeeper for defining two different CCTA protocols, depending on the presence or absence of coronary artery calcium (Figure 2). In the presence of any coronary artery calcification, scan parameters were further adjusted according to the heart rate. For heart rates below 70 bpm, CCTA was acquired in the ECG-gated high-pitch spectral mode (QuantumPlus) with a pitch factor of 3.2, a tube voltage of 140 kVp, an image quality (IQ) level of 110 using automated tube current modulation (CARE Dose4D, Siemens), and scan acquisition initiated at 65% of the RR-interval. If the heart rate was 70 bpm or higher, CCTA was performed in the retrospective ECGgated helical spectral mode (QuantumPlus) with a tube voltage of 120 kVp, an IQ level of 60 using automated tube current modulation (CARE Dose4D, Siemens), and ECG-pulsing from 65% to 75% of the RR-interval. In the absence of coronary artery calcium, CCTA was performed with a tube voltage of 120 kV and an IQ level lowered to 40 to optimize the radiation dose. Detector collimation was  $144 \times 0.4$  mm and the gantry rotation time was 0.25 s for all scans. CCTA was initiated after the injection of a weight-based volume of iodinated contrast medium (60-80 ml, iomeprole, Iomeron 350 mg I/ml; Bracco Imaging France, Massy, France) followed by a saline chaser (50 ml, NaCl 0.9%).

CCTA images were reconstructed as vascular spectral postprocessed (VSPP) images using a vascular kernel (Bv44) to compute VMI and a quantitative kernel (Qr44) to compute optimized VNCa images (PURELumen, Siemens), as previously recommended (13). VMI were reconstructed at 70 keV (22) with a slice thickness of 0.4 mm, an increment of 0.2 mm, and using quantum iterative reconstruction (QIR) at a level of 4. VNCa images were reconstructed with a slice thickness of 0.6 mm, an increment of 0.4 mm, and a QIR level of 3 as previously suggested (13). The field of view was  $180 \times 180 \text{ mm}^2$  and the matrix size was  $512 \times 512$  pixels for both reconstructions.

### Stenosis quantification

Two independent readers (V.M., in-training with 4 years of experience, and S.R., with 28 years of experience in cardiovascular imaging) performed stenosis quantification from calcified plaques on CCTA and were blinded to the QCA results. One reader (V.M.) assessed in which coronary segments stenoses were localized (23) and shared these segments with the second reader (S.R.). Any stenosis was considered, even if not significant, defined as a percentage diameter stenosis of less than 50%. If more than one stenosis from calcified plaques was present in a coronary segment, the most severe stenosis was assessed. This reader (V.M.) also evaluated VNCa images for potential artifacts due to erroneous plaque subtraction and excluded these segments from further

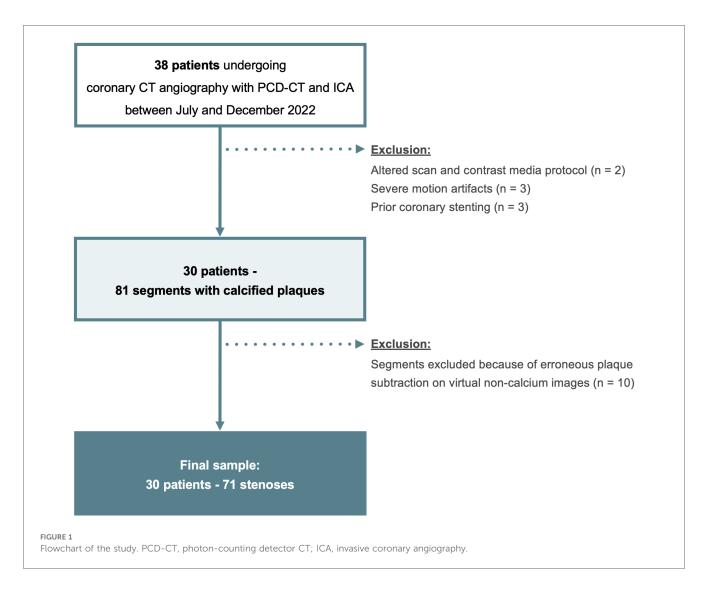

evaluation. Plaque subtraction was considered erroneous if parts of the contrast-enhanced coronary lumen were subtracted together with the calcified plaque, using VMI as reference. Coronary stenoses were then quantified according to a previously described method (19), first on VMI and second on VNCa images. Quantification of CCTA images was performed with a window level and width of 300 HU and 800 HU, respectively, as previously suggested (24).

ICA was performed by board-certified cardiologists in accordance with current guidelines (25). Each vessel was evaluated by at least two different projections. A third independent and blinded reader (R.R., board-certified radiologist with 7 years of experience) assessed the stenoses with three-dimensional (3D) QCA using dedicated software (CAAS Workstation, Version 8.5.2., Pie Medical Imaging, Maastricht, the Netherlands). The software first reconstructs three-dimensional images from at least two end-diastolic projections separated by more than 30°. Then, the software's semi-automatic lumen contour detection allows measurement of diameter stenoses, taking into account the vessel portions that are 20 mm proximal and 20 mm distal to the minimum lumen diameter. 3D-QCA measurements in the first five patients were supervised by a fourth experienced reader

(A.C., board-certified cardiologist with 5 years of experience in ICA]. 3D-QCA measurements served as the reference standard.

Diameter stenoses were also classified according to the Coronary Artery Disease-Reporting and Data System (CAD-RADS) (23), where 0% corresponded to no stenosis, 1%–24% to minimal stenosis, 25%– 49% to mild stenosis, 50%–69% to moderate stenosis, 70%–99% to severe stenosis, and 100% to occlusion. Readers were blinded to the patient's medical history and symptoms, and to stenosis quantification results from the other readers.

# Statistical analysis

Analyses were performed using R statistical software (R, version 4.3.0; R Foundation for Statistical Computing, Vienna, Austria, https://www.R-project.org/). Variables are presented as mean ± standard deviation and as median and interquartile range depending on their distribution. Categorical variables are reported as counts and percentages. Stenosis quantifications determined on VMI and VNCa images were compared with the reference standard QCA using Bland–Altman analyses and Wilcoxon signed-rank test. Inter-reader agreement of stenosis quantification was assessed using two-way

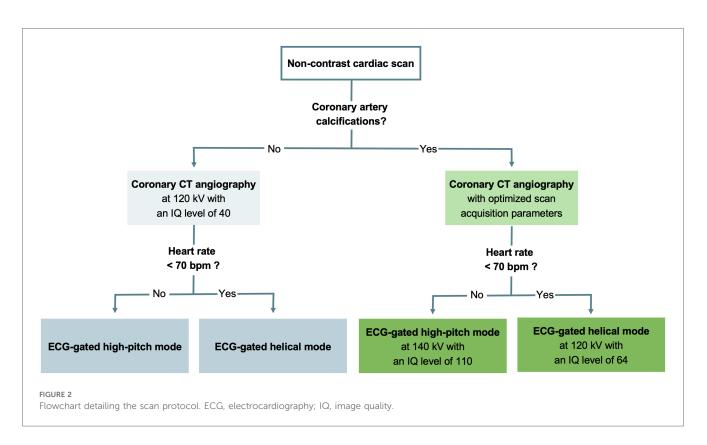

intraclass correlation (ICC) with 0.61–0.80 indicating substantial agreement and 0.81–1.00 indicating excellent agreement (26). Agreement of stenoses categories determined using VMI and VNCa images, respectively, and 3D-QCA were assessed by weighted Kappa analysis. *P*-values were adjusted with the Benjamini–Hochberg procedure for multiple comparisons. A two-tailed *P*-value < .05 was considered to infer statistical significance.

# Results

### Patient characteristics

Two of the 38 patients were excluded because of an altered scan and contrast media protocol, three patients because of severe motion artifacts, and three patients were excluded because of coronary stents. In the 30 remaining patients, there were 81 stenoses from calcified plaques. Ten of 81 (12%) stenoses were excluded because of erroneous plaque subtraction on VNCa images (Supplementary Table S1). Finally, 30 patients (4 women, 26 men; mean age,  $64 \pm 8$  years) were included and 71 stenoses evaluated (Figure 1). Patient demographics and distribution of coronary stenoses is shown in Tables 1, 2.

# Stenosis quantification

3D-QCA was feasible in all stenoses and revealed a median diameter stenosis of 22% [interquartile range (IQR), 11%–35%; total range, 4%–88%].

TABLE 1 Patient demographics.

	All patients ( $n = 30$ )	
Patient characteristics		
Sex		
Male	26/30 (87)	
Female	4/30 (13)	
Age [years]	64 ± 8 (range, 47–79)	
Body mass index [kg/m <sup>2</sup> ]	26.4 ± 6.1 (range, 17.3-49.3)	
Heart rate during data acquisition [bpm]	60 ± 7 (range, 50–80)	
Coronary artery calcium score <sup>a</sup>	177 (interquartile range, 121-361)	
Medical history		
Arterial hypertension	7/30 (23)	
Dyslipidemia	16/30 (53)	
Diabetes	4/30 (13)	
Smoking	14/30 (47)	
Radiation dose estimates of coronary CT angiography		
ECG-gated high-pitch mode ( $n = 19$ )		
Volume CT dose index [mGy]	$4.6 \pm 0.8$	
Dose length product [mGy · cm]	101 ± 20	
ECG-gated retrospective helical mode $(n = 11)$		
Volume CT dose index [mGy]	$16.8 \pm 6.7$	
Dose length product [mGy · cm]	357 ± 114	

Unless otherwise specified, data are mean  $\underline{\mathrm{t}}$  standard deviation or proportion of patients (percentage).

bpm, beats per minute; ECG, electrocardiography.

<sup>a</sup>Data are median and interquartile range in parentheses. The coronary artery calcium score was determined on non-contrast images.

On CCTA, the first reader measured a median diameter stenosis of 34% (IQR, 19%–48%; total range, 4%–92%) for VMI and 25% (IQR, 13%–33%; total range, 0%–91%) for VNCa

#### TABLE 2 Coronary artery segments with calcified plaques.

Coronary artery segment	Number of assessed segments ( <i>n</i> = 71)	
Right coronary artery (RCA)		
Proximal (segment 1)	8	
Middle (segment 2)	6	
Posterior descending artery (segment 4)	3	
Posterolateral branch from RCA (segment 16)	1	
Left main coronary artery (LM) (segment 5)	3	
Left anterior descending artery (LAD)		
Proximal (segment 6)	17	
Middle (segment 7)	17	
Apical (segment 8)	1	
First diagonal branch (segment 9)	3	
Circumflex artery (CX)		
Proximal (segment 11)	5	
First obtuse marginal branch (segment 12)	4	
Middle and distal (segment 13)	3	

Data are number of segments

images. Diameter stenoses were overestimated with a mean difference of -10% (limits of agreement, -29%/9%; p < .001) for VMI and were similar with a mean difference of 0% (limits of agreement, -12%/12%; p = .68) for VNCa images when compared with 3D-QCA.

On CCTA, the second reader measured a median diameter stenosis of 32% (IQR, 15%–45%, total range, 0%–89%) for VMI and 19% (IQR, 12%–30%; total range, 0%–85%) for VNCa images. When compared with 3D-QCA, diameter stenoses were overestimated with a mean difference of -7% (limits of agreement, -27%/13%; p < .001) for VMI, whereas VNCa images revealed similar diameter stenoses with a mean difference of 1% (limits of agreement, -11%/14%; p = .07) (Figure 3).

For both readers, agreement of stenosis quantification was higher between VNCa images and 3D-QCA (ICC: .94 and .93 for reader 1 and 2, respectively) than between VMI and 3D-QCA (ICC: .87 and .84 for reader 1 and 2, respectively). Figures 4, 5 provide representatives examples of VMI and VNCa images and the reference standard QCA.

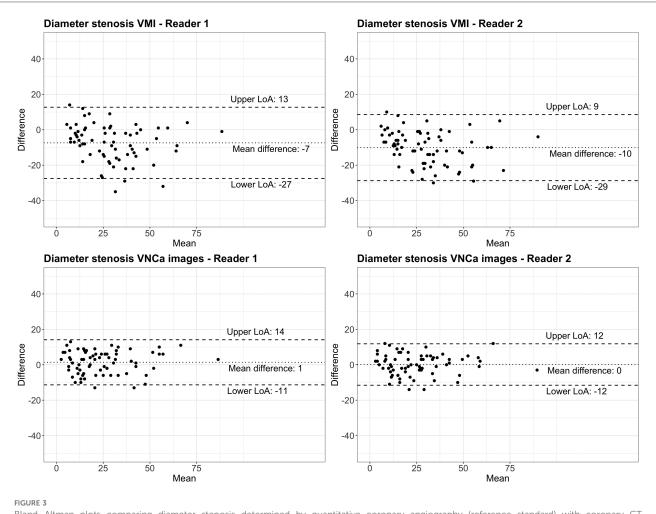

Bland–Altman plots comparing diameter stenosis determined by quantitative coronary angiography (reference standard) with coronary CT angiography using conventional virtual monoenergetic images (VMI) and virtual non-calcium (VNCa) images for reader 1 and reader 2, respectively. The dotted line indicates the mean difference; the dashed lines indicate the upper and lower limits of agreement (LoA).

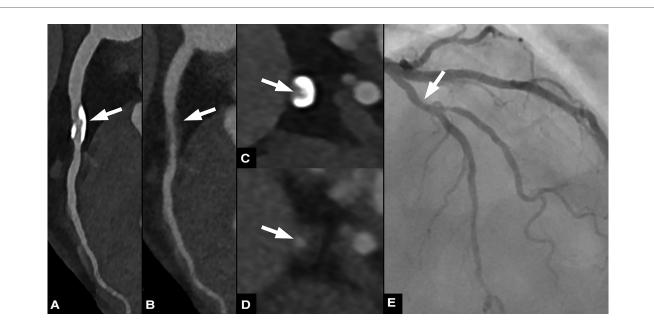

#### FIGURE 4

Sixty three-year-old male patient with chronic coronary syndrome. Curved planar reformations of conventional (A) and virtual non-calcium (VNCa) images (B) show calcified and subtracted calcified plaques, respectively, in the proximal left anterior descending artery (LAD). Corresponding axial images show the calcified plaque (C) and the vessel lumen after subtraction (arrow) (D) invasive coronary angiography (E) confirmed the presence of a moderate stenosis in the proximal LAD.

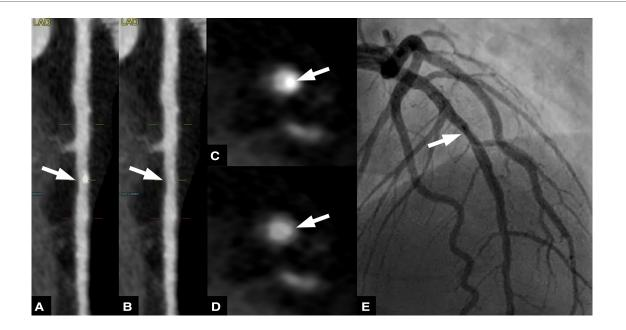

#### FIGURE 5

Fifty nine-year-old male patient with suspected coronary artery disease. Straightened multiplanar reformations of conventional (A) and virtual noncalcium (VNCa) images (B) show calcified and subtracted calcified plaques, respectively, in the mid left anterior descending artery (LAD). Corresponding axial images show the calcified plaque (C) and the vessel lumen after subtraction (arrow) (D) invasive coronary angiography (E) confirmed the presence of a mild stenosis in the proximal LAD.

### Stenosis classification

Based on 3D-QCA, there were 39 minimal, 25 mild, five moderate, and two severe stenoses according to the CAD-RADS classification (Figure 6). The concordance of stenosis categories determined on QCA and VMI was 62% (44/71 stenoses,  $\kappa = .70$ ) and 69% (49/71 stenoses,  $\kappa = .70$ ) and improved to 87% (62/71 stenoses,  $\kappa = .89$ ) and 79% (56/71 stenoses,  $\kappa = .82$ ) when using VNCa images for reader 1 and 2, respectively. When quantifying stenosis on VMI, 37% (26/71) and 27% (19/71) of stenoses were

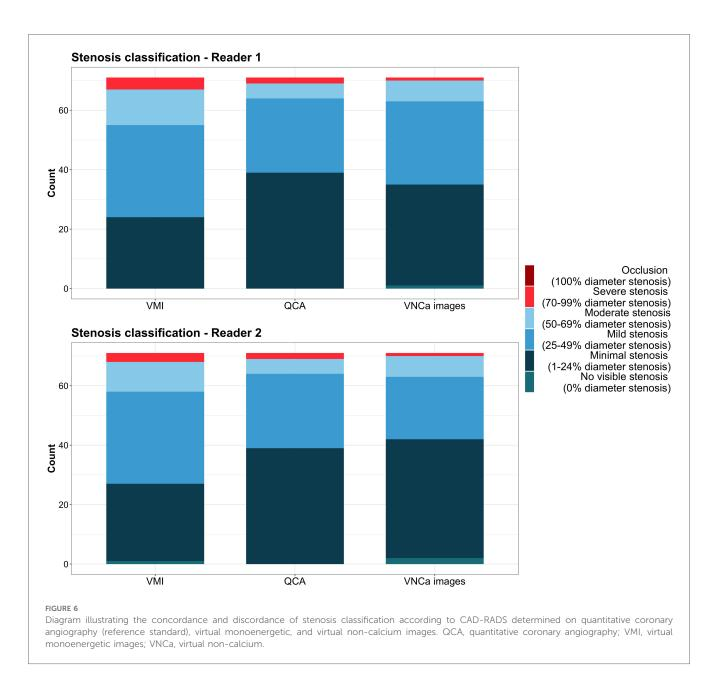

overestimated, while only 8% (6/71) and 7% (5/71) of stenoses were overestimated using VNCa images for reader 1 and 2, respectively.

# Discussion

PCD-CT allows for CCTA with spectral information enabling the spectral based reconstruction of VNCa images. This study reports the initial patient experience with the VNCa algorithm for quantifying calcified coronary stenoses with PCD-CT. The virtual removal of calcium from the iodinated coronary vessel lumen with VNCa was feasible in 88% of the stenoses. As compared with the reference standard 3D-QCA, diameter stenosis quantification was similar using VNCa images, while the conventional assessment yielded an overestimation of stenosis grading. In regard to stenosis categorization, conventional images led to an overestimation in 37% and 27% of calcified coronary stenoses, whereas with VNCa images only 8% and 7% of stenoses were overestimated.

In dual-source PCD-CT, vascular images for spectral postprocessing are reconstructed as so-called *vascular spectral postprocessed* (VSPP) images (27). VSPP images preserve information from the different energy bins and allow computation of VMI from 40 to 190 keV as well as the reconstruction of iodine maps and virtual non-contrast images using dedicated post-processing software. The "vascular" attribute in VSPP accounts for additional spectral information about calcium and iodine separation that is preserved in VSPP images and allows for virtual calcium removal.

The underlying dual energy algorithm of VNCa was initially described by Mannil et al. (28) and was later further developed for PCD-CT (13). This optimized virtual calcium removal algorithm aims to reconstruct images without calcium

contribution while preserving all other material, in particular iodine. In brief, the algorithm performs a series of material decomposition into different base materials, synthesizes a monoenergetic image, a non-calcium image, as well as a calcium map, calculates a soft tissue offset and finally blends the monoenergetic image and the iodine image using the calcium map as a weighting image (13). Because VSPP can be reconstructed with different kernels and quantitative iterative reconstruction strengths, care must be taken to select a reconstruction kernel tailored to the diagnostic task. We chose to reconstruct VSPP for visual assessment of coronary stenoses with a vascular kernel (Bv44), which is characterized by edge enhancement and facilitates visual interpretation. VSPP used to compute VNCa images were reconstructed with a quantitative kernel (Qr44), as this kernel was designed for optimal performance when using spectral post-processing applications and quantitative tasks.

Robust performance of dual energy-based post-processing algorithms rely on a high image quality. For CCTA, this means avoiding motion artifacts and applying a sufficiently high IQ level during scan acquisition to achieve a high contrast-to-noise ratio. In general, a broader x-ray spectrum improves spectral separation, which is beneficial for dual energy-based postprocessing. Therefore, in this study, patients were pretreated with beta-blockers to ensure a sufficiently low and stable heart rate (average heart rate  $60 \pm 7$  bpm) and with sublingual nitroglycerin for coronary vasodilatation. When the patients' heart rate was sufficiently low (<70 bpm), CCTA was acquired in the ECGgated high-pitch mode using a tube voltage of 140 kVp and an IQ level of 110. Low and regular heart rates are critical during CCTA acquisition in ECG-guided high-pitch mode, as scan acquisition occurs during a single cardiac cycle and deviations can lead to incorrect timing of the scan and non-diagnostic image quality (29). At higher heart rates (≥70 bpm), CCTA were acquired in the ECG-gated retrospective helical mode with a tube voltage of 120 kV and an IQ level of 64. Radiation doses were approximately threefold when CCTA was acquired in the helical (mean DLP of 357 mGy · cm) compared with the high-pitch mode (mean DLP of 101 mGy · cm). In comparison with the literature, radiation doses of CCTA in the high-pitch mode were higher than those reported for conventional third-generation dual-source energy-integrating detector CT using the same scan mode (DLP 23-46 mGy  $\cdot$  cm (30-33) and similar for the helical mode [DLP 340-471 mGy · cm (31, 32)].

Applying a strict scan protocol aiming at a high image quality resulted in exclusion of 12% calcified coronary stenoses due to erroneous plaque subtraction on VNCa images. From these, four were in the group of patients scanned in the retrospective ECGgated and six in the high-pitch mode. This slight tendency for artifacts towards CCTA data acquired in high-pitch mode merits further evaluation in future studies.

Our results confirm the known issue (5, 6, 34) of overestimation of coronary stenoses in conventional CCTA images (by 10% and 7%, respectively, in our study). In a recent patient study, Vattay et al. demonstrated a significant impact of virtual monoenergetic levels on plaque component volumes (35). In another study, Wolf et al. evaluated the influence of virtual monoenergetic levels on coronary artery stenosis quantification using a PCD-CT in comparison with invasive coronary angiography (34). The authors observed that, even when choosing an optimal monoenergetic level of 100 keV for calcified stenoses, an average overestimation of 17% occurred. In distinction, diameter stenoses on VNCa images were similar to the reference standard (mean differences of 0% and 1%, respectively). These results are in line with those of a previous phantom study using the same VNCa algorithm in moving, contrast-filled vessels with calcified plaques (13). The more accurate stenosis measurements on VNCa images may be attributable to an effective reduction of calcium blooming caused by calcified plaques owing to the advanced dual energybased iodine-calcium separation. Stenosis classification according to CAD-RADS was also better with VNCa images (concordance of 92% and 93%, respectively), whereas reading on conventional images resulted in an overestimation of stenosis classification of 33% and 27%, respectively.

Based on our preliminary study results, we believe that coronary stenoses assessment should always be assessed *first* on conventional images and *second*—when blooming artifacts from calcified plaques are assumed—on VNCa images. As already previously suggested (13), VNCa images should not be evaluated in isolation because erroneous plaque subtraction could lead to false diagnoses.

This study has the following limitations. First, this single-center retrospective study included a limited number of patients and stenoses, which hindered an in-depth analysis of potential reasons for erroneous plaque subtraction. Second, the tube potentials varied for the different CCTA scan modes, potentially influencing spectral separation. Third, performance of the VNCa algorithm was not evaluated using CCTA acquired with the prospective ECG-gated sequential mode. Fourth, stenosis assessment on VMI and VNCa images was performed sequentially rather than in random order. However, as mentioned above we believe that the VNCa algorithm should be used always in adjunct to conventional coronary artery analysis. Fifth, for a thorough evaluation of the VNCa algorithm, every stenosis was assessed for each patient, regardless of the significance. Although stenoses ranged from 4% to 88%, the majority were in the minimal to mild category. Sixth, scan protocol, reconstruction kernels, slice thicknesses, virtual monoenergetic levels, and QIR strengths were selected based on personal experience, literature (13, 22), and manufacturer recommendations but were not systematically evaluated. Seventh, the inter-reader agreement of QCA was not analyzed. Finally, scan acquisition and spectral applications of PCD-CT continue to evolve. New software versions (Syngo CT VA50 SP1 or VB10) have been released in the meantime that may further improve spectral imaging.

In conclusion, our preliminary experience in mainly minimal to moderate coronary stenoses suggests that virtual calcium removal in coronary CT angiography with photon-counting detector CT, when feasible, has the potential to improve quantification of coronary stenoses. Further optimization of the VNCa algorithm is necessary to reduce erroneous calcium removal for enabling routine clinical application of the technique.

## Data availability statement

The raw data supporting the conclusions of this article will be made available by the authors, without undue reservation.

### Ethics statement

The studies involving humans were approved by the institutional review board of the Monaco Cardiothoracic Center (reference number CCM-2022-11-28-074-FC). The studies were conducted in accordance with the local legislation and institutional requirements. The participants provided their written informed consent to participate in this study.

### Author contributions

VM: Conceptualization, Formal Analysis, Investigation, Methodology, Validation, Writing – original draft, Writing – review & editing. SR: Conceptualization, Investigation, Writing – original draft, Writing – review & editing. FC: Writing – original draft, Writing – review & editing. PR: Writing – original draft, Writing – review & editing. RR: Investigation, Writing – original draft, Writing – review & editing. EB: Writing – original draft, Writing – review & editing. EB: Writing – original draft, Writing – review & editing. Coriginal draft, Writing – review & editing. RM: Writing – original draft, Writing – review & editing. AC: Writing – original draft, Writing – review & editing. ME: Writing – original draft, Writing – review & editing. ME: Writing – original draft, Writing – review & editing. HA: Conceptualization, Supervision, Writing – original draft, Writing – review & editing.

# Funding

The author(s) declare that no financial support was received for the research, authorship, and/or publication of this article.

### References

1. Knuuti J, Wijns W, Saraste A, Capodanno D, Barbato E, Funck-Brentano C, et al. 2019 ESC guidelines for the diagnosis and management of chronic coronary syndromes: the task force for the diagnosis and management of chronic coronary syndromes of the European society of cardiology (esc). *Eur Heart J.* (2020) 41 (3):407–77. doi: 10.1016/10.1093/eurheartj/ehz425

2. Feuchtner GM, Plank F, Beyer C, Barbieri F, Widmann G, Spitaler P, et al. Cardiac computed tomography: state of the art and future horizons. J Clin Med. (2022) 11(15):4429. doi: 10.3390/jcm11154429

3. Newby DE, Adamson PD, Berry C, Boon NA, Dweck MR, Flather M, et al. Coronary CT angiography and 5-year risk of myocardial infarction. *N Engl J Med.* (2018) 379(10):924–33. doi: 10.1056/NEJMoa1805971

4. Maurovich-Horvat P, Bosserdt M, Kofoed KF, Rieckmann N, Benedek T, Donnelly P, et al. CT or invasive coronary angiography in stable chest pain. *N Engl J Med.* (2022) 386(17):1591–602. doi: 10.1056/NEJMoa2200963

5. Vanhecke TE, Madder RD, Weber JE, Bielak LF, Peyser PA, Chinnaiyan KM. Development and validation of a predictive screening tool for uninterpretable coronary CT angiography results. *Circ Cardiovasc Imaging.* (2011) 4(5):490–7. doi: 10.1161/circimaging.111.964205

6. Mézquita AJV, Biavati F, Falk V, Alkadhi H, Hajhosseiny R, Maurovich-Horvat P, et al. Clinical quantitative coronary artery stenosis and coronary atherosclerosis imaging: a consensus statement from the quantitative cardiovascular imaging study group. *Nat Rev Cardiol.* (2023) 20(10):696–714. doi: 10.1038/s41569-023-00880-4

# Acknowledgments

We thank Milite Margherita, PhD, who is an employee of Siemens Healthineers AG, for her help in coordinating this project and setting up data sharing.

# Conflict of interest

The department of Diagnostic and Interventional Radiology, University Hospital Zurich, University of Zurich, Zurich, Switzerland receives institutional grants from Bayer, Canon, Guerbet and Siemens. Speaker's bureau Siemens: HA and ME. The authors declare that the research was conducted in the absence of any commercial or financial relationships that could be construed as a potential conflict of interest.

### Publisher's note

All claims expressed in this article are solely those of the authors and do not necessarily represent those of their affiliated organizations, or those of the publisher, the editors and the reviewers. Any product that may be evaluated in this article, or claim that may be made by its manufacturer, is not guaranteed or endorsed by the publisher.

### Supplementary material

The Supplementary Material for this article can be found online at: https://www.frontiersin.org/articles/10.3389/fcvm.2024. 1367463/full#supplementary-material

7. Onnis C, Muscogiuri G, Cademartiri F, Fanni D, Faa G, Gerosa C, et al. Noninvasive coronary imaging in elderly population. *Eur J Radiol.* (2023) 162:110794. doi: 10.1016/j.ejrad.2023.110794

8. Si-Mohamed SA, Boccalini S, Lacombe H, Diaw A, Varasteh M, Rodesch PA, et al. Coronary CT angiography with photon-counting CT: first-in-human results. *Radiology*. (2022) 303(2):303–13. doi: 10.1148/radiol.211780

9. Mergen V, Sartoretti T, Baer-Beck M, Schmidt B, Petersilka M, Wildberger JE, et al. Ultra-high-resolution coronary CT angiography with photon-counting detector CT: feasibility and image characterization. *Invest Radiol.* (2022) 57 (12):780–8. doi: 10.1097/rli.000000000000897

10. van der Bie J, Sharma SP, van Straten M, Bosa D, Hirsch A, Dijkshoorn ML, et al. Photon-counting detector CT in patients pre- and post-transcatheter aortic valve replacement. *Radiol Cardiothorac Imaging.* (2023) 5(2):e220318. doi: 10.1148/ ryct.220318

11. Zsarnoczay E, Fink N, Schoepf UJ, O'Doherty J, Allmendinger T, Hagenauer J, et al. Ultra-high resolution photon-counting coronary CT angiography improves coronary stenosis quantification over a wide range of heart rates—a dynamic phantom study. *Eur J Radiol.* (2023) 161:110746. doi: 10.1016/j.ejrad.2023.110746

12. Emrich T, Aquino G, Schoepf UJ, Braun FM, Risch F, Bette SJ, et al. Coronary computed tomography angiography-based calcium scoring: in vitro and in vivo validation of a novel virtual noniodine reconstruction algorithm on a clinical, first-

generation dual-source photon counting-detector system. Invest Radiol. (2022) 57 (8):536-43. doi: 10.1097/rli.0000000000868

13. Allmendinger T, Nowak T, Flohr T, Klotz E, Hagenauer J, Alkadhi H, et al. Photon-counting detector CT-based vascular calcium removal algorithm: assessment using a cardiac motion phantom. *Invest Radiol.* (2022) 57(6):399–405. doi: 10.1097/rli.0000000000853

14. Simon J, Hrenkó Á, Kerkovits NM, Nagy K, Vértes M, Balogh H, et al. Photoncounting detector CT reduces the rate of referrals to invasive coronary angiography as compared to CT with whole heart coverage energy-integrating detector. *J Cardiovasc Comput Tomogr.* (2023) 13:S1934-5925(23)00552-X. doi: 10.1016/j.jcct.2023.11.079

15. Fink N, Zsarnoczay E, Schoepf UJ, Griffith JP 3rd, Wolf EV, O'Doherty J, et al. Photon counting detector CT-based virtual noniodine reconstruction algorithm for in vitro and in vivo coronary artery calcium scoring: impact of virtual monoenergetic and quantum iterative reconstructions. *Invest Radiol* (2023) 58(9):673–80. doi: 10.1097/rli. 000000000000059

16. Pinos D, Griffith J 3rd, Emrich T, Schoepf UJ, O'Doherty J, Zsarnoczay E, et al. Intra-individual comparison of image quality of the coronary arteries between photoncounting detector and energy-integrating detector CT systems. *Eur J Radiol* (2023) 166:111008. doi: 10.1016/j.ejrad.2023.111008

17. Mergen V, Eberhard M, Manka R, Euler A, Alkadhi H. First in-human quantitative plaque characterization with ultra-high resolution coronary photon-counting CT angiography. *Front Cardiovasc Med.* (2022) 9:981012. doi: 10.3389/ fcvm.2022.981012

18. van der Bie J, van Straten M, Booij R, Bos D, Dijkshoorn ML, Hirsch A, et al. Photon-counting CT: review of initial clinical results. *Eur J Radiol.* (2023) 163:110829. doi: 10.1016/j.ejrad.2023.110829

19. Eberhard M, Candreva A, Rajagopal R, Mergen V, Sartoretti T, Stähli BE, et al. Coronary stenosis quantification with ultra-high-resolution photon-counting detector ct angiography: comparison with 3d quantitative coronary angiography. *JACC Cardiovasc Imaging* (2023). doi: 10.1016/j.jcmg.2023.10.004

20. Hagar MT, Soschynski M, Saffar R, Rau A, Taron J, Weiss J, et al. Accuracy of ultrahigh-resolution photon-counting CT for detecting coronary artery disease in a high-risk population. *Radiology*. (2023) 307(5):e223305. doi: 10.1148/radiol.223305

21. Euler A, Higashigaito K, Mergen V, Sartoretti T, Zanini B, Schmidt B, et al. High-pitch photon-counting detector computed tomography angiography of the aorta: intraindividual comparison to energy-integrating detector computed tomography at equal radiation dose. *Invest Radiol.* (2021) 57(2):115–21. doi: 10. 1097/rli.00000000000816

22. Albrecht MH, Vogl TJ, Martin SS, Nance JW, Duguay TM, Wichmann JL, et al. Review of clinical applications for virtual monoenergetic dual-energy CT. *Radiology*. (2019) 293(2):260–71. doi: 10.1148/radiol.2019182297

23. Cury RC, Leipsic J, Abbara S, Achenbach S, Berman D, Bittencourt M, et al. CAD-RADS<sup>TM</sup> 2.0–2022 coronary artery disease-reporting and data system: an expert consensus document of the society of cardiovascular computed tomography (SCCT), the American college of cardiology (ACC), the American college of radiology (ACR), and the North America society of cardiovascular imaging (NASCI). *Cardiovascular Imaging*. (2022) 15(11):1974–2001. doi: 10.1016/j.jcct.2022.07.002

24. Shaw LJ, Blankstein R, Bax JJ, Ferencik M, Bittencourt MS, Min JK, et al. Society of cardiovascular computed tomography/North American society of cardiovascular imaging —expert consensus document on coronary CT imaging of atherosclerotic plaque. *J Cardiovasc Comput Tomogr.* (2021) 15(2):93–109. doi: 10.1016/j.jcct.2020.11.002

25. Scanlon PJ, Faxon DP, Audet AM, Carabello B, Dehmer GJ, Eagle KA, et al. ACC/AHA guidelines for coronary angiography: executive summary and recommendations. A report of the American college of cardiology/American heart association task force on practice guidelines (committee on coronary angiography) developed in collaboration with the society for cardiac angiography and interventions. *Circulation*. (1999) 99(17):2345–57. doi: 10.1161/01.cir.99.17.2345

26. Landis JR, Koch GG. The measurement of observer agreement for categorical data. *Biometrics.* (1977) 33(1):159–74. doi: 10.2307/2529310

27. Flohr T, Petersilka M, Henning A, Ulzheimer S, Ferda J, Schmidt B. Photoncounting CT review. *Phys Med.* (2020) 79:126–36. doi: 10.1016/j.ejmp.2020.10.030

28. Mannil M, Ramachandran J, Vittoria de Martini I, Wegener S, Schmidt B, Flohr T, et al. Modified dual-energy algorithm for calcified plaque removal: evaluation in carotid computed tomography angiography and comparison with digital subtraction angiography. *Invest Radiol.* (2017) 52(11):680–5. doi: 10.1097/rii.00000000000391

29. Rotkopf LT, Froelich MF, Riffel P, Ziener CH, Reid C, Schlemmer H-P, et al. Influence of heart rate and heart rate variability on the feasibility of ultra-fast, highpitch coronary photon-counting computed tomography angiography. *Int J Cardiovasc Imaging*. (2023) 39(5):1065-73. doi: 10.1007/s10554-023-02808-y

30. Morsbach F, Gordic S, Desbiolles L, Husarik D, Frauenfelder T, Schmidt B, et al. Performance of turbo high-pitch dual-source CT for coronary CT angiography: first ex vivo and patient experience. *Eur Radiol.* (2014) 24(8):1889–95. doi: 10.1007/s00330-014-3209-7

31. Kosmala A, Petritsch B, Weng AM, Bley TA, Gassenmaier T. Radiation dose of coronary CT angiography with a third-generation dual-source CT in a "real-world" patient population. *Eur Radiol.* (2019) 29(8):4341–8. doi: 10.1007/s00330-018-5856-6

32. Basar Y, Akbas T, Alis D, Ulus S, Topel C, Tekcan Sanli DE, et al. Thirdgeneration dual-source computed tomography for coronary angiography with individually tailored scan protocols can achieve a low radiation dose with good image quality in unselected patients. *J Comput Assist Tomogr.* (2022) 46(1):41–9. doi: 10.1097/rct.000000000001229

33. Vonder M, Vliegenthart R, Kaatee MA, van der Aalst CM, van Ooijen PMA, de Bock GH, et al. High-pitch versus sequential mode for coronary calcium in individuals with a high heart rate: potential for dose reduction. *J Cardiovasc Comput Tomogr.* (2018) 12(4):298–304. doi: 10.1016/j.jcct.2018.02.005

34. Wolf EV, Halfmann MC, Varga-Szemes A, Fink N, Kloeckner R, Bockius S, et al. Photon-counting detector CT virtual monoenergetic images for coronary artery stenosis quantification: phantom and in vivo evaluation. *Am J Roentgenol.* (2024). doi: 10.2214/ajr.23.30481

35. Vattay B, Szilveszter B, Boussoussou M, Vecsey-Nagy M, Lin A, Konkoly G, et al. Impact of virtual monoenergetic levels on coronary plaque volume components using photon-counting computed tomography. *Eur Radiol.* (2023) 33(12):8528–39. doi: 10. 1007/s00330-023-09876-7