

PUBLICACIÓN ANTICIPADA

Publicación anticipada

El Comité Editor de la Revista del Cuerpo Médico Hospital Nacional Almanzor Aguinaga Asenjo aprobó para publicación este manuscrito, teniendo en cuenta la revisión de pares que lo evaluaron y levantamiento de observaciones. Se publica anticipadamente en versión pdf en forma provisional con base en la última versión electrónica del manuscrito, pero sin que aún haya sido diagramado ni se le haya hecho la corrección de estilo. Siéntase libre de descargar, usar, distribuir y citar esta versión preliminar tal y como lo indicamos, pero recuerde que la versión electrónica final y en formato pdf pueden ser diferentes.

Advance publication

The Editorial Committee of the Journal Cuerpo Medico Hospital Nacional Almanzor Aguinaga Asenjo approved this manuscript for publication, taking into account the peer review that evaluated it and the collection of observations. It is published in advance in a provisional pdf version based on the latest electronic version of the manuscript, but without it having been diagrammed or style corrected yet. Feel free to download, use, distribute, and cite this preliminary version as directed, but remember that the final electronic and pdf versions may differ.

Citación provisional /Kamimoto-Rodriguez A, Caira-Chuquineyra B, Fernandez-Guzman D. Mutación rara del gen PPOX en un paciente con Porfiria Variegata: reporte de un caso en Perú. Rev. Cuerpo Med. HNAAA [Internet]. 8 de octubre de 2023 [citado 8 de octubre de 2023];16(2). DOI: [10.35434/rcmhnaaa.2023.162.1722](https://doi.org/10.35434/rcmhnaaa.2023.162.1722)

Recibido / 31/11/2022

Aceptado / 12/06/2023

Publicación en Línea / 08/10/2023



Rare mutation of the PPOX gene in a patient with Porphyria Variegata: a case report in Peru

[Mutación rara del gen PPOX en un paciente con Porfiria Variegata: reporte de un caso en Perú]

Augusto Kamimoto-Rodriguez^{1,a}, Brenda Caira-Chuquineyra^{2,3,b*}, Daniel Fernandez-Guzman^{4,c}

¹Servicio de Medicina Interna, Hospital III Goyeneche, Arequipa, Perú.

²Grupo Peruano de Investigación Epidemiológica, Unidad de Investigación para la Generación y Síntesis de Evidencia en Salud, Universidad San Ignacio de Loyola, Lima, Perú

³Facultad de Medicina, Universidad Nacional de San Agustín de Arequipa, Arequipa, Perú.

⁴Carrera de Medicina Humana, Universidad Científica del Sur, Lima, Perú.

^a Internal medicine physician

^b Student of human medicine

^c Physician

Augusto Kamimoto-Rodriguez <https://orcid.org/0000-0003-2893-3999>
agukrod@hotmail.com

Brenda Caira-Chuquineyra <https://orcid.org/0000-0003-4787-5552>
brendacaira2998@gmail.com

Daniel Fernandez-Guzman <https://orcid.org/0000-0002-9441-1067> danferguz@gmail.com

*** Correspondence:**

Brenda Sofia Caira Chuquineyra,

Universidad Nacional de San Agustín de Arequipa, Av. Alcides Carrión s/n, Cercado, Arequipa, Perú

Email: brendacaira2998@gmail.com

Phone: 956282647

Conflict of interest: The authors declare no conflict of interest.

Acknowledgements:

We thank Dr. Dery Miranda-Junco, Dr. Diana Hinojosa-Obando, Dr. Luis Alberto Vela Gomez, Dra. Mirtha Portugal Arenas, physicians of Internal Medicine Service of the Hospital III Goyeneche, for their clinical contribution to the case report

Funding: None.

Authors' contribution

A.K.R: conceptualized, participated in data collection, wrote the initial draft, revised and approved the final version.

B.C.C: conceptualized, participated in data collection, wrote the initial draft, revised and approved the final version.

D.F.G: conceptualized, participated in data collection, wrote the initial draft, revised and approved the final version.

ABSTRACT

Introduction: Variegate porphyria (VP) is a rare disease, resulting from mutation of the protoporphyrinogen oxidase (*PPOX*) enzyme gene, and it is characterized by cutaneous manifestations and acute neuro-visceral symptoms. **Case report:** We describe the case of a 21-year-old woman from Peruvian highlands. The patient came to the emergency department for abdominal pain, quadriparesis and reddish urine. The patient also presented the syndrome of inappropriate secretion of antidiuretic hormone (SIADH), motor neuropathy and respiratory failure. These clinical features were diagnosed as consequence of a porphyria crisis. The specific diagnosis was made with an elevated urinary porphobilinogen level (185.7 mg/24hours) and genetic analysis, which showed a rare pathogenic variant of the *PPOX* gene (nucleotide change: c.78C>A and protein change: p.Cys26*). The patient required intensive care until the administration of specific treatment with hemin. **Conclusion:** We report a case of VP with a pathogenic variant in the *PPOX* gene.

Key Words: Hepatic Porphyrias, Variegate Porphyria, Protoporphyrinogen Oxidase, Inappropriate ADH syndrome, Peru (Source: MeSH)

RESUMEN

Introducción: La porfiria variegada (PV) es una enfermedad rara, resultante de la mutación del gen de la enzima protoporfirinógeno oxidasa (PPOX), se caracteriza por manifestaciones cutáneas y síntomas neuroviscerales agudos. **Reporte de caso:** Describimos el caso de una mujer de 21 años de la sierra peruana. La paciente acudió al servicio de urgencias por dolor abdominal, cuadriparesia y orina rojiza. La paciente también presentó el síndrome de secreción inapropiada de hormona antidiurética (SIADH), neuropatía motora e insuficiencia respiratoria. Estas características clínicas fueron diagnosticadas como consecuencia de una crisis de porfiria. El diagnóstico específico se realizó con un nivel elevado de porfobilinógeno en orina (185,7 mg/24horas) y el análisis genético, evidenció un rara variante patogénica del gen PPOX (cambio de nucleótido: c.78C>A y consecuentemente cambio de proteína: p.Cys26*). La paciente requirió cuidados intensivos hasta la administración de un tratamiento específico con hemina. **Conclusion:** Reportamos un caso de VP con una rara variante mutagénica en el gen PPOX.

Palabras clave: Porfirias Hepáticas, Porfiria Variegada, Protoporfirinógeno Oxidasa, Síndrome de ADH Inapropiada, Perú (Fuente: DeCS)

INTRODUCTION

Variegate porphyria (VP) is a rare metabolic disorder caused by an alteration in the porphyrin biosynthesis pathway, including the heme group of hemoglobin protein (1).

This enzymatic alteration produces the deposition of heme precursors (porphyrin, 5-aminolevulinic acid [ALA] and porphobilinogen) in different tissues, mainly in the liver and erythrocytes (2). Consequently, it can cause various non-specific symptoms such as abdominal pain, nausea, and vomiting. This clinical presentation and the low prevalence of the disease, makes diagnosis and proper management difficult (3). VP generates acute neuro-visceral manifestations (abdominal, psychiatric, neurological or severe cardiovascular symptoms) with the risk of hepatic and renal complications (4), and often triggers skin lesions in sun-exposed areas such as skin fragility, erosions, blisters, milia and pigmentary changes (5).

In many cases the diagnosis is delayed for several years which may result in inadequate treatments and thus probably increase morbidity and the use of unnecessary medical resources. The following is a case of VP in a young Peruvian woman with a nonspecific clinical presentation and severe complications, which were associated with a mutation of the porphyrinogen oxidase enzyme gene (*PPOX*) not previously reported with VP.

CASE REPORT

A 21-year-old woman from the southern region of Peru, with ancestry from the Peruvian highlands, presented to a lower complexity hospital (Regional Hospital of Moquegua) complaining of 7 days of diffuse cramping abdominal pain of moderate intensity. The patient also presented emesis, constipation and asthenia. She reported a history of dysmenorrhea and consumption of nonsteroidal anti-inflammatory drugs (NSAIDs). She did not report any other personal or family history of interest. After ruling out a surgical cause for abdominal pain, the patient was admitted in hospitalization for further studies. During hospitalization, on the third day she presented moderate hyponatremia (129 mEq/L) and on the seventh day a generalized tonic-clonic seizure that evolved to status epilepticus, requiring management by an intensive care unit (ICU) (Figure 1).

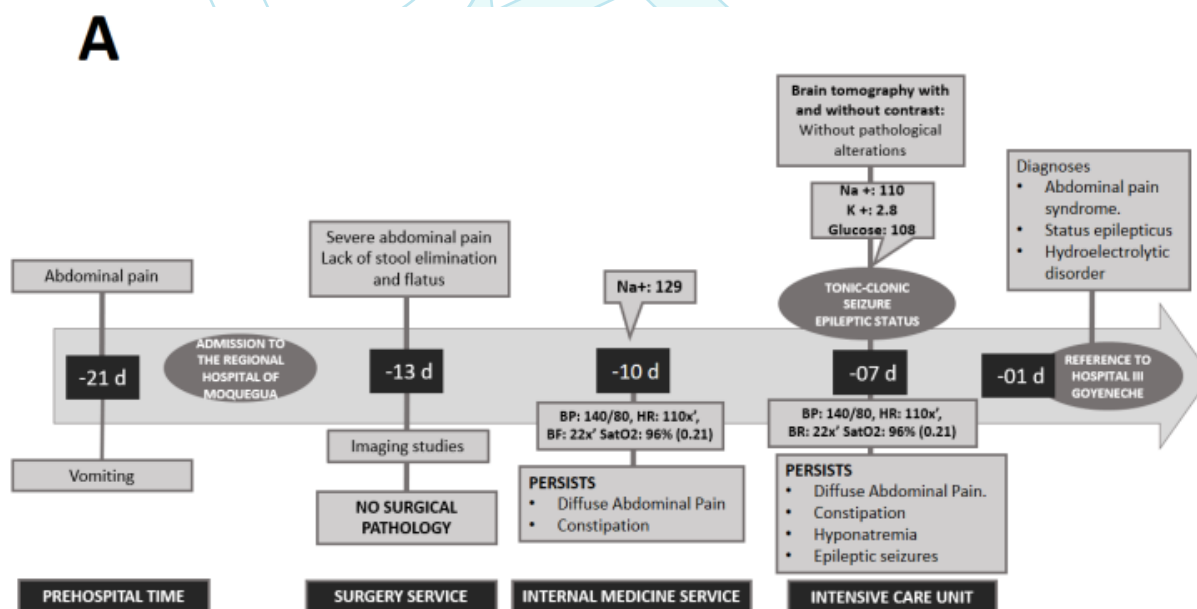

Figure 1. Timeline of the patient's clinical evolution before referral to Hospital III Goyeneche.

After stabilization, she was referred to the ICU of a higher complexity hospital (Hospital III Goyeneche) due to persistent abdominal pain, constipation for 8 days, red urine for 7 days and hydroelectrolyte disorder (hypokalemia and severe hyponatremia). Physical examination revealed poor hydration status and normal vital signs. The abdomen was painful on palpation with decreased sounds and no signs of peritoneal irritation. Neurological examination showed somnolence and ascending paresis of the lower extremities. The rest of the physical examination was normal, with no skin lesions or signs. Laboratory tests showed the following values: hemoglobin 14.2mg/dL, leukocytes 5 170 103/mm³, amylase 153 (U/L), lipase 204 (U/L), sodium 128 mEq/L, osmolarity 261 mOsm and lead 1.21ug/dL. Urinalysis showed red

color, with 2-4 erythrocytes per field. Abdominal radiography showed mild dilatation of loops with hydroaerial levels, abdominal ultrasound showed signs of mild fatty liver and moderate intestinal ileus. The simple chest X-ray, abdominal and cerebral tomography did not show any alterations. With all these findings, the possibility of surgical, neoplastic, infectious pathology, acute pancreatitis or lead intoxication were ruled out (Figure 2).

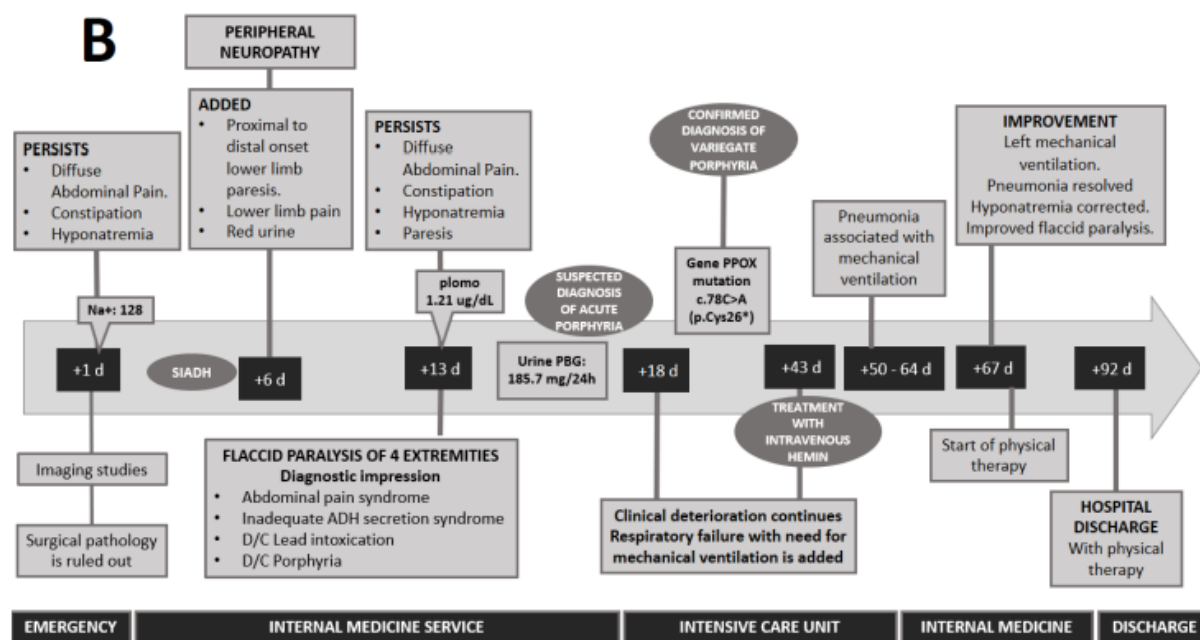

Figure 2. Timeline of clinical evolution, diagnosis and management at Hospital III Goyeneche.

The alteration of sodium and osmolality, together with the tonic-clonic coma, led to the diagnosis of inappropriate antidiuretic hormone secretion (SIADH). Likewise, the presence of red urine, paresis of lower limbs progressing to flaccid paralysis with respiratory failure led to the suspicion of acute porphyria. Therefore, urinary porphobilinogen (185.7 mg/24h) was requested, confirming the diagnosis of porphyria. To specify the type of porphyria, a genetic panel analysis for acute hepatic porphyrias was performed. Regarding this genetic panel, it includes deletion/duplication analysis and sequence analysis of the entire coding region for the following genes: *ALAD*, *CPOX*, *HMBS* and *PPOX*. In this case, it was reported a mutation in the enzyme porphyrinogen oxidase (*PPOX* variant; nucleotide change: c.78C > A and protein change: p.Cys26*) which confirmed the diagnosis of variegate porphyria (VP). Family screening by genetic testing or urine PBG analysis was not performed.

After administration of hemin arginate (25 days after diagnosis), the patient was weaned from mechanical ventilation and hyponatremia was corrected (Figure 2). However, recovery from paresis was slow and progressive, and after six months of rehabilitation the patient had

limitations in lifting in her daily activities. After two years, the patient has no functional limitation in her daily activities and has not presented any disease flare-ups.

DISCUSSION

We present the case of a young patient with a confirmed diagnosis of VP after presenting an acute neuro-visceral crisis of porphyria, without cutaneous manifestations, with neurological and respiratory complications. The rare pathogenic variant of PPOX gen (*PPOX* variant; nucleotide change: c.78C > A and protein change: p.Cys26*) was identified.

In Europe, the prevalence of VP varies between 2.4 to 4 cases per million (3) and since its initial description in 1937 (18), more than 140 mutations have been identified. In South Africa, a higher prevalence has been reported, with 1 case per 300 births (6,7). In contrast, in Latin America it is rare (8,9). In Chile, 105 cases of acute porphyria have been reported over a 17-year period, with VP being the most frequently reported (21%) (9). According to the available literature, we present the first case of VP reported in Peru.

VP presents an autosomal dominant inheritance, with mutation in the enzyme protoporphyrinogen oxidase (*PPOX*) which is the penultimate enzyme of the heme pathway (10). VP affects more females and typically presents in adolescence or young adulthood (4,9), as in our patient.

Regarding the clinical picture, although the cutaneous presentation (60-82%) is the most predominant (3,4,10), its absence has been reported in 13% of cases of VP (3) and has been associated with mutation of the I12T allele of the *PPOX* gene (11). These photosensitivity symptoms are produced by the precipitation of heme precursors after exposure to UVA light (12). Our patient came from Moquegua, a region in the southern coast of Peru with high exposure to UV rays (13), therefore, the absence of cutaneous symptoms in VP was of great interest.

Regarding the acute neuro-visceral manifestations, it is known that they are typically nonspecific, the most common being the presence of acute, intermittent, diffuse abdominal pain, without peritoneal signs, which may or may not be accompanied by vomiting and constipation (5). This coincides with the presentation of our patient. The presence of these acute attacks has been related to triggering factors (drugs such as barbiturates, contraceptives, alcohol and tobacco consumption, metabolic stress, among others) (14). However, in our case there was no evidence of any of these factors.

The patient presented red urine, which was due to increased metabolic wastes related to *PPOX* enzyme deficiency (1). The disorientation and tonic-clonic seizures could have been caused by the direct effect of the accumulation of porphyrins in the neurons or by the hyponatremia resulting from the SIADH consequent to VP (15). Similarly, peripheral motor neuropathy in acute porphyrias generates neuromuscular weakness, from proximal to distal direction, with an increased risk of quadriparesis and respiratory failure (15).

The diagnosis of VP is determined by increased urinary porphobilinogen (PBG) excretion and genetic confirmation (12). In our patient, an elevated urinary PBG (185.7mg/24h) was found and the diagnosis of VP was confirmed by genetic analysis, which revealed a rare pathogenic variant (*PPOX* variant; nucleotide change: c.78C > A and protein change: p.Cys26*). This pathogenic variant has been previously identified in the literature in some cases of VP in Europe, but has not been reported in Latin American countries (16,17,18).

The goal of treatment is to reduce hepatic ALA synthetase-1 (ALAS-1) activity, which can be regulated by carbohydrate administration (300 g glucose per day) (2). However, the most effective therapy is the administration of intravenous heme, which results in the decrease of ALA and PBG in urine and plasma (2,19), and in a clinical improvement in 4 days generally (14). In the case presented, recovery of respiratory failure and hyponatremia was observed after hemin administration. In addition to a progressive recovery of muscle strength.

This case shows a particular presentation of VP and emphasizes the importance of considering the diagnosis even among patients with no family history, who do not present cutaneous manifestations and in countries where the incidence is practically unrecorded. Early diagnosis and treatment are of great importance to avoid life-threatening complications.

Conclusion

In conclusion, we report the case of a 21-year-old female patient with VP with acute symptoms of a severe neuro-visceral crisis without cutaneous manifestations and biochemical abnormalities, which was associated with a rare pathogenic variant (*PPOX* variant; nucleotide change: c.78C>A and protein change: p.Cys26*) in the *PPOX* gene. The importance of clinical investigations in patients with genetic mutations is essential to establish a genotype-phenotype correlation that facilitates the clinical approach and management in these patients. In addition to recognizing that timely diagnosis and treatment is essential to avoid seizures and severe complications.

REFERENCES

1. Puy H, Gouya L, Deybach J-C. Porphyrrias. *Lancet*. 2010;375(9718):924-937. doi:10.1016/S0140-6736(09)61925-5.
2. Bonkovsky HL, Guo J, Hou W, Li T, Narang T, Thapar M. Porphyrin and Heme Metabolism and the Porphyrrias. In: *Comprehensive Physiology*. Wiley; 2013:365-401. doi:10.1002/cphy.c120006.
3. Elder G, Harper P, Badminton M, Sandberg S, Deybach J-C. The incidence of inherited porphyrias in Europe. *J Inherit Metab Dis*. 2013;36(5):849-857. doi:10.1007/s10545-012-9544-4.
4. Wang B, Rudnick S, Cengia B, Bonkovsky HL. Acute Hepatic Porphyrrias: Review and Recent Progress. *HepatoL Commun*. 2019;3(2):193-206. doi:10.1002/hep4.1297 (accessed 1 August 2021).
5. Stölzel U, Doss MO, Schuppan D. Clinical Guide and Update on Porphyrrias. *Gastroenterology*. 2019;157(2):365-381.e4. doi: 10.1053/j.gastro.2019.04.050.
6. Cuny J-F. Porphyrries cutanées. *Ann Dermatol Venereol*. 2019;146(2):143-159. doi: 10.1016/j.annder.2018.12.005.
7. Hift RJ, Meissner PN, Corrigall A V, Ziman MR, Petersen LA, Meissner DM, Davidson BP, Sutherland J, Dailey HA, Kirsch RE. Variegate porphyria in South Africa, 1688-1996--new developments in an old disease. *S Afr Med J*. 1997;87(6):722-731. PMID: 9254745.
8. Martinez M del C, Cerbino GN, Granata BX, Batlle A, Parera VE, Rossetti MV. Clinical, biochemical, and genetic characterization of acute hepatic porphyrias in a cohort of Argentine patients. *Mol Genet Genomic Med*. 2021;9(5). doi:10.1002/mgg3.1059.
9. Armas R, Wolff C, Krause P, Chaná P, Parraguez A, Soto J. [The hepatic porphyrias: experience with 105 cases]. *Rev Med Chil*. 1992;120(3):259-266. PMID: 1342477.
10. Badminton MN, Elder GH, Whatley SD. Clinical and Molecular Epidemiology of the Porphyrrias. In: 2013:119-150. doi:10.1142/9789814407755_0028.
11. von und zu Fraunberg M, Timonen K, Mustajoki P, Kauppinen R. Clinical and biochemical characteristics and genotype–phenotype correlation in Finnish variegate porphyria patients. *Eur J Hum Genet*. 2002;10(10):649-657. doi: 10.1038/sj.ejhg.5200860.

12. Stein PE, Badminton MN, Rees DC. Update review of the acute porphyrias. *Br J Haematol.* 2017;176(4):527-538. doi:10.1111/bjh.14459.
13. SENAMHI, Servicio Nacional de Meteorología e Hidrología del Perú. Climate map of Peru [Internet]. 2021. Available in: <https://www.senamhi.gob.pe/?p=mapa-climatico-del-peru>.
14. Bissell DM, Anderson KE, Bonkovsky HL. Porphyria. Longo DL, ed. *N Engl J Med.* 2017;377(9):862-872. doi:10.1056/NEJMra1608634.
15. Ramanujam VS, Anderson KE. Porphyria Diagnostics-Part 1: A Brief Overview of the Porphyrias. *Curr Protoc Hum Genet.* 2015;86(1). doi: 10.1002/0471142905.hg1720s86.
16. ClinVar. Genomic variation as it relates to human health [Internet]. 2021. Available in: <https://www.ncbi.nlm.nih.gov/clinvar/variation/649718/>
17. Whatley SD, Puy H, Morgan RR, Robreau AM, Roberts AG, Nordmann Y, Elder GH, Deybach JC. Variegate porphyria in Western Europe: identification of PPOX gene mutations in 104 families, extent of allelic heterogeneity, and absence of correlation between phenotype and type of mutation. *Am J Hum Genet.* 1999;65(4):984-994. doi:10.1086/302586
18. Whatley SD, Mason NG, Woolf JR, Newcombe RG, Elder GH, Badminton MN. Diagnostic strategies for autosomal dominant acute porphyrias: retrospective analysis of 467 unrelated patients referred for mutational analysis of the HMBS, CPOX, or PPOX gene. *Clin Chem.* 2009;55(7):1406-1414. doi:10.1373/clinchem.2008.122564
19. Bonkovsky HL, Tschudy DP, Collins A, Doherty J, Bossenmaier I, Cardinal R, Watson C. Repression of the Overproduction of Porphyrin Precursors in Acute Intermittent Porphyria by Intravenous Infusions of Hematin. *Proc Natl Acad Sci.* 1971;68(11):2725-2729. doi:10.1073/pnas.68.11.2725.