Dermatology Reports
https://www.pagepress.org/journals/index.php/dr/inde
x

eISSN 2036-7406

Publisher's Disclaimer. E-publishing ahead of print is increasingly important for the rapid dissemination of science. **Dermatology Reports** is, therefore, E-publishing PDF files of an early version of manuscripts that undergone a regular peer review and have been accepted for publication, but have not been through the copyediting, typesetting, pagination and proofreading processes, which may lead to differences between this version and the final one. The final version of the manuscript will then appear on a regular issue of the journal.
E-publishing of this PDF file has been approved by the authors.

Please cite this article as: Palomino Aguilar KS, De La Cruz Vargas J, Latorre Zúñiga A, et al. Cystic folliculosebaceous hamartoma: an unusual histopathological entity: a case report. Dermatol Rep 2023 [Epub Ahead of Print] doi: 10.4081/dr.2024.9825

© the Author(s), 2024
Licensee PAGEPress, Italy

Submitted: 15/08/2023 – Accepted 23/08/2023

Note: The publisher is not responsible for the content or functionality of any supporting information supplied by the authors. Any queries should be directed to the corresponding author for the article.

All claims expressed in this article are solely those of the authors and do not necessarily represent those of their affiliated organizations, or those of the publisher, the editors and the reviewers. Any product that may be evaluated in this article or claim that may be made by its manufacturer is not guaranteed or endorsed by the publisher.

Cystic folliculosebaceous hamartoma: an unusual histopathological entity: a case report

Katia Sofía Palomino Aguilar,[1] Johnny De La Cruz Vargas,[2] Alan Latorre Zúñiga,[3] María del Pilar Quiñones Ávila,[3,4] Laura Madeleine Urbano Rosales,[5] Eugenio Américo Palomino Portilla[2,3,4]

[1]Ministry of Health (MINSA), Arcata, Arequipa; [2]Institute for Research in Biomedical Sciences, Faculty of Human Medicine, Ricardo Palma University, Lima; [3]Department of Pathological Anatomy, Edgardo Rebagliati Martins Hospital, Lima; [4]Laboratorio Diagnosis S.A.C., Lima; [5]Lima Branch Health Center International Federation of Red Cross Societies, Perù

Correspondence: Johnny De La Cruz Vargas, Institute for Research in Biomedical Sciences, Faculty of Human Medicine, Ricardo Palma University, Lima, Perù.
Tel.: +51.970922864.
E-mail: jhony.delacruz@urp.edu.pe

Key words: follicular sebaceous cystic hamartoma; hamartoma; dermal cyst; scalp.

Contributions: KSPA, EAPP, conceptualization; LMUR, methodology; JCV, LMUR, software; JCV, validation, formal analysis, data curation, project administration; KSPA, EAPP, MPQA, investigation; MPQA, resources; EAPP, writing—original draft preparation; ALZ, LMUR, writing, review and editing; ALZ, visualization; KSPA, supervision. All the authors read and approved the final version to be published.

Ethical approval and consent to participate: the study was carried out in accordance with the Declaration of Helsinki and was approved by the Research Ethics Committee of the Faculty of Medicine of the RICARDO PALMA UNIVERSITY (Committee Code: RPT C 001 2023 Abril 2023).

Conflict of interest: the authors declare no potential conflict of interest.

Funding: none.

Availability of data and material: data and materials are available by the authors.

Consent for publication: informed consent was obtained from all subjects involved in the study.

Abstract

The skin covers our body and exhibits a complex structure that is adapted to the different body areas. The scalp skin is distinctive, and the histopathological alterations in its diseases also present distinctive features. We present the clinical case of a 28 year old female patient, with no significant medical history. She reported a nodular tumor on the left parietal region of the scalp, which had been present for 10 years and showed slow growth. The patient had no major discomfort other than an occasional discharge of scant whitish material upon applying pressure. Intralesional corticosteroids were administered but had no effect. Over the following year, the discomfort increased, leading to the decision to remove it. The anatomopathological study found dilated follicular hairy structures in the dermis filled with keratin and debris, surrounded by multiple sebaceous glands that flow there, all surrounded by a characteristic mesenchymal cells population, diagnosing a folliculosebaceous cystic hamartoma.

Introduction

Folliculosebaceous Cystic Hamartoma (FSCH) is an unusual, benign, and slow growing cutaneous hamartoma composed of follicular and sebaceous units. The first description of this distinct entity was made by Kimura et al in a series of five cases.[1] FSCH, trichofolliculoma (TF), trichodiscoma, fibrofolliculoma, and pilomatricoma are considered hamartomas of pilosebaceous origin.[2] FSCH can be found in all age groups; however, most cases occur in adults, with females being more affected than males.[3] The age of patients ranges from 4 to 84 years.[4]

The lesions typically present as single nodules or papules, with a predilection for the central area of the face and scalp.[5] They have a skin colored appearance and can be sessile or pedunculated.[6] Reports of FSCH in other body areas exist.[7] Except for rare giant cases of FSCH, most lesions rarely exceed 2 centimeters in size.[8]

The main histopathological criteria include the presence of an epithelial component in the form of a cystic infundibular structure, with radially connected lobules of sebaceous glands, and a mesenchymal component represented by collagenous stroma, adipocytes, and small blood vessels.[9] It usually involves the entire dermis and presents a cleft separating the lesion from the unaffected dermis.[10]

FSCH is often underdiagnosed due to its nonspecific clinical presentation,[11] and clinical information alone rarely leads to a definitive diagnosis.[10] A histopathological study is required for definitive confirmation.[12]

Case report

A 28 year old female patient with no significant medical history presented with a solitary nodular tumor on the left parietal region of the scalp. The tumor had been present for ten years, with chronic and slow growing evolution. Initially, the patient reported no associated symptoms other than the lesion itself, and an intralesional corticosteroid was administered without apparent improvement. Subsequently, the lesion increased in size, and upon acupressure, a small amount of whitish material would be released approximately every three months, without concomitant pain. Over the following year, the patient experienced increased discomfort in the area, mild pain upon pressure, and an increase in size, leading her seeking medical consultation with a decision to excise of the lesion.

Physical examination showed an oval shaped, skin colored, well defined, firm lesion with regular borders, with no other particularities. Macroscopic studies described a diamond shaped piece of scalp skin measuring 12x8x7 millimeters, with a brownish color and an elastic consistency. There was a nodular lesion on its deep side, measuring 7x6x4 millimeters, with well defined borders, an oval shape, a whitish color, and an elastic consistency (Figure 1 A). Upon sectioning, the cut surface appeared heterogeneous with a white yellowish color (Figure 1 B), and the entire specimen was processed.

Microscopic observation identified a lesion composed of a disordered mixture of histological elements typical of the scalp in the deep dermis. These included dilated infundibular portions of hair follicles containing keratin and cellular debris but lacking hair. Multiple sebaceous glands converged radially into these dilated spaces, draining into them through their ducts (Figure 1 C). There were various inflammatory cells, forming accumulations that tended to surround the dilated hair follicles (Figure 1 D). These ~~described~~ cells were immersed in a diverse population of mesenchymal lineage products, including fibroblasts, collagen with dense areas, scarce adipocytes, neuro like areas, and blood vessels (Figure 1 E). None of the described cells showed alterations suggestive of dysplasia or neoplasia, displaying typical characteristics.

Some tissue clefts clearly separated the described lesion from the normal dermis (Figure 1 F). Multiple histological sections did not reveal any connection or opening of the cysts to the surface of the scalp.

The combination of clinical, macroscopic, and microscopic criteria led to the diagnosis of FSCH, a rather uncommon entity. Follow up and monitoring for up to 9 months after surgery did not demonstrate recurrence or complications.

Discussion

The skin is an extensive and complex tissue that changes and adapts to the different areas of the body it covers. There is a notable histological difference between the skin that covers the scalp, chest,

genital area, palms, and soles, to name a few regions. Furthermore, the histological difference reflects the functional utility of the studied area.

Lesions that occupy space are often referred to as "tumors," a generic term that should not be mistaken as synonymous with neoplasia, which is characterized by uncontrolled cellular proliferation and can be either benign or malignant. With this previous consideration, a hamartoma is defined as the presence of disordered mature histological structures specific to the tissue in which it occurs and is not a neoplasm per se. It simply occupies space and tends to increase in size, which can be alarming for both the patient and the healthcare professional.

FSCH represents a disordered proliferation of structures found in the skin, composed of epithelial elements (follicular infundibulum, sebaceous glands) and mesenchymal elements (fibroblasts, collagen, adipocytes, blood vessels, inflammatory cells). It constitutes a slow growing lesion without other distinctive clinical features.

Precisely, the lack of distinctive clinical features and the unusual frequency of the condition allows for extensive and varied presumptive diagnoses. All of the above, combined with a large amount of cutaneous pathology, justifies the presentation of this case in order to guide a definitive diagnostic approach based on clinical pathological knowledge.

The lesion exhibits very slow growth, mainly due to the accumulation of keratin and debris in the dilated infundibular portions, as well as the presence of multiple sebaceous glands, all within the proliferation of characteristic mesenchymal elements. Indeed, the presence of mesenchymal derived elements is an important differential criterion, as will be discussed below.

Ansai et al. reported the largest published series of FSCH cases, including 153 cases, of which 92 cases affected males and 61 cases affected females. The typical presentation was that of a papule or nodule, with normal skin color, measuring a few millimeters in diameter, predominantly located on the skin of the face, particularly the nose, in middle aged and elderly patients.[7]

Setting aside many cutaneous lesions with which it shares similarities, the main consideration in the differential diagnosis is sebaceous trichofolliculoma. This lesion presents as an oval shaped lesion with depression and frequent communication with the exterior, along with the presence of abnormal hair in the dilated infundibulum. Both criteria are absent in FSCH.

Furthermore, Schulz and Hastschuch proposed that FSCH represented a late stage of trichofolliculoma, but this hypothesis would not explain the congenital and neonatal cases of FSCH.[13]

In summary, sebaceous trichofolliculoma macroscopically exhibits an oval shape with flattening and superficial communication and, histologically, it shows rudimentary hairs in the infundibular cysts, with an absence of the mesenchymal derived elements described in FSCH.

Conclusions

The FSCH is a hamartomatous, non neoplastic lesion that affects the dermis and represents a mixture of histological elements found in the skin, but in a disordered manner. It is characterized by the presence of epithelial tissues (dilated pilosebaceous infundibula, radiating sebaceous glands) and mesenchymal elements (fibroblasts, collagen, adipocytes, neuroid elements, blood vessels, and inflammatory cells). During its slow progression, these elements occupy space and cause an increase in the size of the lesion.

This lesion usually does not cause characteristic clinical symptoms, which is why it has received multiple presumptive diagnoses and treatments before excision. The definitive diagnosis of FSCH is provided by histopathological examination, based on the previously described microscopic criteria and a thorough differential diagnosis.

The rarity of the disease makes it poorly recognized and often confused with other skin conditions that occupy space. The purpose of this report is to gain a better understanding of this mysterious and unusual entity.

Main contributions

Review and update of Cystic Folliculosebaceous Hamartoma

Clear criteria for a definitive diagnosis.

Pathological criteria for the differential diagnosis of other skin lesions.

References

1. Kimura T, Miyazawa H, Aoyagi T, Ackerman AB. Folliculosebaceous cystic hamartoma. A distinctive malformation of the skin. *Am J Dermatopathol* 1991, *13*, 213-20. [PMID: 1867352].
2. Alsaad KO, Obaidat NA, Ghazarian D. Skin adnexal neoplasms—part 1: An approach to tumours of the pilosebaceous unit. *J Clin Pathol* 2007, *60*, 129-44.
3. Suarez Peñaranda JM, Vieites B, et al. Clinicopathological and immunohistochemical findings in a series of folliculosebaceous cystic hamartoma. *J Cutan Pathol* 2009, *36*, 251-6.
4. Ramdial PK, Chrystal V, Madaree A. Folliculosebaceous cystic hamartoma. *Pathology* 1998, *30,* 212-214
5. Daruish M, Ibrahim, MA. Genital Folliculosebaceous Cystic Hamartoma: A Case Report and Concise Review of the Literature. *Dermatopathology* 2022, *9*.3: 277-281.
6. Merklen Djafri C, Batard ML, Guillaume JC, et al. Folliculosebaceous cystic hamartoma: anatomo clinical study. *Ann Dermatol Venereol* 2012, *139*, 23-30. [PMID: 22225739].

7. Ansai S, Kimura T, Kawana S. A clinicopathologic study of folliculosebaceous cystic hamartoma. *Am J Dermatopathol* 2010, *32*, 815-20. [PMID: 20885285].
8. Oulee A, Cassarino D. Folliculosebaceous Cystic Hamartoma With Prominent Adipose Tissue Resembling Spindle Cell Lipoma. *Am J Dermatopathol* 2022; 10-1097.
9. Noh S, Kwon JE, Gil Lee K, Roh MR. Folliculosebaceous Cystic Hamartoma in a Patient with Neurofibromatosis Type I. *Ann. Dermatol* 2011, *23*, S185–S187.
10. Alegria Landa V, Jo Velasco M, Prieto Torres L, Requena L. Genital folliculo sebaceous cystic hamartoma: A claim of the stroma as a clue in the diagnosis of proliferations with follicular differentiation. *J Cutan Pathol* 2017, *44*, 504-8. [PMID: 28211590].
11. Nguyen CM, Skupsky H, Cassarino D. Folliculosebaceous Cystic Hamartoma With Spindle Cell Lipoma Like Stromal Features. *Am J Dermatopathol* 2015, *37*, e140-2. [PMID: 26588344].
12. Carmen CR, Campos DM., Parra BV, Borregon NP. A giant congenital folliculosebaceous cystic hamartoma. *J. Am. Acad. Dermatol* 2015, *72,* AB196-AB196. https://doi.org/10.1016/j.jaad.2015.02.796
13. Schulz T, Hartschuh W. Folliculo sebaceous cystic hamartoma is a trichofolliculoma at its very late stage. *J Cutan Pathol* 1998*, 25, 354-64.*

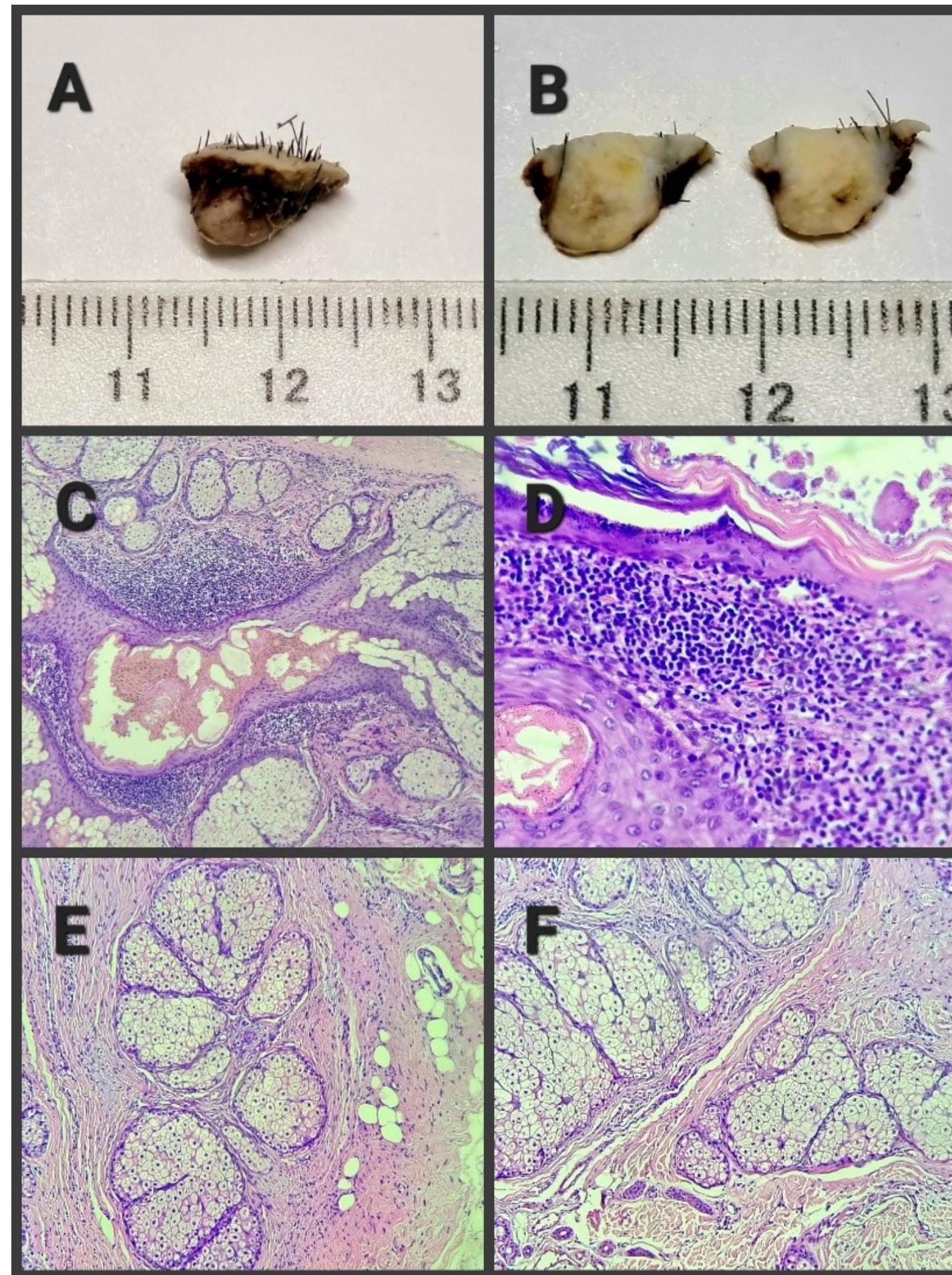

Figure 1. (a) Lateral view of the specimen, showing a welldefined oval shaped lesion in the deep dermis; (b) Heterogeneous cut surface with whitish yellowish areas; (c) Dilated infundibular portion of hair follicle containing keratin and debris, surrounded radially by sebaceous glands that drain into the dilation (40X); (d) Various inflammatory cells in relation to the dilated infundibular portion, with a noticeable superficial granular layer of the epithelium (100X); (e) Mesenchymal elements (fibroblasts, collagen, adipocytes) surrounding the epithelial component of the lesion (40X); (f) Central cleft separating the lesion (top left) from the normal dermis (bottom right) (40X).