CLINICAL OBSERVATIONS IN GERIATRICS - CLINICAL EXPERIENCES AND CASE REPORTS

JGG 2023;71:8-14 doi: 10.36150/2499-6564-N544

# **Delirium in hip fractured patients**

Arianna Sala<sup>1</sup>, Aurora Vitali<sup>2</sup>, Francesca Remelli<sup>1</sup>, Amedeo Zurlo<sup>1,2</sup>, Stefano Volpato<sup>1,2</sup>

<sup>1</sup> Department of Medical Science, University of Ferrara, Ferrara, Italy; <sup>2</sup> Azienda Ospedaliero-Universitaria Sant'Anna, Ferrara, Italy

The current clinical case concerns the mixed delirium in a 70-year-old man with hip fracture, following a fall at home. In his medical history, the patient reported several comorbidities, among which also sarcopenia. Delirium was already diagnosed by the geriatrician on hospital admission. The patient underwent hip endoprosthesis surgery after 24 hours without any intra-operative complications. However, in the post-operative period delirium persisted, causing a prolonged hospital stay, a delayed physiotherapy rehabilitation with poor functional recovery, and subsequent institutionalization. The prevalence of delirium in older people with hip fracture is extremely high and it is associated with several negative outcomes. Delirium is considered a multifactorial disorder, and, in particular, sarcopenia appears directly linked to the development of delirium. The systematic assessment of sarcopenia should be performed in hospitalized older patients with hip fracture, together with the other predisposing risk factors for delirium, to timely identify people at higher risk for both delirium and disability.

**Key words**: musculoskeletal, falls and fractures, nervous system, depression and dementia

Received: May 30, 2022 Accepted: September 30, 2023

#### Correspondence Francesca Remelli

Department of Medical Science, University of Ferrara, via A. Moro 8, 44124 Ferrara, Italy E-mail: francesca.remelli@unife.it

**How to cite this article:** Sala A, Vitali A, Remelli F, et al. Delirium in hip fractured patients. Journal of Gerontology and Geriatrics 2023;71:8-14. https://doi.org/10.36150/2499-6564-N544

© Copyright by Società Italiana di Gerontologia e Geriatria (SIGG)



This is an open access article distributed in accordance with the CC-BY-NC-ND (Creative Commons Attribution-NonCommercial-NoDerivatives 4.0 International) license. The article can be used by giving appropriate credit and mentioning the license, but only for non-commercial purposes and only in the original version. For further information: https://creativecommons.org/licenses/by-nc-nd/4.0/deed.en

#### CASE PRESENTATION

A 70-year-old man was admitted to the hospital because of a left femoral neck fracture due to a fall without witnesses at home; the patient was found confused and agitated on the ground by his wife.

He had a history of arterial hypertension, visual impairment, suspected dementia at onset. He reported a positive family history of Alzheimer desease with his father and paternal grandmother, with a relatively early onset in their 70s.

His current medications included: clopidogrel 75 mg/die, ramipril 5 mg/die, donepezil 5 mg/die, lorazepam 2.5 mg/die.

Before hospital admission, the patient lived at home with his wife and two daughter. He was partially dependent in Instrumental Activities of Daily Living (IADL 3/5), but independent in Basic Activities of Daily Living (BADL 5/6). He wore glasses. He did not drink alcohol.

At medical and neuropsychological examination evaluation on hospital admission, the patient was alert and poorly oriented in space, time, and person; moreover, at 4AT administration to assess delirium, he was not able to list the days of the week and months backwards (4AT = 4). The physical examination revealed signs of systemic dehydration and the patient appeared suffering. The calf circumference was 28 centimeters. Because of the lack of cooperation from the patient, it was not possible to administer the Hand Grip Test (HGT). During the pre-operative period, the patient

was treated with oxycodone/acetaminophen 5/325 mg b.i.d. with a good pain control. Among pre-operative exams, laboratory tests revealed elevated serum levels of C-Reactive Protein and leucocytes. Serum levels of total protein were low (5.5 g/dl) with hypoalbuminemia (2.5 g/dl). Urine culture was obtained. Brain Computed Tomography (CT) without contrast showed atrophic and vascular encephalopathy without any acute lesions.

After 24 hours from hospital admission, a hip endoprosthesis surgery was performed without any intra-operative complication. During the stay in Orthogeriatric Department, he alternated episodes of psychomotor agitation (verbal aggression, hostility during the medical examination and self-removal of the intravenous lines and the urinary catheter) with phases of apathy, drowsiness up to coma-like conditions. Non-pharmacologic interventions (such as reorientation, analgesia and family support) and antipsychotic (quetiapine) were administered to treat hyperactive delirium with partial clinical response.

During hospitalization he developed a sepsis caused by nosocomial pneumonia and inferior urinary tract infection (blood cultures were positive for *E. Coli ESBL positive*). A targeted antimicrobial therapy (piperacillin and tazobactam) was started with intravenous hydration, parenteral nutrition and necessity of Intensive Care Unit (ICU) admission for mechanical ventilation and administration of vasopressors. During the ICU stay, quetiapine was discontinued and intravenous haloperidol was started given the persistence of visual hallucination. After 5 day, the patient was extubated and the vasopressors discontinued, and consequently he was discharged from ICU to an internal medicine ward with the following medications: ramipril 5 mg/die, furosemide

25 mg b.i.d, atorvastatin 40 mg/die, haloperidol 2 mg t.i.d., enoxaparin 4000 Ul/die, oxycodone/naloxone 5/2.5 mg b.i.d. During the whole post-operative period, delirium persisted with a prolonged hospital stay and a delayed physiotherapy rehabilitation.

Gradually, patient's cognition, laboratory-test findings, and functional status improved and, after 30 days from hospital admission, he was discharged at home, with the following diagnosis: "Hip fracture treated with left endoprosthesis, and mixed delirium during sepsis caused by nosocomial pneumonia and inferior urinary tract infection".

#### DISCUSSION

The presented case deals with a patient with a mixed delirium (initially hyperactive, then hypoactive) in an older man hospitalized for hip fracture, affected by suspected dementia at onset and likely pre-existing sarcopenia. The chronology of clinical events suggests that several predisposing factors (such as sensory impairment, atrophic and vascular encephalopathy and sarcopenia) induced the patient's fall with the consequent hip fracture, one of the main precipitating factors for delirium (Fig. 1). Thus, the prolonged hospitalization with major surgery, use of restraints and antipsychotics, and poor mobility perpetuated the confusional state with hyperactive and hypoactive phases. Therefore, we hypothesized that the described delirium's form was prevalent, because already present on hospital admission: this form is notoriously associated with several adverse outcomes in older people (i.e. disability, institutionalization, and death) 1.

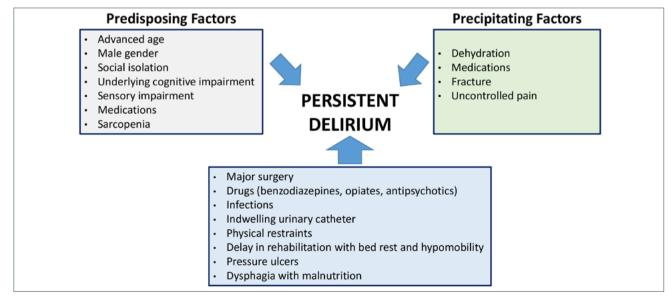

Figure 1. Predisposing and precipitating factors for delirium in the described clinical case.

A. Sala et al. Delirium in hip fractured patients

**Table I.** Studies investigating the risk factors for delirium in patients with hip fracture.

Author/Year	Cohort (Country)	Study design (duration)	Population characteristics	Age (years)	Sex (F)	Prevalence of delirium	Risk factors of delirium	Conclusions
Inouye et al. (1996) <sup>8</sup>	United States	Prospective	Development cohort: 196 patients ≥ 70 y	NA	NA	18.0%	Use of physical restraints and bladder catheter, malnutrition, polypharmacy	Precipitating and baseline vulnerability factors are highly interrelated and contribute to the development of delirium in independent ways
			Validation cohort: 312 patients ≥ 70 y					
Bellelli et al. (2018) 12	Italy	Cross-sectional	588 patients ≥ 70 y admitted to acute geriatric wards	Mean 80.9 (SD 6.8)	53.2%	Patients with sarcopenia: 7.0%	Sarcopenia	On admission, delirium is more frequent in patients with sarcopenia. Delirium is independently associated with the risk of being sarcopenic during the hospital stay
						Patients without sarcopenia: 2.3%		
Zucchelli et al. (2020) 14		Point prevalence	admitted to hospital, nursing homes and hospices	Mean 83.1 (SD 7.6)	63.1%	24.1%	Sarcopenia	Sarcopenia is independently associated with delirium  High CSF levels of CRP and slL-6R may be associated with delirium in relation to the presence of prior cognitive impairment
Neerland et al. (2016) <sup>18</sup>	Norway	Prospective	151 patients with hip fracture	NA	NA NA	Patients with prior cognitive impairment: 77.0%	High CFS levels of CRP, IL-6 and	
	United Kingdom					Patients without prior cognitive impairment: 29.0%	sIL-6R	
Brauer et al. (2000) <sup>4</sup>	United States	Prospective	572 patients > 50 y with hip fracture	Median 85 (IQR 69-101)	81.0%	9.5%	Sensory impairment, environmental changes, infection, fluid-electrolyte disturbances, metabolic/ endocrine/ cardiopulmonary disease	The presence of comorbidities is strongly associated with delirium
O'Keeffe et al. (1997) <sup>19</sup>	NA	Prospective	225 patients admitted to acute medical wards	NA	NA	On admission: 18.0%	Chronic cognitive impairment, severe acute illness, multiple comorbidities, functional disability	Delirium is an independent predictor of adverse outcomes in older hospitalized patients
						On discharge: 24.0%		
Melissa et al. (2000) <sup>20</sup>	United States	Prospective	804 patients ≥ 65 y with hip fracture	Mean 83 (SD 7.1)	78.0%	13.5%	Advanced age, functional impairments history of congestive heart failure, stroke, or TIA, cancer, high values of white blood cells	Delirium is a predictor of poor outcomes (surgical delay, prolonged immobility, limitation of rehabilitation) in older patients

Delirium is a common geriatric syndrome, characterized by an acute and fluctuating disturbance in attention, awareness and cognition triggered by one or more underlying medical conditions <sup>2</sup>. Indeed, delirium is considered a multifactorial disorder, sustained by the concurrent presence of multiple predisposing and precipitating factors (Fig. 1) <sup>1,3</sup>. According to the geriatric literature <sup>4</sup>, delirium is an independent predictor for several adverse

outcomes, such as, in our case, a prolonged hospital stay, a delayed physiotherapy rehabilitation with poor functional recovery, and institutionalization <sup>5,7</sup>. Inouye et al. (2014) <sup>1</sup> showed that patients with hip fracture who develop delirium during hospitalization had an impaired physical function at least for 30 days after discharge from surgical department. Moreover, in older patients with pre-existing dementia, delirium is considered a marker of

brain vulnerability, because it is also associated with an increased risk of a progressive and permanent cognitive decline <sup>4,6</sup>. According to the current literature <sup>1</sup>, the prevalence of delirium among patients with hip fracture is extremely high, ranging from 28 to 50%. Moreover, Brauer et al. (2000) <sup>4</sup> reported that the frequency of delirium on admission (9.5%) was lower than that described during the hospital stay (53.0%), especially after surgery.

As mentioned above, the multifactorial etiology of delirium has been well-validated as a complex interrelationship between the pre-existing patient's vulnerability (predisposing factors) and the exposure to external stimuli (precipitating factors) <sup>8</sup>. Thus, in the current clinical case the patient appears extremely vulnerable, reporting several predisposing factors (Fig. 1), and it is reasonable to hypothesize that also a weaker insult than a hip fracture could cause the

12 A. Sala et al.

development of delirium. In literature, there are several research focused on the risk factors for delirium in patients with hip fracture 4,8,10-14; the most important studies are summarized in Table I. As showed by Inouye et al. (1996) 8, patients with dementia reported a higher risk for delirium with long-term cognitive and functional decline; in particular, the prevalence of delirium reached 89% in community-dwelling older population with dementia 8. We hypothesized that our patient, being affected by an atrophic and vascular encephalopathy with mild neuropsychological deficits, was likely affected by cognitive impairment at onset. Moreover, the role of polypharmacy as predisposing risk factor for delirium is widely described in literature 9. Many medications have been associated with delirium, especially some specific pharmacological classes like those acting on one or more central neurotransmitters. being the pathogenetic mechanism of delirium explained by the alteration in neurotransmitter's activities. Among these, influencing GABAergic system, sedative-hypnotics (such as benzodiazepines administrated to our patient during the hospital stay) were described as independently associated with a higher risk of delirium 9. In addition, older people are extremely exposed to sedative-hypnotics' action, due to the longer duration (caused by pharmacokinetics and pharmacodynamics' age-related variation) and the stronger effect (caused by the increased blood-brain barrier permeability and brain sensitivity for the presence of many comorbidities, such as stroke or cognitive impairment) of this pharmacological class in advanced age 10. Pharmacokinetic parameters that change with age include an extension of the half-life, due to reduced metabolic capacity or decreased renal elimination, and an alteration in volume of distribution, which expands for lipid soluble medications such as benzodiazepines 9. Moreover, a probable predisposing factor for delirium in our patient, and well-described in several studies 4,8, is the presence of visual impairment, a known intrinsic risk factor also for falling and fracture. Finally, of note, based on the clinical examination on admission, the assessment of patient's muscle mass revealed a probable pre-existing sarcopenia; this diagnosis was not confirmed, because the evaluation of muscle strength and physical performance was not possible to execute, due to the severe patient's agitation. Despite the association between delirium and sarcopenia was investigated only by few studies 12-14, it is reasonable to hypothesize the presence of a direct and strict relationship between these two clinical conditions, also due to several shared pathogenetic mechanisms. In a observational study on 127 older individuals with hip fracture, the sarcopenic patients had an almost three-fold risk of delirium compared to non-sarcopenic patients <sup>13</sup>. Indeed, sarcopenia is widely considered a marker of frailty, and frailty is a known risk factor for delirium 15,16. Moreover, the reduction in muscle mass in sarcopenic patients might modify the distribution volumes of hydrophilic drugs, with a higher risk of adverse drug reactions, including druginduced delirium. Of note, elevated blood concentrations of inflammatory cytokines were found in sarcopenic patients, as well as in patients with delirium, suggesting the presence of an inappropriate inflammatory response in both syndromes <sup>17,18</sup>. In particular, some studies reported higher level of C-Reactive Protein (CRP) in patients with sarcopenia without any differences for IL-6 and TNF-a concentration compared to non-sarcopenic patients <sup>17</sup>. Contrary, in other researches the serum levels of TNF- $\alpha$ were found higher in sarcopenia individuals  $^{17}.\ TNF-\alpha$  is a pro-inflammatory cytokine involved in muscle degradation process and responsible for the production of other cytokines with the consequent systemic inflammatory response. Evidences suggest that this chronic inflammatory stimulus, present in sarcopenic patients, might damage the blood-brain barrier, allowing to pro-inflammatory cytokines to reach the brain and cause neuronal dysfunction, and eventually delirium.

In our clinical case, the main precipitating factor was the hip fracture that was in turn associated with other noxious stimuli that could sustain delirium, such as major surgery, uncontrolled pain, sepsis, hospitalization, and functional loss (Fig. 1). In agreement to our case, previous studies 19,20 showed that the presence of delirium at hospital admission might lead to a surgical delay, a prolonged immobility, higher risk of hospital complications (such as infections) and a delayed and/or limited physiotherapic treatment, contributing to further loss in Basic Activities Daily Living (BADL), Eventually, according to literature 8, in our patient we recognized other risk factors that sustain a state of prolonged delirium, including advanced age, dehydration and nutritional status, and use of physical restraints and several medical devices (such as bladder catheter, PICC line, mechanical ventilation).

As previously pointed out, our patient was likely sarcopenic at hospital admission. According to the European Working Group on Sarcopenia in Older People criteria (EWGSOP2) <sup>21</sup>, sarcopenia is classified in three types: probable sarcopenia (low muscle strength), definite sarcopenia (in addition, low muscle mass) and severe sarcopenia (in addition, low physical performance). Based on the current literature 15,16, in community-dwelling older adults the prevalence of sarcopenia ranges between 3 to 75% in hip fractured patients, depending on both the diagnostic criteria and instruments used to asses muscle mass, muscle strength and physical performance <sup>21,22</sup>. The complex pathogenetic mechanisms of sarcopenia are summarized in Fig. 2. Beyond the aging process, also malnutrition, anemia and polypharmacy are important contributors to loss of muscle mass and strength, and physical performance.

Of note, sarcopenia is also a known risk factor for falls

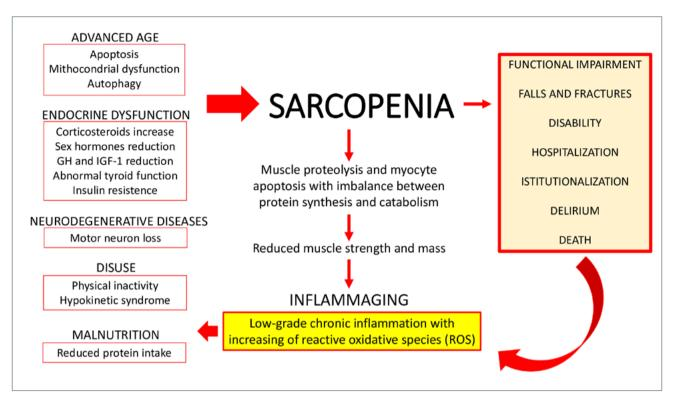

Figure 2. Pathogenetic mechanisms of sarcopenia.

and fractures, inasmuch loss of muscle mass and strength negatively affects balance and decreases the mechanical loading of the skeleton <sup>23,24</sup>. Moreover, beyond the presence of both sarcopenia and delirium, our clinical case presented other important risk factors for falling, such as visual impairment and polypharmacy <sup>25</sup>. Previous studies <sup>25</sup> reported that taking ≥ 4 medications per day was significantly associated with a higher risk of falls. This association is probably explained by the presence in patients with polypharmacy of an increased risk of adverse drug events and drug-drug interactions, with subsequent electrolyte alterations and balance impairment. Among medications, benzodiazepines is one of most strongly pharmacological class associated with a higher incidence of hip fractures 25, indeed considered potentially inappropriate in advanced age <sup>26,27</sup>. Moreover, among the intrinsic risk factors for falls, also the presence of low vision, as in our case, is widely reported in literature 28.

## **CONCLUSIONS**

In conclusion, we reported a case of prevalent and persistent delirium in a hip fractured older patient with cognitive impairment at onset and sarcopenia. The present clinical case suggests a direct association between sarcopenia and delirium, an issue poorly explored by the current literature. Sarcopenia should be systematically assessed in hospitalized older patients with hip fracture, together with the other predisposing risk factors for delirium, to timely identify people at higher risk for both delirium and disability.

#### Acknowledgements

Open access funding provided by Università degli Studi di Ferrara within the CRUI-CARE Agreement.

## Conflict of interest statement

The Authors declare no conflict of interest.

#### Funding

This research did not receive any specific grant from funding agencies in the public, commercial, or not-for-profit sectors.

# **Author contributions**

AS, AV, FR, AZ, SV: conceptualization; AS, AV, FR: writing-original draft preparation; AZ, SV: writing-review and editing.

### **Ethical consideration**

Not applicable.

14 A. Sala et al.

#### References

- Inouye SK, Westendorp RG, Saczynski JS. Delirium in elderly people. Lancet 2014;383:911-922. https://doi. org/10.1016/S0140-6736(13)60688-1
- <sup>2</sup> American Psychiatric Association, DSM-5 Task Force. Diagnostic and statistical manual of mental disorders: DSM-5<sup>TM</sup> (5<sup>th</sup> ed.) American Psychiatric Publishing, Inc. 2013.
- Marcantonio ER. Delirium in hospitalized older adults. N Engl J Med 2017;377:1456-1466. https://doi.org/10.1056/ NEJMcp1605501
- Brauer C, Morrison RS, Silberzweig SB, et al. The cause of delirium in patients with hip fracture. Arch Intern Med 2000;160:1856-1860. doi:10.1001/archinte.160.12.1856.
- Francis J. Delirium in older patients. J Am Geriatr Soc 1992;40:829-838. https://doi.org/10.1111/j.1532-5415.1992. tb01859.x
- Francis J, Young GB. Diagnosis of delirium and confusional states. Waltham, MA: UpToDate 2012.
- Dolan MM, Hawkes WG, Zimmerman SI, et al. Delirium on hospital admission in aged hip fracture patients: prediction of mortality and 2-year functional outcomes. J Gerontol A Biol Sci Med Sci 2000;55:M527-M534. https://doi. org/10.1093/gerona/55.9.m527
- Inouye SK, Charpentier PA. Precipitating factors for delirium in hospitalized elderly persons. Predictive model and interrelationship with baseline vulnerability. JAMA 1996;275:852-857. https://doi.org/10.1001/jama.1996.03530350034031
- <sup>9</sup> Alagiakrishnan K, Wiens CA. An approach to drug induced delirium in the elderly. Postgrad Med J 2004;80:388-393. https://doi.org/10.1136/pgmj.2003.017236
- Divani AA, Vazquez G, Barrett AM, et al. Factors associated with injury attributable to falling among elderly population with history of stroke. Stroke 2009;40:3286-3292. https://doi.org/10.1161/STROKEAHA.109.559195
- Mattig T. Falls in the elderly: a major public health challenge with some encouraging developments. A mini review. Journal of Gerontology and Geriatrics 2020;68:180-183. https://doi.org/10.36150/2499-6564-428
- Bellelli G, Zambon A, Volpato S, et al. The association between delirium and sarcopenia in older adult patients admitted to acute geriatrics units: results from the GLISTEN multicenter observational study. Clin Nutr 2018;37:1498-1504. https://doi.org/10.1016/j.clnu.2017.08.027
- Sala A, Scaroni P, Bagalà V, et al. Associazione tra sarcopenia e delirium in pazienti anziani ospedalizzati per frattura di femore prossimale. 66° Congresso Nazionale SIGG (Roma, 1-4 dicembre 2021).
- <sup>14</sup> Zucchelli A, Manzoni F, Morandi A, et al. The association between low skeletal muscle mass and delirium: results from the nationwide multi-centre Italian Delirium Day 2017. Aging Clin Exp Res 2022;34:349-357. https://doi. org/10.1007/s40520-021-01950-8

- Volpato S, Bianchi L, Cherubini A, et al. Prevalence and clinical correlates of sarcopenia in community-dwelling older people: application of the EWGSOP definition and diagnostic algorithm. JGMS 2014;69:438-446. https://doi. org/10.1093/gerona/glt149
- Rustani K, Kundisova L, Capecchi PL, et al. Prevalence of sarcopenia and its impact on mortality and readmission rates amongst geriatric patients. Journal of Gerontology and Geriatrics 2019;67:200-206.
- Nawawi A, Justine M, Razali RM, et al. Quality of life, hospitalisation and sarcopenia among the elderly: a systematic review. Journal of Gerontology and Geriatrics 2020;69:45-52. https://doi.org/10.36150/2499-6564-340
- Sánchez-Castellano C, Martín-Aragón S, Bermejo-Bescós P, et al. Biomarkers of sarcopenia in very old patients with hip fracture. Journal of Cachexia, Sarcopenia and Muscle 2020;11:478-486. https://doi.org/10.1002/jcsm.12508
- Neerland BE, Hall RJ, Seljeflot I, et al. Associations between delirium and preoperative cerebrospinal fluid Creactive protein, interleukin-6, and interleukin-6 receptor in individuals with acute hip fracture. J Am Geriatr Soc 2016;64:1456-1463. https://doi.org/10.1111/jgs.14238
- O'Keeffe S, Lavan J. The prognostic significance of delirium in older hospital patients. J Am Geriatr Soc 1997;45:174-178. https://doi.org/10.1111/j.1532-5415.1997.tb04503.x
- Dolan MM, Hawkes WG, Zimmerman SI. Delirium on hospital admission in aged hip fracture patients: prediction of mortality and 2-year functional outcomes. The Journals of Gerontology: Series A 2000;55:M527-M534. https://doi.org/10.1093/gerona/55.9.m527
- <sup>22</sup> Cruz-Jentoft AJ, Bahat G, Bauer J, et al. Sarcopenia: revised European consensus on definition and diagnosis. Age Ageing 2019;48:16-31. https://doi.org/10.1093/ageing/afy169
- Studenski SA, Peters KW, Alley DE, et al. The FNIH sarcopenia project: rationale, study description, conference recommendations, and final estimates J Gerontol Ser A Biol Sci Med Sci 2014;69:547-558. https://doi.org/10.1093/ gerona/glu010
- Yeung SSY, Reijnierse EM, Pham VK, et al. Sarcopenia and its association with falls and fractures in older adults: a systematic review and meta-analysis. J Cachexia Sarcopenia Muscle 2019;10:485-500. https://doi.org/10.1002/jcsm.12411
- Steihaug OM, Gjesdal CG, Bogen B. et al. Sarcopenia in patients with hip fracture: a multicenter cross-sectional study PLoS One 2017;12:e0184780. https://doi. org/10.1371/journal.pone.0184780
- <sup>26</sup> Lai SW, Liao KF, Liao CC et al. Polypharmacy correlates with increased risk for hip fracture in the elderly: a population-based study. Medicine 2010;89:295-299. https://doi. org/10.1097/MD.0b013e3181f15efc
- Giannotti C, Nencioni A, Odetti R, et al. Medication management ability in older patients: time for a reappraisal. Journal of Gerontology and Geriatrics 2019;67:8-12.
- Lord RS, Smith ST, Menant JC. Vision and falls in older people: risk factors and intervention strategies. Clin Geriatr Med 2010;26:569-581. https://doi.org/10.1016/j.cger.2010.06.002