Case Report



Hepatoprotector in cases of Dengue Hemorrhagic Fever as a prevention of hepatic damage: A case report



Emilia Gan ¹, Yenny Sumarlim ¹, Desantika Wuryana ²,
 M. Hari Pristantiningtyas ³, Herya Putra Dharma ⁴, Muhammad Muchlis ⁵,
 Jainuri Erik Pratama ⁶, Adji Prayitno Setiadi ¹, Marisca Evalina
 Gondokesumo ^{1*}

- ¹ Faculty of Pharmacy, University of Surabaya, Surabaya, 60293 Indonesia
- ² Kidney Disease Ward, Mardi Waluyo Regional Public Hospital, Blitar, 66137 Indonesia
- ³ Pharmacy, Mardi Waluyo Regional Public Hospital, Blitar, 66137 Indonesia
- ⁴ Department of Medical Services and Support, Mardi Waluyo Regional Public Hospital, Blitar, 66137 Indonesia
- ⁵ Mardi Waluyo Regional Public Hospital, Blitar, 66137 Indonesia
- ⁶ Pharmacy Department, Dr. Kariadi Central General Hospital, Semarang, 50244 Indonesia

Abstract: Dengue Hemorrhagic Fever (DHF) is classified as an arbovirus disease which is a public health problem in the world. The causative agent of DHF is the dengue virus, namely the RNA virus of the genus *Flavivirus* and the family *Flaviviridae*. Hepatic impairment is often observed in DHF cases with asymptomatic or asymptomatic elevations in serum transaminases up to severe manifestations in the form of acute liver failure. It was reported that DHF patients had mild hepatic impairment with clinical manifestations of mild hepatomegaly, hypoalbumin, normal SGOT/SGPT values, and clinical conditions of nausea – vomiting. To prevent worsening liver damage, combination therapy with Ursodeoxycholic Acid (UDCA) and curcumin was given as a hepatoprotector. The use of curcumin can reduce serum levels of transaminase, Malondialdehyde (MDA) or markers of oxidative stress and increase hepatic glutathione concentrations which work in free radical detoxication, while the role of UDCA is as a hepatoprotector by reducing the level of oxidative stress in liver cells.

Keywords: DHF, Liver damage, Hepatoprotector, Curcumin, UDCA

INTRODUCTION

Dengue Hemorrhagic Fever (DHF) falls within the spectrum of arboviral diseases and stands as a significant global public health challenge. Annually, a staggering 390 million cases of dengue virus infections are documented worldwide, with approximately 96 million cases displaying pronounced symptoms¹. The highest DHF incidence is observed among urban populations in tropical and subtropical regions, particularly within Southeast Asia². Indonesia, an extensive endemic region for dengue, reported 73,518 DHF cases and 705 fatalities in 2021. The national tabulated Incidence Rate for DHF cases is 27 individuals per 100,000 population³.

The etiological agent of DHF is the dengue virus, an RNA virus belonging to the *Flavivirus* genus within the *Flaviviridae* family¹. Classified as an arbovirus

Corresponding author.

E-mail address: marisca@staff.ubaya.ac.id (Marisca Evalina Gondokesumo)

DOI: [10.29238/teknolabjournal.v12i1.424](https://doi.org/10.29238/teknolabjournal.v12i1.424)

Received 13 April 2023; Received in revised form 28 June 2023; Accepted 3 July 2023

© 2023 The Authors. Published by [Poltekkes Kemenkes Yogyakarta](#), Indonesia.

This is an open-access article under the [CC BY-SA license](#).

(arthropod-borne virus), the dengue virus comprises four serotypes: dengue virus 1, 2, 3, and 4 (DENV-1, DENV-2, DENV-3, and DENV-4)⁴. All these serotypes have the potential to induce severe and fatal dengue infections, though DENV-2 and DENV-3 are more frequently associated with severe cases^{5,6,7}. The primary transmission of the dengue virus is facilitated by *Aedes* mosquitoes, particularly *Aedes aegypti* and *Aedes albopictus*^{8,9}. Additionally, non-vector transmission routes have been documented, including through blood transfusions, organ transplants, intrapartum, and breastfeeding¹⁰. The incubation period for dengue virus infection ranges from 4 to 10 days.

Clinical manifestations of dengue infection encompass asymptomatic cases, as well as mild flu-like syndromes termed dengue fever (DF)¹¹. Severe and life-threatening forms include DHF and dengue shock syndrome¹². Acute dengue infections manifest as fever lasting 2-7 days, accompanied by bleeding, thrombocytopenia, heightened hematocrit, ascites, pleural effusion, and hypoalbuminemia due to plasma leakage arising from hemoconcentration¹³. Although early fever phase symptoms resemble those of DF, DHF cases exhibit increased vascular permeability or plasma leakage, potentially leading to reduced intravascular volume and shock¹⁴.

The high virulence of the dengue virus can result in multi-organ complications, including the liver¹⁵. Hepatic impairments are frequently observed in DHF cases, varying from asymptomatic to symptomatic elevation of serum transaminases, and even acute hepatic failure¹⁶. Liver dysfunction manifestations often range from mild to severe elevations in serum transaminases, presenting symptoms such as abdominal pain, nausea, vomiting, anorexia, and hepatomegaly^{17,18}. Currently, no established therapeutic management exists for addressing hepatic dysfunction in DHF cases.

We present a case report of an adult patient exhibiting elevated serum transaminases and hepatosplenomegaly during inpatient care. This case report aims to explore the application of hepatoprotective agents for hepatic impairment in DHF patients.

CASE REPORT

A 62-year-old female patient was admitted to the hospital with complaints of fever fluctuating for approximately one week, occasionally accompanied by nausea. The patient reported no history of allergies. Upon examination at the Emergency Department, the patient's psychological status was cooperative, extremities were warm to touch, and no pallor was observed. Vital signs indicated a temperature of 38.4°C, blood pressure of 113/65 mmHg, heart rate of 126 beats per minute, respiratory rate of 20 breaths per minute, oxygen saturation of 96%, and random blood glucose level of 119 mg/dL, with capillary refill time < 2 seconds. The patient complained of abdominal pain with a pain intensity scale of 3 and described the pain as stabbing.

Laboratory results revealed a decreased hemoglobin level of 10.4 g/dL, normal leukocyte count of 5,770/mm³, decreased platelet count of 58,000/mm³, decreased red blood cell count of 3.42 x 10¹²/L, normal hematocrit level of 31.2%, normal SGOT/SGPT levels at 29 and 25 U/L, and a triglyceride level of 183 mg/dL. Positive Dengue immunoglobulin G (IgG) results indicated secondary infection. A chest X-ray impression suggested non-specific bronchitis, with no infiltrates in either lung. The radiologist suggested irritation due to acute respiratory infection. A diagnosis of pancytopenia, characterized by decreased levels of three types of blood cells resulting in anemia, leukopenia, and thrombocytopenia, was made¹⁹. The patient was hospitalized for seven days.

The patient received treatment that included Intravenous Fluid Drain (IVFD) Bfluid 20 drops per minute at the Emergency Department, Futrolit 20 drops per minute, one ampoule of Lansoprazole intravenously daily, one intravenous dose of Ondansetron 8 mg, three tablespoons of Sucralfate syrup daily, two capsules of

cough medication containing Paracetamol 500 mg, Acetylcysteine 200 mg, Mebhydrolin 50 mg, and Codeine 10 mg twice daily, and one 300 mg Gemfibrozil capsule at night.

On the second day, the patient still complained of fluctuating fever and nausea. The patient's general condition was weak, extremities warm, blood pressure 100/60 mmHg, hemoglobin decreased to 9.3 g/dL, platelet count decreased to 43,000/mm³, red blood cell count was normal at $3.17 \times 10^{12}/L$, and hematocrit was decreased to 28.8%. The patient received a transfusion of four Thrombocyte Concentrate (TC) units (1 unit = 500 mL, 4 units = 2 L). Cough medication was not administered again due to patient refusal.

On the third day, the patient continued to experience fluctuating fever, but the nausea had decreased. The patient remained weak, extremities warm, blood pressure 111/68 mmHg, hemoglobin 8.9 g/dL, leukocyte count 3,100/mm³, platelet count 47,000/mm³, red blood cell count $3.01 \times 10^{12}/L$, and albumin had decreased to 2.7 g/dL. The patient received a transfusion of four TC units and two Packed Red Cells (PRC) units.

On the fourth day, the patient was afebrile but complained of nausea and difficulty in defecation. Blood pressure was 146/80 mmHg, hemoglobin had increased to 12.2 g/dL, platelet count was still low at 44,000/mm³, and hematocrit was normal at 37.5%. The patient was diagnosed with hypertension, thrombocytopenia, non-specific bronchitis, dengue fever, and dyslipidemia. The patient received additional treatment including one daily fleet enema, three tablespoons of Lactulax thrice daily, three Inbumin tablets daily, a transfusion of four TC units, and continued other therapies.

On the fifth day, the patient complained of fatigue and ongoing fluctuating fever. Blood pressure was 140/86 mmHg, hemoglobin was 11 g/dL, and platelet count was 38,000/mm³. Abdominal ultrasound indicated mild hepatomegaly of unknown cause. No abnormalities were found in the pancreas, gallbladder, both kidneys, internal genitalia, or bladder on the abdominal ultrasound. No signs of ascites or pleural effusion were observed. The patient received a transfusion of four TC units and the doctor added Methylprednisolone 125 mg intravenously thrice daily and Trolit sachets thrice daily.

On the sixth day, the patient complained of ongoing fever, fatigue, and bloating. Blood pressure was 156/75 mmHg, hemoglobin was 11.7 g/dL, and platelet count was 47,000/mm³. The patient was diagnosed with pancytopenia, hypertension, dengue fever, non-specific bronchitis, hepatosplenomegaly, and dyslipidemia. The patient received a transfusion of four TC units and additional treatment including two Disflatyl tablets to be chewed twice daily, three Ursodeoxycholic Acid (UDCA) 500 mg tablets thrice daily, and three Curcuma tablets thrice daily.

On the seventh day, the patient reported weakness with blood pressure of 147/80 mmHg and platelet count of 30,000/mm³. The patient received a transfusion of four TC units and continued with other therapies. The patient requested discharge. Medications provided upon discharge included two daily Disflatyl tablets to be chewed, three UDCA 500 mg tablets thrice daily, three Curcuma tablets thrice daily, two daily Dexamethasone 0.5 mg tablets, one nightly Gemfibrozil 300 mg capsule, three tablespoons of cough medication thrice daily, and two daily Cefixime 100 mg tablets (for five days).

DISCUSSION

Dengue fever is classified as an acute infection caused by the dengue virus transmitted through *Aedes aegypti* mosquitoes. Indonesia, a tropical and subtropical country, is an endemic location for dengue infections. The classification of dengue infections and the severity levels of Dengue Hemorrhagic Fever (DHF) according to WHO are divided into Dengue Fever (DF) and DHF Grades I, II, III,

and IV. In this case, the patient was classified as having DHF Grade I, diagnosed based on fever complaints, bleeding manifestations (positive tourniquet test), evidence of plasma leakage indicated by hypoalbuminemia, and positive dengue IgG test results. Treatment for the patient was based on the Clinical Management Guidelines for Dengue by WHO (2012) and the National Guidelines for Medical Services in Adult Dengue Infections (2020), involving fluid therapy and symptomatic treatment. Additionally, a mild increase in serum transaminase levels was observed²⁰.

Dengue virus infection can lead to liver cell damage, characterized by an elevation in Serum Glutamic-Oxaloacetic Transaminase (SGOT) and Serum Glutamic Pyruvic Transaminase (SGPT) levels^{21,22}. The detailed pathophysiology of liver dysfunction in DHF cases remains not fully understood. Among various theories, three mechanisms associated with liver dysfunction are direct cellular apoptosis, ischemic and hypoxic hepatopathy due to decreased perfusion to the liver, and immune-mediated end-organ damage^{21,23}. Recent research indicates that disruptions in hepatic microcirculation and reduced portal blood flow significantly contribute to the pathogenesis of severe liver dysfunction²⁴. The administered hepatoprotective therapy involved a combination of curcumin and Ursodeoxycholic Acid (UDCA).

The use of curcumin as a hepatoprotective agent in cases of DHF with liver dysfunction has been explored previously. Firmansyah (2020) reported a case involving the administration of a combination of curcumin and silymarin three times a day in a patient with DHF and acute fulminant hepatitis. After three days of treatment, SGOT improved by 12.7% and SGPT by 19.1%²⁵. Moreover, curcumin has been reported to have a protective effect by preventing DNA fragmentation and preserving mitochondrial functionality²⁶. Curcumin, an active component of curcumin tablets, exhibits anti-inflammatory activity used in hepatitis cases. The use of curcumin can decrease serum transaminase levels, Malondialdehyde (MDA) levels (an oxidative stress marker in the liver), and increase hepatic glutathione concentration, which contributes to free radical detoxification^{27,28}.

Currently, no research exists on the effectiveness of UDCA in patients with DHF-related liver dysfunction. UDCA is recommended for treating patients with primary biliary cholangitis (PBC)²⁹. Furthermore, UDCA can activate anti-apoptotic pathways, providing protection to cellular structures like plasma membranes and mitochondria, thus preventing hepatocyte damage. UDCA also inhibits reactive oxygen species (ROS) formation in Kupffer cells, reducing oxidative stress levels in liver cells^{30,31}. Administration of UDCA for four weeks in patients with liver dysfunction resulted in a 40% decrease in ALT enzyme levels, 34% decrease in AST levels, and 23% decrease in GGT levels³².

CONCLUSION

The combination of UDCA and curcuma can be used as a prophylaxis for liver damage in DHF patients, but further monitoring is needed to assess the effectiveness of the therapy.

AUTHORS' CONTRIBUTIONS

Emilia Gan and Yenry Sumarlim took research data and wrote this journal. Desantika Wuryana, M. Hari Pristantiningtyas, Herya Putra Dharma and Muhammad Muchlis chose cases in the hospital that could be used as case reports, as well as guiding the writing of this journal. Jainuri Erik Pratama, Adji Prayitno Setiadi and Marisca Evalina Gondokesumo reviewed and supervised the journal. All authors have read and approved the final journal.

ACKNOWLEDGEMENT

Thanks to Mardi Waluyo Regional Public Hospital, Blitar, East Java, Indonesia where the research data in this journal was collected.

FUNDING INFORMATION

This research received no specific grant from any funding agency in the public, commercial or not-for-profit sectors.

DATA AVAILABILITY STATEMENT

The utilized data to contribute in this journal are available from the author on reasonable request.

DISCLOSURE STATEMENT

The views and opinions expressed in this journal are those of the authors after reviewing various literatures and do not necessarily reflect the official policy or position of any affiliated agency of the authors.

REFERENCE

1. Murugesan A, Manoharan M. Dengue virus. In Emerging and reemerging viral pathogens 2020 Jan 1 (pp. 281-359). Academic Press.
2. Wanti W, Sila O, Irfan I, Sinaga E. Transovarial transmission and dengue virus serotypes in *Aedes aegypti* in Kupang. *KEMAS: Jurnal Kesehatan Masyarakat*. 2016 Jul 15;12(1).
3. Kemenkes RI. Profil Kesehatan Indonesia 2021. Published online 2021.
4. Rodriguez-Roche R, Gould EA. Understanding the dengue viruses and progress towards their control. *Biomed Res Int*. 2013;2013:1-20. doi:10.1155/2013/690835
5. Wardhani P, Aryati A, Yohan B, Trimarsanto H, Setianingsih TY, Puspitasari D, Arfijanto MV, Bramantono B, Suharto S, Sasmono RT. Clinical and virological characteristics of dengue in Surabaya, Indonesia. *PLoS One*. 2017 Jun 2;12(6):e0178443.
6. Yung CF, Lee KS, Thein TL, Tan LK, Gan VC, Wong JG, Lye DC, Ng LC, Leo YS. Dengue serotype-specific differences in clinical manifestation, laboratory parameters and risk of severe disease in adults, Singapore. *The American journal of tropical medicine and hygiene*. 2015 May 5;92(5):999.
7. Sirisena PD, Mahilkar S, Sharma C, Jain J, Sunil S. Concurrent dengue infections: Epidemiology & clinical implications. *The Indian Journal of Medical Research*. 2021 Nov;154(5):669.
8. Kularatne SA, Dalugama C. Dengue infection: Global importance, immunopathology and management. *Clinical Medicine*. 2022 Jan;22(1):9.
9. Bellone R, Lequime S, Jupille H, Göertz GP, Aubry F, Mousson L, Piorkowski G, Yen PS, Gabiane G, Vazeille M, Sakuntabhai A. Experimental adaptation of dengue virus 1 to *Aedes albopictus* mosquitoes by in vivo selection. *Scientific Reports*. 2020 Oct 27;10(1):18404.
10. Chen LH, Wilson ME. Update on non-vector transmission of dengue: relevant studies with Zika and other flaviviruses. *Tropical diseases, travel medicine and vaccines*. 2016 Dec;2(1):1-6.
11. Harapan H, Michie A, Mudatsir M, Sasmono RT, Imrie A. Epidemiology of dengue hemorrhagic fever in Indonesia: analysis of five decades data from the National Disease Surveillance. *BMC research notes*. 2019 Dec;12:1-6.
12. Karyanti MR, Uiterwaal CS, Kusriastuti R, Hadinegoro SR, Rovers MM, Heesterbeek H, Hoes AW, Bruijning-Verhagen P. The changing incidence of dengue haemorrhagic fever in Indonesia: a 45-year registry-based analysis. *BMC infectious diseases*. 2014 Dec;14(1):1-7.

13. Pratama MS, Vestikowati E, Endah K. Strategi puskesmas cigeureng dalam penanggulangan demam berdarah dengue (DBD) di Kelurahan Sukamanah Kecamatan Cipedes Kota Tasikmalaya. 2022.
14. Wardhani P, Aryati A, Yohan B, Trimarsanto H, Setianingsih TY, Puspitasari D, Arfijanto MV, Bramantono B, Suharto S, Sasmono RT. Clinical and virological characteristics of dengue in Surabaya, Indonesia. *PLoS One*. 2017 Jun 2;12(6):e0178443.
15. Leowattana W, Leowattana T. Dengue hemorrhagic fever and the liver. *World Journal of Hepatology*. 2021 Dec 12;13(12):1968.
16. Gunasekera AM, Eranthaka U, Priyankara D, Kalupahana R. A rare case of acute liver failure with intrahepatic cholestasis due to dengue hemorrhagic fever: CytoSorb® and plasma exchange aided in the recovery: case report. *BMC Infectious Diseases*. 2022 Dec;22(1):1-6.
17. Karoli R, Fatima J, Siddiqi Z, Kazmi KI, Sultania AR. Clinical profile of dengue infection at a teaching hospital in North India. *The Journal of Infection in Developing Countries*. 2012;6(07):551-4.
18. Saha AK, Maitra S, Hazra SC. Spectrum of hepatic dysfunction in 2012 dengue epidemic in Kolkata, West Bengal. *Indian Journal of Gastroenterology*. 2013 Nov;32:400-3.
19. Gnanaraj J, Parnes A, Francis CW, Go RS, Takemoto CM, Hashmi SK. Approach to pancytopenia: Diagnostic algorithm for clinical hematologists. *Blood reviews*. 2018 Sep 1;32(5):361-7.
20. World Health Organization. Handbook for clinical management of dengue. Handbook for clinical management of dengue. 2012.
21. Samanta J, Sharma V. Dengue and its effects on liver. *World Journal of Clinical Cases: WJCC*. 2015 Feb 2;3(2):125.
22. Swamy AM, Mahesh PY, Rajashekar ST. Liver function in dengue and its correlation with disease severity: a retrospective cross-sectional observational study in a tertiary care center in Coastal India. *Pan African Medical Journal*. 2021 Dec 23;40(1).
23. Fernando S, Wijewickrama A, Gomes L, Punchihewa CT, Madusanka SD, Dissanayake H, Jeewandara C, Peiris H, Ogg GS, Malavige GN. Patterns and causes of liver involvement in acute dengue infection. *BMC infectious diseases*. 2016 Dec;16(1):1-9.
24. Khongphatthanayothin A, Mahayosnond A, Poovorawan Y. Possible cause of liver failure in patient with dengue shock syndrome. *Emerging infectious diseases*. 2013 Jul;19(7):1161.
25. Firmansyah MA. Dengue Hemorrhagic Fever with Acute Fulminant Hepatitis: A Case Report. *The Indonesian Journal of Gastroenterology, Hepatology, and Digestive Endoscopy*. 2020 Jul 19;18(3):197-201.
26. Farzaei MH, Zobeiri M, Parvizi F, El-Senduny FF, Marmouzi I, Coy-Barrera E, Naseri R, Nabavi SM, Rahimi R, Abdollahi M. Curcumin in liver diseases: a systematic review of the cellular mechanisms of oxidative stress and clinical perspective. *Nutrients*. 2018 Jul 1;10(7):855.
27. Khan IT, Bule M, Ullah R, Nadeem M, Asif S, Niaz K. The antioxidant components of milk and their role in processing, ripening, and storage: Functional food. *Veterinary world*. 2019 Jan;12(1):12.
28. Somanawat K, Thong-Ngam D, Klaikeaw N. Curcumin attenuated paracetamol overdose induced hepatitis. *World journal of gastroenterology: WJG*. 2013 Mar 3;19(12):1962.
29. Robles-Díaz M, Nezic L, Vujic-Aleksic V, Björnsson ES. Role of ursodeoxycholic acid in treating and preventing idiosyncratic drug-induced liver injury. A systematic review. *Frontiers in Pharmacology*. 2021 Oct 27;12:744488.
30. Li Y, Shi X, Zhang J, Zhang X, Martin RC. Hepatic protection and anticancer activity of curcuma: A potential chemopreventive strategy against

- hepatocellular carcinoma. *International Journal of Oncology*. 2014 Feb 1;44(2):505-13.
31. Ward JB, Lajczak NK, Kelly OB, O'Dwyer AM, Giddam AK, Ní Gabhann J, Franco P, Tambuwala MM, Jefferies CA, Keely S, Roda A. Ursodeoxycholic acid and lithocholic acid exert anti-inflammatory actions in the colon. *American Journal of Physiology-Gastrointestinal and Liver Physiology*. 2017 Jun 1;312(6):G550-8.
 32. Kim DJ, Yoon S, Ji SC, Yang J, Kim YK, Lee S, Yu KS, Jang IJ, Chung JY, Cho JY. Ursodeoxycholic acid improves liver function via phenylalanine/tyrosine pathway and microbiome remodelling in patients with liver dysfunction. *Scientific reports*. 2018 Aug 8;8(1):11874.



JTL

www.teknolabjournal.com



Jurnal Teknologi Laboratorium

About this journal

Browse this journal



Editorial Team

Editor-in-Chief

Abdul Rohman (Pharmacist)

Department of Pharmaceutical Chemistry, Faculty of Pharmacy, Universitas Gadjah Mada, Yogyakarta, Indonesia)

Journal Manager

Budi Setiawan (Parasitologist)

(Department of Medical Laboratory Technology, Health Polytechnic of Yogyakarta, Indonesia)

Editorial Board

Dora Dayu Rahma Turista (Microbiologist)

(Department of Biology, University of Mulawarman, Indonesia)

Dipak Kumar Yadav (Physician)

(Kathmandu University, Nepal)

Christian Ebere Enyoh (Chemical)

(Imo State University, Owerri, Nigeria)

Gunes Bolatli (Physician)

(Department of Anatomy, Faculty of Medicine, Siirt University, Siirt, Turkey)

Anis Nurwidayati (Biologist)

(Vector-Borne Disease Research Unit Donggala, National Institute of Health Research and Development, Ministry of Health, Donggala, Central Sulawesi Province, Indonesia)

Sirisha Kanugala (Chemist)

(Department of Biotechnology Senior research fellow- CSIR-Indian Institute of Chemical Technology)

Anna Yuliana (Laboratory Technologist)

(STIKes Bakti Tunas Husada, Tasikmalaya, Indonesia)



About this journal



Browse this journal



Vol. 12 No. 1 (2023): 1



POLKESYO

Poltekkes Kemenkes Yogyakarta

DOI: <https://doi.org/10.29238/teknolabjournal.v12i1>

📅 Published : 2023-05-30

▶ Serology

Keluwih (*Artocarpus camansi*) extract effects in zebrafish models of Parkinson's disease ▶

Marisca Evalina Gondokesumo, Krisyanti Budipramana, Putu Dea Angelita Putri, Ni Putu Diah Nopitasari, Martanty Aditya, Liza Yudistira Yusan

🔗 DOI : <https://doi.org/10.29238/teknolabjournal.v12i1.406>

📄 Pages: 14-22

Views | Downloads

▶ Bacteriology

Effectiveness of mahkota dewa leaves extract as a biofilm inhibitor of propionibacterium acnes growth >

Rut Indah Susilo, Ali Napiah Nasution, Maya Sari Mutia

DOI : <https://doi.org/10.29238/teknolabjournal.v12i1.393>

Pages: 4-13

Published : 2023-06-01

303 Views | 176 Downloads

▶ Hematology

The potential of Aloe vera gel as an alternative inductor in platelet aggregation test >

.

Gela Setya Ayu Putri, Andri Sukeksi

DOI : <https://doi.org/10.29238/teknolabjournal.v12i1.392>

Published : 2023-06-21

538 Views

The effect of transportation on the stability of hematological examination >

Gilang Nugraha, Notrisia Rachmayanti, Moch. Sahri, Maulana Bagas Syaifulloh, Salsabillah Karunia Sugiarto

DOI : <https://doi.org/10.29238/teknolabjournal.v12i1.308>

Published : 2023-08-17

205 Views

Relationship of D-Dimer, Pt, Aptt, and Albumin with severity and mortality rate in Covid-19 positive patients >

Amellya Octifani, Budi Santosa, Junaedi Wibawa

Published : 2023-08-25

203	75
Views	Downloads

▶ Case-Study

Enucleation for retinoblastoma in a 22-month-old boy >

Indri Ari Ningtyas, Empi Irawan

DOI : <https://doi.org/10.29238/teknolabjournal.v12i1.409>

Pages: 23-32

Published : 2023-07-18

203	106
Views	Downloads

Hepatoprotector in cases of dengue hemorrhagic fever as a prevention of hepatic damage: a case report >

Emilia Gan, Yenry Sumarlim, Desantika Wuryana, M. Hari Pristantiningtyas, Herya Putra Dharma, Muhammad Muchlis, Jainuri Erik Pratama, Adji Prayitno Setiadi, Marisca Evalina Gondokesumo

DOI : <https://doi.org/10.29238/teknolabjournal.v12i1.424>

Pages: 46-52

Published : 2023-07-30

64	3
Views	Downloads

Hyperuricemia, use of antituberculosis drugs, and liver injury: case report >

Vina Yuwantari, Nur Oktafiyani, Nurmelinda Hadi Ningrum, M. Hari Pristantiningtyas, Herya Putra Dharma, Muhammad Muchlis, Jainuri Erik Pratama, Fauna Herawati, Adji Prayitno Setiadi, Marisca Evalina Gondokesumo

DOI : <https://doi.org/10.29238/teknolabjournal.v12i1.445>

Pages: 40-45

Published : 2023-08-15

58	7
Views	Downloads

Tweets from @JurnalTeknolog1



Nothing to see here - yet

When they Tweet, their Tweets
will show up here.

Keywords



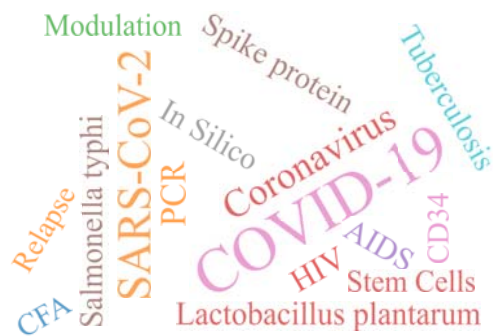

JURNAL TEKNOLOGI LABORATORIUM Published by Poltekkes Kemenkes Yogyakarta

is licensed under a Creative Commons Attribution-ShareAlike 4.0 International License.

Number of Visitors

00379098

[View My Stats](#)



JURNAL TEKNOLOGI LABORATORIUM

JURUSAN ANALIS KESEHATAN POLTEKKES KEMENKES YOGYAKARTA

P-ISSN : 23385634 < > E-ISSN : 25800191 Subject Area : Science, Education



0

Impact Factor



812

Google Citations



Sinta 2

Current Accreditation

[Google Scholar](#) [Garuda](#) [Website](#) [Editor URL](#)

History Accreditation

2017

2019

2020

2021

2022

2023

[Garuda](#)

[Google Scholar](#)

[Does gender affect immune response in HIV patients?](#)

POLTEKKES KEMENKES YOGYAKARTA [Jurnal Teknologi Laboratorium Vol 10 No 1 \(2021\): inpress 14-21](#)

2021 [DOI: 10.29238/teknolabjournal.v10i1.261](#) [Accred : Sinta 2](#)

[Absolute leukocytes count and NLR as a diagnostic and prognostic biomarkers for severity of COVID-19 infection](#)

POLTEKKES KEMENKES YOGYAKARTA [Jurnal Teknologi Laboratorium Vol 10 No 1 \(2021\): inpress 03-05](#)

2021 [DOI: 10.29238/teknolabjournal.v10i1.263](#) [Accred : Sinta 2](#)

[Turkey](#)

POLTEKKES KEMENKES YOGYAKARTA [Jurnal Teknologi Laboratorium Vol 10 No 1 \(2021\): inpress 22-30](#)

2021 [DOI: 10.29238/teknolabjournal.v10i1.266](#) [Accred : Sinta 2](#)

[A simple method for isolation of rest of trypsinized stem cells with magnetic beads](#)

POLTEKKES KEMENKES YOGYAKARTA [Jurnal Teknologi Laboratorium Vol 10 No 1 \(2021\): inpress 01-02](#)

2021 [DOI: 10.29238/teknolabjournal.v10i1.268](#) [Accred : Sinta 2](#)

[Conserved B-cell epitope identification of envelope glycoprotein \(GP120\) HIV-1 to develop multi-strain vaccine candidate through](#)

[bioinformatics approach](#)

POLTEKKES KEMENKES YOGYAKARTA [Jurnal Teknologi Laboratorium Vol 10 No 1 \(2021\): inpress 06-13](#)

📅 2021 [DOI: 10.29238/teknolabjournal.v10i1.274](#) [Accred : Sinta 2](#)

[Molecular identification of pathogenic bacteria causing foodborne disease in Caulerpa racemosa](#)

POLTEKKES KEMENKES YOGYAKARTA [Jurnal Teknologi Laboratorium Vol 10 No 1 \(2021\): inpress 31-39](#)

📅 2021 [DOI: 10.29238/teknolabjournal.v10i1.276](#) [Accred : Sinta 2](#)

[Air-Dried and Wet Fixation on Fine Needle Aspiration Biopsy \(FNAB\) Specimen](#)

POLTEKKES KEMENKES YOGYAKARTA [Jurnal Teknologi Laboratorium Vol 10 No 1 \(2021\): inpress](#)

📅 2021 [DOI: 10.29238/teknolabjournal.v10i1.279](#) [Accred : Sinta 2](#)

[Digital communication in health promotion in handling tuberculosis sputum](#)

POLTEKKES KEMENKES YOGYAKARTA [Jurnal Teknologi Laboratorium Vol 10 No 1 \(2021\): inpress](#)

📅 2021 [DOI: 10.29238/teknolabjournal.v10i1.285](#) [Accred : Sinta 2](#)

[Multi drugs resistance to Diabetes Mellitus patients with tuberculosis in Manado City](#)

POLTEKKES KEMENKES YOGYAKARTA [Jurnal Teknologi Laboratorium Vol 10 No 1 \(2021\): inpress 40-45](#)

📅 2021 [DOI: 10.29238/teknolabjournal.v10i1.286](#) [Accred : Sinta 2](#)

[Konfirmasi Index Eritrosit Dengan Sediaan Apus Darah Tepi \(Sadt\) Pada Penduduk Tambaklorok Semarang Yang Terpajan Pb](#)

POLTEKKES KEMENKES YOGYAKARTA [Jurnal Teknologi Laboratorium Vol 9 No 2 \(2020\): \(In Progress\)](#)

📅 2020 [DOI: 10.29238/teknolabjournal.v9i2.213](#) [Accred : Sinta 2](#)

[View more ...](#)