

<https://doi.org/10.52418/moldovan-med-j.66-2.23.10>
UDC: 616.857:616.133.33



Cephalalgic syndrome in autosomal dominant cerebral arteriopathy with subcortical infarctions and leucoencephalopathy

^{1,2}Catalina Gutu, ^{*}Oxana Grosu, ¹Lilia Rotaru, ¹Stela Odobescu, ¹Ion Moldovanu

¹Diomid Gherman Institute of Neurology and Neurosurgery

²Department of Neurology, Nicolae Testemitanu State University of Medicine and Pharmacy
Chisinau, the Republic of Moldova

Authors' ORCID iDs, academic degrees and contribution are available at the end of the article

Corresponding author – Oxana Grosu, e-mail: oxana.grosu.md@gmail.com

Manuscript received November 3, 2023; revised manuscript December 5, 2023; published online December 27, 2023

Abstract

Background: Autosomal Dominant Cerebral Arteriopathy with Subcortical Infarcts and Leukoencephalopathy (CADASIL) is caused by mutations in NOTCH3 gene, classic symptoms include migraine with aura, ischemic strokes, apathy, depression and dementia. Headache is usually the first symptom, characterized by recurrent attacks of migraine with typical, hemiplegic or prolonged aura with unusual frequency.

Material and methods: All the data were picked from the patient's medical recordings. The patient had undergone a complete clinical exam, a contrast enhanced MRI-scan and a genetic test. Then a literature review was done based on the peculiarities of the case.

Results: A 43-year-old woman presented with pulsatile, alternating, severe headache, accompanied by phono, and photophobia, nausea and vomiting, with an onset at 35 years and a frequency of 12/30, triggered by menstruation and stress, preceded by a day by a visual aura lasting 5-6 minutes. Family history revealed cases of stroke and migraine. Neurologic examination was normal, but a contrast enhanced MRI showed diffuse polymorph confluent subcortical white matter lesions, involving external capsule and anterior poles of the temporal lobes. NOTCH3 gene sequencing revealed the presence of a heterozygote missense c.421C>T mutation, localized in the 4thexone. After establishing the diagnosis, the patient was prescribed a symptomatic treatment.

Conclusions: Headache in CADASIL patients has well-defined diagnostic criteria in the International Classification of Headache Disorders, is being considered a secondary headache which may resemble or not migraine with aura. The patient presented a migraine-with-aura-like headache but with some peculiarities.

Key words: CADASIL, NOTCH3, migraine with aura.

Cite this article

Gutu C, Grosu O, Rotaru L, Odobescu S, Moldovanu I. Cephalalgic syndrome in autosomal dominant cerebral arteriopathy with subcortical infarctions and leucoencephalopathy. *Mold Med J.* 2023;66(2):66-70. <https://doi.org/10.52418/moldovan-med-j.66-2.23.10>.

Introduction

This article presents a rare clinical case of secondary migraine-like headache attributed to Autosomal Dominant Cerebral Arteriopathy and Leukoencephalopathy. This type of headache is described in the International Classification of Headache Disorders, 3rd ed., section "Headache attributed to cerebral and/or cervical vascular diseases", subchapter 6.8 "Headache and/or migraine-like aura attributed to chronic intracranial vasculopathy", form 6.8.1 "Headache attributed to CADASIL" [1].

Headache is one of the 5 major symptoms of Autosomal Dominant Cerebral Arteriopathy with Subcortical Infarcts and Leukoencephalopathy. The prevalence of headache in CADASIL patients according to the data of different studies, ranges between 14% and 72% [2-6], being higher in women than in men. The pattern of migraine differs from that observed in the general population, with migraine with aura being dominant [7]. The vast majority of patients report the presence of migraine with aura (80-90%) [3, 8]. The aura is typical in 44%, while 56% of patients show

atypical aura – aura without headache, hemiplegic aura, basilar or prolonged aura [5, 9]. Imaging changes do not differ between patients with migraine with aura and those without aura [9].

Autosomal dominant cerebral arteriopathy with subcortical infarcts and leukoencephalopathy (CADASIL) is the most common cause of hereditary cerebral infarcts in adults [10, 11]. Clinically, it is manifested by migraine with aura, depression, apathy, dementia and recurrent ischemic strokes [12]. CADASIL is caused by mutations in the NOTCH3 gene on chromosome 19q12 [13], a transmembrane receptor located on cerebral vascular smooth myocytes, the mutation of which produces thickening and fibrosis of the vascular wall, changes responsible for the production of subcortical cerebral infarcts [10].

According to the International Classification of Headache Disorders, headache associated with CADASIL has the following criteria [1]:

A. Recurrent migraine attacks with typical aura, hemiplegic, or prolonged aura, fulfilling criterion C.

B. The existence of CADASIL has been demonstrated¹.

C. One or both of the following:

1. Migraine with aura is the earliest manifestation of CADASIL

2. Migraine attacks with aura improve with the appearance of other manifestations of CADASIL (ischemic strokes, affective disorders or cognitive disorders)

D. Not explained by another diagnosis from the International Classification of Headache Disorders.

Note:

1. Diagnosis is made by screening for the NOTCH3 mutation, by a simple skin biopsy with anti-NOTCH3 antibody immunofixation, or by electron microscopy to assess osmophilic granular extracellular material (GON) in the medial arterial wall.

The results of studies on the epidemiology of headache in CADASIL are controversial [6, 14-21]. Moreover, little is known about what the correct therapeutic approach would be and whether its management should be different from the management of migraine in the general population [22-26]. Although migraine with aura has been shown to be a risk factor for stroke in the general population [26-30], it is unclear whether migraine with aura in CADASIL is a predictive factor for infarction cerebral or for a more aggressive phenotype.

The purpose of the research was to analyze the characteristics of headache in CADASIL patient.

Material and methods

The case is reported of a patient diagnosed with CADASIL, who phenotypically presented migraine-like headaches, but with some particularities, and the literature review is presented regarding the particularities of the headache syndrome in CADASIL. The patient's medical data were extracted from the medical record with her consent. The creation of the literature review was carried out in accordance with the PRISMA (Preferred Reporting Items for Systematic Reviews and Meta-Analyses) criteria. 380 articles in the PubMed database published between 1993 and 2023 dedicated to the headache syndrome in CADASIL were identified. Keywords to identify references were: *CADASIL*, *headache*, *migraine*. Articles reporting clinical cases and articles referring to basic research were excluded, as a result, 14 studies on the epidemiological,

clinical and treatment features of headache syndrome in CADASIL were included.

Results

A 42-year-old female patient presents with generalized, pulsatile alternating hemicrania that gradually increases in intensity to 9/10 SVA on the first 2 days, then 8/10 SVA on the 3rd day, then 5-6/10 SVA on the 4th day, with a frequency of 12/30 days, duration – 72 hours, triggered by menstruation and psycho-emotional stress, relieved by the administration of analgetics, which started at 35 years old, accompanied by nausea, vomiting, phono- and photophobia, visual aura lasting 5-6 minutes, which appears a day before the headache and sensitive aura – numbness in the left hand, history of eredo-collaterals – paternal aunt suffers from migraines. Neurological examination was unremarkable.

When collecting the anamnesis, the patient revealed that the paternal grandmother suffered a stroke, as a result of which she was paralyzed, the patient's father died of a cerebral infarction at the age of 49, and the paternal aunt suffers from migraines. Figure 1 shows the genealogical tree of the family, which outlines a pathology with autosomal dominant transmission.

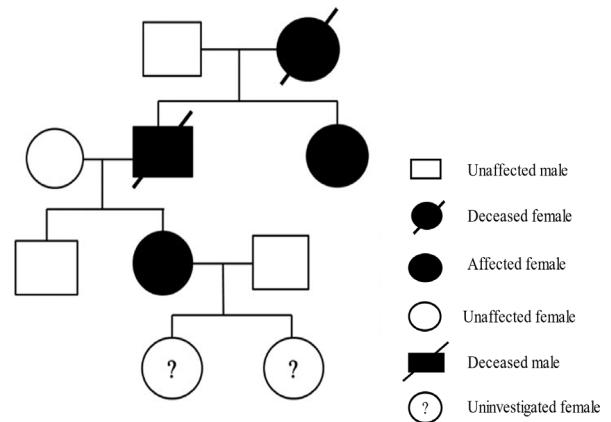

Fig. 1. The genealogical tree of the family
Family history showed that her paternal grandmother and her father, aged 49, died both from a stroke, whilst her paternal aunt has migraines. The family pedigree revealed an autosomal dominant type inheritance.

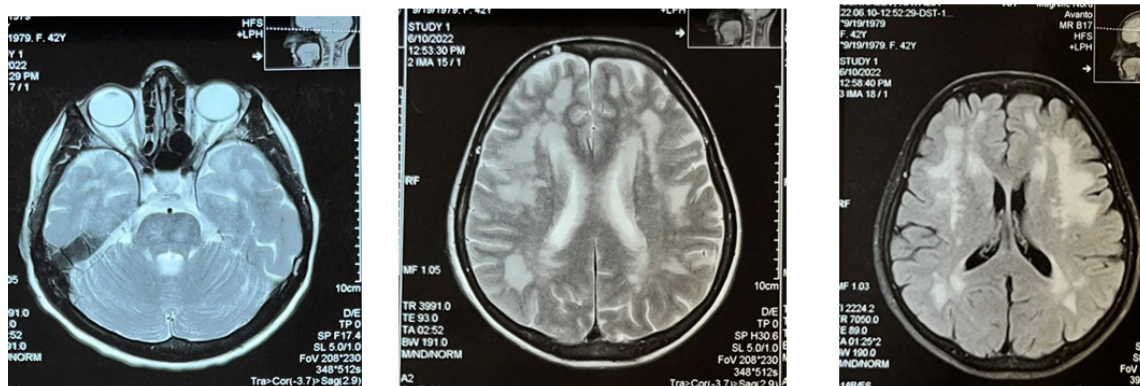

Fig. 2. Magnetic resonance examination with contrast

Figure 2 shows images of the 1.5T cerebral Magnetic Resonance examination with contrast which revealed the existence of multiple confluent polymorphous lesions in the subcortical, bihemispherical periventricular and infratentorial cerebral white matter at the level of the pons of Varolio bilaterally, the anterior poles of the temporal lobes bilaterally, the external capsule. Lacunar focus <4mm in the frontal subcortical white matter on the right.

Taking into account the presence of the clinical picture of migraine with atypical aura and the suggestive imaging changes, the patient was recommended to perform the genetic test that identified the mutation c.421C>T (p. Arg141Cys) at the level of exon 4 of the NOTCH3 gene in a heterozygous state. This change is reported in the specialized literature as having clinical pathological significance. Interpretation: the patient is affected by CADASIL syndrome as a result of the heterozygous c.421C>T mutation in exon 4 of the NOTCH3 gene. The clinical diagnosis was established – Autosomal dominant cerebral arteriopathy with subcortical infarcts and leukoencephalopathy. Over 3 months, the patient reported a decrease in both headache intensity to 4/10 SAV and frequency – 4/30.

Discussion

The diagnosis of primary headache is established only on the basis of clinical criteria, according to the International Classification of Headache Disorders, 3rd edition, but it is imperative to initially exclude the causes of secondary headaches, especially treatable ones.

This case meets the criteria of the International Classification of Cephalalgic Disorders. Criterion A – the patient suffers from migraine attacks with atypical aura. Criterion B – the existence of CADASIL has been demonstrated. Criterion C – Migraine with aura is the earliest clinical manifestation of CADASIL.

In the case of this patient, the first clinical symptom was a migraine-like headache, which is, by the way, the most frequent and typical manifestation, but cases with atypical onset are described in the literature, such as migrainous status [7], hemiplegic migraine sporadic [8], acute confusional migraine [9], progressive asymmetric parkinsonism [10], generalized epileptic seizures [11] or recurrent intracerebral hemorrhage [12].

Headache in CADASIL is not a constant symptom, studies report different results, thus the study by Guey et al., which included 378 patients, reported a migraine incidence of 54.4%, of which with aura – 45.8% [6], Bianchi et al. (229 patients) report a migraine incidence of 42%, migraine with aura – about half [14], Paraskevas et al. (54 patients) report the incidence of migraine with aura – 39% [15], Tan et al. (52 patients), of which 39.58% suffer from migraine [16], Liao et al. (112 patients) report

a very low incidence of migraine, only 2.7% [17], Chen et al. (169 patients) – 32.2% of patients have migraine [21], in the study by Ince et al. (25 patients) – 52% have migraine [20], Hawkes et al. (13 patients) report an incidence of 38.5% [19], and Nogueira et al. in the study that included 26 patients, 1/3 patients suffer from migraine [18].

Although CADASIL has diverse clinical presentation, even within the same family, 5 core symptoms are characteristic: migraine with aura, subcortical ischemia, affective disturbances, apathy, and cognitive impairment. These symptoms vary in frequency depending on age and duration of illness [3, 12, 31, 32].

There are several theories regarding the pathogenetic mechanisms of the headache syndrome in CADASIL. The first theory suggests that migraine with aura is the result of episodic ischemia caused by decreased blood circulation and cerebrovascular reactivity, which corresponds to the classical vascular theory of migraine [5]. The second theory claims that in CADASIL there is an increased susceptibility for the expansion of cerebral depression, which is caused by chronic vascular cerebral lesions or acute episodes of hypoperfusion [33], a mechanism already demonstrated in animal models [5, 34, 35]. Functional MRI studies have shown that in migraineurs with aura, areas located in the dorsal pons are excessively activated [36-39], at the same time, pontine lesions are often observed in patients with CADASIL [39, 40], thus, hypothetically these lesions could lead directly or indirectly to the occurrence of migraine with aura [5].

The most used preparations for the acute treatment of headache belong to the following groups: non-steroidal anti-inflammatory drugs, opioids, triptans, and for prophylactic treatment: calcium channel blockers, beta-blockers, anticonvulsants, and from other groups. Beta-blockers, although effective for the prophylactic treatment of migraine, in CADASIL headache patients report frequent side effects (fatigue and nightmares) [41]. Several small studies demonstrate that acetazolamide may be effective as a prophylactic treatment for CADASIL headache [22-24]. CGRP inhibitors would be potential drugs for the prophylactic treatment of CADASIL headache [42], but other authors argue that their use should be limited due to adverse effects (exacerbation of ischemia and psychiatric effects) [43].

Conclusions

1. Headache in CADASIL has well-defined criteria in the International Classification of Headache Disorders, being similar or not to migraine with aura.

2. The given patient presented a headache similar to migraine with aura, but with certain peculiarities (onset at 35 years, atypical visual aura and family history), suggesting that it is a secondary headache.

References

- Headache Classification Committee of the International Headache Society (IHS) The International Classification of Headache Disorders, 3rd edition. Cephalalgia. 2018;38(1):1-211. doi: 10.1177/0333102417738202.
- Singhal S, Bevan S, Barrick T, Rich P, Markus HS. The influence of genetic and cardiovascular risk factors on the CADASIL phenotype. Brain. 2004;127(Pt 9):2031-8. doi: 10.1093/brain/awh223.
- Dichgans M, Mayer M, Uttner I, Brüning R, Müller-Höcker J, Rungger G, et al. The phenotypic spectrum of CADASIL: clinical findings in 102 cases. Ann Neurol. 1998;44(5):731-9. doi: 10.1002/ana.410440506.
- Rufa A, Dotti MT, Franchi M, Stromillo ML, Cevenini G, Bianchi S, et al. Systemic blood pressure profile in cerebral autosomal dominant arteriopathy with subcortical infarcts and leukoencephalopathy. Stroke. 2005;36(12):2554-8. doi: 10.1161/01.STR.0000190832.17620.25.
- Liem MK, Oberstein SA, van der Grond J, Ferrari MD, Haan J. CADASIL and migraine: a narrative review. Cephalalgia. 2010;30(11):1284-9. doi: 10.1177/0333102410370870.
- Guey S, Mawet J, Hervé D, Duering M, Godin O, Jouvent E, et al. Prevalence and characteristics of migraine in CADASIL. Cephalalgia. 2016;36(11):1038-1047. doi: 10.1177/0333102415620909.
- Adib-Samii P, Brice G, Martin RJ, Markus HS. Clinical spectrum of CADASIL and the effect of cardiovascular risk factors on phenotype: study in 200 consecutively recruited individuals. Stroke. 2010;41(4):630-4. doi: 10.1161/STROKEAHA.109.568402.
- Lesnik Oberstein SA, van den Boom R, van Buchem MA, van Houwelingen HC, Bakker E, Vollebregt E, et al. Cerebral microbleeds in CADASIL. Neurology. 2001;57(6):1066-70. doi: 10.1212/wnl.57.6.1066.
- Vahedi K, Chabriat H, Levy C, Joutel A, Tournier-Lasserre E, Bousser MG. Migraine with aura and brain magnetic resonance imaging abnormalities in patients with CADASIL. Arch Neurol. 2004;61(8):1237-40. doi: 10.1001/archneur.61.8.1237.
- Tournier-Lasserre E, Joutel A, Melki J, Weissenbach J, Lathrop GM, Chabriat H, et al. Cerebral autosomal dominant arteriopathy with subcortical infarcts and leukoencephalopathy maps to chromosome 19q12. Nat Genet. 1993;3(3):256-9. doi: 10.1038/ng0393-256.
- Rossi G, Shambhu S. Hemiplegic migraine as the initial presentation of biopsy positive cerebral autosomal dominant arteriopathy with subcortical infarcts and leukoencephalopathy. Cureus. 2018;10(5):e2631. doi: 10.7759/cureus.2631.
- Chabriat H, Joutel A, Dichgans M, Tournier-Lasserre E, Bousser MG. Cadasil. Lancet Neurol. 2009;8(7):643-53. doi: 10.1016/S1474-4422(09)70127-9.
- Joutel A, Corpechot C, Ducros A, Vahedi K, Chabriat H, Mouton P, et al. Notch3 mutations in CADASIL, a hereditary adult-onset condition causing stroke and dementia. Nature. 1996;383(6602):707-10. doi: 10.1038/383707a0.
- Bianchi S, Zicari E, Carluccio A, Di Donato I, Pescini F, Nannucci S, et al. CADASIL in central Italy: a retrospective clinical and genetic study in 229 patients. J Neurol. 2015;262(1):134-41. doi: 10.1007/s00415-014-7533-2.
- Paraskevas GP, Stefanou MI, Constantinides VC, Bakola E, Chondrogianni M, Giannopoulos S, et al. CADASIL in Greece: mutational spectrum and clinical characteristics based on a systematic review and pooled analysis of published cases. Eur J Neurol. 2022;29(3):810-819. doi: 10.1111/ene.15180.
- Tan QC, Zhang JT, Cui RT, Xu QG, Huang XS, Yu SY. Characteristics of CADASIL in Chinese mainland patients. Neurol India. 2014;62(3):257-61. doi: 10.4103/0028-3886.136900.
- Liao YC, Hsiao CT, Fuh JL, Chern CM, Lee WJ, Guo YC, et al. Characterization of CADASIL among the Han Chinese in Taiwan: Distinct Genotypic and Phenotypic Profiles. PLoS One. 2015;10(8):e0136501. doi: 10.1371/journal.pone.0136501.
- Nogueira R, Couto CM, Oliveira P, Martins BJA, Montanaro VVA. Clinical and epidemiological profiles from a case series of 26 Brazilian CADASIL patients. Arq Neuropsiquiatr. 2023;81(5):417-425. doi: 10.1055/s-0042-1758756.
- Hawkes MA, Wilken M, Bruno V, Pujol-Lereis V, Povedano G, Saccoliti M, et al. Cerebral autosomal dominant arteriopathy with subcortical infarcts and leukoencephalopathy (CADASIL) in Argentina. Arq Neuropsiquiatr. 2015;73(9):751-4. doi: 10.1590/0004-282X20150113.
- Ince B, Benbir G, Siva A, Saip S, Utku U, Celik Y, et al. Clinical and radiological features in CADASIL and NOTCH3-negative patients: a multicenter study from Turkey. Eur Neurol. 2014;72(3-4):125-31. doi: 10.1159/000360530.
- Chen S, Ni W, Yin XZ, Liu HQ, Lu C, Zheng QJ, et al. Clinical features and mutation spectrum in Chinese patients with CADASIL: A multicenter retrospective study. CNS Neurosci Ther. 2017;23(9):707-716. doi: 10.1111/cns.12719.
- Donnini I, Nannucci S, Valenti R, Pescini F, Bianchi S, Inzitari D, Pantoni L. Acetazolamide for the prophylaxis of migraine in CADASIL: a preliminary experience. J Headache Pain. 2012;13(4):299-302. doi: 10.1007/s10194-012-0426-9.
- Forteza AM, Brozman B, Rabinstein AA, Romano JG, Bradley WG. Acetazolamide for the treatment of migraine with aura in CADASIL. Neurology. 2001;57(11):2144-5. doi: 10.1212/wnl.57.11.2144.
- Weller M, Dichgans J, Klockgether T. Acetazolamide-responsive migraine in CADASIL. Neurology. 1998;50(5):1505. doi: 10.1212/wnl.50.5.1505.
- Martikainen MH, Roine S. Rapid improvement of a complex migrainous episode with sodium valproate in a patient with CADASIL. J Headache Pain. 2012;13(1):95-7. doi: 10.1007/s10194-011-0400-y.
- Tan RY, Markus HS. CADASIL: migraine, encephalopathy, stroke and their inter-relationships. PLoS One. 2016;11(6):e0157613. doi: 10.1371/journal.pone.0157613.
- Spector JT, Kahn SR, Jones MR, Jayakumar M, Dalal D, Nazarian S. Migraine headache and ischemic stroke risk: an updated meta-analysis. Am J Med. 2010;123(7):612-24. doi: 10.1016/j.amjmed.2009.12.021.
- Kruit MC, van Buchem MA, Launer LJ, Terwindt GM, Ferrari MD. Migraine is associated with an increased risk of deep white matter lesions, subclinical posterior circulation infarcts and brain iron accumulation: the population-based MRI CAMERA study. Cephalalgia. 2010;30(2):129-36. doi: 10.1111/j.1468-2982.2009.01904.x.
- Bousser MG, Welch KM. Relation between migraine and stroke. Lancet Neurol. 2005;4(9):533-42. doi: 10.1016/S1474-4422(05)70164-2.
- Etmiman M, Takkouche B, Isorna FC, Samii A. Risk of ischaemic stroke in people with migraine: systematic review and meta-analysis of observational studies. BMJ. 2005;330(7482):63. doi: 10.1136/bmj.38302.504063.8F.
- Chabriat H, Vahedi K, Iba-Zizen MT, Joutel A, Nibbio A, Nagy TG, et al. Clinical spectrum of CADASIL: a study of 7 families. Cerebral autosomal dominant arteriopathy with subcortical infarcts and leukoencephalopathy. Lancet. 1995;346(8980):934-9. doi: 10.1016/s0140-6736(95)91557-5.
- Desmond DW, Moroney JT, Lynch T, Chan S, Chin SS, Mohr JP. The natural history of CADASIL: a pooled analysis of previously published cases. Stroke. 1999;30(6):1230-3. doi: 10.1161/01.str.30.6.1230.
- Welch KM. Brain hyperexcitability: the basis for antiepileptic drugs in migraine prevention. Headache. 2005;45 Suppl 1:S25-32. doi: 10.1111/j.1526-4610.2005.4501008.x.
- Dalkara T, Nozari A, Moskowitz MA. Migraine aura pathophysiology: the role of blood vessels and microembolisation. Lancet Neurol. 2010;9(3):309-17. doi: 10.1016/S1474-4422(09)70358-8.
- Nozari A, Dilekoz E, Sukhotinsky I, Stein T, Eikermann-Haerter K, Liu C, et al. Microemboli may link spreading depression, migraine aura, and patent foramen ovale. Ann Neurol. 2010;67(2):221-9. doi: 10.1002/ana.21871.
- Bahra A, Matharu MS, Buchel C, Frackowiak RS, Goadsby PJ. Brainstem activation specific to migraine headache. Lancet. 2001;357(9261):1016-7. doi: 10.1016/s0140-6736(00)04250-1.
- Weiller C, May A, Limmroth V, Jüptner M, Kaube H, Schayck RV, Coenen HH, Diener HC. Brain stem activation in spontaneous human migraine attacks. Nat Med. 1995;1(7):658-60. doi: 10.1038/nm0795-658.
- Cao Y, Aurora SK, Nagesh V, Patel SC, Welch KM. Functional MRI-BOLD of brainstem structures during visually triggered migraine. Neurology. 2002 Jul 9;59(1):72-8. doi: 10.1212/wnl.59.1.72.
- Welch KM, Cao Y, Aurora S, Wiggins G, Vikingstad EM. MRI of the occipital cortex, red nucleus, and substantia nigra during visual aura of migraine. Neurology. 1998;51(5):1465-9. doi: 10.1212/wnl.51.5.1465.
- Chabriat H, Pappata S, Poupon C, Clark CA, Vahedi K, Poupon F, et al. Clinical severity in CADASIL related to ultrastructural dam-

- age in white matter: *in vivo* study with diffusion tensor MRI. Stroke. 1999;30(12):2637-43. doi: 10.1161/01.str.30.12.2637.
41. Glover PA, Goldstein ED, Badi MK, Brigham TJ, Lesser ER, Brott TG, Meschia JF. Treatment of migraine in patients with CADASIL: A systematic review and meta-analysis. *Neurol Clin Pract*. 2020;10(6):488-496. doi: 10.1212/CPJ.0000000000000769.
42. Goldstein ED, Badi MK, Meschia JF. Treating chronic migraine in CADASIL with calcitonin gene-related peptide receptor antagonism. *Neurol Clin Pract*. 2019;9(3):277-278. doi: 10.1212/CPJ.0000000000000651.
43. de Boer I, MaassenVanDenBrink A, Terwindt GM. The potential danger of blocking CGRP for treating migraine in CADASIL patients. *Cephalalgia*. 2020;40(14):1676-1678. doi: 10.1177/0333102420941814.

Authors' ORCID iDs and academic degrees

Catalina Gutu, MD – <https://orcid.org/0009-0001-1509-2951>

Oxana Grosu, MD, PhD – <https://orcid.org/0000-0002-8677-372X>

Lilia Rotaru, MD, PhD, Associate Professor – <https://orcid.org/0000-0002-5340-5234>

Stela Odobescu, MD, PhD, Associate Professor – <https://orcid.org/0000-0001-8184-1220>

Ion Moldovanu, MD, PhD, Professor – <https://orcid.org/0000-0002-1709-0319>

Authors' contribution

CG, OG designed the research, did statistics and interpreted the data; LR, GC, SO drafted the manuscript; IM revised the manuscript critically. All the authors revised and approved the final version of the manuscript.

Funding

This study was supported by the grant from the National Agency for Research and Development of the Republic of Moldova, Project code 20.80009.8007.01. The authors take responsibility for the integrity of the data and accuracy of the data analysis.

Ethics approval and consent to participate

The research protocol was approved by the Research Ethic Board of the *Diomid Gherman* Institute of Neurology and Neurosurgery and the tests have been done according to the contemporary principles in biological standardization of experiences and Declaration of Helsinki with further amendments (Somerset West Amendment, 1996).

Conflict of interests

No competing interests were disclosed.

