Check for updates

OPEN ACCESS

EDITED BY Andrea Meli, Fondazione IRCCS Ca' Granda Ospedale Maggiore Policlinico, Italy

REVIEWED BY

Rudrashish Haldar, Sanjay Gandhi Post Graduate Institute of Medical Sciences (SGPGI), India William R. Wolowich, Nova Southeastern University, United States

*CORRESPONDENCE Yuesu Li S358839252@qq.com Bing Chen chenbing@cqmd.edu.cn

[†]These authors have contributed equally to this work and share first authorship

RECEIVED 22 September 2023 ACCEPTED 04 December 2023 PUBLISHED 18 December 2023

CITATION

Song W, Zhang H, Li X, Yu C, Zhou Y, Li Y and Chen B (2023) Delayed lethal central nervous system toxicity induced by a low-dose intrathecal administration of bupivacaine: case report.

Front. Anesthesiol. 2:1298806. doi: 10.3389/fanes.2023.1298806

COPYRIGHT

© 2023 Song, Zhang, Li, Yu, Zhou, Li and Chen. This is an open-access article distributed under the terms of the Creative Commons Attribution License (CC BY). The use, distribution or reproduction in other forums is permitted, provided the original author(s) and the copyright owner(s) are credited and that the original publication in this journal is cited, in accordance with accepted academic practice. No use, distribution or reproduction is permitted which does not comply with these terms.

Delayed lethal central nervous system toxicity induced by a low-dose intrathecal administration of bupivacaine: case report

Weishang Song^{1†}, Hong Zhang^{1†}, Xiaohui Li¹, Chengxiang Yu¹, Yuhong Zhou¹, Yuesu Li^{1*} and Bing Chen^{1,2*}

¹Department of Anesthesia, Wushan Country People's Hospital of Chongqing, Chongqing, China, ²Department of Anesthesia, The Second Affiliated Hospital of Chongqing Medical University, Chongqing, China

Spinal anesthesia by intrathecal administration of local anesthetic (LA) is a routine practice. Local anesthetic system toxicity, occurring in the central nervous system (CNS) and cardiovascular system, is a common and life-threatening adverse event of LA through a variety of routes, but is rarely encountered in spinal anesthesia when a very low dose of LA is injected into the subarachnoid space. Here, we report a case with manifestations of delayed lethal CNS toxicity after spinal anesthesia. A 55-year-old man underwent elective repair surgery for a chronic ulcer after receiving 10 mg intrathecal administration of bupivacaine. He developed nausea, agitation, paresthesia and myoclonus on the arms, legs, and trunk, as well as a gradually reduced level of consciousness one hour after intrathecal administration. He was sedated, intubated, and transferred to the intensive care unit. Both CT and MRI scans of the brain and assessments of blood showed no abnormalities. The electroencephalogram showed spike waves occurring at electrodes C3, C4, P3, P4, and T5. The patient was sedated continuously and treated with valproate. These symptoms were completely resolved in the following days without residual neurological complications. No cardiovascular complications were observed during the entire process. The delayed lethal symptoms in this case were most likely to be CNS toxicity induced by intrathecal bupivacaine administration. CNS toxicity after spinal anesthesia may be underestimated and unpredictable and should be vigilantly cared for in clinical settings.

KEYWORDS

spinal anesthesia, bupivacaine, toxicity, central nervous system, myoclonus

Introduction

Spinal anesthesia by intrathecal administration of local anesthetic (LA) is a routine practice for surgery of the lower abdomen, pelvis, or lower extremities. The most commonly adverse effects of spinal anesthesia are hypotension, respiratory paralysis, or underventilation due to the block of spinal nerves above T4, but the local anesthetic systemic toxicity (LAST) is rarely encountered in spinal anesthesia for a very low dose of LA is injected into the subarachnoid space. LAST is a common and life-threatening adverse event of LA through a variety of routes after inadvertent intravascular injection, overdose, or significant systemic absorption that plasma concentration of LA reaches a

toxic level (1). LAST can be further subdivided into central nervous system (CNS) toxicity and cardiovascular systemic toxicity. CNS toxicity occurs when LA crosses the blood-brain barrier, which leads to CNS excitation followed by CNS inhibition with potential respiratory depression and even death (2). Cardiovascular system toxicity with the symptoms of dysrhythmias and low systemic vascular resistance occurs when systemic LA concentration reaches a higher level (2). Here, we report a case with manifestations of delayed lethal CNS toxicity followed by intrathecal administration of 10 mg bupivacaine and reviewed cases with abnormal neurological symptoms after spinal anesthesia, which indicates CNS toxicity after spinal anesthesia may be underestimated and unpredictable and should be vigilantly cared for in clinical settings.

Case report

A 55-year-old man was presented for elective repair surgery for a chronic ulcer on the right foot induced by a 10-year history of type 2 diabetes mellitus. The chronic ulcer was debrided under general anesthesia uneventfully 142 days prior, and repaired with bone cement under local anesthesia uneventfully 132 days and 98 days prior, respectively. Moreover, he underwent an uneventful incision and drainage of the abscess of the ulcer under spinal anesthesia with ropivacaine three weeks prior. He had no history of drug abuse and seizures. Preoperative blood tests including liver function, renal function, and coagulation function of the patients were normal.

The puncture of spinal anesthesia was performed uneventfully in the L3-L4 interspace using a 25 G Quincke needle. 2 ml of 0.5% bupivacaine was injected into the subarachnoid space after obtaining cerebrospinal fluid. A good block was achieved about 5 min later. The surgery was uneventful and lasted about 50 min. No additional drugs were administered. The patient complained of nausea during transfer to the ward about 60 min after the intrathecal injection; thus, he was transferred to the postanesthesia care unit. Finger prick blood was analyzed to detect hypoglycemia. Nausea was relieved after intravenous treatment of ondansetron 8 mg. However, about 10 min later, he became agitated and sweaty, complained of paresthesia on the skin below his neck, and developed involuntary, bilateral, asymmetrical, and arrhythmic myoclonic movements in both arms without loss of consciousness. Moreover, the heart rate, blood pressure, and arterial blood gas analysis were normal. Due to the symptoms of being sweaty and paresthesia on the skin, allergic reaction was doubted and hydrocortisone 100 mg was intravenously infused. Due to the symptoms of agitation, midazolam 5 mg was administered and dexmedetomidine was infused to sedate the patient. About 100 min after intrathecal injection, he was quickly intubated after the treatment of propofol and rocuronium for sudden blue jaundice of lips and loss of consciousness. The Glasgow coma scale was approximately 14 just before consciousness loss: eye opening was spontaneous, verbal response was responsible but a little confused, and the patient could obey commands to move his hands. The patient was transferred to the intensive care unit and a neurological doctor was consulted.

Myoclonus still occurred and expanded to the legs when the muscle relaxation effect was eliminated (Supplementary Video S1). Both CT and MRI scans of the brain and assessments of blood showed no abnormalities. However, the electroencephalogram (EEG) showed spike waves occurring at electrodes C3, C4, P3, P4, and T5 (Figure 1), which showed myoclonus originated from the cortex of the parietal lobe and left temporal lobe. The patient was sedated continuously and treated with valproate. The frequency and amplitude of myoclonus decreased about 8 h after intrathecal injection. Although he still had sporadic myoclonus on postoperative day 1, he was peaceful and cooperative after stopping sedation. Therefore, he was extubated and transferred to the ward. He was discharged on postoperative day 4 without residual neurological complications. No cardiovascular complications were observed during the whole process.

Discussion

Other causes should be excluded before concluding that intrathecal bupivacaine is responsible for these delayed lethal side effects. Hypotension and underventilation are the most common adverse experiences following the administration of spinal anesthesia. However, this patient had no underventilation from intrathecal injection to the start of seizures. No hypotension occurred after intrathecal injection and even during the seizures. In addition, both the intrathecal puncture and repair surgery for chronic ulcer were performed by experienced doctors and were uneventful; no other drugs were used except for intrathecal bupivacaine; no abnormalities of CT and MRI scan of the brain and blood assessments were detected; these side effects were occurred about 1 h after intrathecal injection, relieved several hours, and completely recovered in the flowing days; the patient never underwent these symptoms before and after recovery. The total score of the Adverse Drug Reaction Probability Scale was 7 (Supplementary Table S1), which indicates that bupivacaine was the "probable" reason for these delayed lethal side effects.

The manifestations of CNS toxicity induced by LA include seizures, nausea, vomiting, perioral paresthesia, confusion, audiovisual disturbances, dysgeusia, agitation, or reduced level of consciousness (3). Moreover, spinal myoclonus, which originates from the spinal cord and is characterized by a non-generalized neuromuscular dysfunction restricted to a few somatic regions, was reported to be a side effect after spinal anesthesia (4–6). According to the manifestations of nausea, agitation, reduced level of consciousness, paresthesia and generalized myoclonus on arms, legs, and trunk, and spike waves in EEG, these side effects were compatible with CNS toxicity originating from the cerebral cortex induced by intrathecal bupivacaine administration.

Two pathways that lead to CNS toxicity after intrathecal administration of LA. One is that systemic absorbed LA crosses the blood-brain barrier, which usually occurs at high-dose LA administration (7). The mean seizure dosage of bupivacaine in rhesus monkeys was found to be 4.4 ± 1.2 mg/kg with mean plasma concentration of $4.5 \pm 1.7 \mu/ml$ (8). In this case, only 10 mg of bupivacaine was used, which is far lower than its toxic

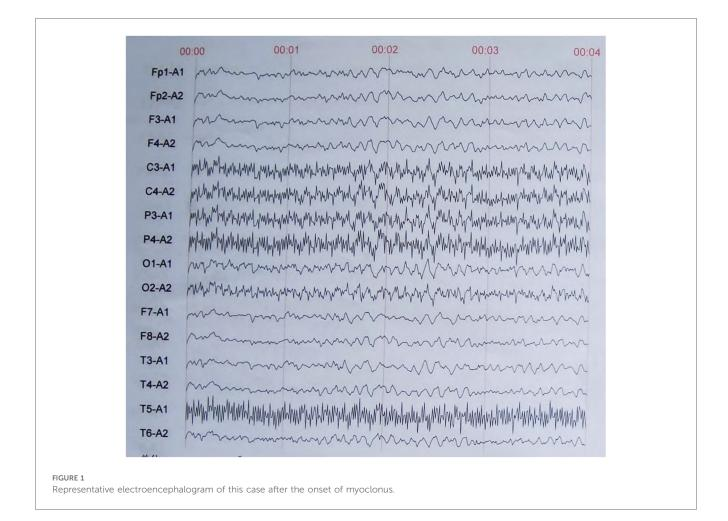

dose; thus, we believe this pathway is impossible. The other is that the drug in the cerebrospinal fluid cephalic diffused to the cerebral cortex then leads to neuron excitation (7). In this case, even if the dose of LA is low, it can affect the activity of neurons. Therefore, we speculate cephalic diffusion is the reason for CNS toxicity induced by intrathecal LA administration.

Based on the theory of LA cephalic diffusion after intrathecal administration, CNS toxicity should be not rare. We reviewed the published literature and found that 30 publications (1, 2, 4-6, 9-33) involving 31 patients and two cats had generalized tonic-clonic seizures or myoclonus after spinal anesthesia (Table 1), which is a symptom of LA-induced CNS toxicity. Although these myoclonus or generalized tonic-clonic seizures were considered to originate from the spinal cord (4-6), it could not be excluded that these side effects originated from the cerebral since the EEG assessment was absent in about 71% of the cases (Table 2) and abnormal EEGs were detected in two cases (2, 12). Moreover, these neurological symptoms presented in patients of different ages and genders, with or without neurological diseases, and different types of surgeries; they occurred quickly or slowly from several hours to one day after spinal anesthesia; and 64% of them were mild and resolved quickly and spontaneously (Table 2). Thus, CNS toxicity after spinal anesthesia is unpredictable and may be ignored in clinical settings, and underestimated. In addition, 46.7% of parturients underwent involuntary arm shaking or shivering soon after spinal anesthesia during cesarean delivery while they didn't feel cold (34), which has some similarity with myoclonus indicates that involuntary arm shaking may be a CNS toxicity induced by LA. Taken together, the rare complication of CNS toxicity induced by intrathecal LA administration may not be rare.

Although CNS toxicity after spinal anesthesia is unpredictable, our literature review found that (**Table 2**) it mainly occurred in female patients (75%), patients with ages between 18 and 65 years (65%), and bupivacaine administration (84%). The potential for CNS toxicity correlates with the potency of LA. Potent lipid-soluble agents such as bupivacaine can cause CNS toxicity at lower doses than less potent agents, such as levobupivacaine and ropivacaine (2). Shiratori et al. (35) found that 70% of patients had neurological symptoms after spinal and epidural anesthesia with bupivacaine. Moreover, our case underwent an uneventful incision and drainage of the abscess under spinal anesthesia with ropivacaine three weeks ago. These data indicate that intrathecal administration of bupivacaine has a high risk of CNS toxicity even if a very low dose was used.

Although 64% of the CNS toxicity induced by intrathecal LA administration was mild and resolved quickly and spontaneously, 13% of cases (2, 23, 24, 30) were severe and needed medical interventions to avoid hypoxia as presented in our case (Table 2).

TABLE 1 The characteristics of the published cases with myoclonus after spinal anesthesia.

| Study | Age | Gender | Medical history | Type of surgery | Type of anesthesia | Side effects | Ab- normal EEG | Treatment | Prognosis |
|---|-------------|----------|--|--|---|---|----------------------|--|--|
| Cenani (33) | UC | UC (cat) | UC | UC | В, М | Myoclonus | UC | UC | UC |
| McFadzean and Holopherne- Doran (27) | UC | UC (cat) | UC | UC | В, М | Myoclonus, hypersensitivity of the tail | UC | UC | UC |
| Vanmarcke et al. (2) | 76 years | Female | Hysterectomy, supraventricular tachycardia | Total hip arthroplasty | Hyperbaric Β 15 mg, S 2.5 μg | Myoclonus of the lower extremities followed by generalized tonic-clonic seizures 1 h after intrathecal injection | Yes | Sedation, intubation, valproate | Resolved completely 6 days after stopping sedation |
| Pradhan and Robson (5) | 44 years | Female | Two previous caesarean section | Elective caesarean section | Hyperbaric B 13 mg, F 15 μg, M 100 μg | Mild myoclonus of the right upper limb 1 h after intrathecal injection, followed by increased frequency and amplitude of myoclonus spreading to both upper limbs and trunk | No | UC | Resolved completely by 48 h |
| Patel and Verma (32) | 35 years | Female | UC | Cesarean section | В | Myoclonus followed by generalized tonic-clonic seizures | UC | UC | UC |
| Sieffien et al. (6) | 64 years | Female | Diabetes mellitus, restless legs syndrome | Total hip arthroplasty | Isobaric B 10 mg | Bilateral myoclonus of the upper limbs and torso about 210 min after intrathecal injection, which persisted 90 min | UC | Sedation, muscle relaxant | Resolved completely |
| Shaikh et al. (31) | 68 years | Female | Hepatitis C positive | Removal of infected a femur implant | Hyperbaric B 15 mg | Moderate to severe pain in non-operated leg about 140 min after intrathecal injection, myoclonus about 20 min after pain onset | UC | Magnesium sulphate, lidocaine | Resolved completely after drug infusion |
| Jacob et al. (1) | 80 years | Female | UC | Surgical treatment of leg bones fracture | Levobupivacaine | A tonic-clonic seizure with sphincter incontinence soon after intrathecal injection | No | No | Resolved completely |
| Silva et al. (30) | 67 years | Female | No | Hip replacement surgery | B 10 mg | Unbearable pain in legs and perineum and bilateral myoclonus in the lower limbs 7 min after intrathecal injection | No | Sedation, muscle relaxant, intubation | Resolved completely at POD1 |
| Tajima et al. (29) | 33 years | Female | UC | Emergency caesarean section | Hyperbaric B | Myoclonus of the upper limbs 76 min after intrathecal injection | UC | No | Ceased 4 h after intrathecal injection |
| Shiratori et al. (28) | 33 years | Female | No | Elective cesarean section | Hyperbaric B 13 mg | Myoclonus about 130 min after intrathecal injection, which gradually increased in frequency and magnitude | UC | No | Disappeared 5 h after intrathecal injection |
| Kösem and Kılınç (26) | 36 years | Female | No | Surgery for left leg varices | Hyperbaric B 15 mg | Myoclonus of right leg about 1 h after intrathecal injection, which persisted 5 h | UC | No | Resolved completely |
| Nakamoto et al. (25) | 35 years | Female | No | Elective cesarean section | Hyperbaric B 12.5 mg, F 15 µg | Myoclonus in both upper extremities about 1 h after intrathecal injection | UC | Sedation | Stopped after midazolam treatment |
| Lev et al. (4) | 28 years | Female | No | Elective cesarean section | Hyperbaric B 8 mg, M 0.15 mg | Myoclonus of the arms, legs, and trunk 2 h after intrathecal injection | No | Clonazepam, muscle relaxant | Resolved after 72 h with a very mild proximal right leg weakness |

(Continued)

TABLE 1 Continued

| Study | Age | Gender | Medical history | Type of surgery | Type of anesthesia | Side effects | Ab- normal EEG | Treatment | Prognosis |
|------------------------------|-------------|--------|--|--|--------------------------------------|---|----------------------|---|--|
| Kim et al. (24) | 27 years | Female | Hepatitis B carrier | Emergency cesarean section | B 8 mg | Generalized tonic-clonic seizures 3 min after delivery, which followed by loss of consciousness and apnea | No | Intubation | Resolved after several hours |
| Abrão et al. (23) | 63 years | Male | No | Transurethral resection of the prostate | B 15 mg | Myoclonus of the lower limbs and significant agitation soon after intrathecal injection | UC | Sedation, intubation | Resolved completely on POD3 |
| Zamidei et al. (22) | 77 years | Female | No | Hip replacement | Isobaric B 12 mg | Sudden myoclonus of the arms, legs, and trunk on POD1 | No | Valproate, clonazepam | Disappeared completely on POD4 |
| Lee et al. (21) | 35 years | Female | No | Surgical treatment of peroneal tendonitis | Hyperbaric B 9 mg | Myoclonus of both legs and arm about 100 min after intrathecal injection | UC | Sedation | Disappeared completely 4 h after its onset |
| Bamgbade et al. (19) | 90 years | Male | Cardiac failure, ischemic heart disease | Prostatectomy | Hyperbaric B 10 mg | Right leg myoclonus during the attempt at lithotomy positioning soon after intrathecal injection | UC | An epidural dose of 10 ml of 0.25% bupivacaine | Resolved 10 mir after epidural treatment |
| Bamgbade et al. (19) | 64 years | Female | Coronary artery disease, diabetes mellitus | Ureterotomy | Hyperbaric B 10 mg | Lower-limb myoclonus 1 h after intrathecal injection, which lasted less than 3 min | UC | No | Resolved completely |
| Bamgbade et al. (19) | 53 years | Female | Hypertension, rheumatoid arthritis | Pelvic surgery | Hyperbaric B 12.5 mg, M 300 mg | Lower-limb myoclonus about 90 min after intrathecal injection, which lasted 1 h | UC | Sedation | Resolved completely |
| Bamgbade et al. (19) | 67 years | Male | Diabetes, peripheral neuropathy, obesity, asthma | Refashioning of a left below-knee amputation stump | Hyperbaric B 12.5 mg, M 300 mg | Myoclonus in the absent amputated limb about 1 h after intrathecal injection | UC | Sedation | Resolved completely |
| Galante (20) | 73 years | Male | A serious urinary tract infection with multiresistant Escherichia Coli. | Transurethral resection of the prostate | Hyperbaric B 13 mg, F 20 μg | Generalized tonic-clonic seizure with transient loss of consciousness 20 min before the end of the procedure, which persisted 65 min | UC | Sedation | Disappeared completely |
| Alfa and Bamgbade (15) | 53 years | Female | Hypertension, hyperlipidemia, rheumatoid arthritis | Surgical repair of cystocoele and uterine prolapse | Hyperbaric B 12.5 mg, M 300 mg | Myoclonus of both lower limbs 3 h after intrathecal injection, followed by increased amplitude and frequency of the myoclonus, which persisted about 2 h | UC | Sedation | Resolved completely |
| Lin et al. (18) | UC | UC | UC | Excision of a Baker's cyst | Hypobaric B 12.5 mg | Myoclonus in the lower legs 1 h after intrathecal injection, followed by gradually increased amplitude and frequency of the myoclonus, which persisted about 50 min | UC | Sedation | Resolved completely |
| Kim et al. (16) | 18 years | Male | UC | Varicocelectomy | Hyperbaric B 14 mg | Myoclonus on upper extremities 90 min after intrathecal injection, which sustained about 1 month | UC | Anti- convulsants, muscle relaxant | Resolved completely |
| Lee et al. (17) | 45 years | Female | UC | UC | Hyperbaric B 12 mg | Myoclonus on lower extremities 2 h after intrathecal injection | UC | Sedation | Resolved completely |
| Batra et al. (14) | 45 days | Male | No | Bilateral inguinal hernia repair | B 2 mg, F 2.5 μg | Myoclonus on left thigh and arm soon after intrathecal injection, which persisted 4 min | No | No | Resolved spontaneously |

(Continued)

TABLE 1 Continued

| Study | Age | Gender | Medical history | Type of surgery | Type of anesthesia | Side effects | Ab- normal EEG | Treatment | Prognosis |
|------------------------------|-------------|--------|--------------------|----------------------------|------------------------------|--|----------------------|-----------|---------------------------|
| Celik et al. (13) | 56 years | Female | UC | UC | Hyperbaric B 15 mg | Bilateral myoclonus on the lower extremities 2 h after intrathecal injection, which persisted about 1 h | UC | No | Stopped completely |
| Chen et al. (9) | 36 years | Male | UC | Ureteroscopic lithotomy | Tetracaine 18 mg | Episodic seizure soon after intrathecal injection | UC | UC | UC |
| Watanabe et al. (12) | 81 years | Male | No | Bilateral ureterostomy | Isobaric dibucaine 3.6 mg | Periodic left plantar flexion after intrathecal injection, which persisted 70 min | Yes | No | Resolved spontaneously |
| Nadkarni and Tondare (11) | 45 years | Female | No | Abdominal hysterectomy | 5% lidocaine 1.5 ml | Bilateral myoclonus of the abdomen, low back, thighs, and legs about 2 h after intrathecal injection | UC | Sedation | Resolved completely |
| Fox et al. (10) | 57 years | Female | Nephrectomy | Ureterostomy | Tetracaine 14 mg | Slight twitching around the right knee 5 h after surgery, followed by strong myoclonus on the thigh and knee, which persisted several hours | UC | Sedation | Resolved completely |

UC, unclear; B, bupivacaine; S, sufentanil; F, fentanyl; M, morphine; EEG, electroencephalogram; POD, postoperative day.

TABLE 2 Summary of the published cases with myoclonus after spinal anesthesia.

| Heading | Subgroup | Number (%) | Heading | Subgroup | Number (%) |
|------------------|-------------------------|---------------|------------------------------------|----------|------------|
| Age | ≥65 years | 9 (29) | Gender | Female | 22 (71) |
| | ≥18 years and <65 years | 20 (65) | | Male | 8 (23) |
| | <18 years | 1 (3) | - | Unclear | 1 (3) |
| | Unclear | 1 (3) | Preoperative neurological diseases | Yes | 2 (6) |
| Type of surgery | Cesarean | 7 (23) | - | No | 21 (68) |
| | Urinary | 7 (23) | | Unclear | 8 (26) |
| | Abdominal | 5 (16) | Abnormal EEG | Yes | 2 (6) |
| Local anesthetic | Orthopedic | 7 (23) | | No | 7 (23) |
| | Others | Others 3 (10) | | Unclear | 22 (71) |
| | Unclear | 2 (6) | Time of neurological symptom | Quick | 8 (23) |
| | Bupivacaine | 26 (84) | - | Delayed | 22 (71) |
| | Levobupivacaine | 1 (3) | - | Unclear | 1 (3) |
| | Ropivacaine | 0 (0) | Degree of myoclonus | Mild | 20 (64) |
| | Lidocaine | 1 (3) | - | Moderate | 4 (13) |
| | Tetracaine | 2 (6) | | Severe | 4 (13) |
| | Dibucaine 1 (3) | | | Unclear | 3 (10) |

EEG, electroencephalogram. Quick myoclonus was categorized as those occurred within 10 min or described as soon after intrathecal injection. Delayed myoclonus was categorized as those occurred more than 30 min after intrathecal injection.

Importantly, the time of the CNS toxicity development after spinal anesthesia was delayed (occurred more than 30 min after intrathecal injection) in 71% of cases (Table 2). Therefore, CNS toxicity following spinal anesthesia can be fatal and delayed, which should be sustained care even if the patient leaves the operation room.

toxicity, which may be underestimated and should be vigilantly cared for in clinical settings.

Conclusion

Intrathecal administration of a low-dose LA, especially bupivacaine, can result in delayed, lethal, and unpredictable CNS

Data availability statement

The original contributions presented in the study are included in the article/Supplementary Material, further inquiries can be directed to the corresponding authors.

Ethics statement

Ethical approval was not required for the study involving humans in accordance with the local legislation and institutional requirements. Written informed consent to participate in this study was not required from the participants or the participants' legal guardians/next of kin in accordance with the national legislation and the institutional requirements. Written informed consent was obtained from the individual(s) for the publication of any potentially identifiable images or data included in this article.

Author contributions

WS: Conceptualization, Writing – original draft. HZ: Conceptualization, Writing – original draft. XL: Writing – original draft, Data curation. CY: Data curation, Writing – original draft. YZ: Writing – original draft, Formal Analysis. YL: Conceptualization, Writing – review & editing. BC: Conceptualization, Writing – review & editing, Funding acquisition.

Funding

The author(s) declare financial support was received for the research, authorship, and/or publication of this article.

This work is supported by the Grant [2021]24 from the Kuanren Talents Program of the Second Affiliated Hospital of

References

1. Jacob M, Tavares J, Portela I, Ruivo E, Lares A. Patient safety: which drug caused the seizure? *Anesth Analg.* (2021) 133(3 Suppl 2):1635.

2. Vanmarcke A, Lormans P, Vandewaeter C. Status epilepticus following intrathecal administration of bupivacaine: a case report. J Investig Med High Impact Case Rep. (2022) 10:23247096221090841. doi: 10.1177/23247096221090841

3. El-Boghdadly K, Pawa A, Chin KJ. Local anesthetic systemic toxicity: current perspectives. *Local Reg Anesth.* (2018) 11:35–44. doi: 10.2147/lra.S154512

4. Lev A, Korn-Lubezki I, Steiner-Birmanns B, Samueloff A, Gozal Y, Ioscovich A. Prolonged propriospinal myoclonus following spinal anesthesia for cesarean section: case report and literature review. *Arch Gynecol Obstet.* (2012) 286(1):271–2. doi: 10. 1007/s00404-012-2246-1

5. Pradhan V, Robson E. Propriospinal myoclonus following neuraxial anaesthesia during elective caesarean section. *Int J Obstet Anesth.* (2022) 50:54. doi: 10.1016/j. ijoa.2022.103394

6. Sieffien W, Peng P, Dinsmore M. Spinal myoclonus following spinal anaesthesia in a patient with restless legs syndrome. *Anaesth Rep.* (2021) 9(1):73–5. doi: 10.1002/anr3.12113

7. Naguib M, Magboul MM, Samarkandi AH, Attia M. Adverse effects and drug interactions associated with local and regional anaesthesia. *Drug Saf.* (1998) 18 (4):221–50. doi: 10.2165/0002018-199818040-00001

8. Munson ES, Tucker WK, Ausinsch B, Malagodi MH. Etidocaine, bupivacaine, and lidocaine seizure thresholds in monkeys. *Anesthesiology*. (1975) 42(4):471-8. doi: 10.1097/00000542-197504000-00018

9. Chen IC, Lin CS, Chou HM, Peng TH, Liu CH, Wang CF, et al. Unexpected recurrent seizures following repeated spinal injections of tetracaine—a case report. *Acta Anaesthesiol Sin.* (2000) 38(2):103–6.

10. Fox EJ, Villanueva R, Schutta HS. Myoclonus following spinal anesthesia. Neurology. (1979) 29(3):379-80. doi: 10.1212/wnl.29.3.379

Chongqing Medical University, and the Young and Middle-aged Outstanding Medical Team of Chongqing.

Conflict of interest

The authors declare that the research was conducted in the absence of any commercial or financial relationships that could be construed as a potential conflict of interest.

Publisher's note

All claims expressed in this article are solely those of the authors and do not necessarily represent those of their affiliated organizations, or those of the publisher, the editors and the reviewers. Any product that may be evaluated in this article, or claim that may be made by its manufacturer, is not guaranteed or endorsed by the publisher.

Supplementary material

The Supplementary Material for this article can be found online at: https://www.frontiersin.org/articles/10.3389/fanes.2023. 1298806/full#supplementary-material

SUPPLEMENTARY VIDEO S1 Representative symptom of myoclonus in this case.

11. Nadkarni AV, Tondare AS. Localized clonic convulsions after spinal anesthesia with lidocaine and epinephrine. *Anesth Analg.* (1982) 61(11):945–7. doi: 10.1213/00000539-198211000-00011

12. Watanabe S, Sakai K, Ono Y, Seino H, Naito H. Alternating periodic leg movement induced by spinal anesthesia in an elderly male. *Anesth Analg.* (1987) 66 (10):1031–2. doi: 10.1213/0000539-198710000-00024

13. Celik Y, Bekir Demirel C, Karaca S, Kose Y. Transient segmental spinal myoclonus due to spinal anaesthesia with bupivacaine. J Postgrad Med. (2003) 49(3):286.

14. Batra YK, Rajeev S, Lokesh VC, Rao KLN. Spinal myoclonus associated with intrathecal bupivacaine and fentanyl in an infant. *Can J Anaesth.* (2007) 54 (7):587-8. doi: 10.1007/bf03022328

15. Alfa JA, Bamgbade OA. Acute myoclonus following spinal anaesthesia. *Eur J Anaesthesiol.* (2008) 25(3):256–7. doi: 10.1017/s0265021507002578

16. Kim KM, Yoon JS, Cho HS, Gwak MS. Spinal myoclonus on upper extremities following spinal anesthesia A case report. *Korean J Anesthesiol.* (2008) 55(1):107–10. doi: 10.4097/kjae.2008.55.1.107

17. Lee SK, Shin JW, Im JS, Kim YM, Park JH, Choi H, et al. Myoclonus following spinal anesthesia with hyperbaric bupivacaine. *Korean J Anesthesiol.* (2008) 54 (2):201–3. doi: 10.4097/kjae.2008.54.2.201

18. Lin CS, Wei-Hung C, Lee YW. Transient spinal myoclonus after spinal anaesthesia with bupivacaine in the perioperation period. *Anaesthesist.* (2008) 57 (5):518. doi: 10.1007/s00101-008-1362-6

19. Bamgbade OA, Alfa JA, Khalaf WM, Zuokumor AP. Central neuraxial anaesthesia presenting with spinal myoclonus in the perioperative period: a case series. J Med Case Rep. (2009) 3:7293. doi: 10.4076/1752-1947-3-7293

20. Galante D. An unusual cause of seizures during subarachnoid anesthesia in a patient undergoing transurethral resection of the prostate: a case report. *Minerva Anestesiol.* (2009) 75(4):221–3.

21. Lee JJ, Hwang SM, Lee JS, Jang JS, Lim S-Y, Hong SJ. Recurrent spinal myoclonus after two episodes of spinal anesthesia at a 1-year interval—a case report. *Korean J Anesthesiol.* (2010) 59(Suppl):S62–64. doi: 10.4097/kjae.2010. 59.S.S62

22. Zamidei L, Bandini M, Michelagnoli G, Campostrini R, Consales G. Propriospinal myoclonus following intrathecal bupivacaine in hip surgery: a case report. *Minerva Anestesiol.* (2010) 76(4):290–3.

23. Abrão J, Bianco Mde P, Roma W, Krippa JE, Hallak JE. Spinal myoclonus after subarachnoid anesthesia with bupivacaine. *Rev Bras Anestesiol.* (2011) 61(5):619–23. 339–640. doi: 10.1016/s0034-7094(11)70073-3

24. Kim HJ, Kwon M-Y, Kang H-J, Koo MS, Park J, Lee MA. Generalized tonicclonic seizure following spinal anesthesia for cesarean section with bupivacaine—a case report. *Anesth Pain Med.* (2011) 6(4):393–6.

25. Nakamoto T, Hirota K, Iwai T, Shingu K. Complete resolution of myoclonuslike involuntary movements under subarachnoid block after midazolam administration in a patient undergoing cesarean section -a case report. *Korean J Anesthesiol.* (2015) 68 (2):193–5. doi: 10.4097/kjae.2015.68.2.193

26. Kösem B, Kılınç H. An unusual complication of anesthesia: unilateral spinal myoclonus. Agri. (2017) 29(2):90-1. doi: 10.5505/agri.2016.92053

27. McFadzean WJM, Holopherne-Doran D. Myoclonus and hypersensitivity of the tail following intrathecal administration of morphine and bupivacaine in a cat. *Vet Anaesth Analg.* (2018) 45(2):238–9. doi: 10.1016/j.vaa. 2017.09.038

28. Shiratori T, Hotta K, Satoh M, Kondo N, Ikeda J, Sasao S. A case of spinal myoclonus in a patient with elective cesarean section. *JA Clin Rep.* (2018) 4(1):47. doi: 10.1186/s40981-018-0182-1

29. Tajima M, Moriwaki K, Hashimoto K, Fujii K, Shiroyama K, Sanuki M, et al. Transient spinal segmental myoclonus during neuraxial anesthesia: a report of two cases. *Anesth Resusc.* (2019) 55(1):35–8.

30. Silva RM, Morais IG, Almeida AV, Pereira OM, Silva AM, Sa EC. Spinal myoclonus: is it an anesthetic mystery? *Rev Esp Anestesiol Reanim.* (2020) 67 (2):108–11. doi: 10.1016/j.redar.2019.08.001

31. Shaikh M, Ahmed J, Shaikh K, Khan S, Mmeon GN. Spinal myoclonus after subarachnoid block: a case report. *Pak J Med Health Sci.* (2021) 15(12):3353–4. doi: 10. 53350/pjmhs2115123353

32. Patel AK, Verma N. Status epilepticus following intrathecal administration of 0.5% heavy bupivacaine: a case report. *NeuroQuantology.* (2022) 20(19):2012–6. doi: 10.48047/nq.2022.20.19.NQ99173

33. Cenani A. A case of myoclonus in a cat after intrathecal injection of bupivacaine and morphine. J Am Vet Med Assoc. (2023) 261(10):1555–7. doi: 10.2460/javma.23.05.0277

34. Zhang Q, Xia LY, Liang WD, Rao DY, Zhu PP, Huang KN, et al. Intrathecal dexmedetomidine combined with ropivacaine in cesarean section: a prospective randomized double-blind controlled study. *Front Med (Lausanne)*. (2022) 9:922611. doi: 10.3389/fmed.2022.922611

35. Shiratori T, Hotta K, Satoh M. Spinal myoclonus following neuraxial anesthesia: a literature review. J Anesth. (2019) 33(1):140–7. doi: 10.1007/s00540-018-02607-z