Check for updates

OPEN ACCESS

EDITED BY Nicolas Perez-Fernandez, University of Navarra Clinic, Spain

REVIEWED BY Marcos Rossi-Izquierdo, Lucus Augusti University Hospital, Spain Sun-Uk Lee, Korea University Medical Center, Republic of Korea Fernando Gananca, Federal University of São Paulo, Brazil

*CORRESPONDENCE Lisa van Stiphout ⊠ lisa.van.stiphout@mumc.nl

RECEIVED 06 October 2023 ACCEPTED 29 November 2023 PUBLISHED 19 December 2023

CITATION

van Stiphout L, Szmulewicz DJ, Guinand N, Fornos AP, Van Rompaey V and van de Berg R (2023) Bilateral vestibulopathy: a clinical update and proposed diagnostic algorithm. *Front. Neurol.* 14:1308485. doi: 10.3389/fneur.2023.1308485

COPYRIGHT

© 2023 van Stiphout, Szmulewicz, Guinand, Fornos, Van Rompaey and van de Berg. This is an open-access article distributed under the terms of the Creative Commons Attribution License (CC BY). The use, distribution or reproduction in other forums is permitted, provided the original author(s) and the copyright owner(s) are credited and that the original publication in this journal is cited, in accordance with accepted academic practice. No use, distribution or reproduction is permitted which does not comply with these terms.

Bilateral vestibulopathy: a clinical update and proposed diagnostic algorithm

Lisa van Stiphout^{1*}, David J. Szmulewicz^{2,3}, Nils Guinand⁴, Angélica Pérez Fornos⁴, Vincent Van Rompaey^{5,6} and Raymond van de Berg¹

¹Department of Otorhinolaryngology and Head and Neck Surgery, Division of Balance Disorders, School for Mental Health and Neuroscience, Maastricht University Medical Center, Maastricht, Netherlands, ²Royal Victorian Eye and Ear Hospital, University of Melbourne, Melbourne, VIC, Australia, ³Bionics Institute, Melbourne, VIC, Australia, ⁴Service of Otorhinolaryngology Head and Neck Surgery, Department of Clinical Neurosciences, Geneva University Hospitals, Geneva, Switzerland, ⁵Department of Otorhinolaryngology, Head and Neck Surgery, Antwerp University Hospital, Antwerp, Belgium, ⁶Faculty of Medicine and Health Sciences, University of Antwerp, Antwerp, Belgium

Bilateral vestibulopathy (BVP) is characterized by its heterogeneous and chronic nature with various clinical presentations and multiple etiologies. This current narrative review reflects on the main insights and developments regarding clinical presentation. In addition, it proposes a new diagnostic algorithm, and describes available and potential future therapeutic modalities.

KEYWORDS

bilateral vestibulopathy, clinical update, diagnostic algorithm, diagnosis, review, vestibular impairment, vestibulopathy

1 Background

Bilateral vestibulopathy (BVP) was first described in 1936 in patients with Menière's disease who had been managed with bilateral vestibular neurectomy (1, 2). BVP has also been known as Dandy syndrome (after the neurosurgeon who performed 907 vestibular neurectomies), bilateral vestibular hypofunction, bilateral vestibular impairment, bilateral vestibular areflexia and bilateral vestibular loss (3-5). The Consensus document of the Classification Committee of the Bárány Society (2017) recommends "bilateral vestibulopathy" as the preferred term (6). As the variation in the terms for BVP imply, it is defined by a bilaterally reduced or absent function of the vestibular end organs and/or nerves, ganglia, the vestibular root entry zone and/or the brain, which negatively impacts vestibular functioning resulting in symptoms of impaired gaze stabilization and imbalance (7). The reported prevalence varies from 28 to 81 per 100,000 people. However, this is believed to be a significant under estimation based on misdiagnosis (8-12). This is partly caused by the heterogeneous presentation of the disorder, with its various clinical characteristics and multiple etiologies (5, 7, 13, 14). BVP negatively impacts quality of life and the socio-economic burden of BVP is substantial, due to work-related disability and health service utilization (8, 15-17). Here we offer an evidence-based approach for the clinician in approaching the patient with a potential BVP.

2 Clinical characteristics

2.1 Etiology

BVP may be the result of over 20 different etiologies (Table 1) (7). Nonetheless, the reported percentages of idiopathic BVP vary between 20 and 75% (7, 14, 19-21). The more common causes of BVP are genetic disorders (e.g., DFNA9), ototoxicity exposure (e.g., aminoglycosides antibiotics, chemotherapy), and infectious causes (e.g., meningitis). Less frequently, BVP may be caused by bilateral Menière's Disease, trauma, auto-immune disease [e.g., Cogan's syndrome, Autoimmune Inner Ear Disease (AIED)], and neurodegenerative disorders [e.g., Cerebellar Ataxia with Neuronopathy and Vestibular Areflexia Syndrome (CANVAS)] (19, 22, 23). BVP may also be a component of peripheral neuropathy [e.g., Chronic Inflammatory Demyelinating Polyradiculoneuropathy (CIDP) and Charcot-Marie Tooth (CMT) disease], congenital syndromes (e.g., Usher and Turner syndromes) and Wernicke's encephalopathy (19, 24). Furthermore, an association between vestibular migraine and the development of BVP has been described (7, 25). Largely depending on etiology, BVP can have a rapid or slowly progressive onset (mostly due to ototoxicity and genetic causes respectively). BVP can also develop following recurrent episodes of vertigo, as is particularly seen in patients with bilateral (sequential or consecutive) Menière's Disease (7).

2.2 Symptoms

Two of the main physical symptoms of BVP are movementinduced blurred vision (oscillopsia) and unsteadiness when walking or standing which often worsens on uneven ground or in darkness. These symptoms are primarily due to impaired vestibular-ocular and

TABLE 1	Etiologies	of bilateral	vestibulopath	y (<mark>18</mark> ,	19).
---------	------------	--------------	---------------	-----------------------	--------------

vestibular-spinal reflexes (6). Furthermore, BVP may be associated with cognitive and emotional symptoms such as difficulties with performing dual tasks, impaired concentration, forgetfulness, reduced spatial orientation, anxiety, anger, and sadness (26–29).

Neither vertigo nor abnormal nystagmus are typical symptoms of BVP as both are generally related to an acute asymmetry in vestibular function (i.e., an acute unilateral vestibulopathy) and are in general not caused by a symmetrical decrease in vestibular function (30). The exception here is bilateral sequential vestibulo-ocular reflex (VOR) reduction. In other words, vertigo and nystagmus can be related to the underlying etiology of BVP (e.g., Menière's disease), but are generally not a sign of BVP itself.

In particular the unsteadiness can be difficult to recognize as balance control is a multisensory process (31-33). Compensation via sensory reweighting plays a key role in attempted recovery from BVP. In this process, the remaining senses such as vision, somatosensory input (e.g., pressure perception) and proprioception are preferentially utilized (34). As a result of sensory reweighting, many spatiotemporal gait parameters do not differ between BVP patients and healthy controls at their preferred walking speed. However, BVP patients do tend to walk with an increased cadence (35). When testing gait at fixed walking speeds, gait parameters such as step length and step width variability differ significantly to those of healthy controls (33). Sensory reweighting also explains why certain complaints worsen in situations where other sensory inputs are less effective, such as worsening of unsteadiness in poorly lit environments. This phenomenon offers a partial explanation for the higher incidence of falls and severe fall-related injuries in the BVP population (18, 36-38). In addition, loss of somatosensory input (in particular from the soles of the feet) also increases unsteadiness and is a proven risk factor for falls in BVP patients (39). Other risk factors for falls include advanced age, a decline in cognitive resources and having a sedentary lifestyle (38).

Idiopathic			
Genetic	DFNA9, DFNA11, DFNA15, DFNB4, mutation chromosome 5q, 6q, 11q, 22q Muckle Wells (NLPR3)		
Toxic/metabolic	Antibiotics (particularly aminoglycosides), furosemide, amiodarone, aspirin, chemotherapeutics (e.g., cisplatin), immunotherapy (e.g., immune checkpoint inhibitors), anti-epileptic drugs (particularly aromatic anti-epileptic drugs), alcohol, styrene poisoning, combination non-steroidal anti-inflammatory drugs with penicillin		
Infectious	Meningitis, syphilis, Lyme disease, bilateral vestibular neuritis (Herpes Simplex Virus), Herpes zoster, rubella		
Other ear pathology	Bilateral Menière's disease, otosclerosis, bilateral labyrinthitis, cholesteatoma, vestibular atelectasis, presbyvestibulopathy		
Trauma	Head trauma, iatrogenic (e.g., bilateral Cochlear Implant, local radiotherapy)		
Autoimmune	Cogan's syndome, Susac syndrome, Sarcoïdosis, Granulomatosis with polyangiitis, Sjögren syndrome, inflammatory bowel disease, Behçet's disease, celiac disease, polyarteritis nodosa, antiphospholipid syndrome, Anti-GQ1b antibody syndrome, Autoimmune Inner Ear Disease, other systemic diseases		
Neuropathies	Guillain-Barre Syndrome (GBS), and Chronic Inflammatory Demyelinating Polyradiculoneuropathy (CIDP), Charcot–Marie Tooth (CMT) disease, Fabry's disease		
Neurodegenerative	CANVAS, Friedreich Ataxia, multiple system atrophy, SCA3, SCA6, SCA27B,		
Congenital/syndromal	Usher, Turner, enlarged vestibular aqueduct syndrome, Alport syndrome, coloboma-heart-atresia-retarded-genital-ear (CHARGE) syndrome		
Vascular	Vertebrobasilar dolichoectasia		
Tumors	Bilateral vestibular schwannoma, Neurofibromatosis type 2, metastasis, lymphoma		
Other	Auditory neuropathy spectrum disorders, superficial siderosis, hypothyroidism, vitamin B12 deficiency, folate deficiency, vestibular migraine, Wernicke's encephalopathy.		

Due to the absence of standardized and validated Patient Reported Outcome Measures (PROMs) capable of capturing the subjective severity and burden of the complete spectrum of BVP symptoms, the Bilateral Vestibulopathy Questionnaire (BVQ) was recently developed. The BVQ serves as a comprehensive tool for assessing the spectrum of BVP symptoms and its impact on daily life, in order to quantify treatment efficacy and improve clinical decision making (40, 41).

3 Physical examination and laboratory assessment

Physical and laboratory assessment in BVP patients mainly focuses on two aspects: (1) identifying the presence or absence of central vestibular signs (e.g., gaze evoked nystagmus, downbeat nystagmus, dysmetria, etc.), and (2) confirming BVP.

3.1 Physical examination

In identifying central vestibular signs, it is advised to perform cerebellar testing, including oculomotor examination, evaluation of coordination (e.g., finger-to-nose test for identifying dysmetria, rapid alternating movements for identifying dysdiadochokinesia) and evaluation of gait and posture. As abnormalities in oculomotor functioning may be the first signs of central pathology, oculomotor examination should always be performed (42). The Head Impulse Test (HIT) is sensitive in identification of severe BVP, particularly when performed by an expert (43). However, false-negative results may be found in the presence of covert saccades, mild BVP and when the HIT is performed by less experienced clinicians (5, 43, 44). Another key oculomotor test is the visually enhanced VOR (VVOR), which is specific for the combination of BVP and cerebellar impairment. The VVOR is performed by turning a patient's head slowly side-to-side while the patient fixates at an earth-fixed target (e.g., the clinicians nose). The VVOR is abnormal in case the ensuing eye movements are broken-up or saccadic, rather than smooth. The VVOR is a simple, brief and reproducible bedside test (45). In addition to oculomotor examination and the HIT, Romberg's test (including Romberg in tandem or Romberg on foam rubber) and evaluation for neuropathy is recommended (39, 46, 47).

3.2 Laboratory assessment

The Consensus document of the Classification Committee of the Bárány Society describes the diagnostic criteria for BVP as summarized in Table 2 (6). Regarding the three objective VOR test measurements (Table 2, part C), both caloric testing and horizontal vHIT appear to be more sensitive for detecting impairment of vestibular function than the torsion swing test (rotatory chair testing). The latter proved to be most sensitive in measuring residual vestibular function (19). When performing the vHIT, it is important to be aware that the sensitivity may depend on the type of device used, as vHIT systems are not yet standardized across different manufacturers (48). In addition to the HIT, the Suppression Head Impulse Paradigm (SHIMP) was introduced as a diagnostic tool for identifying VOR alterations in BVP patients. The advantage of SHIMP is that it TABLE 2 Diagnostic criteria for bilateral vestibulopathy, as described by the Bárány Society (6).

A. Chronic vestibular syndrome with the	1 Unsteadiness when walking or standing plus at least one of 2 or 3			
following symptoms	2 Movement-induced blurred vision or oscillopsia during walking or quick head/body movements and/or			
	3 Worsening of unsteadiness in darkness and/or on uneven ground			
B. No symptoms while sitting or lying down under static conditions				
C. Bilaterally reduced or absent angular VOR	- Bilaterally pathological horizontal angular VOR gain <0.6, measured by the video-HIT or scleral-coil technique and/or			
function documented by	- Reduced caloric response (sum of bithermal max. Peak SPV on each side <6°/sec) and/or			
	 Reduced horizontal angular VOR gain <0.1 upon sinusoidal stimulation on a rotatory chair (0.1 Hz, Vmax = 50°/sec) and a phase lead >68 degrees (time constant <5sec). 			
D. Not better accounted for by another disease				

significantly reduces covert saccades (49, 50), which might allow for more reliable VOR gain calculation. However, a recent study in BVP patients showed that the clinical benefit of SHIMP compared to HIT was marginal, given that both paradigms successfully detected BVP in the majority of patients (93%) (50). Despite the comparable diagnostic capabilities of SHIMP and HIT, the former, characterized as a 'covert saccade killer', may serve as a viable alternative in clinical settings where access to a vHIT-system is unavailable (50). In order to facilitate the most efficient diagnostic workflow, it is worth considering to first perform vHIT (due to the lower patient burden), followed by caloric testing, before performing the torsion swing test. In this way, the test battery can be discontinued as soon as the patient meets one of the diagnostic test criteria.

Other possible vestibular function measurements are cervical and ocular Vestibular Evoked Myogenic Potentials (c- and oVEMPs). However, various studies have found a high degree of variability in VEMP responses within BVP populations, and more importantly, there remains a lack of certainty regarding whether isolated bilateral impairment of both otolith organs causes significant disability (19, 51, 52). Therefore, c- and oVEMPs are as yet not included in the Bárány diagnostic criteria as a definite stand-alone diagnostic modality in BVP.

Several outcome measures are available for quantifying the functional manifestations of BVP. The functional HIT (fHIT) proved to be a feasible test for evaluating oscillopsia by testing the Dynamic Visual Acuity (DVA) (53). Another assessment complementary to the fHIT, is testing the DVA while walking on a treadmill, which is strongly related to activities of daily living and therefore has significant ecological validity (54, 55). Unfortunately, the DVA while walking on a treadmill cannot always be performed in elderly patients, as increased age in combination with BVP leads to a higher drop out rate during test performance (54). Lastly, the vestibular system contributes to detecting self-motion. Earlier research showed that self-motion perception is significantly decreased in patients with BVP compared to control subjects, and therefore self-motion perception could also be considered as a functional outcome measure in the future (56–58).

4 Proposal of a diagnostic algorithm for BVP

Establishing the diagnosis of BVP is often delayed. To facilitate a prompt, accurate and robust diagnostic process, a new protocol has been proposed based on the current knowledge summarized in this narrative review (Figure 1). The diagnostic process for vestibular disorders starts with an adequate medical history. A tool for improving history taking is the 4-step approach which focuses on: (1) potential attacks of vertigo and/or dizziness, (2) potential chronic vestibular symptoms, (3) any additional functional, psychological or psychiatric co-morbidities, and taken together leading to (4) a comprehensive differential diagnosis (59). Regarding episodes of vertigo or dizziness attacks in the context of BVP principally depends on etiology (e.g., positive history taking for experiencing vertigo attacks in a patient with bilateral Menière's Disease). Chronic symptoms are however always present in BVP and can be summarized according to the DISCOHAT acronym (worsening of symptoms in Darkness and/or uneven ground, Imbalance, Supermarket effect, Cognitive complaints, Oscillopsia, Head movements worsen symptoms, Autonomic complaints, and Tiredness), with a particular focus on imbalance/ unsteadiness and oscillopsia (60).

In every patient with a positive history for imbalance/unsteadiness and/or oscillopsia without any other neurological symptoms (e.g., dysarthria, dysmetria, dysesthesia), a thorough physical examination focused on oculomotor testing, HIT, cerebellar testing, and testing for neuropathy is indicated. This is all necessary in order to identify patients with combined peripheral and central neurological disorders such as CANVAS or the recently described Spinocerebellar Ataxia Type 27B (SCA27B) (7, 61). Oculomotor abnormalities such as broken-up visual pursuit, gaze-evoked nystagmus and abnormal saccades to target, point to pathology of the cerebellum and its connections (62). In addition to oculomotor signs, other localizing abnormalities observed during examination include cerebellar dysarthria, often described as 'slurred' or 'drunken' speech, as well as limb ataxia, such as the presence of an intention tremor during the finger-to-nose test. These clinical manifestations are frequently encountered in cases of cerebellar impairment (63).

In addition to the physical examination, at least one vestibular laboratory examination to objectify the vestibular function must be performed, preferably by means of a vHIT or caloric test (5). vHIT is favored over HIT as it provides a calculated VOR gain and recognizes the influence of covert saccades and other eye movement abnormalities (5). Regarding caloric testing, it is important to irrigate with at least 250 mL of water for a duration of 30s for both cold (30°C) and warm (44°C) irrigations with a 5-min stimulus interval between irrigations. Furthermore, it is necessary to not only look for a potential asymmetry (%) but also evaluate absolute caloric values (°/sec). The torsion swing test is less suitable to use as a single diagnostic tool since it appears to be less sensitive for detecting vestibular impairment as compared to vHIT and the caloric test (7, 19). Therefore, the torsion swing test is not included in the diagnostic algorithm.

Where history, physical examination and vestibular function tests lead to a BVP diagnosis without neurological involvement, the next step is attempting to identify the etiology (Figure 1, lower left side of the flow chart). Important information includes past medical history (e.g., surgery, auto-immunity, infectious diseases such as Lyme disease or syphilis), family history (genetic disorders), use of medication (ototoxicity), subjective hearing loss and auto-immune symptoms (including those of inflammatory eye disease and fluctuating hearing loss). Where a treatable etiology is identified (e.g., autoimmune or infectious disease), then this obviously becomes the clinical priority. Where the etiology remains idiopathic, a one-time contrast-enhanced MRI of the posterior fossa is advised because of the relatively high

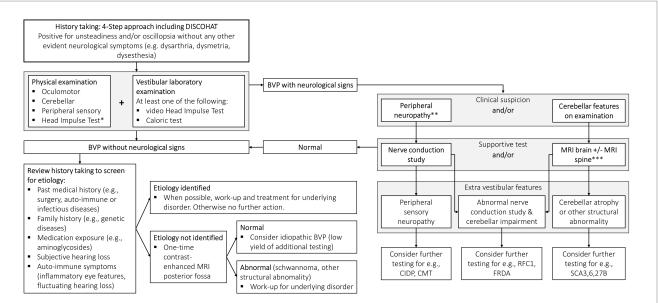

FIGURE 1

A new diagnostic protocol for bilateral vestibulopathy (BVP). The 4-step approach is discussed elaborately elsewhere (59). DISCOHAT = the acronym of 'Darkness worsens symptoms, Imbalance, Supermarket effect, Cognitive complaints, Oscillopsia, Head movements worsen symptoms, Autonomic complaints, Tiredness'. *Be aware that the presence of covert saccades, mild BVP and HIT by nonexperts can result in false-negative results. **Suspected based on sensory examination findings and/or imbalance out of proportion to isolated BVP. ***MRI abnormalities are not required as clinical signs, e.g., oculomotor abnormalities, may precede MRI cerebellar changes. yield of positive findings (e.g., vestibular schwannoma). Contrastenhanced MRI scans are preferred over non-contrast MRI scans as they increase the detection rate of small schwannomas, particularly intralabyrinthine ones, which may be missed by radiologists who are less familiar with intralabyrinthine pathology (64). Blood tests are not routinely advised because of the low yield (7).

Where history, physical examination, and vestibular function tests lead to a BVP diagnosis in combination with neurological signs, the next step is the evaluation of peripheral sensory neuropathy and/or cerebellar features by performing clinical tests such as a nerve conduction study and/or a MRI scan (Figure 1, right side of the flow chart).

Regarding peripheral neuropathy, studies show that up to 53 percent of patients with a peripheral neuropathy also suffer from vestibular hypofunction (65). Conditions where this combination is include Inflammatory seen, Chronic Demyelinating Polyradiculoneuropathy (CIDP), Charcot-Marie Tooth (CMT) disease, Guillain-Barre Syndrome (GBS), neurosarcoidosis and other inflammatory and inherited diseases (noting that diseases such as GBS, CIDP and neurosarcoidosis require treatment which may be lifesaving) (66-71). Therefore, further testing for, e.g., CIDP and CMT needs to be considered in cases of bilateral vestibulopathy accompanied by abnormal nerve conduction studies indicating a peripheral sensory neuropathy.

Regarding cerebellar features, BVP is increasingly identified as an extracerebellar feature of the many cerebellar ataxias, including the most common sporadic and inherited diseases such as idiopathic lateonset cerebellar ataxia (ILOCA), idiopathic Cerebellar Ataxia with Bilateral Vestibulopathy (iCABV), spinocerebellar ataxia (SCA) 3 and 6, Friedreich ataxia (FRDA), Cerebellar Ataxia, Neuronopathy, Vestibular Areflexia syndrome (CANVAS)/RFC1-related disease, and most recently SCA27B (FGF14 GAA expansion) (23, 61, 72-76). Where cerebellar signs on examination, or MRI changes such as atrophy are found (with or without sensory peripheral neuropathy), further testing for the above-mentioned etiologies is advised. It is important to bear in mind that cerebellar signs on examination (particularly oculomotor abnormalities) may be seen well before MRI changes are found. In other words, the normal appearance of the cerebellum on MRI scanning does not exclude cerebellar impairment, especially in the earlier stages of cerebellar disease (77).

5 Treatment

Unfortunately, to date, the prognosis for recovery of vestibular function is poor (14). Detailed patient counseling and education with a focus on explaining the cause of the symptoms is therefore of great importance.

Vestibular rehabilitation therapy remains the mainstay of treatment for vestibular hypofunction. Exercise-based vestibular rehabilitation is aimed at (1) adaptation and (2) substitution. Adaptation is the process by which the gain of the vestibular reflexes are increased, while substitution (or sensory reweighting) involves strategies to utilize alternate modalities in place of the vestibular hypofunction (78). The reported efficacy of vestibular rehabilitation in BVP differs. Two independent systematic reviews found moderate to strong evidence supporting the utility of vestibular rehabilitation

in BVP in improving gaze and postural stability and improving overall functional status (79, 80). Additionally, vestibular rehabilitation was found to significantly reduce the number of falls in patients with combined BVP and cerebellar impairment (81). Sensory reweighting (substitution) is however limited since other somatosensory systems cannot fully compensate for the elaborate function of the vestibular system. In particular, the somatosensory system is not able to respond as rapidly as the VOR, the vestibulospinal reflex, and the vestibulo-collic reflex. As a result, the balance system as a whole lacks the speed and automatism provided by an intact vestibular system (82). In other words, a BVP patient is less able to reflexively react to balance perturbations. Sensory substitution devices aim to substitute the loss of vestibular input by administering tactile or auditory stimulation which may result in some degree of improvement in balance control (83-85). However, it is important to note that these devices are unable to replace the rapid vestibular reflexes.

Other therapeutic approaches, such as noisy galvanic vestibular stimulation, aim to enhance the residual vestibular function. Previous studies indicated that noisy galvanic vestibular stimulation improves postural and gait stability in patients with BVP (86–88). This treatment strategy will probably offer the most benefit in patients with residual vestibular function (e.g., similar to the functionality of hearing aids: hearing aids can augment the hearing performance only in the presence of residual hearing).

An artificial balance organ, the vestibular implant, directly stimulates the peripheral vestibular nerve and therefore does not depend on the presence of residual vestibular function (89, 90). Vestibular implant research to date demonstrated partial recovery of the VOR and the vestibulo-collic reflex, and hence, rapid vestibular responses are achievable (89, 91–93). This approach appears promising since the functional improvements closely match the expectations of BVP patients regarding vestibular implant treatment (94, 95).

6 Conclusion

The knowledge of BVP has grown expansively since its first description in 1936. The proposed diagnostic algorithm facilitates in-clinic assessment and diagnosis. In addition to the vestibular rehabilitation, therapeutic modalities currently under development hold significant promise.

Author contributions

LS: Conceptualization, Methodology, Writing – original draft, Writing – review & editing. DS: Writing – review & editing. NG: Writing – review & editing. AF: Writing – review & editing. VR: Writing – review & editing. RB: Conceptualization, Methodology, Supervision, Writing – review & editing.

Funding

The author(s) declare that no financial support was received for the research, authorship, and/or publication of this article.

Conflict of interest

The authors declare that the research was conducted in the absence of any commercial or financial relationships that could be construed as a potential conflict of interest.

The author(s) declared that they were an editorial board member of Frontiers, at the time of submission. This had no impact on the peer review process and the final decision.

References

1. Dandy WE. The surgical treatment of Meniere'disease. *Surg Gynecol Obser.* (1941) 72:421–5.

2. Ward BK, Tarnutzer AA. Editorial: bilateral Vestibulopathy - current knowledge and future directions to improve its diagnosis and treatment. *Front Neurol.* (2018) 9:762–2. doi: 10.3389/fneur.2018.00762

3. Alarcón AV, Hidalgo LO, Arévalo RJ, Diaz MP. Labyrinthectomy and vestibular Neurectomy for intractable vertiginous symptoms. *Int Arch Otorhinolaryngol.* (2017) 21:184–90. doi: 10.1055/s-0037-1599242

4. Hain TC, Cherchi M, Yacovino DA. Bilateral vestibular loss. Semin Neurol. (2013) 33:195–203. doi: 10.1055/s-0033-1354597

5. van de Berg R, van Tilburg M, Kingma H. Bilateral vestibular hypofunction: challenges in establishing the diagnosis in adults. *ORL J Otorhinolaryngol Relat Spec.* (2015) 77:197–218. doi: 10.1159/000433549

6. Strupp M, Kim JS, Murofushi T, Straumann D, Jen JC, Rosengren SM, et al. Bilateral vestibulopathy: diagnostic criteria consensus document of the classification Committee of the Barany Society. *J Vestib Res.* (2017) 27:177–89. doi: 10.3233/VES-170619

7. Lucieer F, Vonk P, Guinand N, Stokroos R, Kingma H, van de Berg R. Bilateral vestibular hypofunction: insights in etiologies, clinical subtypes, and diagnostics. *Front Neurol.* (2016) 7:26. doi: 10.3389/fneur.2016.00026

8. Guinand N, Boselie F, Guyot JP, Kingma H. Quality of life of patients with bilateral vestibulopathy. *Ann Otol Rhinol Laryngol.* (2012) 121:471–7. doi: 10.1177/000348941212100708

9. Miffon M, Guyot JP. Difficulties faced by patients suffering from Total bilateral vestibular loss. ORL J Otorhinolaryngol Relat Spec. (2015) 77:241–7. doi: 10.1159/000433553

10. Piper KS, Juhl CB, Andersen HE, Christensen J, Søndergaard K. Prevalence of bilateral vestibulopathy among older adults above 65 years on the indication of vestibular impairment and the association with dynamic gait index and dizziness handicap inventory. *Disabil Rehabil.* (2022) 45:1220–8. doi: 10.1080/09638288.2022.2057603

11. Vibert D, Liard P, Häusler R. Bilateral idiopathic loss of peripheral vestibular function with normal hearing. *Acta Otolaryngol.* (1995) 115:611–5. doi: 10.3109/00016489509139375

12. Ward BK, Agrawal Y, Hoffman HJ, Carey JP, Della Santina CC. Prevalence and impact of bilateral vestibular hypofunction: results from the 2008 US National Health Interview Survey. *JAMA Otolaryngol Head Neck Surg.* (2013) 139:803–10. doi: 10.1001/jamaoto.2013.3913

13. Tarnutzer AA, Bockisch CJ, Buffone E, Weber KP. Hierarchical cluster analysis of Semicircular Canal and otolith deficits in bilateral Vestibulopathy. *Front Neurol.* (2018) 9:244. doi: 10.3389/fneur.2018.00244

14. Zingler VC, Weintz E, Jahn K, Huppert D, Cnyrim C, Brandt T, et al. Causative factors, epidemiology, and follow-up of bilateral vestibulopathy. *Ann N Y Acad Sci.* (2009) 1164:505–8. doi: 10.1111/j.1749-6632.2009.03765.x

15. Grill E, Strupp M, Müller M, Jahn K. Health services utilization of patients with vertigo in primary care: a retrospective cohort study. *J Neurol.* (2014) 261:1492–8. doi: 10.1007/s00415-014-7367-y

16. Kovacs E, Wang X, Grill E. Economic burden of vertigo: a systematic review. *Heal Econ Rev.* (2019) 9:1–14. doi: 10.1186/s13561-019-0258-2

17. Wang X, Strobl R, Holle R, Seidl H, Peters A, Grill E. Vertigo and dizziness cause considerable more health care resource use and costs: results from the KORA FF4 study. *J Neurol.* (2019) 266:2120–8. doi: 10.1007/s00415-019-09386-x

18. Dobbels B, Lucieer F, Mertens G, Gilles A, Moyaert J, van de Heyning P, et al. Prospective cohort study on the predictors of fall risk in 119 patients with bilateral vestibulopathy. *PLoS One.* (2020) 15:e0228768. doi: 10.1371/journal.pone. 0228768

19. van Stiphout L, Pleshkov M, Lucieer F, Dobbels B, Mavrodiev V, Guinand N, et al. Patterns of vestibular impairment in bilateral Vestibulopathy and its relation to etiology. *Front Neurol.* (2022) 13:856472. doi: 10.3389/fneur.2022.856472

20. Sun DQ, Ward BK, Semenov YR, Carey JP, Della Santina CC. Bilateral vestibular deficiency: quality of life and economic implications. *JAMA Otolaryngol Head Neck Surg.* (2014) 140:527–34. doi: 10.1001/jamaoto.2014.490

Publisher's note

All claims expressed in this article are solely those of the authors and do not necessarily represent those of their affiliated organizations, or those of the publisher, the editors and the reviewers. Any product that may be evaluated in this article, or claim that may be made by its manufacturer, is not guaranteed or endorsed by the publisher.

21. Tarnutzer AA, Bockisch CJ, Buffone E, Weiler S, Bachmann LM, Weber KP. Disease-specific sparing of the anterior semicircular canals in bilateral vestibulopathy. *Clin Neurophysiol.* (2016) 127:2791–801. doi: 10.1016/j.clinph.2016.05.005

22. Greco A, De Virgilio A, Gallo A, Fusconi M, Ruoppolo G, Turchetta R, et al. Idiopathic bilateral vestibulopathy: an autoimmune disease? *Autoimmun Rev.* (2014) 13:1042–7. doi: 10.1016/j.autrev.2014.08.035

23. Szmulewicz DJ, McLean CA, MacDougall HG, Roberts L, Storey E, Halmagyi GM. CANVAS an update: clinical presentation, investigation and management. *J Vestib Res.* (2014) 24:465–74. doi: 10.3233/ves-140536

24. Kattah JC. Clinical characteristics and etiology of bilateral vestibular loss in a cohort from Central Illinois. *Front Neurol.* (2018) 9:46. doi: 10.3389/fneur.2018.00046

25. Wester JL, Ishiyama A, Ishiyama G. Recurrent vestibular migraine Vertigo attacks associated with the development of profound bilateral Vestibulopathy: a case series. *Otol Neurotol.* (2017) 38:1145–8. doi: 10.1097/mao.000000000001486

26. Brandt T, Schautzer F, Hamilton DA, Brüning R, Markowitsch HJ, Kalla R, et al. Vestibular loss causes hippocampal atrophy and impaired spatial memory in humans. *Brain.* (2005) 128:2732–41. doi: 10.1093/brain/awh617

27. Dobbels B, Mertens G, Gilles A, Claes A, Moyaert J, van de Berg R, et al. Cognitive function in acquired bilateral Vestibulopathy: a cross-sectional study on cognition, hearing, and vestibular loss. *Front Neurosci.* (2019) 13:340. doi: 10.3389/fnins.2019.00340

28. Lucieer F, Duijn S, Van Rompaey V, Perez Fornos A, Guinand N, Guyot JP, et al. Full Spectrum of reported symptoms of bilateral Vestibulopathy needs further investigation-a systematic review. *Front Neurol.* (2018) 9:352. doi: 10.3389/ fneur.2018.00352

29. Schöberl F, Pradhan C, Grosch M, Brendel M, Jostes F, Obermaier K, et al. Bilateral vestibulopathy causes selective deficits in recombining novel routes in real space. *Sci Rep.* (2021) 11:2695. doi: 10.1038/s41598-021-82427-6

30. Strupp M, Arbusow V. Acute vestibulopathy. Curr Opin Neurol. (2001) 14:11–20. doi: 10.1097/00019052-200102000-00003

31. Bronstein AM. Multisensory integration in balance control. *Handb Clin Neurol.* (2016) 137:57–66. doi: 10.1016/B978-0-444-63437-5.00004-2

32. Jahn K, Strupp M, Schneider E, Dieterich M, Brandt T. Visually induced gait deviations during different locomotion speeds. *Exp Brain Res.* (2001) 141:370–4. doi: 10.1007/s002210100884

33. McCrum C, Lucieer F, van de Berg R, Willems P, Pérez Fornos A, Guinand N, et al. The walking speed-dependency of gait variability in bilateral vestibulopathy and its association with clinical tests of vestibular function. *Sci Rep.* (2019) 9:18392. doi: 10.1038/s41598-019-54605-0

34. Medendorp WP, Alberts B, Verhagen WIM, Koppen M, Selen LPJ. Psychophysical evaluation of sensory reweighting in bilateral Vestibulopathy. *Front Neurol.* (2018) 9:377. doi: 10.3389/fneur.2018.00377

35. Herssens N, Saeys W, Vereeck L, Meijer K, van de Berg R, Van Rompaey V, et al. An exploratory investigation on spatiotemporal parameters, margins of stability, and their interaction in bilateral vestibulopathy. *Sci Rep.* (2021) 11:6427. doi: 10.1038/ s41598-021-85870-7

36. Herssens N, Dobbels B, Moyaert J, Van de Berg R, Saeys W, Hallemans A, et al. Paving the way toward distinguishing fallers from non-fallers in bilateral Vestibulopathy: a wide pilot observation. *Front Neurol.* (2021) 12:611648. doi: 10.3389/fneur.2021.611648

37. Herssens N, How D, van de Berg R, McCrum C. Falls among people with bilateral Vestibulopathy: a review of causes, incidence, injuries, and methods. *JAMA Otolaryngol Head Neck Surg.* (2022) 148:187–92. doi: 10.1001/jamaoto.2021.3673

38. Wuehr M, Decker J, Schenkel F, Jahn K, Schniepp R. Impact on daily mobility and risk of falling in bilateral vestibulopathy. *J Neurol.* (2022) 269:5746–54. doi: 10.1007/s00415-022-11043-9

39. Schniepp R, Schlick C, Schenkel F, Pradhan C, Jahn K, Brandt T, et al. Clinical and neurophysiological risk factors for falls in patients with bilateral vestibulopathy. *J Neurol.* (2017) 264:277–83. doi: 10.1007/s00415-016-8342-6

40. van Stiphout L, Hossein I, Kimman M, Whitney SL, Ayiotis A, Strupp M, et al. Development and content validity of the bilateral Vestibulopathy questionnaire. *Front Neurol.* (2022) 13:852048. doi: 10.3389/fneur.2022.852048

41. van Stiphout L, Rolfes J, Waardenburg S, Kimman M, Guinand N, Perez Fornos A, et al. Construct validity and reliability of the bilateral Vestibulopathy questionnaire (BVQ). *Front Neurol.* (2023) 14:1221037. doi: 10.3389/fneur.2023.1221037

42. Kattah JC, Talkad AV, Wang DZ, Hsieh YH, Newman-Toker DE. HINTS to diagnose stroke in the acute vestibular syndrome: three-step bedside oculomotor examination more sensitive than early MRI diffusion-weighted imaging. *Stroke*. (2009) 40:3504–10. doi: 10.1161/strokeaha.109.551234

43. Yip CW, Glaser M, Frenzel C, Bayer O, Strupp M. Comparison of the bedside head-impulse test with the video head-impulse test in a clinical practice setting: a prospective study of 500 outpatients. *Front Neurol.* (2016) 7:58. doi: 10.3389/fneur.2016.00058

44. Machner B, Erber K, Choi JH, Trillenberg P, Sprenger A, Helmchen C. Usability of the head impulse test in routine clinical practice in the emergency department to differentiate vestibular neuritis from stroke. *Eur J Neurol.* (2021) 28:1737–44. doi: 10.1111/ene.14707

45. Szmulewicz DJ, MacDougall HG, Storey E, Curthoys IS, Halmagyi MG. A novel quantitative bedside test of balance function: the video visually enhanced Vestibuloocular reflex (VVOR) (S19.002). *Neurology*. (2014) 82:S19–S1002.

46. Petersen JA, Straumann D, Weber KP. Clinical diagnosis of bilateral vestibular loss: three simple bedside tests. *Ther Adv Neurol Disord*. (2013) 6:41–5. doi: 10.1177/1756285612465920

47. Zwergal A, Feil K, Schniepp R, Strupp M. Cerebellar dizziness and vertigo: etiologies, diagnostic assessment, and treatment. *Semin Neurol.* (2020) 40:087–96. doi: 10.1055/s-0039-3400315

48. Van Dooren TS, Starkov D, Lucieer FMP, Vermorken B, Janssen AML, Guinand N, et al. Comparison of three video head impulse test systems for the diagnosis of bilateral vestibulopathy. *J Neurol.* (2020) 267:256–64. doi: 10.1007/s00415-020-10060-w

49. Manzari L, De Angelis S, Princi A.A., Galeoto G, Tramontano M. The clinical use of the suppression head impulse paradigm in patients with vestibulopathy: a systematic review. *Healthcare (Basel)*. (2022) 10. doi: 10.3390/healthcare10071182

50. van Dooren T, Starkov D, Lucieer F, Dobbels B, Janssen M, Guinand N, et al. Suppression Head Impulse Test (SHIMP) versus Head Impulse Test (HIMP) When Diagnosing Bilateral Vestibulopathy. *J Clin Med.* (2022) 11. doi: 10.3390/jcm11092444

51. Rosengren SM, Welgampola MS, Taylor RL. Vestibular-evoked myogenic potentials in bilateral Vestibulopathy. *Front Neurol.* (2018) 9:252. doi: 10.3389/fneur.2018.00252

52. Zingler VC, Weintz E, Jahn K, Botzel K, Wagner J, Huppert D, et al. Saccular function less affected than canal function in bilateral vestibulopathy. *J Neurol.* (2008) 255:1332–6. doi: 10.1007/s00415-008-0887-6

53. Van Dooren T, Lucieer F, Duijn S, Janssen A, Guinand N, Perez Fornos A, et al. The functional head impulse test to assess oscillopsia in bilateral vestibulopathy. *Front Neurol.* (2019) 10:365. doi: 10.3389/fneur.2019.00365

54. Starkov D, Snelders M, Lucieer F, Janssen A, Pleshkov M, Kingma H, et al. Bilateral vestibulopathy and age: experimental considerations for testing dynamic visual acuity on a treadmill. *J Neurol.* (2020) 267:265–72. doi: 10.1007/s00415-020-10249-z

55. Starkov D, Strupp M, Pleshkov M, Kingma H, van de Berg R. Diagnosing vestibular hypofunction: an update. *J Neurol.* (2021) 268:377–85. doi: 10.1007/s00415-020-10139-4

56. Merfeld DM, Priesol A, Lee D, Lewis RF. Potential solutions to several vestibular challenges facing clinicians. *J Vestib Res.* (2010) 20:71–7. doi: 10.3233/ves-2010-0347

57. Priesol AJ, Valko Y, Merfeld DM, Lewis RF. Motion perception in patients with idiopathic bilateral vestibular hypofunction. *Otolaryngol Head Neck Surg.* (2014) 150:1040–2. doi: 10.1177/0194599814526557

58. van Stiphout L, Lucieer F, Pleshkov M, Van Rompaey V, Widdershoven J, Guinand N, et al. Bilateral vestibulopathy decreases self-motion perception. *J Neurol.* (2021) 269:5216–28. doi: 10.1007/s00415-021-10695-3

59. van de Berg R, Kingma H. History taking in non-acute vestibular symptoms: a 4-step approach. J Clin Med. (2021) 10:5726. doi: 10.3390/jcm10245726

60. Paredis S, van Stiphout L, Remmen E, Strupp M, Gerards M-C, Kingma H, et al. DISCOHAT: an acronym to describe the Spectrum of symptoms related to bilateral Vestibulopathy. *Front Neurol.* (2021) 12:771650. doi: 10.3389/fneur.2021.771650

61. Rafehi H, Read J, Szmulewicz DJ, Davies KC, Snell P, Fearnley LG, et al. An intronic GAA repeat expansion in FGF14 causes the autosomal-dominant adult-onset ataxia SCA50/ATX-FGF14. *Am J Hum Genet.* (2023) 110:105–19. doi: 10.1016/j. ajhg.2022.11.015

62. Kheradmand A, Zee D. Cerebellum and ocular motor control. *Front Neurol.* (2011) 2:53. doi: 10.3389/fneur.2011.00053

63. Bodranghien F, Bastian A, Casali C, Hallett M, Louis ED, Manto M, et al. Consensus paper: revisiting the symptoms and signs of cerebellar syndrome. *Cerebellum.* (2016) 15:369–91. doi: 10.1007/s12311-015-0687-3

64. Salzman KL, Childs AM, Davidson HC, Kennedy RJ, Shelton C, Harnsberger HR. Intralabyrinthine schwannomas: imaging diagnosis and classification. *AJNR Am J Neuroradiol.* (2012) 33:104–9. doi: 10.3174/ajnr.A2712

65. Samaha M, Katsarkas A. Vestibular impairment in peripheral sensory neuropathies. J Otolaryngol. (2000) 29:299–301.

66. Akdal G, Tanrıverdizade T, Şengün İ, Bademkıran F, Koçoğlu K, Yüceyar AN, et al. Vestibular impairment in chronic inflammatory demyelinating polyneuropathy. *J Neurol.* (2018) 265:381–7. doi: 10.1007/s00415-017-8712-8

67. Blanquet M, Petersen JA, Palla A, Veraguth D, Weber KP, Straumann D, et al. Vestibulo-cochlear function in inflammatory neuropathies. *Clin Neurophysiol.* (2018) 129:863–73. doi: 10.1016/j.clinph.2017.11.025

68. Bradshaw MJ, Pawate S, Koth LL, Cho TA, Gelfand JM. Neurosarcoidosis: pathophysiology, diagnosis, and treatment. *Neurol Neuroimmunol Neuroinflamm*. (2021) 8:e1084. doi: 10.1212/nxi.00000000001084

69. Frohman EM, Tusa R, Mark AS, Cornblath DR. Vestibular dysfunction in chronic inflammatory demyelinating polyneuropathy. *Ann Neurol.* (1996) 39:529–35. doi: 10.1002/ana.410390415

70. Nadol JB Jr, Hedley-Whyte ET, Amr SS, JT OAM, Kamakura T. Histopathology of the inner ear in Charcot-Marie-tooth syndrome caused by a missense variant (p.Thr65Ala) in the MPZ gene. *Audiol Neurootol.* (2018) 23:326–34. doi: 10.1159/000495176

71. Szmulewicz DJ, Waterston JA. Two patients with audiovestibular sarcoidosis. J Clin Neurosci. (2012) 19:158–61. doi: 10.1016/j.jocn.2011.07.020

72. Fahey MC, Cremer PD, Aw ST, Millist L, Todd MJ, White OB, et al. Vestibular, saccadic and fixation abnormalities in genetically confirmed Friedreich ataxia. *Brain.* (2008) 131:1035–45. doi: 10.1093/brain/awm323

73. Gordon CR, Joffe V, Vainstein G, Gadoth N. Vestibulo-ocular arreflexia in families with spinocerebellar ataxia type 3 (Machado-Joseph disease). J Neurol Neurosurg Psychiatry. (2003) 74:1403–6. doi: 10.1136/jnnp.74.10.1403

74. Huh YE, Kim JS, Kim HJ, Park SH, Jeon BS, Kim JM, et al. Vestibular performance during high-acceleration stimuli correlates with clinical decline in SCA6. *Cerebellum*. (2015) 14:284–91. doi: 10.1007/s12311-015-0650-3

75. Ishai R, Seyyedi M, Chancellor AM, McLean CA, Rodriguez ML, Halmagyi GM, et al. The pathology of the vestibular system in CANVAS. *Otol Neurotol.* (2021) 42:e332–40. doi: 10.1097/mao.00000000002885

76. Szmulewicz D. Combined central and peripheral degenerative vestibular disorders: CANVAS, idiopathic cerebellar Ataxia with bilateral Vestibulopathy (CABV) and other differential diagnoses of the CABV phenotype. *Curr Otorhinolaryngol Rep.* (2017) 5:167–74. doi: 10.1007/s40136-017-0161-5

77. Szmulewicz DJ, Waterston JA, Halmagyi GM, Mossman S, Chancellor AM, McLean CA, et al. Sensory neuropathy as part of the cerebellar ataxia neuropathy vestibular areflexia syndrome. *Neurology*. (2011) 76:1903–10. doi: 10.1212/WNL.0b013e31821d746e

78. Herdman SJ. Role of vestibular adaptation in vestibular rehabilitation. *Otolaryngol Head Neck Surg.* (1998) 119:49–54. doi: 10.1016/s0194-5998(98)70195-0

79. McDonnell MN, Hillier SL. Vestibular rehabilitation for unilateral peripheral vestibular dysfunction. *Cochrane Database Syst Rev.* (2015) 1:Cd005397. doi: 10.1002/14651858.CD005397.pub4

80. Porciuncula F, Johnson CC, Glickman LB. The effect of vestibular rehabilitation on adults with bilateral vestibular hypofunction: a systematic review. *J Vestib Res.* (2012) 22:283–98. doi: 10.3233/ves-120464

81. Hassannia F, Misale P, Sulway S, Olmos GV, Dabiri S, Ranalli P, et al. Effectiveness of vestibular rehabilitation therapy in patients with idiopathic cerebellar Ataxia with bilateral Vestibulopathy (iCABV). *J Vestib Res.* (2022) 32:479–85. doi: 10.3233/ves-210058

82. Lucieer FMP, Van Hecke R, van Stiphout L, Duijn S, Perez-Fornos A, Guinand N, et al. Bilateral vestibulopathy: beyond imbalance and oscillopsia. *J Neurol.* (2020) 267:241–55. doi: 10.1007/s00415-020-10243-5

83. Basta D, Rossi-Izquierdo M, Wonneberger K, Brugnera C, Bittar RSM, Greters ME, et al. Individualized Vibrotactile neurofeedback training in patients with chronic bilateral Vestibulopathy. *Brain Sci.* (2023) 13:1219. doi: 10.3390/brainsci13081219

84. Dozza M, Chiari L, Horak FB. Audio-biofeedback improves balance in patients with bilateral vestibular loss. *Arch Phys Med Rehabil.* (2005) 86:1401–3. doi: 10.1016/j. apmr.2004.12.036

85. Kingma H, Felipe L, Gerards MC, Gerits P, Guinand N, Perez-Fornos A, et al. Vibrotactile feedback improves balance and mobility in patients with severe bilateral vestibular loss. *J Neurol.* (2019) 266:19–26. doi: 10.1007/s00415-018-9133-z

86. Fujimoto C, Egami N, Kawahara T, Uemura Y, Yamamoto Y, Yamasoba T, et al. Noisy galvanic vestibular stimulation sustainably improves posture in bilateral Vestibulopathy. *Front Neurol*. (2018) 9:900. doi: 10.3389/fneur.2018.00900

87. Iwasaki S, Fujimoto C, Egami N, Kinoshita M, Togo F, Yamamoto Y, et al. Noisy vestibular stimulation increases gait speed in normals and in bilateral vestibulopathy. *Brain Stimul.* (2018) 11:709–15. doi: 10.1016/j.brs.2018.03.005

88. Wuehr M, Decker J, Schniepp R. Noisy galvanic vestibular stimulation: an emerging treatment option for bilateral vestibulopathy. *J Neurol.* (2017) 264:81–6. doi: 10.1007/s00415-017-8481-4

89. Chow MR, Ayiotis AI, Schoo DP, Gimmon Y, Lane KE, Morris BJ, et al. Posture, gait, quality of life, and hearing with a vestibular implant. *N Engl J Med.* (2021) 384:521–32. doi: 10.1056/NEJMoa2020457

90. van de Berg R, Guinand N, Nguyen TA, Ranieri M, Cavuscens S, Guyot JP, et al. The vestibular implant: frequency-dependency of the electrically evoked vestibuloocular reflex in humans. *Front Syst Neurosci.* (2014) 8:255. doi: 10.3389/fnsys.2014.00255

91. Fornos AP, van de Berg R, Armand S, Cavuscens S, Ranieri M, Cretallaz C, et al. Cervical myogenic potentials and co-ntrolled postural responses elicited by a prototype vestibular implant. *J Neurol.* (2019) 266:33–41. doi: 10.1007/s00415-019-09491-x

92. Guinand N, Van de Berg R, Cavuscens S, Stokroos R, Ranieri M, Pelizzone M, et al. Restoring visual acuity in dynamic conditions with a vestibular implant. *Front Neurosci.* (2016) 10:577. doi: 10.3389/fnins.2016.00577 93. Starkov D, Guinand N, Lucieer F, Ranieri M, Cavuscens S, Pleshkov M, et al. Restoring the high-frequency dynamic visual acuity with a vestibular implant prototype in humans. *Audiol Neurootol.* (2019) 25:91–5. doi: 10.1159/000503677

94. Stultiens JJA, Lewis RF, Phillips JO, Boutabla A, Della Santina CC, Glueckert R, et al. The next challenges of vestibular implantation in humans. *J Assoc Res Otolaryngol.* (2023) 24:401–12. doi: 10.1007/s10162-023-00906-1

95. van Stiphout L, Lucieer F, Guinand N, Pérez Fornos A, van de Berg M, Van Rompaey V, et al. Bilateral vestibulopathy patients' perspectives on vestibular implant treatment: a qualitative study. *J Neurol.* (2021) 269:5249–57. doi: 10.1007/s00415-021-10920-z