

Obrazy w onkologii / Pictures in oncology

The diagnostic dilemma of low-grade adrenal cortical carcinoma in a young female patient

Maciej D. Bugajski [©], Agata Popow-Gierba, Małgorzata Wysocka-Malik

Department of Radiology and Diagnostic Imaging, Maria Sklodowska-Curie Institute of Oncology, Krakow Branch, Krakow, Poland

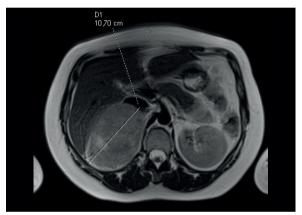

Figure 1. MRI, T_2 -weighted image showing 11cm oval, well-circumscribed mass with high, heterogeneous signal, higher than the adjacent liver

A 33-year-old woman with hypertension and oligomenorrhea for last 6 months, with an incidentally diagnosed abdominal mass on ultrasound underwent an MRI and ¹⁸F-FDG PET-CT (fig. 1, 2). No abnormalities were seen on lab tests. Initial diagnoses were ganglioneuroma, adrenal cortical carcinoma (ACC) and pheochromocytoma. Ganglioneuroma was supported by age, normal/ lower level of adrenal hormones, well-circumscribed margins, progressive enhancement and persistent in delayed phase (in T₁w before and after dynamic administration of gadobutrol) and no evidence of metastasis [1, 2]. ACC was supported by haemorrhage on T_1 w, heterogeneous T_2 w signal – higher than an adjacent liver, enhanced density of periadrenal fat [1, 2]. Pheochromocytoma was less confident due to the relatively low signal on T₂w. High FDG uptake (SUVmax 9.0) suggested a malignant character. For all diagnosis parameters like lesion size (11 cm), there was no presence of drop of signal during out-of-phase sequence, no evidence of IVC invasion and local compressive symptoms showed

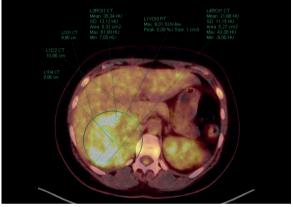

Figure 2. Fluorine-¹⁸F-FDG-PET-CT PET-CT scan indicating high FDG uptake (SUV max 9.0), more than 3 times higher than the adjacent liver

imaging overlap [1, 2]. DWI revealed a high signal within the lesion, with a low signal on ADC maps. However, DWI does not help a lot in malignant/benign adrenal lesion differentiation [2]. ACC is a very rare and aggressive malignancy, with annual incidence 0.5–2 cases/ million [2]. Excision is a primary treatment for stage I–III disease with adjuvant therapy due to high risk of recurrence even with complete resection [2]. In this case, PET-CT showed adrenal/liver SUV ratio >1.8, indicating the malignant character of the lesion [2]. On laparotomy low-grade ACC, Weiss score 5, Ki-67: 11% was confirmed.

References

- Shawa H, Elsayes K, Javadi S, et al. Adrenal ganglioneuroma: features and outcomes of 27 cases at a referral cancer centre. Clin Endocrinol. 2013; 80(3): 342–347, doi: 10.1111/cen.12320.
- Ahmed AA, Thomas AJ, Ganeshan DM, et al. Adrenal cortical carcinoma: pathology, genomics, prognosis, imaging features, and mimics with impact on management. Abdom Radiol (NY). 2020; 45(4): 945–963, doi: 10.1007/s00261-019-02371-y, indexed in Pubmed: 31894378.

Jak cytować / How to cite:

Bugajski MD, Popow-Gierba A, Wysocka-Malik M. The diagnostic dilemma of low-grade adrenal cortical carcinoma in a young female patient. NOWOTWORY J Oncol 2023; 73: 404.