

Supplementary material

Sajdok M, Kawa M, Miszczyk M, et al. Melanoma metastasis of the heart: Case report of an atypical metastatic location. Kardiol Pol. 2023.

Please note that the journal is not responsible for the scientific accuracy or functionality of any supplementary material submitted by the authors. Any queries (except missing content) should be directed to the corresponding author of the article.

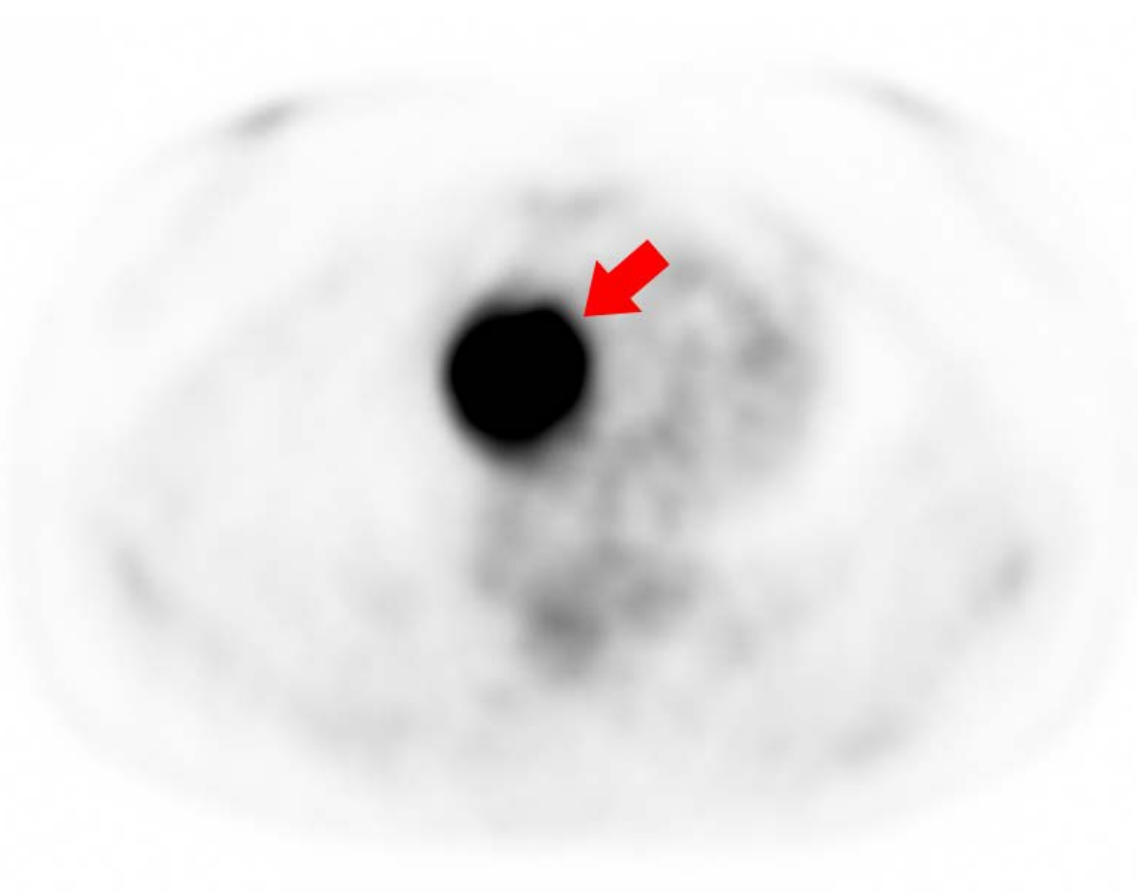

Figure S1. PET scan; focal intense 18-F FDG uptake in the right atrium (red arrow)



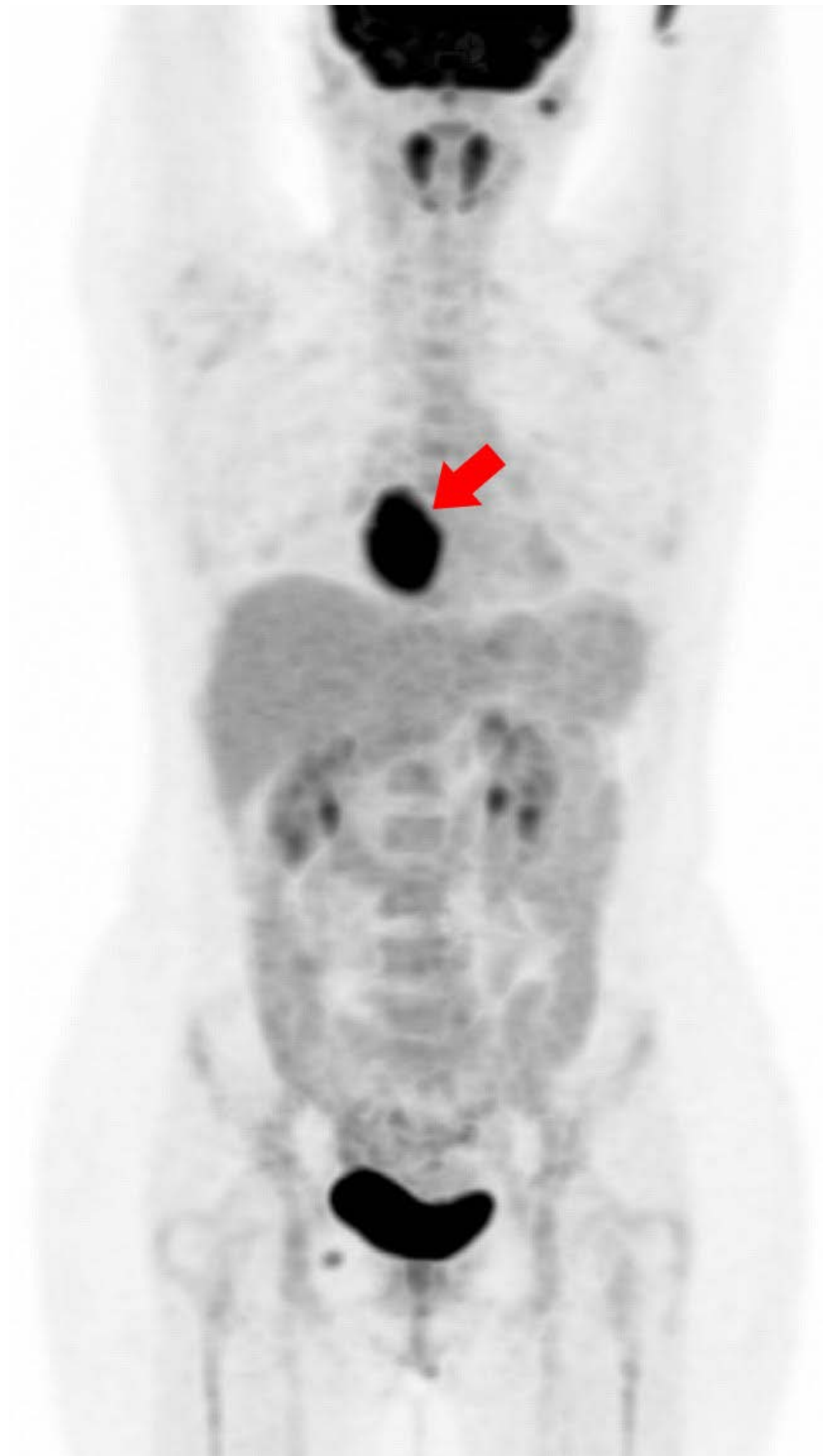

Figure S2. PET scan; focal intense 18-F FDG uptake in the right atrium (red arrow)