

Secondary aortoenteric fistula after endovascular aortic aneurysm repair – a narrative review

Inês Gueifãoª, b (D), Anita Quintasª, b (D), Gonçalo Alvesª, b, Tiago Ribeiroª, b (D), Fábio Paisª, b (D), Alberto Henriqueª, c (D), Maria Emília Ferreiraª, b (D)

^a Department of Angiology and Vascular Surgery, Hospital de Santa Marta, Centro Hospitalar Universitário de Lisboa Central, Lisbon, Portugal.^e NOVA Medical School, Universidade Nova de Lisboa, Lisbon, Portugal. ^e Department of Angiology and Vascular Surgery, Hospital do Divino Espírito Santo de Ponta Delgada, Ponta Delgada, São Miguel Island, Portugal

Submitted: May 14, 2023; Reviewed: June 26, 2023; Accepted: September 21, 2023. Presented at: 22nd Annual Meeting of the Portuguese Society of Angiology and Vascular Surgery, 2023

ABSTRACT

INTRODUCTION: Endovascular aortic repair (EVAR) has become the technique of choice in most vascular centres for abdominal aortic aneurysms (AAA). However, due to its low incidence, literature regarding secondary aortoenteric fistula (AEF) as an EVAR complication is still scarce. We aim to summarise the latest evidence on the topic through a narrative review.

METHODS: We conducted a MEDLINE literature search and included studies on secondary aortoenteric fistula, abdominal aortic aneurysms and endovascular aneurysm repair. Relevant studies were selected by reading of the titles and abstracts. Only English literature was considered.

RESULTS: Despite secondary AEF after EVAR first being reported in 1998, its incidence is hard to calculate, but is recognized to be lower (<0.5%) when compared to open aortic repairs (up to 1.6%). Aetiology may be categorised into local infection factors (pre-existent or associated with the procedure), mechanical factors associated with the aneurysm (such as anatomical shape and size) or mechanical factors associated with the stent graft (such as kinking, endoleak or endotension). Most common symptoms include abdominal or back pain, nausea, fever and gastrointestinal bleeding. Haemodynamic instability and shock at presentation is only present in less than a fifth of patients. Patients should be thoroughly submitted to a laboratory work-up, cultures and imaging tests, particularly CT scan and upper endoscopy. There are no guidelines regarding management, but it should include total graft excision along with arterial reconstruction (either in-situ or extra-anatomical), bowel repair and prolonged antibiotic therapy. Nonetheless, AEF is associated with a high mortality rate, even if adequate treatment is performed.

CONCLUSION: Secondary AEF is an uncommon life-threatening complication after EVAR. Clinical presentation is non-specific, so a high level of suspicion is necessary to rapidly reach diagnosis. Treatment requires infection source control and prolonged antibiotic therapy. Considering the increasing use of endovascular devices, there is a need for future studies providing more insight on the most adequate treatment for this complication.

Keywords: Secondary aortoenteric fistula; endovascular aneurysm repair; abdominal aorta aneurysm; aortic endograft infection.



INTRODUCTION

Owing to advancements in stent graft design and involved technology along with improvement in experience of surgeons, endovascular repair of aortic aneurysms (EVAR) has become the most commonly used technique for treatment of abdominal aortic aneurysms (AAA) in most vascular surgery centres worlwide⁽¹⁾ and including in Portugal.⁽²⁾ Despite this, secondary aortoenteric fistula (AEF) after EVAR is still a poorly studied complication, probably due to its low incidence.⁽³⁾ As there is still a lack of guidelines and quality evidence on this topic, our aim was to review available information regarding key aspects on post EVAR AEF, such as aetiology, clinical presentation, diagnosis, management strategies and prognosis.

METHODS

We conducted a non-systematic MEDLINE literature search using the following search terms: "secondary aortoenteric fistula", "endovascular aneurysm repair" and "abdominal aorta aneurysm". Only English literature was considered. No specific time period was predefined. Additional articles found to be of interest for the purpose of this narrative review were also included by cross-referencing. Information was gathered and summarized by topic: aetiology, clinical presentation, diagnosis, treatment and prognosis.

RESULTS

Secondary AEF is a well-known complication after aortic interventions, particularly open aortic repair. However, AEF after endovascular repair is less well studied. It was first reported in literature by Norgren et al. in 1998.⁽⁴⁾ Since then, its incidence has been hard to calculate due to lack of literature, underdiagnosis or loss of follow-up. The largest study on this topic is an Italian multicentric study by Kahlberg et al., which reported a lower rate of AEF after EVAR (<0.5%) when compared to open aortic repairs (up to 1.6%).⁽³⁾

Aetiology

Causes for AEF after EVAR can be classified according to three main categories, which should be taken in consideration, either isolated or in combination. The first factor is local infection, which may be pre-existing, as in the case of mycotic aneurysms, or secondary to the EVAR procedure itself. AEF is more likely to occur after EVAR for inflammatory aneurysms. ⁽³⁵⁻⁸⁾ Additionally, in the case of non-inflammatory aneurysms, evidence also shows that the EVAR procedure itself may lead to inflammation of the aorta and its surrounding structures, which in consequence could lead to fistula formation. ⁽⁵⁻⁷⁾

The second potential cause is mechanical factors associated with the aneurysm. The anatomical shape and size of the aneurysm, particularly in the case of significant tortuosity, may increase pressure and cause stress to the bowel wall due to friction that may result wall necrosis with consequent ulceration or perforation.⁽⁵⁵⁻⁹⁾

Lastly, the third possible cause is mechanical factors associated with the stent graft, which may result in aortic

wall erosion and erosion into adjacent viscera. Examples of such factors include stent graft kinking or migration, suture disruption, endoleak, endotension provoked by the stent graft or coil embolization.^(3,5-10)

Clinical presentation

Timing for the occurrence of AEF after EVAR is highly variable. A review by Koda et al. refers an interval from EVAR to AEF diagnosis of 20.4 ± 17.5 months.^[2] Patients frequently present with non-specific symptoms, thus requiring a high level of suspicion. The most common symptoms include abdominal or back pain, nausea, fever and gastrointestinal bleeding.^[3,5:9] The initial bleeding episode is often self-limited due to the formation of thrombus, with more episodes occurring over a variable period of hours, days or weeks.^[6] Therefore, haemodynamic instability and haemorrhagic shock is only present at admission in less than 20% of patients. This low rate of severe presentations may also be due to less severe aortic bleeding in the setting of an adequately excluded AAA by EVAR without endoleaks, when compared to AEF after open repair.^[3]

Commonly the clinical presentation may be more suggestive of chronic infection, with symptoms of prolonged fever and weight loss with no noticeable gastrointestinal haemorrhage, further hampering a prompt diagnosis.⁽⁵⁾

Diagnosis

Patients with a suspected AEF should be submitted to a laboratory work-up with full blood counts including acute inflammation markers, which are usually elevated. Additionally, blood and urine microbial cultures should also be collected to identify any other possible infection sources and to isolate any pathogen for direct antibiotic therapy before surgical samples can be obtained for culture.⁽¹¹⁾

Computed Tomography (CT) angiography scan is the firstline imaging study performed in most patients in which an AEF is suspected, despite reports describing a highly variable sensitivity ranging from 33-100%.^(3,5) Characteristic findings include periprosthetic gas, periaortic fluid collections, thickening of the intestinal wall or direct visualization of the fistula itself (Figure 1).^(3,5,9,12) Contrast extravasation into the bowel and leakage of enteric contrast directly into the periaortic space, albeit highly specific signs, are only rarely found.⁽¹²⁾

Figure 1. CT angiography showing a secondary AEF after EVAR (white arrow); gas around the prosthesis and periaortic fluid collection can also be seen – axial and coronal views (a, b).

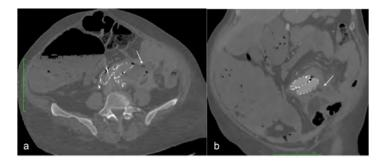

Upper endoscopy may also be performed in the setting of gastrointestinal bleeding.⁽³⁾ Highly suggestive findings of AEF are bleeding arising from a point distal to the second part of the duodenum with no identifiable proximal lesions and visualization of an extrinsic, pulsating bleeding mass in the third portion of the duodenum.⁽⁶⁾ However, upper endoscopy failed to diagnose AEF in a quarter of patients in the previously mentioned study by Kahlberg et al.⁽³⁾ Moreover, it does not exclude the possibility of AEF if no fistula is seen.⁽⁵⁾

When CT scan is deemed inconclusive, a FDG-PET scan may be considered, as it is helpful in the diagnosis of vascular graft infections even if associated with a risk for false positives.^(3,13) Other lesser used imaging methods described in literature include angiography and capsule video endoscopy.⁽⁵⁾

Treatment

Treatment for post-EVAR AEF is challenging and involves total graft excision along with arterial reconstruction, bowel repair and antibiotic therapy.^(3,5,7) There are two main arterial reconstruction options: extra-anatomical reconstruction and in-situ reconstruction.

The first strategy involves infrarenal aortic ligation, total graft excision along with extensive infected tissue debridement and extra-anatomical revascularization usually through an axillo-bi-femoral bypass, either in a one or a two-staged procedure.^[3] A two-staged procedure should be considered in the case of stable patients since it is associated with a reduction of operative metabolic and haemodynamic stress as well as reduction in mortality and amputation rates.^[3]

Complete endograft explantation is recommended, however, it may be difficult to perform, particularly in cases of endografts with suprarenal fixation, as its removal may lead to complications such as a tear in the aorta or injury to visceral branches and prolong suprarenal cross-clamp time. Several techniques have been described in this situation. First, one of the techniques involves the use of a 20mL syringe as a sheath to encircle the endograft and collapse its suprarenal component, leading to its removal without the above-mentioned risks. Secondly, the use of a wire cutter to release the metallic barbs from the main body of the endograft as also been described. Lastly, cutting the endoprosthesis with removal of all covered stents but leaving in place the suprarenal bare metal stent when it is strongly attached with the bards and hooks incorporated to the aortic wall. This last strategy is considered acceptable as bare metal stents are generally not an infection site.[14]

Extra-anatomical bypass is the preferable choice when there is a high level of contamination due to purulent fluid collection or gross retroperitonitis.^(3,2,10) Associated risks include aortic stump disruption with life-threatening haemorrhage (up to 27%), low patency rates of axillo-bifemoral bypass with graft occlusion and high re-intervention rate, with consequent risk for amputation (as high as 75% at 5 years) and reinfection (up to 27%).⁽¹³⁾ To prevent aortic stump blow-out some techniques have proven to be helpful and can include double suture layers, reinforcement with pledgets, prevertebral fascia or a layer of peritoneum, reinforcement with bovine pericardium patch and omentoplasty.⁽¹⁵⁾

In-situ reconstruction is the other option for arterial revascularization.^[3] To reduce reinfection risk, antimicrobial impregnated grafts (rifampicin, silver acetate, triclosan), cryopreserved allografts, xenogenous grafts (bovine pericardium) or autogenous grafts (femoral vein graft created neoaorta – NAIS procedure) may be used.^(3.9) A meta-analysis by Batt et al. compared 5 different types of conduits used in insitu reconstructions (PTFE grafts, rifampicin or silver coated polyesters, allografts or autogenous veins) and found that reinfection rates were similar between the different conduit options and no conduit showed any particular advantage in the presence of a prosthesis-duodenal fistula^[15] Silver/ rifampicin covered polyesters and cryopreserved allografts may be more suitable in the presence of prosthesis-duodenal fistula, but, ultimately, choice depends on local protocols, patient condition and preference of the surgeon.[13] Instead of using prosthetic grafts, autologous conduits have proven to be a superior alternative, more resistant to infection and with longer durability. For aortoiliac reconstruction, femoral vein is usually the preferred autologous option since it can work with different possible configurations, like the neoartoiliac system (NAIS) in a pantaloon configuration (Figure 2). Due to the use of autogenous tissue, rates of re-infection are lower and long-term antibiotic therapy is usually unnecessary.^[16] A summary of the different graft options is described in the Table.(13,15,16)

Figure 2. Femoral vein graft created neoaorta (NAIS) procedure with aortobi-iliac reconstruction with two femoral veins in a pantaloon configuration after an EVAR explantation.

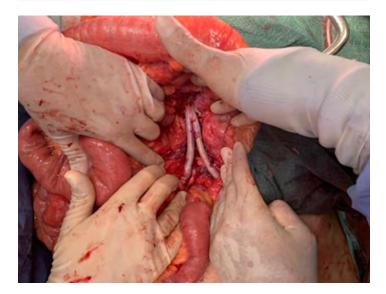

Table 1. Summary on the different graft options for in-situ reconstruction after secondary aorto-enteric fistula.[13.15]

Key findings	
Standard polyester grafts	 Readily available and easy to use in a large variety of types and sizes Commonly used in emergencies and for older patients High rate of infection (20%)
Rifampicin-coated polyester graft	· Potential lower rate of re-infection compared to standard polyester grafts
	· May be less effective against methicillin-resistant Staphylococcus aureus (MRSA)
	· May develop rifampicin resistance
Silver-coated polyester graft	· Potential lower rate of re-infection compared to standard polyester grafts
	\cdot Wider antimicrobial activity (including MRSA) and lack of development of resistance
	· May be more appropriate in older patients
Allografts	· Low rate of infection (9%)
	· High rate of failure due to occlusion (13%)
	· Limited availability, durability and high cost
Autogenous grafts (autogenous veins)	· Lowest rate of infection (0-6%)
	· May be more time-consuming with prolonged operative time
	 Associated with potential limb morbidity complications (secondary to femoral vein harvest) like compartment syndrome (12%), deep vein thrombosis and chronic venous insufficiency
Xenogenous grafts (bovine pericardium)	· May be tailored to form a tube or bifurcated graft
	· Potential rate of re-infection (0-16%)
	· Considerable rate of aneurysmatic degeneration
Cryopreserved allografts	· Lower rates of infection (0-7%)
	· Limited availability (not conveniently available in Portugal; need for health care political permission)
	· High rate of allograft degradation (up to 21%) leading to aneurysm, dilatation and rupture

Advantages for in-situ reconstruction include absence of aortic stump complications like blowout or ascending aortic thrombosis, and association with better primary patency with lower reintervention rates for graft occlusion and consequent decreased amputation rates.^[3,5,17] Despite the lack of guidelines concerning this topic, it is recommended that it is avoided in case of gross peritoneal contamination with purulent material or in the case of high surgical or haemodynamically unstable patients.^[9]

The prevalence of choice of each technique is variable. A review by Koda et al. that included 32 patients reports AAA resection and stent graft excision in 23 patients (72%), followed by an extra-anatomical bypass in 14 (61%) and in-situ replacement in 9 (39%).⁽²⁾ The other patients were either treated by primary repair of the aortic defect with a pericardium patch (1 case), antibiotic therapy alone (3 cases), were not submitted to any kind of treatment (2 cases) or their treatment is unknown (3 cases). On the other hand, the multicentre study by Kahlberg et al., with 32 cases of post-EVAR AEF, reports surgical treatment with complete graft explantation in 27 cases (84%), followed by extra-anatomical revascularization in 13 cases (48%) and in-situ replacement in 14 (52%).⁽³⁾

Bowel is most often repaired primarily by suture of the defect, but enteric segmental resection may also be necessary when the defect is large.^[7] Graft or defect coverage with autologous tissue (usually omentum but other options include muscle, fascia or retroperitoneal tissue) is also frequently performed^[13] This technique may also be used in case of extra-anatomical revascularization for protection of the aortic stump and minimisation of blowout risk.^[7]

Finally, a conservative approach with medical treatment and stent graft preservation may be the only option in patients who are at a prohibitive high risk for major surgery. If possible, drainage of the infection without stent graft removal should be considered.^[13] However, a conservative approach is associated a 100% mortality rate at 1 year of follow-up since the patient is in a constant condition of infection due to contact of the prosthesis and intestinal content.^[16] Antibiotic therapy may temporarily control infection, but without surgery there will not be a complete eradication of the source.

Antibiotic therapy is a mainstay of treatment in both operated and conservatively managed patients, and it should be preferably directed by culture sensitivity.^(3.9) There are no guidelines regarding the optimal duration of treatment in AEF after EVAR, so timing is highly variable in

literature reports. A minimum of 4 weeks is recommended, with some authors advocating antibiotic therapy for several months to a year, or until clinical and laboratory parameters of infection have normalised.^(3,9,13) In patients where complete graft explantation was not possible, cultures were positive for a highly virulent organism or a conservative approach was chosen, lifelong antibiotics may be recommended.^(3,13) Considering the complexity of interpreting microbiological test results or choice of empiric therapy before those are available, a multidisciplinary management is recommended, with a team that includes vascular surgeons, infectious diseases specialists, microbiologists, radiologists and gastroenterology specialists.⁽¹³⁾

Prognosis

AEF following EVAR is associated with a high mortality rate, even after adequate surgical treatment and independently of the chosen technique. Mortality rates were as high as 100% in some smaller series6, but more recent literature shows better outcomes (17-37%).^[3,7] High morbidity and mortality causes include the technical complexity of the surgery, anaemia and sepsis at presentation and usual poor medical condition in most patients with this complication.^[3,9] It is also worth noting that death in patients with post EVAR AEF may also be related to the common history of atherosclerotic disease (myocardial infarction and stroke) and not necessarily because of the AEF itself.^[3]

CONCLUSION

Secondary AEF is a rare complication after EVAR that is associated with a high morbidity and mortality. Clinical presentation is usually non-specific, hampering the diagnosis, which should be swift to initiate proper control of the infection. Treatment requires graft excision, arterial reconstruction, bowel repair and prolonged antibiotic therapy. The goal of this narrative review was to provide recent evidence on this complication, which may be on the rise as endovascular procedures are becoming ever more common. Literature is still limited regarding this topic, creating a need for more multicentric studies including a higher number of patients in order to provide more insight on how to identify and treat this lethal complication.

Acknowledgments: None Conflicts of interest: None Funding: None

REFERENCES

1. Dua A, Kuy SR, Lee CJ, Upchurch GR, Desai SS. Epidemiology of Aortic Aneurysm Repair in the United States from 2000 to 2010. J Vasc Surg. 2014;59:1512–7.

2. Bastos Goncalves F, Menezes JD, Mansilha A, et al. The first year of the abdominal aortic aneurysm module of the Portuguese national registry of vascular procedures: implementation, results e future directions. Angiol Cir Vasc 2021;17:72-80.

3. Kahlberg A, Rinaldi E, Piffaretti G, Speziale F, Trimarchi S, Bonardelli S, et al. Results from the Multicenter Study on aortoenteric fistulization after stent grafting of the abdominal aorta (MAEFISTO). J Vasc Surg. 2016;64:313-20

4. Norgren L, Jernby B, Engellau L. Aortoenteric fistula caused by a ruptured stent-graft: A case report. J Endovasc Surg. 1998;5:269–72.

5. Chenu C, Marcheix B, Barcelo C, Rousseau H. Aorto-enteric fistula after endovascular abdominal aortic aneurysm repair: Case report and review. Eur J Vasc Endovasc Surg. 2009;37:401–6.

6. Saratzis N, Saratzis A, Melas N, Ktenidis K, Kiskinis D. Aortoduodenal fistulas after endovascular stent-graft repair of abdominal aortic aneurysms:single-center experience and review of the literature. J Endovasc Ther. 2008;15:441–8.

7. Koda Y, Murakami H, Yoshida M, Matsuda H, Mukohara N. Secondary Aorto-enteric fistula and type II endoleak five years after endovascular abdominal aortic aneurysm repair. EJVES Short Rep. 2019;43:12–7.

8. Arima D, Suematsu Y, Kurahashi K, Shimizu T, Nishi S, Yoshimoto A. Recurrence of aortoenteric fistula after endovascular aortic repair. Ann Vasc Dis. 2020;13:90–2.

9. Gunawardena T, Saseekaran B, Abeywickrama S, Cassim R, Wijeyaratne M. Aortoenteric fistula after endovascular aneurysm repair. Case Reports in Vascular Medicine. 2021;2021:1–4.

10. Bergqvist D, Björck M, Nyman R. Secondary aortoenteric fistula after endovascular aortic interventions: A systematic literature review. J Vasc Interv Radiol. 2008;19:163–5.

11. Milner R, Minc S. Local Complications: Aortoenteric Fistula. In: Rutherford's vascular surgery and endovascular therapy. Philadelphia, PA: Elsevier; 2019:615-23.

12. Raman SP, Kamaya A, Federle M, Fishman EK. Aortoenteric fistulas: Spectrum of CT findings. Abdom Imaging. 2012;38:367–75.

13. Chakfé N, Diener H, Lejay A, Assadian O, Berard X, Caillon J, et al. Editor's Choice – European Society for Vascular Surgery (ESVS) 2020 clinical practice guidelines on the management of Vascular Graft and endograft infections. Eur J Vasc Endovasc Surg. 2020;59:339–84.

14. Arnaoutakis DJ, Sharma G, Blackwood S, Shah SK, Menard M, Ozaki CK, et al. Strategies and outcomes for aortic endograft explantation. Journal of Vascular Surgery. 2019;69:80–5.

15. Batt M, Feugier P, Camou F, Coffy A, Senneville E, Caillon J, et al. A metaanalysis of outcomes after in situ reconstructions for aortic graft infection. Angiology. 2017;69:370–9.

15. Colacchio EC, D'Oria M, Grando B, Rinaldi Garofalo A, D'Andrea A, Bassini S, et al. A systematic review of in-situ aortic reconstructions for abdominal aortic graft and endograft infections: Outcomes of currently available options for surgical replacement. Ann Vasc Surg. 2023;95:1-10.

16. Oderich GS, Bower TC, Cherry KJ, Panneton JM, Sullivan TM, Noel AA, et al. Evolution from axillofemoral to in situ prosthetic reconstruction for the treatment of aortic graft infections at a single center. J Vasc Surg. 2006;43:1166–74.

17. Moulakakis KG, Sfyroeras GS, Mylonas SN, Mantas G, Papapetrou A, Antonopoulos CN, et al. Outcome after preservation of infected abdominal aortic endografts. J Endovasc Ther. 2014;21:448–55.