

# Complicated pediatric Castleman disease treated with tocilizumab

Anne Munzinger<sup>1\*</sup>, Suruthie Sundrasan<sup>1</sup>, Józef Kobos<sup>2</sup>, Michał Golberg<sup>2</sup>, Dobromiła Barańska<sup>3</sup>, Aleksandra Lesiak<sup>4</sup>, Joanna Narbutt<sup>4</sup>, Joanna Trelińska<sup>5</sup>

<sup>1</sup>English Division, Medical University of Lodz, Łódź, Poland <sup>2</sup>Department of Histology and Embryology, Medical University of Lodz, Łódź, Poland <sup>3</sup>Department of Pediatric Radiology, Medical University Hospital, Łódź, Poland <sup>4</sup>Department of Dermatology, Pediatric and Oncological Dermatology, Medical University of Lodz, Łódź, Poland <sup>5</sup>Department of Pediatrics, Oncology and Hematology, Medical University of Lodz, Łódź, Poland

#### Introduction

This clinical vignette presents the case of a pediatric patient with a rare form of unicentric Castleman disease (UCD) complicated by paraneoplastic pemphigus (PNP), bronchiolitis obliterans (BO) and myasthenia gravis (MG). It is important to emphasize that the patient underwent prolonged tocilizumab (anti-interleukin-6 agent) treatment, and our findings provide further data on its efficacy in treating complicated UCD.

#### Case report

The patient, a 12-year-old girl, experienced her first myasthenic symptoms in July 2017.

In June 2018, she suffered from the first symptoms of pemphigus vulgaris on her oral mucosa and fingernails.

Despite treatment with intravenous immunoglobulins (IVIG), prednisone and dapsone, the changes in the mucous membranes and the nail shafts persisted, which raised the suspicion of a PNP. The patient was subsequently referred to Pediatric Oncology and Hematology for magnetic resonance imaging (MRI) of the whole body. The images revealed a pathological mass in the retroperitoneal space (approx. dimensions 40 × 30 × 130 mm) (Figure 1C). Additionally, Chromogranin A levels were significantly elevated (>700 µg/L). Post-surgical removal, a histopathological examination revealed a hyaline vascular variant, which is the most common type in pediatric Castleman disease [1] (Figure 1B). A residual mass of the tumor was noted by MRI on follow up (Figure 1A).

After presenting with mediastinal pneumothorax and two bronchial obstructions, a high-resolution computed tomography (HRCT) was performed. The imaging indicated lung involvement in the course of her pemphigus (Figure 1D). Following a consultation between the Dermatology, Pulmonology and Oncology departments, a diagnosis was made of paraneoplastic pemphigus in the course of UCD with lung involvement.

Treatment was started with rituximab, which was stopped after four doses. As no pulmonary improvement was observed, tocilizumab was then considered. MRI examination post treatment initiation with tocilizumab indicated regression of the Castleman tumor. After four doses of tocilizumab, the first sign of clinical improvement, i.e. a reduction in dyspnea, was noted.

During further treatment, the doses and weekly intervals of tocilizumab treatment were altered, depending on the clinical status of the patient to find the best treatment plan. Exact dates and doses are set out in Table I.

Only anemia grade 1 [hemoglobin (Hb) 10.5 g/dL] and leukopenia grade 1 [white blood cell (WBC) count 2.90 G/ /µL] were observed as side effects.

During the patient's last visit for a follow-up assessment, she did not report any symptoms that were related to dyspnea, and generally presented in good condition. Physical examination and auscultation of the lungs revealed an expiratory wheezing at the base of the left lung. The changes that

\*Address for correspondence: Anne Munzinger, English Division, Medical University of Lodz, al. Kościuszki 4, 90-419 Łódź, Poland, phone +48 42 272 58 03,

e-mail: anne.munzinger@stud.umed.lodz.pl



Copyright © 2023

The Polish Society of Haematologists and Transfusiologists, Insitute of Haematology and Transfusion Medicine.

All rights reserved.

This article is available in open access under Creative Common Attribution-Non-Commercial-No Derivatives 4.0 International (CC BY-NC-ND 4.0) license, allowing to download

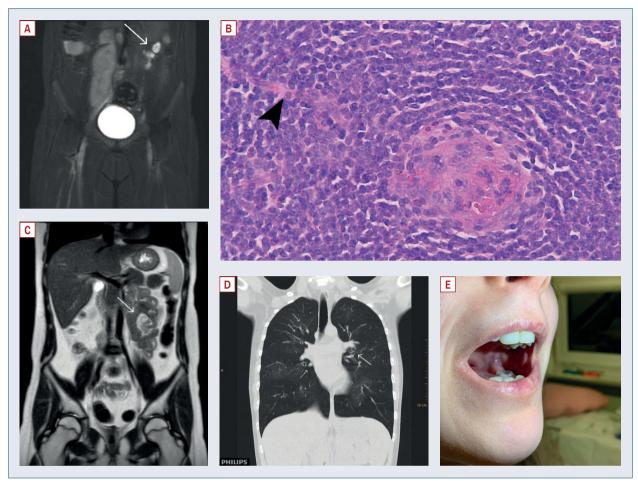

Figure 1A. Magnetic resonance imaging (MRI) showing pathological mass in retroperitoneal space; B. Histopathological examination revealing hyaline vascular variant; C. MRI after operation showing residual mass of tumor; D. High-resolution computed tomography scan demonstrating segmental stenosis of peripheral sections of segmental and subsegmental bronchioles; E. Mucocutaneous lesions of presented patient with trismus

were present in her mucous membranes, tongue and gums showed signs of redness with white plaques. Trismus was noted, as well as signs of onycholysis and scarring on her fingernails; these were attributed to fibrosis from PNP (Figure 1E).

## **Discussion**

In the presented case, only partial surgical resection was possible, and this may perhaps explain why symptoms did not improve after surgery.

Interleukin 6 (IL-6) is a driver of symptoms in most idiopathic multicentric Castleman disease (MCD) patients, and has been described in some inflammation-related UCD patients [2]. Some results of IL-6 levels were connected to specific timepoints; for example, the values were elevated during tocilizumab treatment (from 20 pg/mL to 75 pg//mL). Unfortunately, IL-6 was not measured at the onset of the MG or PNP symptoms. However, IL-6 was in the normal range at the UCD diagnosis but was slightly elevated after four doses of rituximab.

Nishimoto et al. [3] attributed an increase in serum IL-6 level following tocilizumab administration to the inhibition of IL-6 consumption by the IL-6 receptor; they also suggested that the IL-6 level reflects endogenous IL-6 production, and thereby indicates true disease activity.

Tocilizumab has been found to be effective in treating idiopathic MCD patients [2]; our patient's dyspnea improved after eight weeks of treatment.

Tocilizumab demonstrates acceptable tolerance; the side effects for our patient were reported to be mild.

Although patients with UCD do not demonstrate a shorter lifespan compared to the general population, PNP is a life-threatening complication and often results in progressive BO with a poor clinical outcome [4]. Although tocilizumab is not useful for preventing BO [5], it appears to have effectively stopped disease progression in our patient.

In our opinion, tocilizumab is a promising agent for treating inflammation-related symptomatic complicated UCD, even though the data regarding its efficacy is limited

Table I. Dates and doses of immunosuppressive and immunomodulatory medications in presented patient

	, Nov 23, Dec 21, 2021 2021	Increased frequency of dyspnea	Increase in dose 1 g/kg every 3 weeks Supplementary dose 0.4 g/kg acc. to 1gG levels			Every 4 weeks S weeks	12 mg/kg 12 mg/kg		C
	Jul 23, Aug 23, 2021 2021								Š
	Apr 30, Jul. 202								0
	Apr 9, 2021	Clinical improvement	ase in dose 1 g				12 mg/kg	4 at 50 µg	
	5, 0ct 16, 2020					Every 3 weeks	12		
n patietit	4, Sep 25, 0 2020		Supplementary dose 0.4 g/kg acc. to IgG levels			EVe	10 mg/kg		
n bresented	, May 4, 2020		Supp doss acc. t				H		
IICALIOITS II	Nov 1, 2019			Decrease [0.5 mg/kg/d]		Every 2 weeks	8 mg/kg		C
liatory illed	0ct 2019	Consultation with pulmonologist	d)	Dec [0.5 π					
IIIIaiioiiioar	Sep 19, 2019	Lack of pul- monary improve- ment	ressive dose y 4 weeks			Ш			Ċ
SSIVE ATIU III	Jul 25, 2019	Lung involve- ment	Immunosuppressive dose 2 g/kg every 4 weeks	ease /kg/d]	375 mg/ $/$ m <sup>2</sup> every 2 weeks				
illullosupple	Jun 17, 2019	Surgery	느	Increase [1 mg/kg/d]					Ċ
n noses of IIIII	Jun 2018	First pemphi- gus symp- toms							
Table 1. Dates and doses of infiliatiosappressive and infiliation output growth in presented pagent	Date	Clinical manifesta- tions	Intravenous immuno- globulins	Prednisone (per os)	Rituximab (i.v. infusion)	Tocilizumab (i.v. infusion)		Fluticasone & salmeterol (per inhalation)	

i.v. – intravenous

[6], and the exact dose and length of tocilizumab treatment still needs to be determined.

## **Acknowledgments**

The authors wish to thank Mr. Edward Lowczowski and Mr. Edward Clarke for providing language help.

### **Authors' contributions**

AM, SS — analysis of clinical data, literature search, data analysis, writing manuscript. JK, MG — provision of histopathological images with descriptions. DB — provision of computed tomography and magnetic resonance images. AL, JN — provision of clinical data. JT — provision of clinical data, analysis of clinical data, literature search, data analysis. All authors — critical revision and final approval.

#### Conflict of interest

The authors declare no conflict of interest.

## **Financial support**

None.

#### **Ethics**

The work described in this article has been carried out in accordance with The Code of Ethics of the World Medical Association (Declaration of Helsinki) for experiments involving humans; EU Directive 2010/63/EU for animal experiments and uniform requirements for manuscripts submitted to biomedical journals.

## References

- Borocco C, Ballot-Schmit C, Ackermann O, et al. The French paediatric cohort of Castleman disease: a retrospective report of 23 patients. Orphanet J Rare Dis. 2020; 15(1): 95, doi: 10.1186/s13023-020-1345-5, indexed in Pubmed: 32303241.
- van Rhee F, Oksenhendler E, Srkalovic G, et al. International evidence-based consensus diagnostic and treatment guidelines for unicentric Castleman disease. Blood Adv. 2020; 4(23): 6039–6050, doi: 10.1182/bloodadvances.2020003334, indexed in Pubmed: 33284946.
- Nishimoto N, Terao K, Mima T, et al. Mechanisms and pathologic significances in increase in serum interleukin-6 (IL-6) and soluble IL-6 receptor after administration of an anti-IL-6 receptor antibody, tocilizumab, in patients with rheumatoid arthritis and Castleman disease. Blood. 2008; 112(10): 3959–3964, doi: 10.1182/blood-2008-05-155846. indexed in Pubmed: 18784373.
- Raza HA, Nokes BT, Rosenthal AC, et al. Unicentric castleman disease complicated by paraneoplastic bronchiolitis obliterans and pemphigus. Respir Med Case Rep. 2018; 25: 129–132, doi: 10.1016/j.rmcr.2018.08.002, indexed in Pubmed: 30128272.
- Gu L, Ye S. Tocilizumab cannot prevent the development of bronchiolitis obliterans in patients with Castleman disease-associated paraneoplastic pemphigus. J Clin Rheumatol. 2019; 25(5): e77-e78, doi: 10.1097/RHU.000000000000675, indexed in Pubmed: 29389687.
- Turcotte LM, Correll CK, Reed RC, et al. Sustained remission of severe multicentric Castleman disease following multiagent chemotherapy and tocilizumab maintenance. Pediatr Blood Cancer. 2014; 61(4): 737-739, doi: 10.1002/pbc.24761, indexed in Pubmed: 24019247.