

Perineural invasion is a significant prognostic factor in oral squamous cell carcinoma: a systematic review and meta-analysis

Article

Published Version

Creative Commons: Attribution 4.0 (CC-BY)

Open Access

Binmadi, Nada ORCID logoORCID: <https://orcid.org/0000-0002-2200-6206>, Alsharif, Maha ORCID logoORCID: <https://orcid.org/0000-0002-0997-7171>, Almazrooa, Soulafa ORCID logoORCID: <https://orcid.org/0000-0001-6350-3578>, Aljohani, Suad ORCID logoORCID: <https://orcid.org/0000-0002-4169-6046>, Akeel, Sara ORCID logoORCID: <https://orcid.org/0000-0001-8006-1185>, Osailan, Samira, Shahzad, Muhammad, Elias, Wael and Mair, Yasmin (2023) Perineural invasion is a significant prognostic factor in oral squamous cell carcinoma: a systematic review and meta-analysis. *Diagnostics*, 13 (21). 3339. ISSN 2075-4418 doi: <https://doi.org/10.3390/diagnostics13213339> Available at <https://centaur.reading.ac.uk/113919/>

It is advisable to refer to the publisher's version if you intend to cite from the work. See [Guidance on citing](#).

To link to this article DOI: <http://dx.doi.org/10.3390/diagnostics13213339>

Publisher: MDPI AG

All outputs in CentAUR are protected by Intellectual Property Rights law, including copyright law. Copyright and IPR is retained by the creators or other copyright holders. Terms and conditions for use of this material are defined in the [End User Agreement](#).

www.reading.ac.uk/centaur


CentAUR

Central Archive at the University of Reading

Reading's research outputs online

Systematic Review

Perineural Invasion Is a Significant Prognostic Factor in Oral Squamous Cell Carcinoma: A Systematic Review and Meta-Analysis

Nada Binmadi ^{1,*}, Maha Alsharif ¹, Soulafa Almazrooa ¹, Suad Aljohani ¹, Sara Akeel ¹, Samira Osailan ², Muhammad Shahzad ^{3,4}, Wael Elias ¹ and Yasmin Mair ¹

¹ Department of Oral Diagnostic Sciences, King Abdulaziz University Faculty of Dentistry, Jeddah 21589, Saudi Arabia; mtyalsharif@kau.edu.sa (M.A.); salmazrooa@kau.edu.sa (S.A.); sraljohani@kau.edu.sa (S.A.); yhmair@kau.edu.sa (Y.M.)

² Department of Oral and Maxillofacial Surgery, King Abdulaziz University Faculty of Dentistry, Jeddah 21589, Saudi Arabia

³ Institute of Basic Medical Sciences, Khyber Medical University, Hayat Abad Phase 5, Peshawar 25110, Pakistan; muhammad.shahzad@reading.ac.uk

⁴ School of Biological Sciences, Health and Life Sciences Building, University of Reading, Reading RG6 6AX, UK

* Correspondence: nmadi@kau.edu.sa

Abstract: (1) Objectives: This systematic review and meta-analysis aimed to summarize current evidence regarding the prognostic role of perineural invasion (PNI) in patients with oral squamous cell carcinoma (OSCC). (2) Methods: We searched Cochrane Central, ProQuest, PubMed, Scopus, Science Direct, and Web of Science, using relevant keywords to identify eligible articles. Two independent reviewers conducted two-stage screening, data extraction, and quality assessment. The risk of bias was assessed using the Newcastle–Ottawa Scale (NOS) criteria. All analyses were performed using comprehensive meta-analysis (CMA; version 3.3.070) software. (3) Results: The study included 101 published articles encompassing 26,062 patients. The pooled analyses showed that PNI was associated with significantly worse overall survival (OS; HR = 1.45, 95% CI: 1.32–1.58; $p < 0.001$), worse disease-specific survival (DSS; HR = 1.87, 95% CI: 1.65–2.12; $p < 0.001$), and worse disease-free survival (DFS; HR = 1.87, 95% CI: 1.65–2.12; $p < 0.001$). Similarly, both local recurrence-free survival (LRFS) and regional recurrence-free survival (RRFS) were worse in patients with PNI (HR = 2.31, 95% CI: 1.72–3.10, $p < 0.001$; and HR = 2.04, 95% CI: 1.51–2.74, $p < 0.001$), respectively. The random-effect estimate of three studies demonstrated that the presence of PNI was associated with worse failure-free survival (FFS; HR = 2.59, 95% CI: 1.12–5.98, $p < 0.001$). (4) Conclusions: The current evidence suggests that PNI can be used as an independent predictor of the prognosis for patients with OSCC. The presence of PNI was associated with worse OS, DFS, DSS, FFS, and with recurrence. Asian patients and patients with extra-tumoral or peripheral PNI invasion were associated with worse prognosis.

Keywords: perineural invasion; oral squamous cell carcinoma; overall survival; recurrence; meta-analysis



Citation: Binmadi, N.; Alsharif, M.; Almazrooa, S.; Aljohani, S.; Akeel, S.; Osailan, S.; Shahzad, M.; Elias, W.; Mair, Y. Perineural Invasion Is a Significant Prognostic Factor in Oral Squamous Cell Carcinoma: A Systematic Review and Meta-Analysis. *Diagnostics* **2023**, *13*, 3339. <https://doi.org/10.3390/diagnostics13213339>

Academic Editors: Benedetta Nacmias and Francesco Inchingolo

Received: 21 August 2023

Revised: 17 October 2023

Accepted: 26 October 2023

Published: 30 October 2023



Copyright: © 2023 by the authors. Licensee MDPI, Basel, Switzerland. This article is an open access article distributed under the terms and conditions of the Creative Commons Attribution (CC BY) license (<https://creativecommons.org/licenses/by/4.0/>).

1. Introduction

Oral squamous cell carcinoma (OSCC) is also known as oral cancer. It is the 16th most common type of cancer across the globe and constitutes around 95% of head and neck cancers [1,2]. While the prognosis of OSCC is generally poor [3,4], that of some subtypes, such as oral tongue SCC (OTSCC), are even worse [5,6]. One of the many possible reasons for poor prognosis among cancer patients is metastasis, which is the invasion and spread of cancerous cells to other sites in the body than from where it originated. One such route of cancer spread/metastasis is via the nervous system, a process known as perineural tumor

growth. PNI is characterized by the presence of tumor cells around one-third of the nerve or the presence of tumor cells inside the epineurium, perineural space, or nerve sheath, and is usually assessed via the histological examination of tissues [7]. PNI is a common occurrence in many types of cancers, including cervical (9–31%), colorectal (16–39%), head and neck (5.2–90%), prostate (12–84%), biliary tract tumors (56–88%), gastric (7–76%), and pancreatic cancer (70–100%) [8]. With the exception of prostate cancer, where the PNI is linked to locoregional recurrence, PNI is independently related to a worse prognosis and shorter survival in all of these other malignancies [8]. Leibig et al. and others have characterized PNI in head and neck cancer as neoplastic cells infiltrating the perineurium layer, tracking through nerves, and/or enclosing at least one-third of the nerve's circumference [7,9]. Head and neck squamous cell carcinoma (HNSCC) patients with PNI are more likely to have poor outcomes, thereby necessitating adjuvant treatment modalities [10,11]. Similarly, in oral cancer, PNI is a significant predictor of a poor prognosis, and its presence is considered a clinical indication for radiotherapy and systemic treatment [6,12–15]. Elective neck dissection, especially for stage 1 and 2 diseases, may be required because of the association between PNI and OTSCC depth of invasion [16,17]. Incorporating PNI into OTSCC staging systems has been recommended by several studies [18]; nonetheless, there are still significant discrepancies in their findings. It is common practice for pathologists to document PNI, and its presence may have implications for how patients are treated. Therefore, this systematic review and meta-analysis is aimed at summarizing the available evidence on the prognostic role of PNI in patients with OSCC.

2. Materials and Methods

For a systematic review of interventions, we used the Preferred Reporting Items for Systematic Reviews and Meta-Analyses (PRISMA) checklist and the Cochrane handbook. [19,20]. We filed our systematic review and meta-analysis with the PROSPERO international prospective register of systematic reviews (registration number: CRD42022371657).

2.1. Eligibility Criteria

This study included studies matching the following eligibility criteria:

1. Population: Studies that included patients with OSCC irrespective of the lesion site, type, size, thickness, depth, stage, or differentiation.
2. Exposure: Studies that reported data regarding the prevalence of PNI and its type or location.
3. Comparison: Studies that compared between patients with and without PNI.
4. Outcomes: Studies that reported data regarding the association between the presence of PNI and overall survival (OS), disease-specific survival (DSS), disease-free survival (DFS), and recurrence rate.
5. Study design: Observational studies (case-control, cohort, and cross-sectional).
6. The selected articles were restricted to those published in the English language.

The exclusion criteria were as follows:

1. Case reports and conference abstracts.
2. Studies that reported/published in a language other than English.
3. In vitro studies or studies involving animal models.
4. Duplicate articles

2.2. Information Sources and Search Strategy

Initially, we searched Cochrane Central, ProQuest, PubMed, Scopus, Science Direct, and Web of Science databases using the following keywords "(squamous cell carcinoma OR squamous carcinoma) AND (perineural invasion OR perineural extension OR perineural infiltration) AND oral" in March 2019. The literature was further updated in 2022, to find and include more recent research studies on this topic. Databases were searched from their inception to the search date. Furthermore, all included citations' reference lists were

searched. The retrieved citations were imported and stored in a single library in EndNote X9 software, and duplicate publications were eliminated.

2.3. Selection Process and Data Extraction

A data collection sheet that included the research ID, publication year, title, abstract, keywords, DOI, and URL was built using Microsoft Excel. Two independent reviewers (NB and SA) conducted the selection process in two steps. In the initial step, the reviewers screened the title and abstract of all studies identified in the literature search to determine which studies would advance to the subsequent step (full-text screening), where reviewers would carefully assess whether each study fulfilled the requirements of inclusion. Any conflict between the reviewers were resolved by the third reviewer (YM).

Two reviewers (NB and SA) collected the following data from the eligible studies independently into a pre-prepared Excel spreadsheet covering different parameters, including enrolled patient demographics (age and sex), study characteristics (study groups, study date, follow-up time, total number of samples, study country, and main conclusions), lesion characteristics (type, size, location, size, thickness, depth, and surgical margins), and outcomes (PNI, recurrence, OS, DSS, and DFS). Any discrepancies were discussed and resolved by the third reviewer (YM).

2.4. Risk of Bias and Quality Assessment

Two writers (NB and MA) separately completed quality assessments. Discrepancies in the assessment process were handled by discussion until agreement was reached. Newcastle–Ottawa Scale (NOS) criteria were used to assess the risk of bias in the included research [21]. The Newcastle–Ottawa Scale consists of 8 items divided into 3 domains, with a maximum score of 9. A study with a score of 7–9 is deemed as good quality, 4–6 as fair quality, and 0–3 as poor quality.

2.5. Statistical Analyses

The DerSimonian–Laird random-effects model [22] was used for meta-analysis. Comprehensive meta-analysis (CMA; Englewood, NJ, USA: version 3.3.070) was used for statistical analyses. Fixed-effect or random-effects meta-analyses utilizing the inverse variance weighting method yielded pooled estimates of the hazard ratios (HRs), with a confidence interval (CI) of 95% based on published confidence intervals for these HRs. Using the I^2 statistic, we calculated the percentage of the degree of heterogeneity and inconsistency among studies. The categorizing values of 25%, 50%, and 75% indicated low, moderate, and high levels of heterogeneity, respectively. If the heterogeneity was significant and I^2 was greater than 50%, the random-effects model was used; otherwise, the fixed-effects model was used. To resolve heterogeneity, sequential sensitivity analysis was used, which involves deleting one study from each scenario. Subgroup analysis was also carried out to reduce the risk of inconsistency. Based on the parameters of Egger’s test, publication bias was assessed, and a funnel plot was created for forest plots with 10 or more studies [23]. A p -value of less than 0.05 was considered significant.

3. Results

3.1. Search Results

We searched six authentic databases (Cochrane Central, ProQuest, PubMed, Scopus, Science Direct, and Web of Science) and found 5475 references matching our inclusion criteria. Using Endnote software version 20.1, we eliminated duplicate references and obtained a total of 4992 research articles that were further screened. Title and abstract screening resulted in the exclusion of a further 4978 citations from our study because these studies were either published in a language other than English, or based on animal models, or were case reports, reviews, letters, or irrelevant articles. Subsequently, full-text screening was applied to the remaining studies (194 articles). Finally, we included 101 published articles that included a total of 26,062 patients, which discussed the incidence of perineural invasion among

oral squamous cell carcinoma patients and its association with other co-morbidities and mortality rates [4,10,11,16,24–116]. Out of these studies, 43 articles were included in our qualitative analysis (systematic review) [4,11,16,26,29–33,37,43–45,47,48,52,55–57,59,61,62,68,72,73,75,78,80,85,86,88,89,91,92,99,101–103,108,109,113,115,116], and 58 articles were included in our quantitative analysis (meta-analysis) [10,18,24,25,27,28,34–36,38–42,46,49–51,53,54,58,60,64–67,69–71,74,76,77,79,81–84,87,90,93–98,100,104–107,110–112,114,117–120]. The study flow diagram for the study selection process is shown in Figure 1.

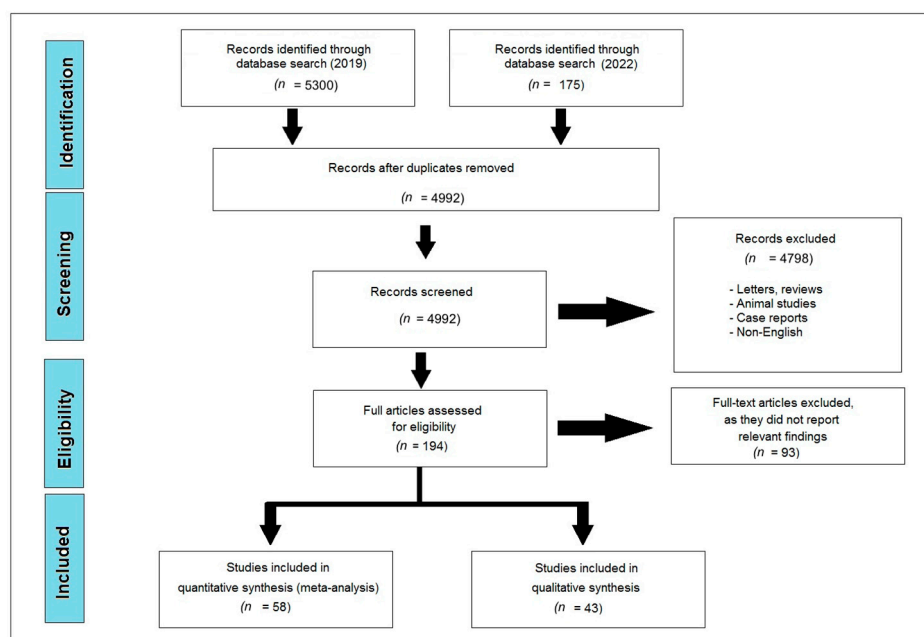

Figure 1. PRISMA flow diagram.

3.2. Characteristics of Included Studies

The year of publication ranged from 1995 to 2021. The majority of the published studies ($n = 25$) were reported from Taiwan, followed by India ($n = 17$), the USA ($n = 15$), China ($n = 8$), Australia ($n = 5$), Italy ($n = 5$), Brazil ($n = 4$), and three each from the UK, Germany, Israel, and the rest of the world. In terms of the study design of these included studies, 95 studies were cohort studies, 3 were case-control studies, 2 were cross-sectional studies, and 2 were case-series. The average percentage of men among the included studies was 72.31%. The range of follow-up was 1–10 years. The characteristics of included studies and patients are summarized in Supplementary Table S1.

3.3. Quality Assessment of Included Studies

Based on the used tools, we found that 70% of the cohort studies, 67% of the case-control studies, 50% of the cross-sectional studies, and all of the case-series were deemed as “Good”. Only 10% of the cohort studies were deemed as “Poor”, as shown in Figure 2.



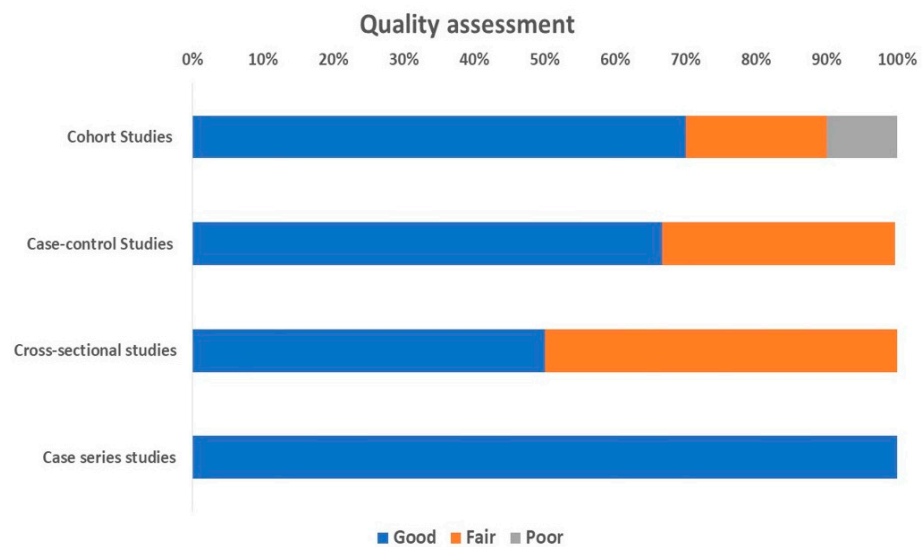

Figure 2. Quality assessment of included studies.

3.4. Meta-Analysis

3.4.1. Overall Survival (OS)

The pooled analysis of HRs extracted from 20 studies showed that PNI was associated with significantly increased HRs in terms of OS (HR = 1.45, 95% CI: 1.32–1.58; $p < 0.001$), as shown in Figure 3. These pooled data were mildly heterogenous ($I^2: 37\%$; $p = 0.05$). We found a potential risk of publication bias (Eggers’ test p -value = 0.002), which could be resolved by trimming seven studies, resulting in HR = 1.35 (95% CI: 1.24–1.48), as shown in Figure 4. Subgroup analysis showed that the worst OS was found in China (HR = 2.42, 95% CI: 1.54–3.80), followed by India (HR = 1.77, 95% CI: 1.42–2.22), the USA (HR = 1.74, 95% CI: 1.02–2.96), Brazil (HR = 1.66, 95% CI: 1.12–2.45), and Taiwan (HR = 1.32, 95% CI: 1.11–1.57). Moreover, the presence of PNI was associated with worse OS in the hard palate and mandible (HR = 2.69, 95% CI: 1.54–4.70), followed by the tongue (HR: 2.06, 95% CI: 1.38–3.06), in the tongue and floor of the mouth (HR = 1.77, 95% CI: 1.20–2.63), the tongue and buccal mucosa (HR = 1.41, 95% CI: 1.03–1.93), and in the oral cavity (HR = 1.40, 95% CI: 1.19–1.63), Table 1.

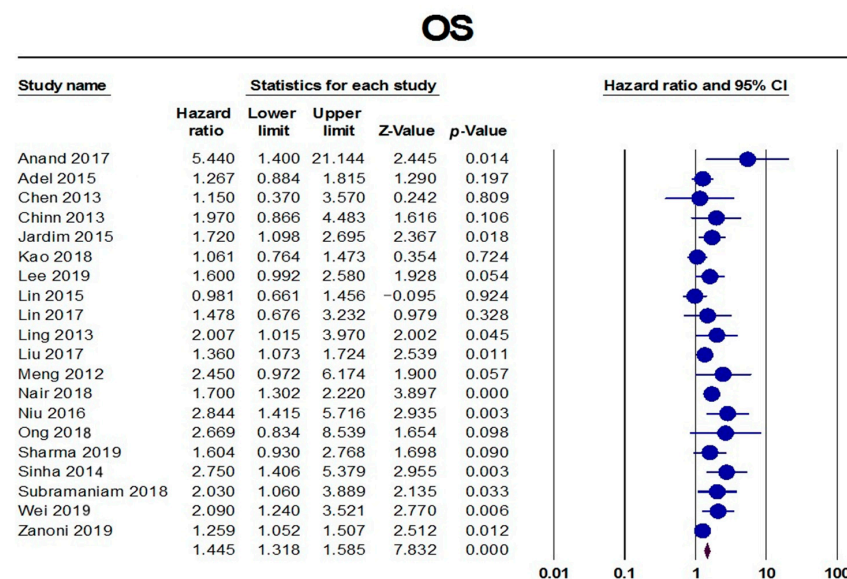

Figure 3. Pooled analysis of OS [10,25,28,34,35,51,53,60,65–67,71,74,76,77,87,90,92,104,114].

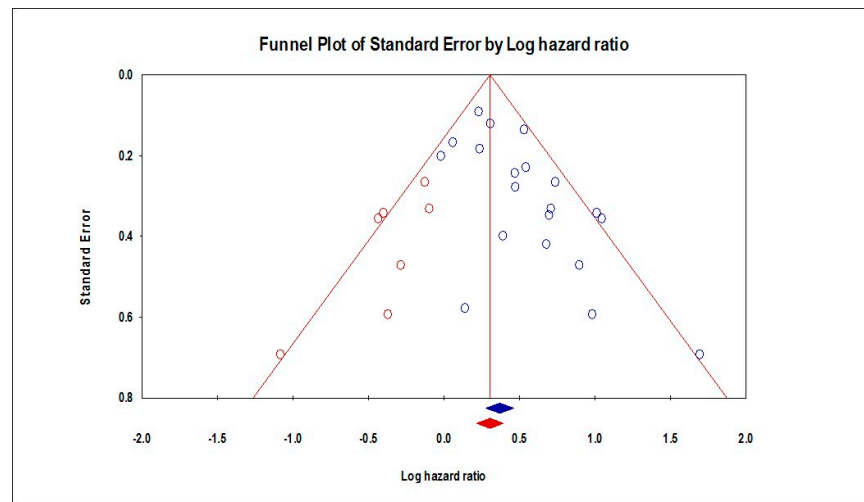

Figure 4. Funnel plot of OS.

Table 1. Subgroup analyses of OS.

| Domain | Subgroup | No. Studies | HR (95% CI) | p-Value | Heterogeneity |
|----------------|---------------------------|-------------|------------------|---------|---------------------------------|
| Country | USA | 3 | 1.74 (1.02–2.96) | 0.041 | I ² : 65%; p = 0.058 |
| | India | 4 | 1.77 (1.42–2.22) | <0.001 | I ² : 0.4%; p = 0.39 |
| | China | 3 | 2.42 (1.54–3.80) | <0.001 | I ² : 0%; p = 0.770 |
| | Taiwan | 8 | 1.32 (1.11–1.57) | 0.002 | I ² : 25%; p = 0.23 |
| | Brazil | 2 | 1.66 (1.12–2.45) | 0.011 | I ² : 0%; p = 0.742 |
| Sample size | ≥150 | 12 | 1.48 (1.27–1.73) | <0.001 | I ² : 44%; p = 0.052 |
| | <150 | 8 | 1.74 (1.33–2.26) | <0.001 | I ² : 19%; p = 0.280 |
| Site of tumor | Tongue | 3 | 2.06 (1.38–3.06) | <0.001 | I ² : 0%; p = 0.425 |
| | Oral cavity | 8 | 1.40 (1.19–1.63) | <0.001 | I ² : 23%; p = 0.243 |
| | Tongue/floor of the mouth | 2 | 1.77 (1.20–2.63) | 0.004 | I ² : 0%; p = 0.776 |
| | Tongue/buccal mucosa | 5 | 1.41 (1.03–1.93) | 0.032 | I ² : 55%; p = 0.06 |
| | Other ** | 2 | 2.69 (1.54–4.70) | <0.001 | I ² : 0%; p = 0.801 |
| Stage of tumor | Early | 4 | 1.56 (1.12–2.17) | 0.009 | I ² : 15%; p = 0.315 |
| | Advanced | 6 | 1.52 (1.27–1.81) | <0.001 | I ² : 0%; p = 0.422 |
| | Both | 10 | 1.56 (1.26–1.92) | <0.001 | I ² : 57%; p = 0.012 |

** Hard palate and mandible.

3.4.2. Disease-Free Survival (DFS)

The random-effects model that included 18 studies showed a significant association between the presence of PNI and a worse DFS (HR = 1.72, 95% CI: 1.59–1.87; $p < 0.001$), as shown in Figure 5. These pooled data were homogenous (I²: 23%; $p = 0.183$), with a significant risk of publication bias ($p < 0.001$), as shown in Figure 6. By excluding seven studies from the analysis, the effect size adjusted to HR = 1.64 (95% CI: 1.52–1.78). Subgroup analyses demonstrated that studies from the USA reported a worse DFS (HR = 2.70, 95% CI: 1.55–4.72), followed by studies from China (HR = 1.96, 95% CI: 1.49–2.58), India (HR = 1.92, 95% CI: 1.62–2.27), Taiwan (HR = 1.77, 95% CI: 1.33–2.36), and Brazil (HR = 1.71, 95% CI: 1.15–2.53). Moreover, the presence of PNI was associated with a worse DFS when PNI occurred in the hard palate and mandible (HR = 2.60, 95% CI: 1.45–4.66), followed by the tongue (HR = 2.24, 95% CI: 1.78–2.83), in the oral cavity (HR = 1.79, 95% CI: 1.41–2.29), in

the tongue and buccal mucosa (HR = 1.77, 95% CI: 1.45–2.15), and in the tongue and floor of the mouth (HR = 1.57, 95% CI: 1.40–1.75). Patients with an early tumor stage had a worse DFS (HR = 2.01, 95% CI: 1.57–2.63) compared to those with an advanced stage (HR = 1.83, 95% CI: 1.48–2.27). Regarding the location of the PNI, patients with extra-tumoral invasion had a worse DFS (HR = 2.59, 95% CI: 2.39–2.81) compared to those with peripheral invasion (HR = 2.33, 95% CI: 1.98–2.74), as shown in Table 2.

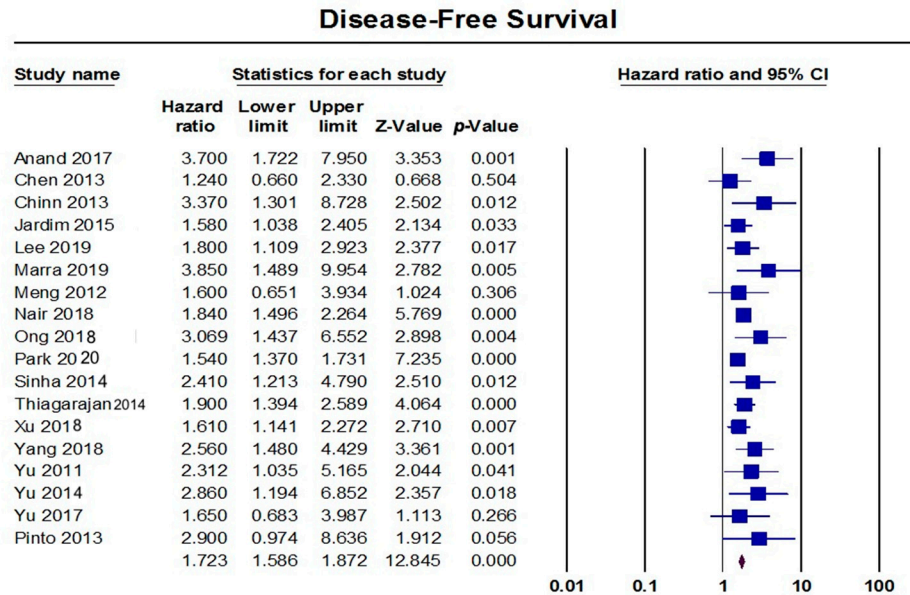

Figure 5. Pooled analysis of DFS [28,34,35,51,60,69,71,74,77,79,82,90,100,106,107,110–112].

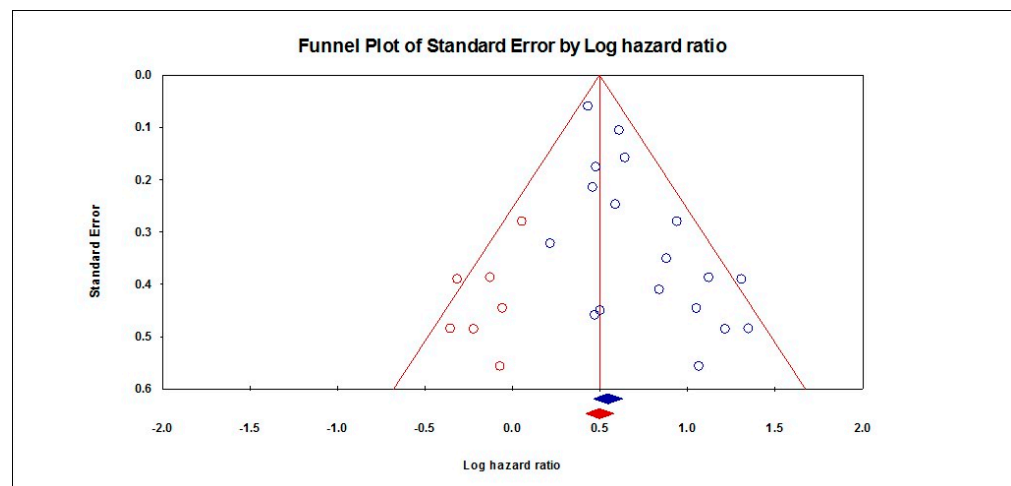

Figure 6. Funnel plot of DFS.

Table 2. Subgroup analysis of DFS.

| Domain | Subgroup | No. Studies | HR (95% CI) | p-Value | Heterogeneity |
|-----------------|---------------------------|-------------|------------------|---------|--|
| Country | USA | 2 | 2.70 (1.55–4.72) | <0.001 | I ² : 0%; <i>p</i> = 0.576 |
| | India | 3 | 1.92 (1.62–2.27) | <0.001 | I ² : 33%; <i>p</i> = 0.224 |
| | China | 3 | 1.96 (1.49–2.58) | <0.001 | I ² : 43%; <i>p</i> = 0.173 |
| | Taiwan | 6 | 1.77 (1.33–2.36) | <0.001 | I ² : 0%; <i>p</i> = 0.718 |
| | Brazil | 2 | 1.71 (1.15–2.53) | 0.007 | I ² : 3%; <i>p</i> = 0.309 |
| | Other * | 2 | 1.56 (1.40–1.75) | <0.001 | I ² : 71%; <i>p</i> = 0.06 |
| Sample size | ≥150 | 6 | 1.88 (1.64–2.16) | <0.001 | I ² : 0%; <i>p</i> = 0.597 |
| | <150 | 12 | 1.64 (1.48–1.87) | <0.001 | I ² : 31%; <i>p</i> = 0.139 |
| Site of tumor | Tongue | 5 | 2.24 (1.78–2.83) | <0.001 | I ² : 0%; <i>p</i> = 0.514 |
| | Oral cavity | 5 | 1.79 (1.41–2.29) | <0.001 | I ² : 0%; <i>p</i> = 0.756 |
| | Tongue/floor of the mouth | 4 | 1.57 (1.40–1.75) | <0.001 | I ² : 21%; <i>p</i> = 0.284 |
| | Tongue/buccal mucosa | 2 | 1.77 (1.45–2.15) | <0.001 | I ² : 26%; <i>p</i> = 0.244 |
| | Other ** | 2 | 2.60 (1.45–4.66) | 0.001 | I ² : 48%; <i>p</i> = 0.164 |
| Stage of tumor | Early | 5 | 2.01 (1.57–2.63) | <0.001 | I ² : 56%; <i>p</i> = 0.057 |
| | Advanced | 5 | 1.83 (1.48–2.27) | <0.001 | I ² : 30%; <i>p</i> = 0.222 |
| | Both | 11 | 1.68 (1.54–1.84) | <0.001 | I ² : 5%; <i>p</i> = 0.396 |
| Location of PNI | Extra-tumoral | 2 | 2.59 (2.39–2.81) | <0.001 | I ² : 55%; <i>p</i> = 0.135 |
| | Intra-tumoral | 1 | 1.22 (0.47–3.16) | 0.682 | - |
| | Peripheral | 1 | 2.33 (1.98–2.74) | <0.001 | - |
| | Unknown | 17 | 1.72 (1.58–1.87) | <0.001 | I ² : 27%; <i>p</i> = 0.142 |

* Australia and Italy. ** Hard palate and bucco/alveolar.

3.4.3. Disease-Specific Survival (DSS)

The random-effect model that included 15 studies showed a significant association between the presence of a PNI and a worse DSS (HR = 1.87, 95% CI: 1.65–2.12; *p* < 0.001), Figure 7. These pooled data were homogenous (I²: 29%; *p* = 0.138), with a significant risk of publication bias (*p* = 0.032), Figure 8. By trimming six studies from the analysis, the effect size was adjusted to HR = 1.67 (95% CI: 1.49–1.87). Subgroup analyses demonstrated that Australian studies reported a worse DSS (HR = 2.29, 95% CI: 1.75–2.98), followed by studies from the USA (HR = 2.20, 95% CI: 1.29–3.78), China (HR = 1.86, 95% CI: 1.45–2.40), and Taiwan (HR = 1.82, 95% CI: 1.43–2.32). Moreover, the presence of a PNI was associated with a worse DSS when PNI occurred in the tongue (HR = 2.87, 95% CI: 1.83–4.51), in the oral cavity (HR = 1.56, 95% CI: 1.40–1.94), in the tongue and buccal mucosa (HR = 1.76, 95% CI: 1.23–2.51), or in the tongue and floor of the mouth (HR = 2.31, 95% CI: 1.78–2.98). Similarly, patients with an early tumor stage were associated with a worse DSS (HR = 2.17, 95% CI: 1.62–2.93) compared to those with an advanced stage (HR = 1.83, 95% CI: 1.30–2.58). Regarding the location of the PNI, patients with extra-tumoral invasion were associated with a worse DSS (HR = 2.28, 95% CI: 1.87–2.78) compared to those with an intra-tumoral (HR = 2.06, 95% CI: 1.57–2.71) or a peripheral invasion (HR = 1.90, 95% CI: 1.10–3.25). Regarding the size of the PNI, a larger size was associated with a worse DSS compared to a smaller size (HR = 1.74, 95% CI: 1.19–2.52 vs. HR = 1.45, 95% CI: 0.81–2.60), Table 3.

Table 3. Subgroups of DSS.

| Domain | Subgroup | No. Studies | HR (95% CI) | p-Value | Heterogeneity |
|-----------------|---------------------------|-------------|------------------|---------|---------------------------------|
| Country | USA | 4 | 2.20 (1.29–3.78) | <0.001 | I ² : 64%; p = 0.039 |
| | China | 2 | 1.86 (1.45–2.40) | <0.001 | I ² : 0%; p = 0.837 |
| | Taiwan | 6 | 1.82 (1.43–2.32) | <0.001 | I ² : 9%; p = 0.353 |
| | Australia | 3 | 2.29 (1.75–2.98) | <0.001 | I ² : 20%; p = 0.283 |
| Sample size | ≥150 | 12 | 1.81 (1.59–2.06) | <0.001 | I ² : 27%; p = 0.172 |
| | <150 | 3 | 2.82 (1.79–4.46) | <0.001 | I ² : 0%; p = 0.564 |
| Site of tumor | Tongue | 3 | 2.87 (1.83–4.51) | <0.001 | I ² : 0%; p = 0.567 |
| | Oral cavity | 6 | 1.65 (1.40–1.94) | <0.001 | I ² : 31%; p = 0.199 |
| | Tongue/floor of the mouth | 4 | 2.31 (1.78–2.98) | <0.001 | I ² : 0%; p = 0.456 |
| | Tongue/buccal mucosa | 2 | 1.76 (1.23–2.51) | 0.002 | I ² : 0%; p = 0.548 |
| Stage of tumor | Early | 6 | 2.17 (1.62–2.93) | <0.001 | I ² : 0%; p = 0.508 |
| | Advanced | 2 | 1.83 (1.30–2.58) | 0.001 | I ² : 0%; p = 0.454 |
| | Both | 9 | 1.82 (1.49–2.22) | <0.001 | I ² : 46%; p = 0.063 |
| Location of PNI | Extra-tumoral | 2 | 2.28 (1.87–2.78) | <0.001 | I ² : 30%; p = 0.230 |
| | Intra-tumoral | 3 | 2.06 (1.57–2.71) | <0.001 | I ² : 0%; p = 0.854 |
| | Peripheral | 3 | 1.90 (1.10–3.25) | 0.019 | I ² : 75%; p = 0.017 |
| Size | >1 | 2 | 1.45 (0.81–2.60) | 0.214 | I ² : 0%; p = 0.397 |
| | <1 | 3 | 1.74 (1.19–2.52) | 0.004 | I ² : 0%; p = 0.899 |

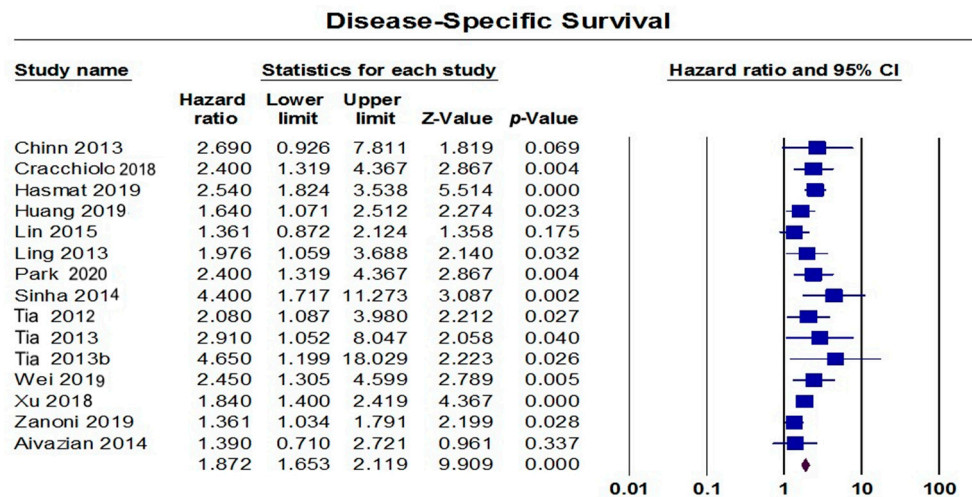

Figure 7. Pooled analysis of DSS [10,27,35,36,42,49,66,79,90,95–97,104,106,114].

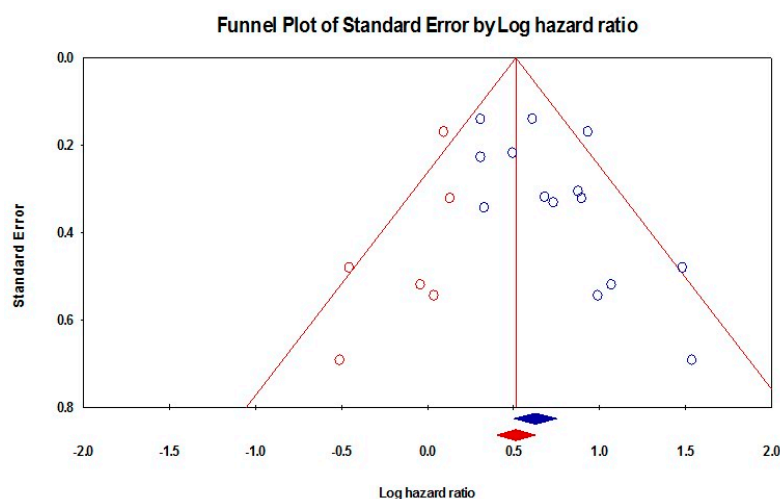

Figure 8. Funnel plot of DSS.

3.4.4. Local Recurrence-Free Survival

The pooled analysis that included 12 studies demonstrated that the presence of PNI was associated with a worse LRFS (HR = 2.31, 95% CI: 1.72–3.10, $p < 0.001$). These pooled data were heterogenous (I^2 : 50%; $p = 0.017$). By excluding two studies (Lin et al., 2015 and Hasmat et al., 2019) [42,66], this heterogeneity was resolved (I^2 : 16%; $p = 0.287$), and the effect size was significant (HR = 2.62, 95% CI: 2.03–3.38, $p < 0.001$).

3.4.5. Regional Recurrence-Free Survival

The fixed-effect estimate that included four studies demonstrated that the presence of PNI was associated with a worse RRFs (HR = 2.04, 95% CI: 1.51–2.74, $p < 0.001$). These pooled data were homogenous (I^2 : 14%; $p = 0.32$).

3.4.6. Failure Free Survival

The random-effect estimate that included three studies showed that the presence of a PNI was associated with a worse FFS (HR = 2.59, 95% CI: 1.12–5.98, $p < 0.001$). The pooled data were heterogenous (I^2 : 63%; $p = 0.062$). By excluding Aivazian et al., 2014 [27], this heterogeneity was resolved (I^2 : 0%; $p = 0.484$), and the effect size was HR = 3.91 (95% CI: 1.99–7.65, $p < 0.001$).

4. Discussion

Recently, many research studies have evaluated the role of PNI in OSCC clinical outcomes. However, these findings are still contradictory. The goal of this meta-analysis was to evaluate whether individuals with OSCC and PNI had worse prognoses compared to non-PNI cases. The overall results of our study revealed that PNI was likely to worsen OS, DFS, DSS, LRFS, RRFs, and FFS. In terms of OS, we found that a worse OS occurred in Asian countries compared to in Europe and America. These findings are not unusual since Asian countries have the highest prevalence of OSCC. According to the Global Cancer Observatory (GCO) 2020 report [121], of the total 377,713 cases of OSCC worldwide, the highest number of cases was reported in Asian countries (248,360), followed by Europe (65,279), and North America (27,469). Similar trends were also reported in a number of studies wherein most of the cases included were reported from Asian countries, and, as such, more data from Europe and America are needed to further clarify the role of a PNI in prognosis. In terms of PNI extension, the size of the nerve involved provided additional prognostic information. For example, in OSCC cases with multifocal PNI, the worst DSS was observed when the size of the nerve involved exceeded 1 mm, and a better prognosis was observed if the size was less than 1 mm. Survival was also dependent on the location of the tumor. Worse OS and DFS were associated with the presence of PNI in the hard

palate and mandible, followed by in the tongue and oral cavity. Furthermore, the DSS was significantly worse among patients who had PNI and OTSCC than among those who had PNI in any other site in the oral cavity.

Our study results are in concordance with the findings of a recent meta-analysis of patients with OTSCC, wherein the presence of PNI was associated with a worse cancer-specific survival (CSS) (HR = 1.93, $p < 0.001$), a worse DFS (HR = 2.13, $p < 0.001$), a worse OS (HR = 2.13, $p < 0.001$), and a higher risk of LRFS (HR = 1.73, $p = 0.025$). Additionally, only early-stage OTSCC was affected by PNI in terms of locoregional recurrence. However, CSS, DFS, and OS were affected in all stages of OTSCC [122]. Another meta-analysis that investigated the prognostic role of PNI in HNSCC demonstrated that PNI was significantly associated with OS (HR = 2.80, $p < 0.001$), DFS (HR = 2.42, $p < 0.001$), and DSS (HR = 2.60, $p < 0.001$) [123]. Based on our findings, the prognostic value of PNI in OSCC has been established. Patients with OSCC may benefit from more aggressive treatment if their PNI levels are elevated. Research evidence also suggests that the patients with skin, oral, and colorectal cancer should undergo PNI testing, which will help clinicians to plan better treatment and management strategies [34,36]. For example, in patients with OSCC and PNI, Yang et al. [80] found that elective neck dissection targeting macroscopic disease did not enhance the prognosis, thereby requiring adjuvant radiation and systemic therapy. However, it is too early to recommend and endorse this strategy, and further research is required.

The heterogeneities in this meta-analysis were expected and fell within the accepted limits. Since these studies were reported from different countries across the globe, there were differences in the patients' ethnic backgrounds, and among the study periods, tumor characteristics, and treatment modalities, thereby greatly affecting the prognoses. Additionally, the consistency between the included studies might be affected by interobserver differences, the number of times a tissue section is examined, the histological sectioning method, and the size of the tissue obtained. In order to counter the issue of inconsistency among these studies, we further conducted a subgroup analysis. However, to acquire consistency and reproducibility among interobserver studies, and to minimize subjectivity, accurate identification of PNI is very important, requiring additional standardized reporting to include the diameters of the involved nerves.

Although, our study is the first of its kind in terms of meta-analyses reporting the impact of PNI on the prognosis of OSCC, there are some limitations. The number of prospective studies we included was small and there is the possibility that biases carried over from retrospective studies could have affected our findings. Another limitation is publication bias. However, after the application of trim-and-fill analysis, there was no significant change in the effect size.

5. Conclusions

In conclusion, the current evidence suggests that PNI can be used as an independent predictor for the prognosis of a patient with OSCC. PNI presence was associated with worse OS, DFS, DSS, and FFS, and with recurrence. Asian patients and patients with extra-tumoral or peripheral PNI invasion were associated with a worse prognosis.

Supplementary Materials: The following supporting information can be downloaded at: <https://www.mdpi.com/article/10.3390/diagnostics13213339/s1>, Table S1: The characteristics of included studies and patients.

Author Contributions: Conceptualization, N.B. and Y.M.; methodology, N.B.; validation, M.A., S.A. (Soufafa Almazrooa) and Y.M.; investigation, M.A., S.A. (Soufafa Almazrooa), S.A. (Suad Aljohani), S.A. (Sara Akeel), S.O. and M.S.; resources, N.B. and W.E.; data curation, N.B., S.A. (Suad Aljohani) and Y.M.; writing—original draft preparation, N.B. and M.S.; writing—review and editing, M.A., S.A. (Soufafa Almazrooa), S.A. (Suad Aljohani), S.A. (Sara Akeel), W.E. and S.O.; visualization, N.B. and S.O.; supervision, N.B. and Y.M.; project administration, N.B.; funding acquisition, N.B. All authors have read and agreed to the published version of the manuscript.

Funding: This research was funded by the Deanship of Scientific Research (DSR), King Abdulaziz University, Jeddah, Saudi Arabia, grant number G-1436-254-295.

Institutional Review Board Statement: Not applicable.

Informed Consent Statement: Not applicable.

Data Availability Statement: Those data supporting the findings of this study are available within its Supplementary Materials.

Acknowledgments: The authors would like to thank Eshak Bahbah and his team for their support with the statistical analyses.

Conflicts of Interest: The authors declare no conflict of interest.

References

1. Bray, F.; Ferlay, J.; Soerjomataram, I.; Siegel, R.L.; Torre, L.A.; Jemal, A. Global cancer statistics 2018: GLOBOCAN estimates of incidence and mortality worldwide for 36 cancers in 185 countries. *CA Cancer J. Clin.* **2018**, *68*, 394–424. [[CrossRef](#)] [[PubMed](#)]
2. Siegel, R.L.; Miller, K.D.; Jemal, A. Cancer statistics, 2020. *CA Cancer J. Clin.* **2020**, *70*, 7–30. [[CrossRef](#)] [[PubMed](#)]
3. Pfister, D.G.; Spencer, S.; Adelstein, D.; Adkins, D.; Anzai, Y.; Brizel, D.M.; Bruce, J.Y.; Busse, P.M.; Caudell, J.J.; Cmelak, A.J.; et al. Head and Neck Cancers, Version 2.2020, NCCN Clinical Practice Guidelines in Oncology. *J. Natl. Compr. Cancer Netw.* **2020**, *18*, 873–898. [[CrossRef](#)]
4. Shen, W.R.; Wang, Y.P.; Chang, J.Y.; Yu, S.Y.; Chen, H.M.; Chiang, C.P. Perineural invasion and expression of nerve growth factor can predict the progression and prognosis of oral tongue squamous cell carcinoma. *J. Oral Pathol. Med.* **2014**, *43*, 258–264. [[CrossRef](#)]
5. Kim, Y.J.; Kim, J.H. Increasing incidence and improving survival of oral tongue squamous cell carcinoma. *Sci. Rep.* **2020**, *10*, 7877. [[CrossRef](#)]
6. Rusthoven, K.; Ballonoff, A.; Raben, D.; Chen, C. Poor prognosis in patients with stage I and II oral tongue squamous cell carcinoma. *Cancer* **2008**, *112*, 345–351. [[CrossRef](#)] [[PubMed](#)]
7. Liebig, C.; Ayala, G.; Wilks, J.A.; Berger, D.H.; Albo, D. Perineural invasion in cancer: A review of the literature. *Cancer* **2009**, *115*, 3379–3391. [[CrossRef](#)] [[PubMed](#)]
8. Chen, S.H.; Zhang, B.Y.; Zhou, B.; Zhu, C.Z.; Sun, L.Q.; Feng, Y.J. Perineural invasion of cancer: A complex crosstalk between cells and molecules in the perineural niche. *Am. J. Cancer Res.* **2019**, *9*, 1–21. [[PubMed](#)]
9. Dunn, M.; Morgan, M.B.; Beer, T.W. Perineural invasion: Identification, significance, and a standardized definition. *Dermatol. Surg.* **2009**, *35*, 214–221. [[CrossRef](#)]
10. Ling, W.; Mijiti, A.; Moming, A. Survival pattern and prognostic factors of patients with squamous cell carcinoma of the tongue: A retrospective analysis of 210 cases. *J. Oral Maxillofac. Surg.* **2013**, *71*, 775–785. [[CrossRef](#)]
11. Rajappa, S.K.; Ram, D.; Shukla, H.; Mandal, G.; Venkatasubramanian, M.; Dubey, A.; Agarwal, M.; Kumar, R.; Dewan, A.K. Oncological benefits of postoperative radiotherapy in node-negative early stage cancer of the oral cavity with isolated perineural invasion. *Br. J. Oral Maxillofac. Surg.* **2019**, *57*, 454–459. [[CrossRef](#)] [[PubMed](#)]
12. Babington, S.; Veness, M.J.; Cakir, B.; Gebiski, V.J.; Morgan, G.J. Squamous cell carcinoma of the lip: Is there a role for adjuvant radiotherapy in improving local control following incomplete or inadequate excision? *ANZ J. Surg.* **2003**, *73*, 621–625. [[CrossRef](#)]
13. Bernier, J.; Cooper, J.S.; Pajak, T.F.; van Glabbeke, M.; Bourhis, J.; Forastiere, A.; Ozsahin, E.M.; Jacobs, J.R.; Jassem, J.; Ang, K.K.; et al. Defining risk levels in locally advanced head and neck cancers: A comparative analysis of concurrent postoperative radiation plus chemotherapy trials of the EORTC (#22931) and RTOG (# 9501). *Head Neck* **2005**, *27*, 843–850.
14. Cooper, J.S.; Zhang, Q.; Pajak, T.F.; Forastiere, A.A.; Jacobs, J.; Saxman, S.B.; Kish, J.A.; Kim, H.E.; Cmelak, A.J.; Rotman, M.; et al. Long-term follow-up of the RTOG 9501/intergroup phase III trial: Postoperative concurrent radiation therapy and chemotherapy in high-risk squamous cell carcinoma of the head and neck. *Int. J. Radiat. Oncol. Biol. Phys.* **2012**, *84*, 1198–1205. [[CrossRef](#)]
15. Sher, D.J.; Adelstein, D.J.; Bajaj, G.K.; Brizel, D.M.; Cohen, E.E.W.; Halhore, A.; Harrison, L.B.; Lu, C.; Moeller, B.J.; Quon, H.; et al. Radiation therapy for oropharyngeal squamous cell carcinoma: Executive summary of an ASTRO Evidence-Based Clinical Practice Guideline. *Pract. Radiat. Oncol.* **2017**, *7*, 246–253. [[CrossRef](#)] [[PubMed](#)]
16. Chatzistefanou, I.; Lubek, J.; Markou, K.; Ord, R.A. The role of neck dissection and postoperative adjuvant radiotherapy in cN0 patients with PNI-positive squamous cell carcinoma of the oral cavity. *Oral Oncol.* **2014**, *50*, 753–758. [[CrossRef](#)]
17. Newman, M.; Dziegielewska, P.T.; Nguyen, N.T.A.; Seikaly, H.S.; Xie, M.; O’Connell, D.A.; Harris, J.R.; Biron, V.L.; Gupta, M.K.; Archibald, S.D.; et al. Relationship of depth of invasion to survival outcomes and patterns of recurrence for T3 oral tongue squamous cell carcinoma. *Oral Oncol.* **2021**, *116*, 105195. [[CrossRef](#)]
18. Caponio, V.C.A.; Troiano, G.; Togni, L.; Zhurakivska, K.; Santarelli, A.; Laino, L.; Rubini, C.; Lo Muzio, L.; Mascitti, M. Pattern and localization of perineural invasion predict poor survival in oral tongue carcinoma. *Oral Dis.* **2021**, *29*, 411–422. [[CrossRef](#)] [[PubMed](#)]
19. Higgins, J.P.T.; Green, S. *Cochrane Handbook for Systematic Reviews of Interventions*; Wiley: Hoboken, NJ, USA, 2008.

20. Page, M.J.; McKenzie, J.E.; Bossuyt, P.M.; Boutron, I.; Hoffmann, T.C.; Mulrow, C.D.; Shamseer, L.; Tetzlaff, J.M.; Akl, E.A.; Brennan, S.E.; et al. The PRISMA 2020 statement: An updated guideline for reporting systematic reviews. *BMJ* **2021**, *372*, n71. [[CrossRef](#)]
21. Lo, C.K.; Mertz, D.; Loeb, M. Newcastle-Ottawa Scale: Comparing reviewers' to authors' assessments. *BMC Med. Res. Methodol.* **2014**, *14*, 45. [[CrossRef](#)]
22. Chandler, J.; Higgins, J.P.T.; Deeks, J.J.; Davenport, C.; Clarke, M.J. *Cochrane Handbook for Systematic Reviews of Interventions* Version 5.2.0: Cochrane. 2017. Available online: www.training.cochrane.org/handbook (accessed on 20 August 2023).
23. Davey Smith, G.; Egger, M. Meta-analyses of randomised controlled trials. *Lancet* **1997**, *350*, 1182. [[CrossRef](#)] [[PubMed](#)]
24. Abbas, S.A.; Saeed, J.; Tariq, M.U.; Baksh, A.R.; Hashmi, S. Clinicopathological prognostic factors of oral squamous cell carcinoma: An experience of a tertiary care hospital. *J. Pak. Med. Assoc.* **2018**, *68*, 1115–1119. [[PubMed](#)]
25. Adel, M.; Kao, H.K.; Hsu, C.L.; Huang, J.J.; Lee, L.Y.; Huang, Y.; Browne, T.; Tsang, N.M.; Chang, Y.L.; Chang, K.P. Evaluation of Lymphatic and Vascular Invasion in Relation to Clinicopathological Factors and Treatment Outcome in Oral Cavity Squamous Cell Carcinoma. *Medicine* **2015**, *94*, e1510. [[CrossRef](#)]
26. Agni, N.A.; Prasad, G.; Borle, R.M.; Shukla, S.; Grover, S.; Korde, S. Assessment of perineural infiltration and spread of oral squamous cell carcinoma: A clinicohistopathologic study. *Indian J. Cancer* **2010**, *47*, 199–205. [[CrossRef](#)] [[PubMed](#)]
27. Aivazian, K.; Ebrahimi, A.; Low, T.H.; Gao, K.; Clifford, A.; Shannon, K.; Clark, J.R.; Gupta, R. Perineural invasion in oral squamous cell carcinoma: Quantitative subcategorisation of perineural invasion and prognostication. *J. Surg. Oncol.* **2015**, *111*, 352–358. [[CrossRef](#)]
28. Anand, A.K.; Agarwal, P.; Gulia, A.; Goel, V.; Jain, J.; Chaturvedi, H.; Hazarika, B.; Mukherjee, U.; Arora, D.; Bansal, A.K. Significance of perineural invasion in locally advanced bucco alveolar complex carcinomas treated with surgery and postoperative radiation \pm concurrent chemotherapy. *Head Neck* **2017**, *39*, 1446–1453. [[CrossRef](#)]
29. Barry, C.P.; Wong, D.; Clark, J.R.; Shaw, R.J.; Gupta, R.; Magennis, P.; Triantafyllou, A.; Gao, K.; Brown, J.S. Postoperative radiotherapy for patients with oral squamous cell carcinoma with intermediate risk of recurrence: A case match study. *Head Neck* **2017**, *39*, 1399–1404. [[CrossRef](#)]
30. Barry, C.P.; Ahmed, F.; Rogers, S.N.; Lowe, D.; Bekiroglu, F.; Brown, J.S.; Shaw, R.J. Influence of surgical margins on local recurrence in T1/T2 oral squamous cell carcinoma. *Head Neck* **2015**, *37*, 1176–1180. [[CrossRef](#)]
31. Baumeister, P.; Welz, C.; Jacobi, C.; Reiter, M. Is Perineural Invasion of Head and Neck Squamous Cell Carcinomas Linked to Tobacco Consumption? *Otolaryngol. Head Neck Surg.* **2018**, *158*, 878–881. [[CrossRef](#)]
32. Berdugo, J.; Thompson, L.D.R.; Purgina, B.; Sturgis, C.D.; Tuluc, M.; Seethala, R.; Chiosea, S.I. Measuring Depth of Invasion in Early Squamous Cell Carcinoma of the Oral Tongue: Positive Deep Margin, Extratumoral Perineural Invasion, and Other Challenges. *Head Neck Pathol.* **2019**, *13*, 154–161. [[CrossRef](#)]
33. Biswal, B.N.; Das, S.N.; Das, B.K.; Rath, R. Alteration of cellular metabolism in cancer cells and its therapeutic prospects. *J. Oral Maxillofac. Pathol.* **2017**, *21*, 244–251. [[CrossRef](#)]
34. Chen, T.C.; Wang, C.P.; Ko, J.Y.; Yang, T.L.; Hsu, C.W.; Yeh, K.A.; Chang, Y.L.; Lou, P.J. The impact of perineural invasion and/or lymphovascular invasion on the survival of early-stage oral squamous cell carcinoma patients. *Ann. Surg. Oncol.* **2013**, *20*, 2388–2395. [[CrossRef](#)]
35. Chinn, S.B.; Spector, M.E.; Bellile, E.L.; McHugh, J.B.; Gernon, T.J.; Bradford, C.R.; Wolf, G.T.; Eisbruch, A.; Chepeha, D.B. Impact of perineural invasion in the pathologically N0 neck in oral cavity squamous cell carcinoma. *Otolaryngol. Head Neck Surg.* **2013**, *149*, 893–899. [[CrossRef](#)]
36. Cracchiolo, J.R.; Xu, B.; Migliacci, J.C.; Katabi, N.; Pfister, D.G.; Lee, N.Y.; Patel, S.G.; Ghossein, R.A.; Wong, R.J. Patterns of recurrence in oral tongue cancer with perineural invasion. *Head Neck* **2018**, *40*, 1287–1295. [[CrossRef](#)] [[PubMed](#)]
37. de Matos, F.R.; Lima, E.; Queiroz, L.M.; da Silveira, E.J. Analysis of inflammatory infiltrate, perineural invasion, and risk score can indicate concurrent metastasis in squamous cell carcinoma of the tongue. *J. Oral Maxillofac. Surg.* **2012**, *70*, 1703–1710. [[CrossRef](#)] [[PubMed](#)]
38. de Visscher, J.G.; van den Elsaker, K.; Grond, A.J.; van der Wal, J.E.; van der Waal, I. Surgical treatment of squamous cell carcinoma of the lower lip: Evaluation of long-term results and prognostic factors—A retrospective analysis of 184 patients. *J. Oral Maxillofac. Surg.* **1998**, *56*, 814–820; discussion 820–811. [[CrossRef](#)] [[PubMed](#)]
39. Fagan, J.J.; Collins, B.; Barnes, L.; D'Amico, F.; Myers, E.N.; Johnson, J.T. Perineural invasion in squamous cell carcinoma of the head and neck. *Arch. Otolaryngol. Head Neck Surg.* **1998**, *124*, 637–640. [[CrossRef](#)] [[PubMed](#)]
40. Ganly, I.; Goldstein, D.; Carlson, D.L.; Patel, S.G.; O'Sullivan, B.; Lee, N.; Gullane, P.; Shah, J.P. Long-term regional control and survival in patients with "low-risk," early stage oral tongue cancer managed by partial glossectomy and neck dissection without postoperative radiation: The importance of tumor thickness. *Cancer* **2013**, *119*, 1168–1176. [[CrossRef](#)] [[PubMed](#)]
41. Gokavarapu, S.; Parvataneni, N.; Rao, S.L.; Reddy, R.; Raju, K.V.; Chander, R. Role of postoperative radiation therapy (PORT) in pT1-T2 N0 deep tongue cancers. *Oral Surg. Oral Med. Oral Pathol. Oral Radiol.* **2015**, *120*, e227–e231. [[CrossRef](#)]
42. Hasmat, S.; Ebrahimi, A.; Gao, K.; Low, T.H.; Palme, C.; Gupta, R.; Clark, J. Multifocal perineural invasion is a better prognosticator than depth of invasion in oral squamous cell carcinoma. *Head Neck* **2019**, *41*, 3992–3999. [[CrossRef](#)]
43. Hilly, O.; Shkedy, Y.; Hod, R.; Soudry, E.; Mizrachi, A.; Hamzany, Y.; Bachar, G.; Shpitzer, T. Carcinoma of the oral tongue in patients younger than 30 years: Comparison with patients older than 60 years. *Oral Oncol.* **2013**, *49*, 987–990. [[CrossRef](#)] [[PubMed](#)]

44. Hinerman, R.W.; Mendenhall, W.M.; Morris, C.G.; Amdur, R.J.; Werning, J.W.; Villaret, D.B. Postoperative irradiation for squamous cell carcinoma of the oral cavity: 35-year experience. *Head Neck* **2004**, *26*, 984–994. [[CrossRef](#)]
45. Hingsammer, L.; Seier, T.; Ikenberg, J.; Schumann, P.; Zweifel, D.; Rucker, M.; Bredell, M.; Lanzer, M. The influence of lymph node ratio on survival and disease recurrence in squamous cell carcinoma of the tongue. *Int. J. Oral Maxillofac. Surg.* **2019**, *48*, 851–856. [[CrossRef](#)] [[PubMed](#)]
46. Ho, Y.Y.; Wu, T.Y.; Cheng, H.C.; Yang, C.C.; Wu, C.H. The significance of tumor budding in oral cancer survival and its relevance to the eighth edition of the American Joint Committee on Cancer staging system. *Head Neck* **2019**, *41*, 2991–3001. [[CrossRef](#)] [[PubMed](#)]
47. Hong, S.X.; Cha, I.H.; Lee, E.W.; Kim, J. Mandibular invasion of lower gingival carcinoma in the molar region: Its clinical implications on the surgical management. *Int. J. Oral Maxillofac. Surg.* **2001**, *30*, 130–138. [[CrossRef](#)] [[PubMed](#)]
48. Hoşal, A.S.; Unal, O.F.; Ayhan, A. Possible prognostic value of histopathologic parameters in patients with carcinoma of the oral tongue. *Eur. Arch. Otorhinolaryngol.* **1998**, *255*, 216–219.
49. Huang, C.Y.; Lin, Y.S.; Kang, B.H.; Chang, K.P.; Chi, C.C.; Lin, M.Y.; Su, H.H.; Chang, T.S.; Lee, H.P.; Lee, C.C. Log margin-to-thickness ratio improves disease-specific survival prediction in oral cancer: A single cancer centre database. *Clin. Otolaryngol.* **2019**, *44*, 63–69. [[CrossRef](#)]
50. Huang, T.Y.; Hsu, L.P.; Wen, Y.H.; Huang, T.T.; Chou, Y.F.; Lee, C.F.; Yang, M.C.; Chang, Y.K.; Chen, P.R. Predictors of locoregional recurrence in early stage oral cavity cancer with free surgical margins. *Oral Oncol.* **2010**, *46*, 49–55. [[CrossRef](#)]
51. Jardim, J.F.; Francisco, A.L.; Gondak, R.; Damascena, A.; Kowalski, L.P. Prognostic impact of perineural invasion and lymphovascular invasion in advanced stage oral squamous cell carcinoma. *Int. J. Oral Maxillofac. Surg.* **2015**, *44*, 23–28. [[CrossRef](#)]
52. Kane, S.V.; Gupta, M.; Kakade, A.C.; D’Cruz, A. Depth of invasion is the most significant histological predictor of subclinical cervical lymph node metastasis in early squamous carcinomas of the oral cavity. *Eur. J. Surg. Oncol.* **2006**, *32*, 795–803. [[CrossRef](#)]
53. Kao, H.K.; Löfstrand, J.; Loh, C.Y.; Lao, W.W.; Yi, J.S.; Chang, Y.L.; Chang, K.P. Nomogram based on albumin and neutrophil-to-lymphocyte ratio for predicting the prognosis of patients with oral cavity squamous cell carcinoma. *Sci. Rep.* **2018**, *8*, 13081. [[CrossRef](#)] [[PubMed](#)]
54. Kapali, A.S.; George, N.A.; Iype, E.M.; Thomas, S.; Varghese, B.T.; Balagopal, P.G.; Sebastian, P. Retrospective Outcome Analysis of Buccal Mucosal and Lower Alveolar Squamous Cell Carcinoma from a High-Volume Tertiary Cancer Centre. *Indian J. Surg. Oncol.* **2019**, *10*, 286–291. [[CrossRef](#)] [[PubMed](#)]
55. Katz, O.; Nachalon, Y.; Hilly, O.; Shpitzer, T.; Bachar, G.; Limon, D.; Popovtzer, A. Radiotherapy in early-stage tongue squamous cell carcinoma with minor adverse features. *Head Neck* **2017**, *39*, 147–150. [[CrossRef](#)] [[PubMed](#)]
56. Kim, R.Y.; Helman, J.I.; Braun, T.M.; Ward, B.B. Increased Presence of Perineural Invasion in the Tongue and Floor of the Mouth: Could It Represent a More Aggressive Oral Squamous Cell Carcinoma, or Do Larger Aggressive Tumors Cause Perineural Invasion? *J. Oral Maxillofac. Surg.* **2019**, *77*, 852–858. [[CrossRef](#)]
57. Kurtz, K.A.; Hoffman, H.T.; Zimmerman, M.B.; Robinson, R.A. Perineural and vascular invasion in oral cavity squamous carcinoma: Increased incidence on re-review of slides and by using immunohistochemical enhancement. *Arch. Pathol. Lab. Med.* **2005**, *129*, 354–359. [[CrossRef](#)]
58. Larson, A.R.; Kemmer, J.; Formeister, E.; El-Sayed, I.; Ha, P.; George, J.; Ryan, W.; Chan, E.; Heaton, C. Beyond Depth of Invasion: Adverse Pathologic Tumor Features in Early Oral Tongue Squamous Cell Carcinoma. *Laryngoscope* **2020**, *130*, 1715–1720. [[CrossRef](#)]
59. Laske, R.D.; Scholz, I.; Ikenberg, K.; Meerwein, C.; Vital, D.G.; Studer, G.; Rössle, M.; Huber, G.F. Perineural Invasion in Squamous Cell Carcinoma of the Oral Cavity: Histology, Tumor Stage, and Outcome. *Laryngoscope Investig. Otolaryngol.* **2016**, *1*, 13–18. [[CrossRef](#)]
60. Lee, L.Y.; De Paz, D.; Lin, C.Y.; Fan, K.H.; Wang, H.M.; Hsieh, C.H.; Lee, L.A.; Yen, T.C.; Liao, C.T.; Yeh, C.H.; et al. Prognostic impact of extratumoral perineural invasion in patients with oral cavity squamous cell carcinoma. *Cancer Med.* **2019**, *8*, 6185–6194. [[CrossRef](#)]
61. Lee, T.L.; Chiu, P.H.; Li, W.Y.; Yang, M.H.; Wei, P.Y.; Chu, P.Y.; Wang, Y.F.; Tai, S.K. Nerve-tumour interaction enhances the aggressiveness of oral squamous cell carcinoma. *Clin. Otolaryngol.* **2019**, *44*, 1087–1095. [[CrossRef](#)]
62. Leoncini, E.; Ricciardi, W.; Cadoni, G.; Arzani, D.; Petrelli, L.; Paludetti, G.; Brennan, P.; Luce, D.; Stucker, I.; Matsuo, K.; et al. Adult height and head and neck cancer: A pooled analysis within the INHANCE Consortium. *Eur. J. Epidemiol.* **2014**, *29*, 35–48. [[CrossRef](#)]
63. Liao, C.T.; Chang, J.T.; Wang, H.M.; Ng, S.H.; Hsueh, C.; Lee, L.Y.; Lin, C.H.; Chen, I.H.; Huang, S.F.; Cheng, A.J.; et al. Does adjuvant radiation therapy improve outcomes in pT1-3N0 oral cavity cancer with tumor-free margins and perineural invasion? *Int. J. Radiat. Oncol. Biol. Phys.* **2008**, *71*, 371–376. [[CrossRef](#)]
64. Liao, C.T.; Huang, S.F.; Chen, I.H.; Kang, C.J.; Lin, C.Y.; Fan, K.H.; Wang, H.M.; Ng, S.H.; Hsueh, C.; Lee, L.Y.; et al. Tongue and buccal mucosa carcinoma: Is there a difference in outcome? *Ann. Surg. Oncol.* **2010**, *17*, 2984–2991. [[CrossRef](#)] [[PubMed](#)]
65. Lin, C.S.; de Oliveira Santos, A.B.; Silva, E.L.; de Matos, L.L.; Moyses, R.A.; Kulcsar, M.A.; Pinto, F.R.; Brandão, L.G.; Cernea, C.R. Tumor volume as an independent predictive factor of worse survival in patients with oral cavity squamous cell carcinoma. *Head Neck* **2017**, *39*, 960–964. [[CrossRef](#)] [[PubMed](#)]

66. Lin, Y.T.; Chien, C.Y.; Lu, C.T.; Lou, S.D.; Lu, H.; Huang, C.C.; Fang, F.M.; Li, S.H.; Huang, T.L.; Chuang, H.C. Triple-positive pathologic findings in oral cavity cancer are related to a dismal prognosis. *Laryngoscope* **2015**, *125*, E300–E305. [[CrossRef](#)] [[PubMed](#)]
67. Liu, S.A.; Wang, C.C.; Jiang, R.S.; Lee, F.Y.; Lin, W.J.; Lin, J.C. Pathological features and their prognostic impacts on oral cavity cancer patients among different subsites—A single institute’s experience in Taiwan. *Sci. Rep.* **2017**, *7*, 7451. [[CrossRef](#)] [[PubMed](#)]
68. Low, T.H.; Gao, K.; Gupta, R.; Clifford, A.; Elliott, M.; Ch’ng, S.; Milross, C.; Clark, J.R. Factors predicting poor outcomes in T1N0 oral squamous cell carcinoma: Indicators for treatment intensification. *ANZ J. Surg.* **2016**, *86*, 366–371. [[CrossRef](#)]
69. Marra, A.; Violati, M.; Broggio, F.; Codecà, C.; Blasi, M.; Luciani, A.; Zonato, S.; Rabbiosi, D.; Moneghini, L.; Saibene, A.; et al. Long-term disease-free survival in surgically-resected oral tongue cancer: A 10-year retrospective study. *Acta Otorhinolaryngol. Ital.* **2019**, *39*, 84–91. [[CrossRef](#)]
70. Matsushita, Y.; Yanamoto, S.; Takahashi, H.; Yamada, S.; Naruse, T.; Sakamoto, Y.; Ikeda, H.; Shiraishi, T.; Fujita, S.; Ikeda, T.; et al. A clinicopathological study of perineural invasion and vascular invasion in oral tongue squamous cell carcinoma. *Int. J. Oral Maxillofac. Surg.* **2015**, *44*, 543–548. [[CrossRef](#)]
71. Meng, F.Y.; Ko, J.Y.; Lou, P.J.; Wang, C.P.; Yang, T.L.; Chang, C.H.; Chang, Y.L.; Chen, T.C. The determining risk factors for treatment outcomes in patients with squamous cell carcinoma of the hard palate. *Ann. Surg. Oncol.* **2012**, *19*, 2003–2010. [[CrossRef](#)]
72. Miller, C.; Shay, A.; Tajudeen, B.; Sen, N.; Fidler, M.; Stenson, K.; Gattuso, P.; Al-Khudari, S. Clinical features and outcomes in young adults with oral tongue cancer. *Am. J. Otolaryngol.* **2019**, *40*, 93–96. [[CrossRef](#)]
73. Myers, J.N.; Elkins, T.; Roberts, D.; Byers, R.M. Squamous cell carcinoma of the tongue in young adults: Increasing incidence and factors that predict treatment outcomes. *Otolaryngol. Head Neck Surg.* **2000**, *122*, 44–51. [[CrossRef](#)] [[PubMed](#)]
74. Nair, D.; Mair, M.; Singhvi, H.; Mishra, A.; Nair, S.; Agrawal, J.; Chaturvedi, P. Perineural invasion: Independent prognostic factor in oral cancer that warrants adjuvant treatment. *Head Neck* **2018**, *40*, 1780–1787. [[CrossRef](#)]
75. Nair, S.; Singh, B.; Pawar, P.V.; Datta, S.; Nair, D.; Kane, S.; Chaturvedi, P. Squamous cell carcinoma of tongue and buccal mucosa: Clinico-pathologically different entities. *Eur. Arch. Otorhinolaryngol.* **2016**, *273*, 3921–3928. [[CrossRef](#)] [[PubMed](#)]
76. Niu, L.X.; Feng, Z.E.; Wang, D.C.; Zhang, J.Y.; Sun, Z.P.; Guo, C.B. Prognostic factors in mandibular gingival squamous cell carcinoma: A 10-year retrospective study. *Int. J. Oral Maxillofac. Surg.* **2017**, *46*, 137–143. [[CrossRef](#)]
77. Ong, H.S.; Gokavarapu, S.; Tian, Z.; Li, J.; Cao, W.; Zhang, C.P. Does a mandibular access osteotomy improve survival in pT2 oral tongue cancers? Retrospective study at a single institution. *Int. J. Oral Maxillofac. Surg.* **2018**, *47*, 289–295. [[CrossRef](#)]
78. Pandey, M.; Bindu, R.; Soumithran, C.S. Results of primary versus salvage surgery in carcinoma of the buccal mucosa. *Eur. J. Surg. Oncol.* **2009**, *35*, 362–367. [[CrossRef](#)]
79. Park, J.; Megow, A.; Swalling, A.; Hodge, J.C.; Foreman, A.; Boase, S.; Valentine, R.; Krishnan, S.; Ooi, E.H. Prognosis of oral squamous cell carcinoma with perineural invasion: A comparative study of classification types. *Clin. Otolaryngol.* **2020**, *45*, 99–105. [[CrossRef](#)] [[PubMed](#)]
80. Parsons, J.T.; Mendenhall, W.M.; Stringer, S.P.; Cassisi, N.J.; Million, R.R. An analysis of factors influencing the outcome of postoperative irradiation for squamous cell carcinoma of the oral cavity. *Int. J. Radiat. Oncol. Biol. Phys.* **1997**, *39*, 137–148. [[CrossRef](#)]
81. Peng, K.A.; Chu, A.C.; Lai, C.; Grogan, T.; Elashoff, D.; Abemayor, E.; St John, M.A. Is there a role for neck dissection in T1 oral tongue squamous cell carcinoma? The UCLA experience. *Am. J. Otolaryngol.* **2014**, *35*, 741–746. [[CrossRef](#)]
82. Pinto, F.R.; de Matos, L.L.; Palermo, F.C.; Kulcsar, M.A.; Cavalheiro, B.G.; de Mello, E.S.; Alves, V.A.; Cernea, C.R.; Brandão, L.G. Tumor thickness as an independent risk factor of early recurrence in oral cavity squamous cell carcinoma. *Eur. Arch. Otorhinolaryngol.* **2014**, *271*, 1747–1754. [[CrossRef](#)]
83. Rahima, B.; Shingaki, S.; Nakazato, T.; Saito, C. Impact of Perineural Invasion on Survival of Patients with Tongue Carcinoma. *Asian J. Oral Maxillofac. Surg.* **2003**, *15*, 243–249. [[CrossRef](#)]
84. Safi, A.F.; Grandoch, A.; Nickenig, H.J.; Zöller, J.E.; Kreppel, M. The importance of lymph node ratio for locoregional recurrence of squamous cell carcinoma of the tongue. *J. Craniomaxillofac. Surg.* **2017**, *45*, 1058–1061. [[CrossRef](#)] [[PubMed](#)]
85. Safi, A.F.; Grochau, K.; Drebber, U.; Schick, V.; Thiele, O.; Backhaus, T.; Nickenig, H.J.; Zöller, J.E.; Kreppel, M. A novel histopathological scoring system for patients with oral squamous cell carcinoma. *Clin. Oral Investig.* **2019**, *23*, 3759–3765. [[CrossRef](#)] [[PubMed](#)]
86. Sahoo, A.; Panda, S.; Mohanty, N.; Jena, D.; Mishra, N.; Surabhi; Baisakh, M.R. Perineural, lymphovascular and depths of invasion in extrapolating nodal metastasis in oral cancer. *Clin. Oral Investig.* **2020**, *24*, 747–755. [[CrossRef](#)]
87. Sharma, K.; Ahlawat, P.; Gairola, M.; Tandon, S.; Sachdeva, N.; Sharief, M.I. Prognostic factors, failure patterns and survival analysis in patients with resectable oral squamous cell carcinoma of the tongue. *Radiat. Oncol. J.* **2019**, *37*, 73–81. [[CrossRef](#)]
88. Shim, S.J.; Cha, J.; Koom, W.S.; Kim, G.E.; Lee, C.G.; Choi, E.C.; Keum, K.C. Clinical outcomes for T1-2N0-1 oral tongue cancer patients underwent surgery with and without postoperative radiotherapy. *Radiat. Oncol.* **2010**, *5*, 43. [[CrossRef](#)]
89. Sinha, N.; Rigby, M.H.; McNeil, M.L.; Taylor, S.M.; Trites, J.R.; Hart, R.D.; Bullock, M.J. The histologic risk model is a useful and inexpensive tool to assess risk of recurrence and death in stage I or II squamous cell carcinoma of tongue and floor of mouth. *Mod. Pathol.* **2018**, *31*, 772–779. [[CrossRef](#)]
90. Sinha, P.; Hackman, T.; Nussenbaum, B.; Wu, N.; Lewis, J.S.; Haughey, B.H., Jr. Transoral laser microsurgery for oral squamous cell carcinoma: Oncologic outcomes and prognostic factors. *Head Neck* **2014**, *36*, 340–351. [[CrossRef](#)]

91. Soudry, E.; Preis, M.; Hod, R.; Hamzany, Y.; Hadar, T.; Bahar, G.; Strenov, Y.; Shpitzer, T. Squamous cell carcinoma of the oral tongue in patients younger than 30 years: Clinicopathologic features and outcome. *Clin. Otolaryngol.* **2010**, *35*, 307–312. [[CrossRef](#)]
92. Subramaniam, N.; Balasubramanian, D.; Low, T.H.; Murthy, S.; Anand, A.; Prasad, C.; Vijayan, S.N.; Thankappan, K.; Iyer, S. Role of adverse pathological features in surgically treated early oral cavity carcinomas with adequate margins and the development of a scoring system to predict local control. *Head Neck* **2018**, *40*, 2329–2333. [[CrossRef](#)]
93. Subramaniam, N.; Balasubramanian, D.; Murthy, S.; Kumar, N.; Vidhyadharan, S.; Vijayan, S.N.; Nambiar, A.; Thankappan, K.; Iyer, S. Predictors of locoregional control in stage I/II oral squamous cell carcinoma classified by AJCC 8th edition. *Eur. J. Surg. Oncol.* **2019**, *45*, 2126–2130. [[CrossRef](#)] [[PubMed](#)]
94. Subramaniam, N.; Murthy, S.; Balasubramanian, D.; Low, T.H.; Vidhyadharan, S.; Clark, J.R.; Thankappan, K.; Iyer, S. Adverse pathologic features in T1/2 oral squamous cell carcinoma classified by the American Joint Committee on Cancer eighth edition and implications for treatment. *Head Neck* **2018**, *40*, 2123–2128. [[CrossRef](#)] [[PubMed](#)]
95. Tai, S.K.; Li, W.Y.; Yang, M.H.; Chang, S.Y.; Chu, P.Y.; Tsai, T.L.; Wang, Y.F.; Chang, P.M. Treatment for T1-2 oral squamous cell carcinoma with or without perineural invasion: Neck dissection and postoperative adjuvant therapy. *Ann. Surg. Oncol.* **2012**, *19*, 1995–2002. [[CrossRef](#)]
96. Tai, S.K.; Li, W.Y.; Yang, M.H.; Chu, P.Y.; Wang, Y.F. Perineural invasion in T1 oral squamous cell carcinoma indicates the need for aggressive elective neck dissection. *Am. J. Surg. Pathol.* **2013**, *37*, 1164–1172. [[CrossRef](#)] [[PubMed](#)]
97. Tai, S.K.; Li, W.Y.; Yang, M.H.; Chu, P.Y.; Wang, Y.F.; Chang, P.M. Perineural invasion as a major determinant for the aggressiveness associated with increased tumor thickness in T1-2 oral tongue and buccal squamous cell carcinoma. *Ann. Surg. Oncol.* **2013**, *20*, 3568–3574. [[CrossRef](#)]
98. Tarsitano, A.; Asioli, S.; Morandi, L.; Monti, V.; Righi, A.; Morselli Labate, A.M.; Nardi, E.; Foschini, M.P.; Marchetti, C. Laminin-5 and insulin-like growth factor-II mRNA binding protein-3 (IMP3) expression in preoperative biopsy specimens from oral cancer patients: Their role in neural spread risk and survival stratification. *J. Craniomaxillofac. Surg.* **2016**, *44*, 1896–1902. [[CrossRef](#)]
99. Tarsitano, A.; Tardio, M.L.; Marchetti, C. Impact of perineural invasion as independent prognostic factor for local and regional failure in oral squamous cell carcinoma. *Oral Surg. Oral Med. Oral Pathol. Oral Radiol.* **2015**, *119*, 221–228. [[CrossRef](#)]
100. Thiagarajan, S.; Nair, S.; Nair, D.; Chaturvedi, P.; Kane, S.V.; Agarwal, J.P.; D’Cruz, A.K. Predictors of prognosis for squamous cell carcinoma of oral tongue. *J. Surg. Oncol.* **2014**, *109*, 639–644. [[CrossRef](#)]
101. Varsha, B.K.; Radhika, M.B.; Makarla, S.; Kuriakose, M.A.; Kiran, G.S.; Padmalatha, G.V. Perineural invasion in oral squamous cell carcinoma: Case series and review of literature. *J. Oral Maxillofac. Pathol.* **2015**, *19*, 335–341. [[CrossRef](#)]
102. Wallwork, B.D.; Anderson, S.R.; Coman, W.B. Squamous cell carcinoma of the floor of the mouth: Tumour thickness and the rate of cervical metastasis. *ANZ J. Surg.* **2007**, *77*, 761–764. [[CrossRef](#)]
103. Wang, B.; Zhang, S.; Yue, K.; Wang, X.D. The recurrence and survival of oral squamous cell carcinoma: A report of 275 cases. *Chin. J. Cancer* **2013**, *32*, 614–618. [[CrossRef](#)] [[PubMed](#)]
104. Wei, P.Y.; Li, W.Y.; Tai, S.K. Discrete Perineural Invasion Focus Number in Quantification for T1-T2 Oral Squamous Cell Carcinoma. *Otolaryngol. Head Neck Surg.* **2019**, *160*, 635–641. [[CrossRef](#)]
105. Weijers, M.; Snow, G.B.; Bezemer, D.P.; van der Wal, J.E.; van der Waal, I. The status of the deep surgical margins in tongue and floor of mouth squamous cell carcinoma and risk of local recurrence; an analysis of 68 patients. *Int. J. Oral Maxillofac. Surg.* **2004**, *33*, 146–149. [[CrossRef](#)] [[PubMed](#)]
106. Xu, Q.S.; Wang, C.; Li, B.; Li, J.Z.; Mao, M.H.; Qin, L.Z.; Li, H.; Huang, X.; Han, Z.; Feng, Z. Prognostic value of pathologic grade for patients with oral squamous cell carcinoma. *Oral Dis.* **2018**, *24*, 335–346. [[CrossRef](#)]
107. Yang, X.; Tian, X.; Wu, K.; Liu, W.; Li, S.; Zhang, Z.; Zhang, C. Prognostic impact of perineural invasion in early stage oral tongue squamous cell carcinoma: Results from a prospective randomized trial. *Surg. Oncol.* **2018**, *27*, 123–128. [[CrossRef](#)]
108. Yeh, C.F.; Li, W.Y.; Chu, P.Y.; Kao, S.Y.; Chen, Y.W.; Lee, T.L.; Hsu, Y.B.; Yang, C.C.; Tai, S.K. Pretreatment pain predicts perineural invasion in oral squamous cell carcinoma: A prospective study. *Oral Oncol.* **2016**, *61*, 115–119. [[CrossRef](#)]
109. Yeh, C.F.; Li, W.Y.; Yang, M.H.; Chu, P.Y.; Lu, Y.T.; Wang, Y.F.; Chang, P.M.; Tai, S.K. Neck observation is appropriate in T1-2, cN0 oral squamous cell carcinoma without perineural invasion or lymphovascular invasion. *Oral Oncol.* **2014**, *50*, 857–862. [[CrossRef](#)]
110. Yu, C.J.; Chang, K.P.; Chang, Y.J.; Hsu, C.W.; Liang, Y.; Yu, J.S.; Chi, L.M.; Chang, Y.S.; Wu, C.C. Identification of guanylate-binding protein 1 as a potential oral cancer marker involved in cell invasion using omics-based analysis. *J. Proteome Res.* **2011**, *10*, 3778–3788. [[CrossRef](#)] [[PubMed](#)]
111. Yu, E.H.; Lui, M.T.; Tu, H.F.; Wu, C.H.; Lo, W.L.; Yang, C.C.; Chang, K.W.; Kao, S.Y. Oral carcinoma with perineural invasion has higher nerve growth factor expression and worse prognosis. *Oral Dis.* **2014**, *20*, 268–274. [[CrossRef](#)]
112. Yu, E.H.; Tu, H.F.; Wu, C.H.; Yang, C.C.; Chang, K.W. MicroRNA-21 promotes perineural invasion and impacts survival in patients with oral carcinoma. *J. Chin. Med. Assoc.* **2017**, *80*, 383–388. [[CrossRef](#)]
113. Yuen, P.W.; Lam, K.Y.; Chan, A.C.; Wei, W.I.; Lam, L.K. Clinicopathological analysis of local spread of carcinoma of the tongue. *Am. J. Surg.* **1998**, *175*, 242–244. [[CrossRef](#)] [[PubMed](#)]
114. Zaroni, D.K.; Montero, P.H.; Migliacci, J.C.; Shah, J.P.; Wong, R.J.; Ganly, I.; Patel, S.G. Survival outcomes after treatment of cancer of the oral cavity (1985–2015). *Oral Oncol.* **2019**, *90*, 115–121. [[CrossRef](#)] [[PubMed](#)]
115. Zupi, A.; Mangone, G.M.; Piombino, P.; Califano, L. Perineural invasion of the lower alveolar nerve by oral cancer: A follow-up study of 12 cases. *J. Craniomaxillofac. Surg.* **1998**, *26*, 318–321. [[CrossRef](#)]

116. Rubio Bueno, P.; Naval Gias, L.; García Delgado, R.; Domingo Cebollada, J.; Díaz González, F.J. Tumor DNA content as a prognostic indicator in squamous cell carcinoma of the oral cavity and tongue base. *Head Neck* **1998**, *20*, 232–239. [[CrossRef](#)]
117. Barrett, A.W.; Pratt, M.K.; Sassoon, I.; Bisase, B.S.; Newman, L.; Tighe, J.V.; Norris, P.M.; Dhanda, J.; Gulati, A. Perineural and lymphovascular invasion in squamous cell carcinoma of the tongue. *J. Oral Pathol. Med.* **2021**, *50*, 32–38. [[CrossRef](#)]
118. Fu, Y.; Zhang, X.; Ding, Z.; Zhu, N.; Song, Y.; Zhang, X.; Jing, Y.; Yu, Y.; Huang, X.; Zhang, L.; et al. Worst Pattern of Perineural Invasion Redefines the Spatial Localization of Nerves in Oral Squamous Cell Carcinoma. *Front. Oncol.* **2021**, *11*, 766902. [[CrossRef](#)]
119. Subramaniam, N.; Balasubramanian, D.; Low, T.H.; Vidhyadharan, S.; Menon, A.; Murthy, S.; Thankappan, K.; Clark, J.R.; Gao, K.; Iyer, S. Squamous Cell Carcinoma of the Oral Tongue in Young Patients: Outcomes and Implications for Treatment. *Indian J. Surg. Oncol.* **2020**, *11*, 274–280. [[CrossRef](#)]
120. Ting, K.C.; Lee, T.L.; Li, W.Y.; Chang, C.F.; Chu, P.Y.; Wang, Y.F.; Tai, S.K. Perineural invasion/lymphovascular invasion double positive predicts distant metastasis and poor survival in T3-4 oral squamous cell carcinoma. *Sci. Rep.* **2021**, *11*, 19770. [[CrossRef](#)]
121. Sung, H.; Ferlay, J.; Siegel, R.L.; Laversanne, M.; Soerjomataram, I.; Jemal, A.; Bray, F. Global Cancer Statistics 2020: GLOBOCAN Estimates of Incidence and Mortality Worldwide for 36 Cancers in 185 Countries. *CA Cancer J. Clin.* **2021**, *71*, 209–249. [[CrossRef](#)]
122. Li, J.; Liu, S.; Li, Z.; Han, X.; Que, L. Prognostic Value of Perineural Invasion in Oral Tongue Squamous Cell Carcinoma: A Systematic Review and Meta-Analysis. *Front. Oncol.* **2021**, *11*, 683825. [[CrossRef](#)]
123. Zhu, J.; Zhou, R.; Wang, Y.; Yu, M. Perineural invasion as a prognostic factor in head and neck squamous cell carcinoma: A systematic review and meta-analysis. *Acta Otolaryngol.* **2019**, *139*, 1038–1043. [[CrossRef](#)] [[PubMed](#)]

Disclaimer/Publisher’s Note: The statements, opinions and data contained in all publications are solely those of the individual author(s) and contributor(s) and not of MDPI and/or the editor(s). MDPI and/or the editor(s) disclaim responsibility for any injury to people or property resulting from any ideas, methods, instructions or products referred to in the content.