DOI: 10.1111/jocd.15463

### ORIGINAL ARTICLE



# Clinical evaluation of the efficacy of fractional radiofrequency for the treatment and reduction of stretch marks: A prospective study

# Maurice Adatto MD<sup>1,2,3</sup>

<sup>1</sup>Skinpulse Dermatology & Laser Centre, Geneva, Switzerland

<sup>2</sup>Department of Dermatology, Inselspital, Bern University Hospital, University of Bern, Bern, Switzerland

<sup>3</sup>Department of Dermatology, Centre Hospitalier Universitaire Vaudois (CHUV), Lausanne, Switzerland

#### Correspondence

Maurice Adatto, Skinpulse Dermatology & Laser Centre, 5, Rond-Point de Plainpalais, CH-1205 Geneva, Switzerland.
Email: madatto@skinpulse.ch

Funding information Venus Concept Inc.

### **Abstract**

**Background/Objectives:** Skin resurfacing with fractional radiofrequency results in reepithelization, collagen shrinkage, fibroblast stimulation, and neocollagenesis which may be beneficial for the improvement of various skin lesions. This clinical study was conducted to evaluate the safety and efficacy of fractional radiofrequency device (FRF) for the treatment of striae.

Methods: Seventeen subjects, totaling 67 treatment zones were evaluated. Subjects had 4 FRF treatment sessions to the striae areas, at 4-weeks interval. 3D-standardized photographs of the treatment area with a 3D camera were used to evaluate striae volumetric improvement from baseline to follow up (FU) visits at 12 and 16 weeks post-final treatment. A satisfaction questionnaire was completed by subjects at each of the follow-up visits. Additionally, the mean scores of the live investigator assessments of Global Aesthetic Improvement Scale (GAIS), Subject Satisfaction Scale, Pain Visual Analog Scale and Tolerability Score were calculated.

Results: A total of 15 subjects completed the study (Fitzpatrick skin type I-III, average age 36.2 years) received 4 FRF treatments on multiple different body zones with multiple passes over stretch marks on the abdomen, inner arms, lower buttocks, inner thighs, and/or flanks. Analysis of 3D photographs of the striae affected zones at 16-week FU revealed an average reduction in the striae volume of 19.1%, a reduction of redness of 14.3%, a reduction of pigmentation of 11.2%, and a reduction of striae color of 8.82%. The GAIS improved by 1.7-points when compared to baseline. Treatments were well tolerated with subjects reporting a mean score of 3.8 out of 10 for pain and 3.1 out of 4 for tolerability (indicating the treatment was "tolerable"), with no occurrences of serious adverse events. The average subject satisfaction at 16-week follow-up was 3.1, out of a total of 4, which signified subjects were "satisfied" with their treatment.

**Conclusion:** 3D Image analysis of the treated zones presented overall reductions in the color and texture of striae after four treatments with FRF. A combination of

This is an open access article under the terms of the Creative Commons Attribution License, which permits use, distribution and reproduction in any medium, provided the original work is properly cited.

© 2022 The Author. Journal of Cosmetic Dermatology published by Wiley Periodicals LLC.

ablation and coagulation introduced by FRF treatment resulted in improvement to the appearance of the treated striae.

### KEYWORDS

aesthetic medicine, radiofrequency, striae distensae

### 1 | INTRODUCTION

Striae distensae (frequently referred to as stretch marks or striae) are a common dermatologic skin lesion, observed in both women and men. Striae typically develop after accelerated weight gain or hypertrophy of muscle mass, but the vast majority of striae develop after pregnancy in women. <sup>1.2</sup> Anatomically, striae are commonly located on the abdomen, breasts, thighs and buttocks, as they most commonly endure volumetric change. <sup>3</sup> Immature striae first present as erythematous and violaceous appearing fuchsia stripes (called striae rubra) and ultimately fade into sunken wrinkled, hypo-pigmented, atrophic scar-like, white stripes within several months (called striae alba). The latter of these has been described as a permanent form of striae. <sup>4</sup> These lesions can fade minimally over time; however, they rarely resolve without some level of treatment. <sup>5</sup>

Although the pathogenesis remains unknown, key etiological theories have been postulated, such as the inadequate development of the elastic fibers and collagen in the skin, <sup>6,7</sup> combined with a mechanical stretching of the skin and endocrine imbalance. <sup>8,9</sup> During the first stages of striae formation, macrophages and mast cells accumulate around dermal elastic fibers, causing them to dissolve and lose their function. The next stage of striae formation is when the horizontal eosinophilic collagen become visible in the shallow layer of the dermis and the epidermal layers shrink, which leads to the disappearance of stripe edges. <sup>10,11</sup> Striae distensae promote fibroblast activity, leading to increased protein catabolism and thus alterations to collagen and elastic fibers. <sup>12</sup> In clinical practice, the pigmentation of striae affected areas is of great concern due to changes in the cutaneous chromophores found in the epidermis and dermis. <sup>13</sup>

While striae will rarely cause any serious medical complications, it may have significant negative psychological effects. Treatment modalities, such as topical retinoids, chemical peeling, <sup>14</sup> or microdermabrasion, have been tested for treatment of striae, but the findings are discouraging and contradictory. <sup>15</sup> While some studies have demonstrated that fractional laser photothermolysis is successful in the treatment of straie, <sup>16-18</sup> hyperpigmentation after laser therapy is a major obstacle, especially in subjects with darker skin. <sup>19,20</sup> Furthermore, these procedures are usually associated with prolonged recovery times. <sup>19,20</sup> To bypass these concerns, nonsurgical approaches that do not require significant downtime are becoming the favored method of procedures subjects seeking cosmetic improvements in striae.

One of these non-invasive treatments is fractional radiofrequency (FRF). FRF treatment has been established to be an innocuous, tolerable, and effective choice to diminish striae and provide an overall enhancement in skin texture. 21-23 However, the most effective therapeutic strategy for improving the appearance of striae remains to be determined. In this study, we evaluated the efficacy and safety of FRF using 3D analysis and measurement, clinical assessments of improvement, patient satisfaction rating, pain rating, and adverse effects assessment.

### 2 | MATERIALS AND METHODS

### 2.1 | Participants

This study was a prospective, clinical study conducted at one clinical center between June 2019 and February 2021. The study protocol complied with the CONSORT 2010 statement for reporting a randomized controlled trial (see Appendix S1), and the trial was conducted according to the Declaration of Helsinki and all its revisions. It was registered to Clinical Trials (NCT05097573).

Male and female subjects requesting FRF to treat stretch marks were included. Subjects 18–60 years old and of Fitzpatrick skin types (I–III) were eligible. Exclusion criteria included the presence of pacemaker or defibrillator, metal implants in treated anatomy, any past or current significant systemic illness, illness localized in area of treatment, therapies or medication that may have interfered with the treatment or healing process, recent surgery in treatment area, and acute or chronic infection in the area. Lastly, treatment would not be administered over any tattoo's, permanent makeup, or excessively tanned skin.

### 2.2 | Description of treatment

Skin in the treatment area was cleansed and dried prior to treatment. Treatments were performed using the Venus VivaMD™ (Venus Concept Inc). No topical anesthesia was required, except on one patient. The tip of the applicator was then held perpendicular to and in close contact with the skin surface when emitting pulses. Treatment consisted of 1, 2, or 3 passes over the designated area using a range of energies, the voltage ranged from 180 to 270 Volts and the pulse duration ranged from 5 to 30 milliseconds. Treatment parameters, such as voltage and pulse duration, were determined at the discretion of the primary investigator (M.A.) based on skin type and severity of disease. Nothing was applied to the treatment area immediately after the treatment. Subjects were also instructed to

use a high factor of sunscreen (SPF ≥30) to protect the treated area from direct sunlight beginning the next day and for the entire period of the study.

### 2.3 | Outcome measures

Two primary outcome measures were included. First, objective volumetric evaluation of striae was evaluated via ANTERA™ 3D Imaging System Analysis (Miravex Limited) at 12 and 16 weeks post-final treatment. ANTERA 3D® analyzes skin by imaging processing and feature extraction. At each treatment and follow-up visits, standardized photographs were taken at 0° and 45° angles from both sides of the subject. All photographs were taken with standardized settings including anatomical alignment, and illumination throughout the study. For analysis of skin color variation, redness, pigmentation, texture, and volume (color meaning the general color aspect of the striae, and redness is the specific erythema index) ANTERA™ 3D® imaging was performed at treatment 1, treatment 3, 12-week follow-up and 16-week follow-up of each participant. 3D imaging uses multi-directional illumination and computer-aided reconstruction of the skin surface to reconstruct the surface in three dimensions; the field of view is 56×56 mm with a lateral resolution of 0.1 mm and a vertical resolution of 0.01 mm. The measurement error of the camera is approximately 5%.

Miravex has used a statistical approach to define the interval of the scores. Images of the skin from different areas of the face, selected across representative age groups, skin phototypes and ethnicity and corresponding to different levels of damage for wrinkles, texture, pigmentation, and redness have been analyzed. The distribution of the skin damage has been divided into 5 intervals: mild, moderate, advanced, severe, and very severe. Depending on which interval the values of a certain image fall, the Antera software will allocate it to the corresponding score interval. To validate our approach, a selected number of dermatologists was asked to score a set of images, and their clinical findings were compared to the scores calculated by the Antera algorithm. The results show a good correlation between the Antera scores and clinical results by doctors. Images were obtained under standard and cross-polarized lighting conditions. Improvement in color variation was described as a reduction of the heterogenous colors appearance of the stretch mark, improvement in redness was described as the reduction of redness on the stretch mark, improvement in pigmentation was described as the reduction of pigment on the stretch mark and improvement in volume was the reduction of raised or lowered areas on the stretch mark.

The second primary outcome measure was improvement in striae at 12- and 16-weeks post-treatment compared with baseline as assessed by the investigator. The change from baseline was scored using the Global Aesthetic Improvement Scale (GAIS). GAIS is a 5-point scale rating global aesthetic improvement in appearance, compared with pre-treatment, as judged by the investigator. The GAIS rating categories were "worse," "no change," "improved," "much improved," and "very much improved." The primary investigator

evaluated images to grade the change between the pre- and posttreatment images, using the GAIS measure.

Secondary outcome measures were the subjects' assessments of satisfaction with the treatment using a Subject Satisfaction Scale (SSS) at 12- and 16-weeks post-treatment. Subject satisfaction was evaluated with the following 5-point Likert scale: (4) very satisfied, (3) satisfied, (2) no opinion, (1) unsatisfied, (0) very unsatisfied. Additionally, immediately after each treatment, subject discomfort was assessed using a 10-centimeter Visual Analog Scale (VAS) on a scale from 0 cm (no pain) and 10 cm (pain as bad as it can be), 0-0.4 cm: No pain, 0.5-4.5 cm: Mild pain, 4.6-7.5 cm: Moderate pain, 7.6-10 cm: Severe pain. Severe not permitted to view their previous VAS or SSS treatment scores. All adverse events (AEs) were recorded up to the 16-week post-treatment follow-up visit.

# 2.4 | Statistical analysis

Quantitative data are presented as mean, and/or range, while qualitative data are presented as percentage (%). Unless otherwise stated, standard error (SE) is shown. Two-sided Student's paired *t*-test was used to test for changes from baseline to follow-up visits at 6 and 12 weeks after the last treatment. *p* values <0.05 were considered statistically significant.

### 3 | RESULTS

### 3.1 | Patient demographics

Seventeen (17) subjects were enrolled and completed the study, 2 were lost to follow-up, therefore 15 subjects completed treatment in overall 67 different anatomical areas. The mean age and standard deviation at study consent was 36.2 years. Fourteen (14) subjects (82.4%) were female and 3 (17.6%) were male. One (1) subject had Fitzpatrick's skin type I (5.9%), 10 had type II (58.8%), and 6 had type III (35.3%). There were 6 areas of focus: 9 subjects had treatment on their abdomen, 3 subjects had treatment on the inner thigh, 2 subjects had treatment on their flanks, 1 subject had on their upper thigh, 1 subject had treatment on their upper arm interior, and 1 had treatment on their lower buttocks. All subjects had one primary area treated (i.e., abdomen, buttocks, etc.), and two to four sections of striae in that primary area (Table 1, Figure 1).

# 3.2 | Primary outcomes: 3D analysis and global aesthetic improvement scale

An average reduction of 19.1% of striae volume at 16 weeks posttreatment, which was a statistically significant change when compared to baseline was measured using analysis of the 3D photographs. When stratified by body part, striae on the abdomen (volume reduced by 24.0%), flanks (volume reduced by 23.2%), and

JCD WILEY 217

inner thighs (volume reduced by 22.7%) had the greatest reductions in volume. Additionally, redness on average was reduced in the striae by 14.3% which was statistically significant, when comparing baseline data to 16-week follow-up data, most prominently on their

TABLE 1 Demographic data of participants

N = 17   Age, mean (SD) (years)   36.2 (9.1)		Danulka
Age, mean (SD) (years)       36.2 (9.1)         Age, range (years)       25-58         Gender, n (%)       14 (82.4%)         Female       14 (82.4%)         Male       3 (17.6%)         Fitzpatrick skin type, n (%)       1 (5.9%)         II       10 (58.8%)         III       6 (35.3%)         Adverse events       4 (82.4%)         Hyperpigmentation       2 events         Location of striae, n (%)       2 events         Location of striae, n (%)       3 (17.6%)         Inner thigh       3 (17.6%)         Flank       2 (11.8%)         Upper thigh       1 (5.9%)         Upper arm interior       1 (5.9%)		Results
Age, range (years)       25-58         Gender, n (%)       14 (82.4%)         Female       14 (82.4%)         Male       3 (17.6%)         Fitzpatrick skin type, n (%)       1 (5.9%)         II       10 (58.8%)         III       6 (35.3%)         Adverse events       2 events         Hyperpigmentation       2 events         Location of striae, n (%)       3 (17.6%)         Inner thigh       3 (17.6%)         Flank       2 (11.8%)         Upper thigh       1 (5.9%)         Upper arm interior       1 (5.9%)	Demographic data	(N = 17)
Gender, n (%)  Female	Age, mean (SD) (years)	36.2 (9.1)
Female       14 (82.4%)         Male       3 (17.6%)         Fitzpatrick skin type, n (%)       1         I       1 (5.9%)         II       10 (58.8%)         III       6 (35.3%)         Adverse events       2 events         Hyperpigmentation       2 events         Location of striae, n (%)       3 (17.6%)         Inner thigh       3 (17.6%)         Flank       2 (11.8%)         Upper thigh       1 (5.9%)         Upper arm interior       1 (5.9%)	Age, range (years)	25-58
Male       3 (17.6%)         Fitzpatrick skin type, n (%)       1         I       1 (5.9%)         II       10 (58.8%)         III       6 (35.3%)         Adverse events       4         Hyperpigmentation       2 events         Location of striae, n (%)       3 (17.6%)         Abdomen       9 (52.9%)         Inner thigh       3 (17.6%)         Flank       2 (11.8%)         Upper thigh       1 (5.9%)         Upper arm interior       1 (5.9%)	Gender, n (%)	
Fitzpatrick skin type, n (%)       1 (5.9%)         II       10 (58.8%)         III       6 (35.3%)         Adverse events       4 (35.3%)         Hyperpigmentation       2 events         Location of striae, n (%)       5 (2.9%)         Inner thigh       3 (17.6%)         Flank       2 (11.8%)         Upper thigh       1 (5.9%)         Upper arm interior       1 (5.9%)	Female	14 (82.4%)
I       1 (5.9%)         II       10 (58.8%)         III       6 (35.3%)         Adverse events       2 events         Hyperpigmentation       2 events         Location of striae, n (%)       9 (52.9%)         Inner thigh       3 (17.6%)         Flank       2 (11.8%)         Upper thigh       1 (5.9%)         Upper arm interior       1 (5.9%)	Male	3 (17.6%)
II       10 (58.8%)         III       6 (35.3%)         Adverse events       2 events         Hyperpigmentation       2 events         Location of striae, n (%)       9 (52.9%)         Inner thigh       3 (17.6%)         Flank       2 (11.8%)         Upper thigh       1 (5.9%)         Upper arm interior       1 (5.9%)	Fitzpatrick skin type, n (%)	
III       6 (35.3%)         Adverse events       2 events         Hyperpigmentation       2 events         Location of striae, n (%)       7 (52.9%)         Inner thigh       3 (17.6%)         Flank       2 (11.8%)         Upper thigh       1 (5.9%)         Upper arm interior       1 (5.9%)	I	1 (5.9%)
Adverse events       2 events         Hyperpigmentation       2 events         Location of striae, n (%)       9 (52.9%)         Inner thigh       3 (17.6%)         Flank       2 (11.8%)         Upper thigh       1 (5.9%)         Upper arm interior       1 (5.9%)	II	10 (58.8%)
Hyperpigmentation       2 events         Location of striae, n (%)	III	6 (35.3%)
Location of striae, n (%)         Abdomen       9 (52.9%)         Inner thigh       3 (17.6%)         Flank       2 (11.8%)         Upper thigh       1 (5.9%)         Upper arm interior       1 (5.9%)	Adverse events	
Abdomen       9 (52.9%)         Inner thigh       3 (17.6%)         Flank       2 (11.8%)         Upper thigh       1 (5.9%)         Upper arm interior       1 (5.9%)	Hyperpigmentation	2 events
Inner thigh 3 (17.6%)  Flank 2 (11.8%)  Upper thigh 1 (5.9%)  Upper arm interior 1 (5.9%)	Location of striae, n (%)	
Flank       2 (11.8%)         Upper thigh       1 (5.9%)         Upper arm interior       1 (5.9%)	Abdomen	9 (52.9%)
Upper thigh 1 (5.9%) Upper arm interior 1 (5.9%)	Inner thigh	3 (17.6%)
Upper arm interior 1 (5.9%)	Flank	2 (11.8%)
	Upper thigh	1 (5.9%)
Lower buttocks 1 (5.9%)	Upper arm interior	1 (5.9%)
	Lower buttocks	1 (5.9%)

upper thigh (redness reduced by 18.2%) and the abdomen (15.6%). Pigmentation of striae was also statistically significantly reduced on average by 11.2%, striae on the abdomen saw the most reduction in pigmentation (17.4%). Finally, the color variation was significantly reduced by 8.8% on all body parts, most notably on the upper thigh (18.2%) and lower buttocks (10.2%) (Table 2, Figures 2 and 3a,b).

The primary investigator assessed GAIS reported a significant improvement from baseline to an average of 1.7 (SE 0.4) at 16 weeks, which correlates to between "1 = improved" to "2 = much improved", respectively (baseline to 16-weeks, p=0.000). When stratified by specific body parts, the abdomen and flanks had statistically significant improvement at 16 weeks when compared to baseline, 2.4 (0.4) at 12 weeks and 2.0 (0.4) at 16 weeks, which correlate to between "3 = very much improved" and "2 = much improved" (baseline to 16 weeks, p=0.000 for the abdomen and p=0.003 for the flanks). The upper thigh and lower buttocks also had improvement when compared to baseline, 2.5 (0.4) and 1.0 (0.0) (Table 3).

### 3.3 | Secondary outcomes: subject satisfaction

Subjects were consistently satisfied with their treatment, with mean scores of 2.8 (0.3) at 12 weeks and 3.1 (0.3) at 16 weeks after the last treatment. At the 12-week follow-up, 68.8% reported being "satisfied" (37.5%) or "very satisfied" (31.3%), with 12.5% reporting they had "no opinion." By the 16-week follow-up visit, 82.4% of the subjects reported satisfaction due to their treatments, of which 41.2% reported being "very satisfied". "No opinion" was reported by 5.9% of subjects (Table 4).

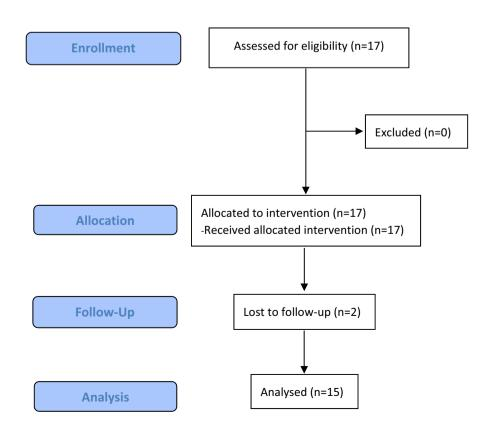

FIGURE 1 Study overview. A flow chart representing patient enrollment

TABLE 2 Mean percent difference in striae volume, redness, pigmentation, color, and texture from treatment 1 compared with 16-week follow-up as evaluated using the ANTERA 3D software

Area	Combined $(N = 65)$	Upper thigh (N = 8)	Flank ( <i>N</i> = 8)	Stomach (N = 37)	Lower buttock (N = 4)	Inner thigh (N = 8)
Volume	-19.1%*	5.7%	-23.2%	-24.0%	-5.0%	-22.7%
Redness	-14.3%*	-18.1%	-8.6%	-15.6%	-3.2%	-9.2%
Pigmentation	-11.2%*	-7.8%	-6.6%	-17.4%	19.1%	-3.0%
Color	-8.8%*	-18.2%	-3.1%	-9.9%	-10.2%	2.8%
Texture	0.7%	0.0%	-8.2%	0.7%	105.3%	-2.1%

<sup>\*</sup>Statistically significant between first treatment to 16-week follow-up.

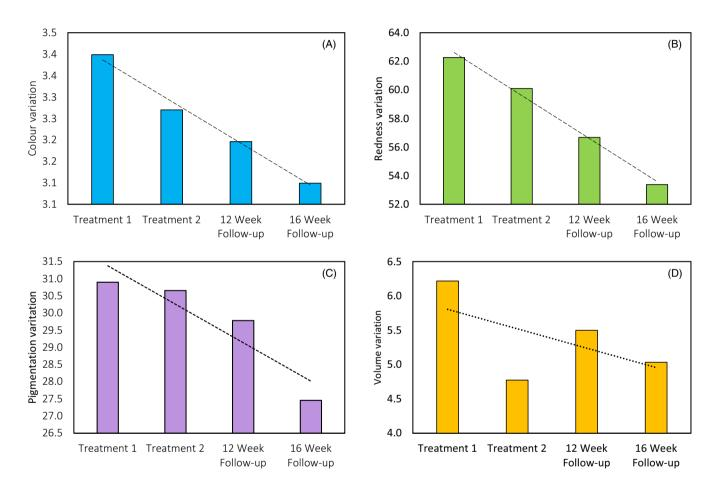

FIGURE 2 Change over time in (A) color, (B) redness, (C) pigmentation, and (D) volume variation of striae.

# 3.4 | Safety outcomes: visual analog scale, tolerability, and adverse events

The treatments were well tolerated at all treatment sessions. The average tolerability level of all four treatments was 3.1 out of a possible total of 4.0, correlating to "very tolerable," there was no significant difference of tolerability between treatments (p=0.48). The average VAS of all four treatments was 3.8 cm out of 10.0 cm, which correlates to "mild pain." There was no difference in the discomfort or pain VAS scores between the four treatment visits (p=0.18); however, pain did on average decrease by 0.9 from the first to the second treatment (Table 5). There were two reports of mild adverse

events (mild hyperpigmentation which was resolved within days) but no unanticipated side effects during the duration of the study.

# 4 | DISCUSSION

This was a prospective, study of FRF for the treatment and reduction of striae in 17 subjects. Using 3D images along with other quantitative measures, the results of this study showed a significant reduction in four major categories of striae concern (volume, color, pigmentation, and redness) after four treatments with FRF, as well as an overall positive aesthetic change. When stratified by area,





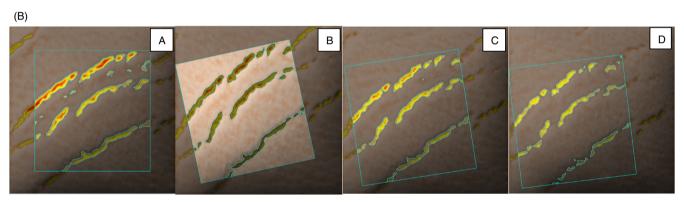

FIGURE 3 (A): ANTERA™ 3D analysis of (1) color, (2) pigmentation, and (3) redness; (A) treatment 1 (B) treatment 2 (C) 12-week follow-up (D) 16-week follow-up. (B): ANTERA™ 3D analysis of one patient (skin type: II, area treated: inside thigh, 36-year-old female) volume variation over time; (A) treatment 1, (B) treatment 2, (C) 12-week follow-up, (D) 16-week follow-up.

the abdomen and flanks had the most significant changes. Subjects were consistently satisfied with their striae improvement results and rated the treatments as very tolerable. Pain also decreased over time and tolerability increased over time, presumably because subjects know what to expect over subsequent treatments. Pain was mild and only two minor instances of transient hyperpigmentation were seen.

The mechanism of action of fractional radiofrequency is it stimulates thermally ablated and coagulated columns of dermal tissue into the skin surface in spaced matrices, which in turn leads to novel collagen creation. This is all done while keeping sections of the tissue intact and resulting in an increased production in the treated region. FRF also fosters an increase in local inflammation as the energy promotes a surge response in the expression of TGF-beta-1 (transforming factor beta-1 growth) and promotes HSP 47, this causes the fibroblasts to respond by boosting collagen production. <sup>25,26</sup> FRF

also elicits an antioxidant response, which alleviates mast cell activity and contributes to the restructuring of the extracellular matrix that was previously damaged in the formation of striae. <sup>27,28</sup> This is anticipated, as the increase in local circulation and the release of cell growth factors would trigger the fibroblast response and reorganize the tissue structure. <sup>3,15,29-31</sup>

The 3D analysis reported a statistically significant average reduction in volume (–19.1%), redness (–14.3%), pigmentation (–11.2%), and color (–8.8%) for all anatomical areas, except in texture which very slightly increased (0.7%). FRF produces collagen, so the increased texture should not be seen as a negative outcome. There are three stages of development of striae; the acute stage is exemplified by red and slightly raised, <sup>17</sup> next the striae rubra develop into striae alba (white, flat, and sometimes depressed in appearance). <sup>11,32</sup> This study did not collect the severity of striae before treatment, as

TABLE 3 Average striae aesthetic improvement in photographs from baseline via 12 weeks and to the 16-week as determined by the primary investigator using photographs and measured using the Global Aesthetic Improvement Scale (GAIS)

Treated body area	Mean GAIS (SE) 12 weeks	p-value (baseline versus 12 weeks GAIS)	Correlated rating	Mean GAIS (SE) 16 weeks	p-value (baseline versus 16 weeks GAIS)	Correlated rating
Combined (N = 17)	1.9 (0.2)	0.00000008	Improved to much improved	1.7 (0.4)	0.0001	Improved to much improved
Upper thigh $(N = 3)$	2.5 (0.4)	Ns	Much improved to very much improved	2.5 (0.4)	Ns	Much improved to Very much improved
Abdomen ( $N = 9$ )	2.2 (0.1)	0.000006	Much improved to very much improved	2.4 (0.1)	0.00002	Much improved to Very much improved
Flank ( $N = 2$ )	2.0 (0.2)	0.003	Much improved	2.0 (0.1)	0.003	Much improved
Lower buttocks ( $N = 1$ )	0.0 (0.0)	Ns	Improved	1.0 (0.0)	Ns	Improved
Upper arm interior ( $N = 1$ )	0.0 (0.6)	Ns	No change	0.0 (0.0)	Ns	No change

Note: GAIS: (3) Very much improved, (2) Much improved, (1) Improved, (0) No change, (-1) Worse, (-2) Much worse, and (-3) Very much worse. Abbreviation: ns, not significant.

SSS	Week 12	Week 16	Mean difference	Correlated rating	p-value
Mean (SE)	2.8 (0.3)	3.1 (0.3)	+0.3	Satisfied	0.17

TABLE 4 Average satisfaction with treatment results at follow-up using the Subject Satisfaction Scale (SSS)

Note: SSS: (4) very satisfied, (3) satisfied, (2) no opinion, (1) unsatisfied, (0) very unsatisfied.

Abbreviation: SE, standard error.

TABLE 5 Average pain assessed using the Visual Analog Score (VAS) and average tolerability assessed using the tolerability rating

Mean (SE)	Treatment 1	Treatment 2	Treatment 3	Treatment 4	Average of all visits	Correlated rating	ANOVA p-value
VAS (cm)	4.6 (0.5)	3.7 (0.5)	3.3 (0.4)	3.7 (0.4)	3.8 (0.2)	Mild pain	0.18
Tolerability	2.9 (0.2)	3.3 (0.2)	3.1 (0.2)	3.1 (0.2)	3.1 (0.1)	Tolerable	0.48

Note: VAS = 0 to 0.4 cm: No pain, 0.5 to 4.5 cm: Mild pain, 4.6 to 7.5 cm: Moderate pain, 7.6 to 10 cm: Severe pain. 24

Tolerability rating = 4: Very tolerable, 3: Tolerable, 2: Having no opinion, 1: Intolerable, 0: Very intolerable.

Abbreviation: SE, standard error.

most striae included were flat striae alba or not raised striae rubra, and therefore, the texture score (height and roughness) would not an important area of striae cosmetic improvement for this cohort of patients. Additionally, the increase of texture is proof of collagen production, and therefore the average increase of texture is beneficial to the improvement of striae. The flanks and abdomen showed a lot of reduction in overall volume of striae (-23.2% and -24%). Both areas are common areas of concern for stretch marks in women post-pregnancy, meaning FRF could be a particularly effective mode of treating post-partum stretch marks.

There are many methods used to evaluate striae, direct evaluation includes the clinical score and related instruments (such as surface photometry) whereas indirect evaluation includes skin 3D replication technology and computer software analysis. Ordinary flash photography does not provide consistent visualization of important but subtle cutaneous characteristics. There are clearly limitations of 2D clinical photographs for evaluating stretch marks. Using 3D digital analysis or moldings, therefore, should be considered as a minimum standard for further studies.

### 5 | CONCLUSIONS

In conclusion, our results suggest that FRF treatments showed prolonged improvements in the volume, color, pigmentation, and redness of striae and is a safe option of striae removal.

using 3D analysis and measurement, clinical assessments of improvement, patient satisfaction rating, pain rating, and adverse effects assessment.

### **ACKNOWLEDGMENTS**

The authors would like to thank Rachel R. Mays for assistance in the writing of this manuscript.

### **FUNDING INFORMATION**

Venus Concept Inc. paid for the costs of the study.

### ETHICAL APPROVAL

All subjects provided written informed consent to participate in the trial. Also they receive no compensation for it.



### DATA AVAILABILITY STATEMENT

The data that support the findings of this study are available from the corresponding author upon reasonable request.

### ORCID

Maurice Adatto https://orcid.org/0000-0003-1428-4174

### REFERENCES

- Savas JA, Ledon JA, Franca K, Nouri K. Lasers and lights for the treatment of striae distensae. Lasers Med Sci. 2014;29(5):1735-1743.
- McGuinn KP, Ross NA, Wang JV, Saedi N. Combination tripeptide/hexapeptide serum with 1540 nm nonablative fractional laser for the treatment of striae distensae: a pilot study. Skinmed. 2020;18(6):337-341.
- Cho S, Park ES, Lee DH, Li K, Chung JH. Clinical features and risk factors for striae distensae in Korean adolescents. J Eur Acad Dermatol Venereol. 2006;20(9):1108-1113.
- Kang S. Topical tretinoin therapy for management of early striae. J Am Acad Dermatol. 1998;39(2 Pt 3):S90-S92.
- Al-Himdani S, Ud-Din S, Gilmore S, Bayat A. Striae distensae: a comprehensive review and evidence-based evaluation of prophylaxis and treatment. Br J Dermatol. 2014;170(3):527-547.
- Lee KS, Rho YJ, Jang SI, Suh MH, Song JY. Decreased expression of collagen and fibronectin genes in striae distensae tissue. Clin Exp Dermatol. 1994;19(4):285-288.
- Tsuji T, Sawabe M. Elastic fibers in striae distensae. J Cutan Pathol. 1988;15(4):215-222.
- Gilmore SJ, Vaughan BL, Madzvamuse A, Maini PK. A mechanochemical model of striae distensae. *Math Biosci.* 2012;240(2):141-147.
- 9. Buchanan K, Fletcher HM, Reid M. Prevention of striae gravidarum with cocoa butter cream. *Int J Gynaecol Obstet*. 2010;108(1):65-68.
- Watson RE, Parry EJ, Humphries JD, et al. Fibrillin microfibrils are reduced in skin exhibiting striae distensae. Br J Dermatol. 1998:138(6):931-937.
- McDaniel DH. Laser therapy of stretch marks. Dermatol Clin. 2002:20(1):67-76. viii.
- 12. Klehr N. Striae cutis atrophicae. Morphokinetic examinations in vitro. *Acta Derm Venereol Suppl (Stockh)*. 1979;59(85):105-108.
- Tang Z, Wen S, Liu T, Yu A, Li Y. Comparative study of treatment for striae alba stage striae gravidarum: 1565-nm non-ablative fractional laser versus fractional microneedle radiofrequency. *Lasers Med Sci* [Internet]. 2021;36:1823-1830. doi:10.1007/s10103-020-03203-y
- Adatto MA, Deprez P. Striae treated by a novel combination treatment--sand abrasion and a patent mixture containing 15% trichloracetic acid followed by 6-24 hrs of a patent cream under plastic occlusion. J Cosmet Dermatol. 2003;2(2):61-67.
- Elsaie ML, Baumann LS, Elsaaiee LT. Striae distensae (stretch marks) and different modalities of therapy: an update. *Dermatol Surg*. 2009;35(4):563-573.
- de Angelis F, Kolesnikova L, Renato F, Liguori G. Fractional nonablative 1540-nm laser treatment of striae distensae in Fitzpatrick skin types II to IV: clinical and histological results. Aesthet Surg J. 2011;31(4):411-419.
- 17. Kim BJ, Lee DH, Kim MN, et al. Fractional photothermolysis for the treatment of striae distensae in Asian skin. *Am J Clin Dermatol*. 2008;9(1):33-37.
- Yang YJ, Lee G-Y. Treatment of striae distensae with nonablative fractional laser versus ablative CO(2) fractional laser: a randomized controlled trial. Ann Dermatol. 2011;23(4):481-489.
- Lee SE, Kim JH, Lee SJ, et al. Treatment of striae distensae using an ablative 10,600-nm carbon dioxide fractional laser: a retrospective review of 27 participants. *Dermatol Surg.* 2010;36(11):1683-1690.

- Kim JE, Lee HW, Kim JK, et al. Objective evaluation of the clinical efficacy of fractional radiofrequency treatment for acne scars and enlarged pores in Asian skin. *Dermatol Surg.* 2014;40(9):988-995.
- Pongsrihadulchai N, Chalermchai T, Ophaswongse S, Pongsawat S, Udompataikul M. An efficacy and safety of nanofractional radiofrequency for the treatment of striae alba. *J Cosmet Dermatol*. 2017;16(1):84-90.
- Kravvas G, Veitch D, Al-Niaimi F. The use of energy devices in the treatment of striae: a systematic literature review. J Dermatolog Treat. 2019;30(3):294-302.
- Valentim da Silva R, Andrade N, Oliveira T, et al. Effects of semiablative fractional radiofrequency in dermal tissue. *Int J Adv Res.* 2019;7:1189-1202.
- 24. Hawker GA, Mian S, Kendzerska T, French M. Measures of adult pain: visual analog scale for pain (VAS pain), numeric rating scale for pain (NRS pain), McGill pain questionnaire (MPQ), short-form McGill pain questionnaire (SF-MPQ), chronic pain grade scale (CPGS), short form-36 bodily pain scale (SF-36 BPS), and measure of intermittent and constant osteoarthritis pain (ICOAP). Arthritis Care Res. 2011;63(Suppl 11):S240-S252.
- Choi SY, Lee YH, Kim H, et al. A combination trial of intradermal radiofrequency and hyaluronic acid filler for the treatment of nasolabial fold wrinkles: a pilot study. J Cosmet Laser Ther. 2014;16(1):37-42.
- Nicoletti G, Cornaglia Al, Faga A, Scevola S. The biological effects of quadripolar radiofrequency sequential application: a human experimental study. *Photomed Laser Surg.* 2014;32(10):561-573.
- Tian T, Luo Y-J, Wang H, Chen H-D, Li Y-H. Efficacy and safety of a sublative bipolar fractional radiofrequency system combined with topical tretinoin in treating striae gravidarum: a randomized pilot study. *Dermatol Surg.* 2019;45(10):1245-1252.
- Chantes A, Antoniou A, Leontaridou I. Clinical improvement of striae distensae in Korean patients using a combination of fractionated microneedle radiofrequency and fractional carbon dioxide laser. *Dermatol Surg.* 2014;40(6):699.
- Lupton JR, Alster TS. Laser scar revision. Dermatol Clin. 2002:20(1):55-65.
- Elson ML. Treatment of striae distensae with topical tretinoin. J Dermatol Surg Oncol. 1990;16(3):267-270.
- Ud-Din S, McAnelly S-L, Bowring A, et al. A double-blind controlled clinical trial assessing the effect of topical gels on striae distensae (stretch marks): a non-invasive imaging, morphological and immunohistochemical study. Arch Dermatol Res. 2013;305(7):603-617.
- Hermanns J-F, Piérard GE. High-resolution epiluminescence colorimetry of striae distensae. J Eur Acad Dermatol Venereol. 2006;20(3):282-287.
- Rizova E, Kligman A. New photographic techniques for clinical evaluation of acne. J Eur Acad Dermatol Venereol. 2001;15(Suppl 3):13-18.

### SUPPORTING INFORMATION

Additional supporting information can be found online in the Supporting Information section at the end of this article.

**How to cite this article:** Adatto M. Clinical evaluation of the efficacy of fractional radiofrequency for the treatment and reduction of stretch marks: A prospective study. *J Cosmet Dermatol.* 2023;22:214-221. doi: 10.1111/jocd.15463