



## Adrenal carcinoma in a potential organ donor: a case of "unacceptable" oncological risk for transplantation

Gabriele Gaggero<sup>1</sup>, Nataniele Piol<sup>2</sup>, Davide Taietti<sup>3</sup>, Bruno Spina<sup>1</sup>

<sup>1</sup>IRCCS Ospedale Policlinico San Martino, UO Anatomia patologica ospedaliera, Genova, Italy <sup>2</sup>IRCCS Ospedale Policlinico San Martino, UO Anatomia patologica universitaria, Genova, Italy <sup>3</sup>Pathology Unit, ASST del Garda, Desenzano del Garda, Brescia, Italy

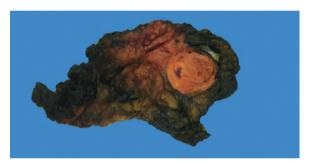

**Figure 1.** Macroscopic view of the adrenal lesion. A roundish, yellow-ochre mass of 38 g, 2.7 cm in maximum diameter, with haemorrhagic-necrotic micro-faci is observed

Adrenal carcinoma is a rare aggressive neoplasm originating from the adrenal cortex, with high risk of lymph node and blood metastases [1], that exclude the transplantability of organs by leading to an "unacceptable" oncological risk for the recipient. The images refer to a right adrenal neoplasm accidentally discovered in a 77-year-old brain-dead male who was a candidate to become an organ donor. The adrenal gland was sent for fast histopathological examination (fig. 1), to quickly determine whether or not to proceed with the transplantation. An examination was performed on multiple frozen sections. Weiss histological criteria [2] were applied: diffuse architecture greater than ½ of the lesion: no; clear cell tumour component  $\leq$  to 25%: no; nuclear G3/G4 (Fuhrman's grading): yes; mitotic count >5/50 high power field (HPF): yes (7 mitoses/50 HPF), (fig. 2); atypical mitotic figures: yes; necrosis: yes; venous inva-

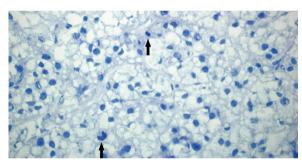

**Figure 2.** Microphotograph of frozen histological section (toluidine blue staining; microscopic magnification: 40x), showing the presence of scattered mitoses in the neoplastic cells (arrows)

sion: no; sinusoidal invasion: no; capsular invasion: yes. Findings consistent with adrenal cortical neoplasia showing at least 3 positive criteria, suggesting a malignant behaviour. This histological report stopped transplantation procedures. Weiss' criteria were also applied on formalin-fixed and paraffinembedded histological sections, confirming it to be adrenal carcinoma and demonstrating the possible applicability of these criteria even on frozen histological sections.

## References

- Giordano TJ, Chrousos GP, de Kr. Adrenal cortical carcinoma. In: Lloyd RV, Osamura RY, Kloppel G, Rosai J. ed. WHO Classification of Tumours of Endocrine Organs. 4th ed. International Agency for Research on Cancer, Lyon 2017: 163–168.
- Lau SK, Weiss LM. The Weiss system for evaluating adrenocortical neoplasms: 25 years later. Hum Pathol. 2009; 40(6): 757–768, doi: 10.1016/j. humpath.2009.03.010, indexed in Pubmed: 19442788.

## How to cite:

Gaggero G, Piol N, Taietti D, Spina B. Adrenal carcinoma in a potential organ donor: a case of "unacceptable" oncological risk for transplantation. NOWOTWORY J Oncol 2022: 72: 354.

This article is available in open access under Creative Common Attribution-Non-Commercial-No Derivatives 4.0 International (CC BY-NC-ND 4.0) license, allowing to download articles and share them with others as long as they credit the authors and the publisher, but without permission to change them in any way or use them commercially.