

AMCoR

Asahikawa Medical College Repository <http://amcor.asahikawa-med.ac.jp/>

Journal of Vascular Surgery (2007) 45(5):1069–1071.

Hepatic artery aneurysm involving the proper hepatic and gastroduodenal artery treated using a gastroepiploic artery in situ bypass

Takayuki, Kadohama ; Norifumi, Ohtani ; Tadahiro,
Sasajima

**Hepatic artery aneurysm involving the proper hepatic and
gastroduodenal artery treated using a gastroepiploic artery in situ
bypass**

Takayuki Kadohama, MD, PhD^{1,2},

Norifumi Ohtani, MD, PhD¹,

Tadahiro Sasajima, MD, PhD²

Department of Cardiovascular Surgery, Shin-Nittetsu Muroran General Hospital,
Muroran, Japan¹

Department of Surgery, Asahikawa Medical University, Asahikawa, Japan²

Address for reprint requests and other correspondence: Takayuki Kadohama,

Asahikawa Medical University, Department of Surgery, Midorigaoka-higashi 2-1-1-1,

Asahikawa, Hokkaido, 078-8510, Japan

TEL +81-166 68-2494, FAX +81-166-68-2499,

E-mail: tkadoha@asahikawa-med.ac.jp

SUMMARY

We herein present the first known case of common hepatic artery aneurysm involving the proper hepatic artery treated with in situ bypass using right gastroepiploic artery (GEA). A 55-year-old man was hospitalized after the incidental discovery of a low echogenic mass with blood flow in the hepatic artery. Selective visceral arteriography demonstrated a hepatic artery aneurysm which filled via the the superior mesenteric artery. The most proximal part of the common hepatic artery was occluded. A resection of aneurysm was performed and the arterial blood flow was restored to the liver by mobilizing the right GEA and anastomosing the proper hepatic artery. This technique is preferable to grafting in that only one anastomosis is necessary and predict that the results may be at least as good as with vein or prosthetic grafts.

Key words: Aneurysm, surgery - in situ bypass - Hepatic artery – Gastroepiploic artery

INTRODUCTION

Recent development in imaging techniques such as computed tomography and ultrasound scans have greatly helped the diagnosis of visceral artery aneurysms (VAA) and they are now often discovered incidentally during an assessment for abdominal pain or other disorders ¹. The first choice of treatment is a ligation ² and/or bypass, endovascular embolization ³ or endovascular stent grafts ⁴. The treatment choice depends on the adequacy of collateral flow, the clinical presentation, location, etiology and general health status, and also comorbidity factors. On the other hand, right GEA has been used as an arterial graft for coronary artery bypass grafting ⁵ and the outcome has been shown to be satisfied ⁶. We herein describe the first known case of a hepatic artery aneurysm treated by surgical resection and an in situ right GEA bypass.

CASE REPORT

A 55-year-old normotensive man, presented with pain in the right upper quadrant and an abnormal mass with blood flow in the hepatic artery was found by abdominal ultrasound. There was no history of abdominal injury due to a previous operation. On physical examination, his abdomen was no tender and the electrolyte and complete blood cell counts were normal. Abdominal CT scan demonstrated a 15-mm abnormal mass that was enhanced by contrast medium near the common hepatic artery. An aneurysm related to the bifurcation of the common hepatic artery was identified and the aneurysm was filled via the superior mesenteric artery according to the findings of a selective superior mesenteric arteriogram (Fig. 1A). The most proximal part of the common hepatic artery was occluded according to a selective celiac arteriogram (Fig. 1B).

At surgery general exploration was normal. We approached through the lesser omentum and an aneurysm involving the proper hepatic artery and the gastroduodenal artery measuring 2 cm in diameter was identified (Fig. 2A). Therefore, we needed to divide their arteries to exclude the aneurysm. After resecting the aneurysm, the arterial blood flow was restored to the liver by mobilizing the right gastroepiploic artery which was prepared using the same technique at that used during coronary artery bypass

grafting. In brief, the GEA was palpated to confirm that it was a suitable conduit. The anterior layer of the greater omentum is then incised throughout the necessary graft length using the ultrasonic scalpel with coagulating shears (Harmonic Scalpel; Ethicon Endo-Surgery, Cincinnati, OH). All arterial branches with surrounding tissues are put between the vibrating tip and the tissue pad and simply divided as a pedicle graft. After systemic heparinization, the distal end of the graft is divided, milrinone solution is instilled in it, and then a hemoclip is applied. The right GEA was anastomosed to the proper hepatic artery using an 8-0 polypropylene suture with end-to-end fashion. The ischemic time for the liver was 20 minutes. A calcium blocker agent was administered to prevent from graft spasm after surgery. A histologic exam of the aneurysm specimen showed severe intimal thickening with cystic degeneration and thinning disarrayed elastic fiber and smooth muscle cells in the media (Fig. 2B).

The patient recovered from surgery without any major complications. A postoperative arteriogram showed a patent bypass graft (Fig. 3) and no evidence of any aneurysm. He was discharged in good condition and has demonstrated no adverse events during 5-year follow-up period.

DISCUSSION

This is first case of a hepatic artery aneurysm treated with in situ bypass using right GEA. In this case, the restoration of the blood flow to the proper hepatic artery was definitely required because the aneurysm involved the proper hepatic artery and the gastroduodenal artery which was thus determined to demonstrate the major collateral flow.

Alternatively, we considered that the proper hepatic artery might be able to anastomose to the gastroduodenal artery directly after exclusion of the aneurysm preoperatively. However, the procedure was not successful because the artery could not be sufficiently mobilized to anastomose to the proper hepatic artery. We therefore chose this option. Gardner et al. reported a case of splenic artery bypass in the same situation⁷. However, the splenic artery for use as a bypass graft leaving the spleen might cause splenic ischemia and it is therefore considered to be more complicated than right GEA regarding the overall surgical technique. Right GEA has been used as a graft for coronary artery bypass grafting. It has the appropriate size and length for use as an in situ graft and it tends to show little evidence of arteriosclerosis⁵ and the outcome has been shown to be satisfactory⁶. In addition, it is easy to mobilize the GEA without making an additional incision in order to obtain a sufficient graft length and

only one anastomosis is required to restore the blood flow. Furthermore, GEA in situ grafts may have a flow adaptability that allows them to respond to the flow demand of the recipient artery such as internal thoracic artery grafts have the adaptability⁸. For this reason, we believe that the outcome it thus expected to be at least as good as with vein grafts⁶ or prosthetic grafts although there is a risk of graft spasm in the early postoperative period.

Hepatic artery aneurysms are the second most common visceral aneurysms which represent about 30% of VAAs⁹. They are rare but they can rupture and pose a difficult therapeutic challenge especially in emergency cases^{10 11}. Although their exact natural history is not clear, a size of 2 cm or greater is considered significant enough to warrant treatment if the patient's overall condition permits in general. Recently, various minimally invasive techniques including transcatheter embolization³, endovascular stent grafts^{4, 12} and laparoscopic surgery¹³ have been developed. However their techniques are not always indicated because of heterogeneity of these aneurysms¹⁴. In our case, there were two goals for the operation. One was a complete resection of the aneurysm and the other was the preservation of the end-organ flow. Therefore, we thought this patient required revascularization to the liver.

Possible causes include atherosclerosis, trauma, infection, fibromuscular

hyperplasia and arteritis. In this case, occlusion of common hepatic artery was found on preoperative angiography. The major collaterals are developed through the gastroduodenal and the inferior pancreaticoduodenal arteries. Sutton et al. reported saccular aneurysm formation of the collateral arterial pathway in celiac axis occlusion and they suggest that a high-flow state in a collateral artery may thus lead to an aneurysmal formation¹⁵. We suspect that such an aneurysm may be caused by increased and turbulent blood flow in the vessels.

In conclusion, a case of a hepatic artery aneurysm treated by means of a right GEA bypass was herein described and this technique is thought to be a safe and effective treatment alternative for VAAs.

REFERENCES

1. Rokke O, Sondenaa K, Amundsen S, Bjerke-Larsen T, Jensen D. The diagnosis and management of splanchnic artery aneurysms. *Scand J Gastroenterol* 1996; 31:737-43.
2. Hallett JW, Jr. Splenic artery aneurysms. *Semin Vasc Surg* 1995; 8:321-6.
3. Stambo GW, Hallisey MJ, Gallagher JJ, Jr. Arteriographic embolization of visceral artery pseudoaneurysms. *Ann Vasc Surg* 1996; 10:476-80.
4. Larson RA, Solomon J, Carpenter JP. Stent graft repair of visceral artery aneurysms. *J Vasc Surg* 2002; 36:1260-3.
5. Suma H, Fukumoto H, Takeuchi A. Coronary artery bypass grafting by utilizing in situ right gastroepiploic artery: basic study and clinical application. *Ann Thorac Surg* 1987; 44:394-7.
6. Takemura H, Watanabe G, Takahashi M, Tomita S, Higashidani K. Beating heart coronary artery bypass grafting: results from 402 patients and the usefulness of gastroepiploic artery composite grafting. *Jpn J Thorac Cardiovasc Surg* 2003; 51:173-7.
7. Gardner WJ, Howe RF, Olsen DD. Aneurysm of the hepatic artery treated by exclusion with splenic artery bypass. *Am J Surg* 1969; 118:947-9.

8. Seki T, Kitamura S, Kawachi K, Morita R, Kawata T, Mizuguchi K, et al. A quantitative study of postoperative luminal narrowing of the internal thoracic artery graft in coronary artery bypass surgery. *J Thorac Cardiovasc Surg* 1992; 104:1532-8.
9. Stanley JC, Wakefield TW, Graham LM, Whitehouse WM, Jr., Zelenock GB, Lindenauer SM. Clinical importance and management of splanchnic artery aneurysms. *J Vasc Surg* 1986; 3:836-40.
10. Sessa C, Tinelli G, Porcu P, Aubert A, Thony F, Magne JL. Treatment of visceral artery aneurysms: description of a retrospective series of 42 aneurysms in 34 patients. *Ann Vasc Surg* 2004; 18:695-703.
11. Wagner WH, Allins AD, Treiman RL, Cohen JL, Foran RF, Levin PM, et al. Ruptured visceral artery aneurysms. *Ann Vasc Surg* 1997; 11:342-7.
12. Paci E, Antico E, Candelari R, Alborino S, Marmorale C, Landi E. Pseudoaneurysm of the common hepatic artery: treatment with a stent-graft. *Cardiovasc Intervent Radiol* 2000; 23:472-4.
13. Adham M, Blanc P, Douek P, Henri L, Ducerf C, Baulieux J. Laparoscopic resection of a proximal splenic artery aneurysm. *Surg Endosc* 2000; 14:372.
14. Chiesa R, Astore D, Guzzo G, Frigerio S, Tshomba Y, Castellano R, et al.

Visceral artery aneurysms. *Ann Vasc Surg* 2005; 19:42-8.

15. Sutton D, Lawton G. Coeliac stenosis or occlusion with aneurysm of the collateral supply. *Clin Radiol* 1973; 24:49-53.

FIGURE LEGENDS

Figure 1 Preoperative selective angiogram. A selective superior mesenteric arteriogram demonstrated a hepatic artery aneurysm which filled via the the superior mesenteric artery and it was related to the bifurcation of the common hepatic artery (A). In addition, a selective celiac arteriogram demonstrated the most proximal part of the common hepatic artery to be occluded while the collateral flow was poorly observed (B).

The arrow points to the aneurysm. CH: common hepatic artery, GD: gastroduodenal artery, RGE: right gastroepiploic artery, SM: superior mesenteric artery, SP: splenic artery

Figure 2 (A) Operative view showing a hepatic artery aneurysm. A: aneurysm, CH: common hepatic artery, GD: gastroduodenal artery, PH: proper hepatic artery
(B) Histopathological findings of excluded aneurysm. (Elastica-von-Giesson; x40)

Figure 3 Postoperative selective superior mesenteric angiogram showing a patent artery bypass graft. The arrow points to the anastomotic site.

A



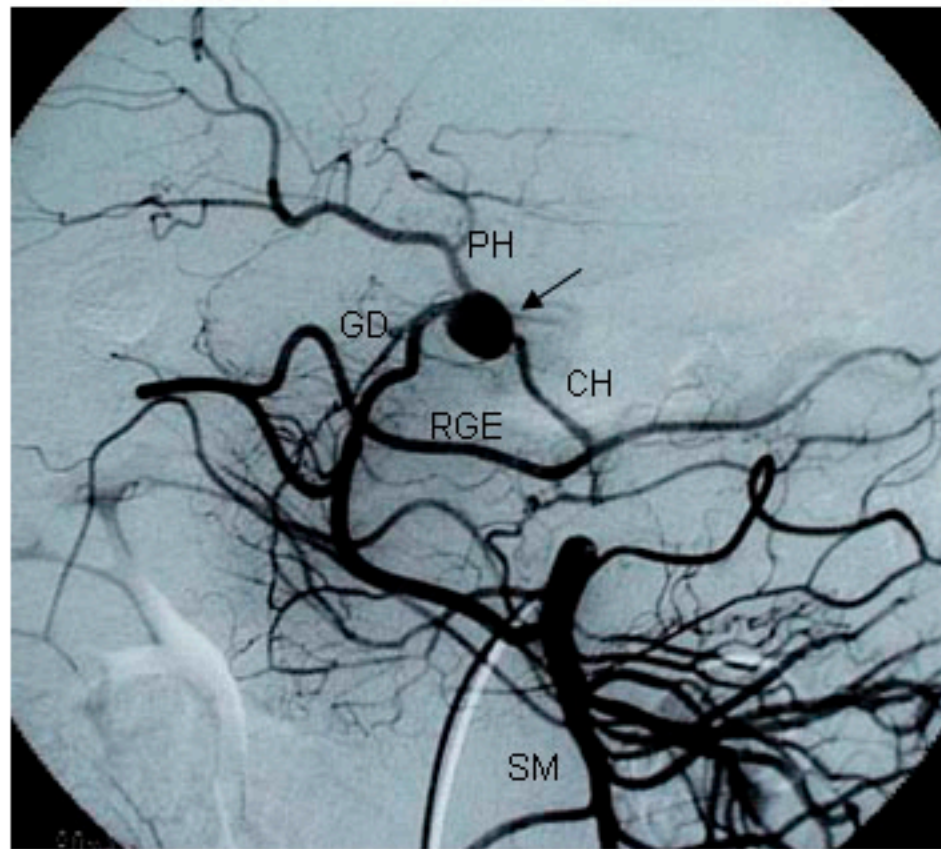

B

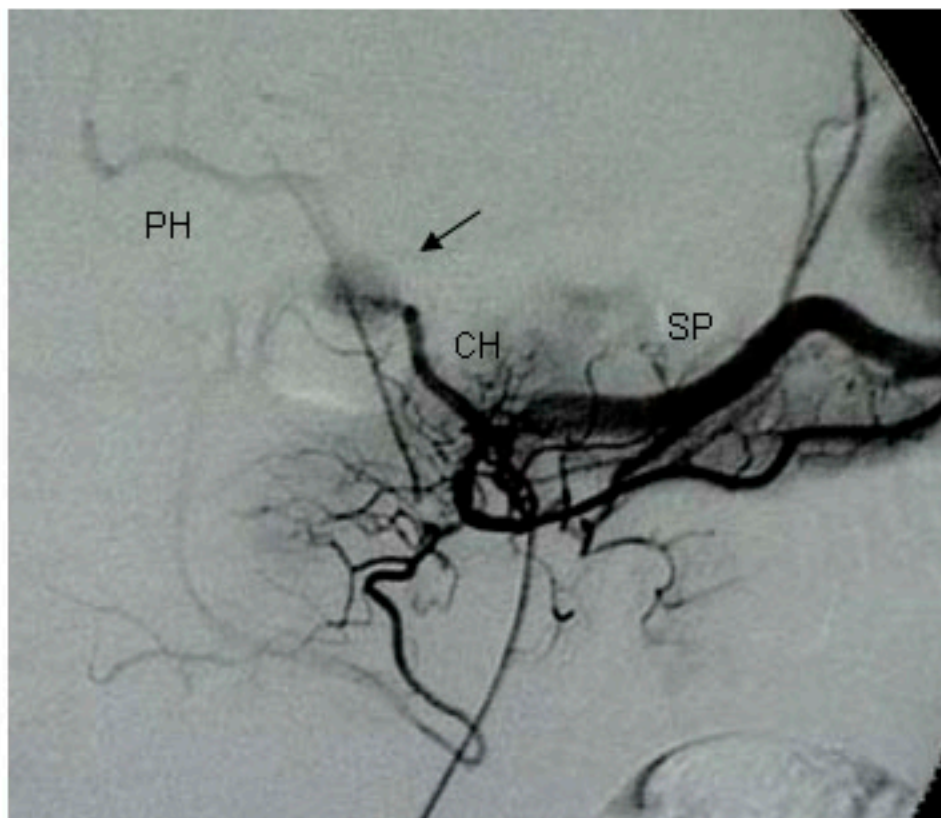

Fig. 1

A



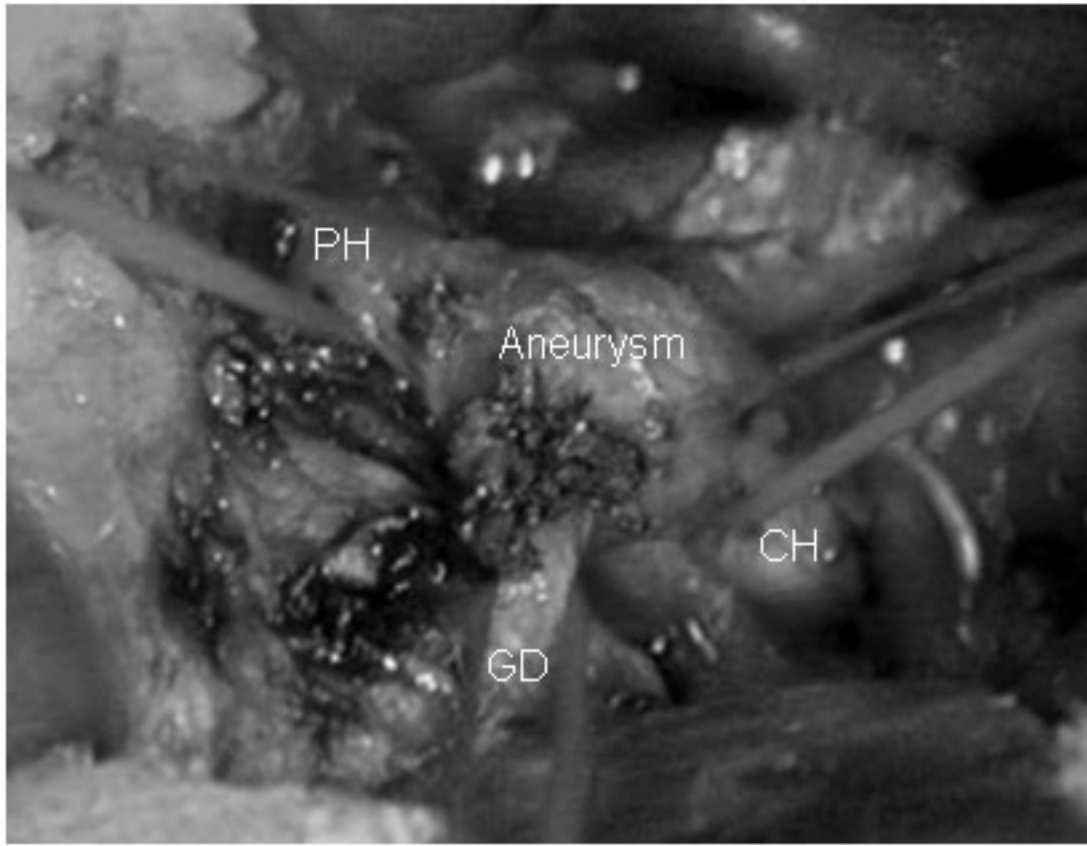

B

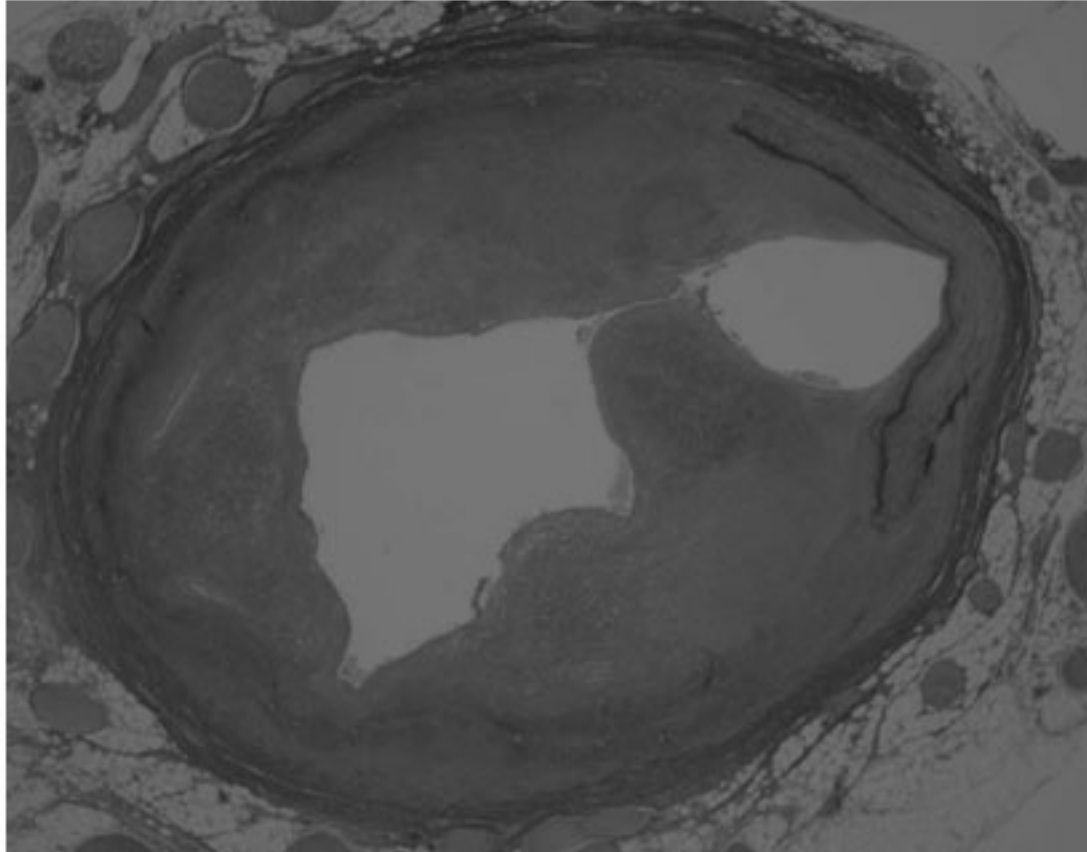

Fig. 2



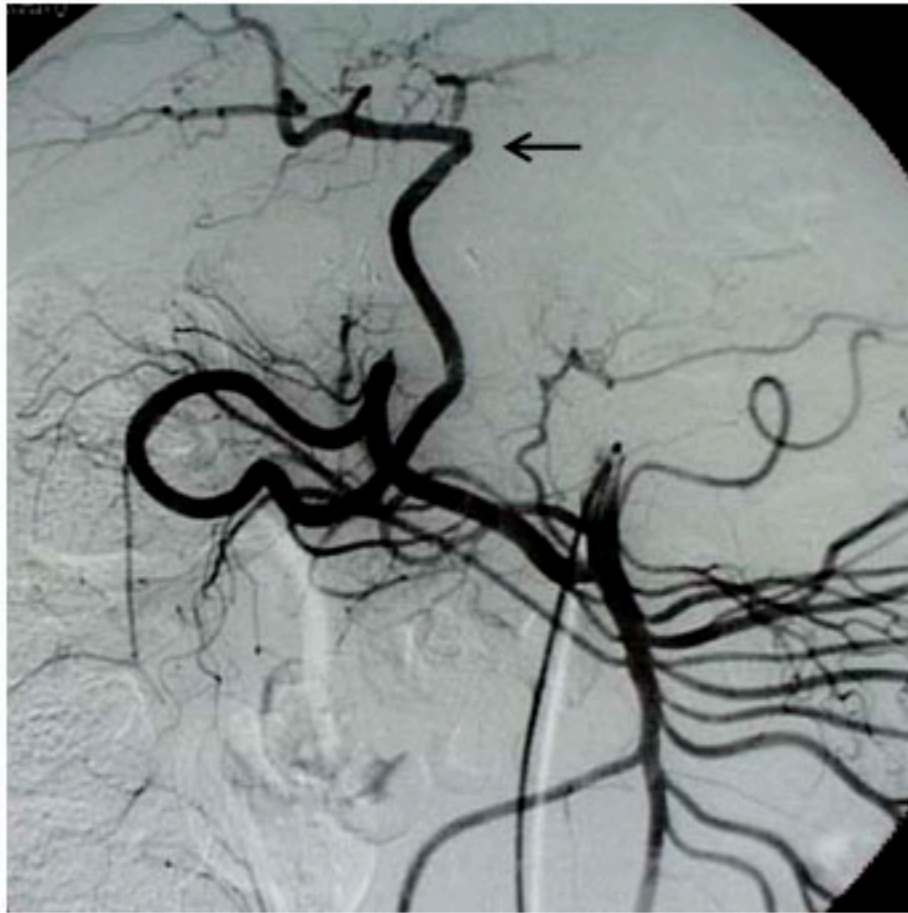

Fig. 3