World Journal of *Orthopedics*

World J Orthop 2023 August 18; 14(8): 589-661





Published by Baishideng Publishing Group Inc

World Journal of Orthopedics

Contents

Monthly Volume 14 Number 8 August 18, 2023

MINIREVIEWS

- Use of topical vancomycin powder in total joint arthroplasty: Why the current literature is inconsistent? 589 Mancino F, Yates PJ, Clark B, Jones CW
- 598 In vitro laboratory infection research in orthopaedics: Why, when, and how Tsikopoulos K, Drago L, Meroni G, Kitridis D, Chalidis B, Papageorgiou F, Papaioannidou P
- 604 Fractures around the shoulder in the skeletally immature: A scoping review Kraal T, Struijs PA, Langenberg LC, van Bergen CJA

ORIGINAL ARTICLE

Retrospective Cohort Study

612 Failure rate, return-to-sports and magnetic resonance imaging after meniscal repair: 119 patients with 7 years mean follow up

Zicaro JP, Garrido N, Garcia-Mansilla I, Yacuzzi C, Costa-Paz M

Retrospective Study

Survival analysis in nonagenarian patients with non-hip lower limb fractures 621 Narayana Murthy S, Cheruvu MS, Siddiqui RS, Sharma N, Dass D, Ali A

META-ANALYSIS

630 Cemented versus uncemented stems for revision total hip replacement: A systematic review and metaanalysis

Elbardesy H, Anazor F, Mirza M, Aly M, Maatough A

SCIENTOMETRICS

Scientific publications on orthopedic surgery from three major East Asian countries (2012-2021) 641 Chen WY, Xiao X, Pan C, Huang FH, Xu HY, Wei QJ, Jiang H

CASE REPORT

651 Metallosis with spinal implant loosening after spinal instrumentation: A case report Kwan YH, Teo HLT, Dinesh SK, Loo WL



Contents

Monthly Volume 14 Number 8 August 18, 2023

ABOUT COVER

Editorial Board Member of World Journal of Orthopedics, Giuseppe Solarino, MD, Professor, Department of Basic Medical Sciences, Neuroscience and Organs of Sense, School of Medicine, University of Bari "Aldo Moro", Bari 70121, Italy. giuseppe.solarino@uniba.it

AIMS AND SCOPE

The primary aim of World Journal of Orthopedics (WJO, World J Orthop) is to provide scholars and readers from various fields of orthopedics with a platform to publish high-quality basic and clinical research articles and communicate their research findings online.

WJO mainly publishes articles reporting research results and findings obtained in the field of orthopedics and covering a wide range of topics including arthroscopy, bone trauma, bone tumors, hand and foot surgery, joint surgery, orthopedic trauma, osteoarthropathy, osteoporosis, pediatric orthopedics, spinal diseases, spine surgery, and sports medicine.

INDEXING/ABSTRACTING

WJO is now abstracted and indexed in PubMed, PubMed Central, Emerging Sources Citation Index (Web of Science), Scopus, Reference Citation Analysis, China National Knowledge Infrastructure, China Science and Technology Journal Database, and Superstar Journals Database. The 2023 Edition of Journal Citation Reports® cites the 2022 impact factor (IF) for WJO as 1.9; IF without journal self cites: 1.9; 5-year IF: 2.2; Journal Citation Indicator: 0.64. The WJO's CiteScore for 2022 is 2.6 and Scopus CiteScore rank 2022: Orthopedics and sports medicine is 145/298.

RESPONSIBLE EDITORS FOR THIS ISSUE

Production Editor: Zi-Hang Xu; Production Department Director: Xiang Li; Editorial Office Director: Jin-Lei Wang.

| NAME OF JOURNAL | INSTRUCTIONS TO AUTHORS |
|---|---|
| World Journal of Orthopedics | https://www.wjgnet.com/bpg/gerinfo/204 |
| ISSN | GUIDELINES FOR ETHICS DOCUMENTS |
| ISSN 2218-5836 (online) | https://www.wjgnet.com/bpg/GerInfo/287 |
| LAUNCH DATE | GUIDELINES FOR NON-NATIVE SPEAKERS OF ENGLISH |
| November 18, 2010 | https://www.wjgnet.com/bpg/gerinfo/240 |
| FREQUENCY | PUBLICATION ETHICS |
| Monthly | https://www.wjgnet.com/bpg/GerInfo/288 |
| EDITORS-IN-CHIEF | PUBLICATION MISCONDUCT |
| Massimiliano Leigheb, Xiao-Jian Ye | https://www.wjgnet.com/bpg/gerinfo/208 |
| EDITORIAL BOARD MEMBERS | ARTICLE PROCESSING CHARGE |
| http://www.wjgnet.com/2218-5836/editorialboard.htm | https://www.wjgnet.com/bpg/gerinfo/242 |
| PUBLICATION DATE | STEPS FOR SUBMITTING MANUSCRIPTS |
| August 18, 2023 | https://www.wjgnet.com/bpg/GerInfo/239 |
| COPYRIGHT | ONLINE SUBMISSION |
| © 2023 Baishideng Publishing Group Inc | https://www.f6publishing.com |
| PUBLISHING PARTNER The Minimally Invasive Spine Surgery Research Center Of Shanghai Jiaotong University | PUBLISHING PARTNER's OFFICIAL WEBSITE https://www.shtrhospital.com/zkjs/info_29.aspx?itemid=647 |

© 2023 Baishideng Publishing Group Inc. All rights reserved. 7041 Koll Center Parkway, Suite 160, Pleasanton, CA 94566, USA E-mail: bpgoffice@wjgnet.com https://www.wjgnet.com



WJD

World Journal of **Orthopedics**

Submit a Manuscript: https://www.f6publishing.com

World J Orthop 2023 August 18; 14(8): 604-611

DOI: 10.5312/wio.v14.i8.604

ISSN 2218-5836 (online)

MINIREVIEWS

Fractures around the shoulder in the skeletally immature: A scoping review

Tim Kraal, Peter AA Struijs, Lisette C Langenberg, Christiaan JA van Bergen

Specialty type: Orthopedics

Provenance and peer review: Invited article; Externally peer reviewed.

Peer-review model: Single blind

Peer-review report's scientific quality classification

Grade A (Excellent): A, A Grade B (Very good): 0 Grade C (Good): 0 Grade D (Fair): 0 Grade E (Poor): 0

P-Reviewer: Dreyfuss D, Israel; Iossifidis A, United Kingdom

Received: May 10, 2023 Peer-review started: May 10, 2023 First decision: June 14, 2023 Revised: June 23, 2023 Accepted: July 10, 2023 Article in press: July 10, 2023 Published online: August 18, 2023



Tim Kraal, Peter AA Struijs, Department of Orthopedic Surgery and Sports Medicine, Amsterdam University Medical Centers, Amsterdam 1105 AZ, Netherlands

Lisette C Langenberg, Department of Orthopedic Surgery, NoordWest Ziekenhuisgroep, Alkmaar 1815 JD, Netherlands

Lisette C Langenberg, Christiaan JA van Bergen, Department of Orthopedic Surgery and Sports Medicine, Erasmus University Medical Center - Sophia Children's Hospital, Rotterdam 3015 GD, Netherlands

Christiaan JA van Bergen, Department of Orthopedic Surgery, Amphia, Breda 4818 CK, Netherlands

Corresponding author: Christiaan JA van Bergen, MD, PhD, Surgeon, Department of Orthopedic Surgery, Amphia, Molengracht 21, Breda 4818 CK, Netherlands. cvanbergen@amphia.nl

Abstract

Fractures around the shoulder girdle in children are mainly caused by sports accidents. The clavicle and the proximal humerus are most commonly involved. Both the clavicle and the proximal humerus have a remarkable potential for remodeling, which is why most of these fractures in children can be treated conservatively. However, the key is to understand when a child benefits from surgical management. Clear indications for surgery of these fractures are lacking. This review focuses on the available evidence on the management of clavicle and proximal humerus fractures in children. The only strict indications for surgery for diaphyseal clavicle fractures in children are open fractures, tenting of the skin with necrosis, associated neurovascular injury, or a floating shoulder. There is no evidence to argue for surgery of displaced clavicle fractures to prevent malunion since most malunions are asymptomatic. In the rare case of a symptomatic malunion of the clavicle in children, corrective osteosynthesis is a viable treatment option. For proximal humerus fractures in children, treatment is dictated by the patient's age (and thus remodeling potential) and the amount of fracture displacement. Under ten years of age, even severely displaced fractures can be treated conservatively. From the age of 13 and onwards, surgery has better outcomes for severely displaced (Neer types III and IV) fractures. Between 10 and 13 years of age, the indications for surgical treatment are less clear, with varying cut-off values of angulation (30-60 degrees) or displacement (1/3 - 2/3 shaft width) in the current literature.



Key Words: Clavicle fracture; Proximal humerus fracture; Pediatric; Skeletally immature; Children; Shoulder

©The Author(s) 2023. Published by Baishideng Publishing Group Inc. All rights reserved.

Core Tip: Fractures of the clavicle and proximal humerus in children can be treated conservatively in most patients because of their large remodeling potential. The difficulty is to understand when a child is better off with surgical treatment of his/her clavicle or proximal humerus fracture. This review aims to provide a better understanding of the indications for surgical management of these fractures in the skeletally immature based on the latest literature.

Citation: Kraal T, Struijs PA, Langenberg LC, van Bergen CJA. Fractures around the shoulder in the skeletally immature: A scoping review. *World J Orthop* 2023; 14(8): 604-611 URL: https://www.wjgnet.com/2218-5836/full/v14/i8/604.htm DOI: https://dx.doi.org/10.5312/wjo.v14.i8.604

INTRODUCTION

Fractures of the shoulder girdle in the skeletally immature are relatively rare, and most fractures can be treated conservatively. However, precisely this situation makes deciding which pediatric shoulder fracture needs surgical treatment difficult. Of the pediatric shoulder girdle injuries, fractures of the clavicle and proximal humerus are the most common. This review article updates treatment recommendations for these fractures in the skeletally immature.

DIAPHYSEAL CLAVICLE FRACTURES

Epidemiology

The clavicle is the most commonly fractured shoulder girdle bone in children. It accounts for 10%-15% of all pediatric fractures, more common in boys compared to girls[1]. Most clavicle fractures occur during sports activities like bike accidents or horse riding. About 90% of clavicle fractures are diaphyseal, and most are Allman type 1 fractures, in the middle third of the shaft[2]. More than 50% of clavicle shaft fractures in children and adolescents are completely displaced with substantial shortening[3]. Clavicle fractures due to obstetrical injury are beyond the scope of this review.

Anatomy

The clavicle has a medial and lateral ossification center which usually fuse around the seventh week of gestation. A congenital pseudoarthrosis can develop if this fusion does not occur, leading to a painless protuberance[4]. Eighty percent of clavicular longitudinal growth occurs from the medial physis. The lateral physis closes around 18-19 years of age, and the medial physis is the last of the human body to close around 23 to 25 years of age. The clavicle is surrounded by a thick periosteum around both ends. Sternoclavicular (SC) injuries and, to a lesser extent, acromioclavicular (AC) injuries, are often trans-physeal fractures rather than true AC or SC joint dislocations[5,6].

Treatment

There are few clear indications for surgical treatment of clavicle fractures in children; open fractures, irreducible fractures with significant tenting of the skin with impending skin necrosis, acute neurovascular injury, or concomitant fractures of the scapula (floating shoulder). In adults, substantial dislocation of a clavicular shaft fracture often indicates osteosynthesis to avoid non-union or symptomatic malunion. In children, however, these fractures can usually be treated non-operatively with a sling or figure-of-eight bandage. Your mentor might have told you the adage: "If the two ends of the child's clavicle are in the same room, they will heal and remodel adequately". There are several articles with typical radiographs showing consolidation and remodeling after displaced clavicle fractures[7,8]. Even an initial displacement of more than 2cm will most likely lead to union without clinically meaningful loss of shoulder motion or strength[9,10]. The degree of dislocation will most likely improve during the initial healing phase, and substantial remodeling can occur since clavicle growth continues up to 25 years of age[11,12]. However, there seems to be a tendency towards more surgical procedures for clavicle fractures in teenagers[13]. This is most likely the result of a similar trend toward surgical treatment of clavicle fractures in adults. In contrast to the situation in adults, however, little evidence supports this trend in the skeletally immature.

The potential advantages of surgical management are a quicker return to sports and avoiding non- and malunion. A recent review showed a quicker return to sports of 4-6 wk in the surgically treated group[14,15]. However, other studies do not show a significantly shorter return to sports[16]. The gain in weeks for return to sports is relatively minimal, but might be a consideration for young athletes who wish to return to high-level sports as soon as possible. Surgery is associated with higher healthcare costs and a higher complication rate. The most common complications are sensory loss

Zaisbidena® WJO | https://www.wjgnet.com

at the chest region and implant prominence. Secondary surgery because of implant prominence is reported in 10%-20% of cases[8,17]. The pros and cons for young athletes should be used in shared decision-making if surgical treatment is considered, which is also highlighted in a current concepts review on this topic[18].

Nonunion, malunion, and re-fracture risk

Whether surgery should be performed to prevent non- and symptomatic malunion in children is highly questionable. Clavicular non-unions in children do exist, but are exceedingly rare. Figure 1 shows a rare case of a 15 year old boy with scapular dyskinesia caused by shortening of his clavicle due to a nonunion. A large randomized trial comparing surgical treatment with conservative treatment for displaced clavicular fractures found a non-union rate of 0.4%[19]. With such low numbers of non-union, the incidence of non-union is difficult to establish, but is estimated to be less than 1%[20]. Although most non-unions occur in completely displaced fractures, they can even happen in minimally displaced fractures[20]. The primary risk factor for non-union is a re-fracture[20,21]. Non-unions are usually treated successfully with plate fixation. Bone grafting from the locally available non-union fracture site is usually enough, and iliac crest bone graft is not necessary in most cases[20,22].

Historically, symptomatic malunion has been a concern, potentially leading to decreased function or strength of the affected shoulder. This hypothesis was mainly based on anatomical and biomechanical studies[23]. In clinical reports, it is assumed that malunion can cause a wide variety of symptoms, such as functional limitations of the arm with or without pain, weakness of the arm, scapular dyskinesia, thoracic outlet syndrome or compression on the brachial plexus, and cosmetic dissatisfaction[24].

There is good quality evidence on this topic available at the moment, with a recent large multicenter cohort study comparing operative *vs* non-operative treatment for displaced clavicle fractures in adolescents[19]. Multiple upper limb functional outcome scores showed no significant differences between both groups. Only two out of 291 patients in this cohort developed a symptomatic malunion after non-operative treatment. For the rare patient who develops a symptomatic malunion, delayed (corrective) osteosynthesis is a good option. Adequate pre-operative 3D planning and patient-specific cutting guides can aid in correcting the three-dimensional deformity of the clavicle. However, no reports could be found explicitly aimed at children concerning malunion corrections[25].

The re-fracture risk of the clavicle in pediatric patients is around 2% to 6%. Interestingly, the re-fracture risk is higher after angulation only for completely displaced fractures[7]. It is hypothesized that this can be caused by more callus formation in completely displaced fractures compared to angulation-only fractures. Re-fractures occur in both surgically and non-operatively treated patients, perhaps even more frequently in surgically treated patients[14,19]. Just like initial diaphyseal clavicle fractures, most re-fractures can be treated non-operatively.

To conclude, the standard of care for all diaphyseal clavicle fractures in the skeletally immature is non-operative treatment. A quicker return to sport is a relative argument to opt for surgery in the adolescent (professional) athlete. Nonunion is very rare in the skeletally immature and can be treated with osteosynthesis. Most cases of initial shortening will remodel, and even most malunions will recover without functional limitations in the long term. Osteosynthesis of the clavicle should not be chosen to prevent non-union, shortening, or malunion in the skeletally immature. Corrective osteosynthesis should be reserved for rare cases with symptomatic malunion.

PROXIMAL HUMERUS FRACTURES

Epidemiology

Proximal humerus fractures in the pediatric population are quite rare and relatively uncommon compared to other upper limb fractures in children. This fracture accounts for approximately 0.5 to 3% of all pediatric fractures[26,27]. Pediatric proximal humerus fractures are more common in boys compared to girls in most geographical areas[28].

The trauma mechanism can be a backward fall on an extended and externally rotated arm. These injuries can result from sports, horse- or bike riding, and motor vehicle accidents. In the very young, especially under 18 mo of age, one must be aware of the possibility of child abuse[29].

Radiographs should be carefully screened for intra-osseous pathologic lesions or cysts if a proximal humerus fracture is diagnosed after minimal trauma. Of all pathologic fractures, the proximal humerus and the proximal femur are the most common locations for a pathologic fracture to occur[30]. Unicameral or solitary bone cysts are the leading cause of these pathologic fractures. Also, the presence of pain preceding the fracture should raise the suspicion of a pathologic fracture.

Little League Shoulder is an entity on its own. This is a stress- or insufficiency fracture of the proximal humeral physis due to overuse, most commonly repetitive throwing, such as in young baseball players. Patients typically report pain while throwing. In addition, radiographs can show widening of the physis and lateral physeal fragmentation, calcification, and/or sclerosis.

Anatomy

The proximal humerus develops from three ossification centers (head, greater and lesser tuberosity). The ossification center of the head appears between birth and six months, followed by the ossification center of the greater tuberosity around the age of 6-18 mo. Lastly, the ossification center of the minor tuberosity appears around the age of five. These ossification centers merge into one single proximal humerus physis between the 4th and 7th year of age[31].

Zaishideng® WJO | https://www.wjgnet.com

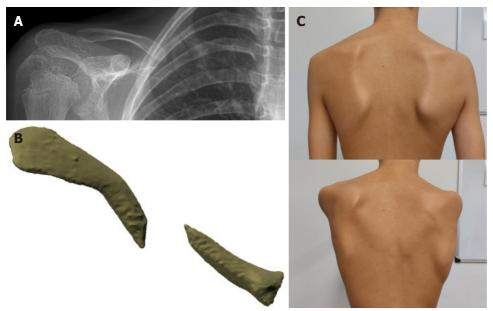

DOI: 10.5312/wjo.v14.i8.604 Copyright ©The Author(s) 2023.

Figure 1 A rare case of a 15-year-old boy with scapular dyskinesia caused by shortening of his clavicle due to a nonunion. A: Anteroposterior radiograph showing the clavicle nonunion; B: Three dimensional computed tomography reconstruction of the same clavicle nonunion; C: Scapular dyskinesia (right sided) caused by shortening of the clavicle due to nonunion.

During growth, the shape of the physis changes from a rounded shape to a more V-shape or pyramidal shape, which is responsible for the double contour on an AP radiograph (Figure 2).

The physis of the proximal humerus is responsible for 80% of the longitudinal growth of the humerus and therefore has tremendous potential for remodeling. The blood supply of the humeral head is abundant and arises from the anterior and posterior humeral circumflex arteries with their anastomoses; both are branches of the axillary artery. Hence, in contrast to proximal humerus fractures in the elderly population, the risk of posttraumatic avascular necrosis is very low in the pediatric population.

Diagnosis and classification

Conventional radiographs are usually sufficient to diagnose this injury. AP, scapula Y (trans scapular), and axillary views are recommended. The axillary view is essential to rule out a glenohumeral dislocation or concomitant glenoid fracture. If it is impossible in the acute setting to obtain an axillary view with the arm in abduction, the Velpeau view with the arm in a sling is a valuable substitute^[32]. Radiographs of the opposite shoulder can be taken for comparison if necessary. The indication for a CT scan in proximal humerus fractures is limited and should be used only in select cases, considering the ionizing radiation on the developing body.

Around 85% of all proximal humerus fractures in the pediatric population are non- or minimally displaced[28]. The amount of displacement can be graded with the Neer-Horwitz classification (Table 1). Type I and II are nondisplaced or minimally displaced fractures, less than 5 mm and less than one-third of the diameter of the shaft. Type III and IV are more severely displaced fractures with displacement of more than one-third of the shaft[33].

The fracture type is influenced by the development of the physis, thus, the patient's age. Pre-puberty children tend to sustain more metaphyseal fractures (around 70%), and epiphyseal fractures occur more frequently in adolescents (around 30%) and are almost always Salter-Harris (SH) type I physeal separations, or SH type II with a wedge extending medially [34].

The direction of displacement is caused by the deforming forces of the muscles around the shoulder. The main direction of dislocation is varus. The supraspinatus, infraspinatus, and teres minor all pull the major tubercle, usually attached to the humeral head, posteriorly and medially, which causes the head to become dislocated in varus and external rotation. The pectoralis major pulls the shaft anteriorly and medially, a so-called "apex anterior fracture", potentially leading to a pro-curvatum deformity (Figure 3).

Treatment

All non- or minimally displaced proximal humerus fractures (Neer types I and II) can be successfully treated conservatively without long-term shoulder complaints[35]. Treatment of displaced proximal humerus fractures remains controversial. The remaining potential for remodeling is an important factor to take into consideration. It is still difficult to judge what amount of deformity will lead to a less-than-desirable clinical outcome, and age does not correspond accurately with skeletal maturity. There are no generally accepted guidelines with clear cut-off values, and there are no randomized trials comparing conservative vs operative treatment for displaced proximal humerus fractures. However, modestly increasing trends of surgical treatment for these fractures were found in large database studies in the United States and Finland [28,36]. Most articles on this topic state that until age ten, conservative treatment is a safe option, even

WJO | https://www.wjgnet.com

| Table 1 Neer and Horwitz classification of pediatric proximal humerus fractures[33] | |
|---|-----------------------|
| Grade | Displacement |
| Ι | < 5 mm |
| П | < 1/3 shaft width |
| ш | 1/3 – 2/3 shaft width |
| IV | > 2/3 shaft width |

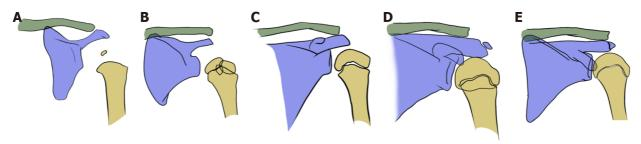

DOI: 10.5312/wjo.v14.i8.604 Copyright ©The Author(s) 2023.

Figure 2 Schematic drawing of the physis of the proximal humerus during growth. A: 1 mo; B: 5 years; C: 9 years; D: 11 years; E: 15 years of age.

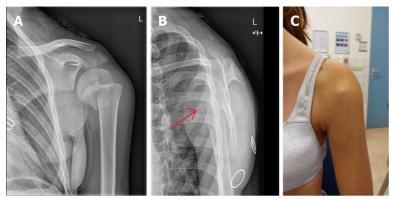

DOI: 10.5312/wjo.v14.i8.604 Copyright ©The Author(s) 2023.

Figure 3 Case example of a 14-year-old girl. A: Anteroposterior; B: Transscapular radiograph showing an 'apex anterior' displacement of a proximal humerus fracture (arrow); C: Clinical photograph showing the apex anterior displacement visibly beneath the skin.

for severely displaced fractures[37,38]. In a comparative matched case-cohort study from Chaus *et al*[39], surgical treatment was compared to non-operative treatment for Neer type III and IV fractures. There were no patients younger than thirteen with a less-than-desirable outcome in the non-operative group. The risk of a poor (or less than desirable) outcome after conservative treatment of severely displaced fracture did increase substantially from the age of 13. Some authors advocate surgical treatment under the age of ten in case of 100% displacement or over 70 degrees of angulation [28,34]. But this is still debatable because of the remarkable potential of remodeling of the proximal humerus under age 10 (Figure 4).

Surgical treatment should be considered for displaced (Neer type III or IV) fractures in patients older than ten years. Kim *et al*[32] have shown varying cut-off values in the current relevant literature on this topic. In children aged 13 and older, cut-off values from 20 – 40 degrees angulation and over one-third of shaft displacement are found. The least consensus exists in the age group of 10 to 13 years, with 40 to 60 degrees of angulation as cut-off values as an indication for surgical treatment[32]. From the age of 13, surgery seems to have a higher success rate compared to conservative treatment in severely displaced fractures (Neer III/IV or more than 20 degrees of angulation)[37].

If surgical treatment is opted for, one should strive to avoid open reduction because deltopectoral incisions at a young age can lead to unsightly hypertrophic scar formation. Closed reduction should be attempted first. The arm should be brought into abduction (to correct the varus), and the proximal shaft should be pushed posteriorly (to counteract the anterior pull of the pectoralis major)[34]. In a minority of cases, closed reduction cannot be achieved because of interposition of soft tissue, such as the long head of the biceps, periosteum, or deltoid muscle. In these cases, open reduction through the deltopectoral approach should be considered, which is most commonly used[40]. If the reduction is adequate, fixation can be achieved by either percutaneous K-wires or retrograde elastic stable intramedullary nailing

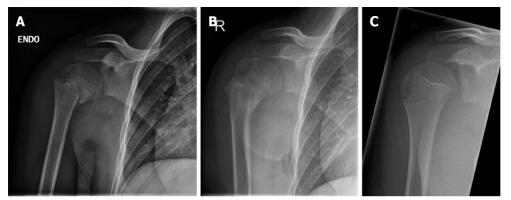

DOI: 10.5312/wjo.v14.i8.604 Copyright ©The Author(s) 2023.

Figure 4 Remodeling of a proximal humerus fracture in an 8-year-old boy. A: Anteroposterior radiographs taken at the initial trauma; B: After 3 mo; C: After 8 mo.

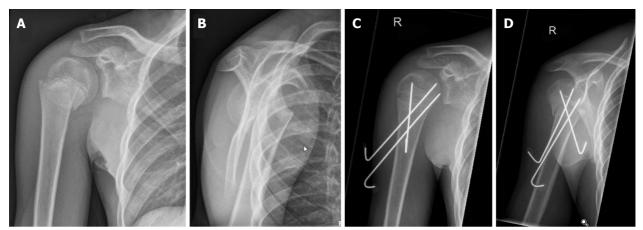

DOI: 10.5312/wjo.v14.i8.604 Copyright ©The Author(s) 2023.

Figure 5 An example of a Neer type II displaced proximal humerus fracture in a 12-year-old boy. A: Anteroposterior; B: Transscapular radiographs taken after the trauma; C and D: After closed reduction and percutaneous K-wire fixation.

(ESIN). The advantage of percutaneous K-wires is that the surgery is quick, inexpensive, and relatively easy to perform without the need for secondary surgery. Figure 5 Immobilization in a sling or a shoulder immobilizer is required until removal of the K-wires, usually after 3-4 wk. The technique of retrograde ESIN can be somewhat more challenging but is an elegant option to treat these fractures. Two nails, diverging in the proximal fragment, should be used. Both nails should be inserted just proximal to the lateral epicondyle, taking care not to injure the radial nerve. Sharp-tipped nails should be used to perforate into the humeral head, as blunt-tipped nails may push the proximal fragment away. Immobilization can be quite minimal after ESIN, with a sling worn for two weeks. A disadvantage of ESIN is the need for a second surgical procedure to remove the nails. Removing the nails relatively early, starting from the fifth postoperative week, is recommended, given the risk of complete distal penetration into the humeral shaft caused by growth[34,37]. The functional outcome did not differ significantly between surgical treatment options in the most extensive meta-analysis [37].

According to a large meta-analysis, the overall complication rate of ESIN and K-wires was not significantly different, with 7% and 9%, respectively[37]. No cases of radial nerve injury (ESIN group) or axillary nerve injury (K-wires group) were found in this systematic review. However, premature closure of the physis with arm length discrepancy did occur more frequently in the K-wires group, up to 19% in severely displaced fractures. Although it is uncertain to what extent this was clinically relevant. Specific complications for ESIN are penetration of the humeral head, loss of reduction, and temporary elbow stiffness. However, most complications are preventable with an adequate 'two nail' surgical technique.

In summary, proximal humerus fractures can often be treated conservatively because of the large potential for remodeling of the proximal humerus physis, especially under age 10. However, surgery is recommended for displaced fractures (Neer types III and IV) in patients older than 13 years. Closed reduction should be attempted, and fixation with either two retrograde elastic intramedullary nails or K-wires is acceptable. For children between 10 and 13 years of age, the indication for surgical treatment is less clear, with varying cut-off values of angulation (30-60 degrees) or displacement (1/3 - 2/3 shaft width) in the current literature.

Zaishidena® WJO | https://www.wjgnet.com

CONCLUSION

In conclusion, both clavicle and proximal humerus fractures have a large potential for remodeling in the pediatric population. Expected residual growth, and thus remodeling, is an important factor in decision-making for these fractures. Although rarely mentioned in the relevant literature, especially in young teenagers around 10 to 15 years, there is a considerable difference in residual growth for boys compared to girls at the same age. Future research, such as pediatric trauma registry data with long-term follow-up, should ideally give better insight into cut-off values of the indication for surgery in these fractures, thereby enabling evidence-based, more detailed flowcharts. Because pediatric fractures around the shoulder that need surgical intervention are uncommon, guidelines with clear indications for surgery could take pediatric trauma care to a higher level. Without clear guidelines, there is a potential risk of overtreatment (too much surgery) and the rare case that will benefit from surgery going unrecognized.

FOOTNOTES

Author contributions: Kraal T was the primary author; Struijs PA and Langenberg LC reviewed the text and provided figures; van Bergen CJA initiated and coordinated the project, reviewed the text and provided figures.

Conflict-of-interest statement: The authors report no conflict of interest.

Open-Access: This article is an open-access article that was selected by an in-house editor and fully peer-reviewed by external reviewers. It is distributed in accordance with the Creative Commons Attribution NonCommercial (CC BY-NC 4.0) license, which permits others to distribute, remix, adapt, build upon this work non-commercially, and license their derivative works on different terms, provided the original work is properly cited and the use is non-commercial. See: https://creativecommons.org/Licenses/by-nc/4.0/

Country/Territory of origin: Netherlands

ORCID number: Tim Kraal 0000-0003-4377-6901; Peter AA Struijs 0000-0001-8261-6199; Lisette C Langenberg 0000-0001-7430-4179; Christiaan JA van Bergen 0000-0001-8336-9070.

S-Editor: Liu JH L-Editor: A P-Editor: Liu JH

REFERENCES

- Robinson CM. Fractures of the clavicle in the adult. J Bone Joint Surg Br 1998; 80-B: 476-484 [DOI: 10.1302/0301-620X.80B3.0800476] 1 Allman FL. Fractures and ligamentous injuries of the clavicle and its articulation. J Bone Joint Surg Am 1967; 49: 774-784. Available from: 2 http://www.ncbi.nlm.nih.gov/pubmed/6026010
- 3 Ellis HB, Li Y, Bae DS, Kalish LA, Wilson PL, Pennock AT, Nepple JJ, Willimon SC, Spence DD, Pandya NK; FACTS Study Group, Kocher MS, Edmonds EW, Farley FA, Gordon JE, Kelly DM, Busch MT, Sabatini CS, Heyworth BE. Descriptive Epidemiology of Adolescent Clavicle Fractures: Results From the FACTS (Function after Adolescent Clavicle Trauma and Surgery) Prospective, Multicenter Cohort Study. Orthop J Sports Med 2020; 8: 2325967120921344 [PMID: 32528990 DOI: 10.1177/2325967120921344]
- van der Water L, Macken AA, Eygendaal D, van Bergen CJA. Pediatric Clavicle Fractures and Congenital Pseudarthrosis Unraveled. 4 Children (Basel) 2022; 9 [PMID: 35053674 DOI: 10.3390/children9010049]
- Whyte NSB, Veerkamp MW, Parikh SN. Medial clavicle shaft fractures in children and adolescents: differences from adults and management. 5 J Pediatr Orthop B 2022; 31: 417-421 [PMID: 35258026 DOI: 10.1097/BPB.00000000000064]
- Kraus R, Zwingmann J, Jablonski M, Bakir MS. Dislocations of the acromioclavicular and sternoclavicular joint in children and adolescents: 6 A retrospective clinical study and big data analysis of routine data. PLoS One 2020; 15: e0244209 [PMID: 33370356 DOI: 10.1371/journal.pone.0244209
- Masnovi ME, Mehlman CT, Eismann EA, Matey DA. Pediatric refracture rates after angulated and completely displaced clavicle shaft 7 fractures. J Orthop Trauma 2014; 28: 648-652 [PMID: 24740112 DOI: 10.1097/BOT.00000000000135]
- Vargas-Vila MA, Mehlman CT, Pennock AT. The Community Orthopaedic Surgeon Taking Trauma Call: Pediatric Midshaft Clavicle 8 Fracture Pearls and Pitfalls. J Orthop Trauma 2019; 33 Suppl 8: S1-S5 [PMID: 31290838 DOI: 10.1097/BOT.00000000001546]
- Bae DS, Shah AS, Kalish LA, Kwon JY, Waters PM. Shoulder motion, strength, and functional outcomes in children with established 0 malunion of the clavicle. J Pediatr Orthop 2013; 33: 544-550 [PMID: 23752154 DOI: 10.1097/BPO.0b013e3182857d9e]
- Nordqvist A, Redlund-Johnell I, von Scheele A, Petersson CJ. Shortening of clavicle after fracture. Incidence and clinical significance, a 5year follow-up of 85 patients. Acta Orthop Scand 1997; 68: 349-351 [PMID: 9310038 DOI: 10.3109/17453679708996175]
- Pennock AT, Heyworth BE, Bastrom T, Bae DS, Boutelle KE, Busch MT, Edmonds EW, Ellis HB, Hergott K, Kocher MS, Li Y, Liotta ES, 11 Pandya NK, Perkins C, Sabatini CS, Spence DD, Willimon SC, Wilson PL; FACTS Study Group, Nepple JJ. Changes in superior displacement, angulation, and shortening in the early phase of healing for completely displaced midshaft clavicle fractures in adolescents:
- results from a prospective, multicenter study. J Shoulder Elbow Surg 2021; 30: 2729-2737 [PMID: 34089880 DOI: 10.1016/j.jse.2021.05.006] Hughes JL, Newton PO, Bastrom T, Fabricant PD, Pennock AT. The Clavicle Continues to Grow During Adolescence and Early Adulthood. 12 HSS J 2020; 16: 372-377 [PMID: 33380970 DOI: 10.1007/s11420-020-09754-8]
- 13 Suppan CA, Bae DS, Donohue KS, Miller PE, Kocher MS, Heyworth BE. Trends in the volume of operative treatment of midshaft clavicle



fractures in children and adolescents: a retrospective, 12-year, single-institution analysis. J Pediatr Orthop B 2016; 25: 305-309 [PMID: 26990058 DOI: 10.1097/BPB.0000000000000301]

- Gao B, Dwivedi S, Patel SA, Nwizu C, Cruz AI Jr. Operative Versus Nonoperative Management of Displaced Midshaft Clavicle Fractures in 14 Pediatric and Adolescent Patients: A Systematic Review and Meta-Analysis. J Orthop Trauma 2019; 33: e439-e446 [PMID: 31633645 DOI: 10.1097/BOT.000000000001580]
- Vander Have KL, Perdue AM, Caird MS, Farley FA. Operative versus nonoperative treatment of midshaft clavicle fractures in adolescents. J 15 Pediatr Orthop 2010; 30: 307-312 [PMID: 20502227 DOI: 10.1097/BPO.0b013e3181db3227]
- Hagstrom LS, Ferrick M, Galpin R. Outcomes of operative versus nonoperative treatment of displaced pediatric clavicle fractures. 16 Orthopedics 2015; 38: e135-e138 [PMID: 25665119 DOI: 10.3928/01477447-20150204-62]
- Li Y, Helvie P, Farley FA, Abbott MD, Caird MS. Complications After Plate Fixation of Displaced Pediatric Midshaft Clavicle Fractures. J 17 Pediatr Orthop 2018; 38: 350-353 [PMID: 27379787 DOI: 10.1097/BPO.00000000000832]
- 18 Patel M, Heyworth BE, Dehghan N, Mehlman CT, McKee MD. Clavicular Fractures in the Adolescent. J Bone Joint Surg Am 2023; 105: 713-723 [PMID: 36753567 DOI: 10.2106/JBJS.22.01036]
- Heyworth BE, Pennock AT, Li Y, Liotta ES, Dragonetti B, Williams D, Ellis HB, Nepple JJ, Spence D, Willimon SC, Perkins CA, Pandya 19 NK, Kocher MS, Edmonds EW, Wilson PL, Busch MT, Sabatini CS, Farley F, Bae DS. Two-Year Functional Outcomes of Operative vs Nonoperative Treatment of Completely Displaced Midshaft Clavicle Fractures in Adolescents: Results From the Prospective Multicenter FACTS Study Group. Am J Sports Med 2022; 50: 3045-3055 [PMID: 35984091 DOI: 10.1177/03635465221114420]
- 20 Pennock AT, Edmonds EW, Bae DS, Kocher MS, Li Y, Farley FA, Ellis HB, Wilson PL, Nepple J, Gordon JE, Willimon SC, Busch MT, Spence DD, Kelly DM, Pandya NK, Sabatini CS, Shea KG, Heyworth BE. Adolescent clavicle nonunions: potential risk factors and surgical management. J Shoulder Elbow Surg 2018; 27: 29-35 [PMID: 28844421 DOI: 10.1016/j.jse.2017.06.040]
- 21 Yahya A, Mehlman CT, Kim J, Little KJ, Parikh SN. Nonunion of the Clavicle Among Children: A Review of the Literature and a Report of Three New Cases. Orthopedics 2022; 45: e190-e195 [PMID: 35245144 DOI: 10.3928/01477447-20220225-12]
- Endrizzi DP, White RR, Babikian GM, Old AB. Nonunion of the clavicle treated with plate fixation: a review of forty-seven consecutive 22 cases. J Shoulder Elbow Surg 2008; 17: 951-953 [PMID: 18805024 DOI: 10.1016/j.jse.2008.05.046]
- Andermahr J, Jubel A, Elsner A, Prokop A, Tsikaras P, Jupiter J, Koebke J. Malunion of the clavicle causes significant glenoid malposition: a 23 quantitative anatomic investigation. Surg Radiol Anat 2006; 28: 447-456 [PMID: 16943999 DOI: 10.1007/s00276-006-0122-z]
- Sidler-Maier CC, Dedy NJ, Schemitsch EH, McKee MD. Clavicle Malunions: Surgical Treatment and Outcome-a Literature Review. HSS J 24 2018; 14: 88-98 [PMID: 29399001 DOI: 10.1007/s11420-017-9583-3]
- Roner S, Bersier P, Fürnstahl P, Vlachopoulos L, Schweizer A, Wieser K. 3D planning and surgical navigation of clavicle osteosynthesis using 25 adaptable patient-specific instruments. J Orthop Surg Res 2019; 14: 115 [PMID: 31036029 DOI: 10.1186/s13018-019-1151-8]
- 26 Rose SH, Melton LJ 3rd, Morrey BF, Ilstrup DM, Riggs BL. Epidemiologic features of humeral fractures. Clin Orthop Relat Res 1982: 24-30 [PMID: 7105548]
- Landin LA. Epidemiology of children's fractures. J Pediatr Orthop B 1997; 6: 79-83 [PMID: 9165435 DOI: 27 10.1097/01202412-199704000-00002
- Cruz AI Jr, Kleiner JE, Gil JA, Goodman AD, Daniels AH, Eberson CP. Inpatient surgical treatment of paediatric proximal humerus fractures 28 between 2000 and 2012. J Child Orthop 2018; 12: 111-116 [PMID: 29707048 DOI: 10.1302/1863-2548.12.170220]
- 29 Pandya NK, Baldwin KD, Wolfgruber H, Drummond DS, Hosalkar HS. Humerus fractures in the pediatric population: an algorithm to identify abuse. J Pediatr Orthop B 2010; 19: 535-541 [PMID: 20606597 DOI: 10.1097/BPB.0b013e32833ce424]
- Ortiz EJ, Isler MH, Navia JE, Canosa R. Pathologic fractures in children. Clin Orthop Relat Res 2005; 116-126 [PMID: 15738811 DOI: 30 10.1097/01.blo.0000155375.88317.6c]
- 31 Peterson H. Epiphyseal Growth plate fractures. In: Epiphyseal Growth Plate Fractures. Springer Verlag Berlin Heidelberg; 2007: 549-594
- Kim AE, Chi H, Swarup I. Proximal Humerus Fractures in the Pediatric Population. Curr Rev Musculoskelet Med 2021; 14: 413-420 [PMID: 32 34709578 DOI: 10.1007/s12178-021-09725-4]
- 33 Neer CS 2nd, Horwitz BS. Fractures of the proximal humeral epiphysial plate. Clin Orthop Relat Res 1965; 41: 24-31 [PMID: 5832735 DOI: 10.1097/00003086-196500410-00003]
- 34 Lefèvre Y, Journeau P, Angelliaume A, Bouty A, Dobremez E. Proximal humerus fractures in children and adolescents. Orthop Traumatol Surg Res 2014; 100: S149-S156 [PMID: 24394917 DOI: 10.1016/j.otsr.2013.06.010]
- Baker C, Larson N, Shaughnessy W, Stans A, Milbrandt T. Rate of Complications and Subsequent Shoulder Complaints for Non-operatively 35 Managed Pediatric Proximal Humerus Fractures. Front Surg 2020; 7: 48 [PMID: 32850945 DOI: 10.3389/fsurg.2020.00048]
- Hannonen J, Hyvönen H, Korhonen L, Serlo W, Sinikumpu JJ. The incidence and treatment trends of pediatric proximal humerus fractures. 36 BMC Musculoskelet Disord 2019; 20: 571 [PMID: 31775692 DOI: 10.1186/s12891-019-2948-7]
- Hohloch L, Eberbach H, Wagner FC, Strohm PC, Reising K, Südkamp NP, Zwingmann J. Age- and severity-adjusted treatment of proximal 37 humerus fractures in children and adolescents-A systematical review and meta-analysis. PLoS One 2017; 12: e0183157 [PMID: 28837601 DOI: 10.1371/journal.pone.0183157]
- Pahlavan S, Baldwin KD, Pandya NK, Namdari S, Hosalkar H. Proximal humerus fractures in the pediatric population: a systematic review. J 38 Child Orthop 2011; 5: 187-194 [PMID: 21779308 DOI: 10.1007/s11832-011-0328-4]
- Chaus GW, Carry PM, Pishkenari AK, Hadley-Miller N. Operative versus nonoperative treatment of displaced proximal humeral physeal 39 fractures: a matched cohort. J Pediatr Orthop 2015; 35: 234-239 [PMID: 25075898 DOI: 10.1097/BPO.00000000000265]
- Binder H, Tiefenboeck TM, Payr S, Schurz M, Aldrian S, Sarahrudi K. Treatment of proximal humerus fractures in children and young 40 adolescents. Wien Klin Wochenschr 2016; 128: 120-124 [PMID: 26546351 DOI: 10.1007/s00508-015-0879-3]

WJO | https://www.wjgnet.com



Published by Baishideng Publishing Group Inc 7041 Koll Center Parkway, Suite 160, Pleasanton, CA 94566, USA Telephone: +1-925-3991568 E-mail: bpgoffice@wjgnet.com Help Desk: https://www.f6publishing.com/helpdesk https://www.wjgnet.com

