# Pre-Print version. Published version doi: https:// doi.org/10.1016/j.quascirev.2023.108149

# 1 A history of violence in the Mesolithic female skeleton from Mezzocorona-Borgonuovo

## 2 (Trento, northeastern Italy)

- 3 Authors: Sparacello VS<sup>1</sup>, Mottes E<sup>2</sup>, Dori I<sup>3,4</sup>, Posth C<sup>5,6</sup>, Knüsel C<sup>7</sup>, Nicolis F<sup>2</sup>
- 4 1 Dipartimento di Scienze Della Vita e Dell'Ambiente, Sezione di Neuroscienze e
- 5 Antropologia, Università degli Studi di Cagliari, Cittadella Monserrato, Cagliari, Italy
- 2 Provincia autonoma di Trento, Soprintendenza per i beni culturali, Ufficio beni
  archeologici, via Mantova, 67, 38122 Trento, Italy
- 8 3 Soprintendenza Archeologia, Belle Arti e Paesaggio per le province di Verona, Rovigo e
  9 Vicenza, Piazza San Fermo 3, 37121 Verona, Italy
- 4 Dipartimento di Biologia, Università degli Studi di Firenze, Via del Proconsolo 12, 50122
  Firenze, Italy
- 5 Institute for Archaeological Sciences, Archaeo- and Palaeogenetics, University of Tübingen,
   Tübingen 72074, Germany
- 6 Senckenberg Centre for Human Evolution and Palaeoenvironment, University of Tübingen,
   Tübingen 72074, Germany
- 16 7 Univ. Bordeaux, CNRS, PACEA, UMR 5199, 33616 Pessac, France
- 17

## 18 Abstract

19 Scholars have long been interested in understanding conflict in prehistoric times. Skeletal

20 lesions attributable to interpersonal violence constitute the most direct evidence available to

21 make inferences on the diachronic changes in the frequency, scale, and motivation for conflict

- 22 among human communities. It has been proposed that evidence of violence becomes more
- common among Early Holocene Mesolithic hunter-gatherers; however, the skeletal record
- becomes increasingly fragmentary in more ancient periods, making the finding of new
- evidence of great importance. We present here a case of traumatic recidivism in a Mesolithic
- 26 female from the site of Mezzocorona-Borgonuovo (MBN-1) in the northeastern Italian Alps
- 27 (Trento). This female displays a perimortem perforating defect in the frontal bone, as well as
- 28 healed cranial and forearm fractures. Although it is possible to interpret these injuries as
- resulting from falls from height, we propose that they are most compatible with MBN-1 being
- 30 victim over time of multiple episodes of interpersonal violence. In addition, probably a few
- months before death, MBN-1 suffered another traumatic injury of the ankle, and in this case
- the fall from height appears the most likely scenario. We further propose that the attacks
- 33 leading to the cranial and forearm fractures were presumably perpetrated by individuals
- coming from outside MBN-1's group. Conversely, her group most likely cared for her

through medical treatment – as suggested by the successful healing of forearm and ankle
fractures – and by according her a formal burial. The traumatic history of MBN-1 provides
rare glimpses into the life experience of a Mesolithic female from northeastern Italy, a context
where human remains are extremely rare. However, being a single case, more findings are
needed to understand whether or not MBN-1 can be viewed as emblematic of the overall
exposure to interpersonal or accidental trauma for Mesolithic groups in the area, and to
explore issues of frequency, origin, and motivation for ancient conflict.

## 8 Keywords

9 Prehistoric conflict, interpersonal violence, hunter-gatherers, trauma, Holocene, Europe,

## 10 **1. Introduction**

Violence and warfare are topics that simultaneously exert a deep fascination and strong 11 12 repulsion on people. The recognition that conflict and warfare have been long present in our prehistory has led researchers to attempt an understanding of the reasons and consequences of 13 14 this human activity, which appears to have involved a significant level of collective action, energy expenditure, and – depending on the society – military organization. Not surprisingly, 15 early warfare has been a topic of significant interest and research in anthropology, leading to a 16 large body of literature exploring it from a materialistic, evolutionary, sociological and 17 historical theoretical perspective (e.g. Keeley, 1996; Ferguson, 1997; Wrangham, 1999; 18 Guilaine, Zammit, 2001; Otto et al., 2006; Fagan et al., 2020; reviews in Thorpe, 2003; Kim 19 and Kissel, 2018; Kissel and Kim, 2018; Leblanc, 2020). 20

21 Although the theoretical discussion is ongoing, most scholars agree that bioarchaeological

22 data provide the most direct evidence of past interpersonal violence, and contain a wealth of

23 environmental, economic, social, technological, and cultural information on the individuals

and groups that waged or suffered war (Haas, 1999; Walker, 2001; Thorpe, 2003;

25 Christensen, 2004; Martin et al., 2012; Knüsel and Smith, 2014a,b). As such, burials and

26 human remains often constitute the starting point of the analyses of prehistoric conflict, to be

27 integrated with further contextual evidence such as the presence of specialized weaponry,

28 fortifications, and other material proxies for warring activities (Vencl, 1999).

29 Various scholars have proposed specific prehistoric periods in which it is possible to detect an

30 increase in the frequency or scale of conflict in the bioarchaeological record, for example the

diffusion of the Neolithic (Christensen, 2004; Smith, 2014; Knüsel and Smith, 2014b;

Schulting and Fibiger, 2012). Some researchers suggest that evidence of violence becomes 1 2 more common as early as the Mesolithic, the period between the end of the Pleistocene ca. 10,000 BCE to the adoption of a Neolithic lifestyle (e.g. Frayer, 1997, Thorpe, 2000, 2003; 3 Vencl, 1999; Walker, 2001). Indeed, there is ample evidence in Europe of Mesolithic 4 interpersonal violence, with assemblages of human remains interpreted as massacres (Balakin 5 and Nuzhnyi, 1995; Frayer, 1997; Thorpe, 2003; Orschiedt, 2005; Estabrook, 2014; reviews 6 7 in Keeley, 1996; Guilaine and Zammit, 2001), and traces of other behaviors potentially related to conflict, such as evidence of cranial trophies on stakes (Schulting, 2013; 8 9 Gummesson et al., 2018). Still, other scholars point out that these kinds of diachronic evaluations are likely to be biased by the skeletal record becoming increasingly fragmentary 10 11 in older periods, and propose similar trauma prevalence between these periods and the Upper Paleolithic (Roksandic, 2004; Beier et al., 2021). Other potential biases lie in the often-12 13 difficult interpretation of archaeological assemblages: Roksandic (2004) suggests that the often-cited massacre at Ofnet could have other – even diachronous – explanations, especially 14 15 considering the lack of high-quality excavation documentation. Furthermore, trauma does not always imply intentional violence, and evidence of violent interactions are not necessarily 16 proof of organized violence, or even warfare. 17

The study of violence in the past is thus limited by fragmentary and problematic evidence, 18 19 depicting a partial and often contrasting scenario. In this context, the finding of new evidence 20 can provide substantial information, especially when it involves multiple episodes of violence. 21 In this paper, we present a case of traumatic recidivism in a Mesolithic female from Mezzocorona-Borgonuovo (Trento, northeastern Italy). The history of trauma and violent 22 interactions experienced by this individual is analyzed from skeletal evidence, which -23 24 together with contextual archaeological data on the local socio-environmental conditions allows for glimpses into issues of frequency and origin of violent interactions among 25 26 Holocene foragers in the Alpine area.

#### 27 **1.1 Archaeological context and purpose of the study**

The Mesolithic burial of Mezzocorona-Borgonuovo (Trento, Italy) was discovered in 1995 at the foot of a Dolomitic formation in the Adige Valley (Figure 1) (Dalmeri et al., 2001, 2002). Above the Mesolithic layers, the site presented levels from the Early and Middle Neolithic of the area (Bazzanella et al., 2000; 2001), and evidence of Copper Age and Bronze Age burials (Nicolis, 1996; 2001; 2004; Mottes and Nicolis 2019). The burial, henceforth abbreviated to MBN-1, consists of an individual lying supinely with lower limbs extended and the hands

placed in the pelvic area (Figure 2). More than 40 dolomitic stones of various sizes were
placed around and above the body, some of which presented traces of ochre (Dalmeri et al.,
2001, 2002). Several pieces of red ochre were found in the fill of the pit, especially in the
thoracic area; no other grave goods were directly associated with the burial. At the time of
excavation, the skeleton was fragmentary and extremely fragile, requiring extensive
consolidation *in situ*.

7

#### [Figures 1 and 2 about here]

8 The attribution of this burial to the Mesolithic was based on stratigraphic evidence (Dalmeri 9 et al., 2001, 2002), as well as on similarities in funerary treatment with the other Mesolithic burials in the area, such as Mondeval de Sora (Gerhardinger and Guerreschi, 1989; Fontana et 10 al., 2020) and especially Vatte di Zambana (Corrain et al., 1976). However, the precise 11 12 chrono-cultural context within the Mesolithic was not entirely certain. The pit was dug in layers attributed to the Early Mesolithic (Sauveterrian) (from the Early Holocene to the 13 beginning of the 7<sup>th</sup> millennium BCE). In contrast, three radiocarbon dates on human bone 14 placed the individual in the second half of the sixth millennium BCE, and therefore within the 15 late Castelnovian chrono-cultural phase, spanning from about 7000 BCE to the Neolithic 16 transition, which was established in the Adige Valley around the beginning of the fifth 17 18 millennium BCE (Mottes, 2021). Conversely, one date (ETH-15980) overlaps with the early 19 Neolithic of the region (Table 1). This variability cannot be attributed to contamination from substances that were used to consolidate the skeleton during excavation because sampling for 20 these dates was performed before consolidation (Dalmeri et al., 2001; see also Sedlmeier and 21 22 Kaufmann, 1996:145; Sparacello et al., 2019, 2020b, 2021). Outside the burial structure, to the East of the skull stratigraphic unit (SU) 151 contained selected faunal remains (part of an 23 24 antler and four mandibles of red deer, i.e. Cervus elaphus) with traces of reddish coloring, which may have been associated with the funerary behavior. The date of one of these 25 26 elements (MBN-186, 5515-5216 BCE) overlaps with the oldest date obtained on human bone (5474-5222 BCE; Table 1), but a stratigraphic relationship with the burial was absent. 27 28 Conversely, a *terminus post quem* was provided by another faunal element from the Sauveterrian layer (SU 148) into which the burial pit (6742-6481 BCE; Table 1) was made. 29 30 [Table 1 about here] 31 The discovery of Mezzocorona is particularly important because direct skeletal evidence of

32 the paleobiology and adaptations of Mesolithic humans from the northeastern Italian Alps is

1 rare, consisting of only two other burials. The assemblage consists of Vatte di Zambana, a

- 2 female attributed to the Sauveterrian, discovered less than 10 km south of Mezzocorona
- 3 (direct date KIA-12442, 7943±46 uncal BP, 7036-6690 BCE 95.4% probability; Corrain et

4 al., 1976; Dalmeri et al., 2002), and c. 80 km east, the burial of a male from Mondeval de

5 Sora (San Vito di Cadore, Belluno), attributed to the Castelnovian (direct date OxA-7468,

6 7425±55 uncal BP, 6429-6121 BCE; Gerhardinger and Guerreschi, 1989; Fontana, 2006;

7 Fontana et al., 2020). In the rest of northern Italy, only an infant from Arma Veirana (Liguria)

8 was recently published (Hodgkins et al., 2021), and coeval remains from the nearby Arma di

9 Nasino are under study (Sparacello et al, in progress). Conversely, several Mesolithic burials

10 have been found in southern Italy (Sicily; Sparacello et al., 2020a).

The purpose of this study is to provide a biological profile of the MBN-1 burial, focusing especially on the pathological changes, which can help in reconstructing the history of trauma in this individual, and by extension, can shed light on the lifestyle and social interactions of these Alpine Mesolithic communities (cf. Milner, 1995; Walker, 2001; Roksandic, 2004; Armit et al., 2007; Knüsel and Smith, 2014a). In order to clarify the chronological context of this fundamental burial, a new AMS radiocarbon date was performed.

17

## 2. Materials and Methods

The remains of Mezzocorona-Borgonuovo 1 are curated at storage facilities of the
Superintendency for Cultural Heritage of the Autonomous Province of Trento, Italy. Although
fragmentary, all regions of the skeleton are preserved (Figure 2; Table 2). The basicranium
and facial skeleton have been reduced to minute fragments and parts of them did not survive.
This includes the maxilla, although several maxillary teeth were retrieved, while the mandible
is virtually complete. Various vertebral bodies, ribs, metacarpals, metatarsals and phalanges
are either missing or fragmentary.

25

# [Table 2 about here]

The traumatological assessment of the injuries found in MBN-1 was based on macroscopic and radiographic analysis. Perimortem lesions were distinguished from taphonomic breakage based on the appearance of the surface, margins, and outline of the fracture (Ubelaker and Adams, 1995; Knüsel, 2005; Cattaneo and Cappella, 2017). Descriptions were based on the protocols developed by Roberts (1991) and Grauer and Roberts (1996) for trauma analysis in paleopathology, and interpretation of the mechanism of injury was based on the forensic, medical, and paleopathology literature (e.g. Lovell, 1997; Galloway, 1999; Ambade and 1 Godbole, 2006; Kimmerle and Baraybar, 2008; Court-Brown et al., 2015; Buckely et al.,

- 2 2017; Hahn and Chong, 2017). The left forearm and the left fibula were X-rayed at the
- 3 Radiology Unit of the Policlinico GB Rossi in Verona (Italy). All skeletal elements were
- 4 photographed, and surface 3D models of the main skeletal elements were created using a
- 5 structured-light scanner (DAVID ® SLS-3, DAVID Group 2007-2015). The 3D models were
- 6 uploaded to MorphoSource, a freely accessible online repository for 3D data provided by
- 7 Duke University, USA (https://www.morphosource.org/projects/000477119?locale=en).
- 8 Methods used for the assessment of biological sex were drawn from Buikstra and Ubelaker
- 9 (1994) for cranial and pelvic morphology, and Bruzek (2002) for the pelvic morphology.
- 10 Mandibular ramus flexure was also used, following Loth and Henneberg (1996).
- 11 Age was estimated using cross-referencing data from suture closure (Meindl and Lovejoy,
- 12 1985), changes in the auricular surface of the ilium (Buckberry and Chamberlain, 2002),

13 dental development (AlQahtani, 2010), dental wear compared to other hunter-gatherers

14 (Lovejoy, 1985), and fusion of epiphyseal growth plates (methods compiled in Schaefer et al.,

- 15 2009; see also Belcastro et al., 2008; Lottering et al., 2017; Bartolini et al., 2018).
- 16 The tooth partially damaged for AMS dating and molecular analyses (in progress) was the
- 17 maxillary right second molar. In order to preserve the morphology of the specimen, before
- 18 transverse sectioning below the cemento-enamel junction (CEJ), all sides of the tooth were
- 19 photographed at high resolution, a cast of the crown was taken using a silicone mold for
- 20 dentistry, and a  $\mu$ CT of the whole tooth was carried out at the 3D Imaging Lab of the
- 21 Senckenberg Centre for Human Evolution and Palaeoenvironment (SHEP), Eberhard Karls
- 22 University at Tübingen.

Radiocarbon dating was performed at the Curt-Engelhorn-Center Archaeometry gGmbH in
Mannheim, Germany, using a MICADAS-type AMS system. Collagen content and quality
were checked according to international standards (C:N ratios between 2.9 to 3.6, DeNiro,
1985; %C>40%; collagen % >1%).

## 27 **3. Results**

# 28 **3.1 MBN-1 biological profile and radiocarbon date**

Despite the partial preservation of cranial remains, and the severely crushed pelvis, an
attribution of the skeleton to that of a female appears reasonable. Following the standards
compiled by Buikstra and Ubelaker (1994), cranial features were scored as "2" (superior

nuchal line robusticity, supraorbital margin, glabella) or "3" (mastoid process). Mandibular
 features were scored as "1" (mental eminence and gonial angle appearance). The gonial angle
 is greater than 90 degrees, and mandibular ramus flexure is absent bilaterally.

Only one pelvic feature could be scored following Buikstra and Ubelaker (1994), which 4 5 supports a female assessment: the greater sciatic notch was scored as 2 on the right side, while the scoring of the left side is uncertain (but below 3) due to damage in the preauricular area. 6 The same damage prevented the scoring of the preauricular sulcus, which is partially visible 7 on the right side. Following Bruzek (2002), the greater sciatic notch could be evaluated on the 8 9 right side and corresponds to the typical female form (f-f-f). The presence of a typically female composite arc formed by the sciatic notch and the auricular surface can be assessed 10 bilaterally (Supplementary Information Figure S1 and model in MorphoSource). 11

Age-at-death could be estimated to be adult based on the development of the third molar (root 12 apex closed, age >22.5 years; AlQahtani et al., 2010). Cranial sutures were beginning to fuse 13 in the anterior sagittal (score 2), bregma (score 1), and pterion regions (score 2), while they 14 were open (score 0) at midlambdoid, lambda, obelion, and inferior sphenotemporal. Damage 15 prevented the observation of the midcoronal, sphenofrontal, and superior sphenotemporal 16 sutures. The composite score for the vault ranges between 5-14, with an interdecile age 17 18 estimate range of 23-65 years. The auricular surface of the right ilium was scored as Stage IV (composite score 12), following Buckberry and Chamberlain (2002), giving an age estimate 19 range of 29-81 years. Of the epiphyses that fuse in early adulthood, only the iliac crest could 20 be examined, although the region shows abundant taphonomic damage. The posterior part of 21 the epiphysis appears incompletely fused in the left os coxae, with an epiphyseal line 22 discernible on the medio-ventral aspect, and the epiphyseal surface visible in the posterior 23 region close to the superior posterior iliac spine (Supplementary Information Figure S2). This 24 would correspond to a stage V in Lottering et al (2017; see also Bartolini et al., 2018), 25 suggesting an age below 25 years. Another partially unfused region preserved in MBN-1 26 occurs between the first and second sacral bodies, but it has been demonstrated that this kind 27 of appearance can be retained in adulthood ("a" pattern in Belcastro et al., 2007; 28 Supplementary Information Figure S3). 29

30 Dental wear could be examined in the posterior maxillary dentition and in the anterior

31 mandibular dentition. On the contrary, the maxillary teeth from the first premolar to the first

32 incisor are absent bilaterally, together with the corresponding maxillary alveolar bone.

33 Conversely, mandibular teeth from the second premolar to the third molar were lost

antemortem bilaterally (Table 2). The anterior dentition was scored as "D-E" following 1 Lovejoy (1985), which would correspond to an age between 20 and 30 years, although the 2 canines show more wear than incisors. The posterior maxillary dentition shows only polishing 3 on the third molar, and very little dentine exposure in the first and second molars, 4 corresponding to a score of "D-E" and an age between 20-30 years, following Lovejoy (1985) 5 or 17-25 years, following Brothwell (1981). Surviving premolars show more advanced wear, 6 7 and were scored as "H" (40-50 years). However, wear is influenced by antemortem tooth loss, and the loss of the mandibular molars may have slowed down the rate of wear in maxillary 8 9 molars while increasing the rate in premolars. If this is the case, a younger age estimate based 10 on the posterior dentition (especially the unworn third molar) probably correlates more with 11 the age at which MBN-1 lost the posterior mandibular dentition, rather than with age-at-death.

12 The new radiocarbon date, 6538±29 BP (MAMS-56784), respects the standards for the

13 quality of the collagen (C:N = 3.24; %C = 43.1; collagen % = 4.9). Calibrated with OxCal

14 4.4.4 using the IntCal20 calibration curve (Bronk Ramsey, 2023; Reimer et al., 2020), the

15 95.4% confidence interval for the date is 5612-5409 BCE (i.e. ~7500 years before present).

#### 16 **3.2 Description and possible mechanism for the skeletal lesions**

17 *3.2.1 The cranium* 

As mentioned above, the cranium of MBN-1 is incomplete and fragmentary, presenting
several "dry bone" breakages, most likely caused by the pressure of the stones placed to cover
the burial (see below). However, at least three depressions appear to have been caused by
another mechanism.

22 In the right portion of the frontal bone, it is possible to identify a perforating defect consisting 23 of a well-defined "D-shaped" fracture of the cranial vault, with traces of scalloping along the anterior ectocranial edge, and extensive internal beveling of the endocranial margin (Figure 24 3). Lack of bone reaction indicates a perimortem lesion. Radiating fractures follow lines of 25 least resistance often observed for trauma at this position: two extend towards the spheno-26 27 frontal suture, one towards the coronal suture, and opposite to these, two others radiate into 28 the frontal bone (e.g. cf. Orschiedt et al., 2003; Roksandic et al., 2006; Kroman et al., 2011; Cybulski, 2014:425; Fibiger, 2014:137; Ríos et al., 2014:632; Smith, 2014:116; Chenal et al., 29 2015; Janković et al., 2017). The presence of what appears to be a chop-mark crossing the 30 defect (Kimmerle and Baraybar, 2008:291) is in fact due to an uncommonly large non-metric 31

trait (frontal grooves and foramina; Mann et al., 2016:16; Figure 3), and is not related to the

injury. The perimortem lesion observed in MBN-1 likely resulted from a blunt force, or 1 possibly from a sharp-blunt force injury (see experimental work in Moreno-Ibáñez et al., 2 2023). Given the position of the defect in the cranium above the "hat brim line", the semi-3 ovoid shape (Kremer et al., 2008; Kremer and Sauvageau, 2009; Guyomarc'h et al., 2010; 4 Kranioti, 2015), and the absence of other postcranial perimortem fractures usually associated 5 with a fall from height (McRae and Esser, 2008; Court-Brown et al., 2015; Buckley et al., 6 7 2017), the lesion was most likely acquired in the context of interpersonal violence, and accomplished using a blunt object (e.g. Dyer and Fibiger, 2017; cf. the traces of scalloping in 8 9 Figure 3 and Supplementary Information Figure S4 with Figure 4.17 in Kimmerle and 10 Baraybar, 2008:162), or a sharp-blunt object such as an adze (see experimental work in 11 Moreno-Ibáñez et al., 2023). Although it is impossible to determine the possible cooccurrence of other soft-tissue injuries in vital organs, the severe trauma to the brain was 12 13 probably also the cause of death (see Knüsel and Smith, 2014a:10; Saukko and Knight, 2016).

14

## [Figure 3 about here]

In addition to the perimortem injury, MBN-1 also displays healed antemortem trauma. Two 15 depressed cranial fractures with smooth margins can be observed, in the right and left parietal 16 bones, both near the sagittal suture (A and B in Figure 4; the smaller depression B is best 17 18 observed in the surface 3D model of the cranium due to the dark color of the bone). In the right parietal, the defect A has an oblong-spatulate shape (c. 36 mm long), composed of a 19 circular depression with a diameter of c. 14 mm and a maximum depth of c. 2 mm, which 20 extends anteriorly into a shallower funnel-like depression c. 8 mm wide. The bottom of the 21 depression has a clearly linear appearance (Figure 4). No signs of radiating fractures are 22 present. Defect B in the left parietal is semi-circular, with a diameter of c. 11 mm, and a depth 23 24 of c. 1.5 mm. No evident alteration of the endocranial surface is present which corresponds with these two defects. 25

26

## [Figure 4 about here]

- 27 Similar lesions are commonly interpreted as healed blunt force trauma (e.g. Walker, 1989;
- 28 Cohen et al., 2012; Schulting, 2012:229; Smits, 2012:196; Fibiger et al., 2013; Glencross and
- Boz, 2014; Walshe et al., 2016), although certain circular depressions have been attributed to
- 30 completely healed trepanations (Alt et al., 1997; Lillie, 1998; Crubézy et al., 2001).
- 31 Congenital and developmental defects can also produce unifocal or multifocal vault thinning
- 32 (Kaufman et al., 1997: Barnes, 2012:11; Partiot et al., 2017). The defects observed in MBN-1

are most likely due to the relatively low-velocity impact of a blunt object, leading to 1 2 incomplete depressed non-penetrating fractures (e.g. Dyer and Fibiger, 2017). Similar to the previously described perimortem lesion, the shape and the position of the defects in the 3 cranium are more suggestive of a blow, rather than a fall (Kremer et al., 2008; Guyomarc'h et 4 al., 2010; but see Henriques et al., 2023). The absence of perforation, or displacement of the 5 6 bone plugs, facilitated the complete healing (e.g. Ortner, 2003:135; Barbian and Sledzik, 7 2008; Kimmerle and Baraybar, 2008:160). Based on the advanced stage of healing, and the 8 smooth appearance of the defects, the lesions were in the remodeling stage, and likely 9 occurred years before death of MBN-1 (Lovell, 1997). Given the similarity in position and 10 degree of remodeling of these lesions, a parsimonious, yet untestable, interpretation would be 11 that the two healed cranial defects originated from the same violent encounter, and are therefore part of a patterned complex of lesions, possibly including also the forearm fractures 12 13 (see below; Cybulski, 2014). Interestingly, the articular facets of the cervical vertebrae of MBN-1 are quite asymmetric (when both sides can be observed; Supplementary Information 14 15 Figure S5), and display a "flattened pancake shape" degeneration on the left side (Van Vlasselaer et al., 2017), which also could be related to previous cranio-cervical trauma 16 (Uhrenholt et al., 2008; Kulvatunyou et al., 2012). 17

#### 18 *3.2.2* The upper limb

The left radius and ulna of MBN-1 display abnormal medially-oriented curvature with onset 19 around the midshaft (Figure 5). The deformity is not present on the right side, and no bowing 20 is observable in weight-bearing elements, making the differential diagnosis of rickets unlikely 21 (Brickley and Ives, 2008). This points towards a traumatic origin, either a plastic bowing 22 deformity or the result of healed fractures (Stuart-Macadam et al., 1998). The latter seems 23 24 more likely, also considering a discontinuity in the cortical bone of the ulna that is observable radiographically (arrow in Figure 6). Therefore, the ulnar curvature may have resulted from a 25 26 healed transverse fracture, while the degree of flattening and deformation of the radius (best observable in the 3D model) suggests a healed oblique or spiral fracture (Lovell, 1997; 27 28 Kellam, 2017; Figure 5). Overall, it appears that MBN-1 had sustained ante-mortem diaphyseal fractures, most likely resulting from the same traumatic event, based on the similar 29 30 level of the lesions when the elements are articulated (i.e. slightly proximal of the diaphyseal 31 midshaft; Figure 5). Contemporaneity of the fractures is also suggested by both defects being at a similarly advanced stage of healing and remodeling at the time of death (Lovell, 1997; 32 Gueorguiev-Rüegg and Stoddart, 2017), and coherent dysplasia of the fractured elements. The 33

degree of shortening in length cannot be determined due to epiphyseal damage in both bones, 1 2 although radiographic investigation suggests that apposition was almost complete (Figure 6). Both bones fused with a slight medial and posterior angulation (ca. 5°), while rotation cannot 3 be appreciated due to damaged epiphyses (the 3D surface models of the articulated forearms 4 of MBN-1 can be visualized and downloaded from MorphoSource). The mineralized callus 5 had been resorbed and is no longer visible; bone remodeling was under way at the time of 6 7 death, with extensive bone apposition along the diaphysis (Figure 6). This suggests that the 8 trauma occurred from a few to several years prior to the death of MBN-1 (Lovell, 1997).

9

## [Figures 5 and 6 about here]

The position and the transverse nature of the ulnar fracture suggest a blunt force that impacted 10 the ulna posteriorly, and perpendicularly to the long axis of the bone. This mechanism of 11 12 injury is common when the forearm is in pronation, and held up to shield from a blow directed at the head (i.e. a "parry fracture"; review in Judd, 2008; Kimmerle and Baraybar, 13 2008:173). The oblique appearance of the fracture in the radius, and its position roughly 14 between the insertions of two antagonistic muscles (M. supinator and M. pronator teres), 15 suggest that it originated from an indirect force, possibly the same that was directly applied to 16 the ulna. Involvement of the radius in parry fractures is rare, but has been observed, and 17 18 appears to depend on the force of the blow (Judd, 2008; Kimmerle and Baraybar, 2008:173). 19 Another mechanism generating a simultaneous fracturing of the ulna and radius would be a "paired rotational fracture", which results from a fall on the outstretched hand (Judd, 2008). 20 While this mechanism is possible in the case of MBN-1, especially considering the lower limb 21 22 trauma (see below), the indirect forces involved in this type of fracture would generate oblique or spiral fractures in the ipsilateral elements, and the breaks would be at different 23 24 levels, with the ulnar fracture significantly more distally positioned then the radial one, and gross rotational and angular deformity would be more apparent (Key and Conwell, 1942; 25 26 Judd, 2008).

#### 27 *3.2.3* The lower limb

The left fibula of MBN-1 displays a bony callus resulting from a simple diaphyseal compound suprasyndesmotic fracture (White and Bugler, 2015; Hahn and Chong, 2017: Figure 7), with signs of periostosis. The radiographs show that the bony callus was in the process of remodeling through the apposition of more compact lamellar bone, therefore the fracture was in the early phases of the remodeling stage. Healing time is variable and can be influenced by

numerous factors, but this stage usually ensues a few months after the injury (Lovell, 1997; 1 2 Shantz et al., 2015; Gueorguiev-Rüegg and Stoddart, 2017; Figure 8). This type of fracture occurs when a pronated foot sustains excessive rotation or abduction forces – typically during 3 a fall – and results in the rupture of the anterior inferior tibio-fibular ligament and of the 4 interosseous ligament/membrane up to the level of the fracture (Hahn and Chong, 2017:945). 5 6 Accordingly, entheseal ossification is apparent in the medial aspect of the fibula of MBN-1 7 (Figure 7). Malunion consists of a slight lateral displacement of the distal segment, while no 8 significant angulation or rotation is appreciable (Figures 7 and 8; see also the 3D surface 9 model in MorphoSource). Taphonomic damage of the distal tibia does not permit the 10 evaluation of a possible concomitant fracture of the medial malleolus and/or the posterolateral 11 tibial lip (Volkmann's triangle), which are possible co-occurrences in this kind of injury (Hahn and Chong, 2017). Possibly related to this injury is the fusion of the middle and distal 12 13 pedal phalanx in the fifth ray of the left foot, probably due to a healed fracture.

14

## [Figure 7 and 8 about here]

#### 15 3.2.4 Probable pseudo-trauma

16 In addition to several taphonomic dry-bone breakages throughout the skeleton, it is worth noting the presence of fractures which occurred when the bone was still rich in collagen, as 17 18 apparent from the curved and sometimes sharp margins, which do not show signs of healing 19 (Knüsel, 2005; Ubelaker and Montaperto, 2014; Cattaneo and Cappella, 2016). One of these fractures is present in the left ulna, and could be mistaken for another "parry fracture" (cf. 20 Knüsel, 2005; Passalacqua and Fenton, 2012:402), and another is observable in the proximal 21 left femur (Supplementary Information Figure S6). Subtrochanteric fractures are usually the 22 result of high-energy impact during car crashes and falls from great height (Sassoon et al., 23 24 2015) and are quite rare in the bioarchaeological record (Brinker et al., 2014). However, the partially stepped and jagged appearance of the fracture lines excludes the possibility of a 25 traumatic origin. Although partially obscured by weathering, the pattern of crushing 26 observable throughout the skeleton, with most fractures clearly resulting from dry-bone 27 28 breakage, and others showing some of the hallmarks of fresh-bone breakage (Sauer, 1998; 29 Knüsel, 2005; Ubelaker and Montaperto, 2014; Cattaneo and Cappella, 2016) is most compatible with taphonomic processes. During the earlier stages of decomposition of the 30 body, when empty space was created by the decomposition of the soft tissues (e.g. Duday, 31 2009), the compacting of the sediment and of the heavy boulders placed above MBN-1 32 generated bending forces on certain skeletal elements, leading to these fractures. 33

## 1 4. Discussion

The female Mesolithic individual from Mezzocorona-Borgonuovo had sustained multiple 2 cranial and infracranial fractures during her life, and constitutes an interesting case of injury 3 recidivism (Judd, 2012, 2017; see also Orschiedt et al., 2003). Based on the similar degree of 4 5 healing, two cranial depressed defects and the left forearm fractures occurred a few to several years prior to death, although it is not possible to establish the concomitance of the injuries. 6 The third, a penetrating perimortem cranial fracture, was most likely the cause of death. A 7 few months before, MBN-1 suffered a traumatic injury to the ankle, probably resulting from a 8 9 fall from height. Beyond providing further empirical evidence of the presence of lesions compatible with interpersonal violence in the Mesolithic, and insights into the mechanisms of 10 injury, the patterned lesions in the skeleton of MBN-1, and its wider archaeological context, 11 permit inferences about the possible circumstances of death (Roksandic, 2004; Armit et al., 12 13 2007; Schulting and Fibiger, 2012; Knüsel and Smith, 2014b).

We proposed in the previous section that, at least for the perimortem cranial defect, the most 14 likely mechanism or mode of injury (Rogers, 2004) was blunt-force, weapon-related trauma, 15 based on the appearance, the positioning above the "hat brim line", and the absence of 16 concomitant fractures compatible with a fall. Indeed, fall-related injuries rarely lie above the 17 18 hat brim line if the fall occurred from a standing position (Geserick et al., 2014), and would therefore require the individual to fall from height. The two healed cranial depressed fractures 19 reside above the hat brim line as well, and in fact are close to the cranial vertex, which would 20 require a fall from a great height (Fracasso, 2011). In this case, it is possible that one or both 21 depressed fractures originated from a fall if they occurred concomitantly with the left forearm 22 fracture. However, the forearm fracture appears more compatible with a "parry fracture" 23 24 rather than with a fall with an outstretched hand. Overall, although the interpretation of multiple accidents involving a fall from height is possible, we propose that these healed 25 26 fractures are more likely to result from one or more episodes of interpersonal violence (e.g. Kranioti, 2015). 27

28 Making inferences about intended lethality is often challenging, especially in a

29 bioarchaeological context. In the case of MBN-1, intent to kill can be hypothesized for the

30 perimortem lesion, which was caused by a blow violent enough to cause a perforating cranial

lesion, with probable massive brain trauma (Saukko and Knight, 2016). Regarding the earlier,

32 healed forearm and cranial lesions, it has been suggested that high levels of healed cranial

trauma could be related to ritual violence, i.e. controlled form of violent confrontation

(Thorpe, 2005:11; Schulting, 2006). Although the cranium and face are often the focus of 1 intentional injuries (Galloway, 1999; Knüsel, 2014), Ambade and Godbole (2006) argue that 2 blunt force trauma to the head is more often observed when killing is unintentional, while the 3 use of a sharp object and the targeting of the abdomen is more indicative of intentional killing. 4 However, stabbing injuries to the abdomen are under-represented in the bioarchaeological 5 record because they often do not impact the skeleton (Knüsel and Smith, 2014b). In the case 6 7 of MBN-1, intent to kill would be a likely interpretation if the healed lesions occurred concomitantly. In that situation, MBN-1 would have received at least two/three violent blows, 8 9 such as to cause the fracture of both bones in the forearm, raised to protect the face, and two depressed cranial fractures above the hat brim line. In this possible scenario, even if killing 10 11 was not the assailant's primary goal, it was probably not considered a major consequence to be prevented. 12

13 In order to gain insights into the motivation for these violent acts, it would be important to reconstruct the circumstances of violence, i.e. whether the attacks originated from outside the 14 group, or could be classified as within-group "domestic" violence (Schulting and Fibiger, 15 2012; Knüsel and Smith, 2014a,b). While violence can be attributed to external attacks in the 16 17 case of multiple contemporary burials resulting from massacres (e.g. Meyer, 2020; Meyer et al., 2015, 2018), the interpretation in the case of MBN-1 is more tentative. A reconstruction of 18 19 the type of community MBN-1 lived in may help with the interpretation of the origin of the lesions. Archaeological evidence suggests that Mesolithic people in the northeastern Alps 20 21 lived in small bands of nomadic hunter-gatherers with low population densities (Grimaldi, 22 2005). No large settlements or cemeteries have been discovered, and high-altitude sites consisted of temporary hunting camps, mainly tracking the seasonal movements of ungulates 23 24 (Fontana et al., 2009; Fontana and Visentin, 2016). Isotopic studies including that of MBN-1 confirm that the diet was mainly based on terrestrial ungulates, and secondarily on freshwater 25 26 resources (Oxilia et al. 2020; Gazzoni et al., 2021). Although ethnographic analogies should be used carefully, especially given the dearth of evidence, Mesolithic hunter-gatherers from 27 the northeastern Alps could be classified as "simple" foraging societies, as opposed to ranked 28 29 or "complex" hunter-gatherers (e.g. Schulting, 1996, 2003; although the "simple-complex" 30 dichotomy may be too simplistic, Cummings, 2013:65). Violence between and within groups is present in simple foraging societies, albeit its frequency and role are highly debated (e.g. 31 32 Fry and Södeberg, 2014, Fry, 2016). Types of within-group violence observed among foragers include domestic violence against women (reviews in Draper, 1992; Kelly, 1995; 33

Lomas, 2009). However, cross-culturally, within-group violence is usually condemned, while violence towards other groups can be tolerated or is even encouraged (Schmidt and Schröder, 2001; Stewart and Strathern, 2002). In addition, the availability of kin and the small size of the foraging groups tend to discourage violence within groups, and other forms of conflict resolution are often preferred, such as fission (Draper, 1992; Lomas, 2009). Overall, given the social context that could be reconstructed for MBN-1, we propose that it is more likely that violence originated from outside the group.

8 Furthermore, the pattern of trauma and healing in MBN-1 may provide insights into the care 9 that her group employed to treat her wounds. Direct evidence of fracture treatment in the 10 archaeological record is rare and much later than the time of MBN-1, the earliest splints made of bark having been identified in Egyptian mummies from the fifth dynasty (ca. 2500-2300 11 BCE; Elliot-Smith, 1908). However, various studies have considered the degree of deformity 12 13 in bones that are likely to be severely affected when fractured to make inferences on the 14 knowledge of medical treatment, such as reduction and the application of splints, in past 15 populations (Roberts, 1991; Grauer and Roberts, 1996; Lovell, 1997). Furthermore, ethnographic observations on traditional foraging societies report the use of fracture reduction 16 using weights and the application of splints (Harley, 1979:95; Oyebola, 1980; review in 17 Roberts and Manchester, 2010:315). Forearm fractures, especially when both the radius and 18 19 the ulna are involved, usually lead to dislocation, rotational deformity, displacement, and eventually to malunion if not properly surgically treated (Helber and Ulrich, 2000; Judd, 20 21 2008; Streubel and Pesántex, 2015; Capo, 2017). Today, non-operative treatment of forearm 22 fractures is essentially limited to stable distal ulnar fractures (Streubel and Pesántex, 2015). Among European Pleistocene foragers, minimal deformations and shortening can be observed 23 24 in the healed distal diaphyseal ulnar fracture of Oberkassel 1 (Trinkaus, 2015) and Dolní 25 Věstonice 15 (Trinkaus, 2005) and in the distal diaphyseal radial fracture of Caviglione 1 26 (Chevalier, 2019). In the case of MBN-1, the level of radius fracture, approximately between the insertion of the pronator teres and supinator muscles, is the one that generates the greatest 27 28 rotational deformities (Streubel and Pesántex, 2015). Although some malunion is present in 29 MBN-1, and rotational deformities cannot be precisely estimated due to taphonomic damage, 30 the relatively well-healed outcome suggests that the forearm fractures were anatomically 31 reduced and properly stabilized, most likely shortly after the injury occurred. Similarly, the indirect compound fracture of the fibular shaft occurs in a context of dislocation 32

of the talus, which needs to be properly anatomically reduced and stabilized, albeit surgery is

not always required (White and Bugler, 2015; Hahn and Chong, 2017). Archaeological 1 2 evidence of lower limb fractures among highly mobile prehistoric hunter-gatherers is rare (Trinkaus, 2011, 2012; Cowgill et al., 2012), the only healed injury that would have required 3 a period of immobility being Vado all'Arancio 1 from the Late Upper Paleolithic of Italy, 4 which shows a healed fracture of the talo-crural joint which affected the tibial and peroneal 5 malleoli, and the dorsal border of the distal tibial epiphysis (Holt et al., 2002). This individual 6 7 displays deformity of the distal epiphyses, significant new bone formation, and talar lateral 8 sub-luxation, which suggest a lack of complete functional recovery of the injured limb (Holt 9 et al., 2002). In the case of MBN-1, the fracture was healing without significant deformities 10 and with little bone formation, again suggesting a proper fracture treatment. It is difficult to 11 determine if the group was required to accommodate a long-term locomotory impairment (Estabrook, 2014; Tilley, 2015; Byrnes and Muller, 2017), but functional deficits in these 12 13 kinds of fractures are common long-term outcomes, and are certain in the short term. In addition, MBN-1 may have suffered long-term neurological and balance deficits following 14 15 traumatic brain injury, which may have led to impairment and may have contributed to subsequent trauma (e.g. Basford et al., 2003; Kaufman et al., 2006; Chandrasekhar, 2013). 16 Finally, MBN-1 was formally buried after the fatal attack that produced the perimortem 17 cranial fracture. Although it is not possible to directly assess the type of fracture treatment 18 that was employed by these Mesolithic foragers, indirect evidence of medical assistance, 19 possible accommodation of impairments, and proper funerary treatment suggest that the 20 physical assaults are more likely to have originated from outside the social group of MBN-1. 21 Beyond the inference that these injuries may have resulted from intergroup conflict, it is 22 difficult, based on one individual, to add to the debate on the scale and motivation for conflict 23 24 in the Mesolithic, or whether this period sees an increase in evidence of premeditated, organized violence, feuding, or even warfare (e.g. Vencl, 1999; Thorpe, 2000, 2003; 25 26 Estabrook, 2014; but see Roksandic, 2004, 2006). A simple answer is probably impossible, given that the European Mesolithic encompassed a variety of social and technological systems 27 28 (Estabrook, 2014), and that the degree of social complexity and stratification seems to 29 correlate with the scale and motivation for violent interactions (e.g. Fry, 2006; Cummings, 30 2013). While the bioarchaeological record may suggest that deadly violence increased in the Mesolithic as a whole (Estabrook, 2014), local conditions differ in the variegated European 31 32 landscape. In areas such as Brittany, southern Scandinavia, and the Danubian Iron Gates, permanent or semi-permanent settlements suggest limited mobility and high population 33

density, while large cemeteries and elaborated mortuary practices hint at increased social 1 2 complexity (e.g. Mithen, 1994; Schulting, 1996; Crombé and Robinson, 2009; Boulestin, 2016; Grünberg, 2017). In those places, several cases of healed and unhealed cranial trauma, 3 projectile injuries, and parry fractures have been observed (e.g. Bennike, 1985, 1997; Balakin 4 and Nuzhnyi, 1995; Walker, 2001; Roksandic, 2004; Orschiedt, 2005; Gummeson et al., 5 2018), fueling the debate over the scale and motivation of Mesolithic conflict. In other areas, 6 7 such as northern Italy, where subsistence and burial practices - and presumably social organization - seem to share more in common with the Upper Paleolithic (e.g. Tolan-Smith, 8 9 2008), lack of evidence leads to an assumption of lack of complexity (Cummings, 2013). It has been proposed that small groups of highly-mobile hunter-gatherers – such as the ones to 10 11 which MBN-1 belonged - would be organized in "simple" unsegmented societies (Hill et al., 2011), lacking the organizational features associated with planned conflict (Kelly, 2000). In 12 13 this context, conflict would be episodic, spontaneous, and over resources (Kelly, 2000:158). Accordingly, some Mesolithic evidence of violence has been associated with rapids and 14 15 mountain passes (Balakin and Nuzhnyi, 1995; Lillie, 2004), where hunting and foraging is favored by the presence of several ecological niches in a small area (Guilaine and Zammit, 16 17 2001). The finding of MBN-1 near the confluence of two rivers (the Adige and the Noce) may therefore indicate that the ecological richness of the area triggered conflict between groups of 18 hunter-gatherers. 19

Whether Mesolithic intergroup conflict could be defined as "war" essentially depends on the 20 21 definition provided by various authors, often based on scale, duration, and motivation of sustained aggression (e.g. Reyna 1994; Keeley, 1996; Kelly, 2000; Thorpe, 2003). However, a 22 definition proposed by Kelly (2000) seems particularly appropriate to pre-state societies and 23 24 is based on the principle of "social substitutability", i.e. "the principle that one group member is substitutable for another in these contexts underwrites the interrelated concepts of injury to 25 26 the group, group responsibility for the infliction of injury and group liability with respect to retribution" (Kelly, 2000:5). Injuries inflicted to non-warriors, including children, would 27 28 suggest that this principle was applied by the aggressors. In the case of MBN-1, we can hypothesize a non-warrior status, especially considering the probable physical limitations 29 30 dictated by previous injuries. The death of this individual would have therefore happened in a context of prehistoric warfare or feuding, according to Kelly's (2000) definition. 31 The age at which MBN-1 died may provide insights into the frequency of traumatic and 32

violent events among Mesolithic people in the northeastern Alps, and on the developmental

phase at which MBN-1 incurred trauma. Estimating age-at-death once skeletal development is 1 2 concluded is notoriously problematic, all methods presenting considerable limitations (review in Ubelaker and Khosrowshahi, 2019). While MBN-1 was certainly an adult at the time of 3 death – as indicated by skeletal and dental development, and by the commencement of cranial 4 vault sutural fusion – her apparently partially unfused posterior iliac crest suggests the 5 possibility of a young adult age (less than ca. 25 years). This would suggest that the earlier 6 7 trauma occurred when MBN-1 was a late adolescent. However, the iliac crest in MBN-1 is 8 heavily altered by taphonomic damage, perhaps mimicking an open epiphysis. The other 9 methods employed to estimate age-at-death could not resolve the issue. Dental wear, which 10 could be compatible with a young adult estimate, is highly dependent on the diet, and methods 11 developed using different hunter-gatherer groups (Lovejoy, 1985) may provide an inaccurate estimate when applied to a single individual. Moreover, the lack of significant wear in the 12 13 maxillary posterior dentition is probably due to the early loss of mandibular molars, which probably occurred shortly after the eruption of the third molar. Overall, a conservative age 14 15 estimate for MBN-1 would be "adult", which does not permit more precise assessment of the timing of earlier trauma. 16

17 Given the chronology suggested by the radiocarbon dates, the possibility that MBN-1 may represent evidence of violent contact between local late Mesolithic and early Neolithic groups 18 should be discussed. Knüsel and Smith (2014b) note the overwhelming evidence of depressed 19 cranial injuries with the same ovoid shape and general position of MBN-1 in Neolithic Europe 20 21 (e.g. Schulting and Fibiger, 2012; Fibiger et al., 2013; Smith, 2014; Chenal et al., 2015; Meyer et al., 2018), and suggest that violent confrontations may have been included in the 22 "Neolithic package" to facilitate demic diffusion (see also Cahen, 1985; Keeley, 1996, 1997; 23 24 Christensen, 2004; Golitko and Keeley, 2006). Clear evidence of this "frontier conflict" has 25 not been directly confirmed by skeletal evidence (e.g. Roksandic, 2006; Roksandic at al., 26 2006; Smith, 2014). However, Neolithic individuals who may have succumbed to attacks by other local Mesolithic groups have been reported (Jeunesse et al., 2019; Alt et al., 2020). 27 28 Regarding Mezzocorona, at the current stage of research, there is no convincing 29 archaeological evidence supporting a similar scenario. The direct date obtained in this study 30 for MBN-1 (ca. 5600-5400 BCE) is compatible with the oldest date previously obtained on the skeleton, and supports the idea that the coeval red deer mandibles stained with ochre were 31 32 associated with the funerary treatment afforded MBN-1 (Dalmeri et al., 2001, 2002). This would place this individual within the Late Mesolithic (Castelnovian), while archaeological 33

evidence – such as the filling of the pit containing lithic industries typologically attributed to 1 2 the Sauveterrian – would be compatible with an even earlier chronology (Dalmeri et al., 2001, 2002). The Neolithization of the Adige valley is still little documented, but it has been 3 hypothesized that local Mesolithic groups may have gradually adopted a Neolithic lifestyle 4 (e.g. Bagolini 1980; Bazzanella et al., 2000; Mottes, 2013). According to various scholars, the 5 second half of the sixth millennium BCE would constitute an "availability phase" (Zvelebil 6 7 and Rowley-Conwy, 1984) for the Mesolithic groups of the Alpine region, during which some elements of the Neolithic economy were adopted within a substantially Mesolithic lifestyle 8 9 (Bazzanella et al., 2000; Mottes, 2021). However, the earliest Neolithic sites in the Adige 10 Valley appear only at the beginning of the fifth millennium BCE (Mottes, 2021), at least half 11 a millennium after the burial of MBN-1. Although Neolithic settlements were established from the second half of the sixth millennium BCE in the Po Plain (Pearce, 2013; Starnini et 12 13 al., 2018), the earliest evidence of possible contact between late Mesolithic and Neolithic colonizers comes from the site of Ala Le Corone (ca. 60 km south of Mezzocorona), where 14 15 domestic cereal kernels have been found in late Castelnovian layers dated to the last quarter of the sixth millennium BCE (Mottes, 2021). At the same site, no such evidence has been found 16 in layers coeval to the date of MBN-1 presented here (Nicolis et al., 2007; Mottes, 2021). The 17 findings from the site of Romagnano (Loc III, ca. 20 km south of Mezzocorona), where a 18 layer dated to ca. 5530-5330 BCE included Castelnovian Mesolithic lithic tools and Neolithic 19 tools and pottery (Broglio, Kozlowski, 1984; Bazzanella et al., 2000; Fontana et al., 2016) 20 should be disregarded, as it has been demonstrated that the presence of pottery resulted from 21 22 an admixture with later stratigraphic layers (Pearce, 2013; Bazzanella et al., 2000; review in 23 Mottes, 2021).

Still, further studies on the chronology and archaeological context of MBN-1 are necessary.
As mentioned above, the various dates obtained for this individual show a wide range of
variability, suggesting caution in making inferences based on the one obtained in this study.
Future methodological improvements, for example compound-specific radiocarbon dating of
collagen amino acid (hydroxyproline), may clarify this intriguing issue (Gazzoni et al., 2021).
Regardless of the origin of the attack, it could be argued that evidence collected from the

remains of MBN-1 – who, according to our interpretation, experienced at least two instances

of weapon-related violent attack during her lifetime – would suggest that intergroup violence

32 was more frequent than an occasional for these small and highly-mobile Mesolithic

communities (Orschiedt et al, 2003; Schulting, 2013; Knüsel and Smith, 2014b; Kissel and

Kim, 2018). Moreover, another burial dated to the Sauveterrian in the area, Vatte di Zambana, 1 has been included in reviews of Mesolithic evidence of trauma possibly related to violence, 2 based on radio-ulnar trauma reported in previous catalogues (Estabrook, 2014, citing Newell 3 et al., 1979). However, the direct examination of that skeleton suggests a more complex 4 scenario of possible multiple traumatic events and pathological deformities, possibly related 5 to a congenital and/or degenerative condition that requires further investigation (Corrain et al., 6 7 1976; Sparacello et al., 2018a). Interestingly, the third Mesolithic burial in the area, Mondeval 8 de Sora, displays pathological changes throughout the skeleton that have been attributed to a 9 systemic pagetoid condition (Alciati et al., 1994, 1997). It cannot be excluded that, rather than 10 being representative of the normal life experiences of Mesolithic people in northeastern Italy, 11 these individuals may have been buried by virtue of their exceptional nature, in continuity with funerary practices that have been proposed for the earlier Upper Paleolithic. In several 12 13 studies, many Gravettian and Epigravettian burials (Middle and Late Upper Paleolithic) are interpreted as the expression of ritual behaviors aiming at ritually containing or sanctioning 14 15 "exceptional people and exceptional events", based on pathological afflictions, trauma, and violent events (Formicola, 2007; Pettitt, 2013; Sparacello et al., 2018b, 2021; Trinkaus, 2018; 16 17 Trinkaus and Buzhilova, 2018; Jeunesse 2021:320; Knüsel et al. 2023). In this light, MBN-1 would therefore provide an indication of the social importance of repeated trauma and violent 18 interactions for these small bands of hunter-gatherers, rather than informing on the frequency 19 of violence. The finding of further evidence is necessary to estimate the prevalence of conflict 20 in the Mesolithic of the northeastern Alps. 21

#### 22 **5.** Conclusions.

Although definitive inferences should not be drawn from a single individual, especially in 23 24 bioarchaeological studies, the traumatic history of the female from Mezzocorona is compatible with a scenario of multiple violent interactions experienced by a Mesolithic 25 26 forager in the Adige valley. Although other interpretations of the pattern of trauma are possible, including multiple accidents, we propose that, over several years, she was attacked 27 28 repeatedly, and eventually fatally, by individuals presumably coming from within or outside her group. Conversely, her group most likely cared for her through medical and ritual 29 30 treatment. The proximate and ultimate reasons for these episodes of violence remain 31 unknown, but this rare case of traumatic recidivism, provided that the life experience of 32 MBN-1 was representative of her group, contributes to the debate regarding the frequency of conflict among Mesolithic foragers. 33

1

#### 2 Acknowledgements

- 3 Thanks to the Department of Diagnostics and Public Health, Policlinico GB Rossi, University
- 4 of Verona, and in particular to Maria Cristina Ambrosetti, Institute of Radiology. We thank
- 5 Sireen El Zaatari, Agnes Fatz, Gabriel Ferreira and Christina Kyriakouli at the Institute for
- 6 Archeological Sciences and Senckenberg Centre for Human Evolution and
- 7 Palaeoenvironment at the University of Tübingen for the documentation of the newly
- 8 radiocarbon-dated human tooth before sampling. Thanks to the MorphoSource team of Duke
- 9 University, in particular to Mackenzie A. Shepard and Doug Boyer. VSS thanks osteologist
- 10 Jess "Bop" Perkins, archeologist Dave Warneke, and primatologist Matt Stewart for the
- 11 continuous support. Thanks to Marco Desirello, MD Orthopaedic Surgeon at the Galliera
- 12 Hospital in Genova, Italy, for providing suggestions on MBN-1 trauma.
- 13 VSS has received financial support from the French State in the framework of the
- 14 "Investments for the future" Program, IdEx Bordeaux, Project BUR.P.P.H., reference ANR-
- 15 10-IDEX-03-02. ID is funded by DM247 2022 MUR Italy Investment 1.2 "Funding projects
- 16 presented by young researchers", grant number MSCA\_0000035, project "IEPDA".
- 17

#### 18 Literature

- 19 Alciati, G., Cattani, L., Fontana, F., Gerhardinger, E., Guerreschi, A., Milliken, S., Mozzi, P.,
- 20 Rowley-Conwy, P., 1994. Mondeval de Sora: a high altitude Mesolithic campsite in the
- 21 Italian Dolomites. Preist. Alp. 28, 351–366.
- Alciati, G., Pesce Delfino, V., Vacca, E., 1997. Evidenze patologiche rilevate sullo scheletro
- di Mondeval de Sora. Atti XII Congresso Ass. Antropol. Ital., Palermo-Alia, 16-20 sett. 1997.
- Antropol. Contemp. 20, 1–3.
- 25 AlQahtani, S.J., Hector, M.P., Liversidge, H.M., 2010. Brief communication: The London
- atlas of human tooth development and eruption. Am. J. Phys. Anthropol. 142, 481-
- 27 490. <u>https://doi.org/10.1002/ajpa.21258</u>
- Alt, K.W., Jeunesse, C., Buitrago-Téllez, C.H., Wächter, R., Boës, E., Pichler, S.R., 1997.
- 29 Evidence for stone age cranial surgery. Nature 387, 360. <u>https://doi.org/10.1038/387360a0</u>

- 1 Alt, K.W., Tejedor Rodríguez, C., Nicklisch, N., Roth, D., Szécsényi Nagy, A., Knipper,
- 2 C., Lindauer, S., Held, P., García Martínez de Lagrán, Í., Schulz, G., Schuerch,
- 3 T., Thieringer, F., Brantner, P., Brandt, G., Israel, N., Arcusa Magallón, H., Meyer,
- 4 C., Mende, B.G., Enzmann, F., Dresely, V., Ramsthaler, F., Royo Guillén, J.I., Scheurer, E.,
- 5 López Montalvo, E., Garrido Pena, R., Pichler, S.L., Rojo Guerra, M.A., 2020. A massacre of
- 6 early Neolithic farmers in the high Pyrenees at Els Trocs, Spain. Sci. Rep. 10, 2131.
- 7 https://doi.org/10.1038/s41598-020-58483-9
- 8 Ambade, V.N., Godbole, H.V., 2006. Comparison of wound patterns in homicide by sharp
- 9 and blunt force. Forensic Sci. Int. 156, 166–70. <u>https://doi.org/10.1016/j.forsciint.2004.12.027</u>
- 10 Armit, I., Knüsel, C.J, Robb, J., Schulting, R., 2007. Warfare and violence in prehistoric
- 11 Europe: an introduction, in: Pollard, T., Banks, I. (Eds.), War and Sacrifice Studies in the
- 12 Archaeology of Conflict. Brill, Leiden, pp. 1–10.
- 13 <u>https://doi.org/10.1163/157407706778942349</u>
- 14 Bagolini, B., 1980. Introduzione al Neolitico dell'Italia Settentrionale nel quadro
- 15 dell'evoluzione delle prime culture agricole europee. Introduzione alla ricerca preistorica,
- 16 Volume 3. Supplemento Bollettino Società Naturalisti "Silvia Zenari" 9, Grafiche Editoriali
- 17 Artistiche Pordenonesi, Pordenone.
- 18 Balakin, S., Nuzhnyi, D., 1995. The origin of graveyards: the influence of landscape elements
- 19 on social and ideological changes in prehistoric communities. Prèhist. Europ., 7, 191–202.
- 20 Barbian, L.T., Sledzik P.S., 2008. Healing following cranial trauma. J. Forensic Sci. 53, 263–
- 21 268. https://doi.org/10.1111/j.1556-4029.2007.00651.x
- 22 Barnes, E., 2012. Atlas of Developmental Field Anomalies of the Human Skeleton. A
- 23 Paleopathological Perspective, John Wiley & Sons, Hoboken, New York.
- 24 https://doi.org/10.1002/9781118430699
- 25 Bartolini, V., Pinchi, V., Gualco, B., Vanin, S., Chiaracane, G., D'Elia, G., Norelli, G-A.,
- 26 Focardi, M., 2018. The iliac crest in forensic age estimation: evaluation of three methods in
- 27 pelvis X-rays. Int. J. Legal. Med. 132, 279–288. <u>https://doi.org/10.1007/s00414-017-1629-z</u>
- 28 Basford, J.R., Chou, L-S., Kaufman, K.R., Brey, R.H., Walker, A., Malec, J.F., Moessner,
- A.M., Brown, A.W., 2003. An assessment of gait and balance deficits after traumatic brain
- 30 injury. Arch. Phys. Med. Rehabil. 84 (3): 343-349. https://doi.org/10.1053/apmr.2003.50034

- 1 Bazzanella, M., Moser, L., Mottes, E., Nicolis, F., 2000. Il Neolitico antico di Mezzocorona-
- 2 Borgonuovo (Trento), in: Pessina A., Muscio, G. (Eds.), La Neolitizzazione tra Oriente e
- 3 Occidente. Convegno di Studi, Udine, Aprile 1999, pp. 151–171.
- 4 Bazzanella, M., Moser, L., Mottes, E., Nicolis, F., 2001. The Neolithic levels of the
- 5 Mezzocorona-Borgonuovo site (Trento): preliminary data. Preist. Alp. 34 (1998), 213–226.
- 6 Beier, J., Anthes, N., Wahl, J., Harvati, K., 2021. Prevalence of cranial trauma in Eurasian
- 7 Upper Paleolithic humans. Am. J. Phys. Anthropol. 174, 268–284.
- 8 <u>https://doi.org/10.1002/ajpa.24163</u>
- 9 Belcastro, M.G., Rastelli, E., Mariotti, V., 2008. Variation of the degree of sacral vertebral
- 10 body fusion in adulthood in two European modern skeletal collections. Am. J. Phys.
- 11 Anthropol. 135, 149-160. <u>https://doi.org/10.1002/ajpa.20716</u>
- 12 Bennike, P. 1985. Palaeopathology of Danish Skeletons, Akademisk Forlag, Copenhagen.
- 13 Bennike, P. 1997. Death in the Mesolithic. Two old men from Korsør Nor, in: Pedersen, L.,
- 14 Fischer, A., Aaby, B. (Eds.), The Danish Storebælt Since the Ice Age, A/S Storebælt Fixed
- Link, Copenhagen, pp. 99-105.
- 16 Boulestin, B., 2016. Les Sépultures Mésolithiques de Téviec et Hoedic: Revisions
- 17 Bioarchéologiques. Archaeopress Publishing, Oxford.
- Brickley, M., Ives, R., 2008. The bioarchaeology of metabolic bone disease, Academic Press,New York.
- 20 Brinker, U., Flohr, S., Piek, J., Orschiedt, J., 2014. Human remains from a Bronze Age site in
- 21 the Tollense Valley, in: Knüsel, C.J, Smith, M.J. (Eds.), The Routledge Handbook of the
- 22 Bioarchaeology of Human Conflict. Routledge, New York, pp. 146–160.
- 23 Broglio, A., Kozlowski, S.K., 1984. Tipologia ed evoluzione delle industrie mesolitiche di
- 24 Romagnano III. Preist. Alp. 19, 93–148.
- 25 Bronk Ramsey, C., 2023. OxCal Version 4.4.4. https://c14.arch.ox.ac.uk/oxcal/OxCal.html#
- 26 Brothwell, D.R., 1981. Digging up Bones: The Excavation, Treatment, and Study of Human
- 27 Skeletal Remains. 3<sup>rd</sup> ed. New York, Cornell University Press.
- 28 Bruzek, J., 2002. A method for visual determination of sex using the human hip bone. Am. J.
- 29 Phys. Anthropol. 117, 157–168. <u>https://doi.org/10.1002/ajpa.10012</u>

- 1 Buckberry, J. L., Chamberlain, A.T., 2002. Age estimation from the auricular surface of the
- 2 ilium: a revised method. Am. J. Phys. Anthropol. 119, 231-239.
- 3 <u>https://doi.org/10.1002/ajpa.10130</u>
- 4 Buckley, R.E., Moran, C.G., Apivatthakakul, T. (Eds.), 2017. AO Principles of Fracture
- 5 Management, third ed. Thieme Publishing Group, New York. <u>https://doi.org/10.1055/b-006-</u>
- 6 <u>149767</u>
- 7 Buikstra, J. E., Ubelaker, D., 1994. Standards for data collection from human skeletal
- 8 remains. Research series no. 44. Arkansas archeological survey research series, Fayetteville.
- 9 Byrnes, J.F., Muller, J.L., 2017. Mind the gap: bridging disability studies and bioarchaeology
- 10 an introduction, in: Byrnes, J.F., Muller, J.L. (Eds.), Bioarchaeology of Impairment and
- 11 Disability. Springer, New York, pp. 1–15. https://doi.org/<u>10.1007/978-3-319-56949-9\_1</u>
- 12 Cahen, D., 1985. Interprétations nouvelles du site de Darion. Bull. Soc. Roy. Belge Anthrop.
- 13 Préhist. 96, 75–86.
- 14 Calce, S.E., Rogers, T.L., 2007. Taphonomic changes to blunt force trauma: a preliminary
- 15 study. J. Forensic Sci. 52, 519–527. <u>https://doi.org/10.1111/j.1556-4029.2007.00405.x</u>
- 16 Capo, J.T., 2017. Forearm, shaft, in: Buckley, R.E., Moran, C.G., Apivatthakakul, T. (Eds.),
- 17 AO Principles of Fracture Management. Third ed. Thieme Publishing Group, New York, pp.
- 18 657–672. <u>https://doi.org/10.1055/b-0038-160850</u>
- 19 Cattaneo, C., Cappella, A., 2017. Distinguishing between peri- and post-mortem trauma on
- 20 bone, in: Schotsmans, E.M.J., Márquez-Grant, N., Forbes, S.I. (Eds.), Taphonomy of Human
- 21 Remains: Forensic Analysis of the Dead and the Depositional Environment. First ed. John
- 22 Wiley & Sons Ltd., New York, pp. 352–368. <u>https://doi.org/10.1002/9781118953358.ch23</u>
- 23 Chandrasekhar, S.S. 2013. The assessment of balance and dizziness in the TBI patient.
- 24 Neurorehabilit. 32 (3): 445-454. https://doi.org/<u>10.3233/NRE-130867</u>
- 25 Chenal, F., Perrin, B., Barrand-Emam, H., Boulestin, B., 2015. A farewell to arms: a deposit
- of human limbs and bodies at Bergheim, France, c. 4000 BC. Antiquity 89, 1313–1330.
- 27 <u>https://doi.org/10.15184/aqy.2015.180</u>
- 28 Chevalier, T., 2019. Trauma in the upper limb of an Upper Paleolithic female from
- 29 Caviglione cave (Liguria, Italy): etiology and after-effects in bone biomechanical properties.
- 30 Int. J. Paleopath. 24, 94-107. <u>https://doi.org/10.1016/j.ijpp.2018.10.001</u>

- 1 Christensen, J., 2004. Warfare in the European Neolithic. Acta Archaeol. 75, 129–156.
- 2 <u>https://doi.org/10.1111/j.0065-001X.2004.00014.x</u>
- 3 Cohen, H., Sarie, I., Medlej, B., Bocquetin, F., Toledano, T., Hershkovitz, I., Slon, V., 2012.
- 4 Trauma to the skull: a historical perspective from the Southern Levant (4300BCE–1917CE).
- 5 Int. J. Osteoarch. 24, 722–736. <u>https://doi.org/10.1002/oa.2258</u>
- 6 Corrain, C., Graziati, G., Leonardi, P. 1976. La sepoltura epipaleolitica nel riparo di Vatte di
- 7 Zambana (Trento). Preist. Alp. 12, 175–212.
- 8 Court-Brown, C.M., Heckman, J.D., McQueen, M.M., Ricci, W.M., Tornetta III, P., McKee,
- 9 M.D., 2015. Rockwood and Green's Fractures in Adults, eighth ed. Wolters Kluwer,
- 10 Philadelphia.
- 11 Cowgill, L.W., Mednikova, M.B., Buzhilova, A.P., Trinkaus, E., 2015. The Sunghir 3 Upper
- 12 Paleolithic Juvenile: Pathology versus Persistence in the Paleolithic. Int. J. Osteoarchaeol. 25,
- 13 176–187. <u>https://doi.org/10.1002/oa.2273</u>
- 14 Crombé, P., Robinson, E. 2019. European Mesolithic: geography and culture, in: Smith, C.
- 15 (Ed.), Encyclopedia of Global Archaeology. Springer, New York, pp. 2623-2645.
- 16 Crubézy, É., Bruzek, J., Guilaine, J., Cunha, E., Rougé, D., Jelinek, J., 2001. The antiquity of
- 17 cranial surgery in Europe and the Mediterranean basin. C. R. Acad. Sci. Paris, Sciences de la
- 18 Terre et des planètes 332, 417–423. <u>https://doi.org/10.1016/S1251-8050(01)01546-4</u>
- 19 Cummings, V., 2013. The anthropology of hunter-gatherers: key themes for archaeologists,
- 20 London, Bloomsbury. <u>https://doi.org/10.4324/9781003086833</u>
- 21 Cybulski, J.S., 2014. Conflict of the Northwest Coast, in: Knüsel, C.J, Smith, M.J. (Eds.), The
- Routledge Handbook of the Bioarchaeology of Human Conflict. Routledge, New York, pp.
  415–451.
- 24 Dalmeri, G., Mottes, E., Nicolis, F., 2001. The Mesolithic burial of Mezzocorona-
- 25 Borgonuovo (Trento) some preliminary comments. Preist. Alp. 34 (1998), 129–138.
- 26 Dalmeri, G., Mottes, E., Nicolis, F., 2002. La sepoltura mesolitica di Mezzocorona-
- 27 Borgonuovo (Trento). Prime considerazioni. Atti della XXXIII Riunione Scientifica
- dell'I.I.P.P. vol. 1, Istituto Italiano di Preistoria e Protostoria, Firenze, pp. 189–203.

- 1 DeNiro, M., 1985. Postmortem preservation and alteration of in vivo bone collagen isotope
- 2 ratios in relation to palaeodietary reconstruction. Nature 317, 806–809.
- 3 <u>https://doi.org/10.1038/317806a0</u>
- 4 Draper, P., 1992. Room to maneuver: !Kung women cope with men, in: Counts, D. A.,
- 5 Brown, J.K., Campbell, J.C. (Eds.), Sanctions and Sanctuary Cultural Perspectives on the
- 6 Beating of Wives. Westview Press, Boulder, pp. 43-61.
- 7 Duday, H., 2009. The Archaeology of the Dead. Lectures in Archaeothanatology (translated
- 8 by Cipriani, A.M., Pearce, J.), Oxbow Books, Oxford. <u>https://doi.org/10.2307/j.ctt1cd0pkv</u>
- 9 Dyer, M., Fibiger, L., 2017. Understanding blunt force trauma and violence in Neolithic
- 10 Europe: the first experiments using a skin-skull-brain model and the Thames Beater.
- 11 Antiquity 91(360), 1515–1528. <u>https://doi.org/10.15184/aqy.2017.189</u>
- 12 Elliot-Smith, G.E., 1908. The most ancient splints. Br. Med. J. 1(2465), 732-734.
- 13 Estabrook, V.H., 2014. Violence and warfare in the European Mesolithic and Paleolithic, in:
- 14 Allen, M.W., Jones, T.L. (Eds.), Violence and Warfare among Hunter-Gatherers. Left Coast
- 15 Press, California, pp. 49–69
- 16 Fagan, G.G., Fibiger, L., Hudson, M., Trundle M. (Eds.), 2020. The Cambridge World
- 17 History of Violence. Volume 1: The Prehistoric and Ancient Worlds, Cambridge University
- 18 Press, Cambridge. <u>https://doi.org/10.1017/9781316341247</u>
- 19 Ferguson, R.B., 1997. Violence and war in prehistory, in: Martin, D.L., Frayer, D.W. (Eds.),
- 20 Troubled Times. Gordon & Breach, New York, pp. 321–55.
- 21 Fibiger, L., 2014. Misplaced childhood? Interpersonal violence and children in Neolithic
- 22 Europe, in: Knüsel, C.J., Smith, M.J. (Eds.), The Routledge Handbook of the Bioarchaeology
- of Human Conflict. Routledge, New York, pp. 127–145.
- 24 Fibiger, L., Ahlström, T., Bennike, P., Schulting, R.J., 2013. Patterns of violence-related skull
- trauma in Neolithic southern Scandinavia. Am. J. Phys. Anthropol. 150, 190–202.
- 26 <u>https://doi.org/10.1002/ajpa.22192</u>
- 27 Fontana, F., 2006. La sepoltura di Mondeval de Sora (Belluno). Complessità sociale e
- 28 modalità insediative degli ultimi cacciatori-raccoglitori dell'Italia nord-orientale, in: Martini,
- 29 F. (Ed.), La Cultura del Morire nelle Società Preistoriche e Protostoriche Italiane. Studi

- 1 Interdisciplinari dei Dati e loro Trattamento Informatico. Dal Paleolitico all'Età del Rame,
- 2 Istituto Italiano di Preistoria e Protostoria. Origines 3, Firenze, pp. 269–292.
- 3 Fontana, F., Cristiani, E., Bertola, S., Briois, F., Guerreschi, A., Ziggiotti, S., 2020. A
- 4 snapshot of Late Mesolithic life through death: An appraisal of the lithic and osseous grave
- 5 goods from the Castelnovian burial of Mondeval de Sora (Dolomites, Italy). PloS One 15(8):
- 6 e0237573. <u>https://doi.org/10.1371/journal.pone.0237573</u>
- 7 Fontana, F., Flor, E., Duches, R., 2016. Technological continuity and discontinuity in the
- 8 Romagnano Loc III rock shelter (NE Italy) Mesolithic series. Quat. Int. 423, 252–265.
- 9 <u>https://doi.org/10.1016/j.quaint.2015.10.046</u>
- 10 Fontana, F., Govoni, L., Guerreschi, A., Padoanello, S., Siviero, A., Thun Hohenstein, U.,
- 11 Ziggiotti, S., 2009. L'occupazione sauveterriana di Mondeval de Sora 1, settore I (San Vito di
- 12 Cadore, Belluno) in bilico tra accampamento residenziale e campo da caccia. Preist. Alp. 44,
- 13 207–226.
- 14 Fontana, F., Visentin, D., 2016. Between the Venetian Alps and the Emilian Apennines
- 15 (Northern Italy): Highland vs. lowland occupation in the early Mesolithic. Quat. Int. 423,
- 16 266–278. <u>https://doi.org/10.1016/j.quaint.2015.12.014</u>
- 17 Formicola, V., 2007. From the Sunghir children to the Romito dwarf: aspects of the Upper
- 18 Paleolithic funerary landscape. Curr. Anthropol. 48, 446–453.
- 19 <u>https://doi.org/10.1086/517592</u>
- 20 Fracasso, T., Schmidt, S., Schmeling, A., 2011. Commentary on: Kremer C, Racette S,
- 21 Dionne CA, Sauvageau A. Discrimination of falls and blows in blunt head trauma: systematic
- study of the hat brim rule in relation to skull fractures. J. Forensic Sci. 56(6), 1662.
- 23 https://doi.org/10.1111/j.1556-4029.2011.01929.x
- 24 Frayer, D.W., 1997. Ofnet: Evidence for a Mesolithic Massacre, in: Martin, D.L., Frayer,
- 25 D.W. (Eds.), Troubled Times: Violence and Warfare in the Past. Gordon and Breach
- 26 Publishers, Amsterdam, pp. 181–216.
- 27 Fry, D.P., 2006. The Human Potential for Peace: An Anthropological Challenge to
- Assumptions about War and Violence, Oxford University Press, Oxford.

- 1 Fry, D.P., Södeberg, P., 2014. Myths about hunter-gatherers redux: nomadic forager war and
- 2 peace. J. Aggress. Confl. Peace Res. 6(4), 255-266. https://doi.org/<u>10.1108/JACPR-06-2014-</u>
- 3 <u>0127</u>
- 4 Galloway, A. 1999. Principles for interpretation of blunt force trauma, in: Galloway, A. (Ed.),
- 5 Broken Bones. Anthropological Analysis of Blunt Force Trauma. Charles C. Thomas,
- 6 Springfield, pp 35-112.
- 7 Gazzoni, V., Goude, G., Dalmeri, G., Guerreschi, A., Mottes, E., Nicolis, F., Antonioli, F.,
- 8 Fontana, F., 2021. Investigating the diet of Mesolithic groups in the Southern Alps: An
- 9 attempt using stable carbon and nitrogen isotope analyses. Bull. Mem. Soc. Anthropol. Paris
- 10 33. <u>https://doi.org/10.4000/bmsap.7518</u>
- 11 Gerhardinger, M.E., Guerreschi, A., 1989. La découverte d'une sèpulture mésolithique à
- 12 Mondeval de Sora (Belluno, Italie), in: Giacobini, G. (Ed.), Hominidae. Proceedings of the 2<sup>nd</sup>
- 13 International Congress of Human Paleontology. Jaca Book, Milano, pp. 511–513.
- 14 Geserick, G., Krocker, K., Wirth, I., 2014. Über die Walcher'sche Hutkrempenregel eine
- 15 Literaturstudie. Arch. Kriminol. 234, 73-90.
- 16 Glencross, B., Boz, B., 2014. Representing violence in Anatolia and the Near East during the
- 17 transition to agriculture: readings from contextualized human skeletal remains, in: Knüsel,
- 18 C.J., Smith, M.J. (Eds.), The Routledge Handbook of the Bioarchaeology of Human Conflict.
- 19 Routledge, New York, pp. 90–108.
- 20 Golitko, M., Keeley, L.H., 2006. Beating ploughshares back into swords: warfare in the
- 21 Linearbandkeramik. Antiquity 81, 332–342. <u>https://doi.org/10.1017/S0003598X00095211</u>
- 22 Grauer, A.L., Roberts, C.A., 1996. Paleoepidemiology, healing, and possible treatment of
- trauma in the Medieval cemetery population of St. Helen-on-the-Walls, York, England. Am.
- 24 J. Phys. Anthropol. 100, 531–544. https://doi.org/10.1002/(SICI)1096-
- 25 <u>8644(199608)100:4%3C531::AID-AJPA7%3E3.0.CO;2-T</u>
- 26 Grimaldi, S., 2005. Un tentativo di definire un modello di territorio e mobilità per i cacciatori
- 27 raccoglitori sauveterriani dell'Italia nord-orientale. Preist. Alp. 41, 73–88.
- 28 Grünberg, J.M., 2017. Women and men in Mesolithic burials: inequalities in early Postglacial
- 29 hunter-gatherer-fisher societies, in: Mărgărit, M., Boroneanț, A. (Eds.), From Hunter-

- 1 Gatherers to Farmers. Human Adaptations at the end of the Pleistocene and the First Part of
- 2 the Holocene. Editura Cetatea de Scaun, Targoviște, pp. 367-384.
- 3 Gueorguiev-Rüegg, B., Stoddart, M., 2017. Biology and biomechanics in bone healing, in:
- 4 Buckley, R.E., Moran, C.G., Apivatthakakul, T. (Eds.), AO Principles of Fracture
- 5 Management. Third ed. Thieme Publishing Group, New York, pp. 9–25.
- 6 <u>https://doi.org/10.1055/b-0038-160813</u>
- 7 Guilaine, J., Zammit, J., 2001. Le Sentier de la Guerre. Visages de la Violence Préhistorique,
- 8 Édition du Seuil, Paris.
- 9 Gummesson, S., Hallgren, F., Kjellström, A., 2018. Keep your head high: skulls on stakes and
- 10 cranial trauma in Mesolithic Sweden. Antiquity 92(361), 74–90.
- 11 <u>https://doi</u>.org/<u>10.15184/aqy.2017.210</u>
- 12 Guyomarc'h, P., Campagna-Vaillancourt, M., Kremer, C., Sauvageau, A., 2010.
- 13 Discrimination of falls and blows in blunt head trauma: a multi-criteria approach. J. Forensic
- 14 Sci. 55(2), 423–427. <u>https://doi.org/10.1111/j.1556-4029.2009.01310.x</u>
- 15 Haas, J., 1999. The origins of war and ethnic violence, in: Carman, J., Harding, A. (Eds.),
- 16 Ancient Warfare Archaeological Perspectives. Sutton Publishing, Stroud, pp. 22–37.
- 17 Hahn, D., Chong, K., 2017. Malleoli, in: Buckley, R.E., Moran, C.G., Apivatthakakul, T.
- 18 (Eds.), AO Principles of Fracture Management. Third ed. Thieme Publishing Group, New
- 19 York, pp. 933–960. <u>https://doi.org/10.1055/b-0038-160864</u>
- 20 Harley, G.W., 1970. Native African Medicine. Frank Cass and Co. Ltd, London.
- 21 Helber, M.U., Ulrich, C., 2000. External fixation in forearm shaft fractures. Injury 31(Suppl.
- 22 1), 45–47. <u>https://doi</u>.org/<u>10.1016/s0020-1383(99)00262-4</u>
- 23 Henriques, M., Saliba-Serre, B., Martrille, L., Blum, A., Chaumoître, K., Donato, P., Campos,
- 24 N., Cunha, E., Adalian, P., 2023. Discrimination between falls and blows from the
- 25 localization and the number of fractures on CT scans of the skull and the trunk. Forensic Sci.
- 26 Res. owad006. <u>https://doi.org/10.1093/fsr/owad006</u>
- 27 Hill, K.R., Walker, R.S., Božičević, M., Eder, J., Headland, T., Hewlett, B., Magdalena
- Hurtado, A., Marlowe, F., Wiessner, P., Wood, B., 2011. Co-residence patterns in hunter-

- 1 gatherer societies show unique human social structure. Science 311, 1286–1289.
- 2 https://doi.org/10.1126/science.1199071
- 3 Hodgkins, J., Orr, C.M., Gravel-Miguel, C., Riel-Salvatore, J., Miller, C.E., Bondioli, L.,
- 4 Nava, A., Lugli, F., Talamo, S., Hajdinjak, M., Cristiani, E., Romandini, M., Meyer, D.,
- 5 Drohobytsky, D., Kuester, F., Pothier-Bouchard, G., Buckley, M., Mancini, L., Baruffaldi, F.,
- 6 Silvestrini, S., Arrighi, S., Keller, H.M., Griggs, R.B., Peresani, M., Strait, D.S., Benazzi, S.,
- 7 Negrino, F. 2021. An infant burial from Arma Veirana in northwestern Italy provides insights
- 8 into funerary practices and female personhood in early Mesolithic Europe. Sci. Rep. 11:
- 9 23735. <u>https://doi.org/10.1038/s41598-021-02804-z</u>
- 10 Holt, B.M., Fornaciari, G., Formicola, V., 2002. Bone remodeling following a lower leg
- 11 fracture in the 11,000-year-old hunter-gatherer from Vado all'Arancio (Italy). Int. J.
- 12 Osteoarchaeol. 12, 402–406. <u>https://doi.org/10.1002/oa.639</u>
- 13 Janković, I., Balen, J., Ahern, J.C.M., Premužić, Z., Čavka, M., Potrebica, H., Novak, M.,
- 14 2017. Prehistoric massacre revealed. Perimortem cranial trauma from Potočani, Croatia.
- 15 Anthropol. Anz. 74, 131–141. <u>https://doi</u>.org/<u>10.1127/anthranz/2017/0688</u>
- 16 Jeunesse, C., 2021. Societies without ancestors? Why are so few graves found in the
- 17 European Upper Palaeolithic and Mesolithic? Archäol. Korresponden. 51, 309–327.
- 18 <u>https://doi.org/10.11588/ak.2021.3.90859</u>
- 19 Jeunesse, C., Barrand-Emam, H., Chenal, F., Denaire, A., Mauvilly, M., 2019. La flèche
- 20 brisée. La tombe 4/2014 de la nécropole d'Illzach-Mulhouse-Est (Haut-Rhin) et les modalités
- 21 du contact entre colons rubanés et chasseurs indigènes dans la plaine du Rhin supérieur durant
- 22 le dernier tiers du 6<sup>e</sup> millénaire AV. J.-C, in : Arbogast, R.-M., Griselin, S., Jeunesse, C.,
- 23 Séara, F. (Eds.), Le Second Mésolithique des Alpes à l'Atlantique ( $7^e 5^e$  millénaire). Table
- 24 Ronde Internationale, Strasbourg, les 3 et 4 novembre 2015. Mémoires d'Archéologie du
- 25 Grand-Est 3. Avage, Strasbourg.
- 26 Judd, M.A., 2008. The parry problem. J. Archaeol. Sci. 35, 1658–1666.
- 27 https://doi.org/10.1016/j.jas.2007.11.005
- Judd, M.A., 2012. Ancient injury recidivism: an example from the Kerma period of ancient
- 29 Nubia. Int. J. Osteoarchaeol. 12, 89–106. <u>https://doi.org/10.1002/oa.587</u>
- 30 Judd, M.A., 2017. Injury recidivism revisited. Clinical research, limitations, and implications
- for bioarchaeology, in: Tegtmeyer, C.E., Martin, D.L. (Eds.), Broken Bones, Broken Bodies:

- 1 Bioarcheological and Forensic Approaches for Accumulative Trauma and Violence.
- 2 Lexington Books, London, pp. 1–24.
- 3 Kaufman, K.R, Brey, R.H. Chou, L.S., Rabatin, A., Brown, A.W., Basford, J.R., 2006.
- 4 Comparison of subjective and objective measurements of balance disorders following
- 5 traumatic brain injury. Med. Eng. Phys. 28 (3): 234-239. https://doi.org/
- 6 <u>10.1016/j.medengphy.2005.05.005</u>
- 7 Kaufman, M.H., Whitaker, D., McTavish, J., 1997. Differential diagnosis of holes in the
- 8 calvarium: application of modern clinical data to palaeopathology. J. Archaeol. Sci 24, 193–
- 9 218. <u>https://doi.org/10.1006/jasc.1995.0104</u>
- 10 Keeley, L.H., 1996. War Before Civilization, Oxford University Press, Oxford.
- 11 Keeley, L.H., 1997. Frontier warfare in the Early Neolithic, in: Martin, D.L., Frayer, D.W.
- 12 (Eds.), Troubled Times: Violence and Warfare in the Past. Gordon and Breach Publishers,
- 13 Amsterdam, pp. 303–319.
- 14 Kellam, J.F., 2017. Fracture classification, in: Buckley, R.E., Moran, C.G., Apivatthakakul, T.
- 15 (Eds.), AO Principles of Fracture Management. Third ed. Thieme Publishing Group, New
- 16 York, pp. 39–50. <u>https://doi.org/10.1055/b-0038-160815</u>
- 17 Kelly, R.C., 2000. Warless Societies and the Origin of War, Ann Arbor, The University of
- 18 Michigan Press.
- 19 Kelly, R.L., 1995. The Lifeways of Hunter-Gatherers: the Foraging Spectrum, second ed.
- 20 Cambridge, Cambridge University Press.
- 21 Key, J.A., Conwell, H.E., 1942. The Management of Fractures, Dislocations and Sprains, The
- 22 C. V. Mosby Company, St. Louis.
- Kim, N.C., Kissel, M., 2018. Emergent Warfare in our Evolutionary Past, Routledge, New
  York.
- 25 Kimmerle, E.H., Baraybar, J.P., 2008. Skeletal Trauma Identification of Injuries Resulting
- 26 from Human Rights Abuse and Armed Conflict, CRC Press, New York.
- 27 <u>https://doi.org/10.1201/9781420009118</u>
- 28 Kissel, M., Kim, N.C., 2018. The emergence of human warfare: current perspectives. Am. J.
- 29 Phys. Anthropol 168, S67, 141–163. <u>https://doi.org/10.1002/ajpa.23751</u>

- 1 Knüsel, C.J., 2005. The physical evidence of warfare subtle stigmata? in: Parker Pearson
- 2 M., Thorpe, I.J.N. (Eds.), Warfare, Violence and Slavery. Archaeopress, Oxford, pp. 49–65.
- 3 Knüsel, C.J. 2014. Courteous knights and cruel avengers: a consideration of the changing
- 4 social context of medieval warfare from the perspective of human remains, in Knüsel, C.J.,
- 5 Smith, M.J. (Eds.) The Routledge Handbook of the Bioarchaeology of Human Conflict.
- 6 Routledge, New York, pp. 263-281.
- 7 Knüsel, C.J., Smith, M.J., 2014a. Introduction: the bioarchaeology of conflict, in: Knüsel,
- 8 C.J., Smith, M.J. (Eds.), The Routledge Handbook of the Bioarchaeology of Human Conflict.
- 9 Routledge, New York, pp. 3–24.
- 10 Knüsel, C.J., Smith, M.J., 2014b. The osteology of conflict what does it all mean? in:
- 11 Knüsel, C.J., Smith, M.J. (Eds.), The Routledge Handbook of the Bioarchaeology of Human
- 12 Conflict. Routledge, New York, pp. 656–694.
- 13 Knüsel, Christopher J., Thibeault, A., Villotte, S. 2023. A cranial injury from the earliest
- 14 Gravettian at the Cro-Magnon rock shelter (Vézère Valley, Dordogne, southwest France). J.
- 15 Hum. Evol. 177: 103329. https://doi.org/10.1016/j.jhevol.2023.103329
- 16 Kranioti, E., 2015. Forensic investigation of cranial injuries due to blunt force trauma: current
- 17 best practice. Res. Rep. Forensic Med. Sci. 5, 25–37. <u>https://doi.org/10.2147/RRFMS.S70423</u>
- 18 Kremer, C., Racette, S., Dionne, C.-A., Sauvageau, A., 2008. Discrimination of falls and
- 19 blows in blunt head trauma: systematic study of the hat brim line rule in relation to skull
- 20 fractures. J. Forensic Sci. 53, 716–719. <u>https://doi.org/ 10.1111/j.1556-4029.2008.00725.x</u>
- 21 Kremer, C., Sauvageau, A., 2009. Discrimination of falls and blows in blunt head trauma:
- assessment of predictability through combined criteria. J. Forensic Sci. 54, 923–926.
- 23 <u>https://doi.org/10.1111/j.1556-4029.2009.01072.x</u>
- 24 Kroman, A., Kress, T., Porta, D., 2011. Fracture propagation in the human cranium: A re-
- testing of popular theories. Clin. Anat. 24, 309–318. <u>https://doi.org/10.1002/ca.21129</u>
- 26 Kulvatunyou, N., Friese, R.S., Joseph, B., O'Keeffe, T., Wynne, J.L., Tang, A.L., Rhee, P.,
- 27 2012. Incidence and pattern of cervical spine injury in blunt assault: it is not how they are hit,
- but how they fall. J. Trauma. Acute Care Surg. 72, 271-275.
- 29 https://10.1097/TA.0b013e318238b7ca

- 1 Leblanc, S., 2020. The origins of warfare and violence, in: Fagan, G.G., Fibiger, L., Hudson,
- 2 M., Trundle, M. (Eds.), The Cambridge World History of Violence. Volume 1: The
- 3 Prehistoric and Ancient Worlds. Cambridge University Press, Cambridge, pp. 39–57.
- 4 https://doi.org/10.1017/9781316341247.003
- 5 Lillie, M.C., 1998. Mesolithic and Neolithic populations of Ukraine: indications of diet from
- 6 dental pathology. Curr. Anthropol. 37, 135–142.
- 7 Lillie, M.C., 2004. Fighting for your Life? Violence at the Late-glacial to Holocene transition
- 8 in Ukraine, in: Roksandic, M. (Eds.), Violent Interactions in the Mesolithic. Evidence and
- 9 Meaning. Archaeopress, BAR International Series, Oxford, pp. 89–96.
- 10 Lomas, W., 2009. Conflict, violence, and conflict resolution in hunting and gathering
- 11 societies. TOTEM 17, 13. <u>https://doi.org/10.5206/uwoja.v17i1.8893</u>
- 12 Loth, S.R., Henneberg, M., 1996. Mandibular ramus flexure: a new morphologic indicator of
- 13 sexual dimorphism in the human skeleton. Am. J. Phys. Anthropol. 99, 473-485.
- 14 https://doi.org/10.1002/(SICI)1096-8644(199603)99:3<473::AID-AJPA8>3.0.CO;2-X
- 15 Lottering, N., Alston-Knox, C.L., MacGregor, D.M., Izatt, M.T., Grant, C.A., Adam, C.J.,
- 16 Gregory, L.S., 2017. Apophyseal ossification of the iliac crest in forensic age estimation:
- 17 computed tomography standards for modern Australian subadults. J. Forensic Sci. 62, 292–
- 18 307. <u>https://doi.org/10.1111/1556-4029.13285</u>
- 19 Lovejoy, C.O., 1985. Dental wear in the Libben population: its functional pattern and role in
- 20 the determination of adult skeletal age at death. Am. J. Phys. Anthropol. 68, 47-
- 21 56. <u>https://doi.org/10.1002/ajpa.1330680105</u>
- 22 Lovell, N.C., 1997. Trauma analysis in paleopathology. Am. J. Phys. Anthropol., 104, 139-
- 23 170. https://doi.org/10.1002/(SICI)1096-8644(1997)25+<139::AID-AJPA6>3.0.CO;2-#
- 24 Mann, R.W., Hunt, D.R., Lozanoff, S., 2016. Photographic Regional Atlas of Non-Metric
- 25 Traits and Anatomical Variants in the Human Skeleton, Charles C Thomas Publisher Ltd,
- 26 Springfield. <u>https://doi.org/10.1002/ca.22828</u>
- 27 Martin, D., Harrod, R., Perez, V., 2012. Introduction, in: Martin, D., Harrod, R., Perez, V.
- 28 (Eds.), The Bioarchaeology of Violence. University Press of Florida, Gainesville, pp. 1–10.
- 29 McRae, R., Esser, M., 2008. Practical Fracture Treatment, fifth ed. Elsevier Churchill
- 30 Livingstone, London.

- 1 Meindl, R.S., Lovejoy, C.O., 1985. Ectocranial suture closure: a revised method for the
- 2 determination of skeletal age at death based on the lateral-anterior sutures. Am. J. Phys.
- 3 Anthropol. 68, 57-66. <u>https://doi.org/10.1002/ajpa.1330680106</u>
- 4 Meyer, C., 2020. Early massacres: mass violence in Neolithic Europe, in: Fagan, G.G.,
- 5 Fibiger, L., Hudson, M., Trundle M. (Eds.), The Cambridge World History of Violence.
- 6 Volume 1: The Prehistoric and Ancient Worlds. Cambridge University Press, Cambridge, pp.
- 7 299–319. <u>https://doi.org/10.1017/9781316341247.016</u>
- 8 Meyer, C., Lohr, C., Gronenborn, D., Alt, K.W., 2015. The massacre mass grave of
- 9 Schöneck-Kilianstädten reveals new insights into collective violence in Early Neolithic
- 10 Central Europe. PNAS 112(36), 11217-11222. <u>https://doi.org/10.1073/pnas.1504365112</u>
- 11 Meyer, C., Knipper, C., Nicklisch, N. Münster, A., Kürbis, O., Dresely, V., Meller, H., Alt,
- 12 K.W., 2018. Early Neolithic executions indicated by clustered cranial trauma in the mass
- 13 grave of Halberstadt. Nat. Commun. 9, 2472. <u>https://doi.org/10.1038/s41467-018-04773-w</u>
- 14 Milner, G.R., 1995. An osteological perspective on prehistoric warfare, in: Beck, L.A. (Ed.),
- 15 Regional Approaches to Mortuary Analysis. Plenum Press, New York, pp. 221–238.
- 16 Mithen, S. 1994. The Mesolithic age, in: Cunliffe, B. (Ed.), Prehistoric Europe: An Illustrated
- 17 History. Oxford University Press, Oxford, pp. 79–135.
- 18 Moreno- Ibáñez, M.A., Fibiger, L., Saladié, P., 2023. Unraveling Neolithic sharp-blunt cranial
- 19 trauma: Experimental approach through synthetic analogues. J. Archaeol. Sci. 151, 105739.
- 20 https://doi.org/10.1016/j.jas.2023.105739
- 21 Mottes, E., 2013. Il Neolitico dell'Alto Garda: aspetti culturali e dinamiche insediative nel
- 22 quadro della Preistoria del territorio sudalpino centro-orientale, in: Brogiolo, G.P. (Ed.),
- APSAT 3, Paesaggi Storici del Sommolago, Progetti di Archeologia. SAP, Mantova, pp. 89115.
- 25 Mottes, E., 2021. Evoluzione della cultura dei vasi a bocca quadrata nel territorio trentino
- della valle dell'Adige, in: Mottes, E. (Ed.), Vasi a Bocca Quadrata, Evoluzione delle
- 27 Conoscenze Nuovi Approcci Interpretativi. Provincia autonoma di Trento Ufficio beni
- archeologici, Trento, pp. 177–205.
- Mottes, E., Nicolis, F., 2019, Forme della ritualità funeraria tra età del Rame e antica età del
  Bronzo nel territorio della Valle dell'Adige (Trentino Alto Adige, Italia settentrionale). Nota

- 1 di aggiornamento, in: Martini, F., Salzani, L. (Eds.), Un Lungo Percorso di Scienza. Scritti in
- 2 Onore di Leone Fasani, Memorie del Museo Civico di Storia Naturale di Verona 2. serie –
- 3 Sezione Scienze dell'Uomo 13, Millenni. Studi di Archeologia Preistorica 22. Museo Civico
- 4 di Storia Naturale di Verona, pp. 191–219.
- 5 Newell, R.R., Constandse-Westermann, T.S., Meiklejohn, C., 1979. The Skeletal Remains of
- 6 Mesolithic Man in Western Europe: An Evaluative Catalogue. J. Hum. Evol. 8, 1–288.
- 7 Nicolis, F., 1996. Strutture e riti funebri: l'Italia settentrionale, in: Cocchi Genick, D. (Ed.),
- 8 L'antica Età del Bronzo in Italia. Octavo, pp. 337–344.
- 9 Nicolis, F., 2001. Il culto dei morti nell'antica e media età del Bronzo, in: Lanzinger, M.,
- 10 Marzatico, F., Pedrotti, A. (Eds), Storia del Trentino. I. La Preistoria e la Protostoria. Il
- 11 Mulino, Bologna, pp. 337–365.
- 12 Nicolis, F., 2004. Le evidenze funerarie dell'antica età del Bronzo in Italia settentrionale, in:
- 13 Besse, M., Desideri, J. (Eds.), Graves and Funerary Rituals During the Late Neolithic and the
- 14 Early Bronze Age in Europe (2700-2000 BC). Archaeopress, BAR International Series 1284,

15 Oxford, pp. 111–145.

- 16 Nicolis, F., Mottes, E., Degasperi, N., Conci, C., 2007. Il riparo sottoroccia di Ala Le Corone
- 17 (Trento) in Valle dell'Adige. Considerazioni preliminari sulla sequenza stratigrafica e
- 18 culturale. Quaderni Culturali Caprinesi, Archeologia, Il Baldo nell'Antichità, 2, pp. 78–94
- 19 Orschiedt, J., 2005. The head burials from Ofnet cave: an example of warlike conflict in the
- 20 Mesolithic, in: Parker Pearson, M., Thorpe, I.J.N. (Eds.), Warfare, Violence and Slavery in
- 21 Prehistory. Archaeopress, BAR International Series 1374, Oxford, pp. 67–73.
- 22 Orschiedt, J., Häußer, A., Haidle, M.N., Alt, K.W., Buitrago-Téllez, C.H., 2003. Survival of a
- 23 multiple skull trauma: the case of an Early Neolithic individual from the LBK enclosure at
- 24 Herxheim (Southwest Germany). Int. J. Osteoarch. 13, 375–383.
- 25 <u>https://doi.org/10.1002/oa.704</u>
- 26 Ortner, D.J., 2003. Identification of pathological conditions in human skeletal remains, second
- ed. Academic Press, New York.
- 28 Otto, T., Thrane, H., Vandkilde, H., (Eds.), 2006. Warfare and Society. Archaeological and
- 29 Social Anthropological perspectives, Aarhus University Press, Aarhus.

- 1 Oxilia, G., Bortolini, E., Badino, F., Bernardini, F., Gazzoni, V., Lugli, F., Romandini,
- 2 M., Radini, A., Terlato, G., Marciani, G., Silvestrini, S., Menghi Sartorio, J.C., Thun
- 3 Hohenstein, U., Fiorenza, L., Kullmer, O., Tuniz, C., Moggi Cecchi, J., Talamo,
- 4 S., Fontana, F., Peresani, M., Benazzi, S., Cristiani, E., 2020. Exploring late Paleolithic and
- 5 Mesolithic diet in the Eastern Alpine region of Italy through multiple proxies. Am. J. Phys.
- 6 Anthropol. 174, 232–253. <u>https://doi.org/10.1002/ajpa.24128</u>
- 7 Oyebola, D.D.O., 1980. Yoruba traditional bonesetters: the practice of orthopaedics in a
- 8 primitive setting in Nigeria. J. Trauma 20(4), 312–22.
- 9 Partiot, C., Bessou, M., Chavent, M., Dodré, É., Maureille, B., Thomas, A., 2017.
- 10 Identification des cas de trepanations dans les populations anciennes: base de données et outil
- 11 interactif de soutien au diagnostic différentiel. Bull. Mem. Soc. Anthropol. Paris 29, 185–194.
- 12 <u>https://doi.org/10.1007/s13219-017-0184-y</u>
- 13 Passalacqua, N.V., Fenton, T.W., 2012. Developments in skeletal trauma: blunt-force trauma,
- 14 in: Dirkmaat, D.C. (Ed.), A Companion to Forensic Anthropology. Blackwell Publishing Ltd,
- 15 Oxford, pp. 400–411. https://doi.org/10.1002/9781118255377.ch19
- 16 Pearce, M., 2013. Rethinking the North Italian Early Neolithic, Specialist Studies on Italy.
- 17 Accordia Research Institute, University of London, London, vol. 17.
- 18 https://doi.org/10.1179/146195714X13820028180522
- 19 Pettitt, P., 2013. The Palaeolithic Origin of Human Burial, Routledge, London.
- 20 Reimer, P., Austin, W., Bard, E., Bayliss, A., Blackwell, P., Bronk Ramsey, C., Butzin, M.,
- 21 Cheng, H., Edwards, R., Friedrich, M., Grootes, P., Guilderson, T., Hajdas, I., Heaton, T.,
- 22 Hogg, A., Hughen, K., Kromer, B., Manning, S., Muscheler, R., Palmer, J., Pearson, C., van
- der Plicht, J., Reimer, R., Richards, D., Scott, E., Southon, J., Turney, C., Wacker, L.,
- 24 Adolphi, F., Büntgen, U., Capano, M., Fahrni, S., Fogtmann-Schulz, A., Friedrich, R., Köhler,
- 25 P., Kudsk, S., Miyake, F., Olsen, J., Reinig, F., Sakamoto, M., Sookdeo, A., Talamo, S., 2020.
- 26 The IntCal20 Northern Hemisphere radiocarbon age calibration curve (0–55 cal kBP).
- 27 Radiocarbon, 62, 725-757. <u>https://doi.org/10.1017/RDC.2020.41</u>
- 28 Reyna, S.P., 1994. A mode of domination approach to organized violence, in: Reyna, S.P.,
- 29 Downs, R.E (Eds.), Studying War. Anthropological Perspectives. Gordon and Breach
- 30 Publishers, Amsterdam, pp. 29–65.

- 1 Ríos, L., García-Rubio, A., Martínez, B., Herrasti, L., Etxeberria, F., 2014. Patterns of peri-
- 2 mortem trauma in skeletons recovered from mass graves from the Spanish Civil War (1936-
- 3 9), in: Knüsel, C.J, Smith, M.J. (Eds.), The Routledge Handbook of the Bioarchaeology of
- 4 Human Conflict. Routledge, New York, pp. 621–640.
- 5 Roberts, C., 1991. Trauma and treatment in the British Isles in the Historic Period: A design
- 6 for multidisciplinary research, in: Ortner, D.J., Aufderheide, A.C. (Eds.), Human
- 7 Paleopathology: Current Syntheses and Future Options. Smithsonian Institution Press,
- 8 Washington, DC, pp. 225–240.
- 9 Roberts, C., Manchester, K., 2010. The Archaeology of Disease, Third Edition. The History
  10 Press, Stroud.
- 11 Rogers, T., 2004. Recognizing inter-personal violence: a forensic perspective, in: Roksandic,
- 12 M. (Ed.), Violent Interactions in the Mesolithic: Evidence and Meaning. Archaeopress, BAR
- 13 International Series Volume 1237, Oxford, pp. 9–21.
- 14 Roksandic, M., 2004. Introduction: how violent was the Mesolithic, or is there a common
- 15 pattern of violent interactions specific to sedentary hunter-gatherers? in: Roksandic, M. (Ed.),
- 16 Violent Interactions in the Mesolithic: Evidence and Meaning. Archaeopress, BAR
- 17 International Series Volume 1237, Oxford, pp. 1–7.
- 18 Roksandic, M., 2006. Violence in the Mesolithic. Doc. Praehist. 33, 165–182.
- 19 <u>https://doi.org/10.4312/dp.33.16</u>
- 20 Roksandic, M., Djurić, M., Rakočević, Z., Seguin, K., 2006. Interpersonal violence at
- 21 Lepenski Vir Mesolithic/Neolithic Complex of the Iron Gates Gorge (Serbia-Romania). Am.
- 22 J. Phys. Anthropol. 129, 339–348. https://doi.org/<u>10.1002/ajpa.20286</u>
- 23 Sassoon, A.A., Langford, J., Haidukewych, G.J., 2015. Subtrochanteric femur fractures, in:
- 24 Court-Brown, C.M., Heckman, J.D., McQueen, M.M., Ricci, W.M., Tornetta III, P., McKee,
- 25 M.D. (Eds.), Rockwood and Green's Fractures in Adults. Eighth ed. Wolters Kluwer,
- 26 Philadelphia, pp. 2131–2148.
- 27 Sauer, N.J., 1998. The timing of injuries and manner of death: distinguishing among
- antemortem, perimortem and postmortem trauma, in: Reichs, K.J., (Ed.), Forensic Osteology:
- 29 Advances in the Identification of Human Remains. Second ed. Charles C. Thomas,
- 30 Springfield, pp. 321–332.

- 1 Saukko, P.J., Knight, B., 2016. Knight's Forensic Pathology, fourth ed. Hodder Arnold,
- 2 London.
- 3 Schmidt, B.E., Schroder, I.W. (Eds.). 2001. Anthropology of Violence and Conflict.
- 4 Routledge, London.
- 5 Schulting, R., 1996. Antlers, bone pins and flint blades: the Mesolithic cemeteries of Téviec
- 6 and Hoëdic, Brittany. Antiquity 70, 335–50. https://doi.org/<u>10.1017/S0003598X00083319</u>
- 7 Schulting, R., 2003. The marrying kind: evidence for a patrilocal postmarital residence pattern
- 8 in the Mesolithic of southern Brittany? in: Larsson, L., Kindgren, H., Knutsson, K., Leoffler,
- 9 D., Åkerlund, A., (Eds.), Mesolithic on the Move. Oxbow books, Oxford, pp. 431-441.
- 10 Schulting, R.J., 2006. Skeletal evidence and contexts of violence in the European Mesolithic
- and Neolithic, in: Gowland, R., Knüsel C.J. (Eds.), Social Archaeology of Funerary Remains.
- 12 Oxbow books, Oxford, pp. 224–237.
- 13 Schulting, R.J., 2012. Skeletal evidence for interpersonal violence: beyond mortuary
- 14 monuments in southern Britain, in: Schulting, R.J., Fibiger, L. (Eds.), Stick, Stones, and
- 15 Broken Bones: Neolithic Violence in a European Perspective. Oxford University Press,
- 16 Oxford, pp. 223–248. <u>https://doi.org/10.1093/acprof:osobl/9780199573066.003.0013</u>
- 17 Schulting, R.J., 2013. War without warriors? The nature of interpersonal conflict before the
- 18 emergence of formalized warrior elites, in: Ralph, S. (Ed.), The Archaeology of Violence.
- 19 Interdisciplinary Approaches. SUNY, New York, pp. 19–36.
- 20 Schulting, R., Fibiger, L. (Eds.), 2012. Sticks, Stones and Broken Bones: Neolithic Violence
- 21 in a European Perspective, Oxford University Press, Oxford.
- 22 https://doi.org/10.1093/acprof:osobl/9780199573066.001.0001
- 23 Sedlmeier, J., Kaufmann, B., 1996. Die mesolithische Bestattung in der Birsmatten-
- 24 Basisgrotte (Nenzlingen BL). Archäol. Schw. 19, 140–145.
- 25 Shantz, J.S., Marcucio, R., Kim, H.T., Miclau III, T., 2015. Bone and cartilage healing, in:
- 26 Court-Brown, C.M., Heckman, J.D., McQueen, M.M., Ricci, W.M., Tornetta III, P., McKee,
- 27 M.D. Rockwood and Green's Fractures in Adults. Eighth ed. Wolters Kluwer, Philadelphia,
- 28 pp. 109–125.

- 1 Smith, M.J., 2014. The war to begin all wars? Contextualizing violence in Neolithic Britain,
- 2 in: Knüsel, C.J., Smith, M.J. (Eds.), The Routledge Handbook of the Bioarchaeology of
- 3 Human Conflict. Routledge, New York, pp. 109–126.
- 4 Smits, E., 2012. Interpersonal violence in the Netherlands, in: Schulting, R.J., Fibiger, L.
- 5 (Eds.), Stick, Stones, and Broken Bones: Neolithic Violence in a European Perspective.
- 6 Oxford University Press, Oxford, pp. 191–206.
- 7 <u>https://doi.org/10.1093/acprof:osobl/9780199573066.003.0011</u>
- 8 Sparacello, V.S., Dori, I, Rossi. S., Varalli, A., Riel-Salvatore, J., Miguel-Gravel, C., Riga,
- 9 A., Seghi, F., Goude, G., Palstra, S.W.L., Starnini, E., Formicola, V., Moggi-Cecchi, J., 2021.
- 10 New human remains from the Late Epigravettian necropolis of Arene Candide (Liguria,
- 11 northwestern Italy): direct radiocarbon evidence and inferences on the funerary use of the
- 12 cave during the Younger Dryas. Quat. Sci. Rev. 268, 107131.
- 13 <u>https://doi.org/10.1016/j.quascirev.2021.107131</u>
- 14 Sparacello, V.S, Panelli, C., Rossi, S., Dori, I., Varalli, A., Goude, G., Starnini, E., Biagi, P.,
- 15 2019. The re-discovery of Arma dell'Aquila (Finale Ligure, Italy): New insights on Neolithic
- 16 funerary behavior from the sixth millennium BCE in the north-western Mediterranean. Quat.
- 17 Int. 512, 67–81. <u>https://doi.org/10.1016/J.QUAINT.2019.02.003</u>
- 18 Sparacello, V.S., Rossi, S., Pettitt, P., Roberts, C.A., Riel-Salvatore, J., Formicola, V., 2018b.
- 19 New insights on Final Epigravettian funerary behavior at Arene Candide Cave (Western
- 20 Liguria, Italy). J. Anthropol. Sci. 96, 161–184. https://doi.org/10.4436/JASS.96003
- 21 Sparacello, V.S., Samsel, M., Villotte, S., Varalli, A., Schimmenti, V., Sineo, L., 2020a.
- 22 Inferences on Sicilian Mesolithic subsistence patterns from cross-sectional geometry and
- entheseal changes. Archaeol. Anthropol. Sci. 12(5), 101. https://doi.org/10.1007/s12520-020-
- 24 <u>01044-y</u>.
- 25 Sparacello, V.S., Varalli, A., Rossi, S., Panelli, C., Goude, G., Palstra, S.W.L., Conventi, M.,
- 26 Del Lucchese, A., Arobba, D., De Pascale, A., Zavattaro, M., Garibaldi, P., Rossi, G.,
- 27 Molinari, I., Maggi, R., Moggi-Cecchi, J., Starnini, E., Biagi, P., Dori, I., 2020b. Dating the
- 28 funerary use of caves in Liguria (northwestern Italy) from the Neolithic to historic times:
- results from a large-scale AMS campaign on human skeletal series. Quat. Int. 536, 30–44.
- 30 https://doi.org/10.1016/j.quaint.2019.11.034.

- 1 Sparacello, V.S., Villotte, S., Shaw, C.N., Fontana, F., Mottes, E., Starnini, E., Dalmeri, G.,
- 2 Marchi, D., 2018a. Changing mobility patterns at the Pleistocene-Holocene transition: the
- 3 biomechanics of the lower limb of Italian Gravettian and Mesolithic individuals, in: Cristiani,
- 4 E., Borgia, V. (Eds.), Palaeolithic Italy: Advanced Studies on Early Human Adaptations in the
- 5 Apennine Peninsula. Sidestone Press, Leiden, pp. 357–396.
- 6 Starnini, E., Biagi, P., Mazzucco, N., 2018. The beginning of the Neolithic in the Po Plain
- 7 (northern Italy): problems and perspectives. Quat. Int. 470, 301–317.
- 8 https://doi.org/10.1016/j.quaint.2017.05.059
- 9 Streubel, P.N., Pesántex, R.F., 2015. Diaphyseal fractures of the radius and ulna, in: Court-
- 10 Brown, C.M., Heckman, J.D., McQueen, M.M., Ricci, W.M., Tornetta III, P., McKee, M.D.
- 11 (Eds.), Rockwood and Green's Fractures in Adults. Eighth ed. Wolters Kluwer, Philadelphia,
- 12 pp. 1121–1177.
- 13 Stewart, P.J., Strathern, A. 2002. Violence: Theory and Ethnography. Continuum, London.
- 14 Stuart-Macadam, P., Glencross, B., Kricun, M., 1998. Traumatic bowing deformities in
- 15 tubular bones. Int. J. Osteoarchaeol. 8, 252–262. <u>https://doi.org/10.1002/(SICI)1099-</u>
- 16 <u>1212(199807/08)8:4<252::AID-OA425>3.0.CO;2-Z</u>
- 17 Tilley, L., 2015. Theory and Practice in the Bioarchaeology of Care, Cham, Springer
- 18 International Publishing, Switzerland. https://doi.org/10.1007/978-3-319-18860-7
- 19 Thorpe, I.J.N., 2000. Origins of War. Mesolithic conflict in Europe. Brit. Archaeol. 52, 9–12.
- 20 Thorpe, I.J.N., 2003. Anthropology, archaeology, and the origin of warfare. World Archaeol.
- 21 35, 145–165. https://doi.org/<u>10.1080/0043824032000079198</u>
- 22 Thorpe, I.J.N., 2005. The ancient origins of warfare and violence, in: Parker Pearson, M.,
- 23 Thorpe, I.J.N. (Eds.), Warfare, Violence and Slavery in Prehistory. Archaeopress, BAR
- 24 International Series Volume 1374, Oxford, pp. 1–19.
- 25 Tolan-Smith, C. 2008. Mesolithic Britain, in: Bailey, G., Spikins, P., (Eds.), Mesolithic
- Europe. Cambridge University Press, Cambridge, pp. 132–157.
- 27 Trinkaus, E., 2005. The upper limb remains, in: Trinkaus, E., Svoboda, J.A., (Eds.), Early
- 28 Modern human evolution in Central Europe: the people of Dolní Věstonice and Pavlov.
- 29 Oxford University Press, Oxford, pp. 380-418.

- 1 Trinkaus, E., 2011. Late Pleistocene adult mortality patterns and modern human
- 2 establishment. PNAS 108, 1267–1271. <u>https://doi.org/10.1073/pnas.1018700108</u>
- 3 Trinkaus, E., 2012. Neandertals, early modern humans, and rodeo riders. J. Archaeol. Sci. 39,
- 4 3691–3693. https://doi.org/10.1016/j.jas.2012.05.039
- 5 Trinkaus, E., 2015. The appendicular skeletal remains of Oberkassel 1 and 2, in: Giemsch, L.,
- 6 Schmitz, R.W., (Eds.), The Late Glacial Burial from Oberkassel Revisited. Verlag Phillip von
- 7 Zabern, Darmstadt, pp. 75-132.
- 8 Trinkaus, E., 2018. An abundance of developmental anomalies and abnormalities in
- 9 Pleistocene people. PNAS 115, 11941–11946. <u>https://doi.org/10.1073/pnas.1814989115</u>
- 10 Trinkaus, E., Buzhilova, A.P., 2018. Diversity and differential disposal of the dead at Sunghir.
- 11 Antiquity 92, 7–21. <u>https://doi.org/10.15184/aqy.2017.223</u>
- 12 Ubelaker, D.H., Adams, B.J. 1995. Differentiation of perimortem and postmortem trauma
- using taphonomic indicators. J. Forensic Sci. 40(3), 509–512
- 14 Ubelaker, D.H., Montaperto, K.M., 2014. Trauma interpretation in the context of biological
- 15 anthropology, in: Knüsel, C.J., Smith, M.J. (Eds.), The Routledge Handbook of the
- 16 Bioarchaeology of Human Conflict. Routledge, New York, pp. 25–38.
- 17 Ubelaker, D.H., Khosrowshahi, H., 2019. Estimation of age in forensic anthropology:
- 18 historical perspective and recent methodological advances. Forensic. Sci. Res. 4, 1-9.
- 19 <u>https://doi.org/10.1080/20961790.2018.1549711</u>
- 20 Uhrenholt, L., Hauge, E., Charles, A.V., Gregersen, M., 2008. Degenerative and traumatic
- changes in the lower cervical spine facet joints. Scand. J. Rheumatol. 37, 375–384.
- 22 <u>https://doi.org/10.1080/03009740801998770</u>
- 23 Van Vlasselaer, N., Van Roy, P., Cattrysse, E., 2017. Morphological asymmetry of the
- superior cervical facets from C3 through C7 due to degeneration. BioMed Res. Int., 5216087.
- 25 <u>https://doi.org/10.1155/2017/5216087</u>
- Vencl, S., 1999. Stone Age warfare, in: Carman, J., Harding, A.F. (Eds.), Ancient Warfare,
- 27 Archaeological Perspectives. Sutton Publishing Ltd., Phoenix Mill, pp. 57–73.
- 28 Walker, P.L., 1989. Cranial injuries as evidence of violence in prehistoric Southern
- 29 California. Am. J. Phys. Anthropol. 80, 313–323. https://doi.org/<u>10.1002/ajpa.1330800305</u>

- 1 Walker, P.L., 2001. A bioarchaeological perspective on the history of violence. Annu. Rev.
- 2 Anthropol. 30, 573–96. https://doi.org/<u>10.1146/annurev.anthro.30.1.573</u>
- 3 Walshe, K., Brophy, B., Cornish, B., Byard, R.W., 2016. Healed Depressed Parasagittal Skull
- 4 Fractures-A Feature of Archaic Australian Aboriginal Remains. J. Forensic Sci., 61(6), 1549–
- 5 1552. <u>https://doi.org/10.1111/1556-4029.13226</u>
- 6 White, T.O., Bugler, K.E., 2015. Ankle fractures, in: Court-Brown, C.M., Heckman, J.D.,
- 7 McQueen, M.M., Ricci, W.M., Tornetta III, P., McKee, M.D. (Eds.), Rockwood and Green's
- 8 Fractures in Adults. Eighth ed. Wolters Kluwer, Philadelphia, pp. 2541–2592.
- 9 Wrangham, R.W., 1999. Evolution of coalitionary killing. Am. J. Phys. Anthropol., 110, 1-30.
- 10 https://doi.org/10.1002/(SICI)1096-8644(1999)110:29+<1::AID-AJPA2>3.0.CO;2-E
- 11 Zvelebil, M., Rowley-Conwy, P., 1984. Transition to farming in Northern Europe: a hunter-
- 12 gatherer perspective. Nor. Archaeol. Rev. 17, 104–128.
- 13 https://doi.org/10.1080/00293652.1984.9965402

Sample ID	Lab. N°	Analyzed Material	SU	Uncal. BP	$\delta^{13}C$	Cal. BC 95.4%
MBN-208	ETH-15980	MBN-1 human bone (right rib fragment)	145	6005±75	-21.0±1.2	5206-4713
MBN-209	ETH-15981	MBN-1 human bone (left hand phalanx)	145	6170±70	-22.0±1.2	5306-4938
MBN-254	UtC-7202	MBN-1 human bone (diaphyseal fragments, femur, indet.)	145	6210±60	-23.3	5307-5008
MBN-255	UtC-7201	MBN-1 human bone (diaphyseal fragments, humerus, femur)	145	6380±50	-23.8	5474-5222
MBN-186	ETH-15984	Animal bone ( <i>Cervus</i> <i>elaphus</i> mandible)	151	6410±75	-24.1±1.2	5515-5216
MBN-US 148	KIA 12446	Animal bone ( <i>Cervus elaphus</i> mandible)	148	7797±43	-21.1±0.15	6742-6481

Table 1

Table 1 – Previous radiocarbon dates obtained on human remains from the burial of Mezzocorona-Borgonuovo and from the fauna found in layers (SU: stratigraphic unit) cut by the burial pit (SU 148) or that could be associated to the funerary behavior (SU 151). Calibrated using OxCal v 4.4 (Bronk Ramsey, 2021, atmospheric data from Reimer et al., 2020). Reported calibrated age ranges correspond to 95.4% probability.

## Table 2

Skull osteological composition	Dental catalogue	Infracranial osteological composition
Frontal (d); parietal (d/d); occipital (d); temporal (d/i); zygomatic (d/i); sphenoid (ff); fragments (>20); mandible (i).	ULM3, ULM2, ULM1, ULP2, URP2, URM1, URM2, URM3, LLC, LLI2, LLI1, LRI1, LRI2, LRC (cast), LRP1.	Clavicle (d/d); scapula (d/d); sternum (f); humerus (d/d); radius (d/d); ulna (d/f); carpals (5i/6i); metacarpals (5f/5f); hand phalanges (13i,d,f/13i,d); cervical vert. (2i, 3f, 2ff); thoracic vert. (4d, 6f; >10ff); lumbar vert. (3f, 2ff); <i>os coxae</i> (d/d); sacrum (d); coccyx (f); ribs (24 f, ff); femur (d/i); tibia (d/d); fibula (d/d); patella (i/i); tarsals (7d/7d); metatarsals (5d/3i, 1d, 1f); foot phalanges (5i, 8d, 1f); foot sesamoids (3i).

Table 2 – Osteological composition and preservation of MBN-1. Skeletal composition is indicated in parentheses (left/right element, and number of elements as appropriate): i: intact or minimally damaged; d: damaged; f: fragmentary; ff: small fragments. Teeth legend: I: incisor; P: premolar; M: molar; R: right; L: left; d: deciduous; U and L: indicate the maxilla (upper) or mandible (lower) tooth (e.g. URI1: upper right first incisor).

Figure 1 – A) The geographic location of the Trentino-Alto Adige region in Italy (image modified from <u>https://d-maps.com/carte.php?num\_car=4830&lang=en</u> © 2007-2023 <u>https://d-maps.com</u>); B) The geographic location of the town of Mezzocorona in the Trentino-Alto Adige region (image modified from <u>https://d-maps.com/carte.php?num\_car=8324&lang=en</u> © 2007-2023 <u>https://d-maps.com</u>); C) Aerial view of the location of the rock shelter where MBN-1 was found in the locality Borgonuovo (Archives of the Office for Archaeological Heritage of the Autonomous Province of Trento).

Figure 2 –A) Zenithal picture of the burial of MBN-1 in situ before removal (Archives of the Office for Archaeological Heritage of the Autonomous Province of Trento, photo taken by Alberto Bernardi); B) Drawing of the burial of the MBN-1 in situ before removal (Archives of the Office for Archaeological Heritage of the Autonomous Province of Trento, drawing by Alberto Bernardi).

Figure 3 – Different views of the perimortem injury in the frontal bone of MBN-1. A) Picture of the full cranium (scale in centimeters); B) the same view as A of the 3D surface model of the cranium (scale in centimeters); C) Close-up of the ectocranial view of the D-shaped lesion. The scalloping is visible in the lowermost portion of the lesion (scale in centimeters and millimeters); D) The endocranial view of the D-shaped lesion, showing beveling of the inner cranial table.

Figure 4 – Views of the healed cranial fractures in the parietal bones of MBN-1. A) Superior view of the right parietal showing the oblong-shaped healed depressed fracture (circled); B) Superior view of the 3D surface model of the cranium, showing the circular healed depressed fracture in the left parietal (arrow).

Figure 5 – Anterior (A) and posterior (B) views of the left radius and ulna, showing in both bones the abnormal medially-oriented curvature with onset around the midshaft. Scale in centimeters.

Figure 6 – Inverted greyscale X-rays of the left radius and ulna (A: lateral; B: anterior views). The arrow indicates the level at which cortical discontinuity can be appreciated in the ulna, suggesting a healing fracture rather than a plastic bowing deformity. Scale in centimeters.

Figure 7 – Views of the distal third of the left fibula (A: anterior; B: lateral; C: posterior; D: medial), showing entheseal ossification (white arrow) and the healing callus (red arrow). Scale in centimeters.

Figure 8 – Inverted greyscale X-rays of the distal third of the left fibula (A: anterior; B: lateral views). The arrow indicates the level of the healing callus. Scale in centimeters.

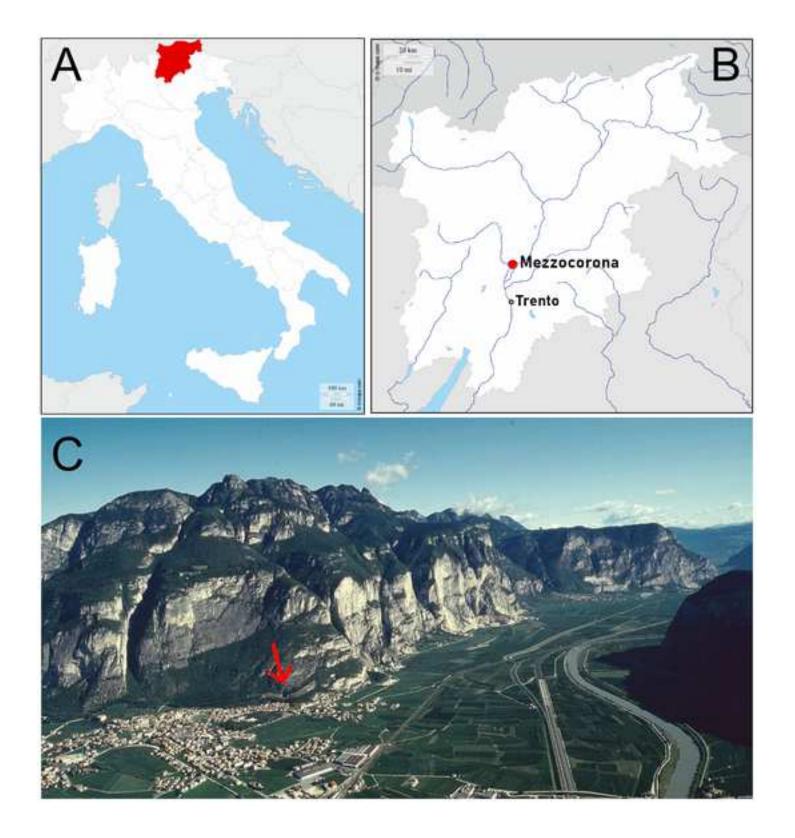

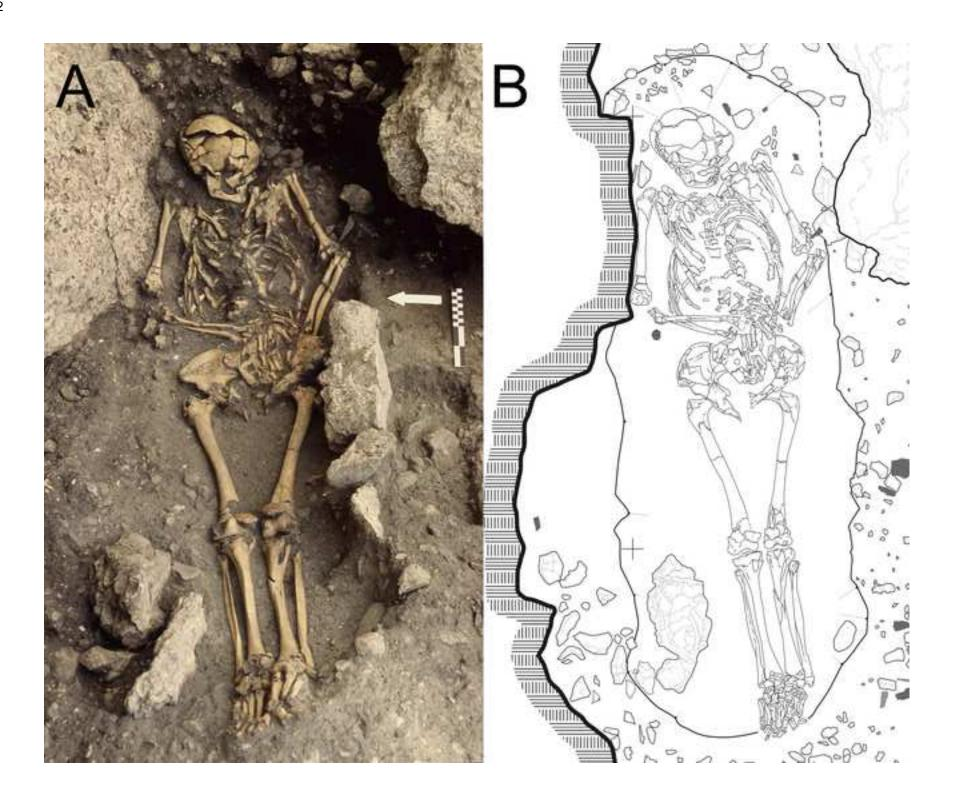

Figure 3











