



CASE REPORT

REVISED Case Report: Atypical presentation of non-functional gonadotropinoma [version 2; peer review: 2 approved]

Suresh Oommen ¹, Sam Rice²

¹Endocrinology & Diabetes Department, Bronglais Hospital, NHS Wales Hywel Dda University Health Board, Aberystwyth, Wales, SY231ER, UK

²Endocrinology & diabetes Department, Swansea University, Swansea, Wales, UK

v2 First published: 14 Jun 2023, 12:674
<https://doi.org/10.12688/f1000research.133438.1>
 Latest published: 14 Sep 2023, 12:674
<https://doi.org/10.12688/f1000research.133438.2>

Abstract

Gonadotropinoma is the most common non-functional pituitary adenoma comprising 10%–30% of all pituitary adenomas. They are benign slow-growing tumours originating from adenohypophysis and rarely become malignant. Its presentation can be atypical, such as visual disturbance, and most patients presenting to an ophthalmologist for visual correction are eventually found to have a field defect. Here, we report a case of a 59-year-old patient who presented with a left-sided visual disturbance, which progressed over the years due to a left temporal hemianopia. The patient was referred to us by an ophthalmologist and was diagnosed with a giant non-functional gonadotropinoma. The patient was surgically treated. Postoperative follow-up magnetic resonance imaging after 3 months showed near complete resection of the tumour.

Keywords

Non-functional pituitary adenoma, gonadotropinoma, hemianopia



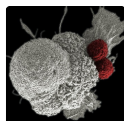

This article is included in the **Oncology** gateway.

Open Peer Review

Approval Status

	1	2
version 2		
(revision)		
14 Sep 2023		
version 1		
14 Jun 2023		

1. **Robinson George**, Pushpagiri Institute of Medical Sciences and Research Centre, Tiruvalla, India

2. **Atul Kalhan** , Royal Glamorgan Hospital, Llantrisant, UK

Any reports and responses or comments on the article can be found at the end of the article.

Corresponding author: Suresh Oommen (drsuresh16@gmail.com)

Author roles: **Oommen S:** Conceptualization, Data Curation, Formal Analysis, Funding Acquisition, Investigation, Methodology, Project Administration, Resources, Software, Supervision, Validation, Visualization, Writing – Original Draft Preparation, Writing – Review & Editing; **Rice S:** Conceptualization, Data Curation, Formal Analysis, Funding Acquisition, Investigation, Methodology, Project Administration, Resources, Software, Supervision, Validation, Visualization, Writing – Original Draft Preparation, Writing – Review & Editing

Competing interests: No competing interests were disclosed.

Grant information: The author(s) declared that no grants were involved in supporting this work.

Copyright: © 2023 Oommen S and Rice S. This is an open access article distributed under the terms of the [Creative Commons Attribution License](#), which permits unrestricted use, distribution, and reproduction in any medium, provided the original work is properly cited.

How to cite this article: Oommen S and Rice S. **Case Report: Atypical presentation of non-functional gonadotropinoma [version 2; peer review: 2 approved]** F1000Research 2023, 12:674 <https://doi.org/10.12688/f1000research.133438.2>

First published: 14 Jun 2023, 12:674 <https://doi.org/10.12688/f1000research.133438.1>

REVISED Amendments from Version 1

The changes made from previous version are based on peer review

- 1 - Corrected spelling to sella turcica in second paragraph under discussion title of the article
- 2 - Changed the second line in the third paragraph under discussion section of article based on peer review

Any further responses from the reviewers can be found at the end of the article

Introduction

Non-functional gonadotropinomas have become increasingly common as part of non-functional pituitary adenoma with estimated prevalence of 78–94 cases per 1,000,000 population and may present with fewer symptoms such as loss of libido, lethargy or visual disturbance because of their slow-growing nature.¹ We present, with informed consent, a case report of a patient who had blurring of vision in the left eye and initially presented to an ophthalmologist who made a diagnosis of left temporal hemianopia. The patient was referred to us for urgent magnetic resonance imaging (MRI), which showed a large pituitary mass compressing the optic chiasm with an anterior pituitary hormone profile showing suppressed levels of thyroxine (T4), follicle-stimulating hormone (FSH), luteinizing hormone (LH), and testosterone and mildly elevated levels of prolactin. Immunohistochemistry was positive for steroidogenic (transcription) factor 1 (SF1), indicating silent gonadotropinoma. This article is reported in line with CARE guidelines.¹¹

Case report

A 59-year-old Welsh male, self-employed, was referred to us by an ophthalmologist with a left visual disturbance, which worsened since 2019. He complained of blurring in his left peripheral vision and was diagnosed with left temporal hemianopia, confirmed by Humphrey's perimetry. The patient did not complain of associated headaches, nausea, vomiting upper limb weakness, cold intolerance, or weight gain. He complained of low energy and decreased libido for approximately 10 years, but showed normal development of secondary sexual characteristics and had a normal frequency of shaving. He had no cushingoid, acromegaly, or other features suggestive of multiple endocrine neoplasia syndrome. He had no significant past medical, family or psychosocial history. He was not on any medications at the time of presentation.

On examination, the patient was overweight, with a height of 175 cm and weight of 85 kg with BMI of 27. His blood pressure was 140/70 mm Hg, with a pulse of 80 bpm. His body temperature was 36.5 °C. His Glasgow coma scale score was 15/15, and eye examination showed right and left eye visual acuity of 6/6 and 6/24, respectively, as well as reduced colour vision and temporal field defect in the left eye with normal fundus examination. Respiratory, cardiac, abdominal and neurological examination findings were normal.

His initial blood investigations (Table 1) showed biochemical evidence of hypopituitarism with T4 of 9.5 pmol/L, FSH of 1.9 IU/L, LH of 2.0 IU/L, testosterone of 4.4 nmol/L, 9 am cortisol of 228 nmol/L and prolactin of 370 mU/L with a temporal field defect in the left eye, confirmed by Humphrey's perimetry (Figure 1). Pituitary MRI showed evidence of pituitary macroadenoma with suprasellar extension and optic chiasm compression (Figure 2).

Table 1. Baseline investigations.

Blood investigation	Value (normal range)
WBC	$5.7 \times 10^9/L$ (4–11)
Hb	133 g/L (130–180)
PLT	$240 \times 10^9/L$ (150–400)
Neu	$4.1 \times 10^9/L$ (1.7–7.5)
Lymph	$1.1 \times 10^9/L$ (1–4.5)
CRP	<5 mg/L (<5)
Glucose	5.7 mol/L (3–7.7)
TSH	0.9 mU/L (0.27–4.2)
T4	9.5 pmol/L (11–25)
Prolactin	370 mU/L (85–350)

Table 1. Continued

Blood investigation	Value (normal range)
Na	138 mmol/L (133–146)
K	4.8 mmol/L (3.5–5.3)
Urea	5.3 mmol/L (2.5–7.8)
Creatinine	82 umol/L umol/L (58–110)
eGFR	84 mL/min/1.73 m ²
Cortisol (9 am)	228 nmol/L (>420)
FSH	1.9 IU/L (1–12.0)
LH	2.0 IU/L (1.7–8.6)
Testosterone	4.4ng/dL (6.7–25.7)
IGF-1	11 mmol/L (5.9–27.3)

Abbreviations: WBC - White blood cell count, Hb - hemoglobin, PLT - platelet, Neu - neutrophil, Lymph-lymphocytes, CRP - C reactive protein, TSH - thyroid stimulating hormone, T4 - thyroxine, T3 - triiodothyronine, Na - sodium, K - potassium, eGFR - estimated glomerular filtration, FSH - follicular stimulating hormone, LH - luteinizing hormone, IGF-1 - insulin like growth factor 1.



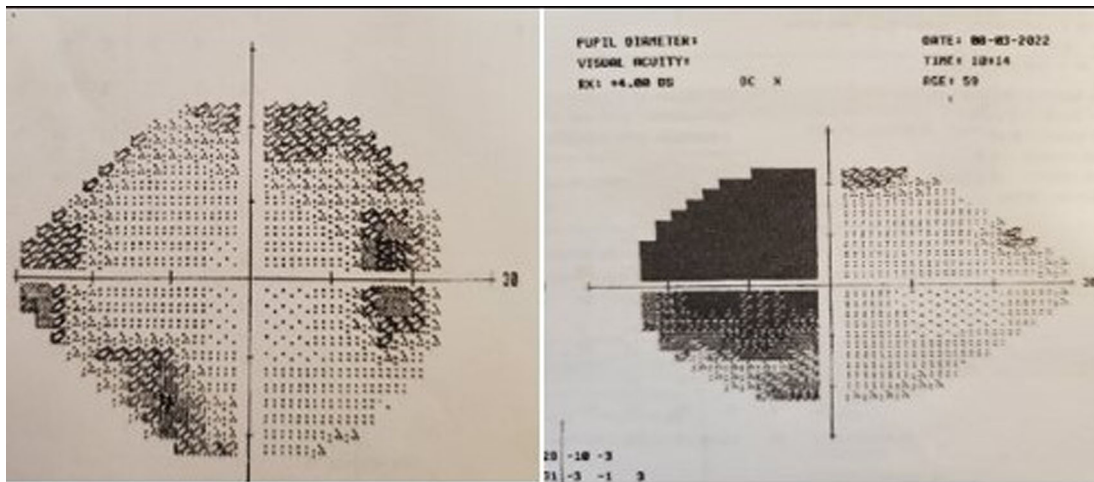

Right eye

Left eye

Figure 1. Visual field testing using Humphrey's perimetry.

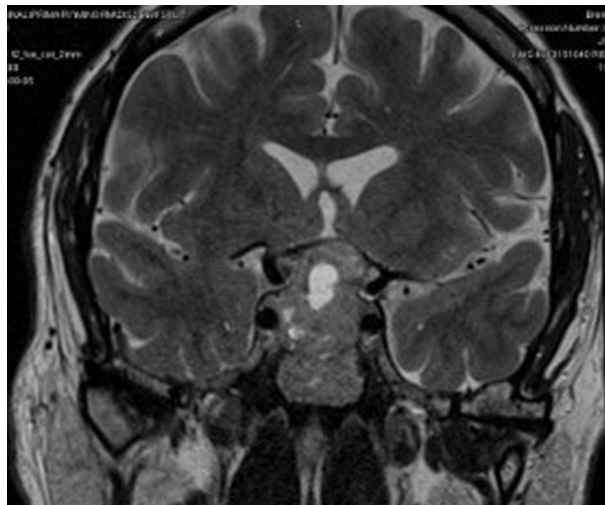

Figure 2. Large peripherally enhancing central and supra sellar necrotic mass measuring 33 × 29 × 26 mm.

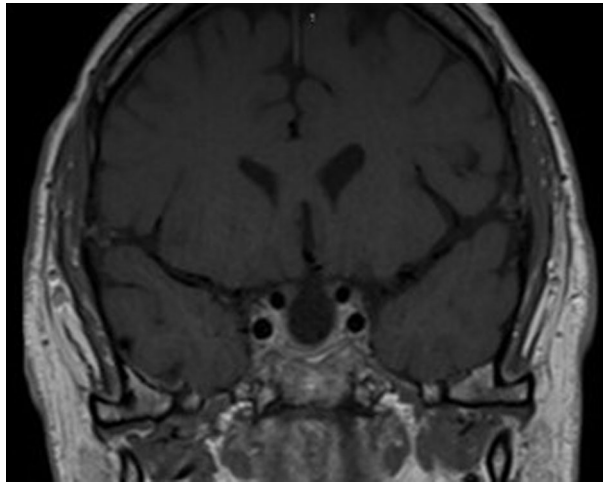

Figure 3. Postoperative follow-up magnetic resonance imaging after 3 months shows near complete resection of the tumour.

The case was discussed among the multidisciplinary team for surgery. He was admitted after 3 months for transsphenoidal hypophysectomy. A complete excision was not possible because of the extent of the lesion. Immunohistological analysis showed gonadotropinoma with SF1 expression and negative FSH and LH beta subunits.

Mild postoperative hyponatremia was due to the syndrome of inappropriate antidiuretic hormone secretion (SIADH), which improved with fluid restriction. Perioperative intravenous hydrocortisone 50 mg 6th hourly coverage was administered to prevent adrenal insufficiency. A low T4 level necessitated the administration of L-thyroxine (50 mcg once daily), but cortisol response was adequate and he was discharged with follow-up after 6 weeks. At follow-up, repeat anterior pituitary hormone profile test showed low TSH, T4, LH and testosterone levels, with a good response to the short synacthen test. Postoperative follow-up MRI after 3 months showed a near complete resection of the tumour (Figure 3).

Discussion

Non-functional pituitary adenomas (NFPAs) are increasingly common with a prevalence rate of 78–94 per 1000,000 population.¹ They are benign slow-growing tumours that arise from adenohypophyseal cells of the pituitary gland, with no clinical evidence of hormonal secretion. The most common NFPA is gonadotropinoma, comprising approximately 80% of all NFPAs, expressing mainly LH, FSH, and alpha subunits along with other transcriptional factors such as SF1 and GATA2.² NFPAs are generally considered clinically silent tumours, but they can secrete small amounts of gonadotropins, rarely causing ovarian hyperstimulation in females and precocious puberty in males.³ Our patient had SF1-positive immunohistochemistry, with patchy nuclear expression, negative FSH and LH subunits, with a Ki67 index of 2%, indicating a non-functional gonadotropinoma.

The patient was initially diagnosed with a visual field defect by an ophthalmologist and then was referred to an endocrinologist; detailed history taking showed a picture of gonadotropin deficiency. Patients with NFPA can present with acute deterioration in vision with or without headaches due to haemorrhage into the tumour (known as apoplexy), leading to rapid expansion of the tumour within the limited space of the sella turcica.⁴ The patient had a left-sided visual field defect, with MRI showing a necrotic area within the tumour with no signs of bleeding or haemorrhage. Although bitemporal hemianopia is the most common type of visual field defect seen in 40% of patients, our patient had left superior and inferior temporal deficits without cranial nerve palsy.⁵

Management includes screening of anterior pituitary hormones to rule out any functional secreting tumours such as prolactinoma.⁶ Formal visual field assessment needs to be carried out for pituitary macroadenoma especially if these are in proximity of optic chiasm (or compressing the chiasm) irrespective of presence or absence of anterior pituitary hormone deficiency.⁷ Pituitary MRI with gadolinium contrast is recommended to identify the pituitary mass.⁸ Transsphenoidal surgery is the treatment of choice for NFPA, and recovery depends on the tumour size.⁹ Patients should have adequate perioperative hydrocortisone coverage to prevent adrenal insufficiency along with preoperative thyroid evaluation.⁹ Transient complications such as diabetes insipidus or SIADH may occur postoperatively, from which patients may recover.¹⁰ Our patient developed transient SIADH postoperatively on day 1 and recovered on day 4. Patients should be reassessed after 6 weeks with follow-up testing of the hypothalamo–pituitary–adrenocortical axis and MRI after 3 months; depending on the size of the lesion; 6 months to yearly surveillance may be required thereafter.⁹

Some distinctive features to point out in our patient were firstly, it's a Giant pituitary tumour with central necrotic area, resembling radiological features of pituitary apoplexy, which is a life-threatening condition, presented without headaches or vomiting. Secondly, the tumour was large enough to compress the optic chiasm but had affected the left temporal field sparing the right. Limitations to the study are that, since it is a single case study, the clinical features may vary and validation of our findings to a wider population is needed.

In conclusion, NFPA can remain asymptomatic for years and may present as visual disturbance, as seen in our patient. Most NFPAs are referred by ophthalmologists due to visual field defects on routine eye examinations. Large NFPAs with optic chiasmal compression need urgent referral for surgery.

Consent

Written informed consent for their clinical details and clinical images was obtained from the patient.

Data availability

Underlying data

All data underlying the results are available as part of the article and no additional source data are required.

Reporting guidelines

Zenodo: CARE checklist for 'Case Report: Atypical presentation of non-functional gonadotropinoma', <https://doi.org/10.5281/zenodo.7927437>.¹¹

Data are available under the terms of the [Creative Commons Attribution 4.0 International license](https://creativecommons.org/licenses/by/4.0/) (CC-BY 4.0).

References

1. Fernandez A, Karavitaki N, Wass JA: **Prevalence of pituitary adenomas: a community-based, cross-sectional study in Banbury (Oxfordshire, UK)**. *Clin. Endocrinol.* 2010; **72**: 377–382. [PubMed Abstract](#) | [Publisher Full Text](#)
2. Chaidarun SS, Klibanski A: **Gonadotropinomas**. *Semin. Reprod. Med.* 2002; **20**: 339–348. [Publisher Full Text](#)
3. Broughton C, Mears J, Williams A, et al.: **A clinically functioning gonadotroph adenoma presenting with abdominal pain, ovarian hyperstimulation and fibromatosis**. *Endocrinol. Diabetes Metab. Case Rep.* 2018; **2018**. [PubMed Abstract](#) | [Publisher Full Text](#) | [Free Full Text](#)
4. Vargas G, Gonzalez B, Ramirez C, et al.: **Clinical characteristics and treatment outcome of 485 patients with nonfunctioning pituitary macroadenomas**. *Int. J. Endocrinol.* 2015; **2015**: 756069. [PubMed Abstract](#) | [Publisher Full Text](#) | [Free Full Text](#)
5. Ogra S, Nichols AD, Stylli S, et al.: **Visual acuity and pattern of visual field loss at presentation in pituitary adenoma**. *J. Clin. Neurosci.* 2014; **21**: 735–740. [PubMed Abstract](#) | [Publisher Full Text](#)
6. Freda PU, Beckers AM, Katznelson L, et al.: **Pituitary incidentaloma: an endocrine society clinical practice guideline**. *J. Clin. Endocrinol. Metab.* 2011; **96**(4): 894–904. [PubMed Abstract](#) | [Publisher Full Text](#) | [Free Full Text](#)
7. Bonneville F: **Silent Corticotroph Adenoma**. Bonneville JF, Bonneville F, Cattin F, et al., editors. *MRI of the pituitary gland*. Berlin: Springer; 2016; pp. 113–116. [Publisher Full Text](#)
8. Lucas JW, Bodach ME, Tumialan LM, et al.: **Congress of neurological surgeons systematic review and evidence-based guideline on primary management of patients with nonfunctioning pituitary adenomas**. *Neurosurgery.* 2016; **79**: E533–E535. [PubMed Abstract](#) | [Publisher Full Text](#)
9. Mccutcheon IE: **Management of Pituitary Tumors: The Clinician's Practical Guide, 2nd edition**. *Neuro-Oncology.* 2004; **6**: 75–76. [Publisher Full Text](#)
10. Sata A, Hizuka N, Kawamata T, et al.: **Hyponatremia after Transsphenoidal Surgery for Hypothalamo-Pituitary Tumors**. *Neuroendocrinology.* 2006; **83**: 117–122. [PubMed Abstract](#) | [Publisher Full Text](#)
11. Oommen S, Rice S: **Atypical presentation of non-functional gonadotropinoma**. *Zenodo.* 2023. [Publisher Full Text](#)

Open Peer Review

Current Peer Review Status:  

Version 2

Reviewer Report 20 September 2023

<https://doi.org/10.5256/f1000research.155757.r206553>

© 2023 George R. This is an open access peer review report distributed under the terms of the [Creative Commons Attribution License](#), which permits unrestricted use, distribution, and reproduction in any medium, provided the original work is properly cited.



Robinson George

Department of General Surgery, Pushpagiri Institute of Medical Sciences and Research Centre, Tiruvalla, Kerala, India

Approved for indexing.

Competing Interests: No competing interests were disclosed.

Reviewer Expertise: My area of expertise is gastrointestinal & oncological laparoscopic surgery including endocrine breast.

I confirm that I have read this submission and believe that I have an appropriate level of expertise to confirm that it is of an acceptable scientific standard.

Reviewer Report 20 September 2023

<https://doi.org/10.5256/f1000research.155757.r206552>

© 2023 Kalhan A. This is an open access peer review report distributed under the terms of the [Creative Commons Attribution License](#), which permits unrestricted use, distribution, and reproduction in any medium, provided the original work is properly cited.



Atul Kalhan

Department of Diabetes and Endocrinology, Royal Glamorgan Hospital, Llantrisant, UK

Approved.

Competing Interests: No competing interests were disclosed.

Reviewer Expertise: Endocrinology

I confirm that I have read this submission and believe that I have an appropriate level of expertise to confirm that it is of an acceptable scientific standard.

Version 1

Reviewer Report 06 September 2023

<https://doi.org/10.5256/f1000research.146428.r195186>

© 2023 Kalhan A. This is an open access peer review report distributed under the terms of the [Creative Commons Attribution License](#), which permits unrestricted use, distribution, and reproduction in any medium, provided the original work is properly cited.

**Atul Kalhan** ¹ Department of Diabetes and Endocrinology, Royal Glamorgan Hospital, Llantrisant, UK² Department of Diabetes and Endocrinology, Royal Glamorgan Hospital, Llantrisant, UK

A well written case report related to a man who presented with left sided visual disturbance secondary to optic chiasm compression by a non-functioning macroadenoma (immunohistochemistry confirming it to be a gonadotropinoma). Patient had secondary hypogonadism and secondary hypothyroidism on presentation. It would be nice if a table with 6 weeks post-operative endocrine investigations are added as a comparison.

The last paragraph of the case report mentions about L-thyroxine (50 mcg once a day) being given on follow up. Was the patient put on long term thyroxine therapy (post-operatively)? It will be worth mentioning in the case report that thyroxine therapy should only be initiated if ACTH-cortisol axis integrity has been tested (prior to initiation of thyroxine therapy). A significant proportion of non-functioning pituitary adenomas show positive immunostaining for gonadotropins although the amount of gonadotropin secreted by such tumours is extremely small (to lead to a clinical impact) or it is a biologically inert gonadotropin.

In the discussion section, paragraph 3 has a statement which is factually incorrect and needs to be changed: Formal visual field assessment needs to be carried out for pituitary macroadenoma especially if these are in proximity of optic chiasm (or compressing the chiasm) irrespective of presence or absence of anterior pituitary hormonal deficiency. I will suggest the authors to change the 2nd line in this paragraph to reflect the above mentioned statement. In addition, the protocol for peri-operative coverage with hydrocortisone varies based on the institute (which is carrying out neurosurgery). I will suggest that the authors go through the following article by Prete *et al.* published in 2017 for reference (Prete *et al.*, 2017¹).

References

1. Prete A, Corsello SM, Salvatori R: Current best practice in the management of patients after pituitary surgery. *Ther Adv Endocrinol Metab.* 2017; **8** (3): 33-48 [PubMed Abstract](#) | [Publisher Full Text](#)

Is the background of the case's history and progression described in sufficient detail?

Yes

Are enough details provided of any physical examination and diagnostic tests, treatment given and outcomes?

Yes

Is sufficient discussion included of the importance of the findings and their relevance to future understanding of disease processes, diagnosis or treatment?

Yes

Is the case presented with sufficient detail to be useful for other practitioners?

Yes

Competing Interests: No competing interests were disclosed.

Reviewer Expertise: Endocrinology

I confirm that I have read this submission and believe that I have an appropriate level of expertise to confirm that it is of an acceptable scientific standard.

Author Response 06 Sep 2023

Suresh Oommen

Dear Sir,

Thank you for your review. The patient was on put on L-thyroxine after a good cortisol response post surgery. He continued to have central hypothyroidism in follow up visit (after 6 weeks) with adequate cortisol response.

Sincerely,
Dr Suresh Oommen.

Competing Interests: None

Reviewer Report 14 July 2023

<https://doi.org/10.5256/f1000research.146428.r181637>

© 2023 George R. This is an open access peer review report distributed under the terms of the [Creative Commons Attribution License](#), which permits unrestricted use, distribution, and reproduction in any medium, provided the original work is properly cited.



Robinson George

¹ Department of General Surgery, Pushpagiri Institute of Medical Sciences and Research Centre, Tiruvalla, Kerala, India

² Department of General Surgery, Pushpagiri Institute of Medical Sciences and Research Centre, Tiruvalla, Kerala, India

- This case of a non-functional pituitary adenoma has been well written with crisp history taking, precise examination findings & relevant investigations performed.
- The case has been described well enough for the benefit of other general practitioners.
- The case report has discussed the relevant investigations required & the precise management for the same.
- As a case report, it fulfills the concise format of information provided to the readers.
- Please check your spellings (sella turcica).

Is the background of the case's history and progression described in sufficient detail?

Yes

Are enough details provided of any physical examination and diagnostic tests, treatment given and outcomes?

Yes

Is sufficient discussion included of the importance of the findings and their relevance to future understanding of disease processes, diagnosis or treatment?

Yes

Is the case presented with sufficient detail to be useful for other practitioners?

Yes

Competing Interests: No competing interests were disclosed.

Reviewer Expertise: My area of expertise is gastrointestinal & oncological laparoscopic surgery including endocrine breast.

I confirm that I have read this submission and believe that I have an appropriate level of expertise to confirm that it is of an acceptable scientific standard.

The benefits of publishing with F1000Research:

- Your article is published within days, with no editorial bias
- You can publish traditional articles, null/negative results, case reports, data notes and more
- The peer review process is transparent and collaborative
- Your article is indexed in PubMed after passing peer review
- Dedicated customer support at every stage

For pre-submission enquiries, contact research@f1000.com

F1000Research