Knop Kinga, Kochanowska Anna, Piasecka Zuzanna, Kosieradzka Karolina, Drozd Małgorzata, Bodajko-Grochowska Anna. Etiological factors and treatment of chylothorax in paediatric patients - a systematic review. Journal of Education, Health and Sport. 2022;12(6):205-220. eISSN 2391-8306. DOI <u>https://dx.doi.org/10.12775/JEHS.2022.12.06.021</u> <u>https://apcz.umk.pl/JEHS/article/view/JEHS.2022.12.06.021</u> <u>https://zenodo.org/record/6659431</u>

The journal has had 40 points in Ministry of Education and Science of Poland parametric evaluation. Annex to the announcement of the Minister of Education and Science of December 21, 2021. No. 32343. Has a Journal's Unique Identifier: 201159. Scientific disciplines assigned: Physical Culture Sciences (Field of Medical sciences and health sciences); Health Sciences (Field of Medical Sciences and Health Sciences); Health Sciences (Field of Medical Sciences) and Health Sciences); Health Sciences (Field of Medical Sciences); Health Sciences); Health Sciences (Field of Medical Sciences); Health Sciences (Field of Medical Sciences); Health Sciences); Health Sciences (Field of Medical Sciences); Health Sciences (Field of Medical Sciences); Health Sciences (Field of Medical Sciences); Health Sciences); Health Sciences (Field of Medical Sciences); Health Sciences); Health Sciences (Field of Medical Sciences); Health Sciences (Field of Medical Sciences); Health Sciences (Field of Medical Sciences); Health Sciences); Health Sciences (Field of Medical Sciences); Health Sciences; Health

Punkty Ministerialne z 2019 - aktualny rok 40 punktów. Załącznik do komunikatu Ministra Edukacji i Nauki z dnia 21 grudnia 2021 r. Lp. 32343. Posiada Unikatowy Identyfikator Czasopisma: 201159. Przypisane dyscypliny naukowe: Nauki o kulturze fizycznej (Dziedzina nauk medycznych i nauk o zdrowiu); Nauki o zdrowiu (Dziedzina nauk medycznych i nauk o zdrowiu).

© The Authors 2022;

This article is published with open access at License © Den Journal Systems of Nicolaus Copernicus University in Torun, Poland Open Access. This article is distributed under the terms of the Creative Commons Attribution Noncommercial License which permits any noncommercial use, distribution, and reproduction in any medium, provided the original author (s) and source are credited. This is an open access article licensed under the terms of the Creative Commons Attribution Non commercial License which permits uncertaintee (http://creativecommons.org/licenses/by-nc-sa/4.00) which permits unrestricted, non commercial use, distribution and reproduction in any medium, provided the work is properly cited. The authors declare that there is no conflict of interests regarding the publication of this paper.

Received: 01.06.2022. Revised: 05.06.2022. Accepted: 18.06.2022.

Etiological factors and treatment of chylothorax in paediatric patients - a systematic review

# Kinga Knop<sup>1</sup>, Anna Kochanowska<sup>1</sup>, Zuzanna Piasecka<sup>1</sup>, Karolina Kosieradzka<sup>1</sup>, Małgorzata Drozd<sup>1</sup>, Anna Bodajko-Grochowska<sup>2</sup>

<sup>1</sup>Student Scientific Society, Department of Paediatric Pulmonology and Rheumatology, Medical University of Lublin

<sup>2</sup>Department of Paediatric Pulmonology and Rheumatology, Medical University of Lublin

Kinga Knop, <u>kinga.knop03@gmail.com</u>, ORCID: 0000-0002-7866-4830 Anna Kochanowska, <u>aniako19@gmail.com</u>, ORCID: 0000-0003-3595-9206 Zuzanna Piasecka <u>zuz.pia@wp.pl</u>, ORCID: 0000-0001-7896-0907 Karolina Kosieradzka, <u>kosieradz.karolinaa@gmail.com</u>, ORCID: 0000-0002-2446-6396 Małgorzata Drozd, <u>drozd.malg@gmail.com</u>, ORCID: 0000-0002-0710-2451 MD, PhD Anna Bodajko-Grochowska, <u>annabodgroch@gmail.com</u>, ORCID: 0000-0002-9464-5437

## Abstract

Chylothorax is an accumulation of chyle in the pleural cavity. It is a relatively rare cause of pleural effusion in children and its annual incidence is 14 cases per 100 000 children in Europe. The pleural fluid triglyceride level greater than 110 mg/dl with a cholesterol level lower than 200 mg/dl confirms the diagnosis of chylothorax. Medical imaging are also necessary such as a non-invasive and easily accessible lung ultrasound. Symptoms of this disease are tachypnea, dyspnea, and in some cases dry cough.

This review aims to summarize the current literature regarding chylothorax in children, analyze its possible etiologies and treatments.

The causes of chylothorax are varied. It may appear after surgical interventions, traumas, infections and also be congenital. Iatrogenic factors are the most common cause of chylothorax in children with cardiothoracic surgeries. Management of chylothorax can be quite complex and highly variable, depending on patient's condition and their response to the introduced treatment. Conservative treatment consisting of nutrition therapy, chest drain, and pharmacotherapy is typically a first-line of treatment. Diet modification consist in dietary

supplements enriched with medium chain triglycerides (MCT) or starting the patient on a total parenteral nutrition (TPN). In most of the analyzed cases the conservative treatment alone proved sufficient in the management of chylothorax. In case of its failure, surgical treatment was a secondary therapy choice. One of the most common surgical procedures for pleural effusion is a thoracic duct ligation (TDL) or pleurodesis and both of these methods are highly effective therapy for chylothorax.

This review of the literature reveals a wide variety of causes and methods of treatment of chylothorax. There are no clear standards of management and the therapy is adjusted to the clinical condition of the patient.

## Key words: chylothorax; paediatrics; thoracic duct ligation; low fat diet

#### 1.Introduction

Chylothorax, defined as an accumulation of chyle in the pleural cavity, is a relatively rare cause of pleural effusion in children. The annual incidence of chylothorax is 14 cases per 100 000 children in Europe. Causes of chylothorax can be acquired or congenital. Lymphatic fluid relatively often results from damage to thoracic duct or a large lymphatic vessel. It is more common to accumulate on the right side of the chest. [1-3]

The diagnosis of pleural effusion begins with imaging tests. Ultrasound is the most commonly performed test because of its high-accessibility and non-invasiveness. However, an X-ray or a chest CT can also be ordered. In order to identify the detected fluid as chyle, some laboratory testing of the collected fluid is necessary. The pleural fluid triglyceride level greater than 110 mg/dl confirms the diagnosis of chylothorax. If the value is lower, detection of chylomicrons is necessary to confirm the diagnosis. Chylothorax must be distinguish from pseudochylothorax, which unlike chylothorax does not contain high concentrations of triglycerides or chylomicrons, but contains high concentrations of cholesterol [4].

During a patient interview, chylothorax manifests itself with tachypnea, dyspnea, chest pain and in some cases severe cough. The symptoms of fluid in the pleural cavity, such as diminished breath sounds or a decrease in the intensity of vocal fremitus can be detected during the physical exam [5]. Congenital chylothorax can manifest with general swelling, symptoms of respiratory failure or heart failure [4]. Occasionally, it can be detected during prenatal testing [5].

Chylothorax can lead to many, at times life-threatening, complications such as electrolyte imbalances (hyponatremia, hypoproteinemia, hypoalbuminemia), recurrent lower respiratory tract infections or clotting disorders. Malnutrition caused by chylothorax can lead to growth inhibition in children and favors development of opportunistic infections [4].

Considering the above symptoms and complications, which are often life-threatening for the children, it is important to have uniform treatment guidelines. This review aims to systematize the current knowledge about regarding chylothorax in children, as well as to analyze its possible etiologies and treatments.

## 2. Methods

Current literature was reviewed by searching for publications from the period between January 2015 and March 2021 using a search phrase "chylothorax AND children AND causes" and "chylothorax AND children AND treatment" in Pubmed and Scopus databases.

The inclusion criteria were: patient's age <18, both sexes of patients and chylothorax as the main condition; types of articles: case studies, case series, retrospective studies, meta-analyses and prospective study. The exclusion criteria were as follows: "online ahead of print" articles, articles without full text access or available in a language other than Polish or English, as well

as articles where the presented data were not broken down by age (combined for both children and adults).

95 articles were included from among 418 reviewed articles. The included articles consisted of 44 case studies, 12 case series, 38 retrospective studies, and 1 prospective study. The collected clinical data dealt with the cases of 1075 children with chylothorax, and focused on its causes or treatment.

Statistical Analysis

The obtained data were analyzed in Statistica 13 Stasoft Software. The results are expressed as counts and percentages as well as the mean and standard deviation (SD) for categorical and continuous variables, respectively.

## 3. Results

Out of total 1075 patients, 280 (26%) didn't specify the child sex. Among the remaining respondents, 512 (48%) were male. The patients' age ranged from 22,6 weeks of GA (gestational age) to 18 years, with an average age of 16 months. Among those studied, age of 301 patients is not mentioned. In 97% of children chylothorax was diagnosed postnatally. The mean gestational age at diagnosis was 31.7 weeks. Infants constituted the largest group of patients in which the first symptoms of chylothorax were observed (45%) [2-4], [6-106] Additional demographic information is shown in Table 1.

Table 1. Demographic-clinical data of patients with chylothorax [2-4], [6-106].

Characteristics	Number of patients (%)
Children (total)	1075 (100%)
Diagnosis	
Children with the prenatal diagnosis	28 (3%)
Children with the postnatal diagnosis	1047 (97%)
Age	
Average age of children	16 months
Minimum and maximum ages at diagnosis	Min: 22,6 weeks of GA
	Max: 18 years
Gestational age (GA) at diagnosis (mean, weeks)	31,77
The patient's age at onset of symptoms	Number of patient (%)
prenatal	28 (3%)
<31 days	63 (6%)
>=31 days- 12 months	487 (45%)
>=12 months - <7 years	165 (15%)
>=7 - 18 years	31 (3%)
Unknown age	301 (28%)
Sex	Number of patients (%)
Males	512 (48%)
Females	283 (26%)
Unknown sex	280 (26%)

#### 4. Causes

Causes of chylothorax were known in 88 of the reviewed articles and referred to 1028 children, described based on the table 2.

Causes of chylothorax are extremely diverse. However, the analysis of the available literature shows that iatrogenic factors are the most common cause (70.8%). Among surgical procedures contributing to the development of chylothorax, cardiothoracic surgeries are most prevalent, with predominance of Fontan procedures and congenital heart defect corrective surgeries (61.2%) [2], [3], [6]-[30]. A significant group undergoing these procedures were infants with genetic conditions, such as Noonan syndrome, Down syndrome or Gorham disease. Patients with these genetic syndromes have multiple cardiovascular malformations, bone malformations and lymphatic abnormalities that make surgery difficult and contribute chylothorax. In this review of the literature, this problem appeared in 9 articles [12], [18], [24], [26], [31]-[35]. Chylothorax also occurred post-operatively in patients with congenital diaphragmatic hernia, tracheoesophageal fistula or after other thoracic operations (in 8% of the analyzed cases) [3], [15], [20], [27], [36]-[54]. 12,8% of children developed an effusion prenatally or shortly after birth [3], [20], [27], [32], [33], [37], [39], [52], [55]-[68]. Nonetheless, the research shows that chylothorax certainly develops earlier in premature babies, patients with genetic conditions, such as Gorham-Stout disease or lymph flow disturbances caused by the damage to lymphatic vessels or anatomical defects. In our analysis, they accounted for 1% of the studied population [31], [68]-[70]. Rare, but important reasons for the development of the previously discussed effusion are: thrombosis (including thrombosis in the course of the nephritic syndrome), cancer (mainly cancers of the lymphatic system, such as: cystic hygroma, Hodgkin lymphoma, and non-Hodgkin lymphoma), intense vomiting and thoracic trauma (in 2,7% of the analyzed cases) [2], [27], [30], [37], [40], [68], [71]–[76]. In 12% of chylothorax cases, the cause could not be determined [3], [30], [34], [39], [77]–[81].

	CAUSE	Number of patients (n) total number - 1028	number of	REFERENCE
latrogenic/				
surgery	Cardiac/cardiothoracic surgery	629	61,2	[2], [3], [6], [7], [9]–[14], [16]– [23], [25]–[30], [59], [68], [96], [106]
	Thoracic surgery	23	2,2	[20], [44]–[54], [68]
	Congenital diaphragmatic hernia (CDH) repair	32	3,1	[3], [36]–[40]
	CDH repair + ECMO treatment	20	2,0	[40]
	Tracheostomy revision	1	0,1	[91]
	Innominate vein occlusion/stenosis (due to central vein/	7	0,7	[92]

	postsurgery)			
	Oesophageal atresia/	5	0,5	[27], [41]–[43],
	tracheoesophageal	5	0,5	[68]
	fistula			
	Plication of the	1	0,1	[68]
	diaphragm	1	0,1	
	Liver surgery	1	0,1	[3]
	Anoplasty and fistula	1	0,1	[43]
	closure	1	0,1	[43]
		1	0,1	[27]
	Extracorporeal membrane	1	0,1	[27]
	oxygenation			
	cannulation			
	Minimally invasive	3	0,3	[98]
	surgery of	5	0,5	[90]
	neuroblastic tumors			
	Surgery of peripheral	1	0,1	[99]
	nerve tumors	1	0,1	[99]
	Puncture of the	1	0,1	[102]
	internal jugular or	1	0,1	
	subclavian vein-			
	injury to the thoracic			
	duct			
	Intercostal drainage	2	0,2	[39]
	of pneumothorax		0,2	
Congenital	Congenital	110	10,7	[2], [3], [20],
Congenitar		110	10,7	[27], [33], [37],
				[39], [52], [55]–
				[59], [61]–[66],
				[68], [86], [87],
				[103]
	Central lymphatic	22	2,1	[32], [59], [60]
	flow disorder		,	
Other	Trombosis of SVC	9	0,8	[37], [40], [71]–
			,	[73]
	Neuroblastoma	3	0,3	[2], [73]
	Nephrotic syndrome	2	0,2	[2], [30]
	Generalized lymphatic	6	0,6	[68]
	anomaly (GLA)		,	
	Gorham- stout disease	2	0,2	[31], [69]
	Diffuse	2	0,2	[68], [70]
	lymphangiomatosis		,	
	Malignant lymphoma	4	0,3	[30], [73]
	Lymphangioma	1	0,1	[30]
	Tuberculosis	3	0,3	[68], [88]
	Esophageal atresia	1	0,1	[37]
	After	1	0,1	[97]
	chylopericardium and		- , -	L, , ]
	unsuccessful thoracic			
1		1		1

	duct ligation			
	HAV	1	0,1	[100]
Trauma	Vomiting	2	0,2	[74], [75]
	trauma	7	0,7	[27], [30], [68], [76]
	Child abuse	1	0,1	[101]
Idiopathic		120	11,7	[3], [30], [34], [39], [77], [78]
Unclear/ multifactorial	Cardiac failure, idiopathic, or congenital chylous fluid	2	0,2	[79], [80]
	Congenital heart disease (CHD), chronic lung disease (CLD) of prematurity, and Down syndrome, worsening of PH with RSV bronchiolitis	1	0,1	[81]

#### 5. Conservative treatment

Methods of conservative treatment were presented in 77 articles and referred to 531 children described in the chart 1 [2-3], [7], [11-14], [17], [19-20], [22-23], [25-29], [31-33], [35-45], [49], [51-52], [54-58], [60-64], [66], [70- 81], [84-88], [90-93], [95-103].

The vital part of the effective treatment of chylothorax is the identification of its cause, and the subsequent implementation of the targeted treatment. The analysis of the available literature shows that identifying the etiology of chylothorax is often unsuccessful (12,0 %). However, measures to reduce plural effusion are taken independently of the causal treatment by means of surgery or conservative methods [3], [5].

Most commonly the treatment of chylothorax begins with non-invasive methods, which involve diet modification and pharmacotherapy. The main goal of the nutrition therapy is the reduction in lymph production in order to limit its flow through the thoracic duct, and consequently minimize venous leakage. It is possible to achieve such a result by introducing dietary supplements containing medium chain triglycerides (MCT) or starting the patient on a total parenteral nutrition (TPN) [5], [82], [83]. As much as 33.7 % of children from the reviewed literature was treated with the first of the abovementioned methods [2], [17], [19], [23], [25], [33], [40], [40], [43], [52], [56], [72], [77], [79], [81], [84]–[89]. It is preferred mainly in patients with normal circulatory and respiratory function [5]. MCT diet consists of triglycerides with saturated fatty acid chains of 8 to 12 carbons in length, which are absorbed directly from the portal vein, avoiding lymphatic drainage. Providing an easily accessible energy source is a clear advantage of this method. However, MCT can lead to essential long-chain fatty acid deficiency, as well as changes in glucose metabolism. Moreover, MCT metabolism is carnitinedependent, thus such diet can be potentially dangerous for premature babies, who do not have sufficient ability for carnitine biosynthesis. This can result in partial oxidation of MCT, and subsequently an increased risk of metabolic acidosis [83]. In case of unsuccessful treatment with MCT or in hemodynamically unstable patients with substantial pleural effusion, a prompt implementation of TNP is preferred. TPN, has been used as a first line dietary modification treatment in 35.2% of patients from the reviewed literature [7], [11], [12], [27], [37], [41], [45], [55], [64], [64], [66], [71], [73], [74], [78], [90]–[93]. TPN allows for a faster reduction in pleural effusion [83]. This method is not without its risks either. They include mucosal atrophy of the digestive tract, a decrease in hormone secretion in the digestive tract, and liver dysfunction [94]. Less common methods of nutritional treatment include low-fat diet (2.6 % patients [32], [38], [44], [49], [54], [57], [61], [92], [95], [96]), completely fat-free diet (5,8 % [13], [14], [20], [46], [51], [73], [75], [76], [97], [98]) or in infants – milk with modified fat content (7,5 % [3], [23], [84]).

At the same time, authors of many publications do not provide specific diet modifications (10,9 %) [22], [26], [29], [31], [42], [60], [66], [70], [73], [80], [86], [99], [100].

The lack of clear guidelines regarding diet modifications poses a problem in developing appropriate treatment plans. Dietary modifications are often used interchangeably or synergistically in case of a failure of one of the treatment methods. One of the more common dietary modifications is implementation of first MCT, and then TPN as a second line of treatment (19,6 %) [2], [19], [25], [56], [79], [84]. Occasionally, the authors did not precisely indicate which treatment – MCT or TNP was prescribed [28], [35], [39], [43], [62], [63], [101]–[103].

In case when the nutritional modification fails, pharmacological treatment using somatostatin and its synthetic analogue - octreotide, is implemented. Both substances act via decreasing the mesenteric and portal venous flow, as well as inhibiting the secretion of gastroenteropancreatic peptides and hormones. This, in turn, leads to a decrease in intestinal motility, reduced nutrient absorption from the intestines, and reduced chyle flow through the lymphatic vessels, in addition to a reduction in chyle formation. Research confirms both their effectiveness and safety, even in newborns [5]. Treatment with somatostatin or octreotide has been implemented in more than half of the patients from the reviewed literature, in addition to dietary modifications (56,3%) and it achieved a desired therapeutic effect in 63.2 % of them. [2-3], [11-12], [17], [19-20], [25]–[28], [31]–[33], [37], [39], [41]–[43], [45], [52], [54]–[57], [62]– [64], [66], [70-71], [73], [77]-[80], [84], [86-87], [91-92], [95-96], [98], [103] Due to certain differences in pharmacokinetic properties and route of administration, octreotide is a more popular choice (79,9 % of patients) than somatostatin (10,4 %) [3],[11-12], [17], [19-20], [25]-[27], [31-33], [37], [39], [41]–[43], [45], [52], [54]–[57], [60], [62]–[64], [66], [70-71], [73], [77-80], [84], [86-87], [91-92], [95-96], [98], [103]. It can be administered both intravenously and subcutaneously, while somatostatin can be administered only intravenously. Additionally, the synthetic analogue has a stronger effect and a longer half-life [5]. Still, some authors do not indicate which pharmaceutical has been administered (9,7 %) [2], [28].

In many cases, chylothorax was over-complicated by other clinical issues. In such circumstances, a specific treatment was administered in order to limit the risk of further chylothorax progression and deterioration of patient's clinical status. Sildenafil, which is a phosphodiesterase type 5 (PDE5) inhibitor, increases the concentration of cGMP in the cells of the smooth muscles of the pulmonary vessels, leading to pulmonary vasodilation, which prevents the development of pulmonary hypertension [17], [26], [55]. In the event of chyle infection in the pleural cavity, antibiotic therapy is initiated [17], [41], [66], [75]. Intravenous steroids are also frequently administered in order to reduce inflammation [19], [25], [32], [62], [72], [79], [80], [84], [87], [103]. Antithrombotic prophylaxis, involving heparin – mainly low molecular weight heparin, enoxaparin [71], [72], [95]. Sirolimus is a less commonly used medication [31], [57], [60], [61]. It is used in case of chylothorax accompanied by lymphangioleiomyomatosis. By inhibiting the mTOR pathway, sildenafil prevents deterioration of lung function in patients with this condition.

One of the elements of the conservative treatment for chylothorax is thoracentesis or chest drain, which allows for a quick removal of fluid from the pleural cavity, but most importantly it allows for a confirmation of the pleural effusion diagnosis. Chest drain is continued in case of a severe chylothorax accompanied by respiratory dysfunction and difficulties with lung expansion. In any case, chest drainage results in a significant depletion in the electrolyte, fluid,

protein, fat, immunoglobulin and lymphocyte content. Such losses are particularly dangerous for newborns, as they significantly disrupt the immune system, and thus promote infection [5]. Despite its many hazards, chest drain is used in a large number of patients (76.5 %) with an average duration of 20.9 days. Even though in many cases conservative treatment is effective and produces the desired outcomes (70.4%), in some patients it is not sufficient (29.6%) and another intervention, e.g. surgical, is necessary.

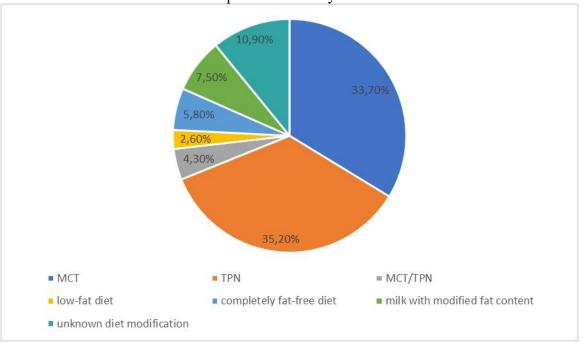

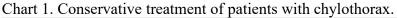

MCT- medium chain triglycerides, TPN- total parenteral nutrition

## 6. Surgical treatment

Methods of surgical treatment were presented in 40 articles and referred to 287 children described in the chart 2 [3], [7], [9-10], [12], [17], [19-20], [26-29], [31-32], [35], [37], [41-42], [50], [52], [54], [56-60], [62], [64], [66], [69-71], [78], [80], [87], [91-93], [95-97].

Surgical treatment needs to be considered if the conservative treatment has failed. Unfortunately, a uniform standard for such treatment has not yet been devised in case of chylothorax in children.

One of the basic surgical procedures for pleural effusion is a thoracic duct ligation (TDL). The site for TDL is typically selected between thoracic vertebrae eight and twelve, just above the aortic hiatus. TDL can be performed in two ways, but a thoracoscopic access provides a safe and effective treatment, while avoiding problems related to a major surgical procedure, such as an open thoracotomy [105]. This procedure was the most common one among the reviewed publications, used in 44.25% of the patients, in 65,35% it proved effective and did not require any further interventions [3], [9-10], [12] [19], [26]–[28], [35], [50], [52], [57], [66], [69], [80], [91-92].

However, in 22.05% of patients treated with TDL, pleurodesis was performed additionally [26], [27], [35], [92]. Pleurodesis involves injection of an obliterating agent into the pleural cavity, producing inflammation. The fibrotic tissue forming between the visceral and parietal pleurae eventually prevents fluid accumulation in the closed pleural space [5]. Pleurodesis was used as a stand-alone therapeutic procedure in 21.25% of patients and 90,16% of them were cured using this method [3], [17], [37], [41], [42], [52], [56], [58], [78], [93].

Among the less common procedures performed together with TDL are: embolization using fibrin glue, coils or lipidol, diaphragmatic fenestration, thermal ablation of the pleura, angioplasty with stent placement, balloon angioplasty, catheter-directed thrombolysis, and pleuroperitoneal shunting (27,56%) [26]–[28], [69].

Another common, minimally invasive procedure is a thoracic duct embolization (TDE). It is a 3-stage procedure consisting of: lymphangiography, percutaneous thoracic duct cannulation, and TD embolization proximally to the leak. Lymphangiography allows to locate the site of the chyle leak, in addition to visualizing the anatomical variant of TD configuration [5]. According to this literature review, TDE has been performed in 23% of patients [3], [7], [20], [26], [27], [32], [54], [59], [96], [97]. This procedure is particularly effective in post-operative, post-traumatic chylothorax, hence its consideration as a first-line treatment is recommended [26]. Among the reviewed publications, polyglycolic acid sheets and fibrin glue were the most common agents used for TDE (33.33%) [27], [54]. Less popular agents were: lipiodol ((27.27%) glue (15,15%) coils with glue (10,60%) and in 13,64% of cases, an agent used for TDE was not specified [3], [7], [20], [26], [32], [59-60], [96-97].

This literature review has shown a high efficacy of surgical treatment (87.11%). Only 8.01% of patients were resistant to the initial treatment and required additional medical interventions, and in 4.88% of patients, the treatments for chylothorax were unsuccessful, resulting in patient's death.

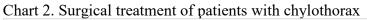

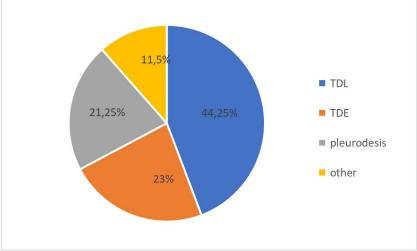

TDL- thoracic duct ligation, TDE- thoracic duct embolization

# 7. Conclusions

The analysis of the gathered literature allows to conclude that iatrogenic factors are the most common cause of chylothorax in children, with cardiothoracic surgeries constituting a large portion. Congenital chylothorax, which can arise during fetal development, is also relatively common.

Pleural effusion most commonly results from infection, heart failure or cancer. Chylothorax most often occurs as a result of a chest trauma or due to a rapture of the thoracic duct during a cardiothoracic surgery. Chylothorax can also be diagnosed during fetal development or in newborns, in which case it is known as congenital chylothorax. Children with genetic conditions, such as trisomy 21, Noonan syndrome or Turner syndrome are more prone to chylothorax due to a disrupted lymph flow, resulting from an impaired development of the lymphatic vessels or their hypoplasia.

Chylothorax therapy typically begins with conservative treatment consisting of nutrition therapy, chest drain, and pharmacotherapy. Diet modification often consists in an

implementation of dietary supplements containing MCT as a first-line of treatment. If this treatment fails or if a child cannot be fed enterally, TPN is introduced.

Chest drain is a standard procedure in case of chylothorax diagnosis, even though it poses a risk of side effects.

Aside from the abovementioned interventions, pharmacotherapy has been implemented in the treatment of more than half of the patients. Among the analyzed cases, octreotide was chosen much more frequently than somatostatin, because of its high efficacy and proven safety in children. Additionally, intravenous glucocorticoids or antibiotics were implemented in order to prevent complications or minimize their possible effects.

In most of the analyzed cases the conservative treatment alone proved sufficient in the management of chylothorax. In case of its failure, surgical treatment was a secondary therapy choice. TDL was the most common surgical procedure that produced the desired outcome in most children, while pleurodesis proved highly successful both as an adjuvant therapy and a stand-alone treatment for chylothorax.

This review demonstrates that the management of chylothorax can be quite complex and highly variable, depending on patient's condition and their response to the previous treatments. Highly effective and uniform treatment plans are difficult to devise, so all therapies should primarily target the original cause of chylothorax.

This literature review regarding chylothorax is based solely on retrospective and case studies, which is its main limitation. Moreover, in some instances, the authors do not provide detailed information regarding children's age or comorbidities, and group the used pharmaceuticals and treatment methods together, making the therapies harder to compare. It is necessary to carry out the prospective studies in order to determine the effectiveness of the individual treatment methods.

#### References

- 1. Efrati O., Barak A.: "Pleural effusions in the pediatric population". Pediatr Rev. 2002; 23 (12): 417-426.
- Lin C., Lin W., Chang J.: "Presentations and management of different causes of chylothorax in children: one medical center's experience". Biomedicine (Taipei). 2017; 7(1): 5.
- 3. Hermon M., Tenner E., Burda G. et al.: "Chylothorax and Chylous-Like Diseases in Children: Clinical Management". Front Pediatr. 2019; 7: 258.
- 4. Tutor J.: "Chylothorax in infants and children". Pediatrics. 2014; 133 (4): 722-733.
- 5. Romanowicz A., Sołtyszewski A., Haponiuk I., et al.: "Chłonkotok u pacjentów z wrodzonymi wadami serca w przebiegu leczenia kardiologicznego i kardiochirurgicznego". Folia Cardiologica. 2018; 13 (4): 359-366.
- 6. Alhawri K., Mcmahon C., Alrih M. et al. "Atrioventricular septal defect and tetralogy of Fallot A single tertiary center experience: A retrospective review". Ann Pediatr Cardiol. 2019; 12(2): 103-109.
- 7. Alomari M., Lillis A., Kerr C. et al. "The Use of Non-ionic Contrast Agent for Lymphangiography and Embolization of the Thoracic Duct". Cardiovasc Intervent Radiol. 2019; 42 (3): 481-483.
- 8. Kato M., Nomura K., Ko Y. et al.: "The use of indocyanine green lymphography for the treatment of postoperative chylothorax with lipiodol lymphangiography in a 2-year-old child". J Pediatr Surg Case Rep. 2017; 23: 46–49.
- 9. Bang J., Kim S., Park C. et al.: "Anatomic variability of the thoracic duct in pediatric patients with complex congenital heart disease". J Thorac Cardiovasc Surg. 2015; 150: 490-496.

- 10. Binsalamah Z., Ibarra C., John R. et al.: "Contemporary midterm outcomes in pediatric patients undergoing vascular ring repair". Ann Thorac Surg. 2020; 109: 566-72.
- Christofe N., Pessotti C., Paiva L., Jatene, I.: "Incidence and Treatment of Chylothorax in Children Undergoing Corrective Surgery for Congenital Heart Diseases". Braz J Cardiovasc Surg. 2017; 32 (5): 390–393.
- Czobor N., Roth G., Prodán Z. et al.: "Chylothorax after pediatric cardiac surgery complicates short-term but not long-term outcomes-a propensity matched analysis". J Thorac Dis. 2017; 9 (8): 2466–2475.
- 13. El Midany A., Mostafa E., Mansour S. et al.: "Bilateral bidirectional Glenn: outcome of off-pump technique". Interact CardioVasc Thorac Surg. 2017; 25: 745–9.
- 14. Fararjeh M., Najm H., Tamimi O.: "Spontaneous resolution of plastic bronchitis in a patient post hemi-Mustard/bidirectional Glenn atrial switch procedure in the doubleswitch operation for congenitally corrected transposition of great arteries after course of Augmentin". J Saudi Heart Assoc. 2015; 27 (1): 54-56.
- Guo Y., Chen J., Xu B. et al.: "Causes and manifestations of chylothorax in children in China: Experience from a children's medical center, 2007-2017". Pediatr Investig. 2018; 2: 8-14.
- Iodice F., Testa G., Averardi M. et al.: "Implantation of a left ventricular assist device as a destination therapy in Duchenne muscular dystrophy patients with end stage cardiac failure: Management and lessons learned". Neuromuscul Disord. 2015; 25: 19-23.
- 17. Kakkar B., Agarwal M., Sehgal A., Govil N.: "Anesthetic considerations for videoassisted thoracoscopic surgery in a child with Glenn shunt for thoracic duct ligation and pleurodesis". Saudi J. Anaesth. 2018; 12: 131-133.
- Kumar T., Balduf K., Boston U., Knott-Craig C.: "Diaphragmatic fenestration for refractory chylothorax after congenital cardiac surgery in infants". J Thorac Cardiovasc Surg.. 2017; 154: 2062-2068.
- 19. Lo Rito M., Al-Radi. O, Saedi A. et al.: "Chylothorax and pleural effusion in contemporary extracardiac fenestrated fontan completion". J Thorac Cardiovasc Surg. 2018; 155: 2069-2077.
- 20. Majdalany B., Saad W., Chick J. et al.: "Pediatric lymphangiography, thoracic duct embolization and thoracic duct disruption: a single-institution experience in 11 children with chylothorax". Pediatr Radiol. 2018; 48: 235-240.
- 21. Martin B., McBrien A., Marchak B. et al.: "Predicting Post-Fontan Length of Stay: The Limits of Measured Variables". Pediatr Cardiol. 2019; 40: 1208-1216.
- 22. Nasser B., Mesned A., Moazamy Y., Kabbani M.: "Horner's syndrome after paediatric cardiac surgery: Case report and review of the literature". Cardiol Young. 2015; 25: 569-572.
- 23. Neumann L., Springer T., Nieschke K. et al.: "ChyloBEST: Chylothorax in Infants and Nutrition with Low-Fat Breast Milk". Pediatr Cardiol. 2020; 41: 108-113.
- Perry T., Bora K., Bakar A. et al..: "Non-surgical Risk Factors for the Development of Chylothorax in Children after Cardiac Surgery-Does Fluid Matter?". Pediatr Cardiol. 2020; 41:194-200.
- 25. Sato N., Sugiura T,. Nagasaki R. et al.: "Effects of tolvaptan on congestive heart failure complicated with chylothorax in a neonate". Pediatr Int. 2015; 57(5): 1020-1022.
- 26. Savla J., Itkin M., Rossano J., Dori Y.: "Post-Operative Chylothorax in Patients With Congenital Heart Disease", J Am Coll Cardiol. 2017; 69 (19): 2410-2422.

- 27. Slater B., Rothenberg S.: "Thoracoscopic Thoracic Duct Ligation for Congenital and Acquired Disease". J Laparoendosc Adv Surg Tech A. 2015; 25 (7): 605-607.
- 28. Talwar S., Das A., Choudhary S., Airan B.: "Diaphragmatic Fenestration for Resistant Pleural Effusions After Univentricular Palliation". World J Pediatr Congenit Heart Surg. 2016; 7 (2): 146-151.
- Weissler J., Cho E., Koltz P. et al.: "Lymphovenous Anastomosis for the Treatment of Chylothorax in Infants: A Novel Microsurgical Approach to a Devastating Problem". Plast. Reconstr. Surg. 2018; 141 (6): 1502-1507.
- Wu C., Wang Y., Pan Z. et al.: "Analysis of the etiology and treatment of chylothorax in 119 pediatric patients in a single clinical center". J Pediatr Surg. 2019; 54 (7): 1293-1297.
- 31. Cho S., Kang S., Lee B., Choi S.: "Chylous Manifestations and Management of Gorham-Stout Syndrome". Korean J Thorac Cardiovasc Surg. 2019; 52 (1): 44-46.
- 32. Dori Y., Smith C., Pinto E. et al.: "Severe Lymphatic Disorder Resolved With MEK Inhibition in a Patient With Noonan Syndrome and SOS1 Mutation". Pediatrics. 2020; 146 (6): e20200167.
- 33. Ebrahimi-Fakhari D., Freiman E., Wojcik M. et al.: "Congenital Chylothorax as the Initial Presentation of PTPN11-Associated Noonan Syndrome". J Pediatr. 2017; 185: 248-248.e1.
- 34. Jha V., Jha A.: "Unusual case of chylothorax with unilateral limb swelling". BMJ Case Rep. 2020; 13: e230379.
- 35. Pham K., Balaguru D., Tammisetti V., et al.: "Multimodality lymphatic imaging of postoperative chylothorax in an infant with Noonan syndrome: a case report". Eur J Med Res. 2020; 25 (1): 55.
- 36. Long A., Bunch K., Knight M. et al.: "BAPS-CASS. One-year outcomes of infants born with congenital diaphragmatic hernia: a national population cohort study". Arch Dis Child Fetal Neonatal Ed. 2019; 104 (6): F643-F647.
- 37. Scottoni F., Fusaro F., Conforti A. et al.: "Pleurodesis with povidone-iodine for refractory chylothorax in newborns: Personal experience and literature review". J Pediatr Surg. 2015; 50 (10): 1722-1725.
- 38. Upadhaya S., Joshi U., Gyawali S. et al.: "A late presenting left-sided congenital diaphragmatic hernia repair complicated by postoperative chylothorax: A case report". Clin Case Rep. 2020; 9 (1): 350-354.
- Zaki S., Krishnamurthy M., Malhotra A.: "Octreotide Use in Neonates: A Case Series". Drugs R D. 2018; 18 (3): 191-198.
- 40. Heiwegen K., van Rooij I., van Heijst A. et al.: "Surgical Complications in Children with CDH: A Multivariate Analysis". World J Surg. 2020; 44 (6): 2042-2048.
- 41. Toczewski K., Rygl M., Dzielendziak A. et al.:"Thoracoscopic repair of congenital isolated H-type tracheoesophageal fistula". J Pediatr Surg. 2021; 56 (8): 1386-1388.
- 42. Silva J., Soares D., Leão M., Santos H.: "Mandibulofacial dysostosis with microcephaly: a syndrome to remember. BMJ Case Rep. 2019; 12 (8): e229831.
- Muniz G., Hidalgo-Campos J., Valdivia-Tapia M. et al.: "Successful Management of Chylothorax With Etilefrine: Case Report in 2 Pediatric Patients". Pediatrics. 2018; 141 (5): e20163309.
- 44. Luciano D., Mitchell J., Fraisse A. et al.: "Kommerell Diverticulum Should Be Removed in Children With Vascular Ring and Aberrant Left Subclavian Artery". Ann Thorac Surg. 2015; 100 (6): 2293-2297.
- 45. Dokumcu Z., Uygun O., Turhan T. et al.: "Two-stage approach in the management of thoracic neuroenteric cyst with spinal extension: thoracoscopic excision following dorsal laminectomy". Childs Nerv Syst. 2015; 31 (2): 185-189.

- 46. Cho S., Kim W., Choi E. et al.: "Surgical Results of Anomalous Origin of One Pulmonary Artery Branch from the Ascending Aorta". Pediatr Cardiol. 2015; 36 (7): 1532-1538.
- 47. Goldstein S., Culbertson N., Garrett D. et al.: "Thymectomy for myasthenia gravis in children: a comparison of open and thoracoscopic approaches". J Pediatr Surg. 2015; 50 (1): 92-97.
- 48. Goussard P., Gie R., Janson J., et al.: "Decompression of enlarged mediastinal lymph nodes due to mycobacterium tuberculosis causing severe airway obstruction in children". Ann Thorac Surg. 2015; 99 (4): 1157-1163.
- 49. Baird C., Prabhu S., Buchmiller T., et al.: "Direct Tracheobronchopexy and Posterior Descending Aortopexy for Severe Left Mainstem Bronchomalacia Associated With Congenital Pulmonary Airway Malformation and Left Circumflex Aortic Arch". Ann Thorac Surg. 2016; 102 (1): e1-e4.
- 50. Hazer S., Aydogdu K., Incekara F. et al: "Pulmonary sequestrations: Issues related to diagnosis, possible complications, and comorbidities". J Clin Anal Med. 2016; 7 (3).
- 51. El Madi A., Irtan S., Sauvat F. et al.: "Long-term results of the transmanubrial osteomuscular-sparing approach for pediatric tumors". Pediatr Blood Cancer. 2017; 64 (10): 10.1002/pbc.26527.
- 52. White M., Bhat R., Greenough A.: "Neonatal Chylothoraces: A 10-Year Experience in a Tertiary Neonatal Referral Centre". Case Rep Pediatr. 2019: 3903598. Published 2019 Mar 13.
- 53. Dewberry L., Wine T., Prager J., et al.: "Thoracoscopic Posterior Tracheopexy Is a Feasible and Effective Treatment for Tracheomalacia". J Laparoendosc Adv Surg Tech A. 2019; 29 (10): 1228-1231.
- 54. Fumino S., Sakai K., Higashi M. et al.: "Advanced surgical strategy for giant mediastinal germ cell tumor in children". J Pediatr Surg Case Rep. 2017; 27: 51-55.
- 55. Malleske D., Yoder B.: "Congenital chylothorax treated with oral sildenafil: a case report and review of the literature". J Perinatol. 2015; 35 (5): 384-386.
- 56. Resch B., Freidl T., Reiterer F.: "Povidone-iodine pleurodesis for congenital chylothorax of the newborn". Arch Dis Child Fetal Neonatal Ed. 2016; 101 (1): F87-F88.
- 57. McCormick A., Rosenberg S., Trier K., Balest A.: "A Case of a Central Conducting Lymphatic Anomaly Responsive to Sirolimus". Pediatrics. 2016; 137 (1). pp. e20152694.
- Bülow L., Lissewski C., Bressel R., et al.: "Hydrops, fetal pleural effusions and chylothorax in three patients with CBL mutations". Am J Med Genet A. 2015; 167A (2): 394-399.
- 59. Pinto E., Dori Y., Smith C. et al.: "Neonatal lymphatic flow disorders: impact of lymphatic imaging and interventions on outcomes". J Perinatol. 2021; 41: 494–501.
- 60. Tanahashi Y., Ozeki M., Kawada H. et al.: "Direct-Puncture Lymphatic Embolization in the Prone Position for Chylothorax Caused by Lymphatic Anomaly". J Vasc Interv Radiol. 2020; 31 (5): 849-852.e1.
- 61. Janssens P., Dekeuleneer V., Van Damme A. et al.: "Angiosarcoma arising from congenital primary lymphedema". Pediatr Dermatol. 2018; 35 (6): e382-e388.
- 62. Aukema S., Ten Brinke G., Timens W. et al.: "A homozygous variant in growth and differentiation factor 2 (GDF2) may cause lymphatic dysplasia with hydrothorax and nonimmune hydrops fetalis". Am J Med Genet A. 2020; 182 (9): 2152-2160.
- 63. Chandran S., Agarwal A., Llanora G., Chua M.: "Necrotising enterocolitis in a newborn infant treated with octreotide for chylous effusion: is octreotide safe?". BMJ Case Rep. 2020; 13 (2): e232062.

- 64. Healy H., Gipson K., Hay S. et al.: "Management and outcomes of congenital chylothorax in the neonatal intensive care unit: A case series". Pediatr Investig. 2017; 1 (1): 21-25.
- 65. Peng Y., Zhong W., He Q. et al.: "Treatment of fetal congenital chylothorax: Report of eight cases at a mainland Chinese medical center". Taiwan J Obstet Gynecol. 2017; 56 (6): 867-869.
- 66. Hua Q., Lin Z., Hu X., Zhao Q.: "Treatment of persistent congenital chylothorax with intrapleural injection of sapylin in infants". Pak J Med Sci. 2016; 32 (5): 1305-1308.
- 67. Lin C., Lin W., Chang J.: "Presentations and management of different causes of chylothorax in children: one medical center's experience". Biomedicine (Taipei). 2017; 7 (1): 5.
- 68. Guo Y., Chen J., Xu B. et al.: "Causes and manifestations of chylothorax in children in China: Experience from a children's medical center, 2007-2017". Pediatr Investig. 2018; 2 (1): 8-14.
- 69. Ramaroli D., Cavarzere P., Cheli M. et al.: "A Child with Early-Onset Gorham-Stout Disease Complicated by Chylothorax: Near-Complete Regression of Bone Lesions with Interferon and Bisphosphonate Treatment". Horm Res Paediatr. 2019; 91 (6): 406-410.
- 70. Hangul M., Kose M., Ozcan A., Unal E.: "Propranolol treatment for chylothorax due to diffuse lymphangiomatosis". Pediatr Blood Cancer. 2019; 66 (5): e27592.
- 71. Kumar T., Subramanian S., Sathanandam S. et al.: "Superior Vena Cava Reconstruction for Treatment of Chylothorax Resulting From Thrombosis of Superior Vena Cava in Young Infants". Ann Thorac Surg. 2015; 100 (4): 1432-1436.
- 72. Rathore V., Bhattacharya D., Pandey J. et al.: "Chylothorax in a Child with Nephrotic Syndrome". Indian J Nephrol. 2020; 30 (1): 32-34.
- 73. Totadri S., Trehan A., Bhattacharya A. et al.: "Chylothorax in children with cancer: A milky predicament". Indian J Cancer. 2017; 54 (4): 691-694.
- 74. Rodrigues A., Romaneli M., Ramos C. et al.: "Bilateral spontaneous chylothorax after severe vomiting in children". Rev Paul Pediatr. 2016; 34 (4): 518-521.
- 75. Wronowski M., Kotowska M., Krenke K., Albrecht P.: "Chylothorax and necrotizing pneumonia as complications of vomiting and cough induced by placement of a gastric tube for enteral nutrition in a 8-year old boy with Crohn's disease". Pediatr Pol. 2017; 92 (4): 450-452.
- 76. Jahn H., Frost J. H., van As A.: "Traumatic chylothorax in a young child: Case report and management". Afr J Emerg Med. 2017; 7 (2): 84-86.
- 77. Kakaje A., Mujahed R., Hamdan O., Hakim J.: "A large epithelioid angiomyolipoma of the kidney in a very young child with idiopathic chylothorax: A diagnostic dilemma". Urol Case Rep. 2019; 28: 101035.
- 78. Long W., Cai B., Deng J. et al.: "Chemical pleurodesis and somatostatin in treating spontaneous chylothorax in pediatric patients: a retrospective analysis and review of the literature". Transl Pediatr. 2020; 9 (4): 551-560.
- 79. Tan R., Witlox R., Hilhorst-Hofstee Y. et al.: "Clinical and molecular characterization of an infant with a tandem duplication and deletion of 19p13". Am J Med Genet A. 2015; 167A (8): 1884-1889.
- 80. Iio K., Soneda K., Shimotakahara A.: "Effective method of evaluating infantile chylothorax". Pediatr Int. 2019; 61 (2): 203-205.
- Briceno-Medina M., Perez M., Zhang J. et al.: "A Case of Bilateral Spontaneous Chylothorax with Respiratory Syncytial Virus Bronchiolitis". Case Rep Pediatr. 2019; 2019: 2853632.

- 82. Soto-Martinez M., Massie J.: "Chylothorax: diagnosis and management in children". Paediatr Respir Rev. 2009; 10 (4): 199-207.
- 83. Alvarez J., Kalache K., Grauel E.: "Management of spontaneous congenital chylothorax: oral medium-chain triglycerides versus total parenteral nutrition" Am J Perinatol. 1999; 16 (8): 415-420.
- 84. DiLauro S., Russell J., McCrindle B. et al: "Growth of cardiac infants with postsurgical chylothorax can be supported using modified fat breast milk with proactive nutrient-enrichment and advancement feeding protocols; an open-label trial". Clin Nutr ESPEN. 2020; 38: 19-27.
- 85. Carter S., van de Hoef D., Temple M. et al.: "Plastic bronchitis: a rare complication of long-term haemodialysis catheter placement in a child". Pediatr Nephrol. 2017; 32 (9): 1635-1638.
- 86. Yin R., Zhang R., Wang J. et al." Effects of somatostatin/octreotide treatment in neonates with congenital chylothorax". Medicine (Baltimore). 2017; 96 (29): e7594
- Tomobe Y., Mizuguchi U., Shimotakahara A. et al.: "Combination Therapy with Etilefrine and Pleurodesis for Refractory Congenital Chylothorax". Biomed Hub. 2020; 5 (3): 907-911.
- Ayuk A., Gray D., Vanker A., Zampoli M.: "Tuberculosis in children presenting with chylothorax - Report of two cases and review of the literature". Respir Med Case Rep. 2019; 27: 100848.
- 89. Rössler J., Saueressig U., Kayser G. et al.: "Personalized Therapy for Generalized Lymphatic Anomaly/Gorham-Stout Disease With a Combination of Sunitinib and Taxol". J Pediatr Hematol Oncol. 2015; 37 (8): e481-e485.
- 90. Wu Y., Li J., Wu C. et al.: "Diagnosis and Surgical Repair for Coarctation of the Aorta With Intracardiac Defects: A Single Center Experience Based on 93 Infants". Front Pediatr. 2020; 8: 49.
- 91. Thatcher A., Yu J., Kuo K.: "High-volume bilateral chylothorax presenting with hypoxemia and shock in a pediatric patient following tracheostomy revision: a case report". J Med Case Reports. 2015; 9: 235.
- 92. Law M., McMahon W., Hock K. et al.: "Balloon Angioplasty for the Treatment of Left Innominate Vein Obstruction Related Chylothorax after Congenital Heart Surgery". Congenit Heart Dis. 2015; 10 (4): E155-E163.
- 93. Long W., Cai B., Liu Y. et al.: "Povidone-iodine chemical pleurodesis in treating spontaneous chylothorax in pediatric patients". Ann Palliat Med. 2020; 9 (3): 1004-1012.
- 94. Agaram N.: "40 Liver Pathology in Systemic Diseases and Diseases of Other Organs" in Practical Hepatic Pathology: A Diagnostic Approach, Saxena R., Ed. Saint Louis: Saunders W.B. 2011; 567-574.
- 95. Spiwak E., Wiesenauer C., Panigrahi A., Raj A.: "Use of Pleuroperitoneal Shunt in Chylothorax Related to Central Line Associated Thrombosis in Sickle Cell Disease". Children (Basel). 2018; 5 (1): 7.
- 96. Kato M., Nomura K., Ko Y. et al.: "The use of indocyanine green lymphography for the treatment of postoperative chylothorax with lipiodol lymphangiography in a 2-year-old child". J Pediatr Surg Case Rep. 2017; 23: 46-49.
- 97. Courtney M., Ayyagari R.: "Idiopathic chylopericardium treated by percutaneous thoracic duct embolization after failed surgical thoracic duct ligation". Pediatr Radiol. 2015; 45 (6): 927-930.
- 98. Irtan S., Brisse H., Minard-Colin V. et al.: "Minimally invasive surgery of neuroblastic tumors in children: Indications depend on anatomical location and image-defined risk factors". Pediatr Blood Cancer. 2015; 62 (2): 257-261.

- 99. Guedes F., Brown R., Torrão-Junior F. et al: "Pediatric peripheral nerve tumors: clinical and surgical aspects". Childs Nerv Syst. 2019; 35 (12): 2289-2297.
- 100. Mehta K., Shinde S., Rego S., Shet A.: "Hepatitis A Associated with Chylothorax: An Uncommon Presentation of a Common Infection". J Trop Pediatr. 2015; 61 (6): 468-473.
- 101. Ichikawa Y., Sato A., Sato K. et al.: "Chylothorax associated with child abuse". Pediatr Int. 2015; 57 (6): 1202-1204.
- 102. Cook S., Ali S., Pracher F., Gautam A.: "Chylothorax complicating central venous access and thoracocentesis in an infant with parapneumonic empyema". J Paediatr Child Health. 2021; 57 (8): 1331-1333.
- 103. Fujino S., Maruyama H., Tsukamoto K. et al.: "Chylothorax Associated with Congenital Complete Atrioventricular Block". AJP Rep. 2020; 10 (4): e403-e407.
- 104. Ellender C., Williams T., Gooi J. et al.: "Management of refractory chylothorax in pulmonary lymphangioleiomyomatosis". Respirol Case Rep. 2015; 3 (2): 72-74.
- 105. Stringel G., Teixeira J.: "Thoracoscopic ligation of the thoracic duct". JSLS. 2000; 4 (3): 239-242.
- 106. Perry T., Bora K., Bakar A. et al.: "Non-surgical Risk Factors for the Development of Chylothorax in Children after Cardiac Surgery-Does Fluid Matter?" Pediatr Cardiol. 2020; 41 (1): 194-200.