Wróbel Grzegorz. Vertebral compression fracture in CT imaging – a case study. Journal of Education, Health and Sport. 2018;8(8):1149-1152. eISNN 2391-8306. DOI http://dx.doi.org/10.5281/zenodo.1438730 http://ojs.ukw.edu.pl/index.php/johs/article/view/6134

The journal has had 7 points in Ministry of Science and Higher Education parametric evaluation. Part B item 1223 (26/01/2017).

1223 Journal of Education, Health and Sport eISSN 2391-8306 7

#### © The Authors 2018;

This article is published with open access at Licensee Open Journal Systems of Kazimierz Wielki University in Bydgoszcz, Poland

Open Access. This article is distributed under the terms of the Creative Commons Attribution Noncommercial License which permits any noncommercial use, distribution, and reproduction in any medium,

provided the original author (s) and source are credited. This is an open access article licensed under the terms of the Creative Commons Attribution Non commercial license Share alike.

(http://creativecommons.org/licenses/by-nc-sa/4.0/) which permits unrestricted, non commercial use, distribution and reproduction in any medium, provided the work is properly cited.

The authors declare that there is no conflict of interests regarding the publication of this paper.

Received: 14.08.2018. Revised: 20.08.2018. Accepted: 31.08.2018.

# Vertebral compression fracture in CT imaging – a case study

Grzegorz Wróbel<sup>1,2</sup>

<sup>1</sup> Department of Anatomy, Faculty of Medicine and Health Sciences, Jan Kochanowski University, Kielce, Poland

<sup>2</sup> Department of Medical Imaging, Holy Cross Cancer Centre, Kielce, Poland

Correspondence: Department of Anatomy, Faculty of Medicine and Health Sciences, Jan Kochanowski University, Al. IX Wieków Kielc 19A, 25-317 Kielce, Poland.

Tel: 413496965. E-mail: grzegorz.wrobel@ujk.edu.pl

### Abstract

Compression fractures of the spine are frequent clinical problems, include damage to the

vertebral bodies, leading to their collapse and reduction in height. A 67-year-old woman with symptoms of constant back pain, especially during standing and walking, the mobility of the spine was limited while lying on the back decreased the feeling of pain. As a result of the study, compression fractures of the three thoracic vertebrae were observed, this concerned Th6, Th8, Th11 vertebral bodies and in the case of the first lumbar vertebrae (L1). A computed tomography (CT) scan allows for the best imaging of bony anatomy and improved assessment of loss of height, retropulsion of fragments into the central canal.

Keywords: vertebral compression fracture, spine, computed tomography

#### 1. Introduction

Compression fractures of the spine are frequent clinical problems, include damage to the vertebral bodies, leading to their collapse and reduction in height. The most dangerous are falls in a sitting position (e.g. from a chair) that lead to excessive backbone and compression of the spine and, as a consequence, a compression fracture in which the vertebral body deforms, taking on a wedge shape. Due to the rich innervation of the spinal cord, the consequence of a compression fracture is severe pain that occurs at the time of injury. In cases of significant damage to the vertebral body, it may fragment, which may travel to the lumen of the spinal canal and thus constrict and damage the nervous structures. Factors leading to compression fractures: advanced age, osteoporosis, severe trauma (fall from the height, communication injury), metastases to the spine. X-ray and CT are the most commonly used imaging tests in the diagnosis of this fracture [1-4].

### 2. Case presentation

A 67-year-old woman with symptoms of constant back pain, especially during standing and walking, the mobility of the spine was limited while lying on the back decreased the feeling of pain. The patient underwent computed tomography (CT) examination. For diagnostic imaging was used the SOMATOM Definition AS (Siemens) and analyzed with SYNGO Multi-Modality CT Workstation (Siemens). As a result of the study, compression fractures of the three thoracic vertebrae were observed, this concerned T6, T8, T11 vertebral bodies and in the case of the first lumbar vertebrae (L1) (Figure 1).

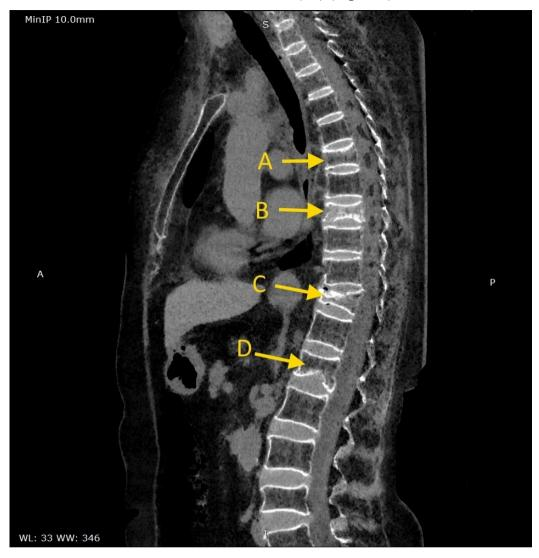

Figure 1. The CT scan (image with sagittal reconstruction in maximum intensity projection) detects deformation of the vertebrae resulting from compression fracture (yellow arrow):

A – T6, B – T8, C – T11, D – L1.

## 3. Discussion

Compression fractures most often occur in the lower thoracic spine (Th10-Th12) and the initial lumbar spine (L1-L2). Vertebral fractures are directly correlated with increasing age and incidence of osteoporosis [5]. The rate of vertebral fractures increases from an annual incidence of 0.9% and prevalence of 5%–10% among middle-aged women in their 50s to 60s, to an incidence of 1.7% and prevalence of greater than 30% among those 80 years and older [6]. A computed tomography (CT) scan allows for the best imaging of bony anatomy and improved assessment of loss of height, retropulsion of fragments into the central canal.

Vertebral fracture is associated with reduced overall quality of life mainly through back pain, reduced physical capability, perceived poor general health. The most common treatments for a thoracic compression fracture are: pain medications, decreasing activity, and bracing. In rare cases, surgery may also be necessary. Quick and correct diagnosis and a fixed treatment plan can effectively influence the process of treatment of spinal compression fractures, and the patient can return to the desired life activities [7-12].

# References

- 1. Panda A, Das CJ, Baruah U. Imaging of vertebral fractures. Indian Journal of Endocrinology and Metabolism. 2014;18(3):295-303. doi:10.4103/2230-8210.131140.
- 2. Dewar C. Diagnosis and treatment of vertebral compression fractures. Radiol Technol. 2015; 86(3):301-20.
- 3. Brown DB, et al. Correlation Between Preprocedural MRI findings and Clinical Outcomes in the Treatment of Chronic Symptomatic Vertebral CompressionFractures with Percutaneous Vertebroplasty. Am J Roentgenol 2005;184(6): 1951-1955.
- 4. Nevitt MC, Cummings SR, Stone KL, et al. Risk factors for a first-incident radiographic vertebral fracture in women > or = 65 years of age: the study of osteoporotic fractures. J Bone Miner Res. 2005;20(1):131–140
- 5. Melton LJ, 3rd, Lane AW, Cooper C, Eastell R, O'Fallon WM, Riggs BL. Prevalence and incidence of vertebral deformities. Osteoporos Int. 1993;3(3):113–119
- 6. Wong CC, Mc Girt MJ. Vertebral compression fractures: a review of current management and multimodal therapy. Journal of Multidisciplinary Healthcare. 2013;6:205-214. doi:10.2147/JMDH.S31659.
- 7. Old JL and M Calvert. Vertebral Compression Fractures in the Elderly. American Family Phylician 2004;69:111-117.
- 8. Mazanec DJ, et al. Vertebral compression fractures: Manage aggressively to prevent sequelae. Cleveland Clinic Journal of Medicine 2003; 70(2): 147-156.
- 9. Tanner SB. Back Pain, Vertebroplasty, and Kyphoplasty: Treatment of Osteoporotic Vertebral Compression Fractures. Bulletin on the Rheumatic Diseases 2005; 52(2).
- 10. Mathis JM, et al. Percutaneous Vertebroplasty: A Developing Standard of Care for Vertebral Compression Fractures. Am J Neuroradiol 2001;22:373-381.
- Evans AJ, et al. Vertebral Compression Fractures: Pain Reduction and Improvement in Functional Mobility after Percutaneous Polymethylmethacrylate Vertebroplasty -Retrospective Report of 245 Cases. Radiology 2003;226:366-388.
- 12. Phillips FM, et al. Early Radiographic and Clinical Results of Balloon Kyphoplasty for the treatment of Osteoporotic Vertebral Compression Fractures. Spine 2003; 28(19):2260-2265.