

Publication status: Preprint has been published in a journal as an article
DOI of the published article: Not informed

Acute ischemic stroke in a patient with COVID-19

Carla Franco Costa Lima, Jorge Luis Bezerra Holanda, Mariana Santos Leite Pessoa, Pablo Picasso de Araújo Coimbra

<https://doi.org/10.1590/0004-282X20200057>

Submitted on: 2020-06-17

Posted on: 2020-06-18 (version 1)

(YYYY-MM-DD)

10.1590/0004-282X20200057

Neurological Image

Acute ischemic stroke in a patient with COVID-19

Acidente vascular cerebral isquêmico agudo em paciente com COVID-19

Carla Franco Costa LIMA¹ 0000-0002-7749-3398

Jorge Luis Bezerra HOLANDA¹ 0000-0001-9334-6411

Mariana Santos Leite PESSOA¹ 0000-0003-3495-0779

Pablo Picasso de Araújo COIMBRA¹ 0000-0002-7849-9054

¹Hospital Geral de Fortaleza, Departamento de Radiologia, Fortaleza CE, Brasil.

Correspondence: Mariana Santos Leite Pessoa; E-mail: marianaleite170@gmail.com

Conflict of interest: There is no conflict of interest to declare.

Received on May 14, 2020; Received in its final form on May 26, 2020; Accepted on May 29, 2020.

Coronavirus disease 2019 (COVID-19) seems to be associated with a strong thrombotic tendency, due to different mechanisms still unknown¹, which may predispose to arterial and venous thrombosis^{1,2,3}. However, risk estimates for these complications are still preliminary¹.

We report a case of an 89-year-old female patient admitted to the emergency room of a tertiary hospital with right hemiparesis, aphasia, and dysarthria. Cranial computed tomography (CT) (Figs. 1,2) and cranial CT angiography (Fig. 3) showed findings suggestive of acute ischemic stroke in the area of the left middle cerebral artery. The patient declared having flu-like symptoms for about two weeks, and chest CT findings were suggestive of viral infection (Fig. 4). The rapid test was performed, and the result was positive for SARS-CoV-2.



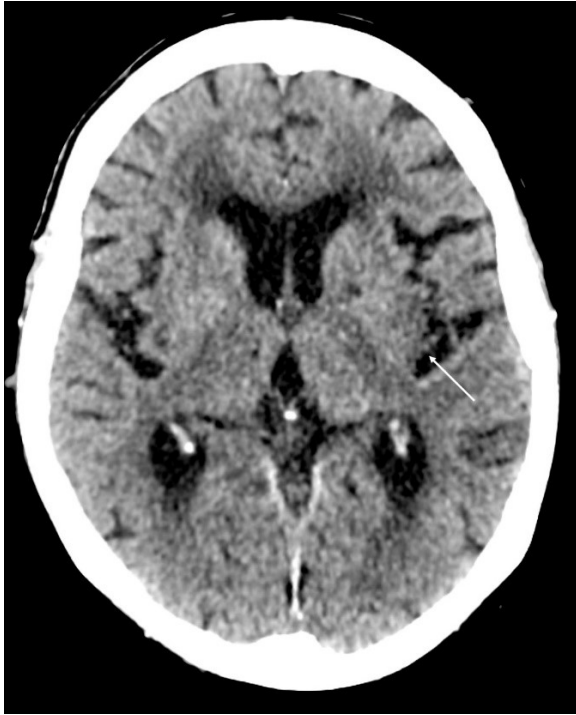

Figure 1. Axial image of cranial computed tomography showing an area of cortico-subcortical hypoattenuation with loss of white-gray differentiation in the left insular region (arrow).

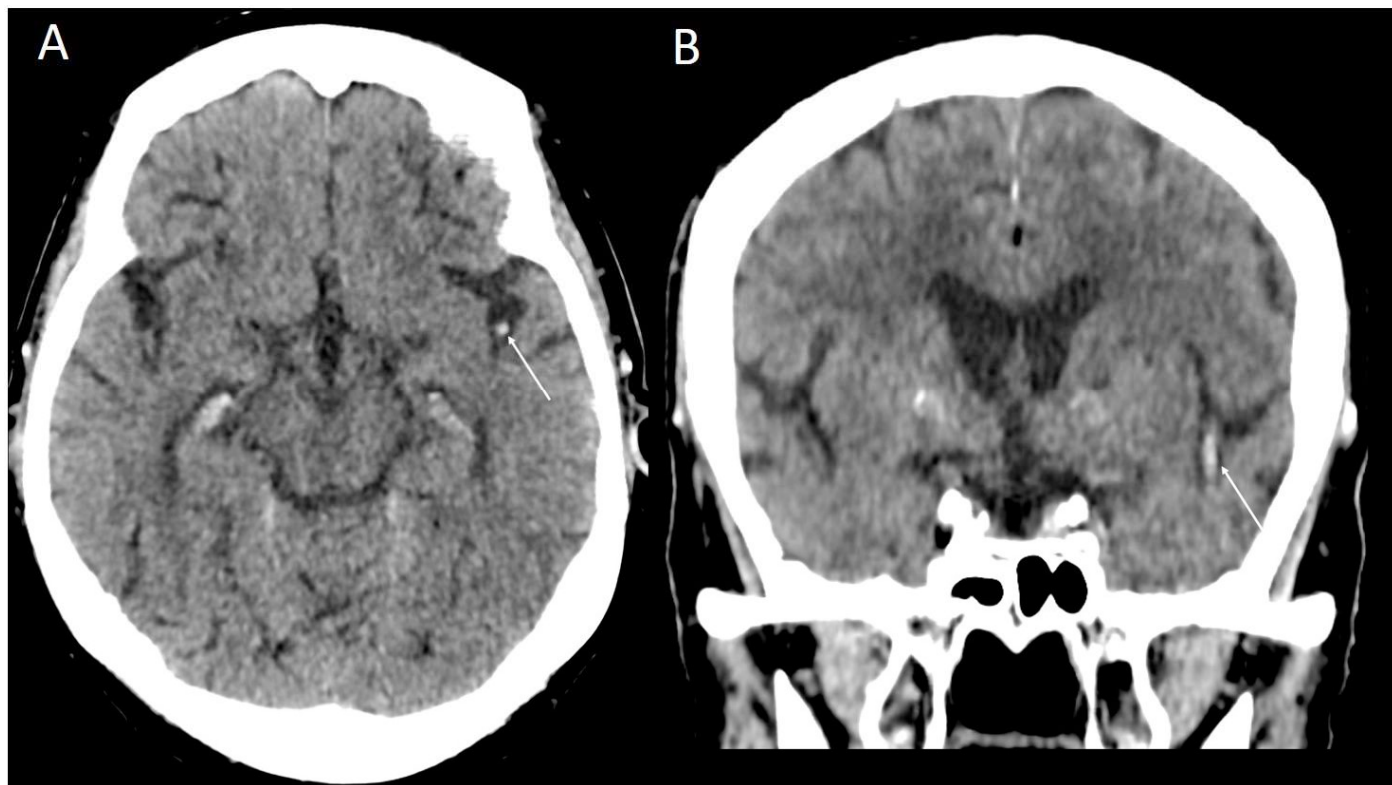

Figure 2. Axial (A) and coronal (B) images of cranial computed tomography compatible with hyperdensity in the left middle cerebral artery (arrows).

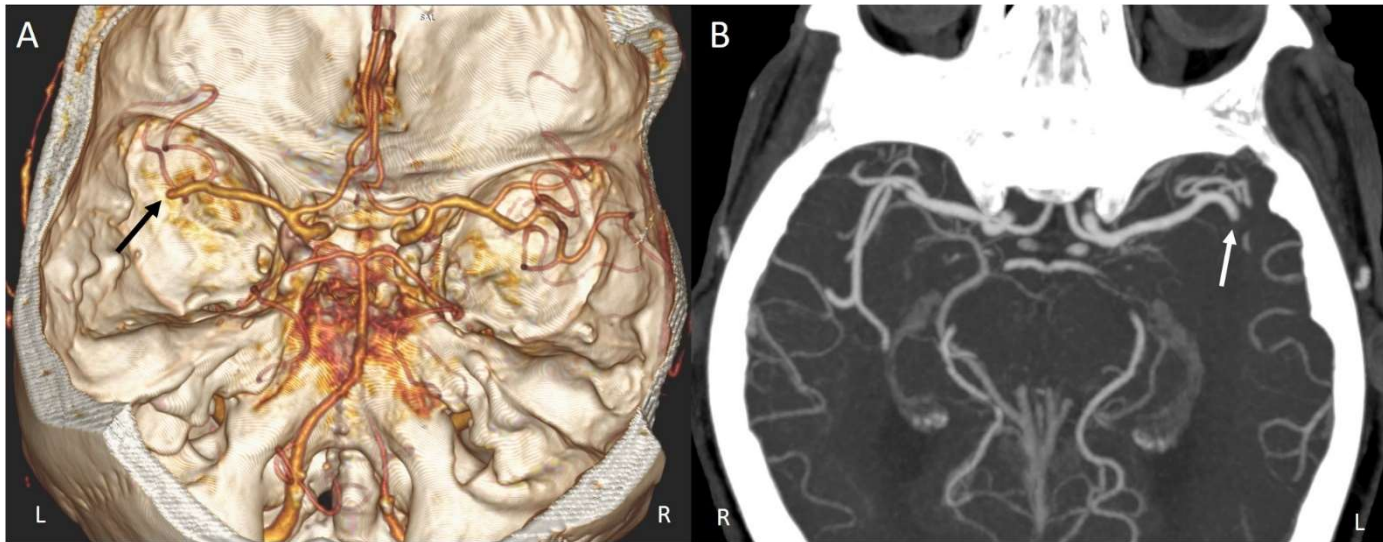

Figure 3. Cranial computed tomography angiography images in 3D volume rendering reconstruction (A) and axial maximum intensity projection reconstruction (B) showing interruption of contrast flow in the M2 segment of the left middle cerebral artery (arrows).



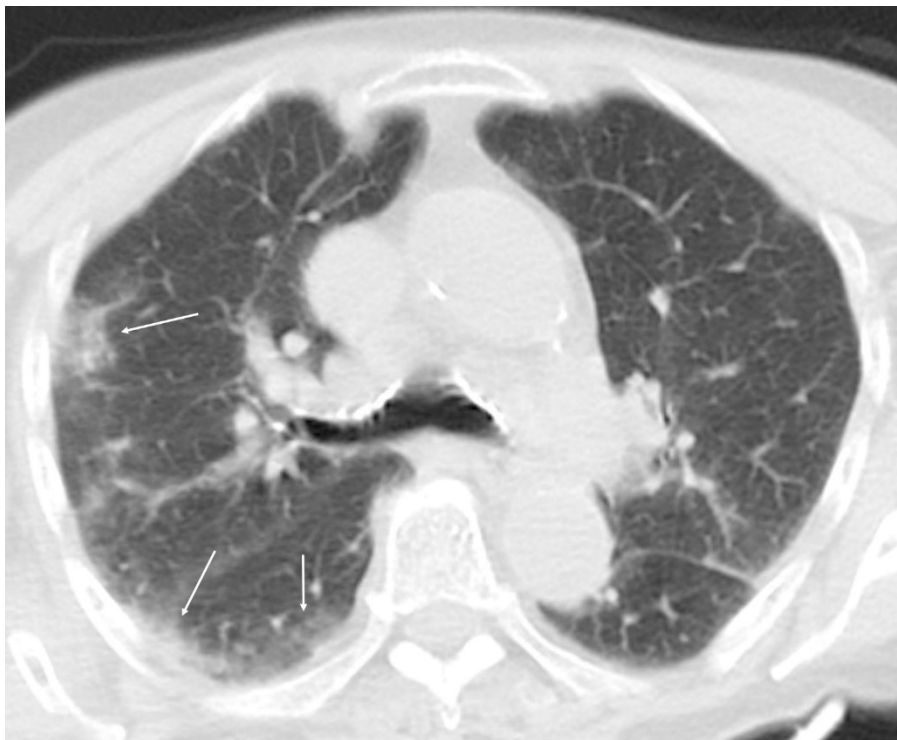

Figure 4. Axial tomography image of the chest with lung window demonstrating peripheral opacity with ground-glass attenuation in the right lung (arrows).

REFERENCES

1. Klok FA, Kruij MJHA, van der Meer NJM, Arbous MS, Gommers DAMPJ, Kant KM, et al. Incidence of thrombotic complications in critically ill ICU patients with COVID-19. *Thromb Res.* 2020 Jul;191:145-7. <https://doi.org/10.1016/j.thromres.2020.04.013>
2. Cui S, Chen S, Li X, Liu S, Wang F. Prevalence of venous thromboembolism in patients with severe novel coronavirus pneumonia. *J Thromb Haemost.* 2020 Jun;18(6):1421-4. <https://doi.org/10.1111/jth.14830>
3. Bikdeli B, Madhavan MV, Jimenez D, Chuich T, Dreyfus I, Driggin E, et al. COVID-19 and thrombotic or thromboembolic disease: implications for prevention, antithrombotic therapy, and follow-up. *J Am Coll Cardiol.* 2020 Apr. [Epub ahead of print]. <https://doi.org/10.1016/j.jacc.2020.04.031>

This preprint was submitted under the following conditions:

- The authors declare that they are aware that they are solely responsible for the content of the preprint and that the deposit in SciELO Preprints does not mean any commitment on the part of SciELO, except its preservation and dissemination.
- The authors declare that the necessary Terms of Free and Informed Consent of participants or patients in the research were obtained and are described in the manuscript, when applicable.
- The authors declare that the preparation of the manuscript followed the ethical norms of scientific communication.
- The authors declare that the data, applications, and other content underlying the manuscript are referenced.
- The deposited manuscript is in PDF format.
- The authors declare that the research that originated the manuscript followed good ethical practices and that the necessary approvals from research ethics committees, when applicable, are described in the manuscript.
- The authors declare that once a manuscript is posted on the SciELO Preprints server, it can only be taken down on request to the SciELO Preprints server Editorial Secretariat, who will post a retraction notice in its place.
- The authors agree that the approved manuscript will be made available under a [Creative Commons CC-BY](#) license.
- The submitting author declares that the contributions of all authors and conflict of interest statement are included explicitly and in specific sections of the manuscript.
- The authors declare that the manuscript was not deposited and/or previously made available on another preprint server or published by a journal.
- If the manuscript is being reviewed or being prepared for publishing but not yet published by a journal, the authors declare that they have received authorization from the journal to make this deposit.
- The submitting author declares that all authors of the manuscript agree with the submission to SciELO Preprints.