

Single Large Institution Experience with Neck Imaging Reporting and Data System (NI-RADS) 3 Surveillance Computed Tomography: Incidence, Biopsy Rate, and Predictive Performance in Mucosal Head and Neck Squamous Cell Carcinoma (SCC)

Dharti Patel, MS2, Jolee Nguyen, Kinsey Lano, MS4, Ethan Wang, MS3, C. Dave Fuller, MD, PhD, Amy C Moreno, MD, Jason M. Johnson, MD
The University of Texas MD Anderson Cancer Center

THE UNIVERSITY OF TEXAS

MDAnderson

Cancer Center

Making Cancer History®

## Introduction

Category

• NI-RADS is a radiology reporting system for head and neck cancer surveillance. Imaging findings with high suspicion for recurrence are assigned Category 3 and biopsied if clinically indicated.

**Linked Recommendations** 

NI-RADS 1	No evidence of recurrence
NI-RADS 2	Low suspicion for recurrence (ill-defined, only mild or moderate FDG uptake)
NI-RADS 3	High suspicion for recurrence (discrete, new or enlarging, intense FDG uptake)
NI-RADS 4	Known or established recurrence (pathologically proven, clinical, or radiographic progression)

- The purpose of the study is to determine the incidence of recurrent lesions and the positive predictive value of NI-RADS 3 in a large single-institution population of patients with mucosal based H&N SCC.
- Five prior published studies that analyzed the PPV of NIRADS 3 had an average population size of 28 patients and tended towards heterogeneous H&N cancer populations with some including cutaneous malignancies.

# Methods

- Neck CTs reported with NI-RADS between March 2018 and June 2023 were reviewed to identify patients undergoing surveillance for mucosal SCC assigned NI-RADS 3.
- Cancer recurrence was defined by either a positive pathology with biopsy or treatment of clinically determined recurrence. Cancer recurrence was then established by electronic medical record review.

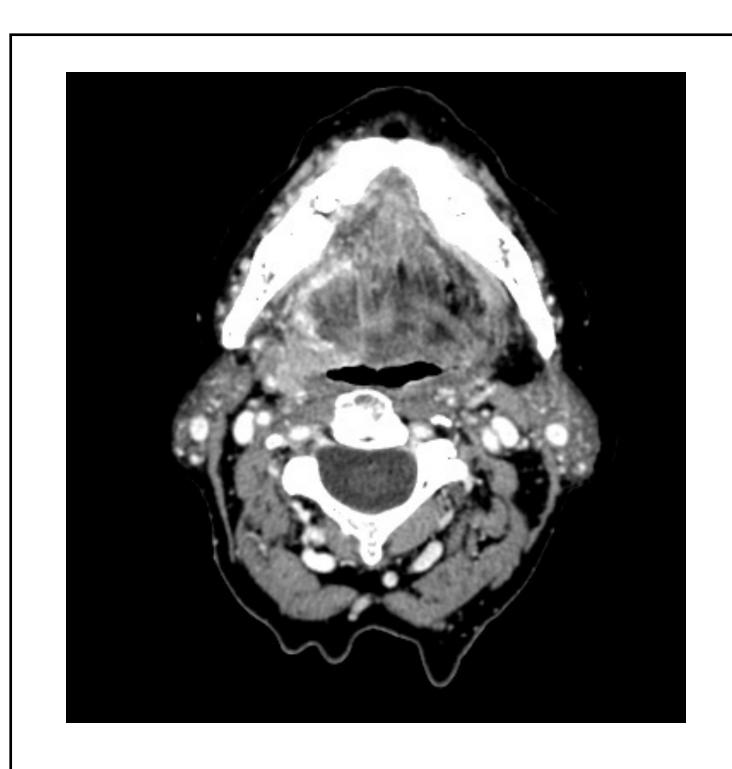

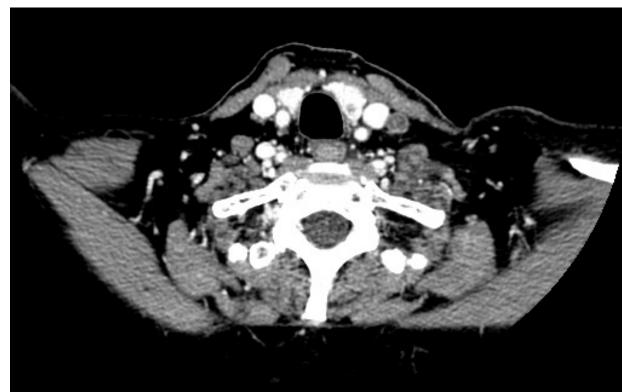

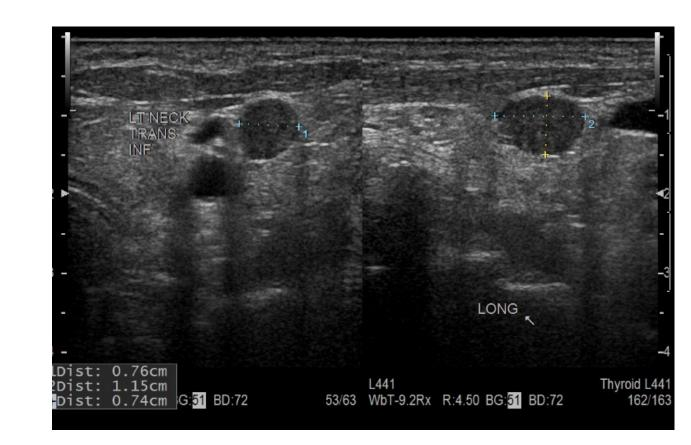

Fig 1. The first two images depict post-treatment CT scans that were classified as NIRADS 3 for high suspicion of recurrence due to new or enlarging lesions with intense FDG uptake. The last image is a diagnostic ultrasound depicting a cervical lymph node in transverse and long axis views.

Post chemoradiation assessement

Was a PET scan performed following the NIRAD 3?

Three to six month imaging and clinical follow-up

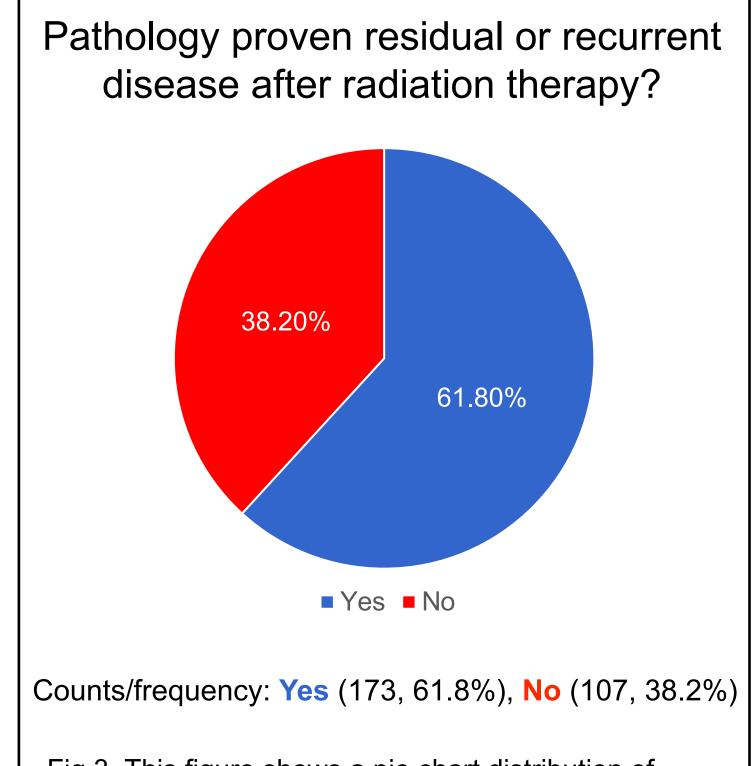

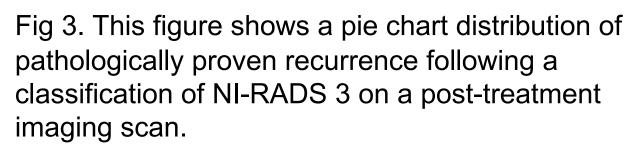

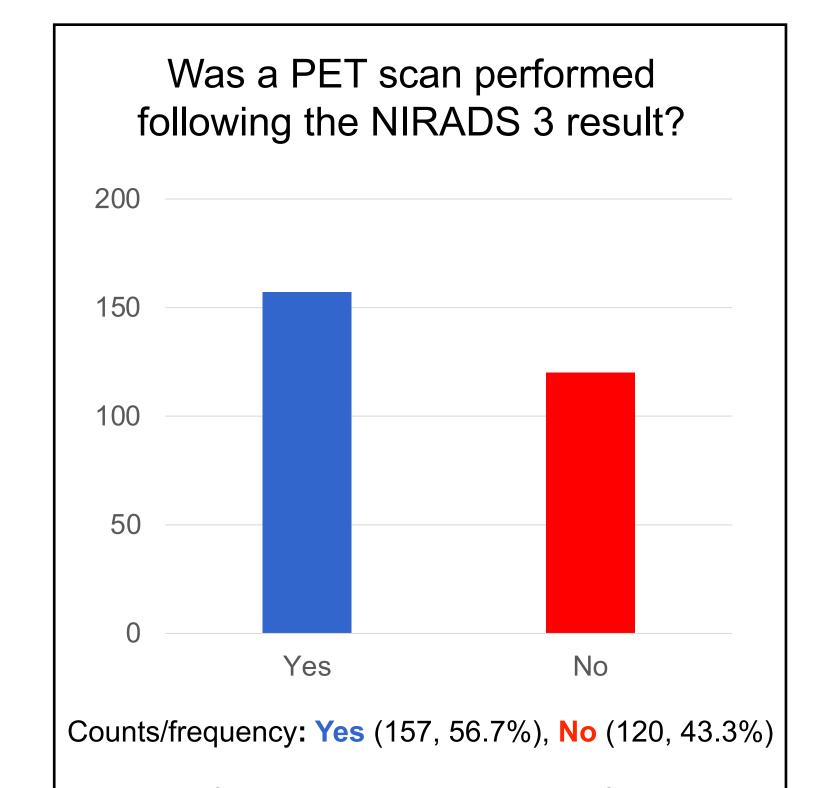

Fig 4. The figure displays the distribution of patients that obtained a PET scan following a NI-RADS 3 classification post-radiation treatment.

O No

within 90 days but prior to any surgery

#### Section 2 Length of follow-up between end of radiation and last 449 View equation surveillance date. Yes Pathology proven residual or recurrent disease after radiation O No therapy? Date of pathologic recurrence following radiation 07-12-2022 Today M-D-Y Length of time between end of radiation and date of first 112 View equation pathologic recurrence. (days) Yes

Fig 2. An example of the data collected for the post-chemoradiation REDCap survey using a patient's electronic medical record.

### Results

- During the study period, 13,150 neck CTs were reported with NI-RADS, of which 400 (3.0%) CTs obtained in 313 patients (232 male, 81 female, mean age 66.3 years) formed the study cohort.
- 277 (88.5%) received treatment with definitive chemoradiation therapy. FDG PET/CT following the CT NI-RADS 3, but before biopsy, was performed in 81 (26%) of patients.
- Confirmed locoregional recurrence was identified in 169 cases (60.8%) with an additional seven cases treated as clinically determined recurrence.

#### Conclusions

- The incidence of NI-RADS 3 lesions in our cohort is 3%.
- The overall positive predictive value of NI-RADS 3 for recurrent SCC was 61% which was similar to prior smaller studies (mean = 64.2%).
- The incidence of NI-RADS 3 in our study population is smaller than previously reported, but still represented a substantial likelihood of recurrence supporting prior smaller studies.
- Differences in incidence of NI-RADS 3 may be related to the more homogeneous study population.
- This large-sample study demonstrates the utility of NI-RADS 3 classification and suggests the need for further research.

#### References

- 1) Abdelrahman, A.S., Ashour, M.M.M. & Abdelaziz, T.T. Predictive value of neck imaging reporting and data system (NIRADS) in CECT/CEMRI of laryngeal and oral cavity squamous cell carcinoma. *Egypt J Radiol Nucl Med* **51**, 241 (2020). https://doi.org/10.1186/s43055-020-00366-0
- 2) Goenka, A., Morris, L. G., Rao, S. S., Wolden, S. L., Wong, R. J., Kraus, D. H., Ohri, N., Setton, J., Lok, B. H., Riaz, N., Mychalczak, B. R., Schoder, H., Ganly, I., Shah, J. P., Pfister, D. G., Zelefsky, M. J., & Lee, N. Y. (2013). Long-term regional control in the observed neck following definitive chemoradiation for node-positive oropharyngeal squamous cell cancer. *International journal of cancer*, 133(5), 1214–1221. https://doi.org/10.1002/ijc.28120
- 3) Krieger, D. A., Hudgins, P. A., Nayak, G. K., Baugnon, K. L., Corey, A. S., Patel, M. R., Beitler, J. J., Saba, N. F., Liu, Y., & Aiken, A. H. (2017). Initial Performance of NI-RADS to Predict Residual or Recurrent Head and Neck Squamous Cell Carcinoma. *AJNR. American journal of neuroradiology*, 38(6), 1193–1199. https://doi.org/10.3174/ajnr.A5157
- 4) Ong, S. C., Schöder, H., Lee, N. Y., Patel, S. G., Carlson, D., Fury, M., Pfister, D. G., Shah, J. P., Larson, S. M., & Kraus, D. H. (2008). Clinical utility of 18F-FDG PET/CT in assessing the neck after concurrent chemoradiotherapy for Locoregional advanced head and neck cancer. *Journal of nuclear medicine : official publication, Society of Nuclear Medicine*, 49(4), 532–540.
- 5) Sanders, J. G., Smith, K. G., Jameson, M. B., de Groot, C., & White, J. (2012). Persistent neck disease after chemoradiation for head and neck squamous cell carcinoma. *The Journal of laryngology and otology*, *126*(11), 1121–1126. https://doi.org/10.1017/S0022215112002009

https://doi.org/10.2967/jnumed.107.044792