# **UROGENITAL**



# Accuracy of fractal analysis and PI-RADS assessment of prostate magnetic resonance imaging for prediction of cancer grade groups: a clinical validation study

Florian Michallek<sup>1</sup> · Henkjan Huisman<sup>2</sup> · Bernd Hamm<sup>1</sup> · Sefer Elezkurtaj<sup>3</sup> · Andreas Maxeiner<sup>4</sup> · Marc Dewey<sup>1</sup>

Received: 17 May 2021 / Revised: 19 August 2021 / Accepted: 20 September 2021 / Published online: 18 December 2021 © The Author(s) 2021, corrected publication 2022

#### **Abstract**

**Objectives** Multiparametric MRI with Prostate Imaging Reporting and Data System (PI-RADS) assessment is sensitive but not specific for detecting clinically significant prostate cancer. This study validates the diagnostic accuracy of the recently suggested fractal dimension (FD) of perfusion for detecting clinically significant cancer.

**Materials and methods** Routine clinical MR imaging data, acquired at 3 T without an endorectal coil including dynamic contrast-enhanced sequences, of 72 prostate cancer foci in 64 patients were analyzed. In-bore MRI-guided biopsy with International Society of Urological Pathology (ISUP) grading served as reference standard. Previously established FD cutoffs for predicting tumor grade were compared to measurements of the apparent diffusion coefficient (25th percentile, ADC<sub>25</sub>) and PI-RADS assessment with and without inclusion of the FD as separate criterion.

**Results** Fractal analysis allowed prediction of ISUP grade groups 1 to 4 but not 5, with high agreement to the reference standard ( $\kappa_{FD}$ =0.88 [CI: 0.79–0.98]). Integrating fractal analysis into PI-RADS allowed a strong improvement in specificity and overall accuracy while maintaining high sensitivity for significant cancer detection (ISUP>1; PI-RADS alone: sensitivity=96%, specificity=20%, area under the receiver operating curve [AUC]=0.65; versus PI-RADS with fractal analysis: sensitivity=95%, specificity=88%, AUC=0.92, p<0.001). ADC<sub>25</sub> only differentiated low-grade group 1 from pooled higher-grade groups 2–5 ( $\kappa_{ADC}$ =0.36 [CI: 0.12–0.59]). Importantly, fractal analysis was significantly more reliable than ADC<sub>25</sub> in predicting non-significant and clinically significant cancer (AUC<sub>FD</sub>=0.96 versus AUC<sub>ADC</sub>=0.75, p<0.001). Diagnostic accuracy was not significantly affected by zone location.

**Conclusions** Fractal analysis is accurate in noninvasively predicting tumor grades in prostate cancer and adds independent information when implemented into PI-RADS assessment. This opens the opportunity to individually adjust biopsy priority and method in individual patients.

# **Key Points**

- Fractal analysis of perfusion is accurate in noninvasively predicting tumor grades in prostate cancer using dynamic contrast-enhanced sequences ( $\kappa_{FD} = 0.88$ ).
- Including the fractal dimension into PI-RADS as a separate criterion improved specificity (from 20 to 88%) and overall accuracy (AUC from 0.86 to 0.96) while maintaining high sensitivity (96% versus 95%) for predicting clinically significant cancer.
- Fractal analysis was significantly more reliable than ADC<sub>25</sub> in predicting clinically significant cancer (AUC<sub>FD</sub>=0.96 versus AUC<sub>ADC</sub>=0.75).

Keywords Prostatic neoplasms · Neoplasm grading · Perfusion · Fractals · Multiparametric magnetic resonance imaging

Andreas Maxeiner and Marc Dewey contributed equally to this work.

- Florian Michallek florian.michallek@charite.de
- Department of Radiology, Charité Universitätsmedizin Berlin, corporate member of Freie Universität Berlin and Humboldt- Universität zu Berlin, Charitéplatz 1, 10117 Berlin, Germany
- Department of Radiology, Radboud University Nijmegen Medical Centre, Nijmegen, Netherlands
- Institute of Pathology, Charité Universitätsmedizin Berlin, corporate member of Freie Universität Berlin and Humboldt- Universität zu Berlin, Berlin, Germany
- Department of Urology, Charité Universitätsmedizin Berlin, corporate member of Freie Universität Berlin and Humboldt- Universität zu Berlin, Berlin, Germany



#### **Abbreviations**

DCE Dynamic contrast-enhanced

FD Fractal dimension

ISUP International Society of Urological Pathology

mpMRI Multiparametric MRI PCa Prostate carcinoma

# Introduction

The grading of prostate cancer (PCa) is highly important for its clinical management and further prognosis. The standard diagnostic pathway still includes a digital rectal examination and prostate-specific antigen (PSA) levels. If suspicious, a consecutive biopsy is performed with histological grading based on the Gleason grading system [1, 2] and modifications by the International Society of Urological Pathology (ISUP) and WHO through introduction of the five ISUP grade groups [3–5]. Importantly, patients with ISUP grade group 1 lesions, or group 2 lesions with a low percentage (< 10%) of Gleason score 4, can be considered for active surveillance [6].

According to the literature, some biomarkers such as the prostate health index (PHI), the prostate cancer gene 3 (PCA3), or the four kallikrein (4 K) showed additive value in discriminating between aggressive and non-aggressive tumors and ISUP grade groups, respectively [7]. However, upfront multiparametric magnetic resonance imaging (mpMRI) at 3 T has good sensitivity and negative predictive value in detecting prostate cancer [8-10], including the transitional zone [11], and is implemented according to the Prostate Imaging Reporting and Data System version 2.1 (PI-RADS v2.1) [12]. Tracer kinetic parameters obtained from perfusion MRI [13] as well as the apparent diffusion coefficient (ADC) have shown some relation to tumor aggressiveness [14, 15]. However, no method allows noninvasive tumor grade prediction with clinically adequate accuracy.

PCa can be separated into a tumor core compartment and a tumor margin. Angiogenesis in PCa mainly occurs in the margin, and the newly formed blood vessels show a more chaotic and dynamic organization compared to the more stabilized vasculature in the tumor core [16]. Thus, the organization of blood vessels in the margin and the resulting perfusion pattern might allow conclusions to be drawn on the degree of tumor differentiation. Branching patterns of the vascular tree are a multi-scale phenomenon and are known to have a fractal structure. Fractal geometry is a fundamental principle of biological structure and function with scale invariance as a pivotal characteristic. Perfusion, as a physiological process, features a fractal organization, which can be assessed by applying fractal analysis to images acquired by radiological and nuclear

medicine imaging methods [17, 18]. Fractal analysis yields the fractal dimension (FD) as a quantitative measure of geometrical roughness or chaos (Fig. 1).

Both vascularity and perfusion characteristics of prostate cancer have been under debate in the past. Histological hypovascularity with a reduced microvascular density of cancer foci in comparison to non-cancerous prostate tissue has been suggested, depending on the employed counting methods [19]. Moreover, the role of dynamic contrast-enhanced (DCE) imaging is currently of minor priority for clinical management with a trend toward noncontrast biparametric protocols [20]. However, a common radiological observation is the often moderate to high affinity to contrast agent of cancer lesions especially in the early arterial phase, which indicates a comparatively low microvascular resistance. This observation—both visually and quantitatively by perfusion parameters, e.g., Ktrans [13]—has not been sufficiently consistent to justify DCE as a major PI-RADS criterion. However, it is conceivable that angiogenesis and perfusion, for being hallmarks of cancer, still hold important biological information and that the conventional methods of analysis simply do not provide sufficient insight. As we observed previously [21], perfusion chaos—which is quantified by fractal analysis unveils information on the underlying vascular structure and can be related to tumor dedifferentiation. Therefore, we suggest fractal analysis as an alternative approach to perfusion imaging to access information that is implied in DCE sequences but has not yet been adequately assessed.

This study sought to validate the potential of previously established quantitative FD thresholds for their clinical application in routine MRI using an openly available dataset with in-bore MRI-guided biopsy as reference. We evaluated the implementation of fractal analysis into PI-RADS assessment as a separate criterion to examine its additional value in an integrated imaging workup for PCa detection and characterization and compared its performance with ADC measurements for peripheral and transitional-zone PCa.

# **Materials and methods**

# **Patients and imaging dataset**

In collaboration with Radboud University investigators, we retrospectively analyzed the testing cohort of the publicly available imaging dataset from the PROSTATEx2 challenge [21–23], which included clinical MRI examinations and nonpublicly revealed histological grading results. The original PROSTATEx2 challenge data were collected from a consecutive series of routine patients undergoing mpMRI due to clinical suspicion of prostate cancer with elevated PSA levels (>4 ng/ml) or abnormal digital rectal



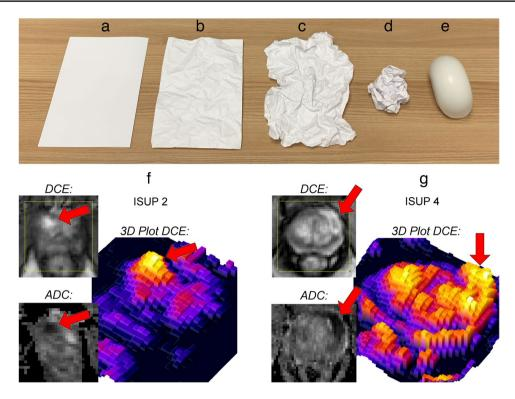

Fig. 1 Significance of the fractal dimension (FD). The FD can be interpreted as a measure of complexity or chaos. Consider a sheet of paper, which is a two-dimensional object when neglecting its thickness (a). When the sheet is crumpled up, it occupies a certain volume and its geometrical complexity, or chaos, increases according to how much it is crumpled (b-d), representing an object with an FD between 2 and 3, until it becomes a three-dimensional object (e). Consequently, the dimensionality of the sheet, or its FD, exceeds its topological dimension of 2 (a) and is capped by the embedding dimension of 3 (e) with the actual value being somewhere in between. In this example, the FD measures the amount of crumpling, which represents a chaotic structural alteration. Two objects with a similar FD do not necessarily resemble each other. Rather, the FD can be considered a descriptor of the object's geometrical complexity. In medical imaging, data can be represented in topologically twodimensional grayscale images as in F and G, depicting a timepoint of dynamic contrast-enhanced (DCE)-MRI sequences with a prostate

cancer focus (arrows, F: ISUP grade group=2, G: group=4) and the corresponding apparent diffusion coefficient (25th percentile, ADC<sub>25</sub>) map for correlation. These images can be interpreted as textures or terrain maps with intensity representing the texture's height, as visualized in the colored 3D plots. Thus, such images can be assigned a topological dimension of 2 and an embedding dimension of 3, similar to the crumpled sheet of paper. An intensity distribution with a high spatial correlation, i.e., small amount of chaos or a well-defined transition, tends toward integer FD values (near 2.0 or 3.0), whereas randomly distributed intensity variations tend toward an FD of 2.5. The tumor margin in F (FD=2.262, ISUP grade group=2) is less chaotic than that in G (FD=2.421, ISUP grade group=4), which is reflected by the respective FD and can also be appraised visually in 3D. Because the FD integrates heterogeneity with spatial adjacency and correlation of signal intensity, fractal analysis constitutes a meaningful measure to quantify biological chaos in medical imaging

examination findings. No restrictions on prior biopsies were imposed. In our retrospective study, we included all patients from the PROSTATEx2 dataset with malignant histology in at least one of the reported lesions and excluded any patients in whom malignancy was not histologically proven. To enable a separate analysis of PCa in the transitional zone, an eligible subgroup was identified which additionally featured patients from the training cohort. The dataset was openly published under the Creative Commons Attribution 3.0 Unported License. The ISUP grade groups were determined from in-bore MRI-guided biopsy and served as reference standard. The location of PCa foci is available in terms of image coordinates to ensure consistency in lesion identification. Details of the imaging protocol are provided

in the original dataset publication [21] and are summarized in Table 1. In brief, two different 3-T MRI scanners from the same manufacturer were used, and the imaging protocol included T2-weighted, proton density-weighted, dynamic contrast-enhanced (DCE), and diffusion-weighted imaging (DWI) with ADC mapping. DCE images were acquired with a 3D turbo flash gradient echo sequence (in-plane resolution of around 1.5 mm, 4 mm slice thickness, 3.5 s temporal resolution) with intravenous administration of a gadolinium-based contrast agent. Direct, in-bore endorectal biopsies were performed with as many cores as deemed necessary by the number of lesions detected on mpMRI. Typically, two cores per suspicious lesion were sampled and the procedure usually took around 45–60 min. Histological analysis was



Table 1 Magnetic resonance imaging protocol

Parameter	T1-weighted DCE sequence	T2-weighted sequence	Diffusion-weighted imaging	Apparent diffusion coefficient			
Field strength (all sequences)	3 T						
Coil (all sequences)	Pelvic phased-array coil without endorectal coil						
Fat suppression	No						
Pulse sequence	3D turbo flash gradient echo	2D turbo spin echo	Single-shot echo-planar imaging (three directions)	Secondary calculation			
Orientations	Axial	Axial, sagittal, coronal	Axial	Axial			
Resolution (mm)	1.5×1.5	~0.5×0.5	2×2	$2\times2$			
Slice thickness (mm)	4	3.6	3.6	3.6			
Field of view (mm)	192×192	$180 \times 180 - 192 \times 192$	168×256	168×256			
Temporal resolution	Every 3.5 s for 2:40 min	n.a	n.a	n.a			
b values (s/mm <sup>2</sup> )	n.a	n.a	Measured: 50, 400, 800 calculated: 1400	n.a			

DCE dynamic contrast enhanced, n.a. not applicable

performed by an experienced (> 20 years) uropathologist. Data used in this research were obtained from The Cancer Imaging Archive (TCIA) sponsored by the international society for optics and photonics (SPIE), National Cancer Institute/National Institutes of Health (NCI/NIH), American Association of Physicists in Medicine (AAPM), and Radboud University [24].

# Fractal analysis

The FD, as the quantitative result of fractal analysis, constitutes a meaningful measure of biological chaos. An illustrative explanation can be found in Fig. 1, and a comprehensive review of fractal analysis of perfusion imaging is provided by Michallek and Dewey [17]. As both the anatomical vascular structure and function are fractal, the phenotype of the perfusion pattern depends on the underlying vascular tree and its architecture is scale-invariant. Therefore, changes in the FD of the perfusion pattern directly convert to changes in the vascular tree. To quantify the chaos of the perfusion pattern, fractal analysis was applied to DCE-MRI sequences. The local FD was calculated [25] based on the fractal blanket dimension [26], which evaluates feature propagation over multiple scales. This can be realized in terms of a blanket that is molded to the texture. The blanket is iteratively raised from the texture thereby losing detail. The FD can be obtained from quantifying the loss of detail as a function of distance between the iteratively raised blanket and the original texture. A bi-logarithmic linear regression of observed feature against scale is performed with the slope determining the FD. A visual introduction to fractal analysis and its significance is shown in Fig. 1 with an example of a crumpled sheet of paper and prostate MRI texture. From the whole DCE time series, we extracted the maximum FD of the tumor margin, which was subjected to statistical analysis. Typically, the maximum FD is achieved during the early phase of contrast enhancement, which is hypothesized to reflect differences in vascular architecture between hyperperfused tumor tissue and adjacent tissue. This study validates the FD cutoffs for individual ISUP grade groups as established in [21]. The analysis was performed by one reader (6 years of experience in urogenital imaging and prostate MRI) and was repeated in a subcohort of 50 lesions by an independent senior reader with > 15 years of experience in urogenital imaging and prostate MRI to assess interreader variability. Moreover, the junior reader repeated analysis of 25 lesions to assess intrareader variability.

# **Image processing**

The analysis procedure consisted of preprocessing, calculation of local FD maps, definition of the region of interest (ROI), and evaluation of fractal analysis results. During preprocessing, intensity was linearly calibrated according to the signal intensity of the internal obturator muscle before and after contrast administration. Image noise was estimated from the standard deviation of the pre-contrast signal intensity of the internal obturator muscle, and a bilateral filter was applied [27]. A paramedian slice location in relation to the tumor center was selected to obtain a preferably large depiction of the hypervascularized part of the tumor margin. From this slice location, two-dimensional maps of the local FD were calculated from the DCE image sequence for each point in time using a 3×3 pixel kernel. To evaluate the results of fractal analysis, a region of interest (ROI) was segmented containing the tumor margin, which was defined as the interface region between the hyperperfused part of the tumor and the adjacent tumor harboring prostate tissue. Segmentation was performed in



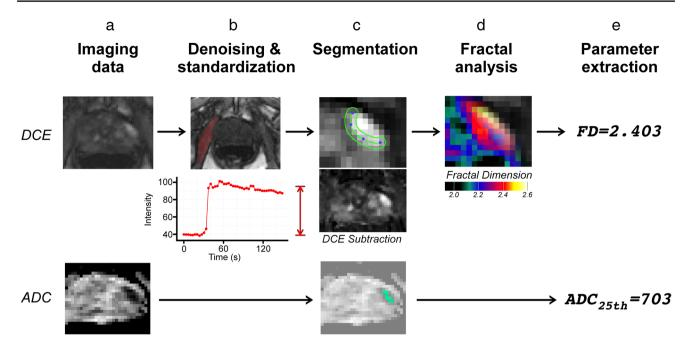

Fig. 2 Image processing pipeline. The cancer foci have been visually correlated on all multiparametric sequences including the dynamic contrast-enhanced (DCE) sequence, ADC maps, T2-weighted (T2w) sequence, and diffusion-weighted images (DWI and T2w not shown) (a). A denoising and intensity standardization scheme was applied to the DCE images, which includes intensity measurement in the internal obturator muscle (dark red ROI and diagram) with extraction of the mean and standard deviation in unenhanced and contrast-enhanced phases (b). Subsequently for fractal analysis, the tumor margin on DCE images was segmented in a standardized, semi-

automatic manner to comprise the hyperperfused tumor periphery in adjacency to surrounding prostate tissue. Any peripheral tumor parts with contact to the prostate capsule was not included in the segmentation due to missing adjacent prostate tissue. For ADC measurements, the hotspot with the lowest ADC values was segmented (c). For DCE images, fractal analysis yields maps of fractal dimension (FD)(d). Finally, FD and ADC<sub>25</sub> (25th percentile), were extracted and subjected to statistical analysis (e). In this example, an ISUP grade group 4 tumor is shown, which was correctly predicted by FD=2.403. ADC<sub>25</sub> was  $703 \times 10^{-6}$  mm²/s

a standardized, semi-automatic manner by fitting a serpentine-like region with a fixed width of 3 mm to the border of the hyperperfused tumor part as illustrated in Fig. 2. The respective ROI was defined in the DCE images and propagated to the local FD map at each point in time. The mean FD of the ROI was calculated and plotted over time with the ROI being adjusted in case of motion artifacts. The highest mean FD in the time sequence gives the maximum geometrical complexity of the perfusion pattern, which constitutes the pathophysiological relevance of the FD and was subjected to statistical analysis.

### **ADC** measurement

In addition to fractal analysis, the apparent diffusion coefficient (ADC) was measured for each PCa lesion. A free-hand drawing tool was used to place regions of interest (ROIs) comprising the core of the tumor lesion with the lowest ADC and avoiding partial volume at the PCa border. No preprocessing other than segmentation was applied to ADC images. We performed ADC measurements by

delineating the tumor region with the most marked diffusion restriction, i.e., the hotspot with the lowest ADC value, and we extracted the 25th percentile (ADC<sub>25</sub>, expressed as  $10^{-6}$  mm<sup>2</sup>/s). An example delineation is shown in Fig. 2 (bottom row). We opted for this approach due to growing evidence that measuring lower percentiles of ADC in those hotspots improves correlation with tumor grade [21, 28–30]. The process is depicted in Fig. 2.

# PI-RADS v2.1 assessment

PI-RADS v2.1 assessment [12] was performed for each PCa lesion by an experienced reader (> 20 years experience in genitourinary imaging and prostate MRI), who was blinded to ISUP grading, fractal analysis results, and quantitative ADC<sub>25</sub> measurements.

### **Statistical analysis**

Descriptive statistics and linear modeling were used to evaluate the correlation of FD, or ADC<sub>25</sub>, with ISUP grade groups. The Kruskal–Wallis test and pairwise group



comparisons using the Mann-Whitney U test were performed to evaluate groupwise differences. Diagnostic accuracy was analyzed in terms of sensitivity and specificity. Moreover, agreement of FD, or ADC25, with ISUP grade groups was evaluated using quadratic-weighted kappa-statistics as in [23]. Receiver operating characteristics (ROC) analysis with area under the curve (AUC) calculation and cutoff determination by maximizing Youden's J were performed for ADC<sub>25</sub>. Subgroup analysis of transitional-zone PCa was performed in a similar manner including a groupwise comparison with nontransitional-zone PCa using the Kruskal-Wallis test. Inter- and intrareader variability were assessed in terms of agreement using Cohen's  $\kappa$  and Bland–Altman analysis. A level of  $p \le 0.05$  was considered statistically significant, and adjusted p values with Bonferroni correction (where appropriate) are reported. The STARD guidelines were adhered to. Statistical analysis was performed with R (v3.4.1; 30 June 2017, R Foundation for Statistical Computing).

# Results

# **Patient cohort**

The patient cohort included 64 patients of the PROSTATEx2 challenge [23] with a total of 72 PCa lesions. The included patients had a median age of 66 years (range: 48–77 years), a median PSA level of 14 ng/ml (interquartile range: 12.5 ng/ml), and median lesion size of 18 mm (range: 8–36 mm). ISUP grade group distribution was as follows: ISUP 1 n=23, ISUP 2 n=26, ISUP 3 n=9, ISUP 4 n=8, and ISUP 5 n=6. Fractal analysis was successfully performed in all lesions with a processing time of approx. 10 min per lesion (including denoising, intensity standardization, semi-automatic lesion segmentation, fractal analysis with generation of FD maps, and assessment of fractal analysis results). Examples are depicted in Fig. 3.

# Fractal analysis

FD thresholds previously established in [21] were used in this study and are compiled in Table 2. Boxplots of FD and ADC<sub>25</sub> for ISUP grade groups are shown in Fig. 4(a and b). Significant differences in FD were found for all pairwise grade group comparisons (p < 0.005), except for the highest ISUP grade groups (group 4 [n = 8], versus 5 [n = 6]). The previously established FD cutoffs showed very good performance (sensitivities, specificities, and confidence intervals given in Table 2), and FD was linearly correlated with grade group ( $r^2 = 0.840$ , p < 0.001). Inter- and intrareader variability analysis showed high agreement (interreader  $\kappa = 0.89$ , CI: 0.82-0.95; intrareader  $\kappa = 0.96$ , CI: 0.91-1.0) without

substantial bias (interreader: 0.02, intrareader: 0.001) and acceptable limits of agreement (interreader: -0.03 to 0.06, intrareader: -0.01 to 0.02).

#### PI-RADS v2.1 assessment

Using PI-RADS alone, assessment category  $\geq$  4 alone was highly sensitive (96%, CI: 91–99%) but not specific (20%, CI: 11–33%) for detecting clinically significant PCA. Implementing the FD as an independent criterion to PI-RADS assessment, sensitivity was maintained (95%, CI: 90–98%) while significantly improving on specificity (88%, CI: 77–95%) and AUC (PI-RADS with FD AUC = 0.92, CI: 0.87–0.96, vs. PI-RADS alone AUC = 0.65, CI: 0.57–0.73, p < 0.001; Fig. 4(c)).

# **Comparison with ADC measurements**

ADC<sub>25</sub> showed a moderate linear correlation ( $r^2 = 0.253$ , p < 0.001) and a moderate performance for differentiating ISUP grade group 1 versus pooled groups 2–5 only (AUC ADC = 0.75, CI: 0.68–0.83), but no significant differences between the other grade groups.

Agreement with ISUP grade groups was higher for fractal analysis than for ADC<sub>25</sub> with quadratic-weighted kappa values  $\kappa_{\rm FD} = 0.88$  (CI: 0.79–0.98) for FD in a multi-class prediction (individual groups 1–5) and  $\kappa_{\rm ADC} = 0.36$  (CI: 0.12–0.59) for ADC<sub>25</sub> in single-class prediction of group 1 versus groups 2–5 (only significantly different comparison for ADC<sub>25</sub>).

# Transitional-zone subgroup analysis

For subgroup analysis of transitional-zone PCa, the 16 patients from the PROSTATEx2 dataset were supplemented by 14 eligible patients from the testing cohort in the PROSTATEX dataset, yielding 30 patients with 30 transitional-zone PCa foci. Results of this group analysis are summarized in Fig. 5. Importantly, no significant differences were found between transitional and peripheral zone PCa (*p* ranging from 0.06 to 0.77).

# **Discussion**

Fractal analysis of perfusion MRI showed clinically reasonable performance for noninvasively differentiating low-, intermediate-, and high-grade prostate cancer (corresponding to ISUP grade groups 1–4) and significantly improved specificity of PI-RADS assessment for detecting clinically significant cancer. Previously established FD thresholds for the different ISUP grade groups seem to be readily applicable in a clinical context when using DCE-MRI sequences.



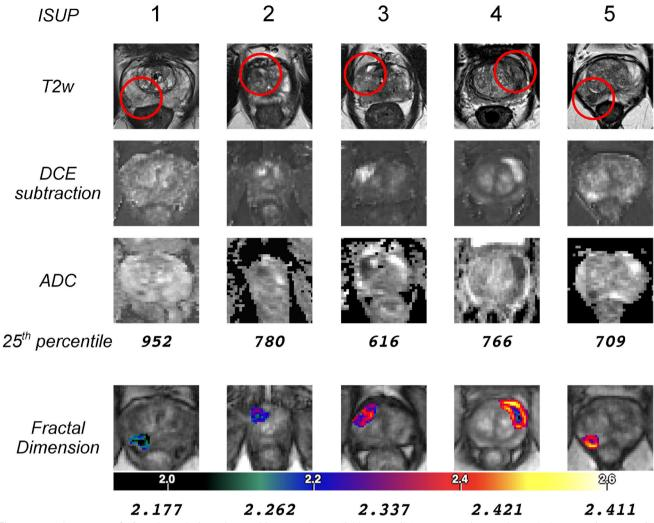

**Fig. 3** Example cases of fractal analysis. The multiparametric sequences (T2-weighted, T2w; dynamic contrast-enhanced, DCE; apparent diffusion coefficient, ADC) are shown with the fractal dimension (FD) map of the tumor. The quantitative values for ADC<sub>25</sub>

(25th percentile) or FD are given underneath the respective row. DCE subtraction depicts a phase during early first-pass and was standardized by baseline signal intensity

Table 2 Evaluation of diagnostic performance of fractal analysis and apparent diffusion coefficient (25th percentile, ADC<sub>25</sub>) measurement using previously established cutoffs for fractal dimension (FD). Relative and absolute sensitivity and specificity for prediction of pooled ISUP grade groups are given with 95% confidence intervals (CI, in brackets). Sensitivity was defined as the fraction of correctly predicted lesions in the higher-grade group pool. The ADC<sub>25</sub> cutoff is given in units of  $10^{-6}$  mm<sup>2</sup>/s and has been established in this study

Pooled ISUP grade group comparison	AUC	Cutoff	Sensitivity	Specificity	К
Fractal dimension					0.88 (CI: 0.79–0.98)
1 versus 2–5	0.96 (CI: 0.93–0.99)	2.20	100% (CI: 93–100%) 49/49	91% (CI: 72–99%) 21/23	
1–2 versus 3–5	0.99 (CI: 0.98–1.0)	2.31	83% (CI: 61–95%) 19/23	98% (CI: 89–100%) 48/49	
1–3 versus 4–5	0.98 (CI: 0.96–1.0)	2.40	79% CI: 49–95%) 11/14	100% (CI: 94–100%) 58/58	
Apparent diffusion c	0.36 (CI: 0.12-0.59)				
1 versus 2–5	0.75 (CI: 0.68–0.83)	905	86% (CI: 73–94%) 42/49	48% (CI: 27–69%) 11/23	

κ quadratic-weighted kappa statistic



Fig. 4 Results of the clinical validation. (a) Fractal dimension (FD) and (b) apparent diffusion coefficient (25th percentile, ADC<sub>25</sub>) against the ISUP grade group. ADC<sub>25</sub> values are expressed as  $10^{-6}$  mm<sup>2</sup>/s. (c) Receiver operating characteristic curves (ROC) with area under the curve (AUC) in the discovery cohort. Different ROC curves are shown: PI-RADS alone and in combination with FD to differentiate clinically significant and non-significant cancer lesions; FD to differentiate lesions in dichotomized pooled ISUP grade groups; ADC25 to differentiate clinically significant and non-significant lesions. p < 0.005; \*p < 0.001; n.s.,not significant; n, sample size per group; 25th-25th percentile; ISUP grade group 1-Gleason score ≤6; group 2—Gleason score 3+4=7; group 3— Gleason score 4+3=7; group 4—Gleason score 4+4=8; 3+5=8; 5+3=8; group 5— Gleason scores 9-10

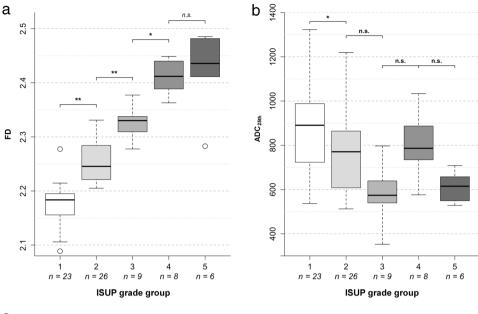

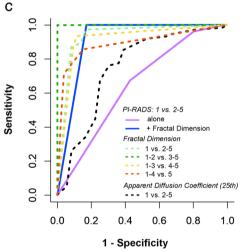

Fig. 5 Results of the subgroup analysis per prostate carcinoma (PCa) location for fractal analysis (a) and apparent diffusion coefficient measurement (25th percentile, ADC<sub>25</sub>) (b). Intra-group analysis did not show significant differences by focus location for FD (a) and minor differences for ISUP grade group 4 in ADC<sub>25</sub> measurement (b), which might be interpreted as outliers with n=2 for transitional-zone group 4 PCa. FD—fractal dimension, ADC<sub>25</sub>—25th percentile of apparent diffusion coefficient in 10<sup>-6</sup> mm<sup>2</sup>/s, TZ—transitional zone

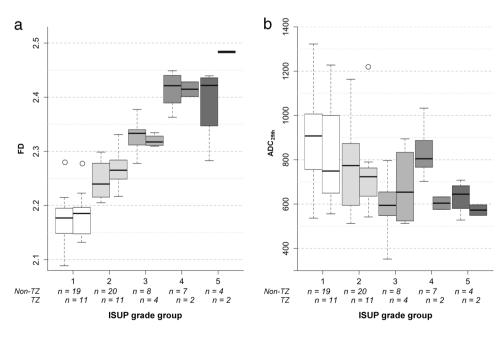



Fractal analysis was robust regardless of the anatomic prostate zone in which the PCa focus was localized and had comparable diagnostic performance in a subgroup analysis of transitional-zone PCa. Additionally, our results indicate that fractal analysis might be more accurate than ADC<sub>25</sub> measurement for tumor grade prediction.

Both the vascularity and the perfusion characteristics of prostate cancer have been debated in the past, and the role of DCE imaging is currently of minor priority for clinical management. However, a common radiological observation is the often moderate to high affinity to contrast agent of cancer lesions especially in the early arterial phase, which indicates a comparatively low microvascular resistance. This observation—both visually and quantitatively by perfusion parameters, e.g., Ktrans—has not been sufficiently consistent to justify DCE as a major PI-RADS criterion. However, it is conceivable that angiogenesis and perfusion, for being hallmarks of cancer, still hold important biological information and that the conventional methods of analysis do not provide sufficient insight. This was a major motivation for our study. As we observed previously [21], perfusion chaos—which is quantified by fractal analysis—unveils information on the underlying vascular structure and can be related to tumor dedifferentiation. Therefore, we suggest fractal analysis as an alternative approach to perfusion imaging to access the information being implied in DCE sequences but having not yet been adequately assessed by conventional methods. In light of existing clinical prostate imaging protocols, our findings suggest that DCE-MRI sequences have added value for comprehensive pathophysiological analysis of perfusion patterns.

There are several clinical circumstances in which fractal analysis of DCE sequences might improve clinical management of patients with prostate cancer: In the subpopulation of patients with equivocal likelihood of clinically significant cancer and PI-RADS 3 lesions, fractal analysis might non-invasively help to decide on biopsy priority and method as well as assignment to active surveillance. Moreover, fractal analysis might constitute a parameter of progression in patients under active surveillance. In high-risk patients with PI-RADS 4 and 5 lesions, fractal analysis might allow differentiation of high-grade cancer, thus streamlining clinical management. Another potential application could be treatment monitoring in patients undergoing radiotherapy or prostate embolization.

# Angiogenesis in prostate cancer

Angiogenesis plays an important role in the development of PCa [31]. Especially in the tumor margin, development of new blood vessels is highly dynamic and results in a chaotic architecture, while a more orderly vascular pattern is observed in the tumor center [16, 32]. This phenomenon has

been related to pericyte density, which was found to be lower in the tumor margin and results in an immature and chaotic phenotype, which is more pronounced in tumors with higher Gleason scores [33]. The relevance of angiogenesis and perfusion for tumor development and its correlation with the tumor grade has been shown in various studies of contrast kinetic parameters [13, 34-36] and microvascular architecture [32, 37–39]. Moreover, vascular morphology has been identified as an independent predictor of clinical outcome due to its relevance for tumor progression and metastatic potential [36]. In this study, we investigated the perfusion pattern in the tumor margin using fractal analysis, which can quantify the chaos of perfusion patterns and relate it to the underlying vascular structure. Thereby, fractal analysis captures and integrates architectural alterations of vessel morphology [40-42], tumor-specific peculiarities such as vasculogenic mimicry [43], tissue composition, and tumor sparsity [44, 45] as well as differences in vascularization between tumor and normal prostate tissue [46].

# Pathophysiological implications of fractal analysis

The FD was continuously distributed across ISUP grade groups 1 to 4, which might reflect a continuously increasing vascular dedifferentiation with increasing tumor grade but not the discrete boundaries separating individual grade groups. The Gleason grading system has traditionally been used for clinical decision-making and constitutes a decent estimator of the patient's prognosis. However, along with the emergence of more elaborate imaging techniques and clinical evidence of the diagnostic performance of multiparametric MRI [8, 9] in conjunction with the recently published PI-RADS version 2.1 [12], a pathophysiologically comprehensive method for prediction of tumor grade has become desirable. Despite an ongoing trend toward evershorter imaging protocols [47], no reliable method has been clinically implemented to noninvasively predict PCa aggressiveness. Measuring ADC, especially lower percentiles, has been suggested as a method to differentiate low-grade PCa, i.e., ISUP grade group 1, from intermediate- and high-grade PCa, i.e., grade groups 2–5, and the diagnostic performance of ADC<sub>25</sub> measurement in our study confirms earlier results [14, 15, 21, 28–30, 48]. Our results indicate that  $ADC_{25}$  is inferior to fractal analysis of perfusion, which, in addition to better differentiation of indolent from significant cancer, allows accurate stratification of individual PCa foci according to their histological grade based on apparently pathognomonic perfusion patterns. This finding gains relevance in light of the WHO's recent recommendation to pathologists to report the fraction of Gleason grade 4 and to consider reporting of the Gleason grade 5 fraction [5]. On the one hand, the precise characterization of intermediate-grade lesions has important prognostic implications [49–51]. On



the other hand, patients with ISUP grade group 2 lesions and a low Gleason grade 4 fraction might be eligible for active surveillance [6].

# Use of contrast agent

Our preprocessing scheme, specifically the individual denoising and intensity standardization protocols, enables us to dynamically account for individual differences in noise and contrast. Therefore, the contrast agent dose is not expected to introduce a major bias. This aspect is relevant when implementing a low-contrast dose protocol as by He et al. [52]. Moreover, it might be possible to abbreviate the DCE-MRI protocol to only capture the first-pass phase, during which the peak FD was usually found. Abbreviating the DCE protocol and using a low amount of contrast agent might be an alternative approach to entirely skipping the DCE sequences, which constitutes a recent trend in prostate MRI and is also reflected in the recent PI-RADS version 2.1 [12].

#### Limitations

Our study has limitations. Clinical patient data such as stage, clinical management, or follow-up findings were not included in the available retrospective dataset we used in our study. Therefore, our results allow no conclusions to be drawn regarding the potential of fractal analysis to predict clinical outcomes. The scope of fractal analysis of perfusion was characterizing rather than detecting suspicious lesions, for which PI-RADS is validated. Since we retrospectively analyzed an openly available dataset, we confined our analysis to the reported malignant lesions without having followup information available. However, fractal analysis—as investigated in our study—relies on the identification of a lesion through PI-RADS. Therefore, our reference standard refers to the per-lesion level, for which in-bore MRI biopsy has shown high accuracy including difficult and small cancer lesions (e.g., [53]). We do not expect the presence of followup information to substantially confound the performance of fractal analysis. While the minimum lesion size in this study was 8 mm, the majority of lesions was over 1 cm in diameter; therefore, an analysis of subcentrimetric lesions in a dedicated dataset might be insightful. Moreover, no information on the histological PCa subtype was available, which may gain relevance given the introduction of intraductal carcinoma as a new entity of PCa as well as new variants of acinar PCa into the classification of tumors by the WHO [5]. Histological characteristics and tumor entity are likely to affect prognosis or diagnostic accuracy. Therefore, dedicated fractal analysis of perfusion according to histological tumor characteristics might be insightful.

#### Conclusion

In conclusion, fractal analysis of prostate perfusion improves the diagnostic accuracy of mpMRI for detecting clinically significant cancer and complements PI-RADS assessment toward an integrated imaging workup for PCa detection and characterization. The FD fosters the concept of quantitative imaging based on a valid pathophysiological model.

**Acknowledgements** We thank Alejandra Rodríguez Sánchez for statistical consultation. We thank Bettina Herwig for assistance with language editing.

Funding Open Access funding enabled and organized by Projekt DEAL.

#### **Declarations**

**Guarantor** The scientific guarantor of this publication is Professor Marc Dewey.

**Conflict of Interest** The authors of this manuscript declare relationships with the following companies:

FM: FM holds a United States patent (USPTO: 10,991,109, Patent 2021) on fractal analysis of perfusion imaging and has filed a patent application for the same invention at the European Patent Office (PCT/EP2016/071551), each together with MD. FM receives grant support from the German Research Foundation (DFG, project number: 392304398), which covers 50% of his position. FM has participated at the Digital Health Accelerator of the Berlin Institute of Health.

HH: Nothing to disclose.

BH: Nothing to disclose.

SE: Nothing to disclose.

AM: Nothing to disclose.

MD: MD holds a United States patent (USPTO: 10,991,109, Patent 2021) on fractal analysis of perfusion imaging and has filed a patent application for the same invention at the European Patent Office (PCT/EP2016/071551), each together with EM, MD has received grant sup-

2021) on fractal analysis of perfusion imaging and has filed a patent application for the same invention at the European Patent Office (PCT/ EP2016/071551), each together with FM. MD has received grant support from the Heisenberg Program of the German Research Foundation (DFG) for a professorship (DE 1361/14-1), and the Digital Health Accelerator of the Berlin Institute of Health. MD is a principal investigator at the DFG graduate program on quantitative biomedical imaging (BIOQIC, GRK 2260/1). He also received grant support from the FP7 Program of the European Commission for the randomized multicenter DISCHARGE trial (603266-2, HEALTH-2012.2.4.-2), the European Regional Development Fund (20072013 2/05, 20072013 2/48), the German Heart Foundation/German Foundation of Heart Research (F/23/08, F/27/10), the Joint Program from the German Research Foundation (DFG), and the German Federal Ministry of Education and Research (BMBF) for meta-analyses (01KG1013, 01KG1110, 01KG1210).

MD was elected European Society of Radiology (ESR) Research Chair (2019–2022), and the opinions expressed in this article are the author's own and do not represent the view of ESR.

MD has received lecture fees from Toshiba Medical Systems, Guerbet, Cardiac MR Academy Berlin, and Bayer (Schering-Berlex). He is also the editor of Coronary CT Angiography and Cardiac CT, both published by Springer, and offers hands-on workshops on cardiovascular imaging (www.ct-kurs.de). Institutional master research agreements exist with Siemens Medical Solutions, Philips Medical Systems, and Toshiba Medical Systems. The terms of these arrangements are managed by the legal department of Charité – Universitätsmedizin Berlin.



**Statistics and Biometry** Alejandra Rodríguez Sánchez kindly provided statistical advice for this manuscript.

**Informed Consent:** Written informed consent was obtained by the original investigators of the openly available dataset as described in Armato et al. 2018. Journal of Medical Imaging and Litjens et al. 2014. IEEE Trans Med Imaging.

**Ethical Approval** Institutional Review Board approval was obtained by the original investigators of the openly available dataset as described in *Armato et al. 2018. Journal of Medical Imaging* and *Litjens et al. 2014. IEEE Trans Med Imaging*.

#### Methodology

- retrospective
- experimental
- · data from one center, analysis at two centers

Open Access This article is licensed under a Creative Commons Attribution 4.0 International License, which permits use, sharing, adaptation, distribution and reproduction in any medium or format, as long as you give appropriate credit to the original author(s) and the source, provide a link to the Creative Commons licence, and indicate if changes were made. The images or other third party material in this article are included in the article's Creative Commons licence, unless indicated otherwise in a credit line to the material. If material is not included in the article's Creative Commons licence and your intended use is not permitted by statutory regulation or exceeds the permitted use, you will need to obtain permission directly from the copyright holder. To view a copy of this licence, visit http://creativecommons.org/licenses/by/4.0/.

# References

- Litwin MS, Tan HJ (2017) The diagnosis and treatment of prostate cancer: a review. JAMA 317:2532–2542
- EAU Guidelines (2020) Edn. presented at the EAU Annual Congress Amsterdam
- Epstein JI, Egevad L, Amin MB et al (2016) The 2014 International Society of Urological Pathology (ISUP) Consensus Conference on Gleason Grading of Prostatic Carcinoma: definition of grading patterns and proposal for a new grading system. Am J Surg Pathol 40:244–252
- Epstein JI, Zelefsky MJ, Sjoberg DD et al (2016) A contemporary prostate cancer grading system: a validated alternative to the Gleason score. Eur Urol 69:428–435
- Humphrey PA, Moch H, Cubilla AL, Ulbright TM, Reuter VE (2016) The 2016 WHO classification of tumours of the urinary system and male genital organs-Part B: Prostate and Bladder Tumours. Eur Urol 70:106–119
- Morash C, Tey R, Agbassi C et al (2015) Active surveillance for the management of localized prostate cancer: guideline recommendations. Can Urol Assoc J 9:171–178
- Lamy PJ, Allory Y, Gauchez AS et al (2018) Prognostic biomarkers used for localised prostate cancer management: a systematic review. Eur Urol Focus 4:790–803
- Fütterer JJ, Briganti A, De Visschere P et al (2015) Can clinically significant prostate cancer be detected with multiparametric magnetic resonance imaging? A systematic review of the literature. Eur Urol 68:1045–1053
- Drost FH, Osses DF, Nieboer D et al (2019) Prostate MRI, with or without MRI-targeted biopsy, and systematic biopsy for detecting prostate cancer. Cochrane Database Syst Rev 4:CD012663

- Park SY, Jung DC, Oh YT et al (2016) Prostate cancer: PI-RADS Version 2 helps preoperatively predict clinically significant cancers. Radiology 280:108–116
- Thai JN, Narayanan HA, George AK et al (2018) Validation of PI-RADS Version 2 in transition zone lesions for the detection of prostate cancer. Radiology 288:485

  –491
- Turkbey B, Rosenkrantz AB, Haider MA et al (2019) Prostate Imaging Reporting and Data System Version 2.1: 2019 update of Prostate Imaging Reporting and Data System Version 2. Eur Urol 76:340–351
- Vos EK, Litjens GJ, Kobus T et al (2013) Assessment of prostate cancer aggressiveness using dynamic contrast-enhanced magnetic resonance imaging at 3 T. Eur Urol 64:448–455
- Hambrock T, Somford DM, Huisman HJ et al (2011) Relationship between apparent diffusion coefficients at 3.0-T MR imaging and Gleason grade in peripheral zone prostate cancer. Radiology 259:453

  –461
- De Cobelli F, Ravelli S, Esposito A et al (2015) Apparent diffusion coefficient value and ratio as noninvasive potential biomarkers to predict prostate cancer grading: comparison with prostate biopsy and radical prostatectomy specimen. AJR Am J Roentgenol 204:550–557
- Tilki D, Seitz M, Singer BB et al (2009) Molecular imaging of tumor blood vessels in prostate cancer. Anticancer Res 29:1823–1829
- Michallek F, Dewey M (2014) Fractal analysis in radiological and nuclear medicine perfusion imaging: a systematic review. Eur Radiol 24:60–69
- Michallek F, Dewey M (2017) Fractal analysis of the ischemic transition region in chronic ischemic heart disease using magnetic resonance imaging. Eur Radiol 27:1537–1546
- Miyata Y, Sakai H (2015) Reconsideration of the clinical and histopathological significance of angiogenesis in prostate cancer: usefulness and limitations of microvessel density measurement. Int J Urol 22:806–815
- Girometti R, Cereser L, Bonato F, Zuiani C (2019) Evolution of prostate MRI: from multiparametric standard to less-is-better and different-is better strategies. Eur Radiol Exp 3:5
- Michallek F, Huisman H, Hamm B, Elezkurtaj S, Maxeiner A, Dewey M (2021) Prediction of prostate cancer grade using fractal analysis of perfusion MRI: retrospective proof-of-principle study. Eur Radiol https://doi.org/10.1007/s00330-021-08394-8
- Litjens G, Debats O, Barentsz J, Karssemeijer N, Huisman H (2014) Computer-aided detection of prostate cancer in MRI. IEEE Trans Med Imaging 33:1083–1092
- Litjens G, Debats O, Barentsz J, Karssemeijer N, Huisman H (2017) ProstateX Challenge data(ed)^(eds)
- Clark K, Vendt B, Smith K et al (2013) The Cancer Imaging Archive (TCIA): maintaining and operating a public information repository. J Digit Imaging 26:1045–1057
- Novianto S, Suzuki Y, Maeda J (2003) Near optimum estimation of local fractal dimension for image segmentation. Pattern Recogn Lett 24:365–374
- Peleg S, Naor J, Hartley R, Avnir D (1984) Multiple resolution texture analysis and classification. IEEE Trans Pattern Anal Mach Intell 6:518–523
- Tomasi C, Manduchi R (1998) Bilateral Filtering for Gray and Color Images: Proceedings of the 6th International Conference on Computer Vision, 4-7 January 1998, 839-846.
- Hoang Dinh A, Melodelima C, Souchon R et al (2016) Quantitative analysis of prostate multiparametric MR images for detection of aggressive prostate cancer in the peripheral zone: a multiple imager study. Radiology 280:117–127
- Vos EK, Kobus T, Litjens GJ et al (2015) Multiparametric magnetic resonance imaging for discriminating low-grade from highgrade prostate cancer. Invest Radiol 50:490–497



- 30. Donati OF, Mazaheri Y, Afaq A et al (2014) Prostate cancer aggressiveness: assessment with whole-lesion histogram analysis of the apparent diffusion coefficient. Radiology 271:143–152
- Hrouda D, Nicol DL, Gardiner RA (2003) The role of angiogenesis in prostate development and the pathogenesis of prostate cancer. Urol Res 30:347–355
- Horiguchi A, Shinchi M, Nakamura A et al (2017) Pilot study of prostate cancer angiogenesis imaging using a photoacoustic imaging system. Urology 108:212–219
- Killingsworth MC, Wu X (2011) Vascular pericyte density and angiogenesis associated with adenocarcinoma of the prostate. Pathobiology 78:24–34
- 34. Franiel T, Ludemann L, Rudolph B et al (2009) Prostate MR imaging: tissue characterization with pharmacokinetic volume and blood flow parameters and correlation with histologic parameters. Radiology 252:101–108
- Cho E, Chung DJ, Yeo DM et al (2015) Optimal cut-off value of perfusion parameters for diagnosing prostate cancer and for assessing aggressiveness associated with Gleason score. Clin Imaging 39:834–840
- Yang M, Zu K, Mucci LA et al (2016) Vascular morphology differentiates prostate cancer mortality risk among men with higher Gleason grade. Cancer Causes Control 27:1043–1047
- Erbersdobler A, Isbarn H, Dix K et al (2010) Prognostic value of microvessel density in prostate cancer: a tissue microarray study. World J Urol 28:687–692
- Jiang J, Chen Y, Zhu Y, Yao X, Qi J (2011) Contrast-enhanced ultrasonography for the detection and characterization of prostate cancer: correlation with microvessel density and Gleason score. Clin Radiol 66:732–737
- Singanamalli A, Rusu M, Sparks RE et al (2016) Identifying in vivo DCE MRI markers associated with microvessel architecture and gleason grades of prostate cancer. J Magn Reson Imaging 43:149–158
- Grizzi F, Russo C, Colombo P et al (2005) Quantitative evaluation and modeling of two-dimensional neovascular network complexity: the surface fractal dimension. BMC Cancer 5:14
- Taverna G, Colombo P, Grizzi F et al (2009) Fractal analysis of two-dimensional vascularity in primary prostate cancer and surrounding non-tumoral parenchyma. Pathol Res Pract 205:438

  –444
- Saidov T, Heneweer C, Kuenen M et al (2016) Fractal dimension of tumor microvasculature by DCE-US: preliminary study in mice. Ultrasound Med Biol 42:2852–2863

- 43. Wang H, Lin H, Pan J et al (2016) Vasculogenic mimicry in prostate cancer: the roles of EphA2 and PI3K. J Cancer 7:1114–1124
- Langer DL, van der Kwast TH, Evans AJ et al (2008) Intermixed normal tissue within prostate cancer: effect on MR imaging measurements of apparent diffusion coefficient and T2-sparse versus dense cancers. Radiology 249:900–908
- Langer DL, van der Kwast TH, Evans AJ et al (2010) Prostate tissue composition and MR measurements: investigating the relationships between ADC, T2, K(trans), v(e), and corresponding histologic features. Radiology 255:485–494
- van Niekerk CG, van der Laak JA, Hambrock T et al (2014) Correlation between dynamic contrast-enhanced MRI and quantitative histopathologic microvascular parameters in organ-confined prostate cancer. Eur Radiol 24:2597–2605
- 47. Weiss J, Martirosian P, Notohamiprodjo M et al (2018) Implementation of a 5-minute magnetic resonance imaging screening protocol for prostate cancer in men with elevated prostate-specific antigen before biopsy. Invest Radiol 53:186–190
- Maas MC, Litjens GJS, Wright AJ et al (2019) A single-arm, multicenter validation study of prostate cancer localization and aggressiveness with a quantitative multiparametric magnetic resonance imaging approach. Invest Radiol 54:437–447
- Stamey TA, McNeal JE, Yemoto CM, Sigal BM, Johnstone IM (1999) Biological determinants of cancer progression in men with prostate cancer. JAMA 281:1395–1400
- Cheng L, Davidson DD, Lin H, Koch MO (2007) Percentage of Gleason pattern 4 and 5 predicts survival after radical prostatectomy. Cancer 110:1967–1972
- Sauter G, Steurer S, Clauditz TS et al (2016) Clinical utility of quantitative Gleason grading in prostate biopsies and prostatectomy specimens. Eur Urol 69:592–598
- 52. He D, Chatterjee A, Fan X et al (2018) Feasibility of dynamic contrast-enhanced magnetic resonance imaging using low-dose gadolinium: comparative performance with standard dose in prostate cancer diagnosis. Invest Radiol 53:609–615
- Venderink W, Bomers JG, Overduin CG et al (2020) Multiparametric magnetic resonance imaging for the detection of clinically significant prostate cancer: what urologists need to know. Part 3: targeted biopsy. Eur Urol 77:481–490

**Publisher's note** Springer Nature remains neutral with regard to jurisdictional claims in published maps and institutional affiliations.

