# Thyroid autoimmunity, thyroglobulin autoantibodies and thyroid cancer prognosis

# Running title: Thyroid autoimmunity and thyroid cancer

<sup>1</sup>Viola Nicola<sup>\*</sup>, <sup>1</sup>Agate Laura<sup>\*</sup>, <sup>1</sup>Caprio Sonia<sup>\*</sup>, <sup>1</sup>Lorusso Loredana, <sup>1</sup>Brancatella Alessandro, <sup>1</sup>Ricci Debora, <sup>1</sup>Sgrò Daniele, <sup>2</sup>Ugolini Clara, <sup>3</sup>Piaggi Paolo, <sup>1</sup>Vitti Paolo, <sup>1</sup>Elisei Rossella, <sup>1</sup>Santini Ferruccio, <sup>1</sup>Latrofa Francesco

<sup>1</sup>Unit of Endocrinology, University of Pisa, Department of Clinical and Experimental Medicine, Pisa, IT <sup>2</sup>University of Pisa, Department of Surgical, Medical, Molecular Pathology and Critical Area, Anatomic

Pathology Section, Pisa, Toscana, IT

<sup>3</sup> University of Pisa, Department of Information Engineering, Pisa, IT

\* Drs. Viola, Agate and Caprio contributed equally to this paper

Current address of Dr. Caprio: Section of Endocrinology and Metabolism, Department of Medical, Surgical and Neurological Sciences, University of Siena, Siena, IT

Corresponding author: Francesco Latrofa, Endocrinology Unit, University Hospital of Pisa, Via Paradisa 2, 56124, Pisa, Italy; Telephone: +39/050/544723; Fax: +39/050/578772; e-mail: francesco.latrofa@unipi.it

Word Count: 2847

# Keywords

Papillary thyroid carcinoma; differentiated thyroid carcinoma; lymphocytic thyroiditis; thyroglobulin; thyroglobulin autoantibodies; Hashimoto's thyroiditis.

**Financial Support:** This work was supported by "Fondi di Ateneo 2018," and "Fondi di Ateneo 2019,"University of Pisa (to F.L.).

#### Disclosure

The Authors state that there are no financial conflicts of interest to disclose.

# Abstract

Relevance of thyroid autoimmunity to prognosis of papillary thyroid carcinoma is still unsettled. We decided to investigate the impact of thyroid autoimmunity on prognosis of papillary thyroid carcinoma and the handling of TgAbs. We evaluated the clinical course of a large group of patients according to the presence (PTC-LT) or absence (PTC) of lymphocytic thyroiditis at histology.

We studied 194 consecutive patients with a diagnosis of PTC and treated with total thyroidectomy plus <sup>131</sup>I ablation between 2007 and 2009. Median follow-up (with  $25^{th}$ - $75^{th}$  percentiles) was 84.0 (56.4-118.0) months. The remission criteria were: basal Tg <0.2 ng/mL (or stimulated Tg <1), TgAbs <8 IU/mL (otherwise "decreasing TgAb trend", a decline of  $\geq 20\%$  in sequential TgAb measurements) and unremarkable imaging.

PTC-LT and PTC patients had comparable treatment.TgAbs were detectable in 72.5% of PTC-LT and 16.5% of PTC patients. Time to remission was longer in the detectable than in the undetectable TgAb cohort (28.5 vs· 7.5 months [median]; HR 0.54, CI 0.35-0.83, p=0.005). When comparing PTC-LT to PTC patients the difference was maintained in the detectable TgAb (29.3 vs 13.0 months; HR 0.38, CI 0.18-0.80; p=0.01), but not in the undetectable TgAb cohort (7.7 vs 7.3 months; HR 0.90, CI 0.55-1.47; p=0.68). Using the decreasing TgAb trend, the influence of detectable TgAbs on time to remission was abolished.

Thyroid autoimmunity does not influence the prognosis of papillary thyroid carcinoma. A decreasing TgAb trend seems an appropriate criterion to establish the remission of papillary thyroid carcinoma.

### Introduction

The incidence of thyroid carcinoma has been reported to be 13.2 per 100,000 person-years in 2018 in the USA (Olson et al. 2019). In papillary thyroid carcinoma and other less frequent histotype of differentiated thyroid carcinoma of follicular origin (DTC) the finding of undetectable thyroglobulin (Tg) after thyroidectomy and thyroid remnant ablation indicates the absence of thyroid tissue (Mazzaferri et al. 2003). However, Tg autoantibodies (TgAbs), reported in 7.5-25% of DTC patients (Pacini et al. 1988, Kumar et al 1994, Spencer et al. 1998, Latrofa et al. 2012 (a)), hamper the reliability of Tg results (Baloch et al. 2003). In patients with TgAbs, Tg is lower than expected when measured by immunometric assays (IMAs) because TgAbs interfere with Tg detection (Spencer et al. 2005, Spencer et al. 2011) and enhances its clearance (Latrofa et al. 2011, Latrofa et al. 2012(a), Netzel et al. 2015, Latrofa et al. 2018). After the demonstration that complete ablation of thyroid tissue through total thyroidectomy plus <sup>131</sup>I treatment resulted in their disappearance, TgAbs were proposed as the surrogate marker for Tg in DTC (Chiovato et al. 2003, Spencer & Fatemi 2013, Haugen et al. 2016, Carvalho et al. 2017). Changes in TgAb levels over time are relevant to the follow-up of DTC. Stable or rising TgAb levels have long being associated with persistent or progressive disease (Pacini et al. 1988, Rubell et al. 1992, Chung et al. 2002, Kim et al. 2008, Reverter et al. 2020). On the other hand, the question whether TgAbs should turn out undetectable in order to establish DTC remission, is still unclear. The latest guidelines of the American Thyroid Association (ATA) on management of papillary thyroid carcinoma require the absence of TgAbs to define a patient as cured (Haugen et al. 2016). However, the observations that after total thyroid ablation TgAbs required a long time (3.0 years) to disappear (Chiovato et al. 2003) and that a significant reduction in TgAb levels after thyroidectomy correlated with a low risk of persistence or recurrence of DTC prompted scholars to suggest decreasing TgAb levels over time as a favorable prognostic sign (Kim et al. 2008, Rosario et al. 2016, Ernaga-Lorea et al. 2018, Sun et al. 2020). However, other Authors recommended caution in using TgAbs as a prognostic marker of DTC (Chung et al. 2002).

Besides thyroperoxidase autoantibodies (TPOAbs), coexistent hypothyroidism and a hypoechoic pattern at thyroid ultrasound, serum TgAbs have long been acknowledged as a feature of thyroid autoimmunity (Latrofa *et al.* 2008, Latrofa *et al.* 2010). All these features correlate with lymphocytic thyroiditis at histology (Marcocci *et al.* 1991, Latrofa *et al.* 2010, Guan *et al.* 2019). Because of the effect of TgAbs on Tg

measurement and their dual role as a marker of thyroid autoimmunity and a surrogate of Tg, the issue of the influence of thyroid autoimmunity on the course of DTC proves quite a conundrum. Indeed, the prognostic value of lymphocytic thyroiditis on DTC is controversial, being reported as favorable by some but not all Authors (Loh *et al. 1999, Kebebew et al.* 2001, Carvalho *et al.* 2017, Myshunina *et al.* 2018). In addition, positive TgAbs were correlated to a worse prognosis of DTC outcome in some studies (Chung *et al.* 2002, Durante *et al.* 2014, Trimboli *et al.* 2017), but did not influence the course of DTC in others (McLeod *et al.* 2014, Bueno *et al.* 2020).

In this study we aimed at establishing the influence of thyroid autoimmunity on the prognosis of papillary thyroid carcinoma. In addition, we sought to define the handling of TgAbs in these patients, i.e., the consequence of considering as a remission criterion the decreasing TgAb trend instead of undetectable TgAb levels.

#### Materials and methods

#### **Study group**

The cohort included 194 consecutive, unselected patients who had been treated with total thyroidectomy (and lymphadenectomy when metastatic lymph nodes were identified) because of a papillary thyroid carcinoma. Data were assessed retrospectively from chart review. Patients were enrolled at the Endocrinology Unit of University Hospital of Pisa, Italy, from October 2007 to September 2008 at the time of thyroid remnant ablation with <sup>131</sup>I (activity: 30-150 mCi) administered after L-thyroxine withdrawal, 3 to 6 months after total thyroidectomy. They were divided into two groups, according to the presence (PTC-LT) or absence (PTC) of lymphocytic thyroiditis at histology (see below). Subsequent treatment consisted of L-thyroxine at TSH-suppressive or replacement dose, <sup>131</sup>I for functioning metastatic lesions, surgery for metastatic lymph nodes and tyrosine kinase inhibitor therapy for nonfunctioning metastatic lesions. Median follow-up (with interquartile range) was 84.0 (56.4-118.0) months, with a range of 12 to 132 months. All patients signed an informed consensus for collection and treatment of their data. The Institutional Review Board of the Department of Endocrinology approved the study.

#### **Histological classification**

Data were assessed retrospectively from histological review. Clinico-pathological features were evaluated including variants according to WHO 2004 Classification (DeLellis *et al.* 2004). Lymphocytic thyroiditis

was diagnosed by evaluating lymphocytic density with an anti-CD45 monoclonal antibody (Roche-Ventana Medical Systems, Inc., Tucson, AZ) at 40X magnification, in a complete section. An associated lymphocytic thyroiditis was diagnosed when more than 10 lymphocytes per field were detected in the extra-tumoral tissue, with the possible association of oxyphilic follicular cells or lymphoid follicles (Latrofa *et al.* 2012(a)).

# Laboratory tests, neck ultrasound and whole body scan

Tg was measured by an IMA (Access Thyroglobulin assay; Beckman Coulter, Inc., Fullerton CA) (functional sensitivity 0.1 ng/ml) and TgAbs were assessed by AIA-Pack 2000 (Tosoh Corporation, Tokyo, Japan) (analytic, functional and positive cut-offs: 6, 8 and 30 IU/mL, respectively). The interfering cutoff of this assay, i.e. the threshold for interference with Tg measurement, is 9.3 IU/mL (Latrofa *et al.* 2016). Its inter-assay imprecision is <20% through the entire curve. TPOAbs were checked by AIA-Pack 2000 (Tosoh Corporation, Tokyo, Japan) (analytic and positive cut-offs: 3 and 10 IU/mL, respectively). Neck ultrasound was performed by Technos (Esaote Biomedica, Genova, Italy), with a 7.5-MHz linear transducer. After the administration of <sup>131</sup>I activity, whole body scan (WBS) was obtained by a dual-head large field-of-view camera (Philips Axis, Picker International, Inc, Highland Heights, Ohio) with a 6/8-inch-thick crystal equipped with high-energy high-resolution collimators (HEHR).

#### Follow up

At the time of enrollment, all patients had Tg, TgAbs and TPOAbs measured and underwent neck ultrasound and WBS. Laboratory tests and neck ultrasound were next performed every 6-12 months. Central and bilateral neck lymph node compartments and the superior mediastinum were evaluated at ultrasound. Suspected lymphadenopathies or local recurrences were evaluated by ultrasound-guided fine needle aspiration for cytological examination and measurement of Tg in the washing liquid. Suspected distant metastasis were investigated by WBS, Computed Tomography and <sup>18</sup>F-Fluorodeoxyglucose Positron Emission Tomography.

Remission of papillary thyroid carcinoma was established on the following criteria: basal (on levothyroxine) Tg <0.2 ng/mL or recombinant human TSH-stimulated Tg <1 ng/mL, no evidence of structural thyroid disease and TgAbs <8 IU/mL. PTC was considered as persistent when basal Tg was  $\geq$  0.2 ng/mL or when recombinant human TSH-stimulated Tg was  $\geq$ 1 ng/mL, or in presence of structural disease or when TgAbs were  $\geq$ 8 IU/mL. We then chose a novel criterion for TgAbs, i.e. the "decreasing TgAb trend". Since the

inter-assay imprecision of the assay we employed was <20%, a decrease in TgAb level was established for a reduction of  $\geq$  20%. The decreasing TgAb trend started with the earliest of consecutive time points, all reporting a decrease in TgAb level compared to the previous one. We considered the patients in remission from the first time-point of the decreasing TgAb trend.

#### Statistical analysis

Statistical data analysis was performed using SPSS 21 (IBM Corp., Armonk, NY). Major demographic, clinical and histological features are reported as median value with interquartile range (IQR) for continuous variables or as count and percentage for categorical variables. The Chi-squared test or the Fisher exact test were used to evaluate the associations between lymphocytic thyroiditis at histology and remnant thyroid volume, 24-h thyroid uptake, histological variants, staging, ATA risk level, total <sup>131</sup>I administered, additional surgical treatment and positive TgAbs and TPOAbs, as appropriate. The Kaplan-Meier 'time-to-event' method was used to generate curves of persistence of the disease according to the presence or absence of lymphocytic thyroiditis at histology, detectable or undetectable TgAbs and positive or negative TPOAbs at the time of ablation. Multivariate analyses using Cox proportional hazards model were conducted to assess the independent effects of clinical variables on time to remission. The assumption of proportional hazards was tested for each variable by examining the partial residual plots. Sensitivity analyses were conducted separately for detectable TgAbs groups and considering the two different criteria for TgAbs (i.e., TgAbs <8/IUmL and decreasing TgAb trend).

#### Results

# Demographic characteristics, histological variants and post-thyroidectomy status of PTC-LT and PTC patients

Table 1 shows the number, age and gender of patients with papillary thyroid carcinoma divided in two groups, according to the presence (PTC-LT patients) or absence (PTC patients) of lymphocytic thyroiditis at histology. The female to male ratio was higher in the PTC-LT (6.6:1) than in the PTC group (2.3:1). Remnant thyroid volume, 24-h thyroid uptake, histological variants, TNM staging, ATA risk, total <sup>131</sup>I activity administered and additional treatments are also reported. One patient of the PTC group died from thyroid cancer.

# TgAbs and TPOAbs in PTC-LT and PTC patients

Detectable TgAbs and positive TPOAbs after thyroidectomy were more common and TgAb and TPOAb levels resulted higher in PTC-LT than in PTC patients (Supplementary Table 1). Compared to positive TPOAbs, detectable TgAbs proved to be more sensitive but less specific for lymphocytic thyroiditis. **Detectable TgAbs, positive TPOAbs, lymphocytic thyroiditis and time to remission of papillary** 

# thyroid carcinoma

At univariate analysis performed according to undetectable TgAb as remission criterion, post-surgical detectable TgAbs and positive TPOAbs and lymphocytic thyroiditis at histology were all associated with a longer time to remission: 28.5 vs. 7.5 months (median) (0.42; 0.30-0.59) (HR and CI) (p<0.001) for detectable vs undetectable TgAbs, 28.0 vs 8.0 months (0.60; 0.42-0.86) (p=0.005) for positive vs negative TPOAbs and 19.5 vs. 7.5 months (0.48; 0.34-0.65) (p<0.001) for PTC-LT vs PTC. At multivariate analysis only detectable TgAbs were associated with a longer time to remission (Table 2).

# Time to remission of PTC-LT and PTC in the detectable and undetectable TgAb cohorts

To evaluate the influence of lymphocytic thyroiditis on the clinical course of papillary thyroid carcinoma, regardless of post-surgery TgAb status, we then split our cohort into two groups, one with detectable and the other with undetectable TgAbs. The time to remission was longer in PTC-LT compared to PTC patients in the detectable TgAb cohort: 29.3 vs 13.0 months (0.38; 0.18-0.80) (p= 0.01) (Figure 1A), but not in the undetectable TgAb cohort: 7.7 vs 7.3 months (0.90; 0.55-1.47) (p=0.68) (Figure 1B).

# Decreasing TgAb trend and time to remission of papillary thyroid carcinoma

When the decreasing TgAb trend took place of TgAbs <8/IUmL as remission criterion, at univariate analysis detectable TgAbs and lymphocytic thyroiditis were associated with a longer time to remission: 15.75 vs. 7.5 months (median) (0.67; 0.49-0.92) (HR and CI) (p=0.01) for detectable vs undetectable TgAbs, and 12.0 vs. 7.5 months (0.71; 0.52-0.98) (p=0.04) for PTC-LT vs. PTC. No difference was observed in time to remission comparing positive and negative TPOAb patients: 8.33 vs 8.25 months (0.98; 0.68-1.41) (p=0.92). At multivariate analysis neither positive TPOAbs nor detectable TgAbs were associated with a longer time to remission (Table 3 and Figure 2).

According to TgAbs <8/IUmL as remission criterion, 27 PTC-LT and 17 PTC patients were not cured at the end of follow up (Supplementary Table 2). Patients considered not cured because of detectable TgAbs were almost all in the PTC-LT group. When the decreasing TgAb trend took place of TgAbs <8/IUmL as

remission criterion, the number of PTC-LT patients considered not cured because of their TgAb status (stable or rising TgAb levels) was much lower.

Seven patients of PTC-LT group and no patient of the PTC group experienced a rise in TgAb levels during their follow up. Six of them showed afterwards a reduction in TgAb levels whereas one showed a recurrent structural disease. No patient showing the decreasing TgAb trend experienced a later recurrence.

# Discussion

TgAbs are a marker of autoimmune thyroid diseases (Latrofa *et al.* 2008, Latrofa *et al.* 2010), but may be also detected, usually at low levels, in DTC and other non-autoimmune thyroid diseases (Pacini *et al.* 1988, Kumar *et al* 1994, Spencer *et al.* 1998,) as well as in few subjects with no thyroid disease (Latrofa *et al.* 2012(a)). In papillary thyroid carcinoma, TgAbs are frequently due to an associated lymphocytic thyroiditis but might be also induced by the stimulation of the immune surveillance elicited by the tumor (Latrofa *et al.* 2008). In the follow up of DTC the measurement of Tg, the marker of DTC, goes with that of TgAbs, because TgAbs interfere with Tg measurement and are a surrogate marker for persistent thyroid tissue (Spencer *et al.* 2011).

The impact of concomitant thyroid autoimmunity on the course of DTC is debated. Some studies reported a favorable effect (28, 38-42 Kashima *et al.* 1998, Matsubayashi *et al.* 1999, Pilli *et al.* 2019, Xu *et al.* 2021), whereas others observed a minor or no effect on survival or recurrence risk (Loh *et al.* 1999, Carvalho *et al.* 2017, Guan *et al.* 2019,). Some studies related positive TgAbs after near-total or total thyroidectomy to higher rates of persistent and recurrent DTC (Chung *et al.* 2002, *Kebebew et al.* 2001, Myshunina *et al.* 2018). At variance, a nationwide US multicenter registry study reported no correlation between positive TgAbs and disease-free and overall survival of DTC (Durante *et al.* 2014) and another ruled out the influence of the TgAb status on the response to therapy (Trimboli *et al.* 2017). The additional observation that, among DTC patients with positive TgAbs, those with a TgAb pattern typical of thyroid autoimmunity had a less favorable prognosis supported the negative influence of thyroid autoimmunity on the course of DTC (Lupoli *et al.* 2015). On the other hand, a recent study suggested that positive TPOAbs are associated with a lower risk of DTC recurrence (Song *et al.* 2019). It is worth noting that in many of these studies the characterization of lymphocytic thyroiditis and its correlation with TgAbs were inadequate or even lacking.

We sought clarifying the apparently inextricable issue of the influence of thyroid autoimmunity on the prognosis of papillary thyroid carcinoma and the related question of the management of DTC patients harboring TgAbs after thyroidectomy. To this purpose we evaluated a large group of DTC patients treated with total thyroidectomy and thyroid remnant ablation and followed for a long period thereafter. Lymphocytic thyroiditis was carefully characterized and correlated with TgAbs and TPOAbs. The levels of Tg, TgAbs and TPOAbs as well as the results of imaging were available in all patients throughout the follow up. According to the latest guideline from the ATA, nowadays many patients included in the study would have been advised a less aggressive treatment (Haugen *et al.* 2016). However, by means of total thyroid ablation we achieved undetectable values of both Tg and TgAbs, findings that, besides negative imaging, enabled us to accurately establish when patients could be defined as cured.

In agreement with previous studies, females predominated in the whole study population and mainly in the PTC-LT cohort (Marcocci *et al.* 1991, Matubayashi *et al.* 1995, Guan *et al.* 2019). The prevalence of the variants of papillary thyroid carcinoma was similar to that reported by epidemiological studies (McLeod *et al.* 2014), and their distribution was similar in PTC-LT and PTC patients. By correlating lymphocytic thyroiditis with TgAbs and TPOAbs, we observed that detectable TgAbs were more sensitive, but less specific, for lymphocytic thyroiditis than positive TPOAbs. These results are at odds with previous reports showing that TPOAbs more that TgAbs (measured by less sensitive methods) correlate with lymphocytic infiltration (Yoshida *et al.* 1978, Matubayashi *et al.* 1995).

While at univariate analysis detectable TgAbs, positive TPOAbs and lymphocytic thyroiditis were all associated with a longer time to remission, at multivariate analysis only detectable TgAbs impacted on it. Taken at face value, these results seemed to point to a negative effect of thyroid autoimmunity on the outcome of papillary thyroid carcinoma. However, we questioned whether the longer time to remission observed in patients harboring TgAbs was merely due to the need to accomplish the remission criterion of undetectable TgAbs, which was attained *ab initio* by TgAb negative patients. Indeed, we observed that lymphocytic thyroiditis significantly prolonged the time to remission of the TgAb positive but not of the TgAb negative cohort. This finding rules out the influence of thyroid autoimmunity on the course of papillary thyroid carcinoma in our cohort. A recent paper reported that patients with papillary thyroid carcinoma had less structural recurrence and mortality when it was associated with HT (Xu et al. 2021).

Accordingly to what suggested in previous studies (Kim et al. 2008, Rosario et al. 2016, Ernaga-Lorea et al. 2018, Sun et al. 2020), then we introduced a less stringent TgAb criterion (the decreasing TgAb trend) and evaluated its impacts on the time to remission in the TgAb positive cohort. We set the percentage decrease in TgAb levels according to the coefficient of variation of our TgAb assay. The decreasing TgAb trend started with the earliest of consecutive time points, each with a  $\geq 20\%$  reduction (a value higher than the inter-assay coefficient of variation) in TgAb level compared to the previous one. According to this criterion, time to remission of the TgAb positive cohort was similar to that of the TgAb negative cohort and the number of PTC-LT patients considered not cured because of their TgAb status significantly decreased. Therefore the requirement of undetectable TgAbs improperly delays the time to remission of papillary thyroid carcinoma. In addition, no patient showing a decreasing TgAb trend experienced a later recurrence. Our results, in addition to previous reports, supports the concept that a decrease in TgAb levels over time, although probably not sufficient to define DTC patients as cured, is appropriate to establish that they are in remission. It is worth highlighting that in our cohort TgAbs were measured by the same assay throughout the entire follow up, as required when serial TgAb results are compared, because of the well-know discrepancy in the results obtained by commercial TgAb assays (Spencer et al. 2005, Latrofa et al. 2012(b)). The results of the present study can be extended to DTC patients treated with total thyroidectomy and not ablated with <sup>131</sup>I because, as ablated patients, they experience a decrease in and then the eventual disappearance of TgAbs (Matrone et al. 2018).

In conclusion, our data demonstrate that thyroid autoimmunity *per se* does not influence the prognosis of papillary thyroid carcinoma. A decreasing TgAb trend seems an appropriate criterion to establish the remission of papillary thyroid carcinoma.

#### References

Baloch, Z., Carayon, P., Conte-Devolx, B., Demers, L. M., Feldt-Rasmussen, U., Henry, J. F., LiVosli, V.
A., Niccoli-Sire, P., John, R., Ruf, J., Smyth, P. P., Spencer, C. A., Stockigt, J. R., & Guidelines Committee,
National Academy of Clinical Biochemistry (2003). Laboratory medicine practice guidelines. Laboratory
support for the diagnosis and monitoring of thyroid disease. Thyroid : official journal of the American
Thyroid Association, 13(1), 3–126.

Bueno, F., Falcone, M. G. G., Peñaloza, M. A., Abelleira, E., & Pitoia, F. (2020). Correction to: Dynamics of serum antithyroglobulin antibodies in patients with differentiated thyroid cancer. Endocrine, 70(1), 200–201. Carvalho, M. S., Rosario, P. W., Mourão, G. F., & Calsolari, M. R. (2017). Chronic lymphocytic thyroiditis does not influence the risk of recurrence in patients with papillary thyroid carcinoma and excellent response to initial therapy. Endocrine, 55(3), 954–958.

Chiovato, L., Latrofa, F., Braverman, L. E., Pacini, F., Capezzone, M., Masserini, L., Grasso, L., & Pinchera,A. (2003). Disappearance of humoral thyroid autoimmunity after complete removal of thyroid antigens.Annals of internal medicine, 139(5 Pt 1), 346–351.

Chung, J. K., Park, Y. J., Kim, T. Y., So, Y., Kim, S. K., Park, D. J., Lee, D. S., Lee, M. C., & Cho, B. Y. (2002). Clinical significance of elevated level of serum antithyroglobulin antibody in patients with differentiated thyroid cancer after thyroid ablation. Clinical endocrinology, 57(2), 215–221.

DeLellis RA, Lloyd RV, Heitz PU, Eng C. 2004 Pathology and Genetics of Tumours of Endocrine Organs WHO Classification of Tumours, 3rd Edition, Volume 8. Lyon, France: IARC Press.

Durante, C., Tognini, S., Montesano, T., Orlandi, F., Torlontano, M., Puxeddu, E., Attard, M., Costante, G., Tumino, S., Meringolo, D., Bruno, R., Trulli, F., Toteda, M., Redler, A., Ronga, G., Filetti, S., Monzani, F., & PTC Study Group (2014). Clinical aggressiveness and long-term outcome in patients with papillary thyroid cancer and circulating anti-thyroglobulin autoantibodies. Thyroid : official journal of the American Thyroid Association, 24(7), 1139–1145.

Ernaga-Lorea, A., Hernández-Morhain, M. C., Anda-Apiñániz, E., Pineda-Arribas, J. J., Migueliz-Bermejo,

I., Eguílaz-Esparza, N., & Irigaray-Echarri, A. (2018). Prognostic value of change in anti-thyroglobulin

antibodies after thyroidectomy in patients with papillary thyroid carcinoma. Clinical & translational

oncology : official publication of the Federation of Spanish Oncology Societies and of the National Cancer Institute of Mexico, 20(6), 740–744.

Guan, H., de Morais, N. S., Stuart, J., Ahmadi, S., Marqusee, E., Kim, M. I., & Alexander, E. K. (2019). Discordance of serological and sonographic markers for Hashimoto's thyroiditis with gold standard histopathology. European journal of endocrinology, 181(5), 539–544.

Haugen, B. R., Alexander, E. K., Bible, K. C., Doherty, G. M., Mandel, S. J., Nikiforov, Y. E., Pacini, F.,
Randolph, G. W., Sawka, A. M., Schlumberger, M., Schuff, K. G., Sherman, S. I., Sosa, J. A., Steward, D.
L., Tuttle, R. M., & Wartofsky, L. (2016). 2015 American Thyroid Association Management Guidelines for
Adult Patients with Thyroid Nodules and Differentiated Thyroid Cancer: The American Thyroid Association
Guidelines Task Force on Thyroid Nodules and Differentiated Thyroid Cancer. Thyroid : official journal of
the American Thyroid Association, 26(1), 1–133.

Kashima, K., Yokoyama, S., Noguchi, S., Murakami, N., Yamashita, H., Watanabe, S., Uchino, S., Toda,
M., Sasaki, A., Daa, T., & Nakayama, I. (1998). Chronic thyroiditis as a favorable prognostic factor in papillary thyroid carcinoma. Thyroid : official journal of the American Thyroid Association, 8(3), 197–202.
Kim, W. G., Yoon, J. H., Kim, W. B., Kim, T. Y., Kim, E. Y., Kim, J. M., Ryu, J. S., Gong, G., Hong, S. J.,
& Shong, Y. K. (2008). Change of serum antithyroglobulin antibody levels is useful for prediction of clinical recurrence in thyroglobulin-negative patients with differentiated thyroid carcinoma. The Journal of clinical endocrinology and metabolism, 93(12), 4683–4689.

Kebebew, E., Treseler, P. A., Ituarte, P. H., & Clark, O. H. (2001). Coexisting chronic lymphocyticthyroiditis and papillary thyroid cancer revisited. World journal of surgery, 25(5), 632–637.Kumar, A., Shah, D. H., Shrihari, U., Dandekar, S. R., Vijayan, U., & Sharma, S. M. (1994). Significance of

antithyroglobulin autoantibodies in differentiated thyroid carcinoma. Thyroid : official journal of the American Thyroid Association, 4(2), 199–202.

Latrofa F, Pinchera A. 2008. Autoimmune Hypothyroidism. In Autoimmune Diseases in Endocrinology, Chapter 7, pp 135-174. New Jersey, NJ: Humana Press.

Latrofa, F., Ricci, D., Vitti, P., Prinzis, A., Cambuli, V. M., Ghiani, M., Pilia, S., Carta, D., Loche, S.,

Pinchera, A., & Mariotti, S. (2010). Characterization of thyroglobulin epitopes in Sardinian adults and

juveniles with Hashimoto's thyroiditis: evidence against a major effect of age and genetic background on Bcell epitopes. Clinical endocrinology, 73(1), 110–113.

a)Latrofa, F., Ricci, D., Montanelli, L., Rocchi, R., Piaggi, P., Sisti, E., Grasso, L., Basolo, F., Ugolini, C., Pinchera, A., & Vitti, P. (2012). Lymphocytic thyroiditis on histology correlates with serum thyroglobulin autoantibodies in patients with papillary thyroid carcinoma: impact on detection of serum thyroglobulin. The Journal of clinical endocrinology and metabolism, 97(7), 2380–2387.

b)Latrofa, F., Ricci, D., Montanelli, L., Rocchi, R., Piaggi, P., Sisti, E., Grasso, L., Basolo, F., Ugolini, C., Pinchera, A., & Vitti, P. (2012). Thyroglobulin autoantibodies in patients with papillary thyroid carcinoma: comparison of different assays and evaluation of causes of discrepancies. The Journal of clinical endocrinology and metabolism, 97(11), 3974–3982. https://doi.org/10.1210/jc.2012-2406

Latrofa, F., Ricci, D., Sisti, E., Piaggi, P., Nencetti, C., Marinò, M., & Vitti, P. (2016). Significance of Low Levels of Thyroglobulin Autoantibodies Associated with Undetectable Thyroglobulin After Thyroidectomy for Differentiated Thyroid Carcinoma. Thyroid : official journal of the American Thyroid Association, 26(6), 798–806.

Latrofa, F., Ricci, D., Bottai, S., Brozzi, F., Chiovato, L., Piaggi, P., Marinò, M., & Vitti, P. (2018). Effect of Thyroglobulin Autoantibodies on the Metabolic Clearance of Serum Thyroglobulin. Thyroid : official journal of the American Thyroid Association, 28(3), 288–294.

Loh, K. C., Greenspan, F. S., Dong, F., Miller, T. R., & Yeo, P. P. (1999). Influence of lymphocytic thyroiditis on the prognostic outcome of patients with papillary thyroid carcinoma. The Journal of clinical endocrinology and metabolism, 84(2), 458–463.

Lupoli, G. A., Okosieme, O. E., Evans, C., Clark, P. M., Pickett, A. J., Premawardhana, L. D., Lupoli, G., & Lazarus, J. H. (2015). Prognostic significance of thyroglobulin antibody epitopes in differentiated thyroid cancer. The Journal of clinical endocrinology and metabolism, 100(1), 100–108.

Marcocci, C., Vitti, P., Cetani, F., Catalano, F., Concetti, R., & Pinchera, A. (1991). Thyroid ultrasonography helps to identify patients with diffuse lymphocytic thyroiditis who are prone to develop hypothyroidism. The Journal of clinical endocrinology and metabolism, 72(1), 209–213.

Matrone, A., Latrofa, F., Torregrossa, L., Piaggi, P., Gambale, C., Faranda, A., Ricci, D., Agate, L.,

Molinaro, E., Basolo, F., Vitti, P., & Elisei, R. (2018). Changing Trend of Thyroglobulin Antibodies in

Patients With Differentiated Thyroid Cancer Treated With Total Thyroidectomy Without 1311 Ablation.

Thyroid : official journal of the American Thyroid Association, 28(7), 871–879.

Matsubayashi, S., Kawai, K., Matsumoto, Y., Mukuta, T., Morita, T., Hirai, K., Matsuzuka, F., Kakudoh, K., Kuma, K., & Tamai, H. (1995). The correlation between papillary thyroid carcinoma and lymphocytic infiltration in the thyroid gland. The Journal of clinical endocrinology and metabolism, 80(12), 3421–3424.
Mazzaferri, E. L., Robbins, R. J., Spencer, C. A., Braverman, L. E., Pacini, F., Wartofsky, L., Haugen, B. R., Sherman, S. I., Cooper, D. S., Braunstein, G. D., Lee, S., Davies, T. F., Arafah, B. M., Ladenson, P. W., & Pinchera, A. (2003). A consensus report of the role of serum thyroglobulin as a monitoring method for low-risk patients with papillary thyroid carcinoma. The Journal of clinical endocrinology and metabolism, 88(4), 1433–1441.

McLeod, D. S., Cooper, D. S., Ladenson, P. W., Ain, K. B., Brierley, J. D., Fein, H. G., Haugen, B. R., Jonklaas, J., Magner, J., Ross, D. S., Skarulis, M. C., Steward, D. L., Maxon, H. R., Sherman, S. I., & The National Thyroid Cancer Treatment Cooperative Study Group (2014). Prognosis of differentiated thyroid cancer in relation to serum thyrotropin and thyroglobulin antibody status at time of diagnosis. Thyroid : official journal of the American Thyroid Association, 24(1), 35–42.

Myshunina, T. M., Guda, B. D., Bolgov, M. Y., Mikhailenko, N. I., & Tronko, N. D. (2018). Differentiated thyroid carcinomas associated with chronic thyroiditis: biological and clinical properties. Experimental oncology, 40(2), 128–131.

Netzel, B. C., Grebe, S. K., Carranza Leon, B. G., Castro, M. R., Clark, P. M., Hoofnagle, A. N., Spencer, C. A., Turcu, A. F., & Algeciras-Schimnich, A. (2015). Thyroglobulin (Tg) Testing Revisited: Tg Assays, TgAb Assays, and Correlation of Results With Clinical Outcomes. The Journal of clinical endocrinology and metabolism, 100(8), E1074–E1083.

Olson, E., Wintheiser, G., Wolfe, K. M., Droessler, J., & Silberstein, P. T. (2019). Epidemiology of Thyroid Cancer: A Review of the National Cancer Database, 2000-2013. Cureus, 11(2), e4127.

Pacini, F., Mariotti, S., Formica, N., Elisei, R., Anelli, S., Capotorti, E., & Pinchera, A. (1988). Thyroid autoantibodies in thyroid cancer: incidence and relationship with tumour outcome. Acta endocrinologica, 119(3), 373–380.

Pilli, T., Toti, P., Occhini, R., Castagna, M. G., Cantara, S., Caselli, M., Cardinale, S., Barbagli, L., & Pacini,
F. (2018). Chronic lymphocytic thyroiditis (CLT) has a positive prognostic value in papillary thyroid cancer
(PTC) patients: the potential key role of Foxp3+ T lymphocytes. Journal of endocrinological investigation,
41(6), 703–709.

Reverter, J. L., Rosas-Allende, I., Puig-Jove, C., Zafon, C., Megia, A., Castells, I., Pizarro, E., Puig-Domingo, M., & Granada, M. L. (2020). Prognostic Significance of Thyroglobulin Antibodies in Differentiated Thyroid Cancer. Journal of thyroid research, 2020, 8312628.

Rosario, P. W., Carvalho, M., Mourão, G. F., & Calsolari, M. R. (2016). Comparison of Antithyroglobulin Antibody Concentrations Before and After Ablation with 131I as a Predictor of Structural Disease in Differentiated Thyroid Carcinoma Patients with Undetectable Basal Thyroglobulin and Negative Neck Ultrasonography. Thyroid : official journal of the American Thyroid Association, 26(4), 525–531. Rubello, D., Casara, D., Girelli, M. E., Piccolo, M., & Busnardo, B. (1992). Clinical meaning of circulating antithyroglobulin antibodies in differentiated thyroid cancer: a prospective study. Journal of nuclear

medicine : official publication, Society of Nuclear Medicine, 33(8), 1478–1480.

Song, E., Oh, H. S., Jeon, M. J., Chung, K. W., Hong, S. J., Ryu, J. S., Baek, J. H., Lee, J. H., Kim, W. G., Kim, W. B., Shong, Y. K., & Kim, T. Y. (2019). The value of preoperative antithyroidperoxidase antibody as a novel predictor of recurrence in papillary thyroid carcinoma. International journal of cancer, 144(6), 1414–1420.

Spencer C. A. (2011). Clinical review: Clinical utility of thyroglobulin antibody (TgAb) measurements for patients with differentiated thyroid cancers (DTC). The Journal of clinical endocrinology and metabolism, 96(12), 3615–3627.

Spencer, C., & Fatemi, S. (2013). Thyroglobulin antibody (TgAb) methods - Strengths, pitfalls and clinical utility for monitoring TgAb-positive patients with differentiated thyroid cancer. Best practice & research. Clinical endocrinology & metabolism, 27(5), 701–712.

Spencer, C. A., Takeuchi, M., Kazarosyan, M., Wang, C. C., Guttler, R. B., Singer, P. A., Fatemi, S., LoPresti, J. S., & Nicoloff, J. T. (1998). Serum thyroglobulin autoantibodies: prevalence, influence on serum thyroglobulin measurement, and prognostic significance in patients with differentiated thyroid carcinoma. The Journal of clinical endocrinology and metabolism, 83(4), 1121–1127.

Spencer, C. A., Bergoglio, L. M., Kazarosyan, M., Fatemi, S., & LoPresti, J. S. (2005). Clinical impact of thyroglobulin (Tg) and Tg autoantibody method differences on the management of patients with differentiated thyroid carcinomas. The Journal of clinical endocrinology and metabolism, 90(10), 5566–5575.

Sun, D., Zheng, X., He, X., Huang, C., Jia, Q., Tan, J., Zheng, W., Li, N., Wang, P., Wang, R., Liu, M.,
Zhao, L., Yuan, S., Meng, Z., & Fan, Y. (2020). Prognostic value and dynamics of antithyroglobulin antibodies for differentiated thyroid carcinoma. Biomarkers in medicine, 14(18), 1683–1692.
Trimboli, P., Zilioli, V., Imperiali, M., & Giovanella, L. (2017). Thyroglobulin autoantibodies before radioiodine ablation predict differentiated thyroid cancer outcome. Clinical chemistry and laboratory medicine, 55(12), 1995–2001. n

Xu, S., Huang, H., Qian, J., Liu, Y., Huang, Y., Wang, X., Liu, S., Xu, Z., & Liu, J. (2021). Prevalence of Hashimoto Thyroiditis in Adults With Papillary Thyroid Cancer and Its Association With Cancer Recurrence and Outcomes. JAMA network open, 4(7), e2118526. https://doi.org/10.1001/jamanetworkopen.2021.18526 Yoshida, H., Amino, N., Yagawa, K., Uemura, K., Satoh, M., Miyai, K., & Kumahara, Y. (1978). Association of serum antithyroid antibodies with lymphocytic infiltration of the thyroid gland: studies of seventy autopsied cases. The Journal of clinical endocrinology and metabolism, 46(6), 859–862.

#### **Figures legend**

**Figure 1**. Persistence of papillary thyroid carcinoma after thyroidectomy in patients with (PTC-LT) or without (PTC) lymphocytic thyroiditis at histology in two cohorts of patients: with detectable (A) or undetectable TgAbs (B) after thyroidectomy. Remission criteria: basal Tg <0.2 ng/mL (or recombinant human TSH-stimulated Tg <1 ng/mL), no evidence of structural thyroid disease and TgAbs <8 IU/mL.

**Figure 2**. Persistence of papillary thyroid carcinoma in patients with detectable or undetectable TgAb after thyroidectomy. Remission criteria: basal Tg <0.2 ng/mL (or recombinant human TSH-stimulated Tg <1 ng/mL), no evidence of structural thyroid disease and decreasing TgAb trend

	PTC-LT patients (n. 91)	PTC patients (n. 103)
Age at diagnosis	43.0 (33.0-50.0)	46.0 (37.0-55.0)
Sex <sup>a</sup>		````´´
$\mathbf{F}$	79 (86.8%)	72 (69.9%)
Μ	12 (13.2%)	31 (30.1%)
Remnant thyroid volume (mL)	0.1 (0-4.8)	0.1 (0-14.1)
Thyroid uptake at 24-h (%)	4.3 (1.6-9.0)	4.7 (2.3-9.9)
Histological variant:		
Follicular	30 (33.0%)	44 (42.7%)
Classic	48 (52.7%)	49 (47.6%)
Tall cells	8 (8.8%)	8 (7.8%)
Solid	5 (5.5%)	2 (1.9%)
Staging T		
1	38 (41.7%)	54 (52.4%)
2	19 (20.9%)	10 (9.7%)
3	34 (37.4%)	37 (35.9%)
4	0 (0.0%)	2 (2.0%)
Ν		
0	81 (89.0%)	88 (85.4%)
1	10 (11.0%)	15 (14.6%)
М		
0	90 (98.9%)	100 (97.1%)
1	1 (1.1%)	3 (2.9%)
ATA Risk		
Low	50 (54.9%)	62 (60.2%)
Intermediate	39 (42.9%)	35 (34.0%)
High	2 (2.2%)	6 (5.8%)
Total <sup>131</sup> I administered (mCi)	30 (30-426)	30 (30-680)
Additional surgical treatment	7 (7.7%)	12 (11.9%)
Tyrosine kinase inhibitor therapy	1 (1.1%)	1 (1.0%)

**Table 1:** Characteristics of patients with papillary thyroid carcinoma divided according to the presence (PTC-LT patients) or absence (PTC patients) of lymphocytic thyroiditis at histology.

Data are expressed as median with 25<sup>th</sup>-75<sup>th</sup> percentiles for age at diagnosis, remnant thyroid volume, thyroid uptake at 24-h and total <sup>131</sup>I administered or number with percent for sex, histological variants, staging, American Thyroid Association (ATA) risk, additional surgical treatment, tyrosine kinase inhibitor therapy.

<sup>a</sup> p=0.005.

**Table 2.** Effect of detectable thyroglobulin autoantibodies (TgAbs) and positive thyroperoxidase autoantibodies (TPOAbs) after total thyroidectomy and lymphocytic thyroiditis at histology on time to remission of papillary thyroid cancer considering TgAbs <8 IU/mL as remission criterion

HR= hazard ratio, CI=confidence interval

	HR	CI	р
Detectable TgAbs	0.54	0.35 - 0.83	0.005
after total thyroidectomy Positive TPOAbs	0.95	0.59 - 1.54	0.85
after total thyroidectomy Lymphocytic thyroiditis	0.74	0.48 - 1.13	0.16
at histology			

**Table 3.** Effect of detectable thyroglobulin autoantibodies (TgAbs) and positive thyroperoxidase autoantibodies (TPOAbs) after total thyroidectomy and lymphocytic thyroiditis at histology on time to remission of papillary thyroid cancer considering TgAb trend as remission criterion

HR= hazard ratio, CI=confidence interval

	HR	CI	р
Detectable TgAbs after total thyroidectomy	0.68	0.46 - 1.02	0.07
Positive TPOAbs after total thyroidectomy	1.39	0.89 - 2.17	0.14
Lymphocytic thyroiditis at histology	0.78	0.52 - 1.17	0.23



Figure 1

338x190mm (200 x 200 DPI)

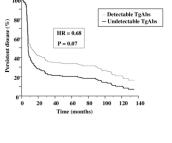

Figure 2

### 338x190mm (200 x 200 DPI)

**Supplementary Table 1:** Detectable and undetectable thyroglobulin autoantibodies (TgAbs), positive and negative thyroperoxidase autoantibodies (TPOAbs) in patients with papillary thyroid carcinoma and associated (PTC-LT patients) or absent (PTC patients) lymphocytic thyroiditis at histology. TgAb and TPOAb levels are also reported.

	PTC-LT patients (n. 91)	PTC patients (n. 103)	
TgAbs			
Detectable Undetectable <sup>a</sup>	66 (72.5%) 25 (27.5%)	17 (16.5%) 86 (83.5%)	
Levels (IU/mL) <sup>a</sup>	27.5 (0-2000)	0.0 (0-2000)	
TPOAbs			
Positive Negative <sup>a</sup>	42 (46.2%) 49 (53.8%)	3 (2.9%) 100 (97.1%)	
Levels (IU/mL) <sup>a</sup>	6.3 (0-1000)	0.0 (0-19)	

Undetectable TgAb: <8 IU/mL; detectable TgAb: ≥8 IU/mL.

Negative TPOAb: <10 IU/mL; positive TPOAb: ≥10 IU/mL.

Percent of positive for detectable and undetectabale TgAbs and TPOAbs, median and range for TgAb and TPOAb levels are reported. <sup>a</sup>p<0.001

**Supplementary Table 2.** Persistent papillary thyroid carcinoma at the end of follow up in patients with (PTC-LT patients) or without (PTC patients) lymphocytic thyroiditis at histology. Remission criteria: basal Tg <0.2 ng/mL (or recombinant human TSH-stimulated Tg <1 ng/mL), no evidence of structural disease and TgAbs <8 IU/mL or decreasing TgAb trend.

	Remission criterion: TgAbs <8 IU/mL				criterion: TgAb trend
	PTC-LT patients (n. 91)	PTC patients (n. 103)		PTC-LT patients (n. 91)	PTC patients (n. 103)
Structural thyroid disease or detectable Tg	9	16	Structural thyroid disease or detectable Tg	9	16
Detectable TgAbs	18	1	Stable or rising TgAbs	9	1
Total	27	17	Total	18	17