

# Contents lists available at ScienceDirect

# One Health

journal homepage: www.elsevier.com/locate/onehlt





# The pathology of co-infection with Usutu virus and *Plasmodium* spp. in naturally infected Eurasian blackbirds (*Turdus merula*)

Gianfilippo Agliani <sup>a,1</sup>, Giuseppe Giglia <sup>a,1</sup>, Erwin de Bruin <sup>a</sup>, Tjomme van Mastrigt <sup>b,c,d</sup>, Rody Blom <sup>e</sup>, Reina S. Sikkema <sup>c,f</sup>, Marja Kik <sup>a,g</sup>, Marion P.G. Koopmans <sup>f</sup>, Andrea Gröne <sup>a,g</sup>, Judith M.A. Van den Brand <sup>a,g,\*</sup>

- <sup>a</sup> Division of Pathology, Department of Biomolecular Health Sciences, Utrecht University, Utrecht, the Netherlands
- <sup>b</sup> Department of Animal Ecology, Netherlands Institute of Ecology (NIOO-KNAW), Wageningen, the Netherlands.
- <sup>c</sup> Vogeltrekstation Dutch Centre for Avian Migration and Demography (NIOO-KNAW), Wageningen, the Netherlands.
- <sup>d</sup> Wildlife Ecology and Conservation Group, Wageningen University & Research, Wageningen, the Netherlands.
- <sup>e</sup> Laboratory of Entomology, Plant Sciences Group, Wageningen University & Research, Wageningen, the Netherlands
- f Department of Viroscience, Erasmus Medical Center, Rotterdam, the Netherlands
- <sup>g</sup> Dutch Wildlife Health Centre, Utrecht University, Utrecht, the Netherlands

#### ARTICLE INFO

### Keywords: Arboviruses Zoonosis Co-infection Avian malaria Flaviviruses

# ABSTRACT

Usutu virus (USUV) is a mosquito-borne zoonotic flavivirus causing mortality in Eurasian blackbirds (Turdus merula) in Europe. In dead blackbirds, avian malaria co-infection due to mosquito-borne hemosporidians (e.g., Plasmodium spp.) has been reported. In humans, a similar co-infection of a flavivirus, Dengue virus, and Plasmodium spp. is causing increased severity of clinical disease. Currently, the effects of co-infection of arboviruses and hemosporidians in blackbirds remain unclear. This study investigates the rate of USUV and *Plasmodium* spp. co-infection in found-dead blackbirds (n = 203) from 2016 to 2020 in the Netherlands. Presence of Plasmodium spp. was evaluated by cytology (43/203; 21,2%), histopathology (94/186; 50,5%) and qPCR (179/203; 88,1%). The severity of histological lesions in USUV and *Plasmodium* spp. co-infected dead blackbirds (121/203; 59,6%) were compared with those in Plasmodium spp. single-infected cases. Additionally, since no knowledge is present on the infection rate on live birds and mosquitoes in the Netherlands, a small group of live blackbirds (n = 12)and selected in the field-collected mosquito pools (n = 96) in 2020 were tested for the presence of Plasmodium spp. The latter was detected in the tested live blackbirds by qPCR (8/10; 80%), and cytology (3/11; 27,3%) and in the mosquito pools by qPCR (18/96; 18,7%). For this study, co-infection between USUV and Plasmodium spp. was observed only in the dead blackbirds. The high Plasmodium spp. presence, associated with lower lesions score, in single infected found dead birds suggest a predominantly smaller pathogenic role as single agent. On the other hand, the higher histological lesion scores observed in USUV and Plasmodium spp. co-infected birds suggests a major pathogenic role for the virus or an increased severity of the lesions due to a possible interplay of the two agents.

## 1. Introduction

Usutu virus (USUV) is an emerging zoonotic mosquito-borne arbovirus (Family Flaviviridae, genus *Flavivirus*), that can cause disease and mortality mainly in passerine birds [1] and raptors in Europe [2–7]. USUV was first identified in 1959 in *Culex neavei* mosquitoes in former

Swaziland [8]. Its first detection in Europe dates to 2001, when an outbreak of disease with high mortality in passerines was reported in Vienna, Austria [2]. From retrospective studies on archived blackbird tissues, USUV was detected in the Tuscany region, Italy in 1996, suggesting an earlier introduction in Europe [9]. In recent years, continuous circulation has been reported in Europe [10], where its enzootic

<sup>\*</sup> Corresponding author at: Division of Pathology, Faculty of Veterinary Medicine, Utrecht University, Yalelaan 1, 3584 CL Utrecht, the Netherlands. E-mail addresses: g.agliani@uu.nl (G. Agliani), g.giglia@uu.nl (G. Giglia), e.debruin1@uu.nl (E. de Bruin), t.vanmastrigt@nioo.knaw.nl (T. van Mastrigt), rody. blom@wur.nl (R. Blom), R.sikkema@erasmusmc.nl (R.S. Sikkema), m.kik@uu.nl (M. Kik), m.koopmans@erasmusmc.nl (M.P.G. Koopmans), a.groene@uu.nl (A. Gröne), j.m.a.vandenbrand@uu.nl (J.M.A. Van den Brand).

<sup>&</sup>lt;sup>1</sup> GA and GG equally contributed to this manuscript and are sharing the first authorship.

transmission cycle is sustained by mosquitoes (*Culex* spp.) as vectors and several bird species as amplifying host. In the Netherlands, USUV was first reported in 2016, and is primarily associated with mortality in Eurasian blackbirds (*Turdus merula*) [6,7] and Great Gray Owls (*Strix nebulosa*) [6]. Tissue lesions described for USUV-infected birds were mainly foci of hepatocellular and splenic necrosis, myocardial necrosis and myocarditis, pneumonia and a lymphoplasmacytic encephalitis [5,7,11,12].

In blackbirds, avian malaria has been reported as a highly common co-morbidity [6,7,13]. Avian malaria is a common disease of birds with a variable etiology in which different genera of malaria parasites (hemosporidians) are identified, such as Plasmodium spp. which is the main pathogenic agent in birds [14]. Many bird species belonging to various families and orders are considered susceptible [15-17]. Despite the high rate of infection with hemosporidians described in the last years in Europe [7,13], the pathogenic effect of the *Plasmodium* spp. in the host is variable and still not fully understood. Avian malaria associated with tissue lesions and fatal disease has been reported in different avian species [15,17–19], with inflammation and necrosis in various affected organs (e.g., heart, spleen, liver, lung, brain), sometimes in clear association with micro-thrombosis and development of extraerythrocytic tissue stages [15–17,20–22]. In birds, both USUV and Plasmodium spp. infections show an overlapping pattern of lesions posing a challenge in the diagnosis and possibly in the definition of the actual cause of damage

The transmission of *Plasmodium* spp., as well as USUV, is mediated by mosquitoes (e.g., *Culex* spp.) acting as the main biological vector in Europe [23]. For USUV, data on vector abundance and virus positivity suggest a higher presence of the vector and virus circulation during Summer (July–September) [24,25]. Similarly, *Plasmodium* spp. detection increases during late summer and beginning of autumn (August–October) [26]. The close relationship between both, USUV and *Plasmodium* with their vector, results in a highly similar seasonality in the detection, infection and disease outbreak occurrence.

Flavivirus and *Plasmodium* spp. co-infections in humans have been previously reported mainly in Africa, India and South America [27–29]. Of these, Dengue virus and *P. falciparum* co-infection is one of the most concerning since an increase of clinical disease severity has been described for several human cases [27,29]. The similarities of the lesion patterns observed for the two agents possibly suggest, as in human clinical disease, a summative effect of the co-infection enhancing the lesion severity also for blackbirds, which so far remains unclarified.

This research aims to evaluate the effect of the co-infection comparing the severity of tissue lesions in USUV and *Plasmodium* spp. co-infected dead blackbirds with *Plasmodium* spp. single-infected cases. In addition, it investigates the prevalence of *Plasmodium* spp. and USUV in found dead blackbirds from 2016 to 2020 in the Netherlands and screened the presence of *Plasmodium* spp. infection in a selected subset of wild caught live blackbirds and mosquito pools in 2020.

# 2. Materials and methods

# 2.1. Animals and sampling materials

Between 2016 and 2020, dead blackbirds (N=203) were submitted to the Dutch Wildlife Health Centre (DWHC) to monitor circulating diseases in wild animals in the Netherlands [6,7]. The blackbirds were necropsied, organs were collected and both stored at  $-80~^{\circ}\mathrm{C}$  for molecular detection or fixed in 10% neutral buffered formalin for histopathology.

Wild blackbirds, both male and female, were caught using mist nets in 2020 in the Netherlands, sampled and equipped with a uniquely numbered aluminum ring (Dassenbos, Wageningen, the Netherlands:  $51^{\circ}58'59.0"N$ ,  $5^{\circ}39'19.3"$  E). The birds were bled by brachial venipuncture (KNAW-DEC licensed under protocol AVD801002015342 to H. van der Jeugd). Directly after bleeding, approximately  $5~\mu L$  of blood was

directly smeared onto a slide for later examination. A dry blood spot (DBS) card was used to sample and store the blood for molecular detection of *Plasmodium* spp. in live birds. A selected subset (N=12) of the birds, based on the time of collection (June–December 2020) and the availability of DBS cards and blood smears was tested for the identification of *Plasmodium* spp. For each individual bird, only one sample was included in the analysis to avoid pseudo-replication.

At 16 bird sampling sites in the Netherlands, mosquitoes were trapped for 15 weeks, from early July 2020 until early October 2020. At each site, mosquitoes were trapped for one night per week, using BG-Pro (Biogents GmbH, Regensburg, Germany) traps, using molassesfermentation (250 g of molasses, 17.5 g instant dry yeast, and  $\sim 1.8$  L tap water) as CO<sub>2</sub>-source [30]. Mosquitoes were morphologically identified following the identification key of Becker et al. (2020) [31]. Since adult *Culex pipiens* and *Culex torrentium* females are morphologically nearly identical, they were classified as *Cx. pipiens/torrentium*. Subsequently, mosquitoes were pooled in pools with a maximum of ten mosquitoes per pool. Pools of *Culex pipiens/torrentium* (N=96) were selected from each sampling location based on the time of collection (July–September 2020) when higher prevalence of *Plasmodium* spp. in mosquitoes is expected [26].

# 2.2. Histopathology and cytology

For histopathology, after routine processing and paraffin embedding,  $3{\text -}5~\mu m$  sections of all tissues were routinely stained with haematoxylin & eosin (H&E). To determine the severity of the lesions, a semi-quantitative scoring system was defined based on USUV and *Plasmodium* spp. most affected organs (liver, spleen, heart, brain, lung) as previously reported [7]. Additionally, presence of *Plasmodium* spp. specific features (malarial pigment and extra-erythrocytic stages of the parasite) were identified based on literature criteria [32] and subsequently scored with the same system, in brief: severity was estimated based on percentage of tissue affected as follows: absent (grade 0; normal tissue), mild (grade 1; < 20%), moderate (grade 2; 20–60%) and severe (grade 3; > 60%).

For the cytological direct detection of hemosporidians, impression smears of liver, spleen and lung of the found dead birds were performed during necropsy, and rapidly stained with Hemacolor (Merck, Darmstadt, Germany) according to a standard manufacturer's protocol. Blood smears prepared from blood samples of 12 live blackbirds and stained with the May Grünwald-Giemsa staining according to a standard protocol were available for hemosporidian detection.

# 2.3. USUV and hemosporidians molecular detection and sequencing

# 2.3.1. Usutu virus

For USUV, molecular detection was performed as described previously by Oude Munnink et al. 2020 [33]. Brain tissue samples (N = 200) collected from blackbirds during post-mortem investigation were homogenized in 300uL tissue lysis buffer (MagNA Pure DNA Tissue Lysis Buffer) using the Fastprep bead beater (4.0 m/s for 10 s), RNA extraction and USUV RT-PCRs were performed with an additional dilution step, where 60uL homogenized sample was added to 540uL VTM (or DMEM) and 600uL External lysis buffer. Phocine distemper virus (PDV) was used as an internal control [34,35]. Throat and cloaca swabs of live blackbirds were stored in Virus Transport Medium (VTM). 600 uL of MagNA Pure 96 External Lysis Buffer (Manufactured by Roche: https://lifescie nce.roche.com/en\_nl/products/magna-pure-96-external-lysis-buffer. html) was added to 600 uL of sample and RNA extraction was performed on a MagNA Pure 96 Instrument (MagNA Pure 96 Instrument (roche. com)). USUV RT-PCRs [34,35] were performed, using Phocine distemper virus (PDV) as an internal control. For USUV investigation, mosquito pools were tested according to the protocol reported by Blom et al., 2023 [36].

#### 2.3.2. Hemosporidians

For the molecular detection of *Plasmodium* spp., DNA was extracted from DBS cards (N=11) using a DNeasy blood kit (Qiagen) for live blackbirds, and a DNeasy tissue kit (Qiagen) for samples of lung (N=184) and liver (N=185) collected from dead blackbirds and stored at -20 °C and pools of homogenized mosquitoes (N=96), following the

manufacturer's instructions.

A novel real-time qPCR method was used for the detection of *Plasmodium* spp. using the non-coding region of mitochondrial DNA, adapted from Ciloglu et al. (2019) [37]. Two microliter of extracted DNA was added to a PCR mix containing 6 pmol of primer, 4 pmol of probe in iTaq universal probes reaction mix (Biorad, California, USA).

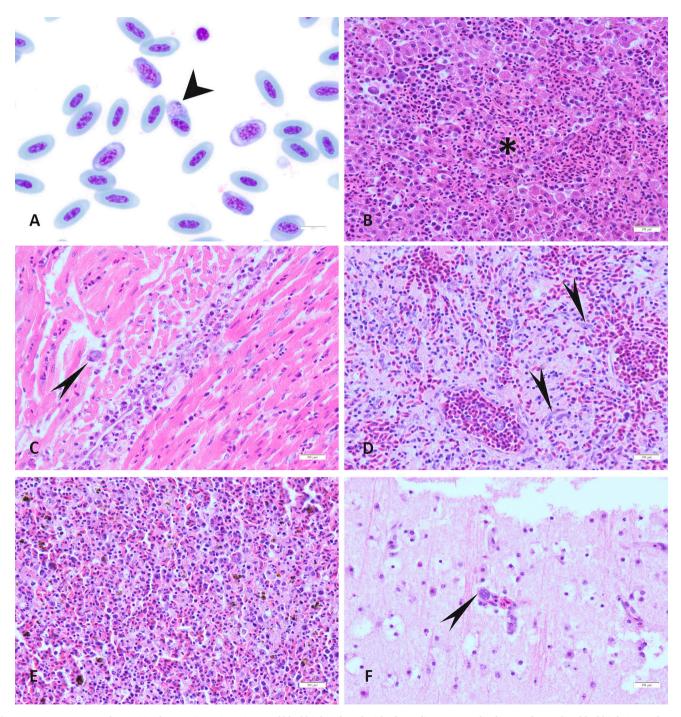

Fig. 1. Lesion patterns and parasitic elements in various tissues of blackbirds infected with *Plasmodium* spp. A. Blood smear from a live blackbird; An erythrocyte shows a round (about 4–6  $\mu$ m in diameter) light bluish intracytoplasmic element (gametocyte) (short arrowhead) associated with malarial pigment (hemozoin) (x1000). B—F. Histological section of: B. liver; Focal-extensive area of necrosis (\*) associated with inflammatory infiltrates and exoerythrocytic *Plasmodium* spp. stages (x400) represented as intracytoplasmic oval structure, up to 60  $\mu$ m in diameter, containing numerous round 1  $\mu$ m basophilic elements (merozoites). C. myocardium; A single intra-histiocytic exoerythrocytic *Plasmodium* spp. stage (long arrowhead) is seen in areas of myocarditis (x400). D. lung; Numerous exoerythrocytic *Plasmodium* spp. stage (phanerozoite) in pulmonary capillaries (long arrowhead) represented as an elongated structure, up to 80–100  $\times$  20  $\mu$ m, containing numerous round 1  $\mu$ m in diameter basophilic elements (merozoites), are associated with pulmonary edema (x400). E. spleen; Multifocal necrosis and aggregates of brown granular malarial pigment (hemozoin) (x40). F. brain; exoerythrocytic *Plasmodium* spp. stage (phanerozoite) (long arrowhead) in a cerebral capillary surrounded by rare lymphocytes (x400).

Primers used for amplification were: forward primer PMF (5'- TGCAG-GACGGAGATTACCCGAC-3') and reverse primer PMR ACCCGGGAAACCGGCGCTAC-3'). For confirmation of the product a probe was added, PMP (5'- CCGGCATCAATGATAAACGGCGG-3'), labelled with a 6FAM (5'-end) and blackhole quencher 1 (3'-end). Thermal cycling protocol was performed using a CFX connect (Biorad, California, USA) and started with 95 °C for 5 min, a denaturing at 95 °C for 5 s, annealing at 56 °C for 3 s and extension at 60 °C for 30 s were repeated for 45 cycles. For typing and confirmation of the qPCR results, a nested PCR (reference method) was used to amplify a part of the cytochrome b gene [38]. PCR products from the nested-PCR were analyzed on 2% agarose gels to determine positivity (expected band size 525 bp). Products from the nested PCR were sequenced through an external Sanger sequencing service (Macrogen, the Netherlands) on a subset of 4 dead blackbirds to confirm the presence of *Plasmodium* spp. suggested by the histological evidence of exo-erythrocytic stages morphologically compatible with this genus of parasites.

# 2.4. Statistical analysis

All statistical analyses were performed using SPSS 28.0 software (IBM, SPSS Inc., Chicago, IL, USA). To compare differences in the lesion severity scores between *Plasmodium* spp. single infected and co-infected animals, a Mann-Whitney U test was performed. Blackbirds were considered in the group of *Plasmodium* spp. single infection, when histology and qPCR were positive for *Plasmodium* spp. and negative for USUV. Fischer-Freeman-Halton Exact Test was used to assess association between malarial pigment (hemozoin) and presence of exoerythrocytic stages of *Plasmodium* spp. The statistical significance of each test was set at  $p \leq .05$ .

# 3. Results

# 3.1. Histopathology and cytology

Upon histology, exoerythrocytic parasites morphologically compatible with *Plasmodium* spp. were detected in 94/186 (50,53%) examined birds (due to autolysis, tissues were not available for all 203 birds). Of the histologically positive birds, 91/94 (96.8%) were also positive with the qPCR.

Exoerythrocytic tissue stages (phanerozoites) were observed in endothelial cells (in lungs and brains) and in macrophages (in liver and spleen) (Fig. 1). Most commonly, exoerythrocytic tissue stages were seen in the lung (83/94; 88,29%) and in the liver (42/94; 44,68%). Additionally, the presence of hemozoin (*Plasmodium*-related pigment) was significantly associated with the presence of the parasite (p < .001). Regarding lesion severity, the score was significantly (p < .001) higher in the co-infected birds, for both necrosis and inflammation, in tissue sections of spleen, heart and brain.

On cytological examination of blood smears from live and dead birds, intra-erythrocytic hemosporidian gametocytes, with morphology consistent with *Plasmodium* spp. [39] were seen in 43/203 (21,2%) dead blackbirds and in 3/11 (27,3%) live blackbirds.

# 3.2. USUV and hemosporidian molecular detection and sequencing

In the dead blackbirds collected in 2016–2020, 129/203 (63,5%) were positive for USUV [7]. *Plasmodium* spp. was detected in 179/203 (88,1%) of the dead blackbirds in qPCR. Specifically, for the liver 169/203 (83,2%) were positive and similar results were seen for the lung 167/203 (82,2%). The total number of positive animals for both USUV and *Plasmodium* was 121/203 (59,6%), *Plasmodium* spp. single infection was reported in 52/203 (25,6%) blackbirds, no USUV single infected animals were identified in our evaluation and only 14 (6,8%) of the birds were negative for both agents, as reported in Table 1. The dead blackbirds were sent in during all months of the year, however, although

**Table 1**USUV and *Plasmodium* spp. co-infection rate in dead Eurasian blackbirds between 2016 and 2020.

		Plasmodium spp.			
· <u></u> -		Positive	Negative		
USUV	Positive Negative	121/203 (59,6%) 52/203 (25,6%)	0/203 (0%) 14/203 (6,9%)		

*Plasmodium* spp. infections can be detected almost year-round in blackbirds in the Netherlands, a clear peak incidence was observed in late summer to autumn which corresponded to the period of the year when USUV was detected, namely from July to October (Fig. 2) [7]. Based on the results of sequencing of amplified cytochrome B gene (GenBank accession numbers: OQ674234 - OQ674237), all 4 samples examined cluster within the group of avian *Plasmodium* spp.

To determine the presence of *Plasmodium* spp. in live birds, blood samples from live blackbirds were tested and 8/10 (80%) were positive. 18/96 (18,75%) pools collected from 7 different location, between July and September 2020, with 161 individuals in total were found positive for *Plasmodium* spp. by qPCR. None of the live blackbirds and mosquito pools selected based on our criteria were positive for USUV (unpublished data), therefore evaluation of co-infection in these cases was not possible in the present study. Data regarding infection for *Plasmodium* spp. in live and dead blackbirds and mosquitoes are summarized in Table 2.

#### 3.3. Statistical analysis

Results of the statistical analysis showed that the hepatocellular necrosis score was higher in the co-infection group than in the single infection group (p < .050). The score of hepatitis was not increased in cases of co-infection (p > .050). Myocardial necrosis (p < .001), myocarditis (p < .001), splenic necrosis (p < .001) and splenitis (p < .001), as well as encephalitis (p < .001) and necrosis (p < .001) in the central nervous system were significantly higher in cases of co-infection compared to *Plasmodium* spp. single infection (Fig. 3)

Association was statistically significant for the presence of exoerythrocytic stages and malarial pigment (hemozoin) in the liver, spleen, heart, brain, lungs (p < .001). The presence of exoerythrocytic stages of the parasite and the score of extramedullary haematopoiesis was not significant for any of the organs examined (p > .050).

# 4. Discussion

Co-infection with USUV and hemosporidian parasites has been described in blackbirds [13]. This study demonstrates that in the Netherlands a large percentage of found dead blackbirds (2016–2020) was infected with USUV and *Plasmodium* spp. and furthermore highlighted a higher lesions severity in co-infected blackbirds compared to *Plasmodium* spp. single infected ones. Additionally, the presence of *Plasmodium* spp. was evaluated in a selected subset of live caught blackbirds and mosquito pools, sampled in the Netherlands in 2020.

In birds, USUV and *Plasmodium* spp. infection are both associated with similar patterns of damage [7,15–17,20–22]. Similar tropism is also seen since both, USUV and *Plasmodium* spp. infect host's endothelial cells and macrophages [7,40]. This study showed an increased severity of lesions in multiple organs (liver, spleen, heart, brain, and lungs) when both USUV and *Plasmodium* spp. were present, compared to cases only infected with *Plasmodium* spp. that showed only mild damage. The reason of the increased severity of lesions in cases of co-infection may be the sum of the damage (necrosis and inflammation) caused by the virus and the parasite. Another possibility would be a possible enhancing effect of one agent on the other (e.g., decrease immune response and increase viral or parasitic replication). As reported in literature, the shared tropism for endothelial cells and macrophages of USUV [7] and

G. Agliani et al. One Health 16 (2023) 100534

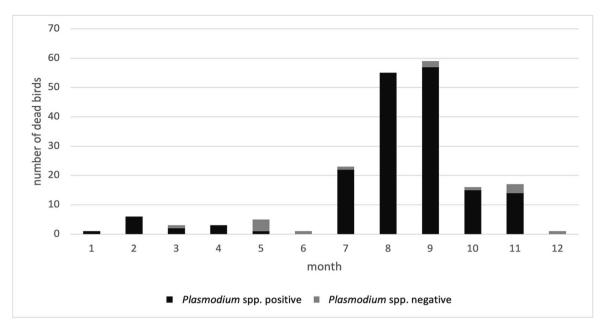

Fig. 2. Year-round (2016–2020) presence of Plasmodium spp. in e ither the liver or the lung of found dead Eurasian blackbirds.

**Table 2**Summary of *Plasmodium* spp. positive live and dead Blackbirds and mosquitoes.

	Live blackbirds		Dead blackbirds			Mosquitoes
	Cytology	qPCR	Cytology	Histology	qPCR	qPCR
Plasmodium spp.	3/11 (27,3%)	8/10 (80%)	43/203 (21,2/%)	94/186 (50,5%)	179/203 (88,1%)	18/96 (18,7%)

Plasmodium spp. [40] could suggest in case of co-infection a mechanism of increasing virus uptake in cells, facilitation of entry in tissue cells in the hosts, possibly influencing each other's pathogenicity. Suppression of host T-cell mediated immune response due to Plasmodium spp. infection is reported in humans and murine models of malaria [41]. This was not observed in birds experimentally infected with hemosporidians, however, the long-term costs of maintaining an immune reaction during a chronic infection can impair the building of an efficient response against other agents even more so in wild animals with low food resources and higher stress [42].

Due to the absence of cases with single USUV infection in this study, the understanding of the specific single effect of USUV is difficult to compare to the effect of the co-infection with *Plasmodium* spp.; nevertheless, despite the lack of a group of single USUV infection cases, more severe lesions were present in the co-infected cases suggesting a causative relationship with USUV activity (e.g., neuronal necrosis) rather than with *Plasmodium* spp. alone or a possible interplay between the two pathogens, whose nature needs to be further investigated.

A similar pattern as seen in the blackbirds was demonstrated in human co-infection between *Plasmodium* spp. and Dengue virus (DENV) which is associated with an increased severity of clinical disease in co-infected individuals compared to single infected ones [27]. Little is known on flavivirus and *Plasmodium* co-infection associated pathology and on the possible interplay of the two pathogens. Even though *Culex* mosquitoes often feed on humans, the latter do not become infected with avian *Plasmodium* species, nevertheless the study of the pathology and pathogenetic mechanisms behind the co-infections in birds can provide useful insights to better understand the effect of co-infection on the associated human diseases.

To confirm the presence of *Plasmodium* spp. parasites observed in histology, a novel qPCR performed in this study was designed to be specific for *Plasmodium* spp. and highlighted a high parasite prevalence

in dead blackbirds in the Netherlands. Next to that, sequencing was performed on selected cases and confirmed Plasmodium spp.. Identification of the species of Plasmodium involved in the infection represents an important further step of the investigation on co-infections. For instance, some host-adapted species of Plasmodium are minimally pathogenic for birds [43], while others have been described as pathogenic for wild birds in both natural and experimental infection. Plasmodium relictum has been associated with decline of birds' population in both European [44] and non-European [45] countries, and high mortality was observed in wild birds experimentally infected with Plasmodium homocircumflexum [46]. Furthermore, multispecies Plasmodium infection in the same bird are reported in literature [47] and might influence the severity of the associated disease. The investigation of the role of specific Plasmodium lineages in in both co-infected and single infected birds goes beyond the scope of this paper, nevertheless, remains an important open question for future investigations.

Due to the high variability in lineages, the pathogenic potential of Plasmodium spp. in nature is not fully established. Therefore, Plasmodium spp. was tested in the blood of live blackbirds caught in a project during a selected time period to compare with the dead birds in the same period (2020). A similar rate of positive samples was identified by cytology and qPCR between live and dead blackbirds, with higher sensitivity of the qPCR. The similar rate of *Plasmodium* spp. detection in dead blackbirds' liver and lungs suggest their comparable suitability for diagnostic purposes. Co-infection between USUV and Plasmodium spp. was not observed in the live blackbirds included in the present study, however the high number of live animals infected with Plasmodium spp. suggests a low pathogenic effect of the parasite in blackbirds, nevertheless, the parasite can act as population modulator reducing the fitness and increasing the susceptibility to other pathogens of infected individuals [42]. Only few studies investigated co-infection between flaviviruses such as WNV and USUV and Plasmodium spp. and the mutual effect of

G. Agliani et al. One Health 16 (2023) 100534

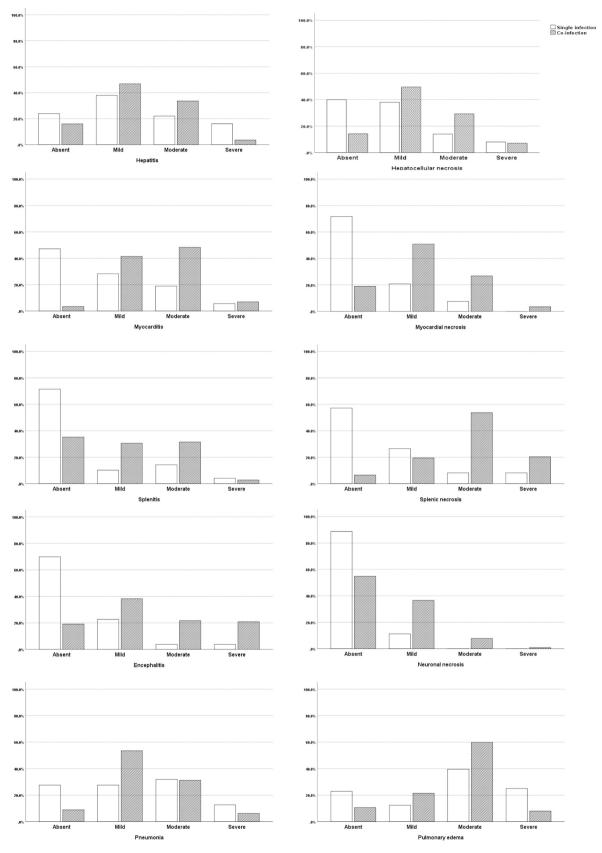

Fig. 3. Lesion severity scores by histopathology of *Plasmodium* spp. single infected and USUV co-infected blackbirds.

the two agents remains unclear [6,48,49]. Several studies assessed the prevalence of blood parasites and their impact on wild bird populations in Europe [44,50]. One study reported higher prevalence of hemosporidians in live blackbirds through PCR-RFLP [51] compared to blood smears in concordance to this study suggesting a higher sensitivity of the PCR. Limitations of the direct identification of hemosporidians (e.g., Plasmodium spp.) on microscopy are due to the limited amount of tissue examined, reducing the chances of detection and appointing the PCR as elective choice for parasite screening in birds. Nevertheless, when PCR is not available, a combination of cytological and histologic examination could increase the chance of Plasmodium spp. detection.

Several mosquito species are reported as possible vectors of Plasmodium spp. while in Europe [52] a higher prevalence is seen in Cx. pipiens mosquitoes compared to others [48,50]. According to mosquitoes' host preference studies, Cx. pipiens in Europe feed mainly on birds, including blackbirds as one of the most reported species [53,54]. In the selected mosquito pools sampled within the same period as the live birds in 2020 in the Netherlands, a high presence of *Plasmodium* spp. (18,7%) in Cx. pipiens and Cx. torrentium mosquitoes was detected similarly to what was reported in other European countries [26,50,55]. Since a strict seasonality is reported for *Plasmodium* spp. prevalence in the vector, for this study, were selected mosquitoes sampled between late Summer and beginning of Autumn, the period during which higher prevalence of the parasite is reported in the vector [26]. Furthermore, high prevalence of the parasite in the vector correlates with the high prevalence in blackbirds observed in the present study. Identification of co-infection between USUV and Plasmodium spp. was not applicable to the present study due to lack of positive USUV mosquito pools and remains an interesting question for future investigations.

## 5. Conclusion

Co-infection of USUV and *Plasmodium* spp. caused more severe lesions compared to *Plasmodium* spp. single infection suggesting either a possible summative pathogenic effect or an interplay of the two pathogens. From a One-Health perspective, this study suggests similarities in the more severe disease of co-infection between flaviviruses and *Plasmodium* spp. as was seen in blackbirds with USUV and in humans with DENV. This may be important in future outbreaks with such pathogens in the light of climate change and the spread of mosquito borne diseases. For pandemic preparedness, next to investigating dead birds for monitoring and surveillance purposes, investigating live birds and mosquitos for mosquito borne pathogens, including flaviviruses but also *Plasmodium* spp. is needed.

# **Author statement**

GA and GG conceived the idea of the manuscript, conceptualization, formal analysis, writing and review of the manuscript. EB, RS, TM and MK contributed with methodology, investigation, and review of the manuscript. MPGK, AG and JvdB contributed with conceptualization, funding acquisition, and review of the manuscript.

## **Funding**

This publication is part of the project 'Preparing for vector-borne virus outbreaks in a changing world: a One Health Approach' (NWA.1160.1S.210) which is (partly) financed by the Dutch Research Council (NWO).

# Declaration of competing interest

The authors declare that they have no known competing financial interests or personal relationships that could have appeared to influence the work reported in this paper.

## Data availability

Data will be made available on request.

# Acknowledgement

The authors thanks the DWHC for the help, the animals' collection and the continuous work done on the field monitoring circulating and emerging diseases in the Netherlands. Additionally, the authors thanks the OH-PACT group involved at any level of this research and the SOVON group (Henk van der Jeugd, Louie Krol, Maarten Schrama and Sander Koenraadt), for the help in the collection and identification of birds and mosquitoes. We thank Anne van der Linden, Irina Chestakova, Famke Schaafsmaa and Alinda Berends for their laboratory analyses and technical assistance.

#### References

- [1] E. Benzarti, M. Sarlet, M. Franssen, D. Cadar, J. Schmidt-Chanasit, J.F. Rivas, A. Linden, D. Desmecht, M. Garigliany, Usutu virus epizootic in Belgium in 2017 and 2018: evidence of virus Endemization and ongoing introduction events, Vector-Borne Zoonot. Diseas. 20 (2020). https://doi.org/10.1089/vbz.2019.2469.
- [2] H. Weissenböck, J. Kolodziejek, K. Fragner, R. Kuhn, M. Pfeffer, N. Nowotny, Usutu virus activity in Austria, 2001–2002, Microbes Infect. 5 (2003) 1132–1136, https://doi.org/10.1016/S1286-4579(03)00204-1.
- [3] U. Ziegler, H. Jöst, K. Müller, D. Fischer, M. Rinder, D.T. Tietze, K.-J. Danner, N. Becker, J. Skuballa, H.-P. Hamann, S. Bosch, C. Fast, M. Eiden, J. Schmidt-Chanasit, M.H. Groschup, Epidemic Spread of Usutu Virus in Southwest Germany in 2011 to 2013 and monitoring of wild birds for Usutu and West Nile viruses, Vector-Borne Zoonot. Diseas. 15 (2015) 481–488, https://doi.org/10.1089/ vbz.2014.1746.
- [4] M. Garigliany, A. Linden, G. Gilliau, E. Levy, M. Sarlet, M. Franssen, E. Benzarti, A. Derouaux, F. Francis, D. Desmecht, Usutu virus, Belgium, 2016, Infection, Genetics Evol. 48 (2017) 116–119, https://doi.org/10.1016/j. meegid.2016.12.023.
- [5] U. Höfle, V. Gamino, I.G. Fernández de Mera, A.J. Mangold, J.A. Ortíz, J. de la Fuente, Usutu virus in migratory song thrushes, Spain, Emerg. Infect. Dis. 19 (2013) 1173–1175, https://doi.org/10.3201/eid1907.130199.
- [6] J.M. Rijks, M. Kik, R. Slaterus, R. Foppen, A. Stroo, J. Ijzer, J. Stahl, A. Gröne, M. Koopmans, H. van der Jeugd, C. Reusken, Widespread Usutu virus outbreak in birds in the Netherlands, 2016, Eurosurveillance. 21 (2016), https://doi.org/10.2807/1560-7917.ES.2016.21.45.30391.
- [7] G. Giglia, G. Agliani, B.B.O. Munnink, R.S. Sikkema, M.T. Mandara, E. Lepri, M. Kik, J. Ijzer, J.M. Rijks, C. Fast, M.P.G. Koopmans, M.H. Verheije, A. Gröne, C.B. E.M. Reusken, J.M.A. van den Brand, Pathology and pathogenesis of Eurasian blackbirds (Turdus merula) naturally infected with Usutu virus, Viruses. 13 (2021) 1481, https://doi.org/10.3390/v13081481.
- [8] M. Clé, C. Beck, S. Salinas, S. Lecollinet, S. Gutierrez, P. Van de Perre, T. Baldet, V. Foulongne, Y. Simonin, Usutu virus: a new threat? Epidemiol. Infect. 147 (2019) 232, https://doi.org/10.1017/S0950268819001213.
- [9] H. Weissenböck, T. Bakonyi, G. Rossi, P. Mani, N. Nowotny, Usutu virus, Italy, 1996, Emerg. Infect. Dis. 19 (2013) 274–277, https://doi.org/10.3201/ pid1000131101
- [10] T. Vilibic-Cavlek, T. Petrovic, V. Savic, L. Barbic, I. Tabain, V. Stevanovic, A. Klobucar, A. Mrzljak, M. Ilic, M. Bogdanic, I. Benvin, M. Santini, K. Capak, F. Monaco, E. Listes, G. Savini, Epidemiology of Usutu virus: the European scenario, Pathogens. 9 (2020) 699, https://doi.org/10.3390/pathogens9090699.
- [11] S. Chvala, J. Kolodziejek, N. Nowotny, H. Weissenböck, Pathology and viral distribution in fatal Usutu virus infections of birds from the 2001 and 2002 outbreaks in Austria, J. Comp. Pathol. 131 (2004) 176–185, https://doi.org/ 10.1016/j.jcpa.2004.03.004.
- [12] M.M. Garigliany, D. Marlier, K. Tenner-Racz, M. Eiden, D. Cassart, F. Gandar, M. Beer, J. Schmidt-Chanasit, D. Desmecht, Detection of Usutu virus in a bullfinch (*Pyrrhula pyrrhula*) and a great spotted woodpecker (*Dendrocopos major*) in north-West Europe, Vet. J. 199 (2014) 191–193, https://doi.org/10.1016/j. bii/2013.10.017
- [13] L.O. Rouffaer, M. Steensels, M. Verlinden, M. Vervaeke, R. Boonyarittichaikij, A. Martel, B. Lambrecht, Usutu virus epizootic and plasmodium coinfection in Eurasian blackbirds (Turdus merula) in Flanders, Belgium, J. Wildl. Dis. 54 (2018) 859–862, https://doi.org/10.7589/2017-07-163.
- [14] G. Valkiunas, T.A. Iezhova, Exo-erythrocytic development of avian malaria and related haemosporidian parasites, Malar. J. 16 (2017) 1–24, https://doi.org/ 10.1186/s12936-017-1746-7.
- [15] P.A. Taunde, M.V. Bianchi, L. Perles, F.S. da Silva, T.N. Guim, R.A. Stadler, M. R. André, D. Driemeier, S.P. Pavarini, Pathological and molecular characterization of avian malaria in captive Magellanic penguins (Spheniscus magellanicus) in South America, Parasitol. Res. 118 (2019) 599–606, https://doi.org/10.1007/s00436-018-6155-5
- [16] E.S. Martinsen, I.F. Sidor, S. Flint, J. Cooley, M.A. Pokras, Documentation of malaria parasite (plasmodium spp.) infection and associated mortality in a

- common loon (*Gavia immer*), J. Wildl. Dis. 53 (2017) 859–863, https://doi.org/ 10.7589/2016-08-195.
- [17] M. Ilgunas, D. Bukauskaite, V. Palinauskas, T.A. Iezhova, N. Dinhopl, N. Nedorost, C. Weissenbacher-Lang, H. Weissenböck, G. Valkiunas, Mortality and pathology in birds due to plasmodium (Giovannolaia) homocircumflexum infection, with emphasis on the exoerythrocytic development of avian malaria parasites, Malar. J. 15 (2016) 1–11, https://doi.org/10.1186/s12936-016-1310-x.
- [18] M.R. Alley, R.A. Fairley, D.G. Martin, L. Howe, T. Atkinson, An outbreak of avian malaria in captive yellowheads/mohua (mohoua ochrocephala), N. Z. Vet. J. 56 (2008) 247–251, https://doi.org/10.1080/00480169.2008.36842.
- [19] M.E. Banda, L. Howe, B.D. Gartrell, K. McInnes, S. Hunter, N.P. French, A cluster of avian malaria cases in a kiwi management programme, N. Z. Vet. J. 61 (2013) 121–126, https://doi.org/10.1080/00480169.2012.736130.
- [20] R. Vanstreels, R. da Silva-Filho, C. Kolesnikovas, R. Bhering, V. Ruoppolo, S. Epiphanio, M. Amaku, F. Junior, É. Braga, J. Catão-Dias, Epidemiology and pathology of avian malaria in penguins undergoing rehabilitation in Brazil, Vet. Res. 46 (2015) 30, https://doi.org/10.1186/s13567-015-0160-9.
- [21] J.K. Verwey, A. Peters, D. Monks, S.R. Raidal, Spillover of avian haemosporidian parasites (Haemosporidia: plasmodium) and death of captive psittacine species, Aust. Vet. J. 96 (2018) 93–97, https://doi.org/10.1111/avj.12671.
- [22] S. Nardoni, F. Parisi, G. Rocchigiani, R. Ceccherelli, F. Mancianti, A. Poli, Haemoproteus spp. and Leucocytozoon californicus coinfection in a Merlin (*Falco colombarius*), Pathogens. 9 (2020) 263, https://doi.org/10.3390/pathogens9040263.
- [23] M.C.I. Medeiros, R.E. Ricklefs, J.D. Brawn, M.O. Ruiz, T.L. Goldberg, G.L. Hamer, Overlap in the seasonal infection patterns of avian malaria parasites and west nile virus in vectors and hosts, Am. J. Trop. Med. Hyg. 95 (2016) 1121–1129, https:// doi.org/10.4269/ajtmh.16-0236.
- [24] M. Calzolari, P. Bonilauri, R. Bellini, A. Albieri, F. Defilippo, G. Maioli, G. Galletti, A. Gelati, I. Barbieri, M. Tamba, D. Lelli, E. Carra, P. Cordioli, P. Angelini, M. Dottori, Evidence of simultaneous circulation of West Nile and Usutu viruses in mosquitoes sampled in Emilia-Romagna region (Italy) in 2009, PLoS One 5 (2010), e14324, https://doi.org/10.1371/journal.pone.0014324.
- [25] M. Eiden, P. Gil, U. Ziegler, I. Rakotoarivony, A. Marie, B. Frances, G. L'Ambert, Y. Simonin, V. Foulongne, M.H. Groschup, S. Gutierrez, M. Eloit, Emergence of two Usutu virus lineages in Culex pipiens mosquitoes in the Camargue, France, Infect. Genet. Evol. 61 (2018) (2015) 151–154, https://doi.org/10.1016/j. meegid.2018.03.020.
- [26] M. Ferraguti, J. Martínez-de la Puente, J. Muñoz, D. Roiz, S. Ruiz, R. Soriguer, J. Figuerola, Avian plasmodium in Culex and Ochlerotatus mosquitoes from southern Spain: effects of season and host-feeding source on parasite dynamics, PLoS One 8 (2013). https://doi.org/10.1371/journal.pone.0066237.
- [27] L. Epelboin, M. Hanf, P. Dussart, S. Ouar-Epelboin, F. Djossou, M. Nacher, B. Carme, Is dengue and malaria co-infection more severe than single infections? A retrospective matched-pair study in French Guiana, Malar. J. 11 (2012), https:// doi.org/10.1186/1475-2875-11-142.
- [28] R. Kariyawasam, C. Lecce, K. Tan, A.K. Boggild, Don't forget co-infections! A case of intercurrent plasmodium vivax and dengue infection in a traveler to India and the Caribbean, Travel Med. Infect. Dis. (2019), https://doi.org/10.1016/j. tmaid 2019.04.014
- [29] B.R.T. Galani, D.W. Mapouokam, F.B.N. Simo, H. Mohamadou, P.D.D. Chuisseu, N. Y. Njintang, P.F. Moundipa, Investigation of dengue-malaria coinfection among febrile patients consulting at Ngaoundere regional hospital, Cameroon, J. Med. Virol. 93 (2021) 3350–3361, https://doi.org/10.1002/JMV.26732.
- [30] R.S. Sikkema, M. Schrama, T. van den Berg, J. Morren, E. Munger, L. Krol, J.G. van DerBeek, R. Blom, I. Chestakova, A. van der Linden, M. Boter, T. van Mastrigt, R. Molenkamp, C.J.M. Koenraadt, J.M.A. van den Brand, B.B.O. Munnink, M.P. G. Koopmans, H. van der Jeugd, Detection of west nile virus in a common whitethroat (curruca communis) and culex mosquitoes in the Netherlands, 2020, Eurosurveillance. 25 (2020), https://doi.org/10.2807/1560-7917.
  ES.2020.25.40.2001704.
- [31] Becker Norbert, Petric Dusan, Zgomba Marija, Boase Clive, M. Madon Minoo, Dahl Christine, Kaiser Achim, Mosquitoes: Identification, Ecology and Control, 3rd ed, Springer Nature, 2020.
- [32] G. Valkiunas, T.A. Iezhova, Keys to the avian malaria parasites, Malar. J. 17 (2018) 17–19, https://doi.org/10.1186/s12936-018-2359-5.
- [33] B.B. Oude Munnink, E. Münger, D.F. Nieuwenhuijse, R. Kohl, A. van der Linden, C. M.E. Schapendonk, H. van der Jeugd, M. Kik, J.M. Rijks, C.B.E.M. Reusken, M. Koopmans, Genomic monitoring to understand the emergence and spread of Usutu virus in the Netherlands, 2016-2018, Sci. Rep. 10 (2020), https://doi.org/10.1038/s41598-020-59692-y.
- [34] H. Jöst, A. Bialonski, D. Maus, V. Sambri, M. Eiden, M.H. Groschup, S. Günther, N. Becker, J. Schmidt-Chanasit, Isolation of Usutu virus in Germany, Am. J. Trop. Med. Hyg. 85 (2011), https://doi.org/10.4269/ajtmh.2011.11-0248.
- [35] B. Nikolay, M. Weidmann, A. Dupressoir, O. Faye, C.S. Boye, M. Diallo, A.A. Sall, Development of a Usutu virus specific real-time reverse transcription PCR assay based on sequenced strains from Africa and Europe, J. Virol. Methods 197 (2014), https://doi.org/10.1016/j.jviromet.2013.08.039.

- [36] R. Blom, M.J.J. Schrama, J. Spitzen, B.F.M. Weller, A. van der Linden, R. S. Sikkema, M.P.G. Koopmans, C.J.M. Koenraadt, Arbovirus persistence in North-Western Europe: are mosquitoes the only overwintering pathway? One Health. 16 (2023) https://doi.org/10.1016/j.onehlt.2022.100467.
- [37] A. Ciloglu, V.A. Ellis, R. Bernotienė, G. Valkiūnas, S. Bensch, A new one-step multiplex PCR assay for simultaneous detection and identification of avian haemosporidian parasites, Parasitol. Res. 118 (2019), https://doi.org/10.1007/ c0026-018-615-7.
- [38] J. Waldenström, S. Bensch, D. Hasselquist, Ö. Östman, A new nested polymerase chain reaction method very efficient in detecting plasmodium and Haemoproteus infections from avian blood, J. Parasitol. 90 (2004), https://doi.org/10.1645/GE-3221RN
- [39] G. Valkiunas, T.A. Iezhova, Keys to the avian malaria parasites, Malar. J. 17 (2018) 17–19, https://doi.org/10.1186/s12936-018-2359-5.
- [40] G. Valkiunas, T.A. Iezhova, Exo-erythrocytic development of avian malaria and related haemosporidian parasites, Malar. J. 16 (2017) 1–24, https://doi.org/ 10.1186/s12936-017-1746-7.
- [41] H. Hisaeda, K. Yasutomo, K. Himeno, Malaria: immune evasion by parasites, Int. J. Biochem. Cell Biol. 37 (2005), https://doi.org/10.1016/j.biocel.2004.10.009.
- [42] J. Delhaye, T. Jenkins, O. Glaizot, P. Christe, Avian malaria and bird humoral immune response, Malar. J. 17 (2018), https://doi.org/10.1186/s12936-018-2219-3.
- [43] N. Dinhopl, N. Nedorost, M.M. Mostegl, C. Weissenbacher-Lang, H. Weissenböck, In situ hybridization and sequence analysis reveal an association of Plasmodium spp. with mortalities in wild passerine birds in Austria, Parasitol. Res. 114 (2015), https://doi.org/10.1007/s00436-015-4328-z.
- [44] D. Dadam, R.A. Robinson, A. Clements, W.J. Peach, M. Bennett, J.M. Rowcliffe, A. A. Cunningham, Avian malaria-mediated population decline of a widespread iconic bird species, R. Soc. Open Sci. 6 (2019), https://doi.org/10.1098/rsos.182197.
- [45] C.T. Atkinson, M.D. Samuel, Avian malaria plasmodium relictum in native Hawaiian forest birds: epizootiology and demographic impacts on àapapane Himatione sanguinea, J. Avian Biol. 41 (2010), https://doi.org/10.1111/j.1600-048X.2009.04915.x.
- [46] M. Ilgunas, D. Bukauskaite, V. Palinauskas, T.A. Iezhova, N. Dinhopl, N. Nedorost, C. Weissenbacher-Lang, H. Weissenböck, G. Valkiunas, Mortality and pathology in birds due to plasmodium (Giovannolaia) homocircumflexum infection, with emphasis on the exoerythrocytic development of avian malaria parasites, Malar. J. 15 (2016), https://doi.org/10.1186/s12936-016-1310-x.
- [47] R.E.T. Vanstreels, C.K.M. Kolesnikovas, S. Sandri, P. Silveira, N.O. Belo, F.C. F. Junior, S. Epiphanio, M. Steindel, É.M. Braga, J.L. Catão-Dias, Outbreak of avian malaria associated to multiple species of plasmodium in magellanic penguins undergoing rehabilitation in southern Brazil, PLoS One 9 (2014), https://doi.org/10.1371/journal.pone.0094994.
- [48] M. Ferraguti, H. Heesterbeek, J. Martínez-de la Puente, M.Á. Jiménez-Clavero, A. Vázquez, S. Ruiz, F. Llorente, D. Roiz, H. Vernooij, R. Soriguer, J. Figuerola, The role of different Culex mosquito species in the transmission of West Nile virus and avian malaria parasites in Mediterranean areas, Transbound. Emerg. Dis. 68 (2021). https://doi.org/10.1111/tbed.13760.
- [49] U. Höfle, T. Cardona Cabrera, A. Sánchez-Cano, I.G. de Fernández de Mera, M. A. Risalde, A. Moraga-Fernández, J.A. Ortiz, Bagaza virus and *Plasmodium* spp. coinfection in red-legged partridges (*Alectoris rufa*), in Southern Spain 2019, Transbound. Emerg. Dis. (2022), https://doi.org/10.1111/tbed.14658.
- [50] O. Glaizot, L. Fumagalli, K. Iritano, F. Lalubin, J. van Rooyen, P. Christe, High prevalence and lineage diversity of avian malaria in wild populations of great tits (parus major) and mosquitoes (culex pipiens), PLoS One 7 (2012), https://doi.org/ 10.1371/journal.pone.0034964.
- [51] S. Bentz, T. Rigaud, M. Barroca, F. Martin-Laurent, D. Bru, J. Moreau, B. Faivre, Sensitive measure of prevalence and parasitaemia of haemosporidia from European blackbird (Turdus merula) populations: value of PCR-RFLP and quantitative PCR, Parasitology. 133 (2006), https://doi.org/10.1017/S0031182006001090.
- [52] L. Nourani, S. Zakeri, N., Dinparast Djadid, Dynamics of prevalence and distribution pattern of avian plasmodium species and its vectors in diverse zoogeographical areas - a review, Infect. Genet. Evol. 81 (2020), https://doi.org/ 10.1016/j.meegid.2020.104244.
- [53] M.A. González, S.W. Prosser, L.M. Hernández-Triana, P.M. Alarcón-Elbal, F. Goiri, S. López, I. Ruiz-Arrondo, P.D.N. Hebert, A.L. García-Pérez, Avian feeding preferences of Culex pipiens and Culiseta spp. Along an Urban-to-Wild Gradient in Northern Spain, Front. Ecol. Evol. 8 (2020), https://doi.org/10.3389/ fevo.2020.568835.
- [54] G.V. Tiron, I.G. Stancu, S. DInu, F.L. Prioteasa, E. Falcuta, C.S. Ceianu, A.I. Cotar, Characterization and Host-Feeding Patterns of *Culex pipiens* s.l. Taxa in a West Nile Virus-Endemic Area in Southeastern Romania, Vector-Borne Zoonot. Diseas. 21 (2021), https://doi.org/10.1089/vbz.2020.2739.
- [55] F. Lalubin, A. Delédevant, O. Glaizot, P. Christe, Temporal changes in mosquito abundance (Culex pipiens), avian malaria prevalence and lineage composition, Parasit. Vectors 6 (2013), https://doi.org/10.1186/1756-3305-6-307.