

BMJ Open Ophthalmology

Multimorbidity due to novel pathogenic variants in the WFS1/RP1/NOD2 genes: autosomal dominant congenital lamellar cataract, retinitis pigmentosa and Crohn's disease in a British family

Vanita Berry (1), 1,2 Alexander Ionides, 2 Michalis Georgiou (1), 1,2 Rov A Quinlan . Michel Michaelides . Rov A Quinlan

To cite: Berry V, Ionides A, Georgiou M. et al. Multimorbidity due to novel pathogenic variants in the WFS1/RP1/NOD2 genes: autosomal dominant congenital lamellar cataract retinitis pigmentosa and Crohn's disease in a British family. BMJ Open Ophthalmology 2023;8:e001252. doi:10.1136/ bmjophth-2023-001252

Received 24 January 2023 Accepted 8 June 2023



@ Author(s) (or their employer(s)) 2023. Re-use permitted under CC BY. Published by BMJ.

¹Genetics, UCL Institute of Ophthalmology, University College London, 11-43 Bath Street, London, EC1V 9EL, UK, London, UK ²Moorfields Eye Hospital NHS Foundation Trust, London, EC1V 2PD, UK, London, UK ³Department of Biosciences, University of Durham, Upper Mountiov Science Site. Durham

Correspondence to

Dr Vanita Berry; v.berry@ucl.

DH1 3LE, UK, Durham, UK

Professor Michel Michaelides; michel.michaelides@ucl.ac. uk and

Professor Roy A Quinlan; r.a. quinlan@durham.ac.uk

ABSTRACT

Background A five generation family has been analysed by whole exome sequencing (WES) for genetic associations with the multimorbidities of congenital cataract (CC), retinitis pigmentosa (RP) and Crohn's disease (CD). Methods WES was performed for unaffected and affected individuals within the family pedigree followed by bioinformatic analyses of these data to identify diseasecausing variants with damaging pathogenicity scores. **Results** A novel pathogenic missense variant in WFS1: c.1897G>C; p.V633L, a novel pathogenic nonsense variant in RP1: c.6344T>G; p.L2115* and a predicted pathogenic missense variant in NOD2: c.2104C>T; p.R702W are reported. The three variants cosegregated with the phenotypic combinations of autosomal dominant CC, RP and CD within individual family members.

Conclusions Here, we report multimorbidity in a family pedigree listed on a CC register, which broadens the spectrum of potential cataract associated genes to include both RP1 and NOD2.

INTRODUCTION

Next generation sequencing (NGS) has allowed the identification of digenic or trigenic inheritance. We have encountered a rare instance of coexistent autosomal dominant congenital cataract (CC), retinitis pigmentosa (RP) and Crohn's disease (CD) in affected members of a pedigree that was initially investigated for CC that presented in a 4 year old. Whole exome sequencing (WES) identified a WFS1 variant causing CC in all the affected individuals, a RP1 variant causing RP in all but one affected family member and a NOD2 variant found in five affected family members with CD, thus far confirmed clinically in one member of the pedigree (figure 1). CC was the first autosomal disease to be genetically mapped in humans and it is detected either at birth or during the first

WHAT IS ALREADY KNOWN ON THIS TOPIC

⇒ Cataract is a clinically and genetically heterogeneous disease, displaying a broad range of clinical phenotypes, but thus far characterisation of any genetic association between cataract and other multimorbidities has not been reported.

WHAT THIS STUDY ADDS

 \Rightarrow There is a genetic basis to the multimorbidities of retinitis pigmentosa (RP) and Crohn's disease that accompany congenital cataract in the fivegeneration family under investigation. WFS1, NOD2 and RP1 variants combine to associate appropriately with the three observed multimorbidities within the family.

HOW THIS STUDY MIGHT AFFECT RESEARCH. **PRACTICE OR POLICY**

 \Rightarrow The discovery of the genetic basis for the three observed multimorbidities by variants of the three different genes suggests detailed biochemical and cell biological studies are required to determine the nature of the mechanistic link(s) between WFS1, NOD2 and RP1. Calcium homeostasis and the stress response are potential targets for such initial studies.

decade of life. 1 2 CCs are mostly inherited as autosomal dominant, but recessive and X-linked inheritance also occur. Nearly 50 cataract-causing genes have been identified (https://cat-map.wustl.edu/). ^{1 2} Cataract is, therefore, a clinically and genetically heterogeneous disease, displaying a range of phenotypes. 1 2 It can be both isolated and associated with other ocular defects such as anterior segment mesenchymal dysgenesis, glaucoma, microcornea and aniridia, or with syndromic conditions such as congenital adrenal hyperplasia³ and Wolfram syndrome (WS), as well as a consequence of metabolic disease such as diabetes.2 Thus far the reported genetic



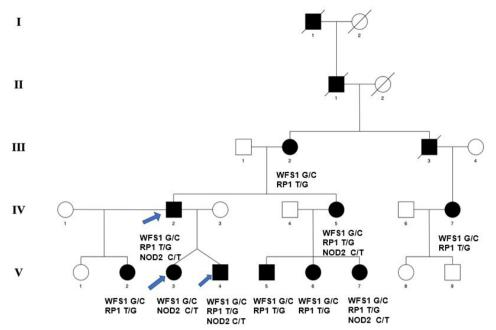

Figure 1 Abridged pedigree presenting with lamellar CC, RP and CD. Squares and circles symbolise male and female family members, respectively. Open and filled symbols indicate unaffected and affected individuals. All affected individuals had cataract; individuals III-2, IV-2, IV-5, IV-7, V-2, V-4, V-5, V-6 and V-7 had RP and individuals IV-2, IV-5, V-3, V-4 and V-7 had *NOD2* variant for CD. Arrows indicate those family members who participated in the WES analysis. CC, congenital cataract; CD, Crohn's disease; NOD, nucleotide oligomerization domain; RP, retinitis pigmentosa; WES, whole exome sequencing.

association with CC has involved single genes, but NGS allows more complex inheritance patterns to be identified.

Here, we report the multigenic inheritance of three heterozygous variants WFS1 p.V633L, RP1 p.L2115* and NOD2 p.R702W in a British pedigree with lamellar CC, RP and CD. All three genes play crucial roles in ocular tissues. For instance, pathogenic variants in WFS1 cause WS, isolated CC and optic atrophy. RP1 variants cause RP, also a clinically and genetically heterogeneous group of progressive inherited retinal dystrophies in which cataract is also mentioned as a clinical phenotype. Finally, NOD2, a member of a large family of nucleotide oligomerization domain (NOD) like receptors (NLRs) that are multidomain cytosolic receptors that form signalling complexes to mediate major cellular pathways such as autophagy, inflammation and the innate immune response to cellular injury and stress.⁵ NOD2 is expressed in the eye⁶ and heterozygous variants can cause cataract. The NLR family of receptors are expressed in eye tissues during pathological conditions suggesting a role in dry eye, ocular infection, retinal ischaemia, cataract, glaucoma, age-related macular degeneration, diabetic macular oedema and diabetic retinopathy. Moreover, variants in NOD2 result in a defective response to microbiota in the intestinal tract, which have been proposed to lead to CD, an inflammatory bowel disease⁸ linking NOD2 mutations to a diverse set of pathologies involving both the colon and the eye. Our data provide genetic evidence for potential overlap in the consequences of mutations in WFS1, RP1 and NOD2 to account for the observed

multimorbidities of CC, RP and CD within the family pedigree.

MATERIALS AND METHODS Phenotyping

Patients in this pedigree were identified via the proband attending the Genetic Service at Moorfields Eye Hospital, London, UK. All the family members participating in this study underwent a full ophthalmic examination and affected individuals were diagnosed as having isolated bilateral CC with lamellar phenotype (figure 1). CC was first diagnosed (IV-7) at the age of 4 years old. This individual underwent their first treatment with needling at the age of 16 years to her right eye. At the age of 19 years, she had needling to her left eye. Detailed clinical information of the RP and CD phenotypes was sadly unavailable despite our best efforts. The family presented over 30 years ago with lamellar CC as the presenting clinical feature. Advanced phenotyping of family members in the context of this study was not performed because the members were unavailable for follow-up. Phenotyping was performed via a detailed family medical history taken from individual IV-5. Medical records were unavailable to verify the information relayed by this individual. The RP phenotype is late onset, becoming apparent in affected individuals in their 20s. CD was clinically diagnosed in one individual of the pedigree again in their 20s.

WES and bioinformatics analysis

Genomic DNA was extracted from EDTA-treated blood samples using the Nucleon II DNA Extraction Kit

(Scotlab Bioscience, Strathclyde, Scotland, UK). The DNA samples were sequenced at Macrogen Europe. Exon capture and target enrichment was performed using the SureSelectXT Human All Exon V6 post (Agilent, Santa Rosa, CA, USA). Paired-end sequencing was performed on an Illumina Hiseq 2500 high-throughput sequencer, generating mean exome coverage of 50×. Raw data in the 'fastq' format was aligned to the UCSC Genome Browser GRCh37/hg19 human reference sequence and analysed using the Phenopolis bioinformatics platform. We used a tiered approach to prioritise rare coding variants using Kaviar (http://db.systemsbiology.net/kaviar/) and Genome Aggregation Database (GnomAD http:// gnomad.broadinstitute.org/) or rare variants (GnomAD allele frequency<0.0001) in all the known cataract genes (https://cat-map.wustl.edu/). The variants were then filtered by Combined Annotation Dependent Depletion (CADD) score, with those CADD scores >15 then predicted to be moderately or highly damaging with the highest at the top for both known and unknown genes for cataracts. The Varsome platform was also used for bioinformatic analyses (https://varsome.com).

Sanger sequencing

6

Direct Sanger sequencing was performed to validate variants identified by WES for both affected and unaffected family members. Genomic DNA was amplified by PCR using GoTag 2X master mix (AB gene; Thermo Scientific, Epsom, UK) and WFS1 specific primers (forward primer: 5' CATCGGCTACTTCCTCTCC: reverse primer: 5' AGCAGCTTAAGGCGACAGAG, RP1: forward primer: 5' ttggggttagaggaagaagg; reverse primer: 5' cctgagtctgtaattgttggaaaa and NOD2: forward primer: 5' TCTTTGCCGCGTTCTACCT; reverse primer: GCCAATGTCACCCACAGAGT) were 5' designed (http://bioinfo.ut.ee/primer3-0.4.0/). Primer3 PCR conditions were as follows: 94°C for 5 min for the initial denaturation followed by 30 amplification cycles comprising 30s at 94°C (denaturing), 30s at 60°C (annealing) and finally 45s at 72°C (extending). After cleaning, the PCR products were reacted with BigDye Terminator v3.1, they were run on ABI 3730 Genetic Analyzer (both from Applied Biosystems, Foster City, CA, USA) and analysed using SeqMan Pro (V.8.0.2 from DNASTAR) sequence analysis. After validation, the segregation of each variant was performed for all available affected and unaffected family members.

RESULTS

A five-generation English pedigree with 10 affected, 3 unaffected and 6 spouses presented with bilateral lamellar CC (figure 1, figure 2A-F, table 1 and table 2). This family was first examined clinically nearly 30 years

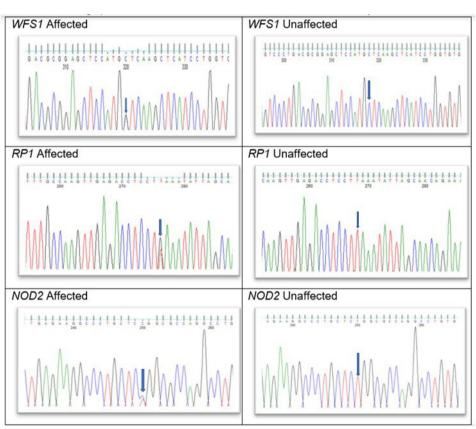

Figure 2 Variant identification by sequence analysis: (a) WFS1-missense variant c.1897G>C in affected member, (b) WFS1 wild type in unaffected members; (c) RP1-nonsense variant at c.6344T>G in affected members; (d) wild type RP1 in unaffected members; (e) NOD2-missense variant c. 2104C>T in affected member and (f) NOD2 wild type in unaffected members. NOD, nucleotide oligomerization domain; RP, retinitis pigmentosa.

Table 1 Pathogenicity scores of variants in WFS1, RP1 and NOD2 genes								
Genes	Genomic pos./exon	HGVSp	MutationTaster/verdict	REVEL	GERP	CADD	SIFT	DANN
WFS1	Chr4p16.1/ Ex-8/8	p.V633L	Disease-causing/0.81-likely pathogenic	Pathogenic/0.90	5.4	26.3	Damaging	0.997
RP1	Chr8q12.1/Ex-4/4	p.L2115*	Disease-causing/0.81- pathogenic	Pathogenic/0.96	4.73	35.1	Damaging	0.984
NOD2	Chr16q12.1 Ex-4/12	p.R702W	VUS-likely pathogenic	Likely pathogenic/-	-	24.4	Damaging	-

CADD, Combined Annotation Dependent Depletion; DANN, Deep learning approach for Annotation Neural Network; GERP, Genomic Evolutionary Rate Profiling; HGVSp, Human Genome Variation Society (protein); NOD, nucleotide binding oligomerization domain; REVEL, Rare Exome Variant Ensemble Learner; RP, retinitis pigmentosa; SIFT, Sorts Intolerant From Tolerant: VUS. Variant of Uncertain Significance.

ago and was found then to present with isolated lamellar CC in all the affected individuals. At that time, it was not possible to map by linkage studies, but now three DNA samples (IV-2, V-3 and V-4) became available for WES. Using the Phenopolis genetic variant analysis pipeline, variants were then filtered by allele frequency. Fifty from a total of 3064 rare coding variants in individual IV-2, 79 rare variants out of 2831 in V-3, and 58 rare variants out of 2925 for individual V-4 remained.

The top scoring variant by CADD was a rare heterozygous variant NM_006269.2: c.6344T>G; L2115* in exon 4 of *RP1* with a score of 35.1 and NM 006005.3: c.1897G>C; p.V633L in exon 8 of WFS1 with a score of 26.3 (figure 2, table 1). Individual (IV-2) harboured WFS1, RP1 and NOD2 gene variants, his son (V-4) also inherited all three variants (figure 2, table 1). His daughter (V-3) inherited the WFS1 and NOD2 variants. Direct Sanger sequencing confirmed both variants (figure 2) and they cosegregated in other affected family members. Subsequently, we found out that many of the affected members of the family had RP (figure 1, table 2). We reviewed our WES data for the genes associated with CD and found a likely pathogenic missense variant NM_022162.3: c.2104C>T; p.R702W with a CADD score of 24.1 in exon 4 of the NOD2 gene in individuals IV-2, IV-5, V-3, V-4 and V-7. Individual V-7 developed very severe CD symptoms in her early 20s (figure 2, table 1,table 2). This variant is highly frequent in the Western population and can be associated with CD, although there might also be population-dependent component, for example, Zaahl *et al.*⁹ None of the variants in *WFS1*, *RP1* or *NOD2* were found in unaffected family members.

Rare Exome Variant Ensemble Learner tool was used to predict the pathogenicity of missense variants based on a combination of scores from 13 individual tools; Genomic Evolutionary Rate Profiling Neutral Rate corresponds to the neutral rate conservation score of the site and CADD is a score for the deleteriousness of a variant. A CADD score of >15 is considered damaging; Sorts Intolerant Frome Tolerant score (0.0–0.05) to check the deleteriousness of the amino acid substitution on the protein function; * indicates protein truncation as a result of the sequence change.

DISCUSSION

Here, we report heterozygous variants in *WFS1*, *RP1* and *NOD2* associated with the multimorbidities of CC, RP and CD. These multimorbidities presented in a five-generation family pedigree that was initially identified some 30 years ago with autosomal dominant CC.

In WS, compound heterozygosity is often observed particularly within the C-terminal tail domain. ¹⁰ There are three other *WFS1* variants Q667X, Q668X and Y669C adjacent to the V633L variant we report here. ¹¹ Likewise for RP, the majority of pathogenic variants occur in exon 4¹² causing both dominant and recessive disease

Affected family members	Genotype: WFS1/RP1/NOD2	Phenotype: CC/RP/CD	Predicted phenotype	
III-2	WFS1/RP1	CC/RP	CC/RP	
IV-2	WFS1/RP1/NOD2	CC/RP/-	CC/RP/CD	
IV-5	WFS1/RP1/NOD2	CC/RP/-	CC/RP/CD	
IV-7	WFS1/RP1	CC/RP	CC/RP	
V-2	WFS1/RP1	CC/RP	CC/RP	
V-3	WFS1/NOD2	CC/-	CC/CD	
V-4	WFS1/RP1/NOD2	CC/RP	CC/RP/CD	
V-5	WFS1/RP1	CC/RP	CC/RP	
V-6	WFS1/RP1	CC/RP	CC/RP	
V-7	WFS1/RP1/NOD2	CC/RP/CD	CC/RP/CD	

as well as other complex genetic inheritance patterns involving other genes. 13 The RP1 variant reported here truncates the protein by just 41 residues and therefore as a result it is only a portion of the very C-terminal disordered domain of the protein that is lost (https://www. uniprot.org/uniprotkb/P56715/entry). How such a small truncation might affect RP1 function remains to be determined. The R702W variant in NOD2 has been variably associated with CD^{9 10} and in some studies it has been identified as benign (http://mgdd.pasteur.ma/search. php?info=GeneInfo&disease type=Multifactorial&id gene=221). Here we hypothesise that these three variants in WSF1, RP1 and NOD2 lead to the current diagnosis of all three diseases (CC, RP and CD, respectively) in a single member of the pedigree, V-7. Four other family members (IV-2, IV-5, V-3 and V-4) have been identified who harbour the same three sequence variants. All have CC and RP, but we are unaware of their full pathogenic spectrum at this point in time (table 2). It may be that CD has yet to develop or perhaps our single contact who provided the family history for the pedigree presented here is uninformed of their CD diagnosis. It is, however, most likely that CD is a multifactorial disease with a greater weight of environmental exposure required for phenotype development in a polygenetic 'at risk' individual within the pedigree.

WS was first described by Wolfram and Wagener. 14 It is a severe neurodegenerative disease mainly characterised by juvenile-onset diabetes mellitus and optic atrophy along with several other disorders. Wolframin is integral membrane protein within the endoplasmic reticulum (ER), 15 suggesting a physiological role in membrane trafficking, secretion, processing and/or regulation of ER calcium homeostasis. WFS1 comprises 8 exons encoding an 890-residue protein called Wolframin. It is a hydrophobic protein with nine transmembrane segments and large hydrophilic regions at both the N-terminal and C-terminal. It can form a tetramer, is glycosylated and locates to the ER. 16 Disease-causing variants in WFS1 are known to cause autosomal-recessive WS. Its variable expression in tissues results in a range of clinical complications such as depression, diabetes, hearing and vision loss, bilateral cataract in conjunction with other systemic disorders as well as isolated, dominant bilateral

CCs. Wolframin variants are reported to result in ER stress and loss of ER function, disrupting the export of vesicle cargo proteins such as insulin. ¹⁷ To date four autosomal dominant families (including one in this study) and three sporadic cases have been documented with variants in WFS1 causing isolated cataracts or other WS pathologies^{18–21} (table 3). The majority of recessive WFS1 inactivating variants cause typical WS, whereas dominant non-inactivating variants are associated with less severe, but more varied, phenotypes. Here, we report a novel missense variant (c.1897G>C; p.V633L) in WFS1 associated with lamellar CC. V633 is highly conserved in WFS1 across species, including human, mouse, monkey, rat and chicken (https://www.ncbi.nlm.nih.gov/nuccore/? term=WFS1). Recently, La Morgia and coauthors suggested that WFS1 variants can affect mitochondrial function and that in turn will affect calcium regulation, ²² a known cataract risk factor.²³

Furthermore, in the above pedigree, the RP1 variant p.L2115* was found in exon 4, along with the WFS1 and NOD2 variants, causing late onset RP in all family members who harboured this variant. RP1 comprises four exons and encodes a 2156-residue protein. RP is a clinically and genetically heterogeneous group of progressive inherited retinal disorders causing retinal degeneration and affecting 1 in 3000 people.²⁴ The clinical variation reflects differences in the age of onset, progression, retinal appearance and visual outcome. 12 Pathogenic variants in RP1 often lead to a truncated protein, but a splice site variant in a long non-coding RNA was linked to Volkmann cataract, where opacities are formed around the lens sutures.²⁵ This indicates the potential importance of RP1 to the lens as well as the retina. Indeed, RP1 is expressed in the postnatal mouse lens epithelium (https://research.bioinformatics.udel.edu/iSyTE/ppi/) and should be considered as a CC causing gene.

Through correspondence with a single family member, we became aware that one individual (V-7) had presented with severe CD in their early 20s. Later, we found four other family members carrying the NOD2 pathogenic variant, but we are currently unaware of any clinical diagnosis of CD as mentioned earlier. CD is a chronic inflammatory disease of the gastrointestinal tract affecting 26-200 per 100 000 in European populations. The exact

WFS1 variants associated with CC to date

No.	Exon	HGVSc	HGVSp	Inheritance	Origin	Phenotype	Other defects	Reference
1.	Ex4	c.449C>T	p.A150V	AD	China	-	Wolfram-like Syndrome	e Fan <i>et al</i> ¹⁸
2.	Ex6	c.1163T>G	p.L388R	Sporadic	Switzerland	Total	_	Rechsteiner et al ¹⁹
3.	Ex8	c.1385A>G	p.E462G	AD	Ireland	Nuclear	None	Berry et al ⁴
4.	Ex8	c.1514G>C	p.C505S	AD	China	'Cauliflower'	Iris coloboma	Li et al ²⁰
5.	Ex8	c.2603G>A	p.R868H	Sporadic	China	Subcapsular	Wolfram-like Syndrome	e Fan et al ¹⁸
6.	Ex8	c.2722G>A	p.E908K	Sporadic		_	Wolfram-like Syndrome	e Prochazkova et al ²¹
7.	Ex8	c.1897G>C	p.V633L	AD	UK	Lamellar	_	Present study

Bold values indicate the study in question.

AD, Autosomal Dominant; CC, congenital cataract; HGVSc, Human Genome Variation Society (codon); HGVSp, Human Genome Variation Society (protein).

cause of CD is unknown, though it is likely to involve a disrupted immunological response to gut microbiota in genetically susceptible individuals. Genetic studies have begun to shed light on CD. Many of the major genes related to CD, including *NOD2*, *ATG16L1*, *IL23R* and *IRGM*, are involved in immune system function are induced by the presence of bacteria in the lining of the digestive tract. Recently, it has also been shown that store-operated calcium entry regulates immune cell function in inflammatory bowel disease. This is a potential link to CD contributing to exacerbation of the symptoms/time of onset as seen in the case of the affected individual (V-7; Figure 1).

With the emergence of NGS technology, multiple disease genes are being found in the same family. Digenic inheritance was first reported in 1994 for human RP³⁰ followed by Bardet-Biedl syndrome.³¹ Recently, digenic inheritance of disease-causing variants in *EPHA2* and *SLC26A4* have also been reported in Pendred syndrome.³² Recently, Kinoshita and coauthors³³ described trigenic *ADH5/ALDH2/ADGRV1* mutations in myelodysplasia with Ushers syndrome.

In summary, herein we report the putative trigenic inheritance of WFS1, RP1 and NOD2 variants causing lamellar CC, autosomal dominant RP and CD as multimorbidity phenotypes in a single British pedigree. No one in the pedigree with CC, who was available for genotyping, presented only with the WSF1 variant. All with CC and the WSF1 variant presented with either RP1 (III-2, IV-7, V-2, V-5 and V-6) or NOD2 (V-3 or both (IV-2, IV-, V-4; V-7) accompanying WSF1 (figure 1). We speculate that there might be a link to CD as a result of disrupted calcium regulation. The literature suggests that ocular phenotypes accompany CD³⁴ identifying multimorbidities as increasingly important for the development of personalised medicines and treatment strategies. However, we cannot at this point in time provide functional studies to support the genetic associations reported in this study.

Acknowledgements We thank the family members for their cooperation in this study. For this work, VB and MM were supported by grants from National Institute for Health Research Biomedical Research Centre at Moorfields Eye Hospital NHS Foundation Trust and UCL Institute of Ophthalmology (BRC-D-CON 546795), and Moorfields Eye Hospital Special Trustees.

Contributors VB conceived, analysed the data, wrote, and provided critical revision of the manuscript, thus is guarantor. Al and MG provided clinical information, RAQ and MM provided critical revision of the manuscript. No potential conflict of interest was reported by the author(s).

Funding This research was funded by grants from National Institute for Health Research Biomedical Research Centre at Moorfields Eye Hospital NHS Foundation Trust and UCL Institute of Ophthalmology (BRC-D-CON 546795), Moorfields Eye Charity.

Competing interests None declared.

Patient and public involvement Patients and/or the public were involved in the design, or conduct, or reporting, or dissemination plans of this research. Refer to the Methods section for further details.

Patient consent for publication Consent obtained directly from patient(s)

Ethics approval This study involves human participants. This study was approved by the UCL research ethics committee, (project ID: 4817/002). The study protocol

adhered to the Tenets of the Declaration of Helsinki. Participants gave informed consent to participate in the study before taking part.

Provenance and peer review Not commissioned; externally peer reviewed.

Data availability statement Data are available upon reasonable request.

Open access This is an open access article distributed in accordance with the Creative Commons Attribution 4.0 Unported (CC BY 4.0) license, which permits others to copy, redistribute, remix, transform and build upon this work for any purpose, provided the original work is properly cited, a link to the licence is given, and indication of whether changes were made. See: https://creativecommons.org/licenses/by/4.0/.

ORCID iDs

Vanita Berry http://orcid.org/0000-0001-6008-8970
Michalis Georgiou http://orcid.org/0000-0001-6397-8071
Roy A Quinlan http://orcid.org/0000-0003-0644-4123
Michel Michaelides http://orcid.org/0000-0002-1552-7046

REFERENCES

- 1 Shiels A, Bennett TM, Hejtmancik JF. Cat-map: putting cataract on the map. *Mol Vis* 2010;16:2007–15.
- 2 Berry V, Georgiou M, Fujinami K, et al. Inherited cataracts: molecular Genetics, clinical features, disease mechanisms and novel therapeutic approaches. Br J Ophthalmol 2020;104:1331–7.
- 3 Berry V, Pontikos N, Ionides A, et al. Pathogenic variants in the Cyp21A2 gene cause isolated Autosomal dominant congenital posterior polar cataracts. Ophthalmic Genet 2022;43:218–23.
- 4 Berry V, Gregory-Evans C, Emmett W, et al. Wolfram gene (Wfs1) Mutation causes Autosomal dominant congenital nuclear cataract in humans. Eur J Hum Genet 2013:21:1356–60.
- 5 Benko S, Tozser J, Miklossy G, et al. Constitutive and UV-B modulated transcription of nod-like receptors and their functional partners in human corneal epithelial cells. Mol Vis 2008;14:1575–83.
- 6 Lim RR, Wieser ME, Ganga RR, et al. NOD-like receptors in the eye: Uncovering its role in diabetic retinopathy. Int J Mol Sci 2020;21:899.
- 7 Iwanaga Y, Davey MP, Martin TM, et al. Cloning, sequencing and expression analysis of the Mouse Nod2/Card15 gene. Inflamm Res 2003;52:272–6.
- 8 Ogura Y, Bonen DK, Inohara N, et al. A Frameshift Mutation in Nod2 associated with susceptibility to Crohn's disease. *Nature* 2001;411:603–6.
- 9 Zaahl MG, Winter T, Warnich L, et al. Analysis of the three common mutations in the Card15 gene (R702W, G908R and 1007Fs) in South African colored patients with inflammatory bowel disease. Mol Cell Probes 2005;19:278–81.
- 10 Hu K, Zatyka M, Astuti D, et al. Wfs1 protein expression correlates with clinical progression of optic atrophy in patients with Wolfram syndrome. J Med Genet 2022;59:65–74.
- 11 Khanim F, Kirk J, Latif F, et al. Wfs1/Wolframin mutations, Wolfram syndrome, and associated diseases. Hum Mutat 2001;17:357–67.
- 12 El Shamieh S, Boulanger-Scemama E, Lancelot M-E, et al. Targeted next generation sequencing identifies novel mutations Inrp1As a relatively common cause of Autosomal Recessive rod-cone dystrophy. Biomed Res Int 2015;2015:485624.
- 13 Jones KD, Wheaton DK, Bowne SJ, et al. Next-generation sequencing to solve complex inherited retinal dystrophy: A case series of multiple genes contributing to disease in extended families. Mol Vis 2017;23:470–81.
- 14 Wolfram DJ, Wagener HP. Diabetes mellitus and simple optic atrophy among siblings:report of four cases. Mayo Clin Proc 1938;13:715–8.
- 15 Takeda K, Inoue H, Tanizawa Y, et al. Wfs1 (Wolfram syndrome 1) gene product: predominant subcellular localization to Endoplasmic Reticulum in cultured cells and neuronal expression in rat brain. Hum Mol Genet 2001;10:477–84.
- 16 Hofmann S, Philbrook C, Gerbitz K-D, et al. Wolfram syndrome: structural and functional analyses of mutant and wild-type Wolframin, the Wfs1 gene product. Hum Mol Genet 2003;12:2003–12.
- 17 Wang L, Liu H, Zhang X, et al. Wfs1 functions in ER export of vesicular cargo proteins in Pancreatic B-cells. Nat Commun 2021;12:6996.
- 18 Fan F, Luo Y, Wu J, et al. The Mutation spectrum in familial versus sporadic congenital cataract based on next-generation sequencing. BMC Ophthalmol 2020;20.
- 19 Rechsteiner D, Issler L, Koller S, et al. Genetic analysis in a Swiss cohort of bilateral congenital cataract. JAMA Ophthalmol 2021;139:691–700.



- 20 Li B, Lu B, Guo X, et al. Two pathogenic gene mutations identified associating with congenital cataract and Iris Coloboma respectively in a Chinese family. J Ophthalmol 2020;2020:7054315.
- 21 Prochazkova D, Hruba Z, Konecna P, et al. A.P. (Glu809Lys) Mutation in the WFS1 Gene Associated with Wolfram-like Syndrome: A Case Report.. J Clin Res Pediatr Endocrinol 2016;8:482–3.
- 22 La Morgia C, Maresca A, Amore G, et al. Calcium mishandling in absence of primary mitochondrial dysfunction drives cellular pathology in Wolfram syndrome. Sci Rep 2020;10:10398:10398.:.
- 23 Rhodes JD, Sanderson J. The mechanisms of calcium homeostasis and signalling in the lens. Exp Eye Res 2009;88:226–34.
- 24 Hartong DT, Berson EL, Dryja TP. Retinitis Pigmentosa. Lancet 2006;368:1795–809.
- 25 Eiberg H, Mikkelsen AF, Bak M, et al. A splice-site variant in the IncRNA gene Rp1-140A9.1 Cosegregates in the large Volkmann cataract family. Mol Vis 2019;25:1–11.
- 26 Khor B, Gardet A, Xavier RJ. Genetics and pathogenesis of inflammatory bowel disease. *Nature* 2011;474:307–17.
- 27 Sazonovs A, Stevens CR, Venkataraman GR, et al. Large-scale sequencing identifies multiple genes and rare variants associated with Crohn's disease susceptibility. Nat Genet 2022;54:1275–83.

- 28 Brand S. Moving the Genetics of inflammatory bowel diseases from bench to bedside: first steps towards Personalised medicine. *Gut* 2013;62:1531–3.
- 29 Letizia M, Wang Y-H, Kaufmann U, et al. Store-operated calcium entry controls innate and adaptive immune cell function in inflammatory bowel disease. EMBO Mol Med 2022;14:e15687.
- 30 Kajiwara K, Berson EL, Dryja TP. Digenic Retinitis Pigmentosa due to mutations at the unlinked Peripherin/RDS and Rom1 Loci. Science 1994;264:1604–8.
- 31 Katsanis N, Ansley SJ, Badano JL, et al. Triallelic inheritance in Bardet-Biedl syndrome, a Mendelian Recessive disorder. Science 2001;293:2256–9.
- 32 Li M, Nishio S, Naruse C, et al. Digenic inheritance of mutations in Epha2 and Slc26A4 in Pendred syndrome. Nat Commun 2020;11.
- 33 Kinoshita S, Ando M, Ando J, et al. Trigenic Adh5/Aldh2/Adgrv1 mutations in myelodysplasia with Usher syndrome. Heliyon 2021;7:e07804.
- 34 Ottaviano G, Salvatore S, Salvatoni A, et al. Ocular manifestations of Paediatric inflammatory bowel disease: A systematic review and meta-analysis. J Crohns Colitis 2018;12:870–9.