## Accidental occupational fireworks tattoo

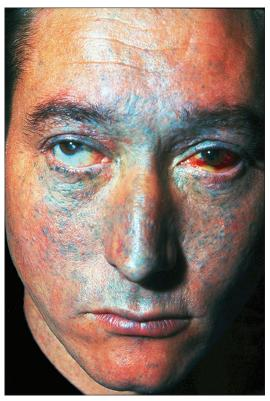

Figure 1: Accidental occupational fireworks tattoo

A 47-year-old man employed in the fireworks industry presented with skin lesions since 3 months, following an explosion in his factory. Cutaneous examination revealed a tattoo made up of countless tiny, deeply embedded blue particles affecting most of the face as well as the lips and the conjunctivae. He also had a subconjunctival hemorrhage in the left eye [Figure 1].

The blue color could be secondary to the dermal localization of gunpowder fragments (Tyndall effect) as well as to the specific color of copper compounds used to obtain the blue tone in "stars" fireworks. The differential diagnosis includes accidental tattoos from other causes such as asphalt, graphite and carbon. Treatment options include microsurgical excision, dermabrasion, cryo- and electro-surgery, phenol acid, and Q-switched lasers but our patient was satisfied with camouflage.

## Domenico Bonamonte, Michelangelo Vestita, Gianni Angelini

Department of Biomedical Science and Human Oncology, Section of Dermatology, University of Bari, Bari, Italy

Address for correspondence: Dr.Michelangelo Vestita, Section of Dermatology, Policlinico di Bari, Piazza Giulio Cesare, 11 – 70124 Bari, Italy. E-mail:michelangelovestita@gmail.com

Access this article online	
Quick Response Code:	Website: www.ijdvl.com
	DOI: 10.4103/0378-6323.155574

How to cite this article: Bonamonte D, Vestita M, Angelini G. Accidental occupational fireworks tattoo. Indian J Dermatol Venereol Leprol 2015;81:279.

Received: October, 2014. Accepted: December, 2014. Source of Support: Nil. Conflict of Interest: None declared.

Copyright of Indian Journal of Dermatology, Venereology & Leprology is the property of Medknow Publications & Media Pvt. Ltd. and its content may not be copied or emailed to multiple sites or posted to a listserv without the copyright holder's express written permission. However, users may print, download, or email articles for individual use.