

The Value of ^{18}F -FDG PET/CT in Diagnosis and During Follow-up in 273 Patients with Chronic Q Fever

Ilse J.E. Kouijzer¹⁻³, Linda M. Kampschreur⁴, Peter C. Wever⁵, Corneline Hoekstra⁶, Marjo E.E. van Kasteren⁷, Monique G.L. de Jager-Leclercq⁸, Marringje H. Nabuurs-Franssen⁹, Marjolijn C.A. Wegdam-Blans¹⁰, Heidi S.M. Ammerlaan¹¹, Jacqueline Buijs¹², Lioe-Fee de Geus-Oei^{3,13}, Wim J.G. Oyen¹⁴, and Chantal P. Bleeker-Rovers^{1,2}

¹Division of Infectious Diseases, Department of Internal Medicine, Radboud University Medical Center, Nijmegen, The Netherlands; ²Radboud Expert Centre for Q Fever, Radboud University Medical Center, Nijmegen, The Netherlands; ³MIRA Institute for Biomedical Technology and Technical Medicine, University of Twente, Enschede, The Netherlands; ⁴Department of Internal Medicine, University Medical Center Utrecht, Utrecht, The Netherlands; ⁵Department of Medical Microbiology and Infection Control, Jeroen Bosch Hospital, 's-Hertogenbosch, The Netherlands; ⁶Department of Nuclear Medicine, Jeroen Bosch Hospital, 's-Hertogenbosch, The Netherlands; ⁷Department of Internal Medicine, Elisabeth Tweesteden Hospital, Tilburg, The Netherlands; ⁸Department of Internal Medicine, Bernhoven Hospital, Uden, The Netherlands; ⁹Department of Medical Microbiology and Infectious Diseases, Canisius Wilhelmina Hospital, Nijmegen, The Netherlands; ¹⁰Department of Medical Microbiology, Laboratory for Pathology and Medical Microbiology (PAMM), Veldhoven, The Netherlands; ¹¹Department of Internal Medicine, Catharina Hospital, Eindhoven, The Netherlands; ¹²Department of Internal Medicine, Zuyderland Medical Center, Heerlen, The Netherlands; ¹³Department of Nuclear Medicine, Leiden University Medical Center, Leiden, The Netherlands; and ¹⁴Institute of Cancer Research/Royal Marsden Hospital, London, U.K., and Department of Nuclear Medicine, Radboud University Medical Center, Nijmegen, The Netherlands

Key Words: Q fever; ^{18}F -FDG PET/CT; vascular infection; endocarditis

J Nucl Med 2018; 59:127–133

DOI: 10.2967/jnumed.117.192492

In 1%–5% of all acute Q fever infections, chronic Q fever develops, mostly manifesting as endocarditis, infected aneurysms, or infected vascular prostheses. In this study, we investigated the diagnostic value of ^{18}F -FDG PET/CT in chronic Q fever at diagnosis and during follow-up. **Methods:** All adult Dutch patients suspected of chronic Q fever who were diagnosed since 2007 were retrospectively included until March 2015, when at least one ^{18}F -FDG PET/CT scan was obtained. Clinical data and results from ^{18}F -FDG PET/CT at diagnosis and during follow-up were collected. ^{18}F -FDG PET/CT scans were prospectively reevaluated by 3 nuclear medicine physicians using a structured scoring system. **Results:** In total, 273 patients with possible, probable, or proven chronic Q fever were included. Of all ^{18}F -FDG PET/CT scans performed at diagnosis, 13.5% led to a change in diagnosis. Q fever–related mortality rate in patients with and without vascular infection based on ^{18}F -FDG PET/CT was 23.8% and 2.1%, respectively ($P = 0.001$). When ^{18}F -FDG PET/CT was added as a major criterion to the modified Duke criteria, 17 patients (1.9-fold increase) had definite endocarditis. At diagnosis, 19.6% of ^{18}F -FDG PET/CT scans led to treatment modification. During follow-up, 57.3% of ^{18}F -FDG PET/CT scans resulted in treatment modification. **Conclusion:** ^{18}F -FDG PET/CT is a valuable technique in diagnosis of chronic Q fever and during follow-up, often leading to a change in diagnosis or treatment modification and providing important prognostic information on patient survival.

Q fever is a zoonosis with a worldwide distribution caused by the intracellular bacterium *Coxiella burnetii*. In The Netherlands, a large Q fever outbreak occurred between 2007 and 2010 with over 4,000 notified cases of acute Q fever and more than 40,000 infected patients (1). In 1%–5% of infections with *C. burnetii*, chronic Q fever infection develops (2,3). In most patients, manifestations of chronic Q fever are endocarditis, infected aneurysms, or infected vascular prostheses. Even if adequate treatment is started, chronic Q fever causes high morbidity and mortality. Many patients with chronic Q fever present when severe complications develop, such as a ruptured aneurysm, with an associated high mortality (4). Therefore, it is important to diagnose chronic Q fever early and start treatment as soon as possible. However, diagnosing chronic Q fever is often difficult.

^{18}F -FDG PET/CT is effective in localizing metastatic infection in cases of bacteremia (5,6). In endocarditis, the diagnosis is made using the modified Duke criteria, with evidence of endocardial involvement on echocardiography as one of the major criteria (7). The value of ^{18}F -FDG PET/CT for diagnosing native valve endocarditis has been investigated, but sensitivity is not optimal (8,9). For prosthetic valve endocarditis, ^{18}F -FDG PET/CT has shown promising results, and recently ^{18}F -FDG PET/CT was added to the European Society of Cardiology criteria as a major criterion for diagnosing prosthetic valve endocarditis (10). In diagnosing vascular infection, ^{18}F -FDG PET/CT has proven its effectiveness (11,12) also in chronic Q fever vascular infection (13,14).

Received Feb. 27, 2017; revision accepted May 22, 2017.

For correspondence or reprints contact: Ilse J.E. Kouijzer, Division of Infectious Diseases, Department of Internal Medicine, Radboud University Medical Center, P.O. Box 9101, 6500 HB, Nijmegen, The Netherlands.

E-mail: ilsekouijzer@gmail.com

Published online May 25, 2017.

COPYRIGHT © 2018 by the Society of Nuclear Medicine and Molecular Imaging.

TABLE 1
Dutch Consensus Guidelines on Chronic Q Fever Diagnosis (15)

Chronic Q fever	Characteristics
Proven	Positive <i>C. burnetii</i> PCR in blood or tissue OR IFA phase I IgG of $\geq 1,024$ for <i>C. burnetii</i> phase I IgG with either definite endocarditis according to modified Duke criteria or proven large-vessel or prosthetic infection by imaging techniques (^{18}F -FDG PET/CT, MRI, CT, ultrasound)
Probable	IFA phase I IgG of $\geq 1,024$ for <i>C. burnetii</i> phase I IgG AND valvulopathy not meeting modified Duke criteria OR known aneurysm or vascular or cardiac valve prosthesis without signs of infection by imaging techniques (TTE/TEE, ^{18}F -FDG PET/CT, MRI, CT, ultrasound) OR suspected osteomyelitis, hepatitis, or pericarditis as manifestation of chronic Q fever OR pregnancy OR symptoms and signs of chronic infection such as fever, weight loss, night sweats, hepatosplenomegaly, and persistent ESR or CRP OR granulomatous tissue inflammation as proven by histologic examination OR immunocompromised state
Possible	IFA phase I IgG of $\geq 1,024$ for <i>C. burnetii</i> phase I IgG without manifestations meeting criteria for proven or probable chronic Q fever

IFA = immunofluorescence assay; TTE = transthoracic echocardiography; TEE = transesophageal echocardiography; ESR = erythrocyte sedimentation rate; CRP = C-reactive protein.

In this study, we investigated the diagnostic value of ^{18}F -FDG PET/CT in patients with chronic Q fever at the time of diagnosis and during follow-up, as well as the effect on treatment modification. We also studied whether the addition of ^{18}F -FDG PET/CT to the modified Duke criteria can improve diagnosis of chronic Q fever endocarditis.

MATERIALS AND METHODS

Patients and Study Design

All Dutch patients who were at least 18 y old and had possible, probable, or proven chronic Q fever according to the Dutch consensus guidelines (Table 1) (15) were included when one or more ^{18}F -FDG PET/CT scans were obtained. All Dutch hospitals treating chronic Q

TABLE 2
Interpretation of ^{18}F -FDG PET/CT Combining Visual Grading Score and Uptake Pattern

Parameter	Details
Vascular infection	
Grade 1	^{18}F -FDG uptake similar to background
Grade 2*	Low ^{18}F -FDG uptake comparable to uptake by inactive muscles and fat, and above background uptake but below liver uptake
Grade 3*	Moderate ^{18}F -FDG uptake clearly visible and higher than uptake by inactive muscles and fat, and similar to liver uptake
Grade 4*	Strong ^{18}F -FDG uptake clearly above liver uptake
Interpretation	
No vascular infection	Grades 1 and 2
Inflammation	Grades 3 and 4 and homogeneous uptake pattern without perigraft soft-tissue involvement
Vascular infection	Grades 3 and 4 and inhomogeneous uptake pattern with or without perigraft soft-tissue involvement
Endocarditis	
Grade 1	No relevant ^{18}F -FDG uptake of heart
Grade 2 [†]	Diffuse ^{18}F -FDG uptake in heart (reflecting normal uptake in myocardium)
Grade 3	Focal ^{18}F -FDG uptake in heart with or without diffuse low-level uptake in myocardium
Interpretation	
No endocarditis	Grade 1
Evaluation not possible	Grade 2
Endocarditis	Grade 3

*Additional "a" for homogeneous ^{18}F -FDG uptake and "b" for inhomogeneous ^{18}F -FDG uptake was registered.

[†]Evaluation of heart valves for endocarditis was not possible because of diffuse myocardial ^{18}F -FDG uptake.

fever patients were actively approached to include all chronic Q fever patients who were detected since the start of the Dutch Q fever epidemic in 2007. Patients were included in this study until March 2015. Data on patient characteristics, signs and symptoms, microbiologic results, ^{18}F -FDG PET/CT results and their consequences, echocardiography, type and duration of antibiotic therapy, and outcome were collected from patient records. The institutional review board approved this retrospective study, and the requirement to obtain informed consent was waived.

Diagnostic Work-up

The patients included in this study underwent ^{18}F -FDG PET/CT in the hospital where they were evaluated or treated for their chronic Q fever. For this study, Siemens Biograph (16, 20, or mCT40) and Philips Gemini (GXL16, TF16, or TF64) PET/CT scanners were used. Before ^{18}F -FDG injection, all patients fasted and any glucose- or insulin-containing infusions were discontinued for at least 6 h. In 22.5% of patients, a low-carbohydrate fat-allowed diet was followed 24 h before ^{18}F -FDG PET/CT. One hour after injection of ^{18}F -FDG, a low-dose CT scan of the area between the proximal femora and skull base

was acquired for anatomic correlation and attenuation correction of the PET data. To avoid interpretation bias, the retrospectively acquired ^{18}F -FDG PET/CT images were prospectively reevaluated by 3 nuclear medicine physicians without knowledge of the prior clinical evaluation and masked to any clinical information or patient history. For evaluation, specific criteria for assessment of vascular infection and endocarditis were used (Table 2). ^{18}F -FDG PET/CT assessed by this structured scoring system was compared with the final clinical diagnoses, which were based on medical history, physical examination, laboratory and microbiologic results, and imaging. Microbiologic analysis for the diagnosis of chronic Q fever consisted of serology and polymerase chain reaction (PCR) for *C. burnetii* DNA on plasma, serum, and tissue. An indirect fluorescent-antibody assay (Focus Diagnostics, Inc.) was used for serologic analysis in all patients. The modified Duke criteria were used for diagnosing infective endocarditis (7). Whether the sensitivity of these criteria could be improved by adding the result of the ^{18}F -FDG PET/CT was studied in an attempt to improve the diagnostic criteria for chronic Q fever endocarditis. The impact of ^{18}F -FDG PET/CT on treatment modification was determined by 2 study coauthors for all cases based on all available clinical

TABLE 3
Risk Factors and Outcome of All Patients with Proven, Probable, and Possible Chronic Q Fever

Parameter	Proven	Probable	Possible
Number of patients	147	60	66
Diagnostics			
Positive PCR blood + tissue	25 (17.0)	0	0
Positive PCR blood only	58 (39.5)	0	0
Positive PCR tissue only	27 (18.4)	0	0
Antiphase I IgG at diagnosis	4,096 (256–131,071)	4,096 (512–65,536)	2,048 (1,024–32,768)
Vascular prosthesis			
Infected vascular prosthesis	63 (82.9)	0	0
Known aneurysm			
Infected aneurysm	34 (77.3)	0	0
Cardiac valve prosthesis			
Infected cardiac valve prosthesis	26 (17.7)	10 (16.7)	0
Modified Duke criteria			
Definite endocarditis	9 (6.1)	0	0
Possible endocarditis	37 (25.2)	19 (31.7)	3 (4.5)
Rejected endocarditis*	77 (52.4)	37 (61.7)	55 (83.3)
Other preexisting valvular disease	13 (8.9)	10 (16.7)	1 (1.5)
Pacemaker			
Infected pacemaker	5 (3.4)	1 (1.7)	0
Intracardiac defibrillator			
Infected intracardiac defibrillator	2 (1.4)	2 (3.3)	0
Other infection			
Other vascular infection	3 (2.0)	0	0
Other metastatic infection†	24 (16.3)	0	0
Mortality			
Q fever-related	18 (12.2)	1 (1.7)	0
Overall	33 (22.4)	8 (13.3)	8 (12.1)

*In 36 patients with chronic Q fever, no echocardiography was performed.

†Other metastatic foci were pulmonary foci ($n = 4$), cutaneous foci ($n = 2$), spinal infection ($n = 3$), psoas abscesses ($n = 11$), and both psoas abscess and spondylodiskitis ($n = 4$).

PTA = percutaneous transluminal angiography.

Qualitative data are expressed as numbers followed by percentages in parentheses; continuous data are expressed as mean followed by range in parentheses.

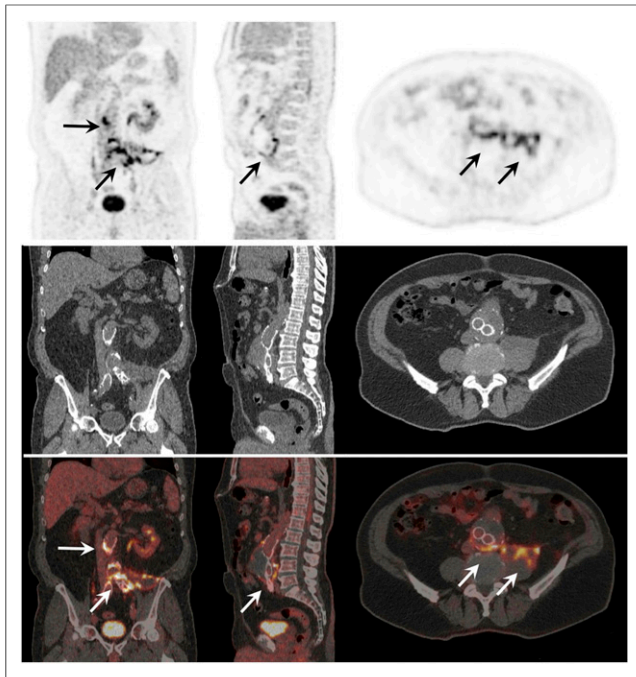

FIGURE 1. ^{18}F -FDG PET/CT scan of 72-y-old man with proven chronic Q fever, infected endovascular aortic graft, and psoas abscess (arrows). Patient had vascular surgery 6 mo after initiation of antibiotic therapy with doxycycline and hydroxychloroquine because of severity of infection. Four years later, patient was still on antibiotic treatment because of persisting chronic Q fever infection.

information as registered in the patient records and classified as follows: initiation of antibiotic treatment, discontinuation of antibiotic treatment, changing of the type of antibiotic treatment, continuation of antibiotic treatment, and surgical intervention. If the result of ^{18}F -FDG PET/CT did not result in any modification, this was also reported.

Statistical Methods

All data were analyzed using SPSS, version 20 (SPSS, Inc.). Two-tailed χ^2 tests or Wilcoxon tests were used to compare qualitative data. Mean values were analyzed by Student *t* tests.

RESULTS

In total, 379 patients had a diagnosis of proven, probable, or possible chronic Q fever according to the Dutch consensus guidelines (15). ^{18}F -FDG PET/CT was performed on 273 patients, and in 230 of these patients, ^{18}F -FDG PET/CT was performed at diagnosis of chronic Q fever. During follow-up, 218 ^{18}F -FDG PET/CT scans were obtained on 143 patients. The reasons for

follow-up ^{18}F -FDG PET/CT were suspected new complications (175, 80.3%) or end-of-treatment evaluation (43, 19.7%). New complications in chronic Q fever patients, such as new abscesses, new spondylodiskitis, or progression of the primary infection during treatment, were suspected in cases of new positive serum PCR, no change in antibody titer after 1 y of treatment, or increasing titers, as well as in cases of new or increasing complaints. In 43 patients, only follow-up ^{18}F -FDG PET/CT was performed, without baseline ^{18}F -FDG PET/CT at diagnosis. In these patients, diagnosis of chronic Q fever was based on a combination of serology, PCR, or CT imaging. Of all 273 patients (199 men [72.9%] and 74 women [27.1%]), 147 were eventually diagnosed with proven chronic Q fever, 60 with probable chronic Q fever, and 66 with possible chronic Q fever. The mean age of the patients at diagnosis was 65.0 y. A known history of acute Q fever was identified in 105 patients (38.5%). Risk factors and outcome for all patients are shown in Table 3. Overall, in 93 patients (63.3%) with proven chronic Q fever, infectious foci were seen on ^{18}F -FDG PET/CT. Of the 448 ^{18}F -FDG PET/CT scans obtained in this study, 438 scans could be reevaluated (10 scans were not available for reevaluation).

Vascular Infection

Of all 142 ^{18}F -FDG PET/CT scans obtained at diagnosis of chronic Q fever with grade 1 or grade 2 vascular patterns (Table 2), 3 (2.1%) were from patients with a clinical diagnosis of vascular infection. Reevaluation of follow-up ^{18}F -FDG PET/CT confirmed this diagnosis in 2 patients; in the third patient, follow-up ^{18}F -FDG PET/CT was missing but the diagnosis was confirmed by positive PCR on tissue of the aneurysm. The results of all reevaluated ^{18}F -FDG PET/CT scans obtained at diagnosis of chronic Q fever for vascular infection (Fig. 1) and Q fever-related mortality are shown in Table 4. Of 29 scans with a homogeneous ^{18}F -FDG uptake pattern, 16 (55.2%) were considered to show inflammation without infection and 13 (44.8%) to show vascular infection due to perigraft soft-tissue involvement, of which 9 cases had positive PCR on vascular tissue. Q fever-related mortality rates in patients with and without vascular infection based on this scoring system were 23.8% and 2.1%, respectively ($P = 0.001$).

Endocarditis

Of all chronic Q fever patients, 9 (3.3%) had definite endocarditis according to the modified Duke criteria and 59 (21.6%) had possible endocarditis. In 36 of all patients, no echocardiography was performed. On reevaluation of ^{18}F -FDG PET/CT scans, the heart showed diffuse ^{18}F -FDG uptake (grade 2) on 300 ^{18}F -FDG PET/CT scans in 193 patients, making a reliable assessment of the heart impossible. In 92.3% of these scans,

TABLE 4
Results of 221 Reevaluated ^{18}F -FDG PET/CT Scans at Diagnosis of Chronic Q Fever

Reevaluation		
Finding	<i>n</i>	Q fever-related mortality
No infection: grades 1 and 2	142	3 (2.1%)
Inflammation: grades 3a and 4a without perigraft soft-tissue involvement	16	0
Infection: grades 3b and 4b with or without perigraft soft-tissue involvement	63	15 (23.8%)

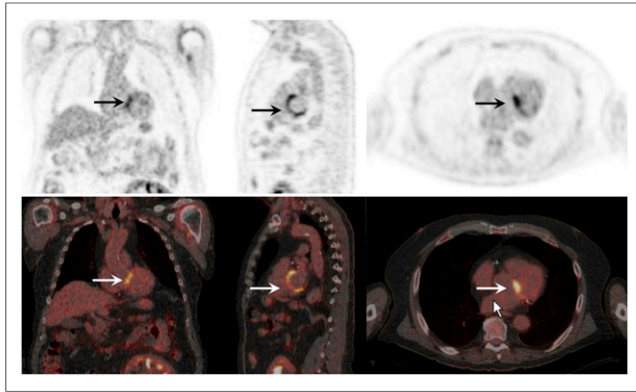

FIGURE 2. ^{18}F -FDG PET/CT scan of 67-y-old man with history of acute Q fever and analysis because of severe fatigue. Serology for *C. burnetii* showed increased antiphase 1 IgG; PCR on blood was negative for *C. burnetii*. Transesophageal echocardiography was negative for endocarditis, but ^{18}F -FDG PET/CT showed highly increased ^{18}F -FDG uptake of patient's native mitral valve (arrows). Patient was treated for almost 2 y with antibiotic therapy because of chronic Q fever endocarditis.

no prior low-carbohydrate fat-allowed diet had been followed. Of all 80 patients in whom ^{18}F -FDG PET/CT scans were assessable for the heart region, 10 ^{18}F -FDG PET/CT scans (12.5%) showed focal ^{18}F -FDG uptake indicating endocarditis (grade 3) (Fig. 2). Of these 10 patients, 2 (20.0%) had a diagnosis of definite endocarditis according to the modified Duke criteria. Of all 70 patients without relevant ^{18}F -FDG uptake by the heart valve (grade 1), 2 (2.9%) had definite endocarditis according to the modified Duke criteria. Of all 237 patients who underwent echocardiography, 9 had valve vegetations on echocardiography. Of these 9 patients, evaluation of ^{18}F -FDG PET/CT scans showed grade 1 ^{18}F -FDG uptake in 2 patients, grade 2 in 4 patients, and grade 3 in 3 patients.

When ^{18}F -FDG PET/CT was added as a major criterion to the Duke criteria, 17 patients (7.2%) had definite endocarditis. In Table 5, the modified Duke criteria were compared with the Duke criteria including ^{18}F -FDG PET/CT as a major criterion by a 2-tailed Wilcoxon test, which showed a significant difference in the number of patients with proven endocarditis ($P = 0.008$). Of the 8 patients who had a diagnosis of definite endocarditis based on the ^{18}F -FDG PET/CT result, 5 had a positive PCR on blood, 2 had a valve prosthesis, and 6 had no other infectious foci. Of these 8 patients,

2 were originally diagnosed with possible endocarditis and 6 with rejected endocarditis according to the modified Duke criteria.

^{18}F -FDG PET/CT and Treatment Modification

At diagnosis, after a negative PCR result on blood or tissue was obtained, ^{18}F -FDG PET/CT contributed to a change in diagnosis in 31 patients (13.5%). In all these patients, the diagnosis of probable chronic Q fever was changed to proven chronic Q fever. At diagnosis, ^{18}F -FDG PET/CT contributed to treatment modification in 45 patients (19.6%). In 37 patients (16.1%), ^{18}F -FDG PET/CT led to a start of antibiotic treatment, and in 2 patients (0.9%), antibiotic treatment was changed. In 6 patients (2.6%), the ^{18}F -FDG PET/CT result led to surgical intervention.

At follow-up, ^{18}F -FDG PET/CT performed to make a decision on stopping antibiotic treatment was negative in 31 patients (72.1%) and suggested ongoing infectious foci in 12 patients (27.9%). Of the 175 follow-up ^{18}F -FDG PET/CT scans performed because of suspected new complications, 84 (48.0%) were negative. Of all follow-up ^{18}F -FDG PET/CT scans, 125 (57.3%) led to treatment modification, 21 (9.6%) led to discontinuation of antibiotic treatment (Fig. 3), and 7 (3.2%) led to a change in antibiotic treatment. In 97 scans (44.5%), the result of ^{18}F -FDG PET/CT contributed to the decision to continue antibiotic treatment. In 6 patients (3.4%), ^{18}F -FDG PET/CT led also to surgical intervention.

DISCUSSION

In this study, we investigated the value of ^{18}F -FDG PET/CT in diagnosis and during follow-up in patients with chronic Q fever. Specific guidelines on when to perform ^{18}F -FDG PET/CT are lacking. Because of the largest Q fever outbreak ever reported in The Netherlands, between 2007 and 2010, it was possible to analyze the value of ^{18}F -FDG PET/CT in a large cohort of 273 patients with chronic Q fever.

The results of our study show that ^{18}F -FDG PET/CT is a valuable diagnostic technique, with a contribution to the diagnosis of chronic Q fever in 13.5% of patients after serology and PCR have already been performed. In follow-up of chronic Q fever, ^{18}F -FDG PET/CT performed for decision making in stopping antibiotic treatment showed persisting focal infection in 27.9%, although patients had low serologic titers and were asymptomatic. This result emphasizes the importance of ^{18}F -FDG PET/CT in follow-up of chronic Q fever. ^{18}F -FDG PET/CT is also valuable for decision making in treatment of chronic Q fever patients, with treatment modification in 19.6% at diagnosis and 57.3% during follow-up.

TABLE 5
Comparison of ^{18}F -FDG PET/CT to Modified Duke Criteria for Diagnosing Endocarditis

Diagnosis	Modified Duke criteria	Duke criteria including ^{18}F -FDG PET/CT as major criterion	Significance*
Definite endocarditis	9 (3.8)	17 (7.2)	0.008
Possible endocarditis	59 (24.9)	57 (24.1)	0.063
Rejected endocarditis	169 (71.3)	163 (68.8)	0.008
Total	237†	237†	

*Wilcoxon test, 2-tailed.
†In 36 patients, no echocardiography was performed.
Data are expressed as numbers followed by percentages in parentheses.

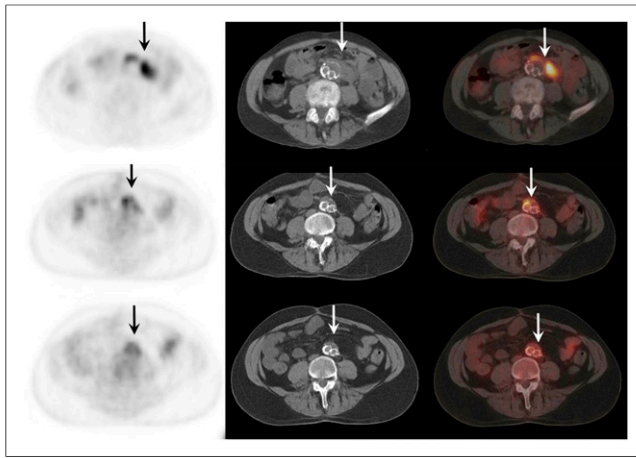

FIGURE 3. ^{18}F -FDG PET/CT scan of 64-y-old man with proven chronic Q fever, infected aneurysm, and infected vascular graft in aorta (arrows). Upper scan shows vascular infection before initiation of antibiotic treatment with doxycycline and hydroxychloroquine. Middle scan shows same area after 1 y of treatment. Lower scan, obtained 2 y after start of treatment, no longer shows vascular infection and therefore antibiotic treatment was discontinued. Four years later, patient died because of septic cholangitis. Autopsy did not show any Q fever foci, and PCR on several tissues, including aorta, was negative for *C. burnetii*.

Moreover, ^{18}F -FDG PET/CT provided important prognostic information on patient survival.

Several case reports indicated that ^{18}F -FDG PET/CT could be valuable in diagnosing chronic Q fever (16–18). One study on a screening program in patients with chronic Q fever reported that ^{18}F -FDG PET/CT showed vascular infection in 5 of 10 patients (19). In a retrospective study on 52 patients with chronic Q fever, ^{18}F -FDG PET/CT was performed on 13 of 18 patients with proven chronic Q fever and was helpful in 77%, showing 7 infected vascular prostheses and 3 infected aneurysms (13). Recently, a Dutch study reported that ^{18}F -FDG PET/CT showed a vascular infection in 6 of 13 patients with proven chronic Q fever based on positive PCR for *C. burnetii* and known aneurysm or vascular prosthesis (14).

Very recently, Eldin et al. (20) reported on a case series of 99 patients with abnormalities seen on ^{18}F -FDG PET/CT performed after diagnosis of both acute and chronic Q fever. ^{18}F -FDG PET/CT contributed to a change in diagnosis in 62.6% of patients. Limitations of the study of Eldin et al. are the fact that only ^{18}F -FDG PET/CT scans showing signs of infection were included and that no central reevaluation of ^{18}F -FDG PET/CT scans was performed. Also, because both acute and chronic Q fever patients were included in the study of Eldin et al., a comparison with our study is difficult. Furthermore, the change in diagnosis in 62.6% of patients was based only on a new abnormality seen on ^{18}F -FDG PET/CT; it is not clear whether these abnormalities were Q fever foci, because the exact clinical context of the patients was not mentioned.

In vascular chronic Q fever infection, a structured protocol for assessment of ^{18}F -FDG PET/CT is lacking. Also, noninfected vascular prostheses may show increased ^{18}F -FDG uptake due to postsurgical inflammation (21,22). In our study, we used a structured grading score for prospective reevaluation of the ^{18}F -FDG PET/CT scans, which is a modified adaptation of scoring systems

used in other studies on vascular infection (12,22). The value of this score as shown in Table 2 was endorsed by the fact that patients with grade 1 or 2 had no vascular infection in 97.9% and a significantly lower Q fever–related mortality rate. Our score shows that a homogeneous uptake pattern does not exclude vascular infection, especially when the surrounding tissue is involved, and also considering the high amount of positive PCR on vascular tissue in this group. It is important that interpretation of ^{18}F -FDG PET/CT be multidisciplinary and based on the individual clinical context.

In prosthetic valve endocarditis (not caused by Q fever), the diagnostic value of ^{18}F -FDG PET/CT has been investigated and shown promising results (23). Recently, ^{18}F -FDG PET/CT was added to the European Society of Cardiology modified diagnostic criteria as a major criterion for prosthetic valve endocarditis (10). The sensitivity of ^{18}F -FDG PET/CT in diagnosing native valve endocarditis is not optimal (8,9). In chronic Q fever endocarditis, vegetations are small and often not seen on echocardiography (24). As endocardial involvement seen on echocardiography is a major criterion of the modified Duke criteria, many patients with chronic Q fever endocarditis are missed using these criteria. Therefore, a high antiphase I IgG titer was added earlier to the modified Duke criteria as a major criterion (24). Our study showed that adding increased ^{18}F -FDG valve uptake as a major criterion to the modified Duke criteria led to a 1.9-fold increase in diagnoses of proven endocarditis. Thus, adding ^{18}F -FDG PET/CT to the modified Duke criteria for diagnosing chronic Q fever endocarditis could be a valuable improvement since missed diagnoses have always been expected in this disease.

Potential limitations of our study are the fact that only chronic Q fever patients who underwent ^{18}F -FDG PET/CT were included. This criterion could lead to selection bias, as patients with early death were not included in the study. Also, the lack of additional clinical context in reevaluation of ^{18}F -FDG PET/CT could have led to less sensitive readings.

CONCLUSION

^{18}F -FDG PET/CT is valuable in chronic Q fever. This imaging technique should be performed at diagnosis, as well as being considered during follow-up when new complications are suspected or before the end of treatment when the first ^{18}F -FDG PET/CT scan had abnormal results. Scans should be interpreted using a structured protocol. The addition of ^{18}F -FDG PET/CT to the modified Duke criteria in patients with chronic Q fever can be valuable.

DISCLOSURE

This work was supported by a grant from Q-Support (UMCN140926-00), a Dutch foundation for support of Q fever research and patients. No other potential conflict of interest relevant to this article was reported.

ACKNOWLEDGMENTS

We thank the following physicians and institutes treating chronic Q fever patients for their cooperation in this study: Shahan Shamelian, internal medicine specialist at Jeroen Bosch Hospital in 's-Hertogenbosch, The Netherlands; Nicole H.M. Renders, medical microbiologist at Jeroen Bosch Hospital in 's-Hertogenbosch, The

Netherlands; Yvonne E.P. Soethoudt, infectious diseases specialist at Elkerliek Hospital in Helmond, The Netherlands; Brian S.N. Blank, infectious diseases specialist at Maxima Medical Center in Veldhoven, The Netherlands; Dirk Posthouwer, infectious diseases specialist at Maastricht University Medical Center in Maastricht, The Netherlands; Corine Delsing, infectious diseases specialist at Medisch Spectrum Twente Hospital in Enschede, The Netherlands; Jan-Jelrik Oosterheert, infectious diseases specialist at University Medical Center Utrecht in Utrecht, The Netherlands; Sanjay U.C. Sankatsing, infectious diseases specialist at Diakonessenhuis Hospital in Utrecht, The Netherlands.

REFERENCES

- Hogema BM, Slot E, Molier M, et al. *Coxiella burnetii* infection among blood donors during the 2009 Q-fever outbreak in The Netherlands. *Transfusion*. 2012;52:144–150.
- Delsing CE, Kullberg BJ, Bleeker-Rovers CP. Q fever in the Netherlands from 2007–2010. *Neth J Med*. 2010;68:382–387.
- Maurin M, Raoult D. Q fever. *Clin Microbiol Rev*. 1999;12:518–553.
- Kampschreur LM, Delsing CE, Groenwold RH, et al. Chronic Q fever in The Netherlands 5 years after the start of Q fever epidemic: results from the Dutch chronic Q fever database. *J Clin Microbiol*. 2014;52:1637–1643.
- Vos FJ, Bleeker-Rovers CP, Sturm PD, et al. ¹⁸F-FDG PET/CT for detection of metastatic infection in Gram-positive bacteremia. *J Nucl Med*. 2010;51:1234–1240.
- Vos FJ, Bleeker-Rovers CP, Kullberg BJ, Adang EM, Oyen WJ. Cost-effectiveness of routine ¹⁸F-FDG PET/CT in high-risk patient with Gram-positive bacteremia. *J Nucl Med*. 2011;52:1673–1678.
- Li JS, Sexton DJ, Mick N, et al. Proposed modifications to the Duke criteria for the diagnosis of infective endocarditis. *Clin Infect Dis*. 2000;30:633–638.
- Kouijzer IJE, Vos FJ, Jansen MJR, van Dijk APJ, Oyen WJG, Bleeker-Rovers CP. The value of ¹⁸F-FDG-PET/CT in diagnosing endocarditis. *Eur J Nucl Med Mol Imaging*. 2013;40:1102–1107.
- Salomäki SP, Saraste A, Kemppainen J, et al. ¹⁸F-FDG positron emission tomography/computed tomography in infective endocarditis. *J Nucl Cardiol*. 2017;24:195–206.
- Habib G, Lancelotti P, Antunes MJ, et al. 2015 ESC guidelines for the management of infective endocarditis: the task force for the management of infective endocarditis of the European Society of Cardiology (ESC). Endorsed by: European Association for Cardio-Thoracic Surgery (EACTS), the European Association of Nuclear Medicine (EANM). *Eur Heart J*. 2015;36:3075–3128.
- Keidar Z, Engel A, Hoffman A, Israel O, Nitecki S. Prosthetic vascular graft infection: the role of ¹⁸F-FDG PET/CT. *J Nucl Med*. 2007;48:1230–1236.
- Bruggink JL, Glaudemans AW, Saleem BR, et al. Accuracy of FDG-PET/CT in the diagnostic work-up of vascular prosthetic graft infection. *Eur J Vasc Endovasc Surg*. 2010;40:348–354.
- Barten DG, Delsing CE, Keijmel SP, et al. Localizing chronic Q fever: a challenging query. *BMC Infect Dis*. 2013;13:413.
- Hagenaars JCJP, Wever PC, Vlakte AW, et al. Value of FDG-PET/CT in diagnosing chronic Q fever in patients with central vascular disease. *Neth J Med*. 2016;74:301–308.
- Wegdam-Blans MC, Kampschreur LM, Delsing CE, et al.; Dutch Q Fever Consensus Group. Chronic Q fever: review of the literature and a proposal of new diagnostic criteria. *J Infect*. 2012;64:247–259.
- Alwis L, Balan K, Wright P, Lever A, Carmichael A. Bone marrow involvement in Q fever: detection by fluorine-18-labelled fluorodeoxyglucose PET [comment]. *Lancet Infect Dis*. 2009;9:718.
- Merhej V, Cammilleri S, Piquet P, Casalta JP, Raoult D. Relevance of the positron emission tomography in the diagnosis of vascular graft infection with *Coxiella burnetii*. *Comp Immunol Microbiol Infect Dis*. 2012;35:45–49.
- Angelakis E, Edouard S, Lafranchi MA, Pham T, Lafforgue P, Raoult D. Emergence of Q fever arthritis in France. *J Clin Microbiol*. 2014;52:1064–1067.
- Wegdam-Blans MC, Stokmans RA, Tjhe JH, et al. Targeted screening as a tool for the early detection of chronic Q fever patients after a large outbreak. *Eur J Clin Microbiol Infect Dis*. 2013;32:353–359.
- Eldin C, Melenotte C, Million M, et al. ¹⁸F-FDG PET/CT as a central tool in the shift from chronic Q fever to *Coxiella burnetii* persistent focalized infection: a consecutive case series. *Medicine (Baltimore)*. 2016;95:e4287.
- Keidar Z, Pirmisashvili N, Leiderman M, Nitecki S, Israel O. ¹⁸F-FDG uptake in noninfected prosthetic vascular grafts: incidence, patterns, and changes over time. *J Nucl Med*. 2014;55:392–395.
- Sah BR, Husmann L, Mayer D, et al. Diagnostic performance of ¹⁸F-FDG-PET/CT in vascular graft infections. *Eur J Vasc Endovasc Surg*. 2015;49:455–464.
- Pizzi MN, Roque A, Fernandez-Hidalgo N, et al. Improving the diagnosis of infective endocarditis in prosthetic valves and intracardiac devices with ¹⁸F-fluorodeoxyglucose positron emission tomography/computed tomography angiography: initial results at an infective endocarditis referral center. *Circulation*. 2015;132:1113–1126.
- Fournier PE, Casalta JP, Habib G, Messana T, Raoult D. Modification of the diagnostic criteria proposed by the Duke endocarditis service to permit improved diagnosis of Q fever endocarditis. *Am J Med*. 1996;100:629–633.



The Journal of
NUCLEAR MEDICINE

The Value of ^{18}F -FDG PET/CT in Diagnosis and During Follow-up in 273 Patients with Chronic Q Fever

Ilse J.E. Kouijzer, Linda M. Kampschreur, Peter C. Wever, Corneline Hoekstra, Marjo E.E. van Kasteren, Monique G.L. de Jager-Leclercq, Marringje H. Nabuurs-Franssen, Marjolijn C.A. Wegdam-Blans, Heidi S.M. Ammerlaan, Jacqueline Buijs, Lioe-Fee de Geus-Oei, Wim J.G. Oyen and Chantal P. Bleeker-Rovers

J Nucl Med. 2018;59:127-133.

Published online: May 25, 2017.

Doi: 10.2967/jnumed.117.192492

This article and updated information are available at:

<http://jnm.snmjournals.org/content/59/1/127>

Information about reproducing figures, tables, or other portions of this article can be found online at:

<http://jnm.snmjournals.org/site/misc/permission.xhtml>

Information about subscriptions to JNM can be found at:

<http://jnm.snmjournals.org/site/subscriptions/online.xhtml>

The Journal of Nuclear Medicine is published monthly.
SNMMI | Society of Nuclear Medicine and Molecular Imaging
1850 Samuel Morse Drive, Reston, VA 20190.
(Print ISSN: 0161-5505, Online ISSN: 2159-662X)

© Copyright 2018 SNMMI; all rights reserved.

The logo for the Society of Nuclear Medicine and Molecular Imaging (SNMMI) features the letters 'S', 'N', 'M', and 'I' in a stylized, overlapping arrangement. The 'S' and 'N' are in the top row, and the 'M' and 'I' are in the bottom row. The letters are white with a red outline, set against a red background.
SOCIETY OF
NUCLEAR MEDICINE
AND MOLECULAR IMAGING