

Original paper

# Newly proposed classification of celiac artery variations based on embryology and correlation with computed tomography angiography

Dillibabu Ethiraj<sup>1,A,B,C,D,E,F</sup>, Srinivasan Kalyanasundaram<sup>2,A,B,C,D,E,F</sup>, Venkatraman Indiran<sup>3,A,B,C,D,E,F</sup>,  
Baskaran Varadan<sup>2,A,D,E,F</sup>, Komalavalli Subbiah<sup>2,A,B,C,D,F</sup>, Sripriya Srinivas<sup>4,A,B,C,D,E</sup>, Rajesh Rajalingam<sup>5,C,D,E,F</sup>,  
Mettu Srinivas Reddy<sup>6,D,E,F</sup>, Poonam Kharb Janghu<sup>7,A,D,E</sup>, Immanuel Judah Pandiaraj<sup>3,B,D,E,F</sup>, Niranjan Dhanaji Kanase<sup>3,D,E,F</sup>

<sup>1</sup>Department of Radiodiagnosis, Vardhman Mahavir Medical College and Safdarjung Hospital, New Delhi, India

<sup>2</sup>Department of Radiodiagnosis, Dr Rela Institute and Medical Centre, Chromepet, Chennai, Tamilnadu, India

<sup>3</sup>Department of Radiodiagnosis, Sree Balaji Medical College and Hospital, Chromepet, Chennai, India

<sup>4</sup>Department of Radiology, Gleneagles Global Hospital & Health City, Cheran Nagar, Perumbakkam, Chennai, India

<sup>5</sup>Department of Liver Surgery and Transplantation, Dr Rela Institute and Medical Centre, Chromepet, Chennai, Tamilnadu, India

<sup>6</sup>Gleneagles Global Hospital & Health City, Cheran Nagar, Perumbakkam, Chennai, India

<sup>7</sup>Department of Human Anatomy, ITS Dental College, Muradnagar, Ghaziabad, Uttar Pradesh, India

## Abstract

**Purpose:** We studied the prevalence of celiac trunk and its anatomical variations on diagnostic computed tomography angiography (CTA) studies and have proposed a new classification to define the celiac artery (CA) variations based on embryology.

**Material and methods:** We retrospectively assessed the celiac trunk variations in 1113 patients who came to our department for diagnostic CTA for liver and renal donor workup. The patient data were acquired from the Picture Archiving and Communication System of our institutions. We analysed the celiac trunk's origin and branching pattern, including the superior mesenteric artery (SMA) and inferior phrenic artery (IPA).

**Results:** We evaluated the CTA studies of 1050 patients. A normal trifurcation pattern, the most common type, was observed in 39% of cases. Variation with CA + left IPA was the most common subtype. Other variations noted in the study and their incidences are listed in the table below. We attempted to propose a new classification based on embryology, which comprises 6 main types and their subtypes. We also analysed previous studies from the literature, including cadaveric, post-mortem, CTA, and digital subtraction angiography studies and compared them with the present study.

**Conclusions:** Because variations of CA classifications reported to date do not encompass all CA branching pattern variants, we have proposed a new classification that incorporates most of the variants. We reiterate the clinical importance of anatomical variants of CA, IPA, and SMA in surgical and interventional radiology procedures.

**Key words:** celiac artery, classification, angiography, variations, computed tomography, embryology.

## Introduction

The celiac artery (CA) is the main artery in the upper abdomen, supplying the major organs such as the lower end

of the oesophagus, stomach, part of the duodenum, spleen, pancreas, and liver [1]. The CA is the first ventral branch of the abdominal aorta (AA), and it commonly shows a trifurcation branching pattern: left gastric artery (LGA), common hepatic artery (CHA), and splenic artery (SA).

## Correspondence address:

Prof. Venkatraman Indiran, Department of Radiodiagnosis, Sree Balaji Medical College and Hospital, Chromepet, Chennai – 600044, phone: 044 22653429, e-mail: [ivraman31@gmail.com](mailto:ivraman31@gmail.com)

## Authors' contribution:

A Study design · B Data collection · C Statistical analysis · D Data interpretation · E Manuscript preparation · F Literature search · G Funds collection

Occasionally other branching patterns like bifurcation, quadrifurcation, pentafurcation, and hexafurcation can also be seen. In these patterns, the additional branches that arise from the CA include the superior mesenteric artery (SMA), inferior phrenic artery (IPA), gastroduodenal artery (GDA), middle colic artery (MCA), accessory hepatic artery, suprarenal arteries, retro-portal artery, aberrant bronchial artery, and dorsal pancreatic artery [2]. The CA was first described by Haller as the tripus Halleri in 1756. CA variations were first classified by Lipshutz (1917) into 4 types based on the origins of the CHA, SA, and LGA. Various authors like Adachi *et al.* (1928) and Michel *et al.* (1955) classified CA into 6 types by incorporating the origin of the superior mesenteric artery (SMA) with CA. Uflacker (1997) classified CA into 8 types by adding the origin of SMA and MCA with CA and no CA [3-6]. Song *et al.* (2010) classified CA into 15 types, which included the above-mentioned arteries [7]. Panagouli (2013) classified CA into 10 types, in which he added the inferior mesenteric artery (IMA), along with the above-mentioned arteries. In this study, we have proposed a new classification to define the CA variations on the basis of embryology and correlation with routine computed tomography angiography (CTA) studies on 1050 patients. Knowledge of the CA branching pattern, its origin, and course is not only limited to anatomy but also plays a significant role clinically. It may be the source of pathological conditions like celiac compression syndrome and gastrointestinal bleeding. Patients should undergo diagnostic angiography prior to operative procedures and interventional procedures to identify the anatomical variations because knowledge of vascular anatomy is obligatory before planning treatment [8]. Because the classifications of CA variations available to date do not encompass all variants of CA branching patterns, we have proposed a new classification that incorporates most of the variants.

## Material and methods

We retrospectively assessed the celiac trunk variations in patients who came to our department for diagnostic CT angiography for liver and renal donor workup. The patients' data were acquired from the Picture Archiving and Communication System of our institution. The study was approved by the Institutional Human Ethics Committee (Ref. No. 002/SBMC/IHEC/2019/1253) and a waiver of the consent form was obtained. We collected and reviewed the CT angiogram images performed between June 2018 and July 2020. Multiphasic helical CT was done on a 128-slice CT scanner (Siemens Perspective, Shanghai, China) and a 32-slice CT scanner (Siemens SOMATOM) for the study. We initially included all the 1113 CT studies done during the period. The 63 CT studies showing major acquired vascular pathologies and motion artefacts were excluded from the study. We finally included 1050 cases, which comprised 482 males and 568 females. The region of interest extended

from just above the diaphragm to the level of the iliac vessel bifurcation. The scanning parameters were as follows: slice thickness – 5.0 mm; slice direction – craniocaudal, (rotation time: 0.6 seconds) detector configuration with 64 × 0.6 mm, 150 mAs; 130 kVp; pitch – 0.8. The images obtained were later reconstructed into thin axial images of 1.0 mm thickness. Non-ionic iodinated contrast material was injected through a sterile 18-gauge cannula inserted into the antecubital vein. The dose range was 100-120 ml and the rate of injection was 5-6 ml per second. The iodine concentration used was 350 mg/ml. Bolus triggering was used with ROI placed in the abdominal aorta, and the images were acquired with a delay of 3 seconds.

The data from PACS was transferred to the workstation for multiplanar reformation, volume rendering, and 3D reconstruction with maximum intensity projection (MIP). The images obtained were independently reviewed by 2 experienced radiologists who have 10 and 12 years' experience, respectively. We analysed the origin and branching pattern of celiac trunk including LGA, SA, CHA, SMA, and IPA. Initially, images were reconstructed in the axial section at the level of celiac trunk origin. Next, bilateral IPAs were assessed after adjusting the MIP. Later CA and SMA origin and branching patterns were assessed. Overall origin and branching of the above-mentioned arteries were analysed after 3D reconstruction and volume rendering also.

## Results

We evaluated CTA studies of 1050 patients, of whom 46% were male and 54% were female. A normal trifurcation pattern was observed in 39% of cases. Celio-phrenic trunk was the second most common pattern, with CA + LIPA being the commonest subtype. Other variations noted in the study and their incidences are listed in Table 1. We attempted to propose a new classification based on embryology, which comprises 6 main types and their subtypes (Table 1). A few subtypes can co-exist, which are mentioned in Table 2. The comparison of the origin and branching pattern of CA on cadaveric and CTA studies is given in detail in Table 3 [4,9-22].

Based on the pattern of variations seen in the branching pattern of the CA in the present study, we propose the following embryological basis for CA variations (Figure 1, Table 4).

## Discussion

Variations in the branching pattern of CA have an embryological basis. During the first trimester, a major part of vascular development occurs on the 23<sup>rd</sup> and 36<sup>th</sup> days of development [23,24]. During the third week of development of the heart, the paired dorsal aortae developing along with it supply the numerous bilateral ventral segmental arteries, which in turn supply the abdominal

**Table 1.** Frequency of celiac trunk variations as proposed in our new classification based on embryology in correlation with computed tomography angiography

S. No.	Types	Computed tomography branching pattern	Incidence in subtypes	Incidence in main types
1	I	Normal trifurcation	38.85%	38.85%
2	II(a)	Hepatosplenic trunk	2.66%	6.19%
3	II(b)	Hepatogastric trunk	0.09%	
4	II(c)	Gastrosplenic trunk	3.43%	
5	III	No celiac trunk	0.57%	0.57%
6	IV(a)	Celiomesenteric trunk	0.19%	7.71%
7	IV(b)	Hepatomesenteric trunk	0.95%	
8	IV(c)	Right hepatomesenteric trunk	6.09%	
9	IV(d)	Gastromesenteric trunk	0.00%	
10	IV(e)	Splenomesenteric trunk	0.09%	
11	IV(f)	Hepatosplenomesenteric trunk	0.38%	
12	IV(g)	Gastrosplenomesenteric trunk	0.00%	
13	V	Celiac-colic trunk	0.00%	0%
14	VI(a)	Coeliophrenic trunk (CT + CIPA)	11.33%	51.61%
15	VI(b)	Coeliophrenic trunk (CT + RIPA)	6.09%	
16	VI(c)	Coeliophrenic trunk (CT + LIPA)	18.09%	
17	VI(d)	Coeliophrenic trunk (CT + RIPA + LIPA)	16.09%	
18	Others	Additional branches	2.19	2.19%

organs. The dorsal aortae fuse during the fourth and fifth weeks of intrauterine life, to form the abdominal aorta (AA), along with the fusion of the dorsal mesentery during the development of intestine. Each dorsal aorta gives numerous ventral splanchnic branches which fuse during this time of intrauterine life, give rise to several ventral branches which runs along the dorsal mesentery and fuses longitudinally in midline to form ventral anastomosis [25]. Along with the formation of ventral anastomosis, regression of various splanchnic branches occurs, with persistence of 3 major branches, namely the CA, SMA, and inferior mesenteric artery, which supply the foregut, midgut, and hindgut, respectively [24]. This process occurs in a cranial to caudal direction. During embryonic development, 9 lateral splanchnic arteries are present on either side of the AA; these arteries in turn supply mesonephrons, metanephrons, gonads, and the adrenal glands, which are derived from intermediate mesenchyme of the mesonephric ridge. These branches are known as the inferior phrenic (first lateral branch of AA), adrenal, renal, and gonadal arteries. Persistence, regression, and fusion of these lateral splanchnic branches give rise to various anatomical variations [26].

The development of IPA can be explained by the ladder theory, which was proposed by Felix [27]. He stated that the development of IPA occurs from a cranial group of lateral mesonephric arteries. Variations occurring in the renal, middle suprarenal, and gonadal arteries also

**Table 2.** Coexisting types with their frequencies

Coexisting types	Prevalence	Prevalence %
1 + 4c	17	22.60
4c + 6a	11	14.60
4c + 6b	7	9.30
4c + 6c	13	17.30
4c + 6d	9	12.00
4c + others	5	6.60
2c + 4b	10	13.30
2b + 4e	1	1.35
2a + 4c	1	1.35
3 + 4c	1	1.35
Total	74	100.00

contribute to IPA development along with the above-mentioned mesonephric arteries. However, the celiac origin of IPA cannot be explained by this theory. Abdominal origin of IPA can be explained by the theory proposed by Isogai *et al.* [28], who suggested that on the 14<sup>th</sup> day of embryonic life, the cranial part of the adrenal arteries form IPA, and these adrenal arteries are derived from a few branches of the abdominal aorta and/or gonadal arteries. On the 14<sup>th</sup>-15<sup>th</sup> day it reaches the diaphragm. The definitive branching pattern is established by day 15 [29].

**Table 3.** Comparison of the origin and branching pattern of computed tomography based on Michel's Classification (1951) – cadaveric studies and computed tomography angiography (CTA) studies

Authors name and year	I	II	III	IV	V	VI	Others	No. of cases
<b>Cadaveric studies</b>								
Adachi (1928) [4]	86	8	1	0	3	1.5	0.5	252
Wadhwa and Soni (2011) [9]	93.2	6.7	0	0	0	0	0	30
Prakash <i>et al.</i> (2012) [10]	86	8	0	2	0	0	4	50
Chitra (2010) [10]	80	2	0	0	4	0	4	50
Dsouza <i>et al.</i> (2012) [11]	90	0	0	0	0	0	10	20
Pusphlata (2006) [10]	70	0	0	0	0	0	26	50
Sawant (2013) [10]	86	2	0	0	0	0	12	50
Mburu <i>et al.</i> (2010) [10]	62	13.1	0	0	0	0	24.9	123
Petrella <i>et al.</i> (2007) [12]	82	2.2	0	0	3.4	0	12.3	89
Chaitanya <i>et al.</i> (2012) [13]	98	0	0	0	0	2	0	50
Malnar (2010) [10]	92	0	4	0	0	2.5	1.5	90
Rossi (1904) [14]	87	10.9	0	0	1.8	1.9	0	102
Descomps (1910) [9]	56	32	0	8	0	0	12	50
Picquand (1910) [9]	74	10	0	6	8	0	4	50
Lipschutz (1917) [3]	49.3	25.3	0	3.6	14	0	0	83
Eaton (1917) [9]	67.2	22.3	0	4.8	0	0	5	206
Poynter (1922) [15]	89	9	0	0	2	0	0	160
Rio Bronco (1912) [9]	60	30	0	6	4	2	0	50
Michels (1942) [7]	82	4	0	2	4	0	10	50
Tsukamoto (1929) [16]	82	2.6	0	0	1.8	0	13.2	100
Shoumura (1991) [10]	90.2	1	0	0	0	0	7.8	450
Vandamme (1985) [17]	86.6	6.4	0	0	0	0	7	156
Imakoshi (1949) [10]	90.7	3.7	0.9	0	0.9	0.9	2.8	107
<b>CTA studies</b>								
Song <i>et al.</i> (2010) [7]	89	4.4	0.7	0.2	0.2	1.06	4.4	5002
Ugurel (2010) [10]	89	3	1	1	4	0	2	100
Koops (2004) [7]	95.9	0	0	0	3	0	1.1	604
Matsuki (2004) [18]	89	5.5	0	2.7	2.7	0	0	36
Ferrari (2007) [19]	85	3.3	0	0	8.3	1.7	0.4	60
Natsume <i>et al.</i> (2011) [20]	90.8	4.5	0	0	1.1	0	4	175
Sureka <i>et al.</i> (2013) [17]	91.1	2.8	0.16	0	1.4	0.66	4	600
Yi wang <i>et al.</i> (2014) [21]	89.8	0.27	1.73	0.13	0.53	3.4	4.14	1500
Araujoif <i>et al.</i> (2018) [22]	43	47	2	0	5	0	5	100
Our study	38.9	2.66	0.38	0	3.4	0.09	54.5	1050



**Figure 1.** Topographical representation of embryological basis for newly proposed classification of celiac trunk variations

**Table 4.** Embryological basis of celiac trunk variations

Types	CT branching pattern	Embryological basis
I	Normal trifurcation	Regression of 11 <sup>th</sup> , and 12 <sup>th</sup> ventral segmental roots, the persistence of the 10 <sup>th</sup> and 13 <sup>th</sup> roots forms CT and SMA
II(a)	Hepatosplenic trunk	Persistence of 10 <sup>th</sup> , 11 <sup>th</sup> , and 13 <sup>th</sup> roots along with regression of horizontal part between 12 <sup>th</sup> root and persistence of ventral anastomosis between 11 <sup>th</sup> and 12 <sup>th</sup>
II(b)	Hepatogastric trunk	Persistence of 10 <sup>th</sup> , 11 <sup>th</sup> , and 13 <sup>th</sup> roots and ventral anastomosis of 10 <sup>th</sup> and 12 <sup>th</sup> along with regression of horizontal part between 12 <sup>th</sup> root and ventral anastomosis
II(c)	Gastrosplenic trunk	Persistence of 10 <sup>th</sup> root and ventral anastomosis between 10 <sup>th</sup> and 11 <sup>th</sup> along with regression of horizontal part between 11 <sup>th</sup> root and ventral anastomosis
III	No celiac trunk	Persistence of 10 <sup>th</sup> , 11 <sup>th</sup> , 12 <sup>th</sup> , and 13 <sup>th</sup> roots and regression of ventral anastomosis
IV(a)	Celiomesenteric trunk	Regression of horizontal part between 10 <sup>th</sup> , 11 <sup>th</sup> , and 12 <sup>th</sup> roots and persistence of 13 <sup>th</sup> root along with ventral anastomosis
IV(b)	Hepatosmesenteric trunk	Regression of horizontal part of 13 <sup>th</sup> root along with the persistence of 10 <sup>th</sup> , 11 <sup>th</sup> , and 12 <sup>th</sup> roots and ventral anastomosis between 12 <sup>th</sup> and 13 <sup>th</sup>
IV(c)	Right hepatomesenteric trunk	Regression of 11 <sup>th</sup> and 12 <sup>th</sup> ventral segmental roots, the persistence of the 10 <sup>th</sup> and 13 <sup>th</sup> roots and part of 12 <sup>th</sup> segment may attach with 13 <sup>th</sup> ventral segmental branch
IV(d)	Gastro mesenteric trunk	Regression of horizontal part between 13 <sup>th</sup> root and ventral anastomosis, and persistence of ventral anastomosis between 10 <sup>th</sup> and 13 <sup>th</sup>
IV(e)	Splnomesenteric trunk	Regression of horizontal part between 13 <sup>th</sup> root and ventral anastomosis, and persistence of ventral anastomosis between 11 <sup>th</sup> and 13 <sup>th</sup>
IV(f)	Hepatosplenomesenteric trunk	Regression of horizontal part of 12 <sup>th</sup> and 13 <sup>th</sup> roots, and persistence of ventral anastomosis between 11 <sup>th</sup> , 12 <sup>th</sup> , and 13 <sup>th</sup>
IV(g)	Gatrosplenomesenteric trunk	Regression of horizontal part of 11 <sup>th</sup> and 13 <sup>th</sup> roots and persistence of ventral anastomosis between 10 <sup>th</sup> , 11 <sup>th</sup> , and 13 <sup>th</sup> .
V	Celiac-colic trunk	Regression of 11 <sup>th</sup> and 12 <sup>th</sup> ventral segmental roots, the persistence of the 10 <sup>th</sup> and 13 <sup>th</sup> roots and part of 13 <sup>th</sup> segment may attach with 12 <sup>th</sup> ventral segmental branch
VI(a)	Coeliophrenic trunk (CT+ CIPA)	Celiaco-phrenic trunk – according to our hypothesis, celiac trunk arises from first ventral branch and IPA arises from first lateral branch, origins of these are at the same vertebral level. During embryogenesis, persistence and regression of lateral splanchnic branches and ventral branches may cause the anomalous origin of IPA from the celiac trunk.
VI(b)	Coeliophrenic trunk (CT+ RIPA)	
VI(c)	Coeliophrenic trunk (CT+ LIPA)	
VI(d)	Coeliophrenic trunk (CT+ RIPA + LIPA)	

In our study conducted in 1050 patients, normal trifurcation (Type I) was observed in 38.85% of patients (Figure 2A, 3A), while Song *et al.* found normal anatomy of CA in 89.1%. Type IIa was seen in 2.66% compared to 4.42% in his study (Figure 2B, 3B). Type IIb was observed in 0.09% in our study while Song *et al.* found this variant in 0.16% of cases (Figure 2C, 3C).

Type IIc was observed in 3.43% in our study while Song *et al.* found this variant in 0.22% of cases (Figure 2D and 3C). Type III variant, in which the celiac trunk is absent and each branch originate independently from the aorta, was found in 0.57% in our study and in 0.22% in the study by Song *et al.* (Figure 2E and 4). Type IVa was seen in 0.19% of cases, unlike Song *et al.* who found this variant in 1.06% of cases (Figure 2F and 5A). Type IVb was encountered in 0.95% of cases while Song *et al.* found it in 0.24% of cases (Figure 2G and 5B). The frequency of Type IVc was 6.09% in our study but was not reported by Song *et al.* (Figure 2H and 5C). Type IVe was observed in 0.09% in our study while Song *et al.* found this variant in 0.16% of cases (Figure 2J and 3C). The frequency of Type IVf was 0.95% while in the study by Song *et al.* it was 2.64% (Figure 2K and 5D). Type IVg was not found in our study, but Song *et al.* found it in 0.06% of cases (Figure 2L). We did not find Type IVd in our study, and this was also not reported by Song *et al.* However, 2 cases were reported by Ray *et al.*

(Figure 2I) [7,30]. Type V was also not found in our study but has been reported by Uflacker *et al.* in their cadaveric study (Figure 2M) [6]. We compared the prevalence of Type VIa to VI d with a study conducted by Ramazan *et al.* on variations of the inferior phrenic artery in 600 patients. Our study showed a prevalence of 11.33% for Type VIa, which is the common inferior phrenic artery (CIPA) from the CA (Figure 2N and 6A), while Song *et al.* found about 13.4% of cases with celiaco-phrenic variation. We found 6.09% of cases belonging to Type VI b (Figure 2O and 6B), while Song *et al.* saw this variation in 25.0% of cases. Type VIc was seen in 18.09% cases in our study, while Song *et al.* found this variant in 42.2% of cases (Figure 2P and 6C). The frequency of Type VI d has not been reported in the literature as per our knowledge, but the prevalence in our study was 16.09% (Figure 2Q and 6D). The frequency of other variants in our study was 2.19% [31].

A study conducted by Juszcak *et al.* in 1000 patients found normal trifurcation in 93% of cases, unlike in our study where it was seen in 38.85% of cases. We found that there were significant differences in incidences of Type IIc (1.4%), Type IVa (1.1%), and Type IVb (1.7%) variations, as reported by Juszcak *et al.*, compared to our study, except in the case of Type IIb variant for which the difference was negligible. Also, they did not report any case of Type IVf while we found this variant in 0.38% of cases [32].

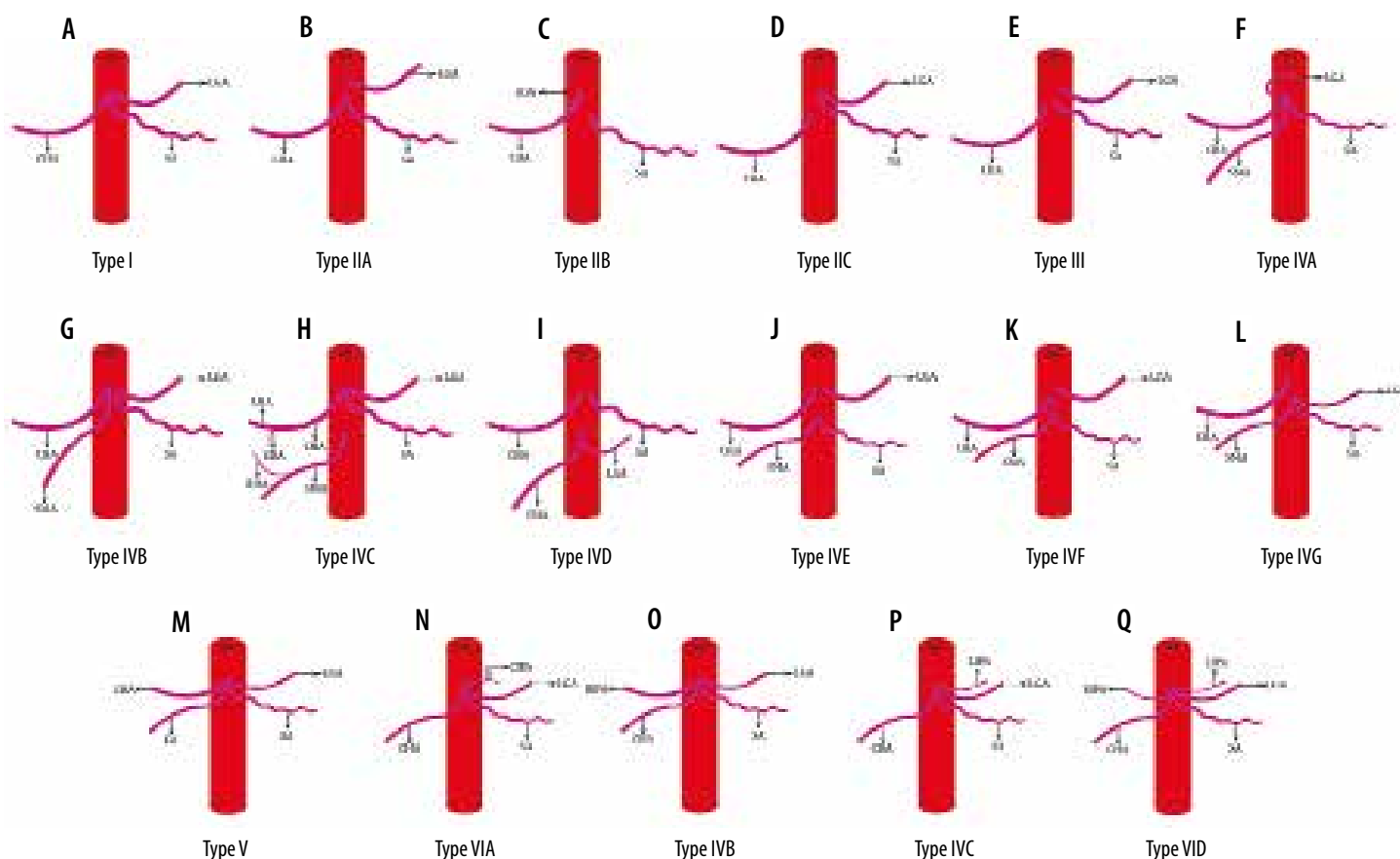

Figure 2. Topographical representation of a newly proposed classification of celiac trunk variations



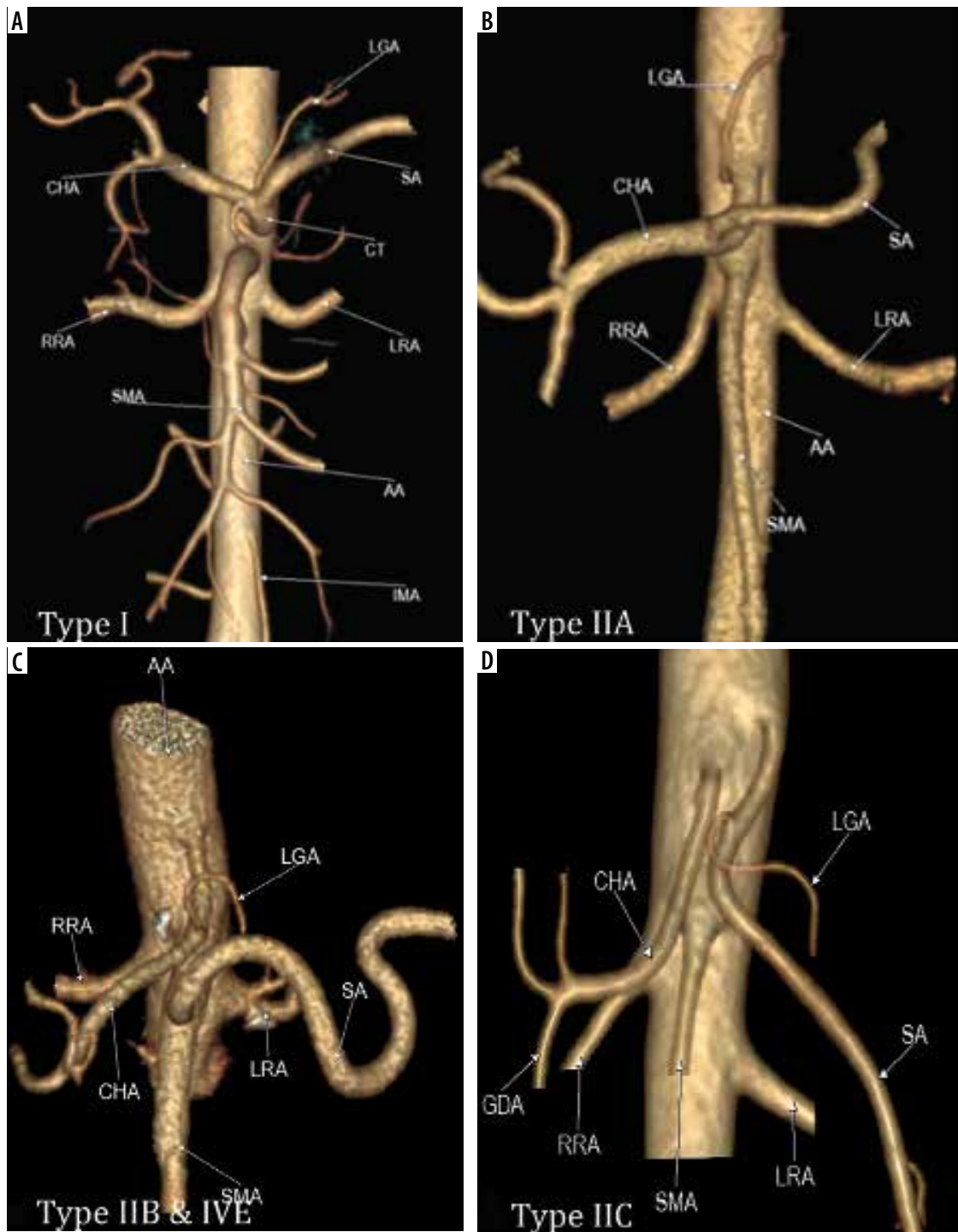

**Figure 3.** Computed tomography angiography images showing: A) normal trifurcation of celiac artery (Type I), B) hepatosplenic trunk with left gastric artery (LGA) from the aorta (Type IIA), C) hepatogastric trunk (Type IIB) with co-existing splenomesenteric trunk of (Type IVE), D) gastrosplenic trunk with common hepatic artery (CHA) from the aorta (Type IIC)

Dos Santos *et al.* performed a review study of 12 chosen articles each with its own sample, a method for evaluating anatomical structures, and primary findings. In most investigations, the typical anatomical pattern was the most common (75.0%). In 41.7% of the cases, CT was not present. The existence of CT with bifurcation was the most common anatomical difference (66.7%). The origin of the common and splenic hepatic arteries from the mesenteric arteries was also discovered (25.0%). Other

observations included the occurrence of only one branch (16.7%) and quadrifurcation (8.33%) [33].

#### Clinical importance of CA variations

A comprehensive understanding of the origin, branches, and variations of the CA is of paramount importance while performing abdominal surgeries and for planning digital subtraction angiography (DSA) and interven-

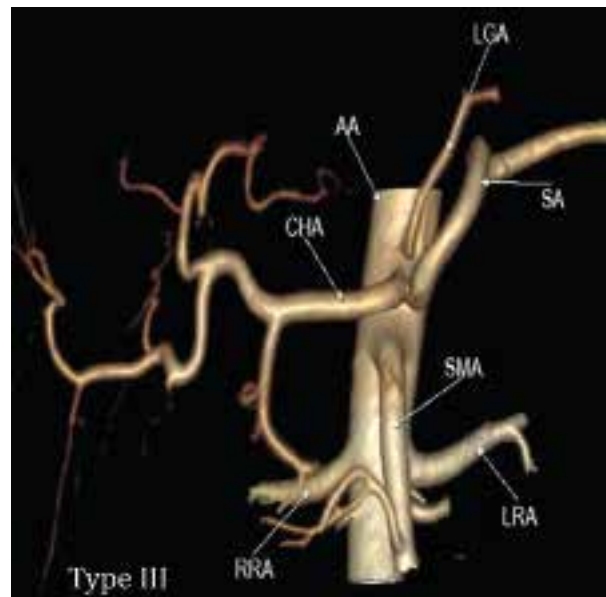

Figure 4. No celiac trunk (Type III)

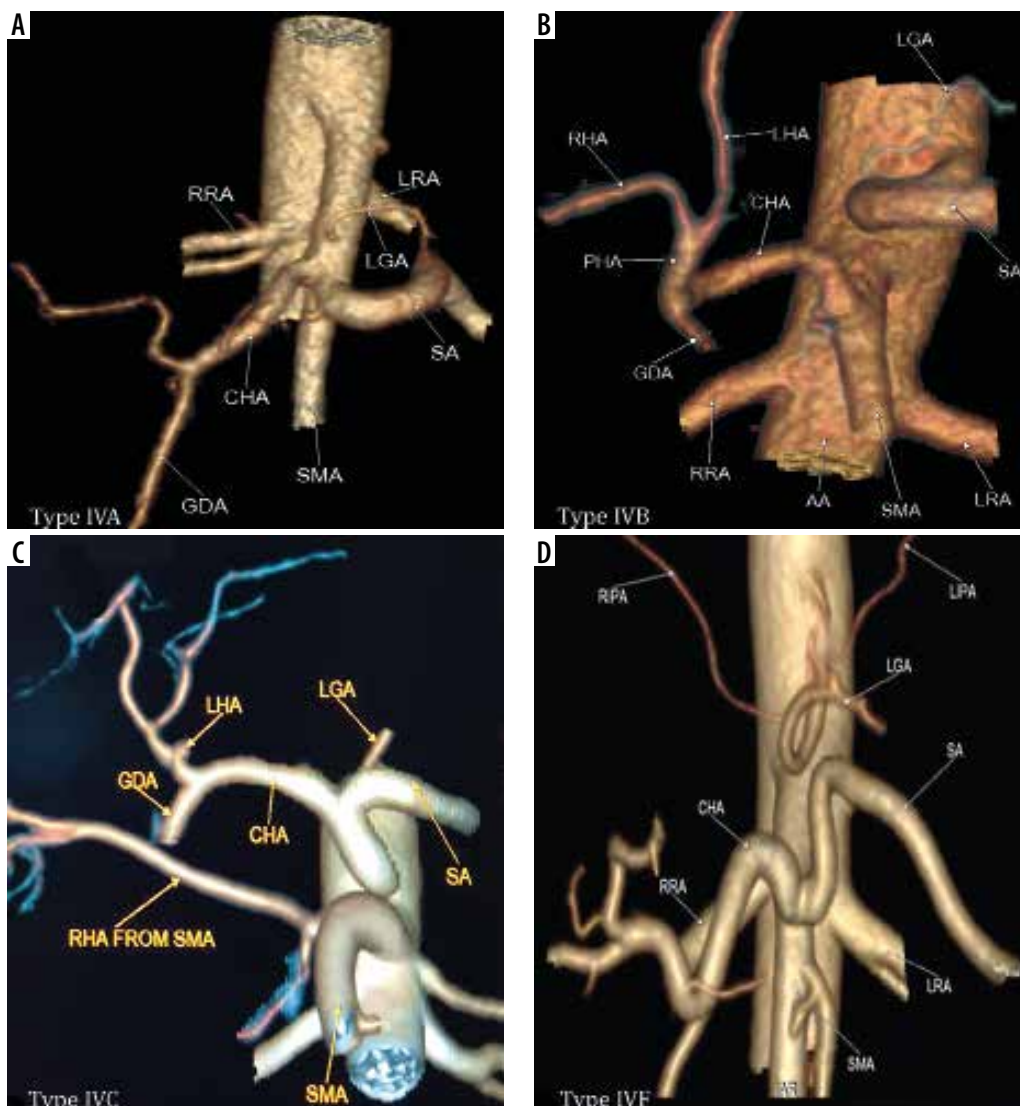

Figure 5. Computed tomography angiography images showing: A) celiomesenteric trunk (Type IVA) from the aorta, B) hepatomesenteric trunk (Type IVB) with left gastric artery (LGA) and splenic artery (SA) arising separately from the aorta, C) right hepatomesenteric trunk (Type IVC) from the aorta with left hepatic artery (LHA) from common hepatic artery (CHA), D) hepatosplenomesenteric trunk (Type IVF) with LGA from the aorta





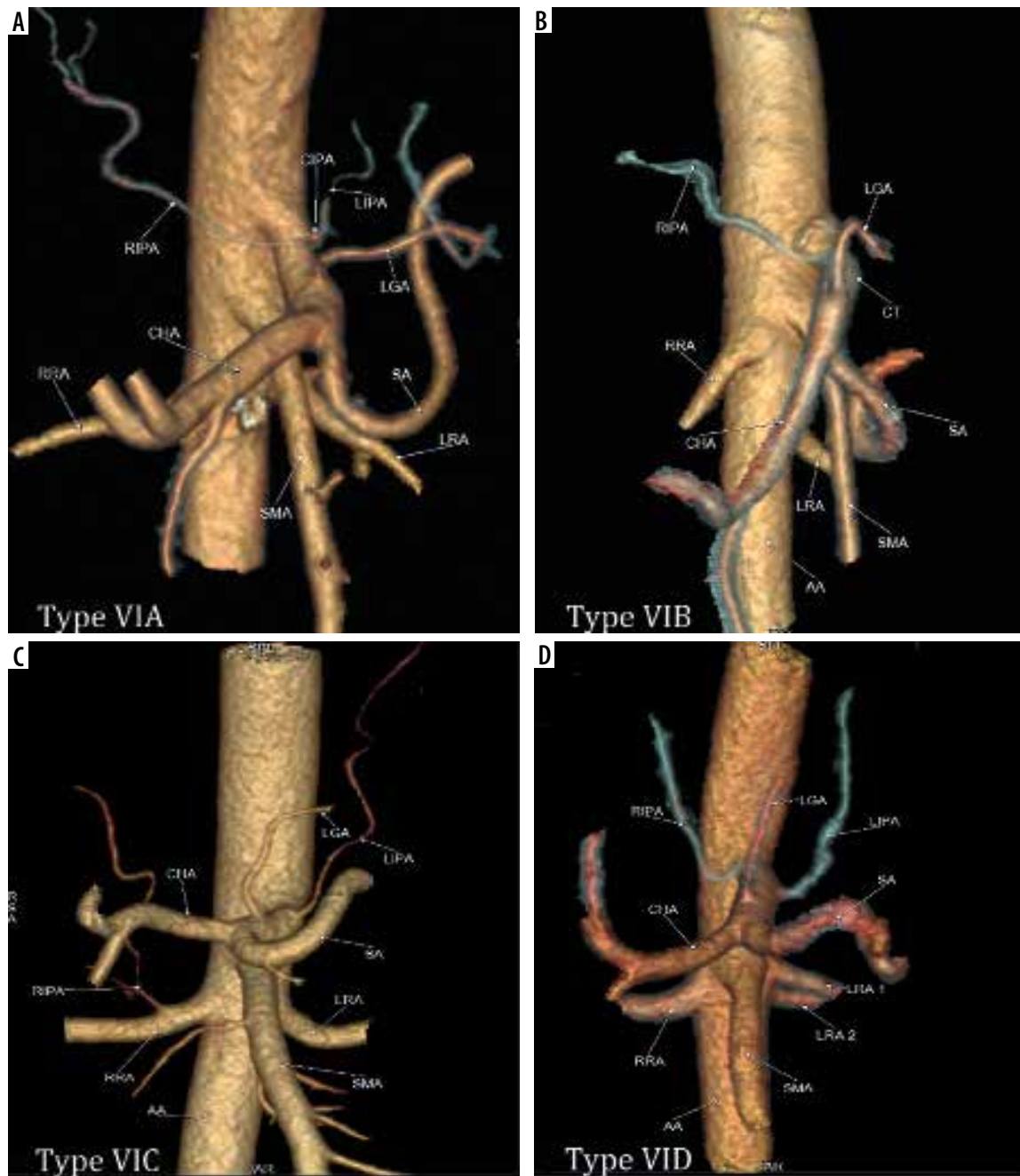

**Figure 6.** Computed tomography angiography images showing: A) common inferior phrenic artery (CIPA) from celiac artery (CA) (Type VIA), B) right inferior phrenic artery (RIPA) from CA (Type VIB), C) left inferior phrenic artery (LIPA) from CA (Type VIC), and D) bilateral IPA from CA (Type VID)

tional procedures like trans-arterial chemoembolization (TACE). In the Appleby procedure, which is a radical gastric surgery involving gastrectomy and splenectomy, Type IIc and III are favourable anatomies because injury to the CHA is avoided. Types IVa, IVd, IVe, IVf, and IVg require caution because injury to mesenteric vessels is common [34]. Type IIb is advantageous for splenic artery embolization procedure and portal flow modulation procedure (splenic artery ligation) during live donor liver transplant. Types IVf, IVg, and IVe, where the splenic artery is from the mesenteric trunk, complicate these procedures [35-37]. In pancreatic surgeries such as Whipple's procedure, GDA is usually ligated. Caution should be

taken with Types IVb and IVf anatomy because there is a high chance of injury to the CHA and liver necrosis if not reconstructed [38].

In liver donor transplants, type IVc is advantageous in right lobe donors. Left hepatic artery (LHA) from CHA, segment 4 from CHA, or segment 2 and 3 from LGA is advantageous in left lobe donors because the risk of injury to the remnant liver is lower. Also, in the case of arterial dissections, these replaced arteries are used as alternatives instead of the complex arterial anastomosis [34]. In diseased donor liver transplants, the graft CA is usually harvested from the arterial reconstruction. Type III, IVc, and IVb variants must be identified because multiple arterial

reconstructions are required for good graft outcome [39]. The splenic flexure, a watershed area that receives blood from 2 arteries (SMA and IMA), is more susceptible to damage in cases of ischemic diseases; very rarely, this area may receive blood from the celiomesenteric trunk. Therefore, a study of such variations using CTA is important before performing any procedure. In patients where GI bleeding is difficult to localize, arterial phase CT is helpful because it can also reveal the anomalous origin of arteries [40].

Type VI: IPA is an important extra-hepatic collateral vessel in cases of hepatocellular carcinomas, especially those located in the peripheral segments or bare areas of the liver. CTA is used for precise identification of the artery supplying the tumour and to ensure complete embolization. IPA is considered to be the extrahepatic tumour arterial supply if it measures more than 2.5 mm [21]. Awareness of the LIPA variants is useful in gastrectomy, hiatus hernia repair, and for surgeries around the gastroesophageal junction to prevent inadvertent injury to the LIPA and also to ligate the collaterals from the LIPA supplying these areas, if any [30]. Rarely, in chronic pancreatitis, haemoptysis occurs due to pleuro-pancreatic fistula where there is a systemic-pulmonary anastomosis between the LIPA and bronchial artery. In such conditions, haemoptysis is managed by embolization of the IPA, for which awareness of such variants is important [41].

## Conclusions

In the present study, we have tried to classify CA branching pattern into 6 main types with their subtypes and proposed an embryological basis for such variations in the CA. We analysed previous studies from the literature, including cadaveric, post-mortem, CTA, and digital subtraction angiography studies. Variations of CA classifications reported to date were analysed, and found that it could not encompass all variants of CA branching patterns. So, we have proposed a new classification that incorporates most of the variants. We reiterate the clinical importance of anatomical variants like CA, IPA, and SMA. Today, in the era of minimally invasive procedures, and interventional and robotic surgeries, it is essential to understand the normal anatomy and variations of the CA. Knowledge of these variations is important for an accurate diagnostic approach, which will help surgeons and interventional radiologists to avoid any iatrogenic complications while performing abdominal and thoracic procedures.

## Conflict of interest

The authors report no conflict of interest.

## References

- Haller A. *Icones anatomicae in quibus aliquae partes corporis humani delineatae proponuntur et arteriarum potissimum historia continetur*. Göttingen: Vandenhoeck; 1756.
- Calle Toro JS, Prada G, Rodriguez Takeuchi SY, et al. Prevalence of anatomical celiac trunk variations using 3D angiography computed tomography images in a reference Hospital. *J Clin Exp Res Cardiol* 2017; 3: 201.
- Lipshutz B. A composite study of the celiac axis artery. *Ann Surg* 1917; 65: 159-169.
- Adachi B. *Das Arteriensystem der Japaner*. Verlag der Kaiserlich-Japanischen Universität zu Kyoto 1928; 2: 18-71.
- Micahels NA. The hepatic, cystic and retro duodenal arteries and their relations to the biliary duct. *Ann Surg* 1951; 133: 503-524.
- Uflacker R. *Atlas of Vascular Anatomy: an Angiographic Approach*. Baltimore: Williams & Wilkins; 2006.
- Song SY, Wook Chung J, Yin YH, et al. Celiac axis and common hepatic artery variations in 5002 patients: systematic analysis with spiral CT and DSA. *Radiology* 2010; 255: 278-288.
- Panagouli E, Venieratos D, Lolis E, et al. Variations in the anatomy of the celiac trunk: A systematic review and clinical implications. *Ann Anatomy* 2013; 195: 501-511.
- Wadhwa A, Sandeep S. A composite study of celiac trunk in 30 adult human cadavers – its clinical implications. *Global J Med Res* 2011; 11: 35-38.
- Dilli Babu E, Poonam Khrab. Celiac trunk variations: review with proposed new classification. *Int J Anat Res* 2013; 3: 165-170.
- D'Souza AS, Vijayalakshmi, Hemalatha, et al. Anatomical variations in the branches of the celiac trunk. *J Clin Diagn Res* 2012; 6: 333-335.
- Petrella S, de Sousa Rodriguez CF, Sgrott EA, et al. Anatomy and variations of the celiac trunk. *Int J Morphol* 2007; 25: 249-257.
- Krishna Chaitanya K, Sharada HR, Suseelamma D. Pentafurcation of the celiac trunk. *Anat Physiol* 2012; S7: 001. doi:10.4172/2161-0940.S7-001.
- Rossi and Cavi, 1904. *Studio morfologico delle arterie dello stomaco*. *Archives Italiano di anat e embriol*. Florence, as cited by Bergman et al., 2006.
- Poynter CWM. *Congenital anomalies of the arteries and veins of the human body, with bibliography*. Lincoln: The University Studies of the University of Nebraska; 1922.
- Tsukamoto N. The branches of the abdominal visceral arteries in Japanese. *Kaibogaku Zasshi* 1929; 2: 780-829, as cited by Chen et al., 2009.
- Sureka B, Kumar Mittal M, Mittal A, et al. Variations of celiac axis, common hepatic artery and its branches in 600 patients. *Indian J Radiol Imaging* 2013; 23: 223-233.
- Matsuki M, Kani H, Tatsugami F, et al. Preoperative assessment of vascular anatomy around the stomach by 3D imaging using MDCT before laparoscopy-assisted gastrectomy. *Am J Roentgenol* 2004; 183: 145-151.
- Ferrari R, De Cecco CN, Iafrate F, et al. Anatomical variations of the celiac trunk and the mesenteric arteries evaluated with 64-row CT angiography. *Radiol Med* 2007; 112: 988-998.

20. Natsume T, Shuto K, Yanagawa N, et al. The classification of anatomic variations in the perigastric vessels by dual-phase CT to reduce intraoperative bleeding during laparoscopic gastrectomy. *Surg Endosc* 2011; 25: 1420-1424.
21. Wang Y, Cheng C, Wang L, et al. Anatomical variations in the origins of the celiac axis and the superior mesenteric artery: MDCT angiographic findings and their probable embryological mechanisms. *Eur Radiol* 2014; 24: 1777-1784.
22. Canito Brasil IR, Farias de Araujo I, Lopes de Araujo Lima AA, et al. Computed tomography angiography study of variations of the celiac trunk and hepatic artery in 100 patients. *Radiol Bras* 2018; 51: 32-36.
23. Standring S (ed.). *Gray's Anatomy: the Anatomical Basis of Clinical Practice*. 40<sup>th</sup> ed. Churchill Livingstone; 2008, pp. 494-495.
24. White RD, Weir-McCall JR, Sullivan CM, et al. The celiac axis revisited: anatomic variants, pathologic features, and implications for modern endovascular management. *Radiographics* 2015; 35: 879-898.
25. Tandler J. Über die Varietäten der Arterien und deren Entwicklung. *Anat Hefte* 1094; 25: 473-500.
26. Kalthur SG, Sarda R, Bankar M. Multiple vascular variations of abdominal vessels in a male cadaver: embryological perspective and clinical importance. *Morphol Sci* 2011; 28: 152-156.
27. Felix W. Mesonephric arteries (aa. mesonephricae). In: Keibel F, Mall FP (eds.). *Manual of Human Embryology*. 2<sup>th</sup> ed. London: Lippincott; 1912, pp. 820-825.
28. Isogai S, Horiguchi M, Hitomi J. The para-aortic ridge plays a key role in the formation of renal, adrenal and gonadal vascular systems. *J Anat* 2010; 216: 656-670.
29. Mandal L, Chakraborty S, Gupta I, et al. Embryological basis of variation of origin of inferior phrenic artery—a cadaveric study in South Bengal. *Indian J Basic Appl Med Res* 2017; 6: 45-51.
30. Ray CE, Gupta AK, Shenoy SS. Left gastric artery arising from the superior mesenteric artery: case reports. *Angiology* 1998; 49: 1017-1021.
31. Aslaner R, Pekcevik Y, Sahin H, Toka O. Variations in the origin of inferior phrenic arteries and their relationship to celiac axis variations on CT angiography. *Korean J Radiol* 2017; 18: 336-344.
32. Juszcak A, Czyżowski J, Mazurek A, et al. Anatomical variants of coeliac trunk in Polish population using multidetector computed tomography angiography. *Folia Morphol* 2021; 80: 290-296.
33. Santos PVD, Barbosa ABM, Targino VA, et al. Anatomical variations of the celiac trunk: a systematic review. *Arq Bras Cir Dig* 2018; 31: e1403. doi: 10.1590/0102-672020180001e1403.
34. Latona JA, Lamb KM, Pucci MJ, et al. Modified appleby procedure with arterial reconstruction for locally advanced pancreatic adenocarcinoma: a literature review and report of three unusual cases. *J Gastrointest Surg* 2016; 20: 300-306.
35. Shimada M, Ijichi H, Yonemura Y, et al. The impact of splenectomy or splenic artery ligation on the outcome of a living donor adult liver transplantation using a left lobe graft. *Hepatogastroenterology* 2004; 51: 625-629.
36. Brennan DD, Zamboni G, Sosna J, et al. Virtual Whipple: preoperative surgical planning with volume-rendered MDCT images to identify arterial variants relevant to the Whipple procedure. *AJR Am J Roentgenol* 2007; 188: W451-W455.
37. Egorov VI, Yashina NI, Fedorov AV, et al. Celiaco-mesenterial arterial aberrations in patients undergoing extended pancreatic resections: correlation of CT angiography with findings at surgery. *JOP* 2010; 11: 348-357.
38. Ahuja C, Farsad K, Chadha M. An overview of splenic embolization. *AJR Am J Roentgenol* 2015; 205: 720-725.
39. Erbay N, Raptopoulos V, Pomfret EA, et al. Living donor liver transplantation in adults: vascular variants important in surgical planning for donors and recipients. *AJR Am J Roentgenol* 2003; 181: 109-114.
40. Shaw M, Rajagopal R, Jagia P, et al. Common celio-mesenteric renal trunk: an extremely rare anatomic variant. *Int J Anat Var* 2018; 11: 55-58.
41. Takanami I. Massive haemoptysis due to chronic pancreatitis: control with inferior phrenic artery embolization. *Eur J Cardiothorac Surg* 2000; 18: 120-122.