### Northwell Health<sup>™</sup>

#### **Journal Articles**

2014

# Squamous cell carcinoma of the tonsil managed by conventional surgery and postoperative radiation

R. Rahmati

S. Dogan

0. Pyke

F. Palmer

M. Awad

See next page for additional authors

Follow this and additional works at: https://academicworks.medicine.hofstra.edu/publications

Part of the Otolaryngology Commons

#### **Recommended Citation**

Rahmati R, Dogan S, Pyke O, Palmer F, Awad M, Lee N, Kraus D, Shah J, Patel S, Ganly I. Squamous cell carcinoma of the tonsil managed by conventional surgery and postoperative radiation. 2014 Jan 01; 37(6):Article 1212 [p.]. Available from: https://academicworks.medicine.hofstra.edu/publications/1212. Free full text article.

This Article is brought to you for free and open access by Donald and Barbara Zucker School of Medicine Academic Works. It has been accepted for inclusion in Journal Articles by an authorized administrator of Donald and Barbara Zucker School of Medicine Academic Works. For more information, please contact academicworks@hofstra.edu.

#### Authors

R. Rahmati, S. Dogan, O. Pyke, F. Palmer, M. Awad, N. Lee, D. Kraus, J. P. Shah, S. G. Patel, and I. Ganly



### **HHS Public Access**

Author manuscript *Head Neck*. Author manuscript; available in PMC 2016 August 08.

Published in final edited form as:

Head Neck. 2015 June ; 37(6): 800-807. doi:10.1002/hed.23679.

## Squamous cell carcinoma of the tonsil managed by conventional surgery and postoperative radiation

Rahmatullah Rahmati, MD<sup>1,4</sup>, Snjezana Dogan, MD<sup>2</sup>, Owen Pyke, BSc<sup>1,5</sup>, Frank Palmer, BA<sup>1</sup>, Mahmoud Awad<sup>1</sup>, Nancy Lee, MD<sup>3</sup>, Dennis H. Kraus, MD<sup>1,6</sup>, Jatin P. Shah, MD<sup>1</sup>, Snehal G. Patel, MD<sup>1</sup>, and Ian Ganly, MD, PhD<sup>1,\*</sup>

<sup>1</sup>Head and Neck Service, Department of Surgery, Memorial Sloan–Kettering Cancer Center, New York, New York

<sup>2</sup>Department of Pathology, Memorial Sloan–Kettering Cancer Center, New York, New York

<sup>3</sup>Department of Radiation Oncology, Memorial Sloan–Kettering Cancer Center, New York, New York

<sup>4</sup>Department of Otolaryngology–Head and Neck Surgery, Columbia University Medical Center, New York, New York

<sup>5</sup>State University of New York – Stony Brook, School of Medicine, Stony Brook, New York

<sup>6</sup>Head and Neck Institute, North Shore Health System, Great Neck, New York

#### Abstract

**Background**—The purpose of this study was to report the long-term outcome of patients with squamous cell cancer (SCC) of the tonsil managed by surgery followed by postoperative radiotherapy (PORT).

**Methods**—Eighty-eight patients treated between 1985 and 2005 were analyzed. Overall survival (OS), disease-specific survival (DSS), and recurrence-free survival (RFS) were determined by the Kaplan–Meier method. Factors predictive of outcome were determined by univariate and multivariate analysis.

**Results**—Forty-eight percent of patients had T3 to T4 disease and 75% had a positive neck. Fiveyear OS, DSS, and RFS were 66%, 82%, and 80%, respectively. The status of the neck was not predictive of outcome (DSS 80% for N0 vs 82% for N+; p = .97). Lymphovascular invasion was an independent predictor of OS, DSS, and RFS on multivariate analysis.

**Conclusion**—Lymphovascular invasion but not pathological stage of the neck is an independent predictor of outcome in patients with tonsillar SCC.

#### Keywords

tonsil; squamous cell carcinoma (SCC); prognostic factors; human papillomavirus (HPV); oropharynx; surgery

<sup>&</sup>lt;sup>\*</sup>**Corresponding author:** I. Ganly, Head and Neck Service, Department of Surgery, Memorial Sloan–Kettering Cancer Center, 1275 York Avenue, New York, NY 10021. ganlyi@mskcc.org.

#### INTRODUCTION

Over the past 20 years, the incidence of squamous cell carcinoma (SCC) of the oropharynx has increased.<sup>1</sup> This increase has been due to a change in etiology of oropharyngeal cancer from a smoking and alcohol-related disease to a disease caused by human papillomavirus (HPV).<sup>1–5</sup> It is now estimated that up to 70% of oropharyngeal cancers are due to HPV.<sup>2,3</sup> The majority of these patients with oropharyngeal SCC are young patients who are usually nonsmokers and nondrinkers.<sup>3,5,6</sup>

Before the development of organ-preservation protocols involving concurrent chemoradiation therapy, surgery followed by radiation therapy (RT) was the mainstay of treatment for patients with tonsillar SCC, with 5-year disease-specific survival (DSS) rates ranging from 61% to 75%.<sup>7–9</sup> Over the past 15 years, improvements in chemoradiation have resulted in excellent locoregional control rates and DSS rates that are comparable to outcome results reported for traditional surgery.<sup>10–13</sup> As a result, surgery for patients with advanced-stage tonsillar SCC is now rarely carried out. However, 3 observations have resulted in a renewed interest in the surgical management of tonsillar SCC. First, recent advances in robotic and transoral laser microsurgery have meant that some tonsil tumors previously requiring mandibulotomy and free flap surgery can now be treated surgically in a more minimally invasive fashion resulting in less morbidity for the patient.<sup>14</sup> Second, the short-term high-grade acute toxicity of chemoradiation, and the long-term sequelae with fibrosis and swallowing difficulties, have dampened the enthusiasm for concurrent chemoradiation. Finally, it is now widely accepted that patients with HPV-related tonsillar SCC have a superior outcome compared with patients with HPV-negative disease.<sup>13,15–17</sup>

There is now considerable interest in deintensifying chemoradiation treatments for patients with HPV-positive tonsillar SCC by using lower doses of radiation, smaller radiation fields, and using alternate chemotherapy agents. These deintensifying treatments may spare patients the acute and long-term toxicities associated with platinum-based chemoradiation therapy.<sup>18,19</sup> A phase 3 trial (Radiation Therapy Oncology Group [RTOG] 1016) randomizing patients to concurrent chemoradiation therapy with cisplatin versus cetuximab for the treatment of HPV-positive oropharyngeal cancer has recently been initiated.<sup>20</sup> An alternative approach to deintensifying treatment could be to select patients for minimally invasive transoral surgical techniques in conjunction with adjuvant postoperative radiotherapy (PORT). Therefore, the purpose of our study was to analyze our experience in the management of tonsillar cancer managed by conventional surgery and PORT and determine the impact of lymph node status, margin status, extracapsular spread (ECS), and HPV status on outcomes.

#### PATIENTS AND METHODS

After institutional review board approval, patients with tonsillar SCC were identified from an institutional database of oropharyngeal cancer treated at Memorial Sloan–Kettering Cancer Center between January 1985 and December 2005. Two hundred thirteen patients received primary treatment of which 105 had definitive surgery, 81 chemoradiation, 26 radiation alone, and 1 chemotherapy alone. Of the 105 patients treated with definitive

surgery, 13 patients had open neck biopsy for unknown primary, 2 patients had prior head and neck radiation, 1 patient had synchronous primaries, and 1 patient had received nonstandard treatment for tonsillar SCC. These patients were excluded, leaving 88 patients available for analysis. All patients were treated with surgery and PORT (1 patient did not have radiation). No patients had postoperative chemoradiation, as this was before the publications by Bernier et al.<sup>21</sup> and Cooper et al.<sup>22</sup> Details on patient, tumor, and treatment characteristics were recorded by retrospective review of patient charts. Pathological review was carried out by a pathologist specialized in head and neck pathology (S.D.). To assess HPV status of each tumor, we used p16 immunohistochemistry, which is now recognized as a surrogate marker for HPV.<sup>23</sup> Paraffin blocks were available on 66 patients. Fourmicrometer tumor sections were deparaffinized, and after heat-induced epitope retrieval, immunohistochemistry for p16<sup>INK4a</sup> was performed with the primary antibody dilution of 1:7 as per manufacturer's protocol (CINtec Histology Kit, catalog #9517, Roche mtm Laboratories AG, Heidelberg, Germany). Cases with nuclear and cytoplasmic immunolabeling in at least 70% of the tumor cells were considered positive for p16. Any association between survival outcome and p16 status was determined using the chi-square test.

Patient, tumor, and treatment characteristics are summarized in Table 1. Median age for the entire cohort was 55 years (range, 35–78 years) and 64 (73%) were men. Seventy-seven percent of patients were smokers and 70% alcohol drinkers. The p16 status was available in 66 patients with 48 p16-positive (73%) and 18 p16-negative (27%). Forty two patients (48%) had advanced T3/T4 tumors and 75% had a clinically positive neck. Surgical approach was transoral in 38%, whereas the remainder required an open approach. Mandibulotomy and composite resection was used in 56% and 44% of open approaches, respectively. All but 1 patient underwent neck dissection; with 51% receiving a modified comprehensive neck dissection, 33% radical neck dissection, and 16% selective neck dissection. Sixty-two percent of patients required reconstruction entailing a free flap (40%) or pectoralis major myocutaneous flap (20%).

PORT was delivered by conventional RT methods in 82 patients (93%) and by intensitymodulated radiation therapy (IMRT) in 5 patients (6%). Details regarding target delineation, dose specifications, and guidelines used at our center have been previously described in detail for both conventional RT<sup>24</sup> and IMRT approaches.<sup>25</sup> In brief, the median prescription dose delivered to the postoperative bed was 63 gray (Gy). If margins were positive, this dose was 66 Gy. The radiation dose to the positive neck was 63 Gy and to the contralateral negative neck it was 54 Gy. For IMRT patients, the high-risk clinical target volume included the preoperative gross disease and the postoperative tumor bed at the primary site, along with any nodal regions with disease involvement. The margin for high-risk clinical target volume was generally 0.5 cm.

Pathologic staging consisted mainly of T1/T2 tumors, 33% and 49%, respectively. Final pathology reports downstaged 10 cT2 and 20 cT3 tumors, as shown in Table 2. The majority of tumors were either moderately or poorly differentiated, 41% and 45%, respectively. Other important findings included the presence of close (defined as <5 mm) or positive resection margins in 49 patients (56%; 20 close and 29 positive), perineural invasion in 14% patients,

necrosis in 15% of patients, and lymphovascular invasion in 15% of patients. Seventy-eight percent of patients had a pathological positive neck with the majority containing N2 disease (64%). In patients with positive neck disease (68 of 88 patients), ECS was present in 41% of patients.

Overall survival (OS), DSS, and recurrence-free survival (RFS), were calculated using the Kaplan–Meier method. Patients lost to follow-up were censored from analysis at the last date of follow-up. Factors predictive of outcome were analyzed by univariate analysis using the log-rank test. Factors with a p value of < .05 on univariate analysis or deemed to be of clinical significance were then assessed by multivariate analysis using a Cox proportional hazards model. Statistical analysis was carried out using commercially available software (IBM SPSS for Windows, version 19.0; SPSS, Chicago, IL).

Because of the retrospective nature of the study, assessment of functional outcome of speech, airway, diet, and swallowing could not be accurately determined from chart review. We therefore used percutaneous endoscopic gastrostomy (PEG) tube dependency as a surrogate marker for swallowing dysfunction and tracheostomy dependency as a surrogate marker for airway dysfunction.

#### RESULTS

The median follow-up time was 74 months (range, 1–241 months). OS, DSS, and RFS at 5 years were 66%, 82%, and 80%, respectively (Figure 1). Seventeen patients had recurrence of which 7 were local alone, 2 locoregional, and 8 distant. There were no cases of isolated neck recurrence. The 5-year local RFS, regional RFS, locoregional RFS, and distant RFS were 89%, 98%, 88%, and 90%, respectively.

Age >60 years, female sex, clinical and pathological T classification, margin status, lymphovascular invasion (LVI), and p16 status were predictive of OS on univariate analysis. In a multivariate model of the 4 most significant variables (age, pT classification, margin status, and LVI), only LVI remained a significant independent predictor (Table 3). Patients with LVI were 2.4 times more likely to die compared with those without LVI (5-year OS 23% vs 73%; p = .04).

LVI and ECS were factors predictive of DSS on univariate analysis, whereas only LVI remained significant on multivariate analysis (Table 3). Patients with LVI were 6.9 times more likely to die compared to those without LVI (5-year DSS 43% vs 89%; p = .003; Figure 2).

Clinical T classification and LVI were factors predictive of RFS on univariate analysis. Once again, only LVI held significance on multivariate analysis (Table 3). Patients with LVI were 5.5 times more likely to have a recurrence compared to those without LVI (5-year RFS 37% vs 88%; p = .005).

An important observation was that 64% of patients had N2 disease, yet nodal status was not a predictor of DSS or RFS. The 5-year DSS for patients with pathological N0, N1, and N2

disease were 80%, 82%, and 83%, respectively. The 5-year RFS for patients with pathological N0, N1, and N2 disease were 75%, 81%, and 81%, respectively.

With regard to p16 status, patients who were p16-positive had superior OS and DSS compared with patients who were p16-negative (5-year OS 74% vs 47%; p = .04 and 5-year DSS 89% vs 66%; p = .08; Figure 3).

For functional outcome, 59 patients (67%) required tracheostomy at the time of initial surgery. However, only 1 patient (1.1%) had the tracheostomy still in place at 1 year after surgery (Table 4). PEG tube insertion was carried out in 27 patients (31%) either during or after primary surgical procedure. Of these, 11 patients (12%) were still PEG-dependent at 1 year, 8 (9%) were PEG-dependent at 2 years, and 5 (6%) were PEG-dependent at 5 years (Table 4).

#### DISCUSSION

In this study, we report outcome figures for patients with tonsillar SCC managed with conventional surgery and PORT. OS, DSS, and RFS in our study were excellent at 66%, 82%, and 80%, respectively. The 5-year local, regional, and locoregional controls rates were also excellent at 89%, 98%, and 88%, respectively. Table 5 is a summary of studies published in the literature evaluating tonsillar SCC managed by primary surgery, radiation, or both.<sup>7–10,12,16,17,26–34</sup> Some series have reported superior results, but these were primarily on patients with T1 and T2 primaries in which transoral tonsillectomies were carried out.<sup>22,23</sup> In comparison to these studies, 48% of our patients had T3/T4 tonsil tumors. More recently, a multicenter prospective study of 204 patients with oropharyngeal cancer treated with transoral laser microsurgery, reported a 3-year OS, DSS, and disease-free survival (DFS) of 86%, 88%, and 82%, respectively.<sup>16</sup> In a recent prospective study, Haughey et al<sup>17</sup> reported his personal experience of 171 patients with p16-positive oropharyngeal SCC treated with transoral laser microsurgery with 5-year OS, DSS, and DFS of 91%, 94%, 88%, respectively. These excellent survival outcomes coupled with the results reported in our study make a strong argument for primary surgical therapy for selected patients whose primary tumors are amenable to surgical resection by transoral endoscopic or robotic techniques. Our outcome results also compare favorably with nonsurgical series, in which survival figures for primary radiation range from 30% to 86%.<sup>7–9,29</sup> Recent articles from Memorial Sloan-Kettering Cancer Center<sup>10</sup> and MD Anderson Cancer Center<sup>35</sup> report their outcomes in treating oropharyngeal cancer with IMRT. Setton et al<sup>10</sup> reported on 442 patients with tonsillar (50%) and base of tongue (46%) cancer undergoing IMRT and concurrent chemotherapy (88%), achieving 3-year OS of 84.9%. Garden et al<sup>35</sup> reported on the outcomes of 776 patients with oropharyngeal cancer treated with IMRT at MD Anderson. In their cohort, 48% were tonsillar SCC and 54% received chemotherapy in either an induction or concurrent fashion. They too observed excellent outcomes with 5-year OS of 84%.

Our multivariate analysis demonstrated only LVI to be an independent predictor of survival. This would be in keeping with our observation that in over 50% of patients with recurrence, the site of recurrence was distant metastases rather than locoregional. The importance of LVI

in other tumor types (eg, breast, gastric, cervical, prostate, and bladder tumors) as a prognostic factor is well documented.<sup>36–41</sup> However, the significance of LVI in head and neck cancer is less well documented with some articles reporting it to be significant<sup>17,42</sup> and others not.<sup>28</sup> Interestingly, patients who were p16-negative were more likely to have LVI compared to p16-positive patients (27.8% vs 14.6%; p = .18). When LVI was stratified by p16 status, patients who had LVI had a statistically significant poorer DSS in both p16-positive (60% vs 94%; p = .022) and p16-negative tumors (30% vs 86%; p = .023). However, the outcome was most poor in patients with p16-negative LVI-positive tumors.

In our study, nodal involvement was not a significant predictor of survival. Nodal metastasis in head and neck cancer is generally associated with a 50% decrease in survival and numerous articles demonstrate its significance as a prognostic indicator in all sites of the head and neck.<sup>43–45</sup> It is possible that nodal metastases in tonsillar cancer are of less biological importance and there is evidence from other studies that support this.<sup>16,29,34</sup> The reason why nodal status is not significant on outcome in tonsillar cancer is an important observation, but the reason for this remains unclear. There are 2 possible explanations. First, tonsillar cancers are often "lymphoepithelioma like SCC" similar to nasopharyngeal cancer. These types of cancers are highly radiosensitive, and, thus, similar to nasopharynx, the status of lymph node metastases does not influence outcome.<sup>46–49</sup> The other possibility is that this may be an HPV-related phenomenon and that nodal metastases in HPV-related oropharyngeal cancers are of less biological significance. In the study by Haughev et al<sup>16</sup> in which nodal status was also reported not to be of significance for recurrence or survival outcome, 74% of patients were positive for HPV and 90% stained positive for p16. In our series, of 66 patients analyzed, p16 stained positive in 73% patients. In these patients, there was no significant difference in DSS in patients who were pN-positive compared to those who were pN0 (DSS: 91% vs 75%; p = .26). However, our analysis also showed that in patients with p16-negative tumors, nodal status was also not significant (DSS: 62% vs 75%; p = .51). This therefore suggests that positive lymph nodes in patients with tonsillar cancer does not confer a worse outcome irrespective of p16 status.

The relevance of ECS also requires some discussion. In our study, 41% of lymph nodes had ECS. None of these patients had postoperative chemoradiation as these patients were treated in an era before the RTOG and European Organization for Research and Treatment of Cancer publications by Bernier et al<sup>21</sup> and Cooper et al<sup>22</sup> that reported reduced locoregional recurrence with adjuvant chemoradiation. All patients, except 1, did receive PORT. Importantly, there were no cases of isolated neck recurrence and only 2 cases of neck recurrence in conjunction with local recurrence. ECS was also not significant on multivariate analysis, an observation recently reported by Haughey et al.<sup>16</sup> Again, this may be an HPVrelated phenomenon. To examine this further we assessed the impact of ECS on DSS by stratifying for p16 status. For patients who were p16-positive, ECS had no impact on DSS; the 10-year DSS for ECS-positive versus ECS-negative was 86% versus 92%, p = .65, respectively. In contrast, however, ECS had a significant negative impact in patients who were p16-negative; the 10-year DSS for ECS-positive versus ECS-negative was 31% versus 86%, p = .03, respectively. A similar finding was also observed when we assessed the impact of positive/close margins on DSS in patients who were p16-positive. Again, margin status was only of significance in patients who were p16-negative. In p16-positive patients, the 10-

year DSS for margin positive/close versus margin negative was 89% versus 87%, p = .83, respectively. In contrast, in patients who were p16-negative, the 10-year DSS for margin positive/close versus margin negative was 33% versus 86%, p = .07, respectively. However, it must be emphasized that our data are based upon retrospective data of a small series of patients in whom p16 status was only available on 66 patients. As such, the results have to be interpreted with some caution and require further validation on larger surgical series. It is possible that the observed lack of significance of nodal status, ECS, and margin status in patients who are p16-positive (HPV-positive) may indicate that this is a biologically less aggressive disease than p16-negative tonsillar SCC. The most important predictor of outcome in our analysis, LVI, was also less common in patients with p16-positive tumors indicating a possible association between LVI and p16 status. Our study, therefore, raises questions about whether or not there should be a new staging system for oropharyngeal cancer, with stratification based on p16 status. Indeed, the RTOG 0129 study reported by Ang et al<sup>13</sup> introduced a risk stratification system based on p16 status and smoking status. In this system, patients were classified as low risk when p16-positive and smoked <10 packyears, high risk if p16-negative and smoked >10 pack-years, and intermediate risk if p16positive/smoker >10 pack-years, or p16-negative/smoker <10 pack-years. This system showed that low risk patients had OS at 3 years over 85%, high risk 45%, and intermediate risk 65%. It is possible that this risk classification system may be introduced in the staging system for HPV (p16)-positive tonsillar cancer. The adequacy of the current staging system is further questioned by a recent 50-year retrospective analysis of 3891 patients with oropharyngeal SCC treated at the MDACC.<sup>50</sup> After determining a significant survival difference between patients treated before and after 1995, patients treated after 1995 with nodal disease had significantly better prognosis compared to those without. More specific to tonsillar SCC, an Australian multicenter analysis of 489 patients with tonsillar SCC found better outcomes in HPV-positive tumors with higher N classification, suggesting that the staging is modified by HPV status.<sup>51</sup>

Our study does have the limitation that it is retrospective and, therefore, susceptible to all the problems associated with retrospective data collection and analysis. Despite this, our data does show that primary surgery and PORT offers excellent survival outcomes that are comparable to results for RT alone and chemoradiation therapy. This data helps support the recent renewed interest in the treatment of tonsillar SCC in selected patients by transoral surgery with or without the use of new techniques, such as robotic and laser surgery and can be used as benchmark data against which the results of these techniques can be compared.

#### REFERENCES

- Shiboski CH, Schmidt BL, Jordan RC. Tongue and tonsil carcinoma: increasing trends in the U.S. population ages 20–44 years. Cancer. 2005; 103:1843–1849. [PubMed: 15772957]
- Kreimer AR, Clifford GM, Boyle P, Franceschi S. Human papillomavirus types in head and neck squamous cell carcinomas worldwide: a systematic review. Cancer Epidemiol Biomarkers Prev. 2005; 14:467–475. [PubMed: 15734974]
- Gillison ML, Koch WM, Capone RB, et al. Evidence for a causal association between human papillomavirus and a subset of head and neck cancers. J Natl Cancer Inst. 2000; 92:709–720. [PubMed: 10793107]

- Sturgis EM, Cinciripini PM. Trends in head and neck cancer incidence in relation to smoking prevalence: an emerging epidemic of human papillomavirus-associated cancers? Cancer. 2007; 110:1429–1435. [PubMed: 17724670]
- 5. D'Souza G, Kreimer AR, Viscidi R, et al. Case-control study of human papillomavirus and oropharyngeal cancer. N Engl J Med. 2007; 356:1944–1956. [PubMed: 17494927]
- 6. Goldenberg D, Begum S, Westra WH, et al. Cystic lymph node metastasis in patients with head and neck cancer: an HPV-associated phenomenon. Head Neck. 2008; 30:898–903. [PubMed: 18383529]
- Hicks WL Jr, Kuriakose MA, Loree TR, et al. Surgery versus radiation therapy as single-modality treatment of tonsillar fossa carcinoma: the Roswell Park Cancer Institute experience (1971–1991). Laryngoscope. 1998; 108:1014–1019. [PubMed: 9665249]
- Jaber JJ, Moreira J, Canar WJ, Bier–Laning CM. A 25-year analysis of veterans treated for tonsillar squamous cell carcinoma. Arch Otolaryngol Head Neck Surg. 2009; 135:1147–1153. [PubMed: 19917929]
- Poulsen M, Porceddu SV, Kingsley PA, Tripcony L, Coman W. Locally advanced tonsillar squamous cell carcinoma: treatment approach revisited. Laryngoscope. 2007; 117:45–50. [PubMed: 17202929]
- Setton J, Caria N, Romanyshyn J, et al. Intensity-modulated radiotherapy in the treatment of oropharyngeal cancer: an update of the Memorial Sloan–Kettering Cancer Center experience. Int J Radiat Oncol Biol Phys. 2012; 82:291–298. [PubMed: 21167652]
- Posner MR, Lorch JH, Goloubeva O, et al. Survival and human papillomavirus in oropharynx cancer in TAX 324: a subset analysis from an international phase III trial. Ann Oncol. 2011; 22:1071–1077. [PubMed: 21317223]
- Mendenhall WM, Amdur RJ, Morris CG, Kirwan JM, Li JG. Intensity-modulated radiotherapy for oropharyngeal squamous cell carcinoma. Laryngoscope. 2010; 120:2218–2222. [PubMed: 20938964]
- Ang KK, Harris J, Wheeler R, et al. Human papillomavirus and survival of patients with oropharyngeal cancer. N Engl J Med. 2010; 363:24–35. [PubMed: 20530316]
- Weinstein GS, O'Malley BW Jr, Snyder W, Sherman E, Quon H. Transoral robotic surgery: radical tonsillectomy. Arch Otolaryngol Head Neck Surg. 2007; 133:1220–1226. [PubMed: 18086963]
- Fakhry C, Gillison ML. Clinical implications of human papillomavirus in head and neck cancers. J Clin Oncol. 2006; 24:2606–2611. [PubMed: 16763272]
- Haughey BH, Hinni ML, Salassa JR, et al. Transoral laser microsurgery as primary treatment for advanced-stage oropharyngeal cancer: a United States multicenter study. Head Neck. 2011; 33:1683–1694. [PubMed: 21284056]
- Haughey BH, Sinha P. Prognostic factors and survival unique to surgically treated p16+ oropharyngeal cancer. Laryngoscope. 2012; 122(Suppl 2):S13–S33. [PubMed: 22926949]
- Trotti A, Bellm LA, Epstein JB, et al. Mucositis incidence, severity and associated outcomes in patients with head and neck cancer receiving radiotherapy with or without chemotherapy: a systematic literature review. Radiother Oncol. 2003; 66:253–262. [PubMed: 12742264]
- Murphy BA, Beaumont JL, Isitt J, et al. Mucositis-related morbidity and resource utilization in head and neck cancer patients receiving radiation therapy with or without chemotherapy. J Pain Symptom Manage. 2009; 38:522–532. [PubMed: 19608377]
- 20. RTOG 1016 trial. Available at: http://www.rtog.org/ClincalTrials/ProtocolTable/. Accessed May 15, 2013
- Bernier J, Domenge C, Ozsahin M, et al. Postoperative irradiation with or without concomitant chemotherapy for locally advanced head and neck cancer. N Engl J Med. 2004; 350:1945–1952. [PubMed: 15128894]
- Cooper JS, Pajak TF, Forastiere AA, et al. Postoperative concurrent radiotherapy and chemotherapy for high-risk squamous-cell carcinoma of the head and neck. N Engl J Med. 2004; 350:1937–1944. [PubMed: 15128893]
- El-Naggar AK, Westra WH. p16 expression as a surrogate marker for HPV-related oropharyngeal carcinoma: a guide for interpretative relevance and consistency. Head Neck. 2012; 34:459–461. [PubMed: 22180304]

- Zelefsky MJ, Harrison LB, Fass DE, et al. Postoperative radiotherapy for oral cavity cancers: impact of anatomic subsite on treatment outcome. Head Neck. 1990; 12:470–475. [PubMed: 2258285]
- 25. Gomez DR, Zhung JE, Gomez J, et al. Intensity-modulated radiotherapy in postoperative treatment of oral cavity cancers. Int J Radiat Oncol Biol Phys. 2009; 73:1096–1103. [PubMed: 18707827]
- Moore EJ, Henstrom DK, Olsen KD, Kasperbauer JL, McGree ME. Transoral resection of tonsillar squamous cell carcinoma. Laryngoscope. 2009; 119:508–515. [PubMed: 19235742]
- Yildirim G, Morrison WH, Rosenthal DI, et al. Outcomes of patients with tonsillar carcinoma treated with post-tonsillectomy radiation therapy. Head Neck. 2010; 32:473–480. [PubMed: 19691110]
- Chuang HC, Fang FM, Huang CC, et al. Clinical and pathological determinants in tonsillar cancer. Head Neck. 2011; 33:1703–1707. [PubMed: 21284053]
- Mendenhall WM, Amdur RJ, Stringer SP, Villaret DB, Cassisi NJ. Radiation therapy for squamous cell carcinoma of the tonsillar region: a preferred alternative to surgery? J Clin Oncol. 2000; 18:2219–2225. [PubMed: 10829041]
- 30. Denis F, Garaud P, Bardet E, et al. Final results of the 94-01 French Head and Neck Oncology and Radiotherapy Group randomized trial comparing radiotherapy alone with concomitant radiochemotherapy in advanced-stage oropharynx carcinoma. J Clin Oncol. 2004; 22:69–76. [PubMed: 14657228]
- Perez CA, Patel MM, Chao KS, et al. Carcinoma of the tonsillar fossa: prognostic factors and longterm therapy outcome. Int J Radiat Oncol Biol Phys. 1998; 42:1077–1084. [PubMed: 9869232]
- Shirazi HA, Sivanandan R, Goode R, et al. Advanced-staged tonsillar squamous carcinoma: organ preservation versus surgical management of the primary site. Head Neck. 2006; 28:587–594. [PubMed: 16475199]
- Fein DA, Lee WR, Amos WR, et al. Oropharyngeal carcinoma treated with radiotherapy: a 30-year experience. Int J Radiat Oncol Biol Phys. 1996; 34:289–296. [PubMed: 8567328]
- Moncrieff M, Sandilla J, Clark J, et al. Outcomes of primary surgical treatment of T1 and T2 carcinomas of the oropharynx. Laryngoscope. 2009; 119:307–311. [PubMed: 19172611]
- Garden AS, Dong L, Morrison WH, et al. Patterns of disease recurrence following treatment of oropharyngeal cancer with intensity modulated radiation therapy. Int J Radiat Oncol Biol Phys. 2013; 85:941–947. [PubMed: 22975604]
- Dicken BJ, Graham K, Hamilton SM, et al. Lymphovascular invasion is associated with poor survival in gastric cancer: an application of gene-expression and tissue array techniques. Ann Surg. 2006; 243:64–73. [PubMed: 16371738]
- Schoppmann SF, Bayer G, Aumayr K, et al. Prognostic value of lymphangiogenesis and lymphovascular invasion in invasive breast cancer. Ann Surg. 2004; 240:306–312. [PubMed: 15273556]
- 38. Sakuragi N, Takeda N, Hareyama H, et al. A multivariate analysis of blood vessel and lymph vessel invasion as predictors of ovarian and lymph node metastases in patients with cervical carcinoma. Cancer. 2000; 88:2578–2583. [PubMed: 10861436]
- Shariat SF, Khoddami SM, Saboorian H, et al. Lymphovascular invasion is a pathological feature of biologically aggressive disease in patients treated with radical prostatectomy. J Urol. 2004; 171:1122–1127. [PubMed: 14767284]
- 40. Kikuchi E, Horiguchi Y, Nakashima J, et al. Lymphovascular invasion independently predicts increased disease specific survival in patients with transitional cell carcinoma of the upper urinary tract. J Urol. 2005; 174:2120–2123. discussion 2124. [PubMed: 16280740]
- 41. Lotan Y, Gupta A, Shariat SF, et al. Lymphovascular invasion is independently associated with overall survival, cause-specific survival, and local and distant recurrence in patients with negative lymph nodes at radical cystectomy. J Clin Oncol. 2005; 23:6533–6539. [PubMed: 16116151]
- Goldson TM, Han Y, Knight KB, Weiss HL, Resto VA. Clinicopathological predictors of lymphatic metastasis in HNSCC: implications for molecular mechanisms of metastatic disease. J Exp Ther Oncol. 2010; 8:211–221. [PubMed: 20734920]
- Shah JP. Cervical lymph node metastases diagnostic, therapeutic, and prognostic implications. Oncology (Williston Park). 1990; 4:61–69. discussion 72, 76. [PubMed: 2149826]

- 44. Leemans CR, Tiwari R, Nauta JJ, van der Waal I, Snow GB. Recurrence at the primary site in head and neck cancer and the significance of neck lymph node metastases as a prognostic factor. Cancer. 1994; 73:187–190. [PubMed: 8275423]
- 45. Mamelle G, Pampurik J, Luboinski B, Lancar R, Lusinchi A, Bosq J. Lymph node prognostic factors in head and neck squamous cell carcinomas. Am J Surg. 1994; 168:494–498. [PubMed: 7977983]
- 46. Ewing J. Lymphoepithelioma. Am J Pathol. 1929; 5:99-108. [PubMed: 19969843]
- 47. Cutler M. Radiosensitive intra-oral tumors: a clinical study. Arch Surg. 1929; 18:2303–2323.
- 48. Fitzhugh WM. Lymphoepithelioma (Schmincke Tumor). Arch Otolaryngol. 1938; 28:376–387.
- 49. Dubey P, Ha CS, Ang KK, et al. Nonnasopharyngeal lymphoepithelioma of the head and neck. Cancer. 1998; 82:1556–1562. [PubMed: 9554534]
- 50. Dahlstrom KR, Calzada G, Hanby JD, et al. An evolution in demographics, treatment, and outcomes of oropharyngeal cancer at a major cancer center: a staging system in need of repair. Cancer. 2013; 119:81–89. [PubMed: 22736261]
- 51. Hong AM, Martin A, Chatfield M, et al. Human papillomavirus, smoking status and outcomes in tonsillar squamous cell carcinoma. Int J Cancer. 2013; 132:2748–2754. [PubMed: 23180456]

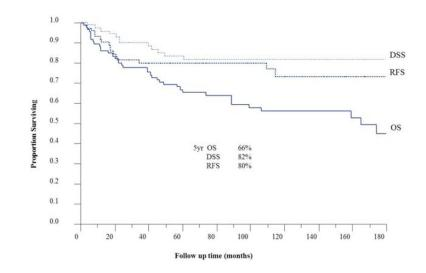

#### FIGURE 1.

Overall, disease-specific, and recurrence-free survival in patients with squamous cell carcinoma (SCC) of the tonsil managed by surgery with postoperative radiotherapy (PORT). [Color figure can be viewed in the online issue, which is available at wileyonlinelibrary.com.]

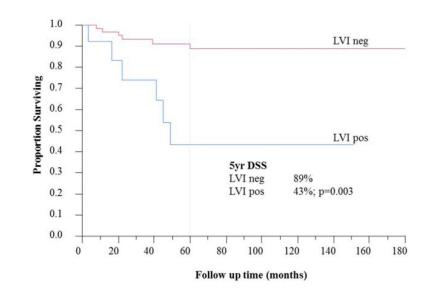

#### FIGURE 2.

Disease-specific survival stratified by lymphovascular invasion. [Color figure can be viewed in the online issue, which is available at wileyonlinelibrary.com.]

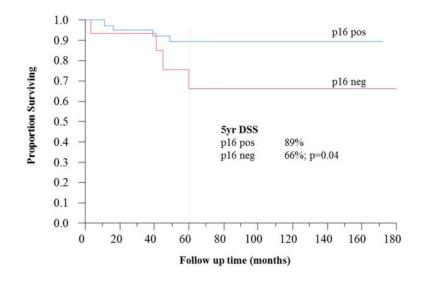

#### FIGURE 3.

Disease-specific survival stratified by p16 status. [Color figure can be viewed in the online issue, which is available at wileyonlinelibrary.com.]

Clinical, pathologic, and treatment characteristics.

Clinical charact	eristics	Pathologic cha	racteristics	Treatment character	istics
Baseline characteristics	No. of patients (%)	Baseline characteristics	No. of patients (%)	Baseline characteristics	No. of patients (%
Sex		pT classification		Primary surgery	
Male	64 (73)	pT1	28 (32)	S only	1 (1)
Female	24 (27)	pT2	38 (43)	S + PORT	87 (99)
Age, y		pT3	5 (6)	Neck dissection	
<60	64 (73)	pT4	17 (19)	Yes	87 (99)
>60	24 (27)	pN classification		Selective neck dissection	14 (16)
Smoking status		pN0	20 (23)	Modified neck dissection	44 (51)
Yes	68 (77)	pN1	12 (14)	Radical neck dissection	29 (33)
No	14 (16)	pN2a	9 (10)	No	1 (1)
Unknown	6 (7)	pN2b	46 (53)	Approach	
Alcohol status		pN2c	1 (1)	Transoral	33 (38)
Yes	62 (70)	p Overall stage		Open	55 (62)
No	18 (20)	Ι	4 (5)	Mandibulotomy	31 (56)
Unknown	8 (10)	II	11 (12)	Composite resection (mandibulectomy)	24 (44)
Clinical T classification		III	12 (14)	Reconstruction	
cT1	18 (20)	IV	61 (69)	Yes	55 (62)
cT2	28 (32)	Margins		Primary	22 (40)
cT3	28 (32)	Negative	33 (38)	PMMF	11 (20)
cT4	14 (16)	Positive/close	49 (56)	Free flap	22 (40)
Clinical N classification		Unknown	6 (7)	No	33 (38)
cN0	23 (26)	LVI			
cN1	23 (26)	Yes	13 (15)	PORT	
cN2a	15 (17)	No	75 (85)	Conventional	82 (93)
cN2b	22 (25)	Necrosis		IMRT	5 (6)
cN2c	3 (3)	Yes	13 (15)	None	1 (1)
cN3	2 (2)	No	75 (85)		
		PNI			
		Yes	12 (14)		
		No	76 (86)		
		ECS			
		Yes	28 (41)		
		No	40 (59)		

Abbreviations: S, surgery; PORT, postoperative radiotherapy; PMMF, pectoralis major myocutaneous flap; LVI, lymphovascular invasion; IMRT, intensity-modulated radiation therapy; PNI, perineural invasion; ECS, extracapsular spread.

Correlation between clinical T classification and pathologic T classification.

	No. of	patients T classi		ıologic
Clinical T classification	pT1	pT2	pT3	pT4
cT1	15	3	-	_
cT2	10	17	-	1
cT3	3	17	5	1
cT4	-	1	-	15

Factors predictive of overall, disease-specific, and recurrence-free survival.

			SO				DSS				RFS	
	Univariate analysis	riate ysis	Multivariate analysis	nalysis	Univariate analysis	iate sis	Multivariate analysis	malysis	Univariate analysis	iate sis	Multivariate analysis	analysis
Variables	5-y OS (%)	<i>p</i> value	RR (95) CI)	<i>p</i> value	5-y DSS (%)	<i>p</i> value	RR (95) CI)	<i>p</i> value	5-y RFS (%)	<i>p</i> value	RR (95) CI)	<i>p</i> value
Age, y												
<60	76		Referent		88				85			
>60	39	.000	$1.8\ (0.8-3.8)$	.15	60	.056	I		67	.07	I	
Sex												
Male	72				86				71			
Female	49	.04	I		69	.065	I		83	.52	I	
Smoking												
Never	69				83				83			
Ever	65	.73	I		84	.25	I		82	.63	I	
Alcohol												
Never	88				100				100			
Ever	58	.15	I		LL	.12	I		75	.15	I	
Clinical T classification												
cT1	76				100				100			
cT2	78				83				83			
cT3	59				75				68			
cT4	38	.02	I		58	.108	I		99	.05	I	
Clinical N classification												
cN0	61				77				78			
cN1	60				75				72			
cN2	70				87				85			
cN3	0	.54	I		100	.62	I		100	.78	I	
Pathologic T classification												
pT1	81		Referent		92		I		88			

Author N	
Manuscript	

Author Manuscript

Author	
Manuscript	

			SO				DSS				RFS	
	Univariate analysis	rriate ysis	Multivariate analysis	nalysis	Univariate analysis	riate sis	Multivariate analysis	nalysis	Univariate analysis	riate sis	Multivariate analysis	nalysis
Variables	5-y OS (%)	<i>p</i> value	RR (95) CI)	<i>p</i> value	5-y DSS (%)	<i>p</i> value	RR (95) CI)	<i>p</i> value	5-y RFS (%)	p value	RR (95) CI)	<i>p</i> value
pT2	70		1.5 (0.6–3.5)	4.	78				62			
pT3	40		3.2 (0.8–12.9)	60.	50				50			
pT4	37	.006	2.5 (0.9–6.8)	.07	69	.36	I		75		.13	I
Pathologic N classification												
pN0	60				80				75			
pN1	73				82				81			
pN2	99	.93	I		83	.822	I		81	8.	I	
Grade												
Well differentiated	67				100				100			
Moderately differentiated	57				81				62			
Poorly differentiated	74	.88	I		84	.46	I		82	.86	I	
Margin status												
Negative	78		Referent		89				83			
Close/positive	52	.01	1.5 (0.7–3.2)	.27	72	.07	I		74	.32	I	
Necrosis												
Present	62				72				75			
Absent	66	.76	I		83	.42	I		81	.08	I	
LVI												
Present	23		2.4 (1–5.4)	.04	43		6.9 (1.9–25.3)	.003	37		5.5 (1.9–16.1)	.002
Absent	73	.000	Referent		89	.0001	Referent		88	.0001	Referent	
INI												
Present	50				71				83		1.5 (0.5-4.7)	.46
Absent	68	.22	I		83	.25	I		83	.07	Referent	
ECS ( <i>n</i> 5 68)												
Positive	51				69		2.7 (0.7–11.2)	.16	71			
Negative	79	5	I		93	.03	Referent		06	.15	I	
ECS, all												

Head Neck. Author manuscript; available in PMC 2016 August 08.

.

-
_
<u> </u>
<b>+</b>
_
-
$\mathbf{c}$
$\sim$
<
5
0
a
ar
a
a
anu
anu
anu
anus
anu
anusc
anus
anusc
anuscri
anusc
anuscri
anuscri

Author Manuscript

			SO			-	DSS				RFS	
	Univariate analysis	ıriate ysis	Multivariate analysis	analysis	Univariate analysis	iate sis	Multivariate analysis	analysis	Univariate analysis	iate sis	Multivariate analysis	analysis
Variables	5-y OS (%)	<i>p</i> value	RR (95) CI)	p value	5-y DSS (%)	<i>p</i> value	RR (95) CI)	p value	5-y RFS (%)	<i>p</i> value	RR (95) CI)	<i>p</i> value
Positive	51				68				71			
Negative	72	ç.	I		88	.05	I		85	.28	I	
p16 status												
Positive	74				89				87			
Negative	47	.04	I		99	.08			73	.48		

al invasion; ECS,

The figures in bold indicate statistical significance.

Tracheostomy and percutaneous endoscopic gastrostomy tube dependence.

Tracheostomy	y tube deper	dence	PEG	dependence	
Duration	No. of patients	%	Duration	No. of patients	%
2 wk	30	50.8	4 mo	7	25.9
2–6 wk	23	39.1	4 mo – 1 y	8	29.6
6 wk – 4 mo	3	5.1	1–2 y	3	11.1
4 mo – 1 y	1	1.7	2–5 у	3	11.1
>1 y	1	1.7	>5 y	5	18.5
Unknown	1	1.7	Unknown	1	3.7
Total	59	100	Total	27	100

Abbreviation: PEG, percutaneous endoscopic gastrostomy.

Author	Year	Treatment	No. of patients	Site	5-y OS %	5-y DSS %	5-y RFS %	Nodal status	LVI	HPV
Current study	2012	Surgery	88	Tonsil	99	82	80	NS	s	s
Moore <sup>26</sup>	2009	Surgery	102	Tonsil	85	94	I	I	I	I
Yildirim <sup>27</sup>	2010	Surgery	120	Tonsil	86	I	92	I	I	I
Chuang <sup>28</sup>	2011	Surgery	86	Tonsil	I	I	I	S for DSS	NS	NS
Hicks <sup>7</sup>	1998	Surgery vs nonsurgical	90	Tonsil	I	61/37	I	I	I	I
Perez <sup>31</sup>	1998	Surgery vs nonsurgical	384	Tonsil	NS	I	I	S for DFS	I	I
Poulsen <sup>9</sup>	2007	Surgery vs nonsurgical	146	Tonsil	65/41	75/56 (NS)	I	NS	I	T
Shirazi <sup>32</sup>	2006	Surgery vs nonsurgical	74	Tonsil	71/48 (NS)	I	I	S	I	T
Jaber <sup>8</sup>	2009	Surgery vs nonsurgical	141	Tonsil	45/23	67/30	I	NR	I	I
Mendenhall <sup>29</sup>	2000	RT	400	Tonsil	49	70	I	NS	I	I
Setton <sup>10</sup>	2012	CRT	221	ОР	86	I	I	S for OS	Ι	I
Denis <sup>30</sup>	2004	RT vs CRT	226	OP	22	27	I	NR	Ι	Ι
Mendenhall <sup>29</sup>	2010	RT	130	ОР	76	85	I	NR	Ι	I
Fein <sup>33</sup>	1996	RT	490	OP	44	TT	I	NR	I	I
Moncrieff <sup>34</sup>	2009	Surgery	92	OP	I	83	I	NS	I	I
Haughey <sup>16</sup>	2011	Surgery	204	OP	78	84	74	NS	I	$\mathbf{s}$
Haughey <sup>17</sup>	2012	Surgery	171	OP	91	94	I	NS	s	s

Tonsil and oropharyngeal squamous cell carcinoma survival outcomes and prognostic factors.

Author Manuscript

Author Manuscript

Author Manuscript