SHORT REPORT



Check for updates

Identification of bi-allelic *LFNG* variants in three patients and further clinical and molecular refinement of spondylocostal dysostosis 3

Correspondence

Edoardo Errichiello, Unit of Medical Genetics, Department of Molecular Medicine, University of Pavia, Via Forlanini 14, 27100, Pavia, Italy. Email: edoardo.errichiello@unipv.it

Funding information

Fondazione Cassa di Risparmio di Reggio Emilia Pietro Manodori; Italian Ministry of Health-Ricerca Corrente 2022

Abstract

Spondylocostal dysostosis (SCD), a condition characterized by multiple segmentation defects of the vertebrae and rib malformations, is caused by bi-allelic variants in one of the genes involved in the Notch signaling pathway that tunes the "segmentation clock" of somitogenesis: *DLL3*, *HES7*, *LFNG*, *MESP2*, *RIPPLY2*, and *TBX6*. To date, seven individuals with *LFNG* variants have been reported in the literature. In this study we describe two newborns and one fetus with SCD, who were found by triobased exome sequencing (trio-ES) to carry homozygous (c.822-5C>T) or compound heterozygous (c.[863dup];[1063G>A]) and (c.[521G>T];[890T>G]) variants in *LFNG*. Notably, the c.822-5C>T change, affecting the polypyrimidine tract of intron 5, is the first non-coding variant reported in *LFNG*. This study further refines the clinical and molecular features of spondylocostal dysostosis 3 and adds to the numerous

This is an open access article under the terms of the Creative Commons Attribution-NonCommercial-NoDerivs License, which permits use and distribution in any medium, provided the original work is properly cited, the use is non-commercial and no modifications or adaptations are made.

© 2023 The Authors. Clinical Genetics published by John Wiley & Sons Ltd.

Clinical Genetics. 2023;1–8. wileyonlinelibrary.com/journal/cge

¹Medical Genetics Unit, Department of Molecular Medicine, University of Pavia, Pavia, Italy

²Medical Genetics Unit, Fondazione IRCCS Ca' Granda Ospedale Maggiore Policlinico, Milan, Italy

³Prenatal Diagnosis Unit, Department of Obstetrics and Gynaecology, ASST Spedali Civili, Brescia, Italy

⁴Division of Nephrology and Dialysis, Department of Medical and Surgical Specialties, Radiological Sciences, and Public Health, University of Brescia and ASST-Spedali Civili of Brescia, Brescia, Italy

⁵Medical Genetics Unit, Azienda USL-IRCCS di Reggio Emilia, Reggio Emilia, Italy

⁶Obstetrics and Gynecology Unit, IRCCS Istituto Giannina Gaslini, Genoa, Italy

⁷Neonatal Intensive Care Unit, Fondazione Poliambulanza, Brescia, Italy

⁸Institute of Molecular Genetics Luigi Luca Cavalli-Sforza, National Research Council, Pavia, Italy

⁹Children Rehabilitation Unit, Azienda USL-IRCCS di Reggio Emilia, Reggio Emilia, Italy

¹⁰Translational Cytogenomics Research Unit, Bambino Gesù Children's Hospital IRCCS, Rome, Italy

¹¹Neurogenetics Research Center, IRCCS Mondino Foundation, Pavia, Italy

¹²Division of Genetic Medicine, Lausanne University Hospital and University of Lausanne, Lausanne, Switzerland

investigations supporting the usefulness of trio-ES approach in prenatal and neonatal settings.

KEYWORDS

exome sequencing, *LFNG*, neonatal, notch signaling pathway, prenatal, respiratory distress, splicing, spondylocostal dysostosis

1 | INTRODUCTION

Spondylocostal dysostosis (SCD), a condition characterized by multiple segmentation defects of the vertebrae (SDV) and rib malformations, is caused by bi-allelic variants in one of the genes involved in the Notch signaling pathway, which tunes the "segmentation clock" of somitogenesis: *DLL3*, *HES7*, *LFNG*, *MESP2*, *RIPPLY2*, and *TBX6*. Molecular defects in these genes are found in 20%–25% of SCD individuals, with *DLL3* representing the major causative gene. ^{2,3} Unfortunately, most of the individuals with a clinical diagnosis of SCD remain without molecular confirmation, suggesting further genetic heterogeneity.

Due to the limited number of reported SCD cases, a precise genotype-phenotype correlation is lacking. In a study of 73 individuals with SDV, the two *LFNG*-mutated individuals presented a more severe phenotype, resulting in angulated vertebral bodies and remarkable shortening of the spine.² In the literature, only seven individuals with *LFNG* variants have been documented so far.^{2–8} We describe five unreported *LFNG* variants (one homozygous and four compound heterozygous) that were identified in diagnostic settings by trio-based exome sequencing (ES) in two newborns and one fetus with definitive diagnosis of SCD type 3 (SCDO3 [MIM: 609813]).

2 | CLINICAL PHENOTYPES

Genotypic and clinical phenotypic data from individuals with LFNG variants were recruited through a collaborative network. All individuals were carefully evaluated by a multidisciplinary team of gynecologists, neonatologists, pediatricians, and clinical geneticists of their respective referral center. Clinical information related to prenatal and postnatal growth parameters, dysmorphology, neurodevelopment, skeletal development, cardiac and respiratory functions, and recurrent infections were collected. Written informed consent for diagnostic genetic testing and publication of the clinical information was obtained from the parents of each research subject according to the Declaration of Helsinki.

The age of individuals included in this study, all females, ranged from 1 month to 5 years (Table 1). One individual (proband 3) was born to first-degree Moroccan consanguineous parents. Skeletal anomalies, including hemivertebrae and rib fusion, were detectable already in the prenatal period (Table 1 and Figure 1A–D). After birth, all individuals were admitted to the neonatal intensive care unit

(NICU) because of respiratory distress, which was lethal in one case (proband 1). More clinical details are available in the Supporting Information.

3 | GENETICS FINDINGS

Karyotyping and array-CGH were normal in all probands, whereas trio-ES identified *LFNG* bi-allelic variants in all of them. No other potentially relevant variants were identified, especially in genes related to abnormality of the skeletal system/skeletal dysplasia in the Human Phenotype Ontology (HPO) (HP:0000924; HP:0002652) and PanelApp (Skeletal dysplasia, v3.11).

Compound heterozygous variants were detected in probands 1 and 2: c.[863dup];[1063G>A], p.[(Asp289*)];[(Asp355Asn)] and c.[521G>T]; [890T>G], p.[Arg174Leu];[Val297Gly], respectively (Figure 1A, Family 1 and Family 2). According to the ACMG/AMP and ACGS guidelines for the interpretation of sequence variants.^{9,10} the c.863dup nonsense variant, inherited from the mother of the proband 1, was classified as pathogenic, whereas the paternally inherited c.1063G>A missense substitution as variant of uncertain significance (VUS). According to the GnomAD v3.1.2 database (https://gnomad.broadinstitute.org/), the first variant is unreported, while the latter is extremely rare also in datasets (https://bravo.sph.umich.edu/freeze8/ TOPMed/BRAVO hg38/) and considered damaging by several in silico predictors (Table 1). In the proband 2, the c.521G>T change, inherited from the father, is extremely rare in GnomAD v3.1.2 while the maternally inherited c.890T>G substitution is absent in GnomAD v3.1.2 and TOPMed/ BRAVO. Both variants are classified as VUS and considered damaging by several in silico predictors (Table 1).

In the proband 3, ES on chorionic villi identified a homozygous intronic variant located five nucleotides upstream of the splice acceptor site of the *LFNG* exon 6: c.822-5C>T (Figure 1A, Family 3). The variant, which is present in both parents in the heterozygous state (DNA from the healthy sibling was not available for testing), has an extremely low frequency in GnomAD v3.1.2 and TOPMed/BRAVO, where no homozygotes are reported, while it is absent in the "al mena" database (https://clingen.igib.res.in/almena/), the largest genome repository in the Middle Eastern and North African (MENA) region, as well as in the GME (Greater Middle East) Variome Project (http://igm.ucsd.edu/gme/) and our in-house database of ~6000 samples. The c.822-5C>T variant was classified as VUS. This nucleotide change affects the polypyrimidine motif, which is necessary for splicing processes. 11 Computational tools predicted no (or eventually

(Continues)

 TABLE 1
 List of reported biallelic variants of LFNG in individuals with SCD3

				Clinical phenotype		Variant			
Reference (PMID)	Age	Sex	Origin	Skeletal features	Other features	LFNG variant*	Zygosity** GnomAD v3.1.2		Bravo/TopMed Affected domain
Sparrow et al ⁴ (PMID: 16385447)	n.a.	Σ	Lebanon	Severe vertebral segmentation anomalies Nonprogressive scoliosis of cervical and thoracic spine, severe foreshortening of the spine, "pebble beach" sign	Long and slender fingers, camptodactyly	c.564C>A p.(Phe188Leu) (exon 3)	Hom .	•	Fringe
Lefebvre et al² (PMID: 29459493)	n.a.	r. a.	Caucasian	Caucasian Multiple segmentation defects of the vertebrae Angulated vertebral bodies Severe shortening of the spine		c.583T>C p.(Trp195Arg) (exon 4) c.842C>A p.(Thr281Lys) (exon 6)	Comp.het -		Fringe Fringe
Lefebvre et al ² (PMID: 29459493)	n.a.	n.a.	Caucasian	n.a. Caucasian Multiple segmentation defects of the vertebrae Angulated vertebral bodies Severe shortening of the spine		c.44dupG p. (Ala16Argfs*135) (exon 1)	Hom .	•	Transmembrane helical
Maddirevula et al ⁵ (PMID: 29620724) Shamseldin et al ⁶ (PMID: 34645488)	Newborn	ш	Arab	Multiple hemivertebrae and butterfly vertebrae at the upper dorsal and lumbar spine (8 pairs of ribs) Reduced number of the vertebral bodies at lumbar and sacral spine Significant shortening of the vertebral column Asymmetry of the thoracic cage and mild enlargement of the iliac wings Widening of the atlantoaxial distance		c.761C>T p.(Thr254Met) (exon 5)	- Mom		Fringe
Takeda et al ³ (PMID: 30196550)	16 y	Σ	Japan	Severe scoliosis Multiple vertebral and rib malformations (hemivertebrae, block and butterfly vertebrae, fused and hypoplastic ribs)	Short stature (-2.1 SD)	c.467T>G p.(Leu156Arg) (exon 2) c.856C>T p.(Arg286Trp) (exon 6)	Comp.het - 1/152190 (no hom)	4/250394 (no hom)	Fringe Fringe
Otomo et al ⁸ (PMID: 30531807)	E 6	Σ	Japan	Multiple vertebral anomalies (rib fusion, "pebble beach" appearance of the vertebral bodies) Malalignment (kyphosis) and hypoplastic odontoid process	Short stature (-2.5 SD) Inguinal herniation	c.372delG p. (Lys124Asnfs*21) (exon 1) c.601G>A p.(Asp201Asn) (exon 4)	Comp.het -	1/248830 (no hom)	Fringe

4 WILEY- GENETICS

			Clinical phenotype		Variant				
Schuhmann et al ⁷ (PMID: 33728 <i>697</i>)	17 y	e. U	Severe segmentation defects of vertebrae of thoracic and lumbar spine (hemivertebrae, butterfly vertebrae) Severe kyphoscoliosis with dysplastic spine and rib anomalies (rib fusion, rib aplasia/dysplasia)	Ectopic kidney Uterine dysgenesis Mayer- Rokitansky- Küster-Hauser syndrome Absence epilepsy Inner ear deafness	c.446C>T p.(Thr149lle) (exon 2)	Ном		Fringe	
Current study (Proband 1)	1 E	F Algeria	a Rib fusion, vertebral schisis, hemivertebrae Kyphoscoliosis Thoracic dysplasia Hypoplastic coccyx	Polyhydramnios Bradycardia Respiratory distress Generalized hypotonia	c.863dupC p.(Asp289Ter) Comp.het (exon 6) c.1063G>A p. (Asp355Asn) (exon 7)	Comp.het	- 7/279880 (no hom) 1/125568 (no hom)	Fringe 88 Fringe m)	
Current study (Proband 2)	> m	F Italy	Hemivertebrae, vertebral fusion Reduced number of ribs (9 pairs) "Pebble beach" sign with irregular and slightly rounded vertebral bodies Scoliosis Bilateral knee valgus	Short stature (-2.62 SD) Bradycardia Respiratory distress Gastroesophageal reflux Unilateral hearing loss Joint laxity	c.521G>T p.(Arg174Leu) (exon 3) c.890T>G p.(Val297Gly) (exon 6)	Comp.het	1/152244 - (no hom)	Fringe Fringe	
Current study (Proband 3)	> 'C	Могоссо	cco Spinal dysraphism / severe shortening of the spine Multiple vertebral anomalies (hemivertebrae, butterfly vertebrae), rib fusion Hypoplastic coccyx Short neck Pectus carinatum	Short stature Low weight Respiratory distress Diaphragmatic hernia Long slender fingers	c.822-5C>T (intron 5)	Hom	4/152208 (no hom) 5/125568 (no hom)	& (E	
Pathogenicity prediction****	****uo								

Pathogenicity prediction****								
ACMG classification***	ClinVar HGMD	DANN	SIFT	PROVEAN	Mutation Taster	CADD score	GERP score	PhyloP100 score
Pathogenic (PS1, PM2, PP3)	Pathogenic (#6999) CM060049	Damaging	Damaging	Damaging	Disease causing	31	4.9290	3.7379
"Tepid" VUS (PM2, PP3)	- CM189327	Damaging	Damaging	Damaging	Damaging	31	5.32	5.7989
"Tepid" VUS (PM2, PP3)	- CM189328	Damaging	Damaging	Damaging	Disease causing	25	4.6999	7.3959
Likely pathogenic (PVS1, PM2)	- C1189329						3.2699	

_
0
(ī)
⋾
=
.=
ᆂ
_
0
റ്
=
₽
-
E 1
LE 1
LE 1
BLE 1
BLE 1
ABLE 1
FABLE 1
ABLE

Pathogenicity prediction****								
"Tepid" VUS (PM2, PP3)	- CM1821694	Damaging	Damaging	Damaging	Disease causing	33	5.3099	7.19
"Tepid" VUS (PM2, PP3)	- CM1812798	Damaging	Damaging	Damaging	Disease causing	25.7	4.8299	7.0209
"Tepid" VUS (PM2, PP3)	- CM1812799	Damaging	Damaging	Damaging	Disease causing	28.7	4.6999	5.5339
Pathogenic (PVS1, PS3, PM2)	Pathogenic (#619140) CD193731						4.19	
Likely pathogenic (PS3, PM2 PM3, PP3)	Pathogenic (#619139) CM193732	Damaging	Damaging	Damaging	Disease causing	29.9	5.32	9.394
"Tepid" VUS (PM2, PP3)	- CM2111403	Damaging	Damaging	Damaging	Disease causing	24.2	4.8299	6.761
Pathogenic (PVS1, PM2)							4.6999	
"Hot" VUS (PM2, PM3, PP3)		Damaging	Damaging	Damaging	Disease causing	26.9	4.46	9.2799
"Tepid" VUS (PM2, PP3)		Damaging	Damaging	Damaging	Disease causing	31	5.1799	9.198
"Tepid" VUS (PM2, PP3)		Damaging	Damaging	Damaging	Disease causing	29.2	4.6999	7.5
"Tepid" VUS (PM2, PP3)	- CS2010966	Tolerated			Disease causing	0.455	6.46	4.46

^aTranscript reference sequence: NM_001040167.2; Protein: NP_001035257.1.

 $^{^{}b}$ "Hom" = Homozygous, "Comp.het" = Compound heterozygous.

^cACMG classification according to Richards et al⁹ and Ellard et al.¹⁰.

 $^{^{}m d}$ CADD: 0–50 (threshold of deleteriousness >20), GERP: -12.3 to 6.17, PhyloP: -20.0 to 10.003.

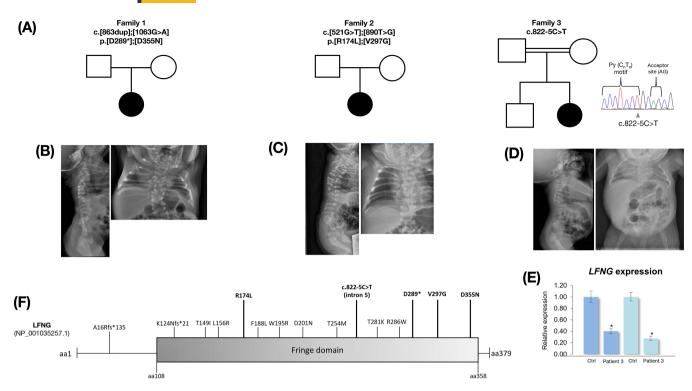

FIGURE 1 (A) Pedigrees and *LFNG* variants identified in families 1, 2 and 3. In proband 3, the variant falls within the polypyrimidine (Py) tract prior to the splice acceptor site (AG) of the *LFNG* exon 6. (B–D) Spinal (left panels) and chest (right panels) X-rays showing diffuse costal and vertebral anomalies in probands 1 (B), 2 (C) and 3 (D). (E) *LFNG* expression in proband 3 was analyzed by RT-qPCR using two primer pairs (represented in light and dark blue) and normalized to *GAPDH*. Data are expressed as mean \pm SD from a representative experiment with samples run in triplicate and analyzed using the $2^{-\Delta\Delta Ct}$ method. As control (ctrl) an age- and sex-matched LCL obtained from a healthy individual was used. Comparable results were also obtained by using a commercial cell line (Coriell LCL #GM22647). *p < .05 (Student's t-test). (F) Schematic representation of the beta-1,3-N-acetylglucosaminyltransferase lunatic fringe protein encoded by *LFNG* and distribution of published variants in individuals with SCDO3 [Colour figure can be viewed at wileyonlinelibrary.com]

slight) effects on the splicing, as experimentally confirmed by RT-PCR and sequencing of the *LFNG* cDNA obtained from the patient's lymphoblastoid cell line (LCL) by using primer pairs spanning exons 3–8 (Figure S1). On the other hand, SFmap (https://sfmap.technion.ac.il/) predicted changes of binding sites in the mutant sequence, particularly the formation of two binding sites for the RNA-binding protein Celf1 (CUG-BP, Elav-like family member 1; Figure S2). Under the hypothesis that the predicted novel binding sites for Celf1 could perturb the expression of *LFNG*, a quantitative PCR was performed on the LCL' cDNA, revealing a significantly reduced expression of *LFNG* (Figure 1E).

All variants have been submitted to LOVD v.3.0 (Leiden Open Variation Database; https://databases.lovd.nl/shared/genes/LFNG) with the following accession numbers (DB-ID): LFNG_000025 (c.521G>T); LFNG_000026 (c.822-5C>T); LFNG_000027 (c.863dup); LFNG_000028 (c.890T>G); LFNG_000029 (c. 1063G>A).

4 | DISCUSSION

LFNG encodes a glycosyltransferase (beta-1,3-N-acetylglucosaminyl-transferase lunatic fringe) which is one of the most important regulators of the Notch pathway involved in somitogenesis. To date,

10 LFNG variants in seven SCD individuals have been reported (Table 1). Most of them (8 out of 10) are missense substitutions affecting the Fringe domain of the protein (aa 108-358) responsible for the N-acetylglucosamine transferase activity. We reported five unpublished LFNG variants: three missense substitutions affecting the Fringe domain (p.Arg174Leu, p.Val297Gly, and p.Asp355Asn); a nonsense variant (p.Asp289*) located one amino acid upstream of the active site (aa 290); and an intronic variant in the polypyrimidine tract of the LFNG exon 6 (c.822-5C>T). This latter, representing the first non-exonic variant in LFNG associated with SCD, did not lead to an aberrant splicing product but impacted on LFNG expression. Bioinformatic analysis of the mutant sequence predicted the formation of two binding sites for Celf1. Surprisingly, Celf1 has been reported to negatively regulate the expression of dmrt2a/terra by promoting mRNA decay in zebrafish, resulting in asymmetric somitogenesis and laterality defects. 12 Furthermore, homozygous start-loss variant (NM_006557.6:c.1A>Tp.[Met1?]) in DMRT2 (MIM *604935-dmrt2a/terra human homolog gene) has been associated with SCD-like phenotype with severe ribs and vertebral malformations. 13

Beside its peculiar expression in the skeleton, *LFNG* is also highly expressed in the ventricular zone of the neuroepithelium and inner ear structures. In zebrafish, *Ifng* knockdown leads to a reduction of the brain size, whereas its overexpression is associated with an

increased number of neurons and large head circumference. ¹⁴ In line with these findings, a de novo heterozygous 380-kb duplication encompassing *LFNG* was identified in a subject with Asperger syndrome and macrocephaly. ¹⁵ On the other hand, all bi-allelic *LFNG* variants described in SCD individuals exert bona fide a loss-of-function (LoF) effect, being nonsense/frameshift variants or missense changes affecting the critical Fringe domain (Figure 1F). Therefore, it could be speculated that heterozygous LoF variants of *LFNG* might be tolerated, whereas bi-allelic LoF or monoallelic GoF might be pathogenic in humans. As aforementioned, *LFNG*, together with *MFNG* and other Notch pathway modifiers, plays a crucial role in the differentiation of inner hair cells. ¹⁶ Interestingly, proband 2 showed hearing impairment as another previously reported SCDO3 subject (Table 1), thus potentially expanding the phenotypic spectrum associated with *LFNG* variants, although further observations are needed.

As observed in our probands, respiratory insufficiency is one of the most severe secondary complications of SCD, accounting for up to 44% of the mortality rate in the first 6 months of age, ¹⁷ and, thus, requires prompt medical management in neonates, including surgical treatment in selected cases. ¹⁸

This study adds to previous evidence demonstrating the clinical usefulness of prenatal and neonatal trio-ES in the diagnosis of skeletal malformations, which is often challenging, especially in the prenatal setting. 19 Recent studies demonstrated that prenatal exome sequencing improves diagnostic yield in cases of fetal structural malformations. 20 In particular, two large prospective cohort studies reported a diagnostic rate of 8%-10% for trio-ES, which increased to 15%-24% in fetuses with skeletal phenotypes.^{21,22} Exome sequencing has also been recognized as an effective diagnostic strategy for critically ill infants admitted to the NICU with suspected monogenic conditions, including skeletal disorders.²³ As stated by the ACMG, fetal-parental trio analysis is preferable to singleton (fetus-only) ES because assessment of trios allows enrichment of de novo variants, determination of phase for compound heterozygous variants, and confirmation of carrier status in both parents when a homozygous variant is detected.²⁴ In agreement with our findings, data filtering by phenotype-specific virtual gene panels allows a rapid and efficient interpretation of candidate variants and a better pregnancy and newborn management.

AUTHOR CONTRIBUTIONS

Mauro Lecca: Data curation, investigation, validation, visualization, writing—original draft. Maria Francesca Bedeschi, Claudia Izzi, Chiara Dordoni, Berardo Rinaldi, Francesca Peluso, Stefano Giuseppe Caraffi, Federico Prefumo, Marino Signorelli, Matteo Zanzucchi, Silvia Bione, Claudia Ghigna, Silvia Sassi, Antonio Novelli: Investigation. Enza Maria Valente, Andrea Superti-Furga, Livia Garavelli: Supervision, writing—review and editing. Edoardo Errichiello: Conceptualization, data curation, formal analysis, investigation, supervision, validation, visualization, writing—original draft, review and editing.

ACKNOWLEDGMENTS

The Authors thank all probands and families. This study was generated within the European Reference Network for Rare Malformation

Syndromes, Intellectual and Other Neurodevelopmental Disorders (ERN-ITHACA) [EU Framework Partnership Agreement ID: 3HP-HP-FPA ERN-01-2016/739516] and was partly supported by the Italian Ministry of Health (Ricerca Corrente 2022). The Authors are also grateful for the contribution made by the "Fondazione Cassa di Risparmio di Reggio Emilia Pietro Manodori." Open Access Funding provided by Universita degli Studi di Pavia within the CRUI-CARE Agreement.

CONFLICT OF INTEREST STATEMENT

The authors declare no conflict of interest.

PEER REVIEW

The peer review history for this article is available at https://www.webofscience.com/api/gateway/wos/peer-review/10.1111/cge. 14336.

DATA AVAILABILITY STATEMENT

The data that support the findings of this study are available from the corresponding author upon reasonable request.

ETHICS STATEMENT

Written informed consent for publication was obtained from the proband's parents.

ORCID

Maria Francesca Bedeschi https://orcid.org/0000-0002-6723-9177

Berardo Rinaldi https://orcid.org/0000-0001-5763-5347

Federico Prefumo https://orcid.org/0000-0001-7793-714X

Edoardo Errichiello https://orcid.org/0000-0001-6346-1988

REFERENCES

- Matsuda M, Yamanaka Y, Uemura M, et al. Recapitulating the human segmentation clock with pluripotent stem cells. *Nature*. 2020; 580(7801):124-129.
- Lefebvre M, Dieux-Coeslier A, Baujat G, et al. Diagnostic strategy in segmentation defect of the vertebrae: a retrospective study of 73 patients. J Med Genet. 2018;55(6):422-429.
- Takeda K, Kou I, Mizumoto S, et al. Screening of known disease genes in congenital scoliosis. Mol Genet Genomic Med. 2018;6(6):966-974.
- Sparrow DB, Chapman G, Wouters MA, et al. Mutation of the LUNA-TIC FRINGE gene in humans causes spondylocostal dysostosis with a severe vertebral phenotype. Am J Hum Genet. 2006;78(1):28-37.
- Maddirevula S, Alsahli S, Alhabeeb L, et al. Expanding the phenome and variome of skeletal dysplasia. Genet Med. 2018;20(12):1609-1616.
- Shamseldin HE, AlAbdi L, Maddirevula S, et al. Lethal variants in humans: lessons learned from a large molecular autopsy cohort. Genome Med. 2021;13(1):161.
- Schuhmann S, Koller H, Sticht H, et al. Clinical and molecular delineation of spondylocostal dysostosis type 3. Clin Genet. 2021;99(6): 851-852.
- Otomo N, Mizumoto S, Lu HF, et al. Identification of novel LFNG mutations in spondylocostal dysostosis. J Hum Genet. 2019;64(3): 261-264.
- 9. Richards S, Aziz N, Bale S, et al. Standards and guidelines for the interpretation of sequence variants: a joint consensus recommendation of

- the American College of Medical Genetics and Genomics and the Association for Molecular Pathology. *Genet Med.* 2015;17(5): 405-424.
- Ellard S, Baple EL, Callaway A, et al. ACGS best practice guidelines for variant classification in rare disease 2020. https://www.acgs.uk.com/ media/11631/uk-practice-guidelines-for-variant-classification-v4-01-2020.pdf. Accessed March 16, 2023.
- Castelo-Branco P, Furger A, Wollerton M, Smith C, Moreira A, Proudfoot N. Polypyrimidine tract binding protein modulates efficiency of polyadenylation. Mol Cell Biol. 2004;24(10):4174-4183.
- Matsui T, Sasaki A, Akazawa N, Otani H, Bessho Y. Celf1 regulation of dmrt2a is required for somite symmetry and left-right patterning during zebrafish development. *Development*. 2012;139(19):3553-3560.
- Bouman A, Waisfisz Q, Admiraal J, et al. Homozygous DMRT2 variant associates with severe rib malformations in a newborn. Am J Med Genet A. 2018;176(5):1216-1221.
- Nikolaou N, Watanabe-Asaka T, Gerety S, Distel M, Köster RW, Wilkinson DG. Lunatic fringe promotes the lateral inhibition of neurogenesis. *Development*. 2009;136(15):2523-2533.
- Vulto-van Silfhout AT, de Brouwer AF, de Leeuw N, et al. A 380-kb duplication in 7p22.3 encompassing the LFNG gene in a boy with Asperger syndrome. Mol Syndromol. 2012;2(6):245-250.
- Basch ML, Brown RM 2nd, Jen HI, et al. Fine-tuning of notch signaling sets the boundary of the organ of Corti and establishes sensory cell fates. *Elife*. 2016;14(5):e19921.
- Cornier AS, Ramírez N, Arroyo S, et al. Phenotype characterization and natural history of spondylothoracic dysplasia syndrome: a series of 27 new cases. Am J Med Genet A. 2004;128A(2):120-126.
- Teli M, Hosalkar H, Gill I, Noordeen H. Spondylocostal dysostosis: thirteen new cases treated by conservative and surgical means. Spine (Phila Pa 1976). 2004;29(13):1447-1451.
- Savarirayan R, Rossiter JP, Hoover-Fong JE, et al. Best practice guidelines regarding prenatal evaluation and delivery of patients with skeletal dysplasia. Am J Obstet Gynecol. 2018;219(6):545-562.

- Dempsey E, Haworth A, Ive L, et al. A report on the impact of rapid prenatal exome sequencing on the clinical management of 52 ongoing pregnancies: a retrospective review. BJOG. 2021;128:1012-1019.
- Petrovski S, Aggarwal V, Giordano JL, et al. Whole-exome sequencing in the evaluation of fetal structural anomalies: a prospective cohort study. *Lancet*. 2019;393(10173):758-767.
- Lord J, McMullan DJ, Eberhardt RY, et al. Prenatal exome sequencing analysis in fetal structural anomalies detected by ultrasonography (PAGE): a cohort study. *Lancet*. 2019;393(10173):747-757.
- Australian Genomics Health Alliance Acute Care Flagship, Lunke S, Eggers S, et al. Feasibility of ultra-rapid exome sequencing in critically ill infants and children with suspected monogenic conditions in the Australian public health care system. *Jama*. 2020;323(24):2503-2511.
- Monaghan KG, Leach NT, Pekarek D, Prasad P, Rose NC, ACMG Professional Practice and Guidelines Committee. ACMG professional practice and guidelines committee. The use of fetal exome sequencing in prenatal diagnosis: a points to consider document of the American College of Medical Genetics and Genomics (ACMG). Genet Med. 2020;22(4):675-680.

SUPPORTING INFORMATION

Additional supporting information can be found online in the Supporting Information section at the end of this article.

How to cite this article: Lecca M, Bedeschi MF, Izzi C, et al. Identification of bi-allelic *LFNG* variants in three patients and further clinical and molecular refinement of spondylocostal dysostosis 3. *Clinical Genetics*. 2023;1-8. doi:10.1111/cge. 14336