68Ga-PSMA PET/CT evaluation in men enrolled in prostate cancer Active Surveillance

Pietro Pepe [1], Ludovica Pepe [1], Marinella Tamburo [2], Giulia Marletta [2], Francesco Savoca [1], Michele Pennisi [1], Filippo Fraggetta [3]

[1] Urology Unit, Cannizzaro Hospital, Catania, Italy;
[2] Radiotherapy Unit, Cannizzaro Hospital, Catania, Italy;
[3] Pathology Unit, Cannizzaro Hospital, Catania, Italy.

Summary

Introduction: To evaluate the accuracy of 68Ga-prostate specific membrane antigen (PSMA) positron emission tomography/computed tomography (PET/CT) in the diagnosis of clinically significant prostate cancer (csPCa: Grade Group ≥ 2) in men enrolled in Active Surveillance (AS) protocol.

Materials and methods: From May 2013 to December 2021 200 men aged between 52 and 74 years (median age 63) with very low risk PCa were enrolled in an AS protocol study. During the follow up 48/200 (24%) men were upgraded and 10/200 (5%) decided to leave the AS protocol. After five years from confirmatory biopsy (range: 48-60 months) 40/142 (28.2%) consecutive patients were submitted to mpMRI and 68Ga-PSMA PET/CT imaging examinations before scheduled repeated biopsy. All the mpMRI (PI-RADS ≥ 3) and 68Ga-PET/TC standardized uptake value (SUVmax) ≥ 5 index lesions underwent targeted cores (mpMRI-TPBx and PSMA-TPBx) combined with transperineal saturation prostate biopsy (SPBx: median 20 cores).

Results: Multiparametric MRI and 68Ga-PSMA PET/CT showed 18/40 (45%) and 9/40 (22.5%) lesions suspicious for PCa. In 3/40 (7.5%) men a csPCa (GG2) was found; 68Ga-PSMA-TPBx vs. mpMRI-TPBx vs. SPBx diagnosed 2/3 (66.6%) vs. 2/3 (66.6%) vs. 3/3 (100%) csPCa, respectively. In detail, mpMRI and 68Ga-PSMA PET/TC demonstrated 16/40 (40%) vs. 7/40 (17.5%) false positive and 1 (33.3%) vs. 1 (33.3%) false negative results.

Conclusion: Although 68PSMA PET/CT did not improve the detection for csPCa of SPBx (1 false negative result equal to 33.3% of the cases), at the same time, would have spared 31/40 (77.5%) scheduled biopsies showing a better diagnostic accuracy in comparison with mpMRI (83.3% vs. 70.2%).

KEY WORDS: *Prostate cancer; 68Ga-PSMA PET/CT; Active Surveillance; PCa.*

INTRODUCTION

Active surveillance (AS) has become an alternative to radical treatment of low/very low risk *prostate cancer* (PCa), reducing the risk of overtreatment and improving quality of life of the patients (1-3). However, the time of confirmatory biopsy has been established within one year from initial diagnosis (4) there are no data regarding the number of systematic needle cores and the best imaging procedure to use for omitting or postponing scheduled repeated biopsies; in this respect, *Multiparametric Magnetic Resonance Imaging* (mpMRI) is strongly recommended in AS follow up (4, 5).

Recently, *Prostate-specific membrane antigen* (PSMA) inhibitors conjugated with the radionuclides 68Gallium (68Ga) and 18fluoride (18F) have been well-explored and successfully translated for the clinical diagnosis of PCa (6, 7). Moreover, tumour uptake, which represents PSMA expression (*standardised uptake value "SUVmax*), resulted highly correlated with the Gleason score of the primary prostatic tumour (9). However, a limited number of studies have focused on the primary prostatic lesion (8, 9). 68Ga-PSMA *positron emission tomography/computed tomography* (PET/CT) has shown to be sensitive for the detection of primary prostatic lesions and regional lymphadenopathy (10, 11). Recently, the use of 68Ga-PSMA PET/CT combined with mpMRI has been suggested to improve the accuracy to identify men suitable for active surveillance (12).

The aim of this study is to prospectively evaluate the diagnostic accuracy of 68Ga-PSMA PET/CT in the diagnosis of csPCa (Grade Group ≥ 2) (13) in men enrolled in AS protocol.

MATERIALS AND METHODS

From May 2013 to December 2021 200 men aged between 52 and 74 (median age 63) with very low risk PCa were enrolled in an AS protocol study. After institutional review board and ethical committee approval were granted, informed consents were obtained from all participants included in the study. Presence of the following criteria defined eligibility: life expectancy greater than 10 years, clinical stage T1c, PSA below 10 ng/ml, *PSA density* (PSA-D) < 0.20, ≤ 2 unilateral positive biopsy cores, Gleason score 6/*International Society of Urologic Pathology* (ISUP) *Grade Groups* (GG) 1, maximum core percentage of cancer (GPC) ≤ 50% (3). All the patients underwent confirmatory biopsy 6-12 months later the PCa diagnosis previous mpMRI evaluation. During the follow up 48/200 (24%) men were upgraded and 10/200 (5%) men autonomously decided to leave the AS protocol. After five

P. Pepe, L. Pepe, M. Tamburo, G. Marletta, F. Savoca, M. Pennisi, F. Fraggetta

Figure 1.

68Ga-prostate-specific membrane antigen (PSMA) PET/CT: presence of high vs. low suspicious area of clinically significant prostate cancer in the right (A) vs. left lobe (B) of prostate gland (axial valuation) with a standardized uptake value (SUVmax) equal to 88.8 vs. 6.5, respectively.

A. **B.**
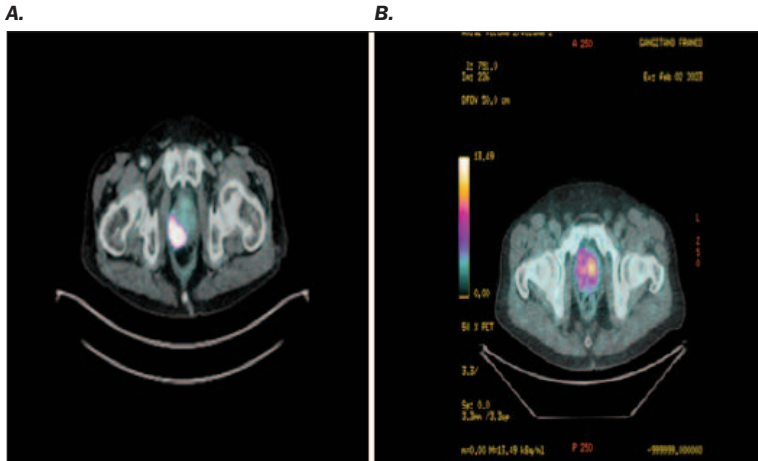
years from confirmatory biopsy (range: 48-60 months), also in the presence of stable clinical parameters, the last 40/142 (28.2%) consecutive patients were submitted to mpMRI and 68Ga-PET/CT imaging examinations before scheduled repeated biopsy.

All mpMRI examinations were performed using a 1.5 or 3.0 Tesla scanner, equipped with surface 16 channels phased-array coil placed around the pelvic area with the patient in the supine position; multi-planar turbo spin-echo *T2-weighted* (T2W), axial *diffusion weighted imaging (DWI) and axial dynamic contrast enhanced (DCE)* were performed for each patient. The mpMRI lesions characterized by *Prostate Imaging Reporting and Data System* (PI-RADS) version 2 (4) scores ≥ 3 were considered suspicious for cancer; two radiologists blinded to pre-imaging clinical parameters evaluated the mpMRI data separately and independently; moreover, one urologist with more than 25 years of experience performed the biopsy procedure (4).

PET/CT imaging was performed using a CT-integrated PET scanner (*Biograph 6; Siemens, Knoxville, TN, USA*). 68Ga-PSMA was prepared with a fully automated radiopharmaceutical synthesis device based on a modular concept (*Eckert & Ziegler Eurotope, Berlin, Germany*). 68Ga-PSMA-11 was given to patients via an intravenous bolus (mean, 144 ± 12 MBq; range, 122-188 MBq), and the PET acquisition was started at a mean of 58 ± 12 min (range, 50-81 min) afterward. Scans were acquired in 3-dimensional mode with an acquisition time of 3 min per bed position. Emission data were corrected for randoms, dead time, scatter, and attenuation and were reconstructed iteratively using ordered-subsets expectation maximization (4 iterations, 8 subsets) followed by a postreconstruction smoothing gaussian filter (5 mm in full width at half maximum). For attenuation correction, a low dose unenhanced CT scan was performed from the skull base to the middle of the thigh. Images were processed to obtain PET, CT, and PET-CT fusion sections in the axial, coronal, and sagittal planes with a thickness of approximately 0.5 ~ cm by two experienced nuclear medicine specialists, who were blind-

ed to the clinical data. The location of focal uptake on 68Ga-PSMA PET/TC (Figure 1), three-dimensional size, and SUVmax values were reported on a per-lesion basis with a sextant scheme (apex, midgland, and base, each split into left and right) (4).

All the mpMRI (PI-RADS score ≥ 3) and 68Ga-PET/TC index lesions (SUVmax ≥ 5) (14) underwent cognitive targeted cores (mpMRI-TPBx and PSMA-TPBx: four cores) combined with saturation prostate biopsy (SPBx: median 20 cores; range 18-22). The procedure was performed transperineally using a tru-cut 18 gauge needle (*Bard; Covington, GA, USA*) under sedation and antibiotic prophylaxis (15). The prostate targeted cores were done using an Hitachi 70 Arietta ecograph, Chiba, Japan) supplied by a bi-planar trans-rectal probe (16) performing a free-hand cognitive approach.

RESULTS

The clinical parameters of the 40 men enrolled in Active Surveillance protocol are listed in Table 1.

Multiparametric MRI and 68Ga-PSMA showed 18/40 (45%) and 9/40 (22.5%) lesions suspicious for PCa those were submitted to targeted cores combined with SPBx. In detail, mpMRI PI-RADS score resulted ≤ 2 *vs.* 3 *vs.* 4 in 22 (55%) *vs.* 15 (37.5%) *vs.* 3 (7.5%) men. The average intraprostatic SUVmax and tumor dimension was 4.6 g/mL (range: 3.2-19.8) and 7.0 mm (range 4-12 mm), respectively; only 9/40 (22.5%) men had a SUVmax ≥ 5 (range: 5.1-19.8), moreover, 68Ga-PSMA PET/TC showed two suspicious areas in correspondence of iliac ala and spinal cord those resulted negative for metastases at targeted MRI for bone evaluation. In 3/40 (7.5%) men a csPCa (GG2) was found: both patients had a GPC equal to 20% with a number of positive cores equal to 3 and 4, respectively, moreover PSA density was 0.15, 0.16 and 0.18, respectively.

68Ga-PSMA-TPBx *vs.* mpMRI-TPBx *vs.* SPBx diagnosed 2/3 (66.6%) *vs.* 2/3 (66.6%) *vs.* 3/3 (100%) csPCa, respectively. In detail, mpMRI and 68Ga-PSMA PET/TC

Table 1.

Clinical parameters of 40 men enrolled in Active Surveillance protocol submitted to scheduled biopsy.

Clinical and biopsy findings	GG1 40 patients
Median PSA (range: 4.5-12.5 ng/ml)	4.8
Median PSA density (range: 0.10-0.20)	0.15
Median GPC (range: 10-50%)	40%
Median number of positive cores Percentage of positive cores	2 98%
mpMRI PI-RADS score ≥ 3	18 (45%)
68Ga-PSMA PET/CT suspicious for PCa	9 (22.5%)

GG: International Society of Urological Pathology Grade Group; mpMRI: multiparametric magnetic resonance imaging; PSA: prostate specific antigen; GPC: greatest percentage of cancer; PSMA: Prostate specific membrane antigen; PI-RADS: Prostate imaging reporting and data system; PET/TC: positron emission tomography/computed tomography.

demonstrated 16/40 (40%) *vs.* 7/40 (17.5%) false positive and 1 (33.3%) *vs.* 1 (33.3%) false negative results; in detail, one patient had PI-RADS score 2 and SUVmax of 6.8 and the second patient had PI-RADS score 3 and SUVmax equal to 4.5 g/mL. In addition, mpMRI and 68Ga-PSMA PET/TC showed a diagnostic accuracy in the diagnosis of csPCa equal to 70.2 and 83.3%, respectively.

DISCUSSION

The estimated risk-free treatment at 15 years in men enrolled in AS with GG1 PCa is equal to 58% (1). Although mpMRI is strongly recommended in the revaluation of men in AS (2, 5, 6), still today, scheduled systematic repeated prostate biopsies are recommended to reduce the false negative rate for csPCa of mpMRI equal to 15-20% of the cases (16); At the same time, the number of cores performed at initial and repeat evaluation is directly correlated with a lower risk of reclassification (6) during the follow up allowing to postpone scheduled repeated prostate biopsy in favour of clinical findings (i.e., PSA density, risk calculator) (17-19) and imaging revaluation (mpMRI) (5, 6).

In the last years, 68Ga-PSMA-PET/CT has been suggested to improve the clinical staging of high-risk PCa and disease recurrence (20, 21); at the same PSMA PET/CT has been proposed for the diagnosis of primary intraprostatic cancer (22, 23). The presence of focal uptake on PSMA-PET/CT (SUVmax) and the maximal dimensions of PET-avid lesions have been correlated with the presence of csPCa (24, 25). There is a range of proposed cut-offs to detect csPCa from SUVmax 3.15 to up SUVmax 9.1 (26, 27); the concordance between preoperative PSMA PET/TC evaluation (SUVmax, dimension of the lesion) and definitive prostate specimen ranges from 81.2% (28) to 96% (29); moreover, PSMA PET/MRI seems reduce false positive rate of PET/CT (about 8% of cases) (30).

In our series, 68Ga-PSMA-TPBx *vs.* mpMRI-TPBx *vs.* SPBx diagnosed 2/3 (66.6%) *vs.* 2/3 (66.6%) *vs.* 3/3 (100%) csPCa, respectively. In detail, mpMRI and 68Ga-PSMA PET/TC demonstrated 16/40 (40%) *vs.* 7/40 (17.5%) false positive and 1 (33.3%) *vs.* 1 (33.3%) false negative results. In addition, mpMRI and 68Ga-PSMA PET/TC showed a diagnostic accuracy in in the diagnosis of csPCa equal to 70.2 and 83.3%, respectively. In definitive, still today, diagnostic imaging should not replace scheduled prostate biopsy but is mandatory to detect targeted lesions suspicious for csPCa; in addion, several biochemical parameters, such as germline evaluation or PHI (prostate health index), could be helpful in decrease the ratio of scheduled biopsy.

Among our results some considerations should be made. First, the number of patients evaluated was low. Secondly, the results should be evaluated in the entire prostate specimen and not in biopsy histology; a more detailed histological evaluation of patients who underwent biopsy upstaging would be of interest, for example by adding supplementary staining for PSMA on the biopsy samples. Third, the low rate of reclassification (7.5% of the cases) could be explained because the patients previously underwent SPBx plus mpMRI evaluation before confirmatory biopsy. Four, 68Ga-PSMA PET/TC evaluation could be proposed in men with negative mpMRI or in the presence of claustrophobia, severe obesity or cardiac pacemaker (13); moreover, a 68Ga-PSMA PET/TC fusion platform would have increased the accuracy of targeted prostate biopsy.

In conclusion, although 68PSMA PET/CT did not improve the detection for csPCa of SPBx (1 false negative result equal to 33.3% of the cases), at the same time, would have spared 31/40 (77.5%) scheduled biopsies showing a better diagnostic accuracy in comparison with mpMRI (70.2% *vs.* 83.3%).

REFERENCES

1. Carlsson S, Benfante N, Alvim R, et al. Long-Term Outcomes of Active Surveillance for Prostate Cancer: The Memorial Sloan Kettering Cancer Center Experience. J Urol 2020; 203:1122-1127.

2. Briganti A, Fossati N, Catto JWF, et al. Active Surveillance for Low-risk Prostate Cancer: The European Association of Urology Position in 2018. Eur Urol 2018; 74:357-368.

3. Pepe P, Cimino S, Garufi A, et al. Confirmatory biopsy of men under active surveillance: extended versus saturation versus multiparametric magnetic resonance imaging/transrectal ultrasound fusion prostate biopsy. Scand J Urol 2017; 51:260-263.

4. Pepe P, Pepe L, Pennisi M, Fraggetta F. Which Prostate Biopsy in Men Enrolled in Active Surveillance? Experience in 110 Men Submitted to Scheduled Three-Years Transperineal Saturation Biopsy Combined With Fusion Targeted Cores. Clin Genitourin Cancer 2021; 19:305-308.

5. Pepe P, Garufi A, Priolo GD, et al. Is it time to perform only MRI targeted biopsy? Our experience in 1032 men submitted to prostate biopsy. J Urol 2018; 200:774-778.

6. Caglic I, Sushentsev N, Gnanapragasam VJ, et al. MRI-derived PRECISE scores for predicting pathologically-confirmed radiological progression in prostate cancer patients on active surveillance. Eur Radiol 2021; 31:2696-2705.

7. Perera M, Papa N, Roberts M, et al. Gallium-68 prostate-specific membrane antigen positron emission tomography in advanced prostate cancer-updated diagnostic utility, sensitivity, specificity, and distribution of prostate-specific membrane antigen-avid lesions: A systematic review and meta-analysis. Eur Urol 2020; 77:403-417.

8. Privé BM, Israël B, Schilham MGM, et al. Evaluating F-18-PSMA-1007-PET in primary prostate cancer and comparing it to multi-parametric MRI and histopathology. Prostate Cancer Prostatic Dis. 2021; 24:423-430.

9. Uprimny C, Kroiss AS, Decristoforo C, et al. 68Ga-PSMA-11 PET/CT in primary staging of prostate cancer: PSA and Gleason score predict the intensity of tracer accumulation in the primary tumour. Eur J Nucl Mol Imaging 2017; 44:941-949.

10. Zhang Q, Zang SM, Zhang CE, et al. Comparison of 68Ga-PSMA11 PET-CT with mpMRI for preoperative lymph node staging in patients with intermediate to high-risk prostate cancer. J Transl Med 2017; 15:230-38.

11. Pepe P, Pepe L, Cosentino S, et al. Detection Rate of 68Ga-PSMA PET/CT vs. mpMRI Targeted Biopsy for Clinically Significant Prostate Cancer. Anticancer Research 2022; 42:3011-3015.

12. Raveenthiran S, Yaxley WJ, Franklin T, et al. Findings in 1,123 Men with Preoperative 68Ga-Prostate-Specific Membrane Antigen Positron Emission Tomography/Computerized Tomography and Multiparametric Magnetic Resonance Imaging Compared to Totally Embedded Radical Prostatectomy Histopathology: Implications for

the Diagnosis and Management of Prostate Cancer. J Urol 2022; 207:573-580.

13. Pepe P, Pepe L, Tamburo M, et al. Targeted prostate biopsy: 68Ga-PSMA PET/CT vs. mpMRI in the diagnosis of prostate cancer. Arch Ital Urol Androl 2022; 94:274-277.

14. Pepe P, Roscigno M, Pepe L, et al. Could 68Ga-PSMA PET/CT evaluation reduce the number of scheduled prostate biopsy in men enrolled in active surveillance protocols? J Clin Med 2022; 16:3473.

15. Pepe P, Pennisi M, Fraggetta F. How many cores should be obtained during saturation biopsy in the ra of multiparametric magnetic resonance? Experience in 875 patients submitted to repeat prostate biopsy. Urology 2020; 137:133-37.

16. Pepe P, Garufi A, Priolo G, Pennisi M. Can MRI/TRUS fusion targeted biopsy replace saturation prostate biopsy in the re-evaluation of men in active surveillance? World J Urol 2016; 34:1249-53.

17. Roscigno M, Stabile A, Lughezzani G, et al. The Use of Multiparametric Magnetic Resonance Imaging for Follow-up of Patients Included in Active Surveillance Protocol. Can PSA Density Discriminate Patients at Different Risk of Reclassification? Clin Genitourin Cancer. 2020; 18:e698-e704.

18. Roscigno M, Stabile A, Lughezzani G, et al. Multiparametric magnetic resonance imaging and clinical variables: Which is the best combination to predict reclassification in active surveillance patients? Prostate Int 2020; 8:167-172.

19. Pepe P, Dibenedetto G, Pepe L, Pennisi M. Multiparametric MRI Versus SelectMDx Accuracy in the Diagnosis of Clinically Significant PCa in Men Enrolled in Active Surveillance. In Vivo 2020; 34:393-396.

20. Pepe P, Pennisi M. Should 68Ga-PSMA PET/CT Replace CT and Bone Scan in Clinical Staging of High-risk Prostate Cancer? Anticancer Res. 2022; 42:1495-1498.

21. Kwan TN, Spremo S, Teh AYM, et al. Performance of Ga-68 PSMA PET/CT for diagnosis and grading of local prostate cancer. Prostate International 2021; 9:107-112.

22. Ma L, Zhang WC, Ya-Xin Hao YX, Hao YX. Current state of prostate-specific membrane antigen PET/CT imaging-targeted biop-sy techniques for detection of clinically significant prostate cancer J Med Imaging Radiat Oncol 2022; 66:776-780.

23. Perera M, Papa N, Roberts M, et al. Gallium-68 Prostate-specific Membrane Antigen Positron Emission Tomography in Advanced Prostate Cancer-Updated Diagnostic Utility, Sensitivity, Specificity, and Distribution of Prostate-specific Membrane Antigen-avid Lesions: A Systematic Review and Meta-analysis. Eur Urol 2020; 77:403-417.

24. Demirci E, Kabasakal L, Sahin OE, et al. Can SUVmax values of Ga-68-PSMA PET/CT scan predict the clinically significant prostate cancer? Nucl Med Commun 2019; 40:86-91.

25. Rüschoff JH, Ferraro DA, Muehlematter UJ, et al. What's behind 68Ga-PSMA-11 uptake in primary prostate cancer PET? Investigation of histopathological parameters and immunohistochemical PSMA expression patterns. Eur J Nucl Med Mol Imaging 2021; 48:4042-4053.

26. Franklin A, Yaxley WJ, Raveenthiran S, et al. Histological comparison between predictive value of preoperative 3-T multiparametric MRI and 68Ga-PSMA PET/CT scan for pathological outcomes at radical prostatectomy and pelvic lymph node dissection for prostate cancer. BJU Int 2021; 127:71-79.

27. Liu Y, Yu H, Liu J, et al. A Pilot Study of 18 F-DCFPyL PET/CT or PET/MRI and Ultrasound Fusion Targeted Prostate Biopsy for Intra-Prostatic PET-Positive Lesions. Front Oncol 2021; 11:612157.

28. Kalapara AA, Nzenza T, Pan HYC, et al. Detection and localisation of primary prostate cancer using 68 gallium prostate-specific membrane antigen positron emission tomography/computed tomography compared with multiparametric magnetic resonance imaging and radical prostatectomy specimen pathology. BJU Int 2020; 126:83-90.

29. Xue AL, Kalapara AA, Ballok ZE, et al. 68Ga-Prostate-Specific Membrane Antigen Positron Emission Tomography Maximum Standardized Uptake Value as a Predictor of Gleason Pattern 4 and Pathological Upgrading in Intermediate-Risk Prostate Cancer. J Urol 2022: 207:341-349.

30. Bhanji Y, Rowe SP, Pavlovich CP. New imaging modalities to consider for men with prostate cancer on active surveillance. World J Urol World J Urol 2022; 40:51-59.

Correspondence

Pietro Pepe, MD (Corresponding Author)
piepepe@hotmail.com
Ludovica Pepe, MD
ludopepe97@gmail.com
Francesco Savoca, MD
Michele Pennisi, MD
michepennisi2@virgilio.it
Urology Unit, Cannizzaro Hospital
Via Messina 829, Catania, Italy

Marinella Tamburo, MD
marinellatamburo@virgilio.it
Giulia Marletta, MD
marlettagiulia1@gmail.com
Radiotherapy Unit, Cannizzaro Hospital, Catania, Italy

Filippo Fraggetta, MD
filippofra@hotmail.com
Pathology Unit, Cannizzaro Hospital, Catania, Italy