

Reduced mitochondrial density in the vastus lateralis muscle of patients with COPD

Citation for published version (APA):

Gosker, H. R., Hesselink, M. K., Duimel, H., Ward, K. A., & Schols, A. M. (2007). Reduced mitochondrial density in the vastus lateralis muscle of patients with COPD. *European Respiratory Journal*, 30(1), 73-97. <https://doi.org/10.1183/09031936.00146906>

Document status and date:

Published: 01/01/2007

DOI:

[10.1183/09031936.00146906](https://doi.org/10.1183/09031936.00146906)

Document Version:

Publisher's PDF, also known as Version of record

Document license:

Taverne

Please check the document version of this publication:

- A submitted manuscript is the version of the article upon submission and before peer-review. There can be important differences between the submitted version and the official published version of record. People interested in the research are advised to contact the author for the final version of the publication, or visit the DOI to the publisher's website.
- The final author version and the galley proof are versions of the publication after peer review.
- The final published version features the final layout of the paper including the volume, issue and page numbers.

[Link to publication](#)

General rights

Copyright and moral rights for the publications made accessible in the public portal are retained by the authors and/or other copyright owners and it is a condition of accessing publications that users recognise and abide by the legal requirements associated with these rights.

- Users may download and print one copy of any publication from the public portal for the purpose of private study or research.
- You may not further distribute the material or use it for any profit-making activity or commercial gain
- You may freely distribute the URL identifying the publication in the public portal.

If the publication is distributed under the terms of Article 25fa of the Dutch Copyright Act, indicated by the "Taverne" license above, please follow below link for the End User Agreement:

www.umlib.nl/taverne-license

Take down policy

If you believe that this document breaches copyright please contact us at:

repository@maastrichtuniversity.nl

providing details and we will investigate your claim.



Reduced mitochondrial density in the vastus lateralis muscle of patients with COPD

H.R. Gosker*, M.K.C. Hesselink[#], H. Duimel[†], K.A. Ward* and A.M.W.J. Schols*

ABSTRACT: Skeletal muscle dysfunction is a well-recognised hallmark of chronic obstructive pulmonary disease (COPD) leading to exercise intolerance. The vastus lateralis of COPD patients is characterised by reduced mitochondrial enzyme activity; however, this is not the case in the tibialis anterior. It is, however, unclear whether the compromised oxidative capacity in the vastus is due to reduced mitochondrial volume density.

Muscle biopsies were obtained from the vastus lateralis of six COPD patients and four healthy age-matched controls, and from the tibialis anterior of another six COPD patients and six controls. Mitochondrial number, fractional area and morphometry, as well as Z-line width (as a surrogate marker of fibre type), were analysed using transmission electron microscopy.

Mitochondrial number (0.34 versus 0.63 $n \cdot \mu\text{m}^{-2}$) and fractional area (1.95 versus 4.25%) were reduced in the vastus of COPD patients compared with controls. Despite a reduced mitochondrial number (0.65 versus 0.88 $n \cdot \mu\text{m}^{-2}$), the mitochondrial fractional area was maintained in the tibialis of COPD patients compared with controls.

It can be concluded that the reduced mitochondrial fractional area is likely to contribute to the decreased oxidative capacity in the vastus of chronic obstructive pulmonary disease patients, whereas the maintained mitochondrial fractional area in the tibialis may explain the normal oxidative capacity.

KEYWORDS: Chronic obstructive pulmonary disease, electron microscopy, mitochondria, skeletal muscle, ultrastructure

Peripheral muscle dysfunction is an established hallmark of chronic obstructive pulmonary disease (COPD). It severely affects patients' exercise tolerance leading to disability and poor quality of life. Several underlying muscular metabolic derangements have been reported for the vastus lateralis muscles of patients with COPD, including a shift from oxidative type-I (slow-twitch) towards glycolytic type-II (fast-twitch) fibres [1, 2] and reduced activity of the enzymes involved in oxidative energy metabolism [3, 4]. These enzymes, which are involved in the citric acid cycle and fatty acid β -oxidation, reside within the mitochondria. An increased mitochondrial fractional area has indeed been associated with an increased oxidative enzyme capacity in human skeletal muscle [5]. It can, therefore, be hypothesised that in COPD the reduced oxidative enzyme capacity in the vastus lateralis is the consequence of a reduced mitochondrial fractional area. In COPD, the ultrastructure of muscle mitochondria

has, so far, only been studied in the diaphragm [6]. As opposed to the vastus lateralis, the diaphragm of these patients is characterised by an increased oxidative capacity [7–9] and, strikingly, an augmented mitochondrial density was found when compared with healthy age-matched controls [6]. Similarly, since normal oxidative enzyme activities have been reported for COPD in another peripheral muscle, the tibialis anterior [10], a normal mitochondrial fractional area is anticipated in this muscle.

Therefore, the aim of the current study was to examine muscle mitochondria on the ultrastructural level in the vastus lateralis or tibialis anterior muscle of patients with COPD as compared with healthy subjects. For this, muscle biopsies were obtained and mitochondrial number and fractional area along with mitochondrial morphometry were analysed using transmission electron microscopy. Since alterations in mitochondrial fractional area may result in

AFFILIATIONS

Depts of *Respiratory Medicine, #Movement Sciences, and [†]Pathology, EM Unit, Nutrition and Toxicology Research Institute Maastricht (NUTRIM), Maastricht University, Maastricht, The Netherlands.

CORRESPONDENCE

H.R. Gosker
Dept of Respiratory Medicine
Maastricht University
Nutrition and Toxicology Research
Institute Maastricht
P.O. Box 616
6200 MD Maastricht
The Netherlands
Fax: 31 433875051
E-mail: H.Gosker@pul.unimaas.nl

Received:

November 10 2006

Accepted after revision:

March 26 2007

SUPPORT STATEMENT

The research of H. R. Gasker was supported by an award from the Netherlands Asthma Foundation (No. 3.2.05.038).

STATEMENT OF INTEREST

None declared.

disturbances in fuel stores, a secondary aim was to examine glycogen and lipid droplets at the ultrastructural level.

METHODS

A total of 12 patients with mild-to-severe airflow obstruction and 10 healthy control subjects were studied (table 1). A vastus lateralis biopsy was obtained from six patients and four controls. A biopsy from the tibialis anterior was obtained from another six patients and six controls. All patients had COPD as defined according to the Global Initiative for Chronic Obstructive Lung Disease criteria [11]. Furthermore, all patients had irreversible obstructive airway disease (<10% improvement of forced expiratory volume in one second (FEV₁) predicted baseline after β_2 -agonist inhalation). They were in a clinically stable condition, did not suffer from a respiratory tract infection or an exacerbation of the disease at least 4 weeks prior to the study, and they were receiving one maintenance dose of inhaled steroids and β_2 -agonist but did not receive systemic steroids. Exclusion criteria were: malignancy; asthma; bronchiectasis; cardiac failure; distal arteriopathy; recent surgery; severe endocrine, hepatic or renal disorders; and use of anticoagulant medication. The control subjects were healthy age-matched volunteers. Written informed consent was obtained from all subjects and the study was approved by the medical ethical committee of the University Hospital Maastricht (Maastricht, the Netherlands) consistent with the Helsinki Declaration.

TABLE 1	Group characteristics			
	Vastus lateralis biopsy		Tibialis anterior biopsy	
	Controls	COPD	Controls	COPD
Subjects n	4	6	6	6
Male/female n	3/1	4/2	6/0	6/0
Age yrs	60.5±3.1	60.0±11.8	65.2±6.6	66.5±9.6
Length m	1.71±0.05	1.69±0.06	1.79±0.04	1.75±0.06
Weight kg	80.8±8.3	75.8±18.7	84.3±5.0	66.0±10.7 [#]
BMI kg·m ⁻²	27.5±1.6	26.5±5.7	26.3±2.0	21.5±3.5*
FFM kg	61.0±8.6	53.5±6.8	81.7±3.6	53.5±6.0 [#]
FFMI kg·m ⁻²	20.7±2.0	18.3±2.5	25.5±1.3	17.6±3.0 [#]
FEV ₁ % pred	99.5±11.4	53.7±22.9*	111.7±10.6	35.4±11.6 [#]
FVC % pred	109.3±13.3	88.7±21.3	117.3±2.0	84.6±19.5 [#]
FEV ₁ /FVC %	73.3±0.9	47.7±13.8*	73.0±8.9	32.8±8.7 [#]
DL _{CO} % pred	114.0±11.7	86.1±19.3*	123.4±20.8	65.8±39.6*
Smoking habits				
n				
Smoker	0	0	1	1
Nonsmoker	0	0	2	1
Ex-smoker	4	6	3	4

Data are presented as mean±SD, unless otherwise stated. COPD: chronic obstructive pulmonary disease; BMI: body mass index; FFM: fat-free mass; FFMI: FFM index; FEV₁: forced expiratory volume in one second; % pred: % predicted; FVC: forced vital capacity; DL_{CO}: diffusing capacity of the lung for carbon monoxide. *: p<0.05 compared with controls; [#]: p≤0.01 compared with controls.

Body composition

Body height and weight were assessed. Whole body fat-free mass (FFM) was determined by bioelectrical impedance (Xitron 4000b; Xitron technologies, San Diego, CA, USA) as described previously elsewhere [12]. Weight parameters were adjusted for body surface, resulting in the body mass index and FFM index.

Pulmonary function tests

Spirometry was used to determine, amongst others, FEV₁, with the highest value from at least three technically acceptable assessments being used. The diffusing capacity of the lung for carbon monoxide was measured using the single-breath method (Masterlab; Jaeger, Wurzburg, Germany). All values obtained were expressed as percentage of the predicted value [13].

Muscle biopsy and electron microscopic evaluation

Post-absorptive muscle biopsies were obtained under local anaesthetic under resting conditions. Vastus lateralis biopsies were obtained using the needle biopsy technique [14]. Tibialis anterior biopsies were obtained using a conchotome [15]. The specimens were immediately fixed in 0.1 M phosphate buffer with 2.5% glutaraldehyde at pH 7.4 and stored in a dark, cool place in the fixation buffer. For electron microscopy, specimens were rinsed in 0.1 M phosphate buffer and post-fixed in the fixation buffer supplemented with 1% osmiumtetroxide for 1 h, dehydrated through a graded ethanol series and embedded in epoxy resin (Glycid ether 100; Serva, Heidelberg, Germany). Appropriate locations and fibre longitudinal orientation were evaluated in toluidine blue-stained semi-thin sections from the central region of each biopsy. Ultra-thin sections from the selected areas were contrasted with uranyl acetate and lead citrate and viewed with a Philips CM 100 transmission electron microscope (Philips, Eindhoven, the Netherlands). Using this staining protocol, mitochondria will appear as spherical round-shaped electron dense (dark grey or black) objects. Mitochondrial analysis was based on the basic standards described previously elsewhere [5, 16, 17]. Micrographs of randomly selected areas of central parts of muscle fibres were obtained at a final magnification of 1,550–2,650× and scanned at >2,400 dpi. Mitochondria were identified based on their electron dense (dark grey or black) appearance, shape and subcellular location (intermyofibrillar). A representative micrograph is shown in figure 1a. These digitised micrographs were analysed with an interactive image analysis system (QWin v2.8; Leica Microsystems Imaging Solutions, Cambridge, UK). All mitochondria entirely within the micrograph were included, 3–5 micrographs were analysed so that at least 275 mitochondria per subject were examined. Mitochondria were outlined in an overlaying bitmap (fig. 1b), which was used to compute (tables 2 and 3) least diameter, perimeter and size (area). Subsequently, mitochondrial number was computed as the quantity of mitochondria in a given muscle fibre area. Mitochondrial fractional area was computed as the percentile mitochondrial area fraction of total fibre area. As a surrogate marker of muscle fibre typology [18], the average Z-line width was also determined for each micrograph: 10 randomly chosen straight Z-lines were outlined in an overlaying bitmap and the mean width of these objects was measured. Furthermore, glycogen and lipid stores were evaluated semi-quantitatively in a

blinded manner. The entire section was evaluated under the electron microscope for a general impression and then quantity scores (1–5) were assigned using the same digitised micrographs aforementioned. For each subject the scores from these micrographs were averaged.

Statistics

Differences between groups were analysed with the Mann-Whitney U-test and correlations with the Spearman correlation test. A two-tailed probability value <0.05 was considered statistically significant. Data are presented as mean \pm SD.

RESULTS

The characteristics of patients and healthy controls are presented in table 1. Age and anthropometric parameters were not different between the two groups. In patients, the predicted value for FEV₁ varied between 22 and 84% and the FEV₁/forced vital capacity (FVC) ratio varied from 25 to 68%.

Electron microscopic analysis of mitochondria is presented in tables 2 and 3 (vastus lateralis biopsies and tibialis biopsies, respectively). For both muscles, mean Z-line width, which is an indicator of fibre type, was similar between patients and controls, indicating that muscle fibre typology of the samples under examination was comparable and that the data shown are not biased by differences in muscle fibre typology. In the vastus lateralis, determinants of mitochondrial size (mitochondrial area, least diameter and perimeter) were also not different between the two groups, although there was one subject in the control group (control 1) with larger mitochondria compared with the other subjects. Mitochondrial number, as well as fractional area, was lower in vastus lateralis muscle samples from COPD patients than from controls. Even when control 1 was omitted from the analysis, mitochondrial fractional area was still significantly lower in patients ($p=0.039$). Interestingly, mitochondrial number was also lower in tibialis samples of COPD patients compared with controls,

whereas the mitochondrial fractional area remained unaltered. Mitochondrial morphometry (size, diameter and perimeter) revealed no significant differences between both groups, although mitochondrial size (area and least diameter) tended to be larger in the tibialis from COPD patients ($p=0.109$) as compared with controls.

In COPD, there were no significant correlations between mitochondrial fractional area and disease severity expressed as either FEV₁ (fig. 2) or FEV₁/FVC (not shown). No significant correlations were observed between these disease severity measures and mitochondrial number or other mitochondrial dimensions (not shown).

Quantity scores for the presence of fuel stores are presented in tables 4 and 5. The evaluation of glycogen and lipid stores in the vastus lateralis or tibialis samples revealed no significant differences between patients and healthy subjects.

DISCUSSION

The main finding of the present study was the reduced mitochondrial number and fractional area in the vastus lateralis muscle of patients suffering from COPD compared with age-matched healthy controls. A reduced mitochondrial fractional area was, however, not observed in the tibialis anterior of COPD patients. This indicates that the reduced oxidative capacity in the vastus lateralis and the absence of this phenomenon in the tibialis anterior could very well be attributed to their respective mitochondrial fractional area.

In the present study, mitochondrial density was expressed either as the mitochondrial number or as the fractional area. The mitochondrial number is the amount of mitochondria located in a certain muscle fibre area, whereas the mitochondrial fractional area is the area fraction of mitochondria. In other words, a large number of small mitochondria can result in the same mitochondrial fractional area as a small number of large mitochondria. Furthermore, changes in mitochondrial

FIGURE 1. a) Representative micrograph and b) corresponding overlaying bitmap with the outlined mitochondria of a central region in a fibre of the human vastus lateralis (control 3). Only mitochondria entirely in the field were included. Likewise, a bitmap was made with outlined Z-lines (not shown). Z: Z-line; L: lipid droplet; G: glycogen stores; M: mitochondria.

TABLE 2 Mitochondrial parameters in vastus lateralis biopsies

	Total counted n	Mean number $n \cdot \mu\text{m}^{-2}$	Mean fractional area %	Mean size μm^2	Mean least diameter μm	Mean perimeter μm	Mean Z-line width nm
Control							
1	393	0.45	6.82	0.154	0.34	1.53	99
2	516	0.56	2.69	0.048	0.17	0.86	84
3	531	0.95	3.63	0.038	0.16	0.74	74
4	318	0.57	3.84	0.068	0.24	1.02	96
Mean \pm sd	440 \pm 102	0.63 \pm 0.22	4.25 \pm 1.79	0.077 \pm 0.053	0.23 \pm 0.08	1.04 \pm 0.35	88 \pm 11
Patient							
1	310	0.21	1.62	0.077	0.23	1.08	84
2	363	0.41	1.98	0.048	0.19	0.87	104
3	275	0.31	1.07	0.034	0.16	0.72	96
4	309	0.36	1.54	0.043	0.18	0.82	86
5	279	0.41	2.81	0.072	0.19	1.11	108
6	299	0.32	2.67	0.083	0.24	1.15	91
Mean \pm sd	306 \pm 32*	0.34 \pm 0.07*	1.95 \pm 0.68*	0.060 \pm 0.020	0.20 \pm 0.03	0.96 \pm 0.18	95 \pm 10

*: $p < 0.05$ compared with controls.

fractional area and not changes in their numbers *per se* will lead to changes in the mitochondrial capacity of the cell, reflected by altered activities of enzymes hosted by these organelles. The vastus lateralis of COPD patients is indeed characterised by reduced activities of mitochondrial enzymes involved in oxidative energy metabolism, such as citrate synthase and hydroxyacyl-CoA dehydrogenase [3, 4]. In the current study, both the mitochondrial number and fractional area were reduced in the vastus lateralis of these patients and it is,

therefore, very plausible that the observed reduced mitochondrial fractional area contributes to the reported reduced activities of oxidative enzymes. In contrast to the vastus lateralis, tibialis oxidative enzyme activities were found to be normal in COPD [10]. This further strengthens the concept that mitochondrial fractional area determines the oxidative capacity since, despite the fact that the mitochondrial number was reduced in the tibialis of COPD patients, the mitochondrial fractional area was found to be normal in this muscle.

TABLE 3 Mitochondrial parameters in tibialis anterior biopsies

	Total counted n	Mean number $n \cdot \mu\text{m}^{-2}$	Mean fractional area %	Mean size μm^2	Mean least diameter μm	Mean perimeter μm	Mean Z-line width nm
Control							
5	320	0.73	3.68	0.054	0.20	0.91	116
6	323	0.83	4.78	0.057	0.20	0.91	92
7	302	0.78	4.23	0.054	0.20	0.88	123
8	318	1.08	8.58	0.079	0.24	1.10	105
9	296	0.92	3.65	0.040	0.18	0.78	102
10	270	0.95	4.73	0.050	0.18	0.88	93
Mean \pm sd	305 \pm 20	0.88 \pm 0.13	4.94 \pm 1.85	0.056 \pm 0.013	0.20 \pm 0.02	0.91 \pm 0.1	105 \pm 13
Patient							
7	448	0.65	3.93	0.058	0.20	0.94	110
8	288	0.59	3.85	0.065	0.22	1.01	120
9	525	0.62	4.93	0.080	0.24	1.08	109
10	270	0.70	4.81	0.068	0.23	0.99	97
11	278	0.71	6.25	0.088	0.25	1.14	105
12	294	0.63	2.64	0.042	0.18	0.76	89
Mean \pm sd	351 \pm 108	0.65 \pm 0.05**	4.4 \pm 1.22	0.067 \pm 0.016	0.22 \pm 0.02	0.99 \pm 0.13	105 \pm 11

**: $p < 0.01$ compared with controls.

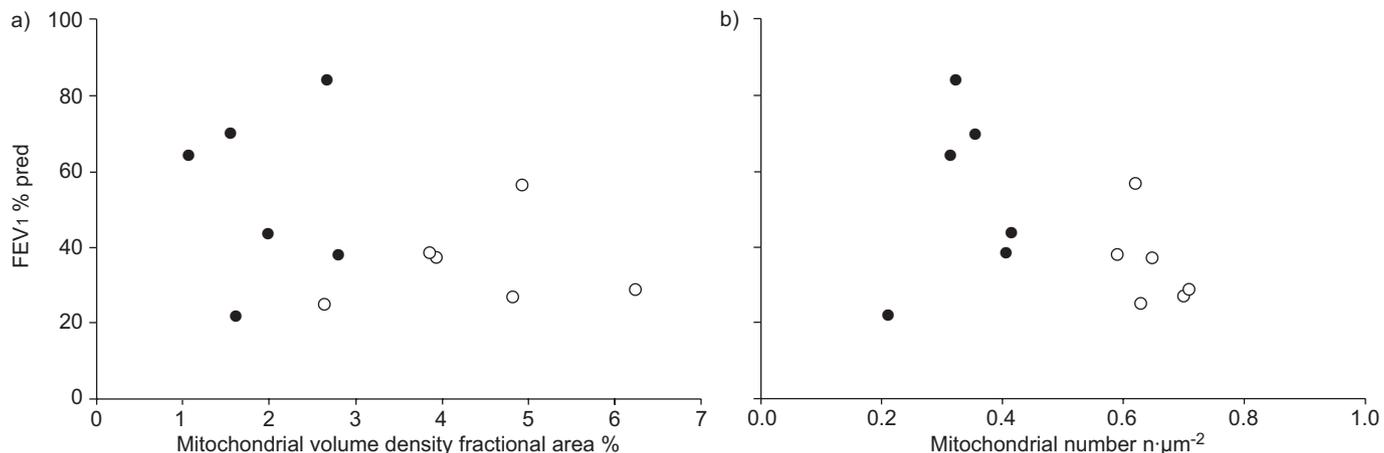

FIGURE 2. Relationship between disease severity and mitochondrial a) volume density and b) number in vastus lateralis (●) and tibialis anterior (○) biopsies from patients with chronic obstructive pulmonary disease. No significant correlations were observed. FEV1: forced expiratory volume in one second.

The fact that tibialis mitochondrial fractional area in COPD patients was maintained despite reduced numbers can only be explained by the fact that the tibialis mitochondria tended to be larger in patients. Whether this is a compensatory mechanism and the reasons why this does not occur in the vastus lateralis remain unclear. However, it can be speculated that the vastus lateralis is a muscle primarily involved in locomotion, whereas the tibialis anterior is a constantly-used posture muscle. Concomitant with their function, the tibialis anterior is composed of more fatigue resistant type-I fibres than the vastus lateralis [19]. It can be hypothesised that type-I fibres are more capable of maintaining mitochondrial fractional area than type-II fibres. The key regulator of mitochondrial biogenesis is the peroxisome proliferator-activated receptor- γ coactivator-1 α (PGC-1 α). Its expression is highest in type I-fibres [20] and levels are, therefore, probably higher in the tibialis anterior than in the vastus lateralis. One of the target genes of PGC-1 α is mitofusin2, which, as its name indicates,

plays an important role in the fusion of mitochondria and thus in mitochondrial maintenance [21]. Whether disturbed PGC-1 α and/or mitofusin expression in the vastus lateralis are indeed involved in the loss of mitochondrial fractional area needs further exploration.

The vastus lateralis muscles of patients with COPD are characterised by a I to IIA to IIX fibre type shift [2]. Whether fibre type distribution is also abnormal in the tibialis anterior of COPD patients is presently unknown. Nevertheless, it is theoretically possible that for patients relatively less oxidative type-I fibres from both muscles were included in the analyses, resulting in the observed lower mitochondrial number. However, although it is not possible to identify fibre types from the electron microscopy images directly, it is possible to predict fibre types based on the width of the Z-lines with

TABLE 4 Scores (1–5) for the presence of fuel stores in vastus lateralis biopsies		
	Glycogen particle levels	Lipid droplet levels
Control		
1	2.5	3.4
2	4.3	1.7
3	3.6	1.3
4	3.7	2.6
Mean \pm sd	3.5 \pm 0.8	2.3 \pm 0.9
Patient		
1	4.7	1.2
2	2.9	2.1
3	3.6	1.3
4	3.6	3.9
5	3.8	1.7
6	3.8	1.4
Mean \pm sd	3.7 \pm 0.6	1.9 \pm 1

TABLE 5 Scores (1–5) for the presence of fuel stores in tibialis anterior biopsies		
	Glycogen particle levels	Lipid droplet levels
Control		
5	1.9	2.4
6	2.9	1.4
7	3.5	1.5
8	3.2	2.0
9	2.9	1.8
10	0.7	0.5
Mean \pm sd	2.5 \pm 1	1.6 \pm 0.6
Patient		
7	2.0	1.2
8	3.0	1.9
9	1.5	1.9
10	3.1	1.6
11	3.8	1.7
12	3.8	1.4
Mean \pm sd	2.9 \pm 1	1.6 \pm 0.3

~83% accuracy (type-I: 128 ± 10 nm; type-IIA: 104 ± 8.5 nm; type-IIX: 88 ± 9.1 nm) with no mismatching between types I and IIX [18]. In the current study, comparing the Z-line widths of the vastus lateralis and the tibialis anterior illustrates that type-I fibre proportions are indeed higher in the latter (although this was not performed in the same subjects). The mean Z-line width in the muscles studied was not different between patients and controls, indicating that any observed differences in mitochondrial density are, at least partly, independent of the fibre type distribution. The present authors also previously showed that oxidative enzyme capacity within a specific fibre type is reduced in vastus lateralis biopsies of patients with COPD [2]. Even despite the fact that patients of the tibialis anterior analysis seemed more severely diseased than those of the vastus lateralis analysis based on FEV₁, mitochondrial fractional area is only reduced in the vastus lateralis. Therefore, it can be concluded that the vastus lateralis mitochondrial fractional area is reduced in COPD as compared with healthy subjects and that this by itself contributes to the loss of oxidative capacity in this muscle.

Reduced mitochondrial fractional area along with disturbed energy metabolism may lead to abnormal levels of glycogen and/or lipid stored in the muscle cell. The literature is not consistent regarding glycogen contents in peripheral muscle homogenates of COPD patients [22–24]. Recently, lipid content was examined histochemically in vastus lateralis muscle biopsies of COPD patients and was found to be decreased compared with healthy controls [25]. However, no electron microscopic data of intramuscular fuel stores has been reported for limb muscles of COPD patients. In the current study, no significant differences were found in the quantity scores of lipid and glycogen stores between patients with COPD and healthy subjects, indicating that there was no severe depletion or accumulation of these fuels. It is, however, possible that the power of the current study design is not sufficient to discover more nuanced differences. Furthermore, abnormalities can be expected especially after acute exercise, when these fuels are being used, since the present biopsies were obtained at rest.

There is no golden standard for mitochondrial morphometry but the basic standards are similar to the present authors' approach. Several micrographs were obtained from each sample and from these micrograph parameters, such as mitochondrial count, size and fractional area, are determined by, for example, point-counting using grids or computerised morphometry (as in the current study). Mitochondrial volume densities and Z-line widths reported in these studies are similar to the current findings [17, 18, 26, 27]. Two populations of mitochondria can be distinguished based on the subcellular localisation: 1) intermyofibrillar mitochondria are located between the contractile myofibrils; and 2) subsarcolemmal mitochondria are found adjacent to the sarcolemma, facing the sarcoplasmic site [28]. It is currently not completely clear whether these subtypes have distinct functions within the muscle cell. However, it has been suggested that subsarcolemmal mitochondria are involved in adenosine triphosphate (ATP) production for membrane transport and cytoplasmic reactions, whereas intermyofibrillar mitochondria are more efficient at producing ATP, that is used for muscle contraction [29]. Furthermore, 75% of the mitochondria are located in the

intermyofibrillar space [5]. For these and also some technical reasons, the current study focused on intermyofibrillar mitochondria.

In summary, the present authors showed that the number of mitochondria is reduced in two limb muscles of patients with chronic obstructive pulmonary disease. However, mitochondrial fractional area was only reduced in one muscle, namely the vastus lateralis. As mitochondria are the organelles in which most enzymes involved in oxidative metabolism reside, this loss of mitochondrial fractional area doubtlessly contributes to the impaired oxidative capacity in the vastus lateralis of patients with chronic obstructive pulmonary disease. Therefore, to further unravel the molecular mechanism of impaired muscle oxidative capacity in chronic obstructive pulmonary disease future studies should probably focus on key regulators of mitochondrial maintenance.

REFERENCES

- Whittom F, Jobin J, Simard PM, *et al.* Histochemical and morphological characteristics of the vastus lateralis muscle in patients with chronic obstructive pulmonary disease. *Med Sci Sports Exerc* 1998; 30: 1467–1474.
- Gosker HR, van Mameren H, van Dijk PJ, *et al.* Skeletal muscle fibre type shifting and metabolic profile in patients with COPD. *Eur Respir J* 2002; 19: 617–626.
- Maltais F, Simard AA, Simard C, Jobin J, Desgagnés P, LeBlanc P. Oxidative capacity of the skeletal muscle and lactic acid kinetics during exercise in normal subjects and in patients with COPD. *Am J Respir Crit Care Med* 1996; 153: 288–293.
- Jakobsson P, Jorfeldt L, Henriksson J. Metabolic enzyme activity in the quadriceps femoris muscle in patients with severe chronic obstructive pulmonary disease. *Am J Respir Crit Care Med* 1995; 151: 374–377.
- Elander A, Sjöström M, Lundgren F, Schersten T, Bylund-Fellenius AC. Biochemical and morphometric properties of mitochondrial populations in human muscle fibres. *Clin Sci (Lond)* 1985; 69: 153–164.
- Orozco-Levi M, Gea J, Lloreta JL, *et al.* Subcellular adaptation of the human diaphragm in chronic obstructive pulmonary disease. *Eur Respir J* 1999; 13: 371–378.
- Levine S, Kaiser L, Lefterovich J, Tikunov B. Cellular adaptations in the diaphragm in chronic obstructive pulmonary disease. *N Engl J Med* 1997; 337: 1799–1806.
- Ribera F, N'Guessan B, Zoll J, *et al.* Mitochondrial electron transport chain function is enhanced in inspiratory muscles of patients with chronic obstructive pulmonary disease. *Am J Respir Crit Care Med* 2003; 167: 873–879.
- Sánchez J, Brunet A, Medrano G, Debesse B, Derenne JP. Metabolic enzymatic activities in the intercostal and serratus muscles and in the latissimus dorsi of middle-aged normal men and patients with moderate obstructive pulmonary disease. *Eur Respir J* 1988; 1: 376–383.
- Pouw EM, Koerts-de Lang E, Gosker HR, *et al.* Muscle metabolic status in patients with severe COPD with and without long-term prednisolone. *Eur Respir J* 2000; 16: 247–252.
- Fabbri LM, Pauwels RA, Hurd SS, GOLD Scientific Committee, Global strategy for the Diagnosis, Management, and Prevention of Chronic Obstructive Pulmonary

- Disease: Gold Executive Summary updated 2003. *COPD* 2004; 1: 105–141.
- 12 Schols AM, Wouters EF, Soeters PB, Westerterp KR. Body composition by bioelectrical-impedance analysis compared with deuterium dilution and skinfold anthropometry in patients with chronic obstructive pulmonary disease. *Am J Clin Nutr* 1991; 53: 421–424.
 - 13 Quanjer P, Tammeling GJ, Cotes JE, Pedersen OF, Peslin R, Yernault JC. Lung volumes and forced ventilatory flows. Report Working Party Standardization of Lung Function Tests, European Community for Steel and Coal. Official Statement of the European Respiratory Society. *Eur Respir J* 1993; 6: Suppl. 16, 5–40.
 - 14 Bergstrom L. Muscle electrolytes in man. Determination by neutron activation analysis on needle biopsy specimens. A study on normal subjects, kidney patients, and patients with chronic diarrhea. *Scand J Clin Lab Invest* 1962; 68: 1–110.
 - 15 Dietrichson P, Coakley J, Smith PE, Griffiths RD, Helliwell TR, Edwards RH. Conchotome and needle percutaneous biopsy of skeletal muscle. *J Neurol Neurosurg Psychiatry* 1987; 50: 1461–1467.
 - 16 Desplanches D, Hoppeler H, Tuscher L, et al. Muscle tissue adaptations of high-altitude natives to training in chronic hypoxia or acute normoxia. *J Appl Physiol* 1996; 81: 1946–1951.
 - 17 Poggi P, Marchetti C, Scelsi R. Automatic morphometric analysis of skeletal muscle fibers in the aging man. *Anat Rec* 1987; 217: 30–34.
 - 18 Sjoström M, Angquist KA, Bylund AC, Friden J, Gustavsson L, Schersten T. Morphometric analyses of human muscle fiber types. *Muscle Nerve* 1982; 5: 538–553.
 - 19 Johnson MA, Polgar J, Weightman D, Appleton D. Data on the distribution of fibre types in thirty-six human muscles. An autopsy study. *J Neurol Sci* 1973; 18: 111–129.
 - 20 Lin J, Wu H, Tarr PT, et al. Transcriptional co-activator PGC-1 alpha drives the formation of slow-twitch muscle fibres. *Nature* 2002; 418: 797–801.
 - 21 Soriano FX, Liesa M, Bach D, Chan DC, Palacin M, Zorzano A. Evidence for a mitochondrial regulatory pathway defined by peroxisome proliferator-activated receptor- γ coactivator-1 α , estrogen-related receptor- α , and mitofusin 2. *Diabetes* 2006; 55: 1783–1791.
 - 22 Jakobsson P, Jorfeldt L, Brundin A. Skeletal muscle metabolites and fibre types in patients with advanced chronic obstructive pulmonary disease (COPD), with and without chronic respiratory failure. *Eur Respir J* 1990; 3: 192–196.
 - 23 Engelen MP, Schols AM, Does JD, Gosker HR, Deutz NE, Wouters EF. Exercise-induced lactate increase in relation to muscle substrates in patients with chronic obstructive pulmonary disease. *Am J Respir Crit Care Med* 2000; 162: 1697–1704.
 - 24 Pouw EM, Schols AM, van der Vusse GJ, Wouters EF. Elevated inosine monophosphate levels in resting muscle of patients with stable chronic obstructive pulmonary disease. *Am J Respir Crit Care Med* 1998; 157: 453–457.
 - 25 Russell AP, Somm E, Debigare R, et al. COPD results in a reduction in UCP3 long mRNA and UCP3 protein content in types I and IIa skeletal muscle fibers. *J Cardiopulm Rehabil* 2004; 24: 332–339.
 - 26 Desplanches D, Hoppeler H, Linossier MT, et al. Effects of training in normoxia and normobaric hypoxia on human muscle ultrastructure. *Pflügers Arch* 1993; 425: 263–267.
 - 27 Lampert E, Mettaufer B, Hoppeler H, Charlux A, Charpentier A, Lonsdorfer J. Structure of skeletal muscle in heart transplant recipients. *J Am Coll Cardiol* 1996; 28: 980–984.
 - 28 Cogswell AM, Stevens RJ, Hood DA. Properties of skeletal muscle mitochondria isolated from subsarcolemmal and intermyofibrillar regions. *Am J Physiol* 1993; 264: C383–C389.
 - 29 Mollica MP, Lionetti L, Crescenzo R, et al. Heterogeneous bioenergetic behaviour of subsarcolemmal and intermyofibrillar mitochondria in fed and fasted rats. *Cell Mol Life Sci* 2006; 63: 358–366.