



#### **OPEN ACCESS**

**EDITED BY** 

Vsevolod Konstantinov, Penza State University, Russia

REVIEWED BY

Yassine Otheman,
Sidi Mohamed Ben Abdellah University,
Morocco
Akira Monji,
Saga University, Japan
Difei Lu,
Peking University, China

\*CORRESPONDENCE

Xia Hong

☑ hongxia@pumch.cn

Jing Wei

RECEIVED 21 March 2023 ACCEPTED 07 April 2023 PUBLISHED 27 April 2023

#### CITATION

Geng W, Cui L, Li T, Liu X, Yao Y, Hong X, Zhu H, Lu L and Wei J (2023) Misdiagnosed psychiatric manifestations in a rare disease: a case report of secondary anxiety syndrome in Cushing's disease.

Front. Psychiatry 14:1190899. doi: 10.3389/fpsyt.2023.1190899

#### COPYRIGHT

© 2023 Geng, Cui, Li, Liu, Yao, Hong, Zhu, Lu and Wei. This is an open-access article distributed under the terms of the Creative Commons Attribution License (CC BY). The use, distribution or reproduction in other forums is permitted, provided the original author(s) and the copyright owner(s) are credited and that the original publication in this journal is cited, in accordance with accepted academic practice. No use, distribution or reproduction is permitted which does not comply with these terms.

# Misdiagnosed psychiatric manifestations in a rare disease: a case report of secondary anxiety syndrome in Cushing's disease

Wenqi Geng<sup>1</sup>, Lijia Cui<sup>2</sup>, Tao Li<sup>1</sup>, Xueqing Liu<sup>3</sup>, Yong Yao<sup>4</sup>, Xia Hong<sup>1\*</sup>, Huijuan Zhu<sup>2</sup>, Lin Lu<sup>2</sup> and Jing Wei<sup>1\*</sup>

<sup>1</sup>Department of Psychological Medicine, Peking Union Medical College Hospital, Chinese Academy of Medical Sciences and Peking Union Medical College, Beijing, China, <sup>2</sup>Department of Endocrinology, Key Laboratory of Endocrinology of National Health Commission, Peking Union Medical College Hospital, Chinese Academy of Medical Sciences and Peking Union Medical College, Beijing, China, <sup>3</sup>Department of Radiology, Peking Union Medical College Hospital, Chinese Academy of Medical Sciences and Peking Union Medical College, Beijing, China, <sup>4</sup>Department of Neurosurgery, Center for Pituitary Surgery, China Pituitary Disease Registry Center, China Pituitary Adenoma Specialist Council, Peking Union Medical College Hospital, Chinese Academy of Medical Sciences and Peking Union Medical College, Beijing, China

Diagnosing and treating secondary psychiatric symptoms with accuracy can be challenging in clinical settings. In this case study, we report on a female patient with Cushing's disease who was misdiagnosed with anxiety disorder during her first psychiatric visit. Following initial ineffective psychiatric intervention, unexplained hypokalemia, and hypothyroidism, the patient visited the endocrinology clinic and was diagnosed with Cushing's disease. During the medical and surgical procedures that followed, high doses of psychotropic medication were continued to treat persisting anxiety. After discharge, the patient developed autonomic dysfunction and impaired consciousness. Upon readmission, serotonin syndrome due to inappropriate psychiatric medication was diagnosed. The management of secondary psychiatric syndromes must be adapted to changes in the patient's primary condition, which necessitates interdisciplinary collaboration in general hospital settings.

KEYWORDS

anxiety disorders, Cushing syndrome, pituitary adenoma, serotonin, referral and consultation

#### 1. Introduction

Managing secondary psychiatric symptoms can be challenging, especially for rare medical conditions with little experience in therapy. Cushing's syndrome (CS), also known as hypercortisolism, is characterized by hypercortisolemia with various causes. As a rare condition, its incidence is estimated to be 2–3 per million per year (1, 2). The term Cushing's disease (CD) refers to CS caused by pituitary adrenocorticotropic hormone (ACTH) adenomas. Hypercortisolism predisposes patients to psychopathology, mainly depression and anxiety symptoms (3). After cortisol normalization leading to remission of CS, improvements of previous psychiatric alterations may occur to some extent gradually over time, although there is controversy as to complete recovery (4). To our knowledge, there have been a few reports on the trajectories of anxiety symptoms after recovery from CS (5–7), but no specific experience in treating anxiety in patients with CS

have been shared. Herein, we report a case of CD that was initially misdiagnosed with primary anxiety disorder and major depressive episode, and which developed serotonin syndrome due to psychiatric medication after surgical removal of ACTH adenoma.

## 2. Case presentation

# 2.1. Outpatient visits and hospitalization in psychiatric facility

A 47-year-old woman, accompanied by her husband, voluntarily visited the psychiatric clinic after 2 months of anxiety, weight loss and sleep problems linked to work stress. The patient complained of constant nervousness, muscular tension, restlessness, sweating, heart palpitations, dizziness, and epigastric discomfort. She has been exhibiting obsessive behavior since adolescence. The patient has no family history of mental disorders or severe physical diseases. Laboratory tests, including complete hemogram, electrolytes (sodium, potassium, calcium, magnesium, chlorine), and thyroid function, were all within normal range. For a preliminary diagnosis of anxiety disorder, unspecified, paroxetine 20 mg/d and lorazepam 1.5 mg/d were prescribed. Lorazepam was changed to clonazepam 4 mg/d after one week due to unresolved anxiety, restlessness, and insomnia. Following a panic attack, the patient visited the emergency department, which revealed hypokalemia (potassium 3.0 mmol/l). She gradually developed depression and delusions as more symptoms appeared, convinced that all physical symptoms were signs of severe organ dysfunction, which led her to have suicidal thoughts. Following a suicide attempt, she was involuntarily admitted to another psychiatric facility. During hospitalization, blood tests revealed persistent hypokalemia and progressive hypothyroidism, which could not be fully explained by inadequate dietary intake. Immunologic markers, including autoantibodies, immunoglobins, and complements, were not remarkable. A CT scan of the head yielded no significant findings. Electroconvulsive therapy and a variety of medications were utilized to treat major depressive episode with nihilistic delusion, as shown in Figure 1. Upon discharge, the patient achieved clinical remission of depression. Nevertheless, anxiety was still present, and an undiscovered physical condition was suspected.

# 2.2. Discovery and surgery of pituitary microadenoma

After presenting to the Department of Endocrinology, the patient underwent an enhanced MRI of the head and found a microadenoma 0.3 cm in diameter to the right side of the lower pituitary gland, as shown in Figure 2. In a further review of symptoms, the patient recalled a rounder face and increased waist circumference prior to anxiety symptoms, and amenorrhea following anxiety symptoms and reduced food intake. Purple striae and buffalo hump were absent, as were signs of secondary diabetes, hypertension, or osteoporosis. Laboratory tests revealed elevated serum free cortisol, ACTH, and 24-h urinary free cortisol (24-h UFC), and the phenomenon that 24-h UFC and serum cortisol was not suppressed after low-dose dexamethasone suppression test, all indicated the diagnosis of CS. Elevated ACTH suggested the possibility of ACTH-dependent CS. Furthermore, bilateral petrosal sinus sampling (BIPSS) with desmopressin stimulation test showed inferior petrosal sinus/

peripheral (IPS/P) ACTH gradient at baseline as 3.1, and IPS/P ACTH gradient after desmopressin stimulation as 10.6. Taking all of the above into account, the patient was diagnosed with CD (8) and subsequently transferred to the Department of Neurosurgery for pituitary microadenoma resection. Psychiatric medication was not discontinued or reduced until the day of surgery. The day after surgery, the patient developed tachycardia, tachypnea, elevated temperatures, tremors, and strong anxiety. Over the next few days, her condition progressed to hypovolemic shock. She refused to take oral medication and refused to cooperate with verbal responses. Considering that the above-mentioned manifestations are due to postoperative adrenal insufficiency, hydrocortisone supplementation was introduced. All psychiatric medications were resumed to alleviate anxiety. After resumption of medication, extrapyramidal symptoms were observed during psychiatric consultations, which prompted recommendations for tapering psychotropic agents. Before discharge, the patient maintained the preoperative dose of all antidepressants, anxiolytics, and antipsychotics because her anxiety had not improved.

## 2.3. Readmission with severe medical condition

One week after discharge, the patient was again admitted to the emergency department with a high fever, tachycardia, hypertension, and impaired consciousness. The initial diagnosis was secondary adrenal insufficiency after excluding infection. Physical examination indicated tremor, dysarthria, increased muscle tone in the extremities and neck, and myoclonic manifestations of the lower extremities, all of which could not be fully explained by adrenal insufficiency. A psychiatric follow-up consultation revealed that the patient was still taking multiple antidepressants due to persistent anxiety, raising the possibility of serotonin syndrome. Serotoninergic medications were recommended to be discontinued despite the discovery of normal creatine kinase level, with only clonazepam remaining to treat anxiety. Blood pressure, heart rate, and temperature all decreased to normal the next day, as did muscle spasticity. The patient's subjective anxiety slowly subsided by the time she was discharged 4 weeks later. Clonazepam was gradually replaced by estazolam due to daytime sleepiness. The trajectories of serum cortisol, ACTH, and creatine kinase are shown in Figure 3. During the one-month follow-up after discharge, the patient expressed concern for her health and made plans to eventually resume family and work responsibilities once her condition stabilized.

#### 3. Discussion

This case report describes the management of psychiatric symptoms of a patient with Cushing's disease. Symptomatic treatment based on improvement of the primary condition is the guiding principle for the treatment of secondary psychiatric syndromes. Managing psychiatric symptoms can be challenging, however, for rare medical conditions with little experience in therapy.

### 3.1. Anxiety throughout the illness course

Although the patient has experienced a depressive episode with delusional symptoms, anxiety is the psychiatric manifestation that

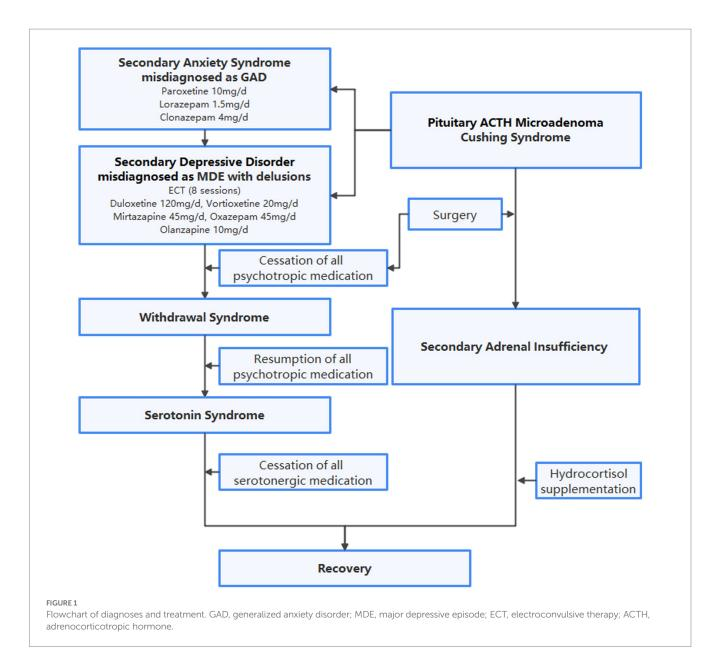

persists throughout the course of the illness. With the hypothalamo-pituitary—adrenal (HPA) axis playing a crucial role, anxiety and stress responses are closely related (9, 10). The high prevalence of psychiatric symptoms in CD may be explained by structural and functional changes in the central nervous system, including the hippocampus (11) and amygdala (12, 13), caused by chronic hypercortisolism and HPA axis dysfunction (4). In addition, CD, as a chronic disease, can also cause serious dysfunction and impair quality of life, resulting in adaptation difficulties that frequently result in the development of anxiety and depressive symptoms (14). Since the patient's insidious physical symptoms predated the onset of anxiety symptoms in this case but did not result in significant psychosocial stress, we assume that anxiety is more neurobiological in nature.

The possibility of some gradual improvement in previous psychiatric alterations over time after cortisol normalization results in CS remission is debatable (4). Some studies suggest that anxiety symptoms tend to improve over time, although subclinical or trait anxiety may remain (6, 7, 15). Secondary adrenal insufficiency is

another point to take into account. It has been demonstrated that primary adrenal insufficiency can manifest a variety of possible psychiatric symptoms, such as psychosis, depression, and anxiety (16). In addition, there have been reports of psychosis and delirium in secondary adrenal insufficiency as a result of opiate replacement medication (17), radiotherapy of pituitary adenoma (18), and empty sella syndrome (19). In this case, the patient's continued concern for her health after discharge may be explained by psychosocial reactions associated with disease adaptation. Despite this, secondary adrenal insufficiency cannot be completely ruled out.

# 3.2. Psychotropic medications for secondary psychiatric syndromes

Endocrine disorders are a frequent cause of secondary anxiety syndrome (20). Persistence of affective disorders associated with prior hypercortisolism can have a sustained impact on well-being and quality

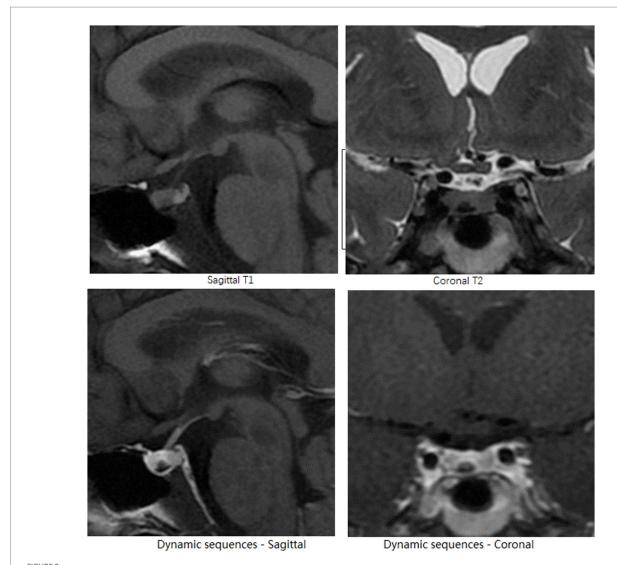

Head MRI. On the right side of the pituitary gland, the pituitary microadenoma, appears as a nodular lesion with a hypointense signal on sagittal T1-and coronal T2-weighted pre-enhanced MRI images, and demonstrates delayed hyperenhancement on dynamic sequences.

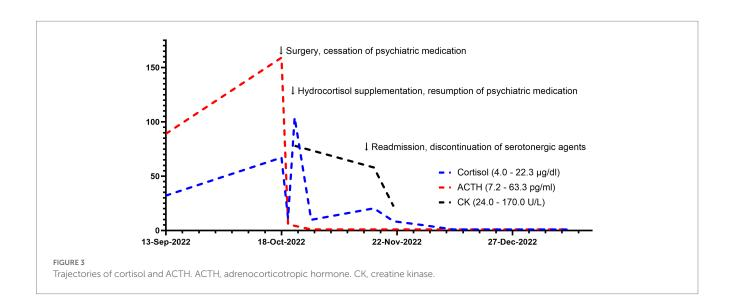

of life in patients (21, 22). Psychiatric medications, such as antidepressants, anxiolytics, and antipsychotics, are typically viewed as treatments that alleviate symptoms and are prescribed both prior to and after diagnosis (21, 23). In this case, the patient's initial symptoms of anxiety were unresponsive to regular treatment. One anxiolytic and one antipsychotic were added to three full-dose antidepressants, and anxiety persisted until additional abnormal blood test results were found. Subsequently, the patient underwent a rollercoaster of dose adjustments before and after surgery. Withdrawal syndrome frequently results from abrupt discontinuation of high doses of antidepressants, antipsychotics, and anxiolytics (24). Sudden cessation of antidepressants will result in a sharp drop in serotonin concentration, which will increase anxiety and depressive symptoms (25). We speculate that cortisol's aggravation of anxiety symptoms gradually diminishes after pituitary adenoma has been surgically removed. Resuming the same dose of antidepressants results in the development of serotonin syndrome because the actual serotonin level is significantly higher than what is required. Meanwhile, the combination of the three antidepressants itself predisposes the patient to serotonin syndrome. Clinical differential diagnosis is extremely challenging because both serotonin syndrome and secondary adrenal insufficiency can lead to hyperthermia, autonomic dysfunction, and impaired consciousness (16, 18). Nevertheless, we made the decision to discontinue serotonergic medications and only retain benzodiazepines in this case, as the patient's presentation clearly matched serotonin syndrome. Another evidence to support serotonin syndrome versus secondary adrenal insufficiency was that at the occurrence of hyperthermia, autonomic dysfunction, and impaired consciousness, the patient was still taking hydrocortisone 60 mg/d which is beyond the physiological dose. The patient's subsequent improvement was, in fact, consistent with the characteristics of rapid remission of serotonin syndrome (26, 27). It is essential to regularly evaluate symptoms of secondary psychiatric syndromes alongside the improvement of the primary condition, while psychiatric medications must be modified accordingly to reduce adverse effects and prevent serious consequences.

In conclusion, organic anxiety should be taken into account when the conventional anxiolytic regimen does not respond well. It is not advisable to combine multiple full-dose antidepressants, which significantly increases the risk of developing serotonin syndrome. The management of secondary psychiatric symptoms must be adapted to changes in the patient's primary condition. To support optimal outcomes in secondary psychiatric syndromes, multidisciplinary collaboration and routine follow-up should be emphasized.

## Data availability statement

The raw data supporting the conclusions of this article will be made available by the authors, without undue reservation.

### References

- 1. Lindholm J, Juul S, Jorgensen JO, Astrup J, Bjerre P, Feldt-Rasmussen U, et al. Incidence and late prognosis of cushing's syndrome: a population-based study. *J Clin Endocrinol Metab*. (2001) 86:117–23. doi: 10.1210/jcem.86.1.7093
- 2. Arnardóttir S, Sigurjonsdóttir HA. The incidence and prevalence of Cushing's disease may be higher than previously thought: results from a retrospective study in Iceland 1955 through 2009. *Clin Endocrinol*. (2011) 74:792–3. doi: 10.1111/j.1365-2265.2010.03961.x

#### **Ethics statement**

The studies involving human participants were reviewed and approved by The Ethics Committee of Peking Union Medical College Hospital. The patients/participants provided their written informed consent to participate in this study. Written informed consent was obtained from the individual(s) for the publication of any potentially identifiable images or data included in this article.

### **Author contributions**

WG, XH, and JW: conceptualization. WG, TL, and XL: data curation. WG: writing–original draft. WG, XH, and LC: writing–review and editing. JW, YY, HZ, and LL: supervision. All authors contributed to the article and approved the submitted version.

## **Funding**

This work was supported by the Capital Funds for Health Improvement and Research (grant number: CFH 2022-2-4012) and the STI2030-Major Projects (grant number: 2021ZD0202001). Funders played no role in the content of this article.

## Acknowledgments

The authors would like to express their gratitude to the patient and her family, as well as to the entire medical staff who participated in the patient's treatment.

#### Conflict of interest

The authors declare that the research was conducted in the absence of any commercial or financial relationships that could be construed as a potential conflict of interest.

#### Publisher's note

All claims expressed in this article are solely those of the authors and do not necessarily represent those of their affiliated organizations, or those of the publisher, the editors and the reviewers. Any product that may be evaluated in this article, or claim that may be made by its manufacturer, is not guaranteed or endorsed by the publisher.

- 3. Sonino N, Fava GA. Psychiatric disorders associated with Cushing's syndrome: epidemiology, pathophysiology and treatment. *CNS Drugs.* (2001) 15:361–73. doi: 10.2165/00023210-200115050-00003
- 4. Santos A, Resmini E, Pascual JC, Crespo I, Webb SM. Psychiatric symptoms in patients with Cushing's syndrome: prevalence, diagnosis and management. *Drugs*. (2017) 77:829–42. doi: 10.1007/s40265-017-0735-z

- 5. Kelly WF, Kelly MJ, Faragher B. A prospective study of psychiatric and psychological aspects of Cushing's syndrome.  $Clin\ Endocrinol.\ (1996)\ 45:715-20.\ doi: 10.1046/j.1365-2265.1996.8690878.x$
- 6. Tiemensma J, Biermasz NR, Middelkoop HA, van der Mast RC, Romijn JA, Pereira AM. Increased prevalence of psychopathology and maladaptive personality traits, after long-term cure of Cushing's disease. *J Clin Endocrinol Metab.* (2010) 95:E129–41. doi: 10.1210/jc.2010-0512
- 7. Dimopoulou C, Ising M, Pfister H, Schopohl J, Stalla GK, Sievers C. Increased prevalence of anxiety-associated personality traits in patients with Cushing's disease: a cross-sectional study. *Neuroendocrinology*. (2013) 97:139–45. doi: 10.1159/000338408
- 8. Chen S, Chen K, Wang S, Zhu H, Lu L, Zhang X, et al. The optimal cut-off of BIPSS in differential diagnosis of ACTH-dependent Cushing's syndrome: is stimulation necessary? *J Clin Endocrinol Metab.* (2020) 105:dgz 194. doi: 10.1210/clinem/dgz194
- 9. Wardenaar KJ, Vreeburg SA, van Veen T, Giltay EJ, Veen G, Penninx BWJH, et al. Dimensions of depression and anxiety and the Hypothalamo-pituitary-adrenal Axis [J]. *Biol Psychiatry*. (2011) 69:366–73. doi: 10.1016/j.biopsych.2010.09.005
- 10. Pêgo J M, Sousa J C, Almeida O, Sousa N. Stress and the Neuroendocrinology of Anxiety Disorders. Springer: Berlin. (2009): 97–118.
- 11. de Kloet ER, Joëls M, Holsboer F. Stress and the brain: from adaptation to disease. *Nat Rev Neurosci.* (2005) 6:463–75. doi: 10.1038/nrn1683
- 12. Duvarci S, Paré D. Glucocorticoids enhance the excitability of principal basolateral amygdala neurons. *J Neurosci.* (2007) 27:4482–91. doi: 10.1523/JNEUROSCI.0680-07.2007
- 13. Yang TT, Simmons AN, Matthews SC, Tapert SF, Bischoff-Grethe A, Frank GKW, et al. Increased amygdala activation is related to heart rate during emotion processing in adolescent subjects. *Neurosci Lett.* (2007) 428:109–14. doi: 10.1016/j.neulet.2007.09.039
- 14. Pivonello R, Isidori AM, De Martino MC, Newell-Price J, Biller BM, Colao A. Complications of Cushing's syndrome: state of the art. *Lancet Diabetes Endocrinol.* (2016) 4:611–29. doi: 10.1016/S2213-8587(16)00086-3
- 15. Starkman MN, Giordani B, Gebarski SS, Schteingart DE. Improvement in mood and ideation associated with increase in right caudate volume. *J Affect Disord.* (2007) 101:139–47. doi: 10.1016/j.jad.2006.11.007
- 16. Anglin RE, Rosebush PI, Mazurek MF. The neuropsychiatric profile of Addison's disease: revisiting a forgotten phenomenon. *J Neuropsychiatry Clin Neurosci.* (2006) 18:450–9. doi: 10.1176/jnp.2006.18.4.450

- 17. Perry BI. A psychiatric presentation of adrenal insufficiency: A case report. Prim Care Companion CNS Disord. (2015) 17:15101819. doi: 10.4088/PCC.15101819
- 18. Brykalski J, Papierska L, Załuska M. Acute psychosis in the course of treatment of acute adrenal crisis with hydrocortisone in the patient with secondary adrenal insufficiency a case study. *Psychiatr Pol.* (2015) 49:673–81. doi: 10.12740/PP/28342
- 19. Chen HC, Sung CC. A young man with secondary adrenal insufficiency due to empty Sella syndrome. *BMC Nephrol.* (2022) 23:81. Published 2022 Feb 25. doi: 10.1186/s12882-022-02699-6
- 20. Stern TA, Fricchione GL, Cassem NH, Smith F, Fricchione G, Rosenbaum J. *Masssachusetts General Hospital Handbook of General Hospital Psychiatry*, 6/E. Amsterdam: Elsevier Inc. (2020).
- 21. Bride MM, Crespo I, Webb SM, Valassi E. Quality of life in Cushing's syndrome. Best Pract Res Clin Endocrinol Metab. (2021) 35:101505. doi: 10.1016/j.
- 22. Fleseriu M, Auchus R, Bancos I, Ben-Shlomo A, Bertherat J, Biermasz NR, et al. Consensus on diagnosis and management of Cushing's disease: a guideline update. *Lancet Diabetes Endocrinol.* (2021) 9:847–75. doi: 10.1016/S2213-8587(21)00235-7
- 23. Bengtsson D, Ragnarsson O, Berinder K, Dahlqvist P, Edén Engström B, Ekman B, et al. Psychotropic drugs in patients with Cushing's disease before diagnosis and at long-term follow-up: a Nationwide study. *J Clin Endocrinol Metabol.* (2021) 106:1750–60. doi: 10.1210/clinem/dgab079
- 24. Palmer EG, Sornalingam S, Page L, Cooper M. Withdrawing from SSRI antidepressants: advice for primary care [J]. *Br J Gen Pract.* (2023) 73:138–40. doi: 10.3399/bjgp23X732273
- 25. Horowitz MA, Taylor D. Tapering of SSRI treatment to mitigate withdrawal symptoms. *Lancet Psychiatry*. (2019) 6:538–46. doi: 10.1016/S2215-0366(19)30032-X
- 26. Boyer EW, Shannon M. The serotonin syndrome [published correction appears in N Engl J med. 2007 Jun 7; 356 (23): 2437] [published correction appears in N Engl J Med. 2009 Oct 27; 361 (17): 1714]. N Engl J Med. (2005) 352:1112–20. doi: 10.1056/NEIMra041867
- 27. Mills KC. Serotonin syndrome. A Clin Update Crit Care Clin. (1997) 13:763–83. doi: 10.1016/s0749-0704(05)70368-7