NEURO-IMAGES



Cerebellar cryptococcomas

Carlo Manco¹ · Nicola De Stefano¹ · Roberto Marconi²

Received: 9 January 2023 / Accepted: 19 January 2023 © The Author(s) 2023

Keywords Cerebellar cryptococcomas · MRI · CSF analysis

A 72-year-old man, trader, from Central America was admitted to the neurologic unit in Grosseto after 2 weeks onset of balance disturbances and headache. Two days before, a low-grade fever developed, and his wife brought him to the hospital. Neurological examination showed dysarthria, bilateral nystagmus, and ataxia. Brain CT showed multiple low-density non-enhancing cerebellar lesions and diffuse cerebellar edema (Fig. 1). Brain MRI revealed multiple hyperintense areas in T2-weighted sequences in the whole cerebellum, with diffusion restriction in DWI, no enhancement post-gadolinium infusion (Figs. 1 and 2).

Virological tests and HIV screening were negative. Chest-RX was unremarkable. CSF analysis documented hypoglycorrachia, hyperproteinorrachia, pleomorphic pleocytosis, and yeast cells. Film-array detected *Cryptococcus neoformans/gattii*. CSF culture and serum antigen (titer 1: 1024) were positive for *Cryptococcus neoformans*. Hematological investigations revealed idiopathic CD4 lymphocytopenia. The patient received therapy with high doses of amphotericin B and fluconazole for 2 weeks, followed by fluconazole for 6 months.

Cryptococcosis is an important infection recognized for its ability to cause meningoencephalitis, especially in immunocompromised hosts, although it can occur in immunocompetent hosts [1].

Risk factors for cryptococcosis are HIV infection, diabetes, and idiopathic CD4 lymphocytopenia; in many cases, infection occurs through inhalation of the microorganism [1, 2]. A focal parenchymal mass known as a cerebral cryptococcoma may follow disseminated infection with Cryptococcus spp; in 73% of cases, it is associated with edema and is most frequently localized in the basal ganglia, thalamus, and cerebellum [2]. Symptoms such as headache, fever, or mental status changes may appear initially and be sneaky but should warrant diagnostic testing [1]. Brain CT can help detect cryptococcomas although its sensitivity is lower than that of brain MRI [1]. Cerebral cryptococcomas can be a diagnostic challenge and are often confused at neuroimaging with dilated perivascular spaces, embolic stroke, and inflammatory or malignant processes [2]. DWI abnormalities likely reflect cellular infiltration and the presence of high protein fluid and have been described in fungal cerebritis [3]. The lesions' little or no contrast enhancement in MRI can be a valid aid in the differential diagnosis of tumors or inflammatory processes, which are usually associated with uptake contrast lesions.

The right neuroradiological framework can point to appropriate diagnostic tests, favoring a timely antifungal therapy.

Published online: 26 January 2023



[☐] Carlo Manco carlooo95.cm@gmail.com

Centre of Precision and Translational Medicine; Medicine, Surgery and Neuroscience Department, University of Siena, Siena, Italy

Unit of Neurology, Cardio-Thoracic-Neuro-Vascular Department, Misericordia Hospital, Grosseto, Italy

Fig. 1 A CT brain showing cerebellar hypodense lesions (arrow); B and C axial T2-weighted MRI sequences showing hyperintense focal parenchymal masses (arrowheads); D post-gadolinium MRI sequence showing no contrast enhancement (arrows)

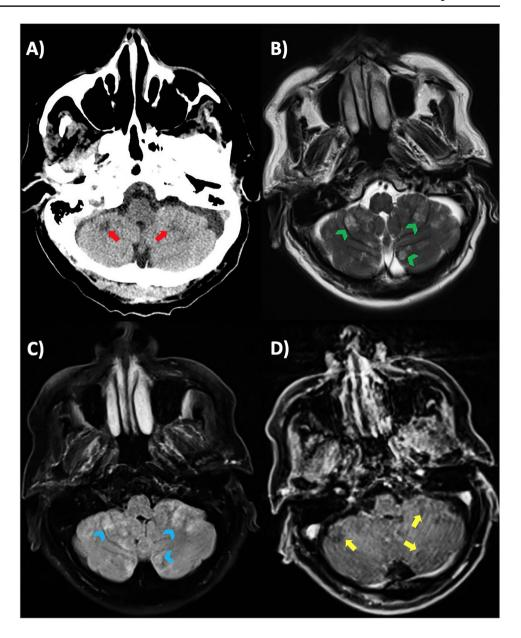



Fig. 2 A Coronal slice showing exclusively cerebellar involvement (arrowheads). B Cerebellar diffusion restriction due to parenchymal lesions (arrows)

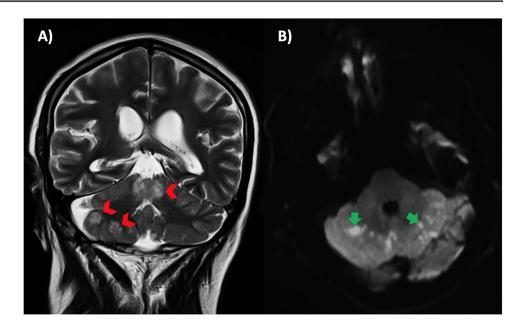

Authors' contributions All the authors contributed to the analysis and interpretation of data and the writing of the manuscript.

Funding Open access funding provided by Università degli Studi di Siena within the CRUI-CARE Agreement.

Declarations

Ethics approval NA.

Consent to participate Informed consent was obtained from the described patient.

Consent for publication Informed consent was obtained from the described patient.

Conflict of interest The authors declare no competing interests.

Open Access This article is licensed under a Creative Commons Attribution 4.0 International License, which permits use, sharing, adaptation, distribution and reproduction in any medium or format, as long as you give appropriate credit to the original author(s) and the source, provide a link to the Creative Commons licence, and indicate if changes were made. The images or other third party material in this article are included in the article's Creative Commons licence, unless indicated

otherwise in a credit line to the material. If material is not included in the article's Creative Commons licence and your intended use is not permitted by statutory regulation or exceeds the permitted use, you will need to obtain permission directly from the copyright holder. To view a copy of this licence, visit http://creativecommons.org/licenses/by/4.0/.

References

- Zavala S, Baddley JW (2020) Cryptococcosis. Semin Respir Crit Care Med 41(1):69–79. https://doi.org/10.1055/s-0039-3400280
- Chastain DB, Rao A, Yaseyyedi A, Henao-Martínez AF, Borges T, Franco-Paredes C (2022) Cerebral cryptococcomas: a systematic scoping review of available evidence to facilitate diagnosis and treatment. Pathogens 11(2):205. https://doi.org/10.3390/pathogens11020205
- 3. Gaviani P et al (2005) Diffusion-weighted imaging of fungal cerebral infection. AJNR Am J Neuroradiol 26(5):1115–1121

Publisher's note Springer Nature remains neutral with regard to jurisdictional claims in published maps and institutional affiliations.

