

Functional brain imaging: a brief overview of imaging techniques and their use in human and canine anxiety research

Angststoornissen: de verschillende technieken van functionele hersenbeeldvorming en de bevindingen bij mens en hond met angststoornissen

¹S. Vermeire, ²K. Audenaert, ¹E. Vandermeulen, ¹R. De Meester, ¹H. van Bree, ^{1,3}A. Dobbeleir, ¹K. Peremans

¹Department of Veterinary Medical Imaging and Small Animal Orthopaedics, Faculty of Veterinary Medicine, Ghent University, Merelbeke, Belgium

²Department of Psychiatry and Medical Psychology, Faculty of Medical and Health Sciences, Ghent University, Ghent, Belgium

³Department of Nuclear Medicine, Faculty of Medicine and Health Sciences, Ghent University, Ghent, Belgium

kathelijne.peremans@ugent.be

ABSTRACT

When used in combination with specific radioactive markers, functional imaging modalities such as Single Photon Emission Computed Tomography (SPECT) and Positron Emission Tomography (PET) enable the visualization of several neurotransmitter receptors and transporters, as well as of the perfusion and metabolism of the brain.

This paper gives an overview of the functional imaging techniques, as well as of the studies that have been performed on humans and canines with anxiety disorders. Thus far, most of the research in this field has been focused on brain perfusion and the serotonergic and dopaminergic neurotransmitters, and less on gamma-aminobutyric acid (GABA), glutamate, norepinephrine and the hypothalamic-pituitary-adrenal (HPA) axis.

SAMENVATTING

Aan de hand van functionele beeldvormingstechnieken, zoals *Single Photon Emission Computed Tomography* (SPECT) en *Positron Emission Tomography* (PET), en de bijpassende radioactieve merkers kunnen receptoren en transporters van neurotransmittersystemen in beeld gebracht worden. Ook de hersenperfusie en het hersenmetabolisme kunnen met diezelfde modaliteiten bepaald worden.

In dit artikel worden de technische specificaties van de verschillende beeldvormingsmodaliteiten kort aangekaart. In tweede instantie worden de functionele beeldvormingsstudies die handelen over angststoornissen bij mens en hond, besproken. Hierbij wordt voornamelijk over hersenperfusie en het serotonerge en dopaminerge systeem gerapporteerd en minder over gamma-aminobutyrat (GABA), glutamaat, norepinefrine en de hypothalamische-hypofysaire bijknieras (HPA).

INTRODUCTION

Research on abnormal behavior in small animals, and especially in dogs (Cyranoski, 2010), has become increasingly important in the last couple decades due to the growing public interest in companion animals, which parallels the increasing demand for more fundamental veterinary health care. This has paved the way to introducing new tools such as functional imaging modalities in canine behavioral medicine, in addition to the standard diagnostic tools such as anamnesis, behavioral consultation, blood work, behavioral questionnaires and structural imaging modalities. The functional imaging modalities of Single Photon Emission Computed Tomography (SPECT) and Positron Emission Tomography (PET), which have recently entered the scene of veterinary behavioral medicine, offer the possibility to demonstrate relationships between

disturbances in certain brain regions and neurotransmitter systems and certain behavior disturbances (Peremans *et al.*, 2003a; Vermeire *et al.*, 2010; Irimajiri *et al.*, 2010). Research focusing on physiological brain alterations leads to insights into the pathophysiology of the disease, thus enabling correct diagnosis and treatment.

This manuscript aims to give a brief overview of the available functional imaging techniques and to review present research findings in human and animal anxiety disorders based on functional brain imaging modalities.

Functional brain imaging modalities

The available functional imaging modalities are not invasive, yet they are *in vivo* techniques that can look beyond the structural abnormalities and detect disturbances at the neuron level by imaging brain systems

such as the neurotransmitter systems, cerebral blood flow and brain glucose metabolism.

The three main neuroimaging modalities are briefly explained below.

Single Photon Emission Computed Tomography (SPECT)

After intravenous injection of a gamma ray (photon) emitting radiopharmaceutical, SPECT cameras can register the distribution of these photons within the patient. This tomographic nuclear imaging modality consists of gamma ray detectors which rotate around the patient's axis. Each detector consists of a collimator, a sodium iodine crystal and photomultiplier tubes (Clifford and Daniel, 2006). Collimators, which are made of lead and exist in different shapes and thicknesses, allow only photons coming from a specific direction to enter the crystal. Photons not coming from the specific direction are absorbed by the collimator and consequently do not reach the crystal. The crystal is a crucial part of the apparatus, as it registers the photons and converts them into light signals. Finally, the photomultiplier tubes convert the light signals into a measurable electric current which, after reconstruction, results in a 3-dimensional image that can be viewed as multiple 2-dimensional images in the 3 spatial planes (horizontal, transversal and sagittal) (Figure 1).

^{99m}Tc Technetium (^{99m}Tc) is the most often used isotope in SPECT imaging (Kowalsky, 2006). The short half-life (6 hours), the emission of only gamma rays, the gamma ray energy of 142 keV, the availability of ready-to-use pharmaceutical kits and the easy access to it (through the Molybdeen generator) makes ^{99m}Tc the ideal radionuclide for SPECT imaging. In Table 1 the commercially available radiopharmaceuticals for brain single photon emission computed tomography and positron emission tomography are presented, as well as the advantages and disadvantages of both techniques. As can be seen in Table 1, radiopharmaceuticals systematically have two compounds: a chemical substance (e.g. ethyl cysteinate dimer (ECD) or fluorodeoxyglucose (FDG)) which directs the radiopharmaceutical to

a certain target, and a radioactive marker (e.g. ^{99m}Tc or ^{18}F) which enables the radiopharmaceutical to be imaged. For instance, labeling the chemical substance FDG with the radioactive marker ^{18}F enables the analysis of the glucose metabolism in the regions of interest.

^{99m}Tc -ethyl cysteinate dimer (ECD; Neurolite, Bristol-Myers Squibb) is an example of a SPECT tracer used to assess the regional cerebral blood flow (rCBF) *in vivo* (Leveille, 1992). This lipophilic radiopharmaceutical undergoes rapid uptake in the brain (i.e. within the first minutes after intravenous injection) through the blood-brain barrier by transcellular lipophilic diffusion. Once intracellular, it is trapped within the brain (by de-esterification into a hydrophilic compound) in local concentrations proportional to the local cerebral blood flow (Leonard *et al.*, 1986), and this brain distribution remains stable for at least two hours (Leveille *et al.*, 1992). Since the rCBF is closely linked to the regional brain metabolism and regional neural activity (i.e. in the event of an increase in brain activity, a higher oxygen and metabolite supply is required, which is provided for by increased perfusion), imaging of the rCBF using SPECT ^{99m}Tc -ECD makes it possible to study the regional neuronal function (Warwick, 2004).

Positron Emission Tomography (PET)

Positron emission tomography is also a tomographic nuclear imaging technique, but it uses positron emitting radiopharmaceuticals. PET imaging is based on the positron-electron annihilation reaction, which induces the production of two 511keV gamma rays traveling in opposite directions (Matwichuk-Bassett and Berry, 2006). It is only when two gamma rays are thus detected traveling simultaneously in opposite directions that an event is registered. The use of such a coincidence registration method makes collimation superfluous, thereby increasing the sensitivity of PET over SPECT. Due to the unknown distance the positron will travel before the positron-electron annihilation occurs, i.e. the so-called positron range, the precise origin of the radiopharmaceutical cannot be localized with conventional PET cameras (Figure 2). However, even taking this intrinsic limitation into account, PET spatial resolution (3-4mm) remains better than that obtained with conventional SPECT systems (7-9mm) (Rahmin and Zaidi, 2008). The high cost and the need for a nearby cyclotron due to the very short half-life of PET isotopes are the main disadvantages (Table 1).

Functional Magnetic Resonance Imaging (fMRI)

Functional magnetic resonance imaging is a very recent functional imaging modality that is based on the blood oxygenation level and concurrent changes in magnetic signals that are observed while the patient is presented with a stimulus or is required to perform a specific task (Malhi and Lagopoulos, 2008). Hemoglobin can occur either in an oxygenated or in a deoxygenated

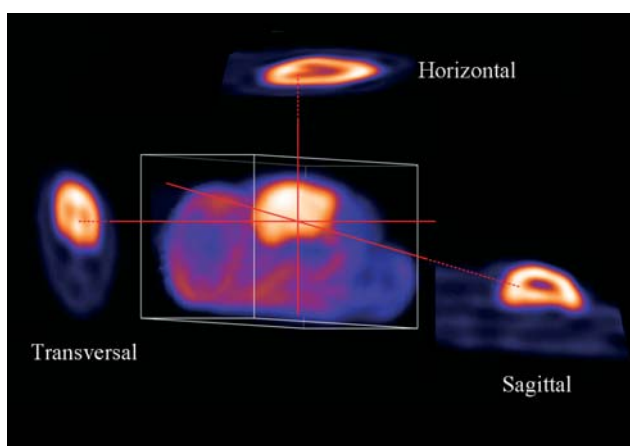

Figure 1. A canine brain is displayed in the 3 spatial planes (horizontal, sagittal and transverse).

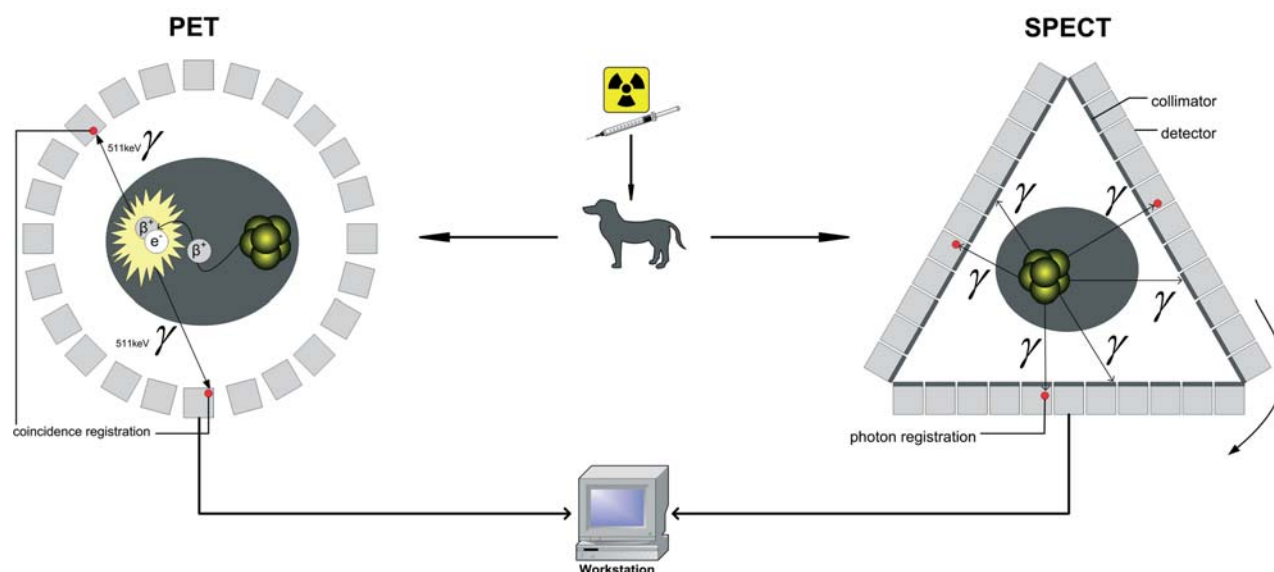

Figure 2. Depicting PET and SPECT.

state in the blood, with the two states having different magnetic properties. Because it is known that changes in neuronal activity result in changes in blood oxygenation, the blood oxygenation level dependent (BOLD) signal changes visualized by *f*MRI can be used to assess neuronal activity. The main advantages of *f*MRI are that no radioactive or other contrast agents are required, and that concurrent high resolution structural MRI images can be obtained. The price and the applicability, which is limited to activation studies, are the primary disadvantages. The introduction into veterinary medicine is impracticable due to the anesthesia required to immobilize the animal, which hinders any task performances or measurements of reactions on the stimuli

presented. Therefore, this technique is beyond the scope of this article. The reader is referred to a review by Di Salle *et al.* for more detailed information regarding *f*MRI (Di Salle *et al.*, 1999).

Functional imaging of anxiety disorders

Major developments in the field of neuroimaging in the last decades have created opportunities to investigate neurocircuitry models of anxiety disorders in order to acquire crucial information for the understanding of these disorders and to investigate the pharmacological effects of drugs on them (Kent and Rauch, 2003). Functional brain imaging techniques like positron

Table 1. Main radiopharmaceuticals for SPECT and PET, and the advantages and disadvantages of both functional imaging modalities (Peremans *et al.*, 2003b, Rahmim and Zaidi, 2008, Waelbers *et al.*, 2010).

SPECT		PET	
Isotope	T_{1/2}	Isotope	T_{1/2}
^{99m} Tc	6.0h	¹⁵ O	2.05 min
¹²³ I	13.3h	¹⁸ F	109.8 min
		¹¹ C	20.4 min
		¹³ N	9.98 min
Radiopharmaceuticals	Target	Radiopharmaceuticals	Target
^{99m} Tc-ECD	rCBF	¹⁵ O-H ₂ O	rCBF
^{99m} Tc-HMPAO	rCBF	¹⁸ F-FDG	glucose metabolism
¹²³ I-FP-CIT	DA transporters	¹⁸ F-DOPA	DA receptors
¹²³ I-beta-CIT	5-HT & DA transporters	¹¹ C-raclopride	DA D ₂ receptors
Advantages	Disadvantages	Advantages	Disadvantages
relatively low cost	limited spatial resolution	good spatial resolution	expensive
long T _{1/2} of isotopes	only semi-quantification	absolute quantification	short T _{1/2} of isotopes
⁹⁹ Mo generator on site	moderate sensitivity	high sensitivity	need of nearby cyclotron
easy tracer labeling			complex tracer labeling

T_{1/2}: half life; rCBF: regional cerebral blood flow; 5-HT: serotonin; DA: dopamine

emission tomography (PET), single photon emission computed tomography (SPECT) and functional magnetic resonance imaging (fMRI) can be used to study the relationships between cerebral blood flow, cerebral metabolism and behavior.

Regional Cerebral Blood Flow (rCBF)

Regional cerebral blood flow is strongly related to regional brain metabolism and regional neural activity (Leonard *et al.*, 1986; Warwick, 2004). ^{99m}Tc -ECD SPECT, ^{99m}Tc -HMPAO SPECT, $[^{15}\text{O}]\text{-CO}_2$ PET, $[^{15}\text{O}]\text{-H}_2\text{O}$ PET and fMRI are all techniques that reflect the regional neuronal function.

Neuroimaging studies in human anxiety disorders have revealed disturbed activity mainly in the medial prefrontal cortex, the thalamus, the hippocampus and the amygdala, which are the brain regions involved in the normal fear circuitry (Figure 3). Most studies describe a consistently decreased rCBF in the cortical areas and increased rCBF in the subcortical amygdala (Bremner, 2004; Etkin and Wager, 2007). Results for the thalamus and hippocampus are less consistent with elevated rCBF in obsessive-compulsive disorder (OCD), but both elevated and decreased rCBF have been observed in the thalamus of post-traumatic stress disorder patients (Tillfors *et al.*, 2001; Kent and Rauch, 2003; Lanius *et al.*, 2003; Bremner, 2004; Shin *et al.*, 2004; Kim *et al.*, 2007).

Asymmetric changes in rCBF involving mainly the right amygdala and hippocampus, and accompanied by altered rCBF in the (ventromedial) prefrontal cortex, are typical for panic disorders (Eren *et al.*, 2003; van den Heuvel *et al.*, 2005; Lee *et al.*, 2006; Domschke *et al.*, 2008). Functional MRI studies in generalized anxiety disorder patients reveal heightened amygdala activity, which also positively correlates with the symptom severity, thus revealing that the amygdala and the prefrontal cortex play an even greater role. In addition, right amygdala and right ventrolateral prefrontal cortex activation exhibit a negative connectivity during the presentation of angry faces (Monk *et al.*, 2006; Monk *et al.*, 2008). Moreover, other activation fMRI studies in social anxiety disorder, panic disorder and post-traumatic stress disorder also show greater activation of the right amygdala (van den Heuvel *et al.*, 2005; Etkin and Wager, 2007; Domschke *et al.*, 2008; Stein and Stein, 2008). A recent canine study found decreased rCBF in the left frontal cortex, combined with decreased rCBF in the subcortical area (including the thalamus) and increased rCBF in the temporal cortex (including the amygdala and hippocampus) of dogs with an anxiety disorder (Vermeire *et al.*, 2009a).

Overall, both canine and human neuroimaging studies confirm the hypothesis of failure of the prefrontal cortex to deliver an appropriate response, and of hyper-responsiveness of the elementary and more primitive amygdaloid danger recognition system. A top-down disinhibition involving the absence of compensatory modulation by the prefrontal cortex, leading

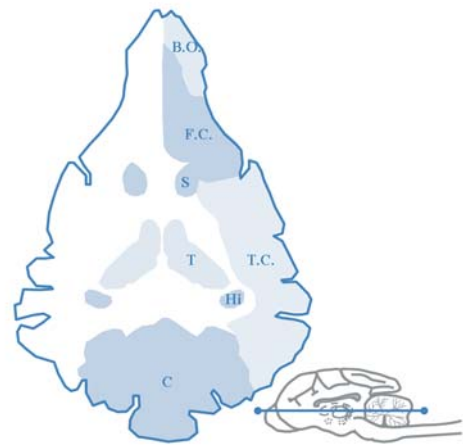

Figure 3. Transverse slice of the canine brain. (B.O.: bulbus olfactorius; F.C.: frontal cortex; T.C.: temporal cortex; C: cerebellum; S: striatum; T: thalamus; Hi: hippocampus).

to hyperactive amygdalar response, could explain the underlying mechanism (Kent and Rauch, 2003).

Serotonin (5-HT)

Concerning affective disorders, it has been shown that especially the 5-HT_{2A} receptor is of great importance (Frokjaer *et al.*, 2008). Decreased frontal 5-HT_{2A} receptor bindings were observed in deliberate self-harm (Audenaert *et al.*, 2001) and depressed patients (Biver *et al.*, 1997; Messa *et al.*, 2003), and similar results were found in dogs with anxiety disorders (Vermeire *et al.*, 2009b). Decreased frontal 5-HT_{2A} receptor bindings were also noted in humans and dogs with (obsessive) compulsive behavior (Perani *et al.*, 2008; Vermeire *et al.*, 2010). In another human [^{18}F]-altaserin PET study, significantly higher striatal 5-HT_{2A} receptor bindings were observed in the striatum of drug-free OCD patients, and this was interpreted as a 5-HT_{2A} receptor up-regulation compensation for a lack of serotonin in the cortico-striatal-thalamic-cortical loops (Adams *et al.*, 2005).

In addition to the 5-HT_{2A} receptor disturbances, evidence shows disturbed serotonin 1A receptor and serotonin transporter (SERT) densities in both human and canine anxiety studies. Using PET and [^{11}C]WAY-100635, different studies have shown both increased and decreased 5-HT_{1A} receptor binding in the raphe nuclei in depressed patients (Parsey *et al.*, 2006; Drevets *et al.*, 2007; Sullivan *et al.*, 2009), and 5-HT_{1A} receptor binding in multiple (para)limbic areas of individuals with social anxiety disorder, including the amygdala (Lanzenberger *et al.*, 2007). One study, using PET, described reduced 5-HT_{1A} receptor binding in the cingulate and raphe nuclei in patients with panic disorder (Neumeister *et al.*, 2004).

SERT binding indices were lower in dogs with compulsive behavior (Vermeire *et al.*, 2010) and in human OCD patients (Hesse *et al.*, 2005; Zitterl *et al.*, 2007; Reimold *et al.*, 2007), as well as in human patients with panic disorder (Maron *et al.*, 2004), but in-

creased in humans with general anxiety disorder (van der Wee *et al.*, 2008), thus showing that symptomatic differences (e.g. obsessive-compulsive versus generalized anxiety disorder) can be associated with different underlying neuro-pathologies.

Dopamine

By comparing drug-naïve OCD patients with controls using SPECT [^{123}I]- β -CIT, a significantly reduced availability of striatal dopamine transporters (DATs) was found in the OCD patients (Hesse *et al.*, 2005). By contrast, another study, also using drug-naïve OCD patients and the same radiopharmaceutical, found increased striatal DAT binding (van der Wee *et al.*, 2004). Altered DAT availability was also noted in generalized anxiety disorder patients (increased) (van der Wee *et al.*, 2008) and in social anxiety disorder patients (decreased) (Tiihonen *et al.*, 1997a). A recent canine study observed both increased and decreased DAT densities in a group of compulsively behaving dogs (Vermeire *et al.*, 2010).

Imaging of the dopamine system is also feasible using (semi)-quantifying dopamine receptors. With this approach, low levels of striatal D_1 receptors have been observed using PET [^{11}C]-SCH23390, a dopamine D_1 receptor antagonist, in drug free (but not all drug naïve) OCD patients (Olver *et al.*, 2008). Low levels of striatal D_2 receptor binding have been observed in OCD patients using [^{123}I]-iodobenzamide (IBZM) (Dennis *et al.*, 2004; Schneier *et al.*, 2008) and [^{11}C]-raclopride (Perani *et al.*, 2008), and also in (generalized) social anxiety disorder patients using [^{123}I]-IBZM (Schneier *et al.*, 2000; Schneier *et al.*, 2008). The finding of downregulation of both D_1 and D_2 receptors in the striatum suggests increased nigrostriatal dopaminergic drive in OCD and social phobia patients.

Gamma Aminobutyric Acid (GABA)

Overall decreased GABA_A receptor bindings have been noted in different anxiety disorders, with the highest reduction of frontal and temporal cortex in panic disorder and generalized anxiety disorder (Malizia *et al.*, 1998; Nutt, 2001; Cameron *et al.*, 2007; Nikolaus *et al.*, 2010), even though other functional imaging studies have found no alterations or even increased binding indices (Nikolaus *et al.*, 2009).

Several GABA_A receptor subtypes (so-called benzodiazepine receptors) are targets of benzodiazepines, which enhance the postsynaptic phasic inhibition and consecutively result in an anxiolytic effect. Different neuroimaging studies have indicated a reduction in GABA levels and GABA_A –benzodiazepine receptor binding, which can be interpreted as a decrement of the inhibitory GABAergic input in patients with panic disorders, posttraumatic stress disorder and generalized anxiety disorder (Tiihonen *et al.*, 1997b; Bremner *et al.*, 2000a; Bremner *et al.*, 2000b; Goddard *et al.*, 2001; Nutt, 2001).

Norepinephrine and glutamate

Up to now neither PET nor SPECT radiopharmaceuticals are commercially available for imaging brain glutamate receptors such as the N-Methyl D-aspartate (NMDA) receptor subtype or adrenoceptors, and development is still ongoing (Sobrio *et al.*, 2010). A few anecdotal functional imaging studies exist on the noradrenergic system using experimental radioligands. For instance, Meana *et al.* noted increased density and affinity of α_2 -adrenoreceptor in the hypothalamus and, to a lesser extent, in the frontal cortex of depressed suicidal patients (Meana *et al.*, 1992).

Hypothalamic-Pituitary-Adrenal (HPA) Axis

No radiopharmaceuticals exist for imaging corticotropin releasing factor, adrenocorticotropin-releasing hormone or glucocorticoids such as cortisol. However, by combining rCBF PET imaging and salivary cortisol measurements in social anxiety disorder patients performing a public speaking task, a positive correlation between hypothalamic rCBF and salivary cortisol was observed, in addition to a negative correlation between medial prefrontal cortex and salivary cortisol (Ahs *et al.*, 2006). Such results indicate that stress-induced cortisol excretion appears to be enhanced by activation of the hypothalamus and inhibited by medial prefrontal cortex activation.

CONCLUSION

Functional imaging enables *in-vivo* visualization and (semi)quantification of multiple brain neurotransmitters. A review of the literature on the functional imaging of anxiety disorders in humans and canines reveals major alterations in the regional cerebral brain perfusion, the serotonergic system and the dopaminergic system. Furthermore, the fact that important analogies exist between humans and dogs regarding these alterations suggests that research in dogs with anxiety disorders can also be of use in human psychiatry.

REFERENCES

- Adams K. H., Hansen E. S., Pinborg L. H., Hasselbalch S. G., Svarer C., Holm S., Bolwig T. G., Knudsen G. M. (2005). Patients with obsessive-compulsive disorder have increased 5-HT_{2A} receptor binding in the caudate nuclei. *International Journal of Neuropsychopharmacology* 8, 391-401.
- Ahs F., Furmark T., Michelgard A., Langstrom B., Appel L., Wolf O. T., Kirschbaum C., Fredrikson M. (2006). Hypothalamic blood flow correlates positively with stress-induced cortisol levels in subjects with social anxiety disorder. *Psychosomatic Medicine* 68, 859-862.
- Audenaert K., Van Laere K., Dumont F., Slegers G., Mertens J., van Heeringen C., Dierckx R. A. (2001). Decreased frontal serotonin 5-HT_{2a} receptor binding index in deliberate self-harm patients. *European Journal of Nuclear Medicine* 28, 175-182.

- Berry C., Daniel G. (2006) Radiation detectors. In: Daniel G. and Clifford R (editors). *Textbook of Veterinary Nuclear Medicine*. 2nd Ed., American College of Veterinary Radiology p. 26-37.
- Biver F., Wikler D., Lotstra F., Damhaut P., Goldman S., Mendlewicz J. (1997). Serotonin 5-HT₂ receptor imaging in major depression: focal changes in orbito-insular cortex. *British Journal of Psychiatry* 171, 444-448.
- Bremner J. D. (2004). Brain Imaging in anxiety disorders. *Expert Review of Neurotherapeutics* 4, 275-284.
- Bremner J. D., Innis R. B., Southwick S. M., Staib L., Zoghbi S., Charney D. S. (2000a). Decreased benzodiazepine receptor binding in prefrontal cortex in combat-related posttraumatic stress disorder. *American Journal of Psychiatry* 157, 1120-1126.
- Bremner J. D., Innis R. B., White T., Fujita M., Silbersweig D., Goddard A. W., Staib L., Stern E., Cappiello A., Woods S., Baldwin R., Charney D. S. (2000b). SPECT [I-123]iomazenil measurement of the benzodiazepine receptor in panic disorder. *Biological Psychiatry* 47, 96-106.
- Cameron O. G., Huang G. C., Nichols T., Koeppe R. A., Minoshima S., Rose D., Frey K. A. (2007). Reduced gamma-aminobutyric acid (A)-benzodiazepine binding sites in insular cortex of individuals with panic disorder. *Archives of General Psychiatry* 64, 793-800.
- Cyranoski D. (2010). Genetics: Pet project. *Nature* 466, 1036-1038.
- Denys D., Van der Linden G., Janssen J., de Geus F., Westenberg H. G. (2004). Low level of dopaminergic D₂ receptor binding in obsessive-compulsive disorder. *Biological Psychiatry* 55, 1041-1045.
- Di Salle F., Formisano E., Linden D. E., Goebel R., Bonavita S., Pepino A., Smaltino F., Tedeschi G. (1999). Exploring brain function with magnetic resonance imaging. *European Journal of Radiology* 30, 84-94.
- Domschke K., Ohrmann P., Braun M., Suslow T., Bauer J., Hohoff C., Kersting A., Engelen A., Arolt V., Heindel W., Deckert J., Kugel H. (2008). Influence of the catechol-O-methyltransferase val158met genotype on amygdala and prefrontal cortex emotional processing in panic disorder. *Psychiatry Research* 163, 13-20.
- Drevets W. C., Thase M. E., Moses-Kolko E. L., Price J., Frank E., Kupfer D. J., Mathis C. (2007). Serotonin-1A receptor imaging in recurrent depression: replication and literature review. *Nuclear Medicine and Biology* 34, 865-877.
- Eren I., Tükel R., Polat A., Karaman R., Unal S. (2003). Evaluation of regional cerebral blood flow changes in panic disorder with Tc99m-HMPAO SPECT. *Psychiatry Research* 123, 135-143.
- Etkin A. and Wager T. D. (2007). Functional neuroimaging of anxiety: a meta-analysis of emotional processing in PTSD, social anxiety disorder, and specific phobia. *American Journal of Psychiatry* 164, 1476-1488.
- Frokjaer V. G., Mortensen E. L., Nielsen F. A., Haugbol S., Pinborg L. H., Adams K. H., Svarer C., Hasselbalch S. G., Holm S., Paulson O. B., Knudsen G. M. (2008). Fronto-limbic serotonin 2A receptor binding in healthy subjects is associated with personality risk factors for affective disorder. *Biological Psychiatry* 63, 569-576.
- Goddard A. W., Mason G. F., Almai A., Rothman D. L., Behar K. L., Petroff O. A., Charney D. S., Krystal J. H. (2001). Reductions in occipital cortex GABA levels in panic disorder detected with 1h-magnetic resonance spectroscopy. *Archives of General Psychiatry* 58, 556-561.
- Hesse S., Müller U., Lincke T., Barthel H., Villmann T., Angermeyer M. C., Sabri O., Stengler-Wenzke K. (2005). Serotonin and dopamine transporter imaging in patients with obsessive-compulsive disorder. *Psychiatry Research* 140, 63-72.
- Irimajiri M., Miller M. A., Green M. A., Jaeger C. B., Luescher A. U., Hutchins G. D. (2010). Cerebral metabolism in dogs assessed by (18) F-FDG PET: a pilot study to understand physiological changes in behavioral disorders in dogs. *Journal of Veterinary Medical Science* 72, 1-6.
- Kent J. M. and Rauch S. L. (2003). Neurocircuitry of anxiety disorders. *Current Psychiatry Reports* 5, 266-273.
- Kim S. J., Lyoo I. K., Lee Y. S., Kim J., Sim M. E., Bae S. J., Kim H. J., Lee J. Y., Jeong D. U. (2007). Decreased cerebral blood flow of thalamus in PTSD patients as a strategy to reduce re-experience symptoms. *Acta Psychiatrica Scandinavica* 116, 145-153.
- Kowalsky R (2006) Radioactive decay, radioactivity, Tc-99m generator, and radiopharmaceuticals. In: Daniel G. and Clifford R (editors). *Textbook of Veterinary Nuclear Medicine*. 2nd Ed., American College of Veterinary Radiology p. 2-24.
- Lanius R. A., Williamson P. C., Hopper J., Densmore M., Boksman K., Gupta M. A., Neufeld R. W., Gati J. S., Menon R. S. (2003). Recall of emotional states in posttraumatic stress disorder: an fMRI investigation. *Biological Psychiatry* 53, 204-210.
- Langenberger R. R., Mitterhauser M., Spindelegger C., Wadsak W., Klein N., Mien L. K., Holik A., Attarbaschi T., Mossaheb N., Sacher J., Geiss-Granadia T., Kletter K., Kasper S., Tauscher J. (2007). Reduced serotonin-1A receptor binding in social anxiety disorder. *Biological Psychiatry* 61, 1081-1089.
- Lee Y. S., Hwang J., Kim S. J., Sung Y. H., Kim J., Sim M. E., Bae S. C., Kim M. J., Lyoo I. K. (2006). Decreased blood flow of temporal regions of the brain in subjects with panic disorder. *Journal of Psychiatric Research* 40, 528-534.
- Leonard J. P., Nowotnik D. P., Neirinckx R. D. (1986). Technetium-99m-d, 1-HM-PAO: a new radiopharmaceutical for imaging regional brain perfusion using SPECT - a comparison with iodine-123 HIPDM. *Journal of Nuclear Medicine* 27, 1819-1823.
- Leveille J., Demonceau G., Walovitch R. C. (1992). Intra-subject comparison between technetium-99m-ECD and technetium-99m-HMPAO in healthy human subjects. *Journal of Nuclear Medicine* 33, 480-484.
- Malhi G.S., Lagopoulos J. (1998). Making sense of neuroimaging in psychiatry. *Acta Psychiatrica Scandinavica* 117, 100-117.
- Malizia A. L., Cunningham V. J., Bell C. J., Liddle P. F., Jones T., Nutt D. J. (1998). Decreased brain GABA(A)-benzodiazepine receptor binding in panic disorder: preliminary results from a quantitative PET study. *Archives of General Psychiatry* 55, 715-720.
- Maron E., Kuikka J. T., Shlik J., Vasar V., Vanninen E., Tiihonen J. (2004). Reduced brain serotonin transporter binding in patients with panic disorder. *Psychiatry Research* 132, 173-181.
- Matwichuk-Bassett C., Berry C. (2006) Single photon emission (computed) tomography and positron emission tomography. In: Daniel G. and Clifford R (editors). *Textbook of Veterinary Nuclear Medicine*, 2nd Ed., American College of Veterinary Radiology p. 40-52.
- Meana J. J., Barturen F., Garcia-Sevilla J. A. (1992). Alpha 2-adrenoceptors in the brain of suicide victims: increased receptor density associated with major depression. *Biological Psychiatry* 31, 471-490.

- Messa C., Colombo C., Moresco R. M., Gobbo C., Galli L., Lucignani G., Gilardi M. C., Rizzo G., Smeraldi E., Zanardi R., Artigas F., Fazio F. (2003). 5-HT (2A) receptor binding is reduced in drug-naïve and unchanged in SSRI-responder depressed patients compared to healthy controls: a PET study. *Psychopharmacology (Berl)* 167, 72-78.
- Monk C. S., Nelson E. E., McClure E. B., Mogg K., Bradley B. P., Leibenluft E., Blair R. J., Chen G., Charney D. S., Ernst M., Pine D. S. (2006). Ventrolateral prefrontal cortex activation and attentional bias in response to angry faces in adolescents with generalized anxiety disorder. *American Journal of Psychiatry* 163, 1091-1097.
- Monk C. S., Telzer E. H., Mogg K., Bradley B. P., Mai X., Louro H. M., Chen G., Clure-Tone E. B., Ernst M., Pine D. S. (2008). Amygdala and ventrolateral prefrontal cortex activation to masked angry faces in children and adolescents with generalized anxiety disorder. *Archives of General Psychiatry* 65, 568-576.
- Neumeister A., Bain E., Nugent A. C., Carson R. E., Bonne O., Luckenbaugh D. A., Eckelman W., Herscovitch P., Charney D. S., Drevets W. C. (2004). Reduced serotonin type 1A receptor binding in panic disorder. *Journal of Neuroscience* 24, 589-591.
- Nikolaus S., Antke C., Beu M., Muller H. W. (2010). Cortical GABA, striatal dopamine and midbrain serotonin as the key players in compulsive and anxiety disorders-results from in vivo imaging studies. *Reviews in the Neurosciences* 21, 119-139.
- Nikolaus S., Antke C., Muller H. W. (2009). In vivo imaging of synaptic function in the central nervous system: II. Mental and affective disorders. *Behavioural Brain Research* 204, 32-66.
- Nutt D. J. (2001). Neurobiological mechanisms in generalized anxiety disorder. *Journal of Clinical Psychiatry* 62 Suppl 11, 22-27.
- Olver J. S., O'Keefe G., Jones G. R., Burrows G. D., Tochon-Danguy H. J., Ackermann U., Scott A., Norman T. R. (2008). Dopamine D(1) receptor binding in the striatum of patients with obsessive-compulsive disorder. *Journal of Affect Disorders*, 321-326.
- Parsey R. V., Oquendo M. A., Ogden R. T., Olvet D. M., Simpson N., Huang Y. Y., Van Heertum R. L., Arango V., Mann J. J. (2006). Altered Serotonin 1A binding in major depression: a [Carbonyl-C-11] WAY100635 positron emission tomography study. *Biological Psychiatry* 59, 106-113.
- Perani D., Garibotto V., Gorini A., Moresco R. M., Henin M., Panzacchi A., Matarrese M., Carpinelli A., Bellodi L., Fazio F. (2008). In vivo PET study of 5HT(2A) serotonin and D(2) Dopamine dysfunction in drug-naïve obsessive-compulsive disorder. *Neuroimage* 42, 306-314.
- Peremans K., Audenaert K., Coopman F., Blanckaert P., Jacobs F., Otte A., Verschooten F., van Bree H., van Heeringen K., Mertens J., Slegers G., Dierckx R. (2003a). Estimates of regional cerebral blood flow and 5-HT_{2A} receptor density in impulsive, aggressive dogs with 99mTc-ECD and 123I-5-I-R91150. *European Journal of Nuclear Medicine and Molecular Imaging* 30, 1538-1546.
- Peremans K., Audenaert K., De Vos F., Otte A., Vandecapelle M., van Bree H., Verschooten F., Slegers G., Dierckx R. (2003b). Evaluation of cerebral neurotransmitter physiology and pathophysiology with PET and SPECT imaging modalities in animal models. *Vlaams Diergeneeskundig Tijdschrift* 72, 192-201.
- Rahmin A., Zaidi H. (2008). PET versus SPECT: strengths, limitations and challenges. *Nuclear Medicine Communications* 29, 1193-207.
- Reimold M., Smolka M. N., Zimmer A., Batra A., Knobel A., Solbach C., Mundt A., Smolczyk H. U., Goldman D., Mann K., Reischl G., Machulla H. J., Bares R., Heinz A. (2007). Reduced availability of serotonin transporters in obsessive-compulsive disorder correlates with symptom severity - a [11C] DASB PET study. *Journal of Neural Transmission* 114, 1603-1609.
- Schneier F. R., Liebowitz M. R., bi-Dargham A., Zea-Ponce Y., Lin S. H., Laruelle M. (2000). Low dopamine D(2) receptor binding potential in social phobia. *American Journal of Psychiatry* 157, 457-459.
- Schneier F. R., Martinez D., bi-Dargham A., Zea-Ponce Y., Simpson H. B., Liebowitz M. R., Laruelle M. (2008). Striatal dopamine D(2) receptor availability in OCD with and without comorbid social anxiety disorder: preliminary findings. *Depression and Anxiety* 25, 1-7.
- Shin L. M., Orr S. P., Carson M. A., Rauch S. L., Macklin M. L., Lasko N. B., Peters P. M., Metzger L. J., Dougherty D. D., Cannistraro P. A., Alpert N. M., Fischman A. J., Pitman R. K. (2004). Regional cerebral blood flow in the amygdala and medial prefrontal cortex during traumatic imagery in male and female Vietnam veterans with PTSD. *Archives of General Psychiatry* 61, 168-176.
- Sobrio F., Gilbert G., Perrio C., Barre L., Debruyne D. (2010). PET and SPECT Imaging of the NMDA receptor system: an overview of radiotracer development. *Mini-Reviews in Medicinal Chemistry* 10, 870-886.
- Stein M. B. and Stein D. J. (2008). Social anxiety disorder. *Lancet* 371, 1115-1125.
- Sullivan G. M., Ogden R. T., Oquendo M. A., Kumar J. S., Simpson N., Huang Y. Y., Mann J. J., Parsey R. V. (2009). Positron emission tomography quantification of serotonin-1A receptor binding in medication-free bipolar depression. *Biological Psychiatry* 66, 223-230.
- Tiihonen J., Kuikka J., Bergstrom K., Lepola U., Koponen H., Leinonen E. (1997a). Dopamine reuptake site densities in patients with social phobia. *American Journal of Psychiatry* 154, 239-242.
- Tiihonen J., Kuikka J., Rasanen P., Lepola U., Koponen H., Liuska A., Lehmusvaara A., Vainio P., Kononen M., Bergstrom K., Yu M., Kinnunen I., Akerman K., Karhu J. (1997b). Cerebral benzodiazepine receptor binding and distribution in generalized anxiety disorder: a fractal analysis. *Molecular Psychiatry* 2, 463-471.
- Tillfors M., Furmark T., Marteinsdottir I., Fischer H., Pissiota A., Langstrom B., Fredrikson M. (2001). Cerebral blood flow in subjects with social phobia during stressful speaking tasks: a PET study. *American Journal of Psychiatry* 158, 1220-1226.
- van den Heuvel O. A., Veltman D. J., Groenewegen H. J., Witter M. P., Merkelbach J., Cath D. C., van Balkom A. J., van Oppen P., van Dyck R. (2005). Disorder-specific neuroanatomical correlates of attentional bias in obsessive-compulsive disorder, panic disorder, and hypochondriasis. *Archives of General Psychiatry* 62, 922-933.
- van der Wee N. J., Stevens H., Hardeman J. A., Mandl R. C., Denys D. A., van Megen H. J., Kahn R. S., Westenberg H. M. (2004). Enhanced dopamine transporter density in psychotropic-naïve patients with obsessive-compulsive disorder shown by [123I] {Beta}-CIT SPECT. *American Journal of Psychiatry* 161, 2201-2206.
- van der Wee N. J., van Veen J. F., Stevens H., van Vliet I., van Rijk P. P., Westenberg H. G. (2008). Increased serotonin and dopamine transporter binding in psychotropic medication-naïve patients with generalized social anxiety disorder shown by 123I-{beta}-(4-iodophenyl)-tropane SPECT. *Journal of Nuclear Medicine* 49, 757-763.

- Vermeire S., Audenaert K., De Meester R., Vandermeulen E., Waelbers T., De Spiegeleer B., Eersels J., Dobbeleir A., Peremans K. (2010). Serotonin 2A receptor, serotonin transporter and dopamine transporter disturbances in dogs with compulsive behaviour as a promising model for human OCD. *Psychiatric Research: Neuroimaging. Under revision*
- Vermeire S., Audenaert K., De Meester R., Vandermeulen E., Waelbers T., De Spiegeleer B., Eersels J., Dobbeleir A., Peremans K. (2010). Neuro-imaging the serotonin 2A receptor as a valid biomarker for canine behavioural disorders. *Research in Veterinary Science*. epub ahead of print
- Vermeire S., Audenaert K., Dobbeleir A., De Meester R., Vandermeulen E., Waelbers T., Peremans K. (2009a). Regional cerebral blood flow changes in dogs with anxiety disorders, measured with SPECT. *Brain Imaging and Behavior* 3, 342-349.
- Vermeire S. T., Audenaert K. R., Dobbeleir A. A., De Meester R. H., De Vos F. J., Peremans K. Y. (2009b). Evaluation of the brain 5-HT_{2A} receptor binding index in dogs with anxiety disorders, measured with 123I-5I-R91150 and SPECT. *Journal of Nuclear Medicine* 50, 284-289.
- Waelbers T., Peremans K., Gielen I., Vermeire S., Doom M., Polis. I. (2010). Brain perfusion – Part 1: regulation mechanisms and measurements of brain perfusion. *Vlaams Diergeneeskundig Tijdschrift* 79, 169-177.
- Warwick J. M. (2004). Imaging of brain function using SPECT. *Metabolic Brain Disease* 19, 113-123.
- Zitterl W., Aigner M., Stompe T., Zitterl-Eglseer K., Gutierrez-Lobos K., Schmidl-Mohl B., Wenzel T., Demal U., Zettinig G., Hornik K., Thau K. (2007). [123I]-Beta-CIT SPECT imaging shows reduced thalamus-hypothalamus serotonin transporter availability in 24 drug-free obsessive-compulsive checkers. *Neuropsychopharmacology* 32, 1661-1668.

Uit het verleden

ZEER MODERNE MAATREGELEN TEGEN PAARDENSNOT IN 1746

Oorlogen brachten in het verleden steeds grote concentraties paarden en vee in beweging, met steevast geweldige uitbraken van besmettelijke ziekten tot gevolg. Toen de Franse legers in 1746 tijdens de Oostenrijkse successieoorlog weer eens ‘op bezoek’ kwamen in onze streken, werden de militaire paarden (al of niet opgeëist, m.a.w. gestolen bij de burgers) aangetast door de gevreesde snotziekte. Vermoedelijk was dat droes verwekt door *Streptococcus equi* infectie al of niet in combinatie met virale luchtweginfecties.

Maatregelen werden genomen door de Franse militaire overheid in de veroverde gebieden van Vlaanderen en Brabant. Alle eigenaars van stallen waarin zieke dieren hadden verbleven, werden verplicht dat aan te geven bij de dorpschepenen. Deze laatsten moesten lijsten met besmette stallen overhandigen aan de Fransen en aanplakbrieven laten ophangen met de tekst *Stal besmet met de quale vande snotte*.

Verder werd bevolen binnen de vijftien dagen de kribben en ruiven te verbranden in aanwezigheid van een wethouder. Nog belangrijker en verrassend modern aandoend is het bevel de vloeren (waarschijnlijk de muren: ‘surfaces’ vertaald als ‘vloeren’?) driemaal te witten met ongebluste kalk. Blijkbaar was men in militaire kringen op de hoogte van het ontsmettende vermogen van dat product lang voor de introductie van desinfectie in de humane verloskunde en chirurgie door Semmelweiss en Lister en de ontdekkingen van Pasteur en Koch. Uit die tijd stamt de gewoonte kazernemuren te kalken en stallen te witten.

De methode aangewend om deze bevelen te doen opvolgen was ook niet mis. De opbrengst van de zeer zware boete (meer dan een half jaarloon in het bouwvak uit die tijd) bij overtredingen mocht namelijk voor de helft te goede komen aan de armen van het dorp en voor de andere helft aan de aanbrengrer!

Bron: Nederlandstalig afschrift van deze maatregelen opgenomen in het ‘*Boek der Voorgeboden*’ van de stad Gent (Stadsarchief Gent, reeks 108 nr. 7, folio 104 recto - folio 105 verso).

Luc Devriese