



OPEN ACCESS

EDITED AND REVIEWED BY Julia Stephen, Mind Research Network (MRN), United States

*CORRESPONDENCE
Peng Fang

☑ fangpeng@fmmu.edu.cn
Hong Yin

⊠ yinhong@fmmu.edu.cn

SPECIALTY SECTION

This article was submitted to Brain Imaging Methods, a section of the journal Frontiers in Neuroscience

RECEIVED 07 December 2022 ACCEPTED 20 December 2022 PUBLISHED 17 January 2023

CITATION

Xie Y, Guan M, Wang Z, Ma Z, Wang H, Fang P and Yin H (2023) Corrigendum: rTMS induces brain functional and structural alternations in schizophrenia patient with auditory verbal hallucination. Front. Neurosci. 16:1118304. doi: 10.3389/fnins.2022.1118304

COPYRIGHT

© 2023 Xie, Guan, Wang, Ma, Wang, Fang and Yin. This is an open-access article distributed under the terms of the Creative Commons Attribution License (CC BY). The use, distribution or reproduction in other forums is permitted, provided the original author(s) and the copyright owner(s) are credited and that the original publication in this journal is cited, in accordance with accepted academic practice. No use, distribution or reproduction is permitted which does not comply with these terms.

Corrigendum: rTMS induces brain functional and structural alternations in schizophrenia patient with auditory verbal hallucination

Yuanjun Xie¹, Muzhen Guan², Zhongheng Wang³, Zhujing Ma⁴, Huaning Wang³, Peng Fang^{5*} and Hong Yin^{1*}

¹Department of Radiology, Xijing Hospital, Fourth Military Medical University, Xi'an, China, ²Department of Mental Health, Xi'an Medical University, Xi'an, China, ³Department of Psychiatry, Xijing Hospital, Fourth Military Medical University, Xi'an, China, ⁴Department of Clinical Psychology, School of Medical Psychology, Fourth Military Medical University, Xi'an, China, ⁵Department of Military Medical Psychology, School of Medical Psychology, Fourth Military Medical University, Xi'an, China

KEYWORDS

schizophrenia, auditory verbal hallucination, transcranial magnetic stimulation, MCCB, amplitude of low-frequency fluctuation, voxel-based morphometry

A corrigendum on

rTMS induces brain functional and structural alternations in schizophrenia patient with auditory verbal hallucination

by Xie, Y., Guan, M., Wang, Z., Ma, Z., Wang, H., Fang, P., and Yin, H. (2021). Front. Neurosci. 15:722894. doi: 10.3389/fnins.2021.722894

In the published article, there was an error in Figure 2 as published. The bottom of Figure 2 was slightly cropped. The revised Figure 2 appears below.

In the published article, there was also an error in **Materials and Methods**, *Imaging Data Acquire and Preprocessing*, Paragraph 1. The repetition time and echo time were incorrectly given as "repetition time, 1,900 ms; echo time, 2.26 ms" but should be "repetition time, 8.1 ms; echo time, 3.2 ms". The corrected paragraph appears below:

"The patients underwent scanning within 48 h before the commencement of rTMS treatment and on the day following the end of the treatment course. The healthy controls were only scanned at baseline. Imaging data were acquired on a 3.0 Tesla MRI system with a standard 8-channel head coil (GE Medical Systems, Milwaukee, WI, United States). Earplugs and foam pads were used to minimize scanner noise and head motion. Participants were instructed to close their eyes and remain awake during the scan state. Functional images were acquired using a gradient echo-planar imaging (EPI) sequence (repetition time, 2,000 ms; echo time, 40 ms; field of view, 240 mm \times 240 mm; flip angle, 90°; matrix, 64 \times 64; slice thickness, 3.5 mm; 45 axial slices no gap. A total of 210 volumes were collected for a total scan time of 420 s. Subsequently, high-resolution 3D T1-weighted anatomical images were acquired with an MPRAGE sequence (repetition time, 8.1 ms; echo time, 3.2 ms; field of view, 240 mm \times 240 mm; flip angle, 10°; matrix, 256 \times 256; slice thickness, 1 mm; and 176 slices sagittal slices)".

The authors apologize for these errors and state that this does not change the scientific conclusions of the article in any way. The original article has been updated.

Xie et al. 10.3389/fnins.2022.1118304

Publisher's note

All claims expressed in this article are solely those of the authors and do not necessarily represent those of their affiliated

organizations, or those of the publisher, the editors and the reviewers. Any product that may be evaluated in this article, or claim that may be made by its manufacturer, is not guaranteed or endorsed by the publisher.

Xie et al. 10.3389/fnins.2022.1118304

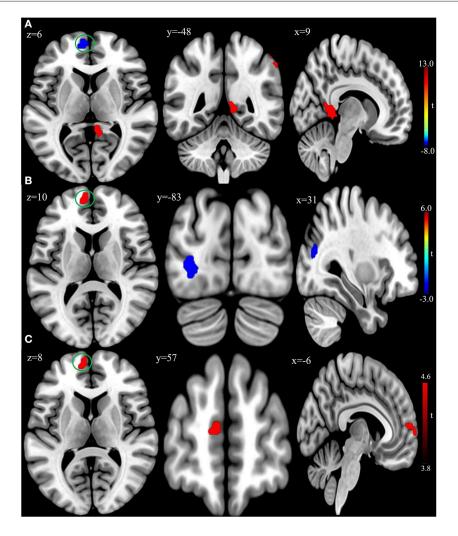

FIGURE 2

(A) Brain regions showing significant differences of amplitude of low-frequency fluctuation (ALFF) between patient group and healthy control group at baseline. (B) Brain regions showing significant differences of ALFF between the posttreatment and baseline in the patient group. (C) Conjunction analysis maps of ALFF differences [(baseline vs. controls) n (posttreatment vs. baseline)]. The warm color denoted the region where ALFF is higher, and the cool color denotes the region where ALFF is lower. The color circle denoted the overlapped region of ALFF differences.