Check for updates

OPEN ACCESS

EDITED BY Cesare Ruffolo, University Hospital of Padua, Italy

REVIEWED BY Sohan Lal Solanki, Tata Memorial Hospital, India David Morris, University of New South Wales, Australia

*CORRESPONDENCE Shuohui Gao shqao@ilu.edu.cn

SPECIALTY SECTION This article was submitted to Surgical Oncology, a section of the journal Frontiers in Surgery

RECEIVED 10 August 2022 ACCEPTED 09 November 2022 PUBLISHED 06 January 2023

CITATION

Sun L, Li C and Gao S (2023) Diffuse malignant peritoneal mesothelioma: A review. Front. Surg. 9:1015884. doi: 10.3389/fsurg.2022.1015884

COPYRIGHT

© 2023 Sun, Li and Gao. This is an open-access article distributed under the terms of the Creative Commons Attribution License (CC BY). The use, distribution or reproduction in other forums is permitted, provided the original author(s) and the copyright owner(s) are credited and that the original publication in this journal is cited, in accordance with accepted academic practice. No use, distribution or reproduction is permitted which does not comply with these terms.

Diffuse malignant peritoneal mesothelioma: A review

Luanbiao Sun, Chenguang Li and Shuohui Gao*

Gastrointestinal Colorectal and Anal Surgery, China-Japan Union Hospital, Changchun, China

Diffuse malignant peritoneal mesothelioma (DMPM) is an unusual and lifethreatening locally invasive tumor. The morbidity and mortality of the disease are associated with progressive local effects in the abdominal cavity, such as abdominal distention, painful sensations, and early saturation with reduced oral intake, which eventually lead to intestinal obstruction and cachexia. Computed tomography (CT) has been widely used as a first-line diagnostic tool for DMPM. In addition, the most sensitive immunohistochemical markers of DMPM include WT 1, D2-40, and calmodulin. This paradigm has altered with the advancements in the immunohistochemical analysis of BRCA1-Associated Protein 1 (BAP1) the lack of BAP1 expression shows the diagnosis of malignancy. DMPM is resistant to conventional chemotherapies. Therefore, the gold standard for the treatment of DMPM is the combination cytoreductive surgery (CRS) and hyperthermic intraperitoneal of chemotherapy (HIPEC). The overexpression of the phosphatidylinositol 3kinase (PI3K)/AKT serine/threonine kinase 1 (AKT)/mammalian target of rapamycin (mTOR) signaling pathway drives the malignant phenotype of DMPM, thereby showing promising potential for the treatment of DMPM. The coordinated activities among multiple RTKs are directly involved in the biological processes of DMPM, suggesting that the combined inhibition of the PI3K and mTOR signaling pathways might be an effective measure. This treatment strategy can be easily implemented in clinical practice. However, the combined inhibition of ERBB1(HER1)/ERBB2 (HER2) and ERBB3 (HER3) requires further investigations. Thus, based on these, the discovery of novel targeted therapies might be crucial to improving the prognosis of DMPM patients.

KEYWORDS

diffuse malignant peritoneal mesothelioma (DMPM), hyperthermic intraperitoneal chemotherapy (hipec), immunotherapy, targeted molecular therapy, signaling pathway

Introduction

Malignant peritoneal mesothelioma (MPM) is an unusual and invasive primary malignancy of the peritoneum, which is characterized by the widespread multiple meta-static nodules, originating from the peritoneum. MPM has been conventionally classified into diffuse MPM (DMPM) and border-line forming MPM, including multi-cystic PM (MCPM) and well-differentiated papillary PM (WDPPM). DMPM is a rare type of primary malignancy, originating from the mesothelial cells in the peritoneum, and is characterized by a diffused and invasive growth of the tumor along the peritoneal surface.

Incidence and epidemiology

DMPM accounts for 7%-30% of mesotheliomas (1). Wynn and Miller first reported DMPM for the first time in 1908 (2). The global epidemiological data of DMPM varies due to differences in geographical locations, genetic susceptibilities, and exposure levels of environmental and occupational carcinogens. The United Kingdom, Australia, and New Zealand have the highest incidence rates, while Japan, Slovenia, and other central European countries have the lowest incidence rates. The median age at the time of DMPM diagnosis is earlier than other peritoneal surface malignancies (63 71 years). Males are more likely to develop pleural mesothelioma, while females are more likely to develop DMPM. Moreover, DMPM occurs in younger females more likely as compared to the DMPM, occurring in male patients. The incidence rates of DMPM in the United States are 19.4 million and 4.1 million among the male and females populations, respectively, with about 15,000 new confirmed cases each year; the median age at the time of diagnosis is 63.3 years with a latency period of about 40-50 years from asbestos exposure to disease development (3, 4). There are limited epidemiological studies conducted on DMPM in China. Zhao et al. reported that the overall incidence and mortality rates increased from 2.14 to 3.14 million and 1.24 to 2.44 million, respectively, in the asbestos-exposed population at the time of DMPM diagnosis in China from 2000 to 2013. The mean ages at the time of DMPM diagnosis were 55.2 years in the exposed population and 47.3 years in the nonexposed population (5).

Etiology and pathogenesis

Asbestos is believed to be the most frequent carcinogen, causing pleural mesothelioma. Although it has a weak correlation, it is considered one of the high-risk factors for DMPM. Approximately, one-third of the DMPM patients have a history of previous asbestos exposure (4). The timing and duration of asbestos exposure are not directly correlated with the disease progression, suggesting that long-term asbestos exposure might not cause DMPM. On the contrary, the short-term exposure might cause a substantial tumor burden. Numerous randomized and observational studies, including the National Lung Screening Trial (NLST) and International Early Lung Cancer Action Program (IELCAP), screened asbestosexposed workers using chest computed tomography (CT) for lung screening programs. Although there is a moderately consistent epidemiological correlation between the DMPM and asbestos exposure, no screening program or plan has been proposed for the early detection of DMPM. Therefore, researchers have recommended annual abdominal ultrasonography for individuals with a history of asbestos exposure to improve early detection (6). Other physicochemical carcinogens include gross zeolite, xylene, mica, and talcum powder. The other physical factors associated with DMPM include chronic peritonitis and therapeutic radiation. In addition, DMPM is also associated with genetic susceptibility and simulated jejunum 40 (7).

Clinical presentation

Most DMPM cases are asymptomatic or non-specific in their early stages. However, DMPM has an insidious onset and is diagnosed in the middle to late stages with a median time from the onset of symptoms to diagnosis of approximately four months. The diversified clinical presentations mainly depend on the degree of intra-abdominal spread. The most common symptoms include abdominal distention (41%-86%) and abdominal pain (31%-87%). Other clinical manifestations include weight loss (32%), abdominal masses (30%), fever (22%), diarrhea (17%), vomiting (15%), and new hernias (12%). In addition, about 8% of the cases are incidentally diagnosed. The typical growth of DMPM is characterized by an extensive growth along the peritoneal surface with little involvement of the extra-abdominal organs. The enlargement of the local lymph node might obstruct the superior vena cava or compress the vital organs, thereby showing the corresponding signs and symptoms. In some patients, the acute abdominal disease is the primary clinical manifestation, such as malignant intestinal obstruction or gastrointestinal perforation. During its progression, DMPM might also be accompanied by paraneoplastic syndromes, such as fever. thrombocytopenia, malignancy-associated thrombosis, hypoglycemia, Coombs-positive hemolytic anemia, and nephrotic syndrome.

Staging

Due to the inconsistent occurrence of lymph nodes and spread of metastasis, DMPM does not fit into the typical Tumor-Node-Metastasis (TNM) staging system for tumors. Yan et al. [2011] presented a staging system based on the degrees of peritoneal disease burden (T), intraperitoneal lymph node metastasis (N), and extraperitoneal metastasis (M) (8). The T stage was determined based on the calculation of the peritoneal carcinoma index (PCI) (**Figure 1**) (9). The Peritoneal Surface Oncology Group International(PSOGI) classified DMPM into three stages, including Stages I, II, and III, based on this TNM principle (**Table 1**).

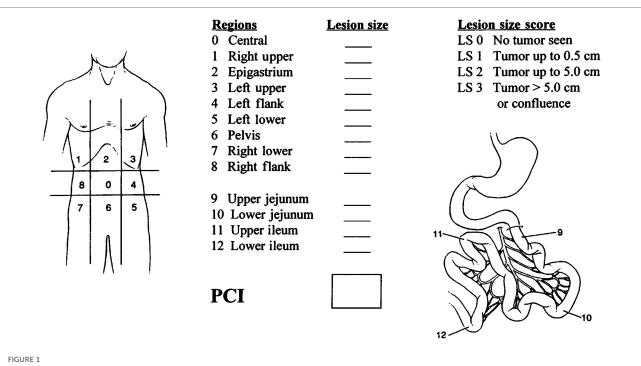

Peritoneal cancer Index (PCI) scoring system (9). Lesion size (LS) should be considered. The absence of malignant deposits is indicated by an LS-0 score: the tumor nodules less than 0.5 cm are indicated by an LS-1 score (the number of tumor nodules is not scored; only the size of the largest nodule is calculated); tumor nodules between 0.5 cm and 5.0 cm are indicated by an LS-2 score; and tumor nodules of more than 5.0 cm in either direction are indicated by LS-3 score. The confluence of stratification of tumors also indicates a score of LS-3 in the abdominal or pelvic areas. Each of the 13 areas received an LS score. The patient's peritoneal cancer index was calculated as the average lesion size score for each of the 13 abdominal-pelvic areas. The highest score was 39 or 13*3.

TABLE 1 TNM staging system for diffuse malignant peritoneal mesothelioma (DMPM).

| Stage | PCI | Т | Ν | М | 5-year survival rates |
|-------|-------|-----------|--------------------------------------------------------|---------------------------|-----------------------|
| Ι | 1-10 | T_1 | N ₀ | M ₀ | 87% |
| II | 11-30 | T_{2-3} | N_0 | M_0 | 53% |
| III | ≥30 | T_{1-4} | N ₀₋₁ N ₁ N ₀₋₁ | $M_{0-1} \ M_{0-1} \ M_1$ | 29% |

T refers to PCI: T₁ (PCI 1–10), T₂ (PCI 11–20), T₃ (PCI 21–30), and T₄ (PCI 30– 39), which were significantly associated with the patient survival rates. N refers to lymph node status: N₀ without lymph node metastasis and N₁ with lymph node metastasis. M refers to extra-abdominal metastasis: M₀ without extraabdominal metastasis and M₁ extra-abdominal metastasis.

Diagnosis and pathology

Diagnostic imaging/preoperative workups

Computed tomography (CT)

Currently, for the preoperative evaluation of DMPM, the CT scan is the preferred radiological method (10). This might be due to the feasibility, cost, short acquisition time, and relative ease of interpretation by non-trained radiologists. In addition, a CT scan can detect peritoneal

diseases either malignant disease or plaques, and can identify asbestos exposure. In general, a CT scan can show mesenteric thickening, peritoneal effusion, greater omental thickening, peritoneal thickening, abdominal masses, and extra-abdominal metastases (11). Recent studies suggested that CT scans might help in diagnosing DMPM and other peritoneal surface malignancies (PSM) (12, 13). A metaanalysis showed that the CT scan tended to under-value the disease burden, regarding the small-volume diseases of the small intestine; these results were similar to the imaging analyses of the peritoneal diseases (14-16). However, these results might not indicate a restriction of CT scans in determining the surgical resectability of the preoperative workup for DMPM, given that high PCI is not one of the exclusion criteria for the surgical treatment of DMPM.

Magnetic resonance imaging (MRI)

MRI can be used as an imaging method for the diagnosis and preoperative evaluation of DMPM. It can more accurately assess the tumor progression, quantify PCI scores, diagnose peritoneal effusion, and determine disease stage (17, 18).

Fluorine-18 fluorodeoxyglucose (18F-FDG)positron emission tomography-contrastenhanced CT (PET/CT)

PET/CT has been recently introduced for the diagnosis of DMPM and has shown a promising potential due to the significant differences in the standardized uptake value (SUV) of 18F-FDG. PET/CT can be used to differentiate benign peritoneal lesions from malignant mesothelioma. Additionally, PET/CT can more accurately determine the preoperative staging lymph node status as compared to the CT alone and can also more sensitively detect the potential recurrent lesions with specificity accuracy and sensitivity of 89%, 87%, and 86%, respectively (19). These data, although heartening, require further verification by additional studies to highlight the importance of PET/CT in the preoperative evaluation of DMPM.

Laparoscopy

Laparoscopy is an effective method used for the diagnosis of DMPM due to its minimal invasiveness and clear visualization of the abdominal cavity. Laparoscopy can more accurately assess the resectability of DMPM, avoid ineffective open surgery, and has lower complications and mortality. Laparoscopy can better assess the small peritoneal metastatic lesions as compared to CT. The sensitivity, specificity, positive prediction value, negative prediction value, and accuracy of the laparoscopic preoperative evaluation are 100%, 75%, 96.6%, 100%, and 96.9%, respectively (20). However, for patients with poor abdominal conditions, such as previous surgery or high tumor load, laparoscopy might not achieve a comprehensive preoperative evaluation. The laparoscopic incision has a risk of implanting metastases as well (21, 22). The preoperative laparoscopy should be performed during subsequent surgery for the prevention of port site recurrence, thorough assessment of the abdominal cavity, and evaluation of serum, mesentery, and PCI (23). The biopsy of the diaphragmatic peritoneum is associated with local inflammatory reactions and adhesions, which limit the subsequent diaphragmatic peritoneal resection; therefore, surgery should be performed with caution or even avoided. The procedure of laparoscopy can be videotaped for repeated evaluation by the subsequent specialist (20).

Diagnostic histopathology

Most DMPM cases can be easily detected or strongly suspected based on immunohistochemical (IHC) staining and routine hematoxylin and eosin (H&E) staining. The results of H&E staining for the detection of DMPM can be classified as micropapillary clear cell, tubular papillary, solid, mucinous, pleomorphic sarcomatous, and biphasic. The sarcomatous

type is characterized by the presence of closely spaced Moreover, spindle-shaped cells. few sarcomatous mesotheliomas are also observed with scattered malignant bony, muscle-like, or cartilage-like structures. The biphasic type includes both the sarcomatous and epithelial subtypes and accounts for at least 10% of the DMPM cases (24). In clinical practice, IHC staining is indispensable for the pathological diagnosis of DMPM. The histological diagnosis of DMPM should be performed by an expert pathologist, because the treatment recommendations are based on the specific assessment of histological subtypes and aggressiveness, including high Ki-67 index and high mitotic rate (25). DMPM can be differentiated from adenocarcinoma and peritoneal plasmacytoma based on the IHC analysis and specific biomarkers. The IHC markers include positive markers, such as WT1(tumor suppressor gene), calretinin, and D2-40, which confirm the presence of mesothelial differentiation, and negative markers, such as carcinoembryonic antigen (CEA), thyroid transcription factor 1 (TTF-1), claudin-4, and polyclonal which confirm the presence of DMPM (26-28). Notably, no single IHC marker is completely sensitive and specific. Therefore, a combination of the positive and negative markers, including at least two mesothelial cell markers (D2-40, calretinin, WT1) and two cancer cell markers (TTF-1, CEA, polyclonal, claudin-4), is recommended for the diagnosis of DMPM (29). The most sensitive marker for sarcomatous mesothelioma is D2-40/ Podoplanin (transmembrane mucoprotein) (30). The broadspectrum keratins, such as MNF116 (pan-Cytokeratin antibody), AE1/AE3 (pan-Cytokeratin antibody), and pancytokeratin, are expressed in both mesothelioma and carcinoma and are not specific.

Treatment options

DMPM was once considered an end-stage disease with a median overall survival (OS) of only 6 to 12 months after diagnosis. Recently advancements have been made in the treatment of DMPM, including both single chemotherapy and multiple forms of combination therapies, such as a combination of cytoreductive surgery (CRS) and hyperthermic intraperitoneal chemotherapy (HIPEC), systemic chemotherapy, peritoneal chemotherapy, immunotherapy, and targeted molecular therapy.

Combination of CRS and HIPEC

DMPM is mostly disseminated in the abdominal cavity. PSOGI recently established a comprehensive treatment strategy by combining the CRS and HIPEC as its core treatments for the resection and control of tumor progression;

| Item | Recommendation | | |
|---------------------------------------------------|--------------------------------------------------------------------------------------------------------------------------------------------------------------------------------------------------------------------------------------------------------------------------------------------------------------------------------------------------------------------------------------------------------------------------------|--|--|
| Preoperative management | | | |
| Preoperative anaesthetic assessment | Preoperative anaesthetic assessment (including cardiac risk, obstructive sleep apnea and frailty screening) | | |
| Physical exercise/ prehabilitation | Prehab programme of physical exercise should be indicated routinely | | |
| Preoperative optimisation | Smoking and alcohol cessation (alcohol abusers) four weeks before surgery should be indicated routinely Anemia identification and correction preoperatively should be indicated routinely | | |
| Nutritional screening, supplementation | Preop nutritional screening using a validated tool and measuring serum albumin should be indicated routinel Nutritional and protein supplementation in cases of severe malnutrition should be indicated routinely Oral immunonutrition could be indicated | | |
| PONV prevention | At least 2 antiemetic drugs should be indicated routinely to prevent PONV TIVA could be indicated to prevent PONV | | |
| Preoperative bowel preparation | MBP alone for patients undergoing CRS ± HIPEC including probable colectomy should not be indicated MBP alone for patients undergoing CRS ± HIPEC including probable rectal resection could be indicated In patients undergoing CRS ± HIPEC, oral antibiotic decontamination with or without preoperative MBP could be indicated | | |
| Preoperative fasting and carbohydrate treatment | Preoperative fasting of 6 h for solids and 2 h for liquids should be indicated routinely Carbohydrate loading until 2 h before induction of anaesthesia could be indicated | | |
| Intraoperative management | | | |
| Antimicrobial prophylaxis and skin preparation | PrAntiseptic shower, shaving and adhesive drapes could be indicated Ophylactic antibiotics within 1 h before incision should be indicated routinely Antibiotic prophylaxis during the postoperative period should not be indicated | | |
| Standard anaesthetic protocol | Cricoid pressure during rapid sequence intubation could be indicated Epidural analgesia should be indicated routinely Multimodal analgesia with one or several agents could be indicated routinely Protective ventilation should be indicated routinely Cardiac output monitoring should be indicated routinely Deep neuromuscular block and reversal by specific antagonists could be indicated | | |
| Intraoperative normothermia | Prevention of intraoperative hypothermia by use of active warming devices should be indicated routinely | | |
| Intraoperative normoglycaemia | Diabetes screening and intraoperative glycaemic control should be indicated routinely | | |

TABLE 2 Preoperative, intraoperative, and postoperative managements for the combined CRS-HIPEC treatment.

TABLE 2 Continued

| Item | Recommendation | | |
|-----------------------------------------------|------------------------------------------------------------------------------------------------------------------------------------------------------------------------------------------------------------------------------------------------------------------|--|--|
| Perioperative fluid management | Use of GDFT and catecholamines guided by advanced/invasive monitoring should be indicated routinely Substitution of losses (fluids and protein) by use of crystalloids could be indicated Limiting postop fluid-related weight gain is advised | | |
| Transfusion and management of coagulopathy | Restrictive transfusion should be performed routinely TXA alone or with cryoprecipitate could be administered Prothrombin complex concentrate could be administered | | |
| Early extubation | Early extubation should be done routinely | | |
| Postoperative management | | | |
| Nasogastric drainage | Prophylactic nasogastric drainage should not be done | | |
| Urinary indwelling catheter | Removal of urinary catheter as early as postoperative day 3 is recommended Removal of urinary catheter before removal of the epidural catheter could be indicated | | |
| Postoperative analgesia | Thoracic epidural analgesia containing local anaesthetics and short-acting opiates is recommended After TEA removal, analgesia with paracetamol (acetaminophen), NSAIDs and opioids is recommended | | |

PONV, postoperative nausea and vomiting; TIVA, total intravenous anesthesia; MBP, mechanical bowel preparation; GDFT, goal directed fluid therapy; TXA, tranexamic acid.

this strategy is preferred for the treatment of DMPM. With a median OS of 38.4 to 63.2 months, a five-year survival rate of 39.0% to 91.3%, and a perioperative mortality rate of 0 to 6%, the death risk among the patients with serious adverse events in the perioperative period is more than twice that of the patients without serious adverse events. Effective management, including preoperative, intraoperative, and postoperative management, in the perioperative period for the combined CRS and HIPEC might effectively reduce perioperative mortality (Table 2) (31-33). The combined CRS and HIPEC treatment strategy can completely resect the visible tumor, which can be seen with the naked eye. The supplementation of high-dose HIPEC can enhance treatment efficacy under hyperthermia. The most effective HIPEC regimen is the platinum-based combination of HIPEC with high-dose chemotherapeutic agents, circulating in all the regions of abdominal and pelvic cavities, under sustained hyperthermia (43°C), which enhances the cytotoxicity of the chemotherapeutic agents (Figure 2). The adverse events of combined CRS and HIPEC mainly include pulmonary infection, biliary leakage, abdominal abscess, deep vein thrombosis, anastomotic leakage, congestive heart failure,

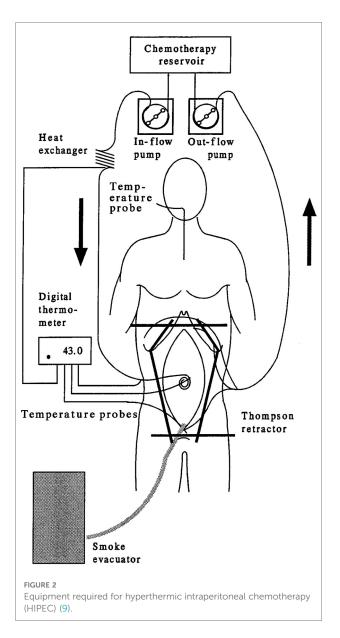

intestinal leakage, intestinal obstruction, incision dehiscence, hematological toxicity, cerebral infarction, pleural effusion, and moderate to severe hypoalbuminemia. These adverse events are correlated with the duration of surgery, PCI score, number of anastomoses, and organs or peritoneum resected (33). The adverse events are graded based on the PSOGI study (6) and consist of 48 adverse events, which are divided into 9 categories; each of which is classified as grade I-V. Grade I adverse events do not require intervention; grade II adverse events require drug therapy; grade III adverse events can be cured by conservative treatment and usually require intervention by auxiliary examinations, such as imaging; grade IV adverse events require intervention in the operation theater; and grade V adverse events are the patients' deaths. Among these, grade III-V adverse events are defined as SAE (severe adverse events).

Systemic chemotherapy (SC)

Palliative systemic chemotherapy

Pleural mesothelioma and DMPM are two different types of tumors. The effects of chemotherapeutic agents are similar for both these tumor types. However, the clinical trials, evaluating systemic therapy for the treatment of DPMP are limited. This might be due to the less effectiveness of single-agent and combination chemotherapies against DMPM with remission rates below 15%-20%. In phase III clinical trial, Vogelzang et al. recommended the use of pemetrexed in combination with cisplatin as a first-line chemotherapy regimen for the treatment of malignant pleural mesothelioma (34, 35). Two more studies reported that pemetrexed alone or in combination with cisplatin could effectively treat DMPM (median OS rates of 8.7 months and 13.1 months, respectively) (36, 37). The results showed that pemetrexed was well-tolerated with a low incidence of grade III/IV adverse events, among which, hematologic toxic reactions (2%) and non-hematologic toxic reactions, such as dehydration (7%), nausea (5%), and vomiting (5%), were the most common. A phase II clinical trial (38) showed that the combination of pemetrexed with gemcitabine could extend the median OS of DMPM patients to 26.8 months. However, the combined treatment regimen showed a higher incidence rate of serious adverse events. This combination is the first-line chemotherapy regimen for inoperable patients. The alternative second-line regimens include the combination of cisplatin with irinotecan or gemcitabine and tremelimumab, a monoclonal antibody against cytotoxic T-lymphocyteassociated antigen 4 (CTLA4). However, the current secondline regimens have not shown any survival advantage in the relapsed or refractory cases.

Perioperative chemotherapy

Adjuvant chemotherapy combined with a drug regimen is recommended for DMPM patients, receiving the combination of CRS and HIPEC and having at least one poor prognostic factor, such as sarcomatous or biphasic type, involvement of lymph node, Ki-67 > 9%, PCI >17, adjuvant chemotherapy combined with a drug regimen is advised. The patients, receiving CRS + HIPEC and having a good prognosis, such as complete CRS, epithelial type, no lymph node involvement, Ki-67 \leq 9%, PCI \leq 17, require regular follow-up. It is unclear whether the patients will be benefitted from the adjuvant chemotherapy. The most preferred chemotherapy regimen is a combination of platinum and pemetrexed.

Peritoneal chemotherapy (PC)

PC can be used to treat malignant tumors on the peritoneal surface. The administration of high-dose chemotherapeutic drugs into the peritoneal cavity can reduce their systemic adverse effects. Studies on the intraperitoneal chemotherapy for DMPM have recommended postoperative intraperitoneal chemotherapy to enhance the efficacy of CRS and HIPEC combination therapy (39). There are two types of intraperitoneal chemotherapies. For the patients with DMPM, receiving CRS and HIPEC combination therapy, local adjuvant therapy (EPIC and/or NIPEC) can be recommended in combination with systemic chemotherapy if the postoperative clinical conditions are adequate. Long-term regional chemotherapy can improve the survival rates of DMPM patients (40). However, there is no definitive intraperitoneal chemotherapy regimen. An in-vitro study (41) suggested that the cisplatin and gemcitabine or cisplatin and pemetrexed combination therapies were more effective as compared to the single-agent cisplatin in thoracic chemotherapy; this study can serve as a basis for further studies on the abdominal chemotherapy regimens.

Immunotherapy

Malignant mesothelioma is sensitive to immunotherapy. Currently, preclinical studies and small sample clinical trials have been conducted on immunotherapy of mesothelioma. Tumor necrosis factor-α (TNFα), interferon (IFN), granulocyte-macrophage colony-stimulating factor (GM-CSF), and interleukin-6 (IL-6) are effective immunotherapeutic agents for mesothelioma (42). Tani et al. (43) also reported that the combination of activated cytotoxic T lymphocytes (CTL) and chemotherapy was effective for DMPM patients. A phase II clinical trial (44) used tremelimumab, an anti-CTLA4 antibody, as a second-line treatment for mesothelioma, showing a disease control rate of 31% and progression-free survival (PFS) of 6 months. In addition, an animal study (45) showed that the pulse-treated dendritic cells could inhibit mesothelioma growth and control the local recurrence of mesothelioma. The immune-related drugs can kill tumor cells by blocking the negative costimulatory signaling pathways and activating the effector T cells. Simultaneously, the activated T cells can attack normal tissues and induce inflammatory cascades or even inflammatory storms by releasing cytokines, such as ILs and IFNs, resulting in various degrees of immunotherapy-related adverse reactions (irAEs). The irAEs can spread to various organ systems throughout the body, causing numerous toxicities, such as immunotherapy-related skin toxicity, gastrointestinal toxicity, liver toxicity, endocrine adverse reactions, pulmonary toxicity, bone and muscle toxicity, and rare immunotherapy-related toxicities, including neurotoxicity, cardiotoxicity, ocular toxicity, and nephrotoxicity (**Figure 3**) (46). The diagnosis and treatment of malignancy by a multidisciplinary team (MDT) approach through multidimensional discussions and analyses of irAEs can diagnose malignancy as early as possible, formulate a reasonable diagnosis, develop a reasonable treatment pathway and strategy, improve the efficiency of diagnosis and treatment plan, and improve the prognosis and quality of life of the patients (47). Further studies are needed to explore the efficacy of immunotherapy on DMPM.

Targeted molecular therapy

In most DMPM patients, strong ERBB1 (HER1) activation is associated with the co-activation of ERBB2 (HER2), ERBB3 (HER3), Axl receptor tyrosine kinase (Axl), and c-Met/ hepatocyte growth factor receptor (MET); this activation is mediated mainly by the heterodimerization of receptors and by an autocrine-paracrine loop, which is induced by the expression of its cognate ligand. miRNA34a can downregulate the expression of Axl (48). Mutations were found in the structural domain of MET Sema in two "progressive" DMPM patients. The combined targeted molecular therapy of Axl and MET could inhibit the cellular motility in the DMPM cell line obtained from "progressive" DMPM. A study (49) also suggested that the coordinated activity of multiple crosstalk receptor tyrosine kinases (RTKs) was directly involved in the biological processes of DMPM. These results strongly recommend that the combined inhibition of ERBB1/ERBB2 and ERBB3, MET and Axl, or PI3K/AKT/mTOR signaling pathway might be a valid therapeutic strategy, which requires further clinical investigations.

Conclusions

DMPM is an unusual primary malignancy of the peritoneal mesothelial cell origin. The etiology and pathogenesis of DMPM are unknown. It might be caused by the interaction of carcinogenic environmental factors and the genetic susceptibility of the patients. Most early-stage patients are asymptomatic or have non-specific symptoms, thereby having a high misdiagnosis rate and poor prognosis. Some patients might benefit from the combination therapy of CRS and HIPEC. Complete CRS is an indicator of a good prognosis. The combination of pemetrexed and cisplatin is the first-line chemotherapy regimen for patients, who cannot undergo surgery. Adjuvant chemotherapy with the combination of pemetrexed and cisplatin is recommended for DMPM patients, receiving the combination of CRS and HIPEC and having at least one poor prognostic factor. The optimal

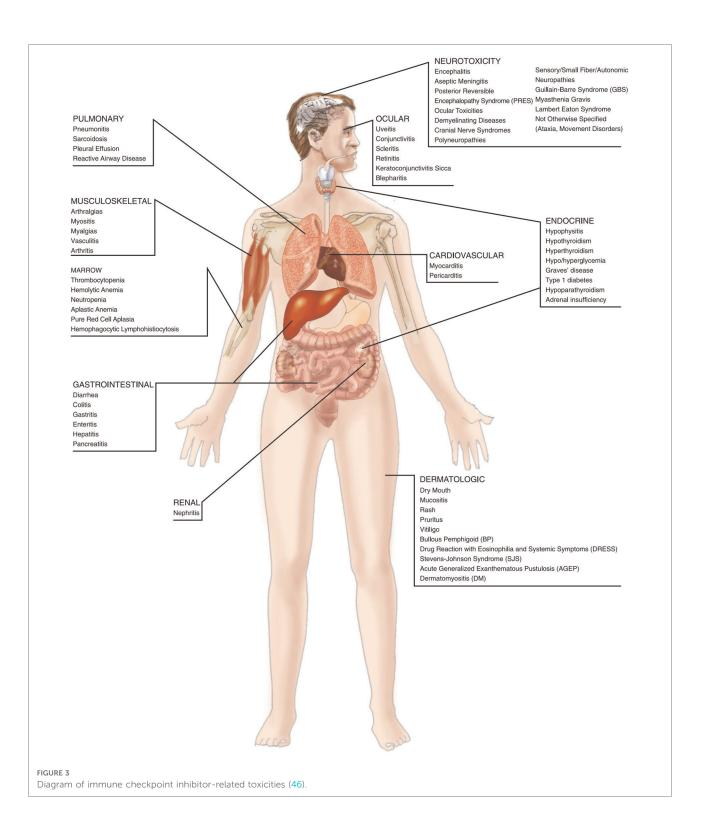

outcome after combination therapy is determined by the pathological and biological markers of disease aggressiveness, such as proliferative activity and podoplanin expression. The patients, receiving the combination of CRS and HIPEC and having a favorable prognosis, require regular follow-up.

Moreover, the effectiveness of adjuvant chemotherapy is needed to be further evaluated. This includes a physical examination, CT scan of the chest/abdomen/pelvis, laparoscopy, and serum cancer markers. The best practice for managing DMPM is the peritoneal surface malignancy-

multidisciplinary team (PSM-MDT). PSM-MDT might significantly change the evaluation and management of DMPM. The phosphatidylinositol 3-kinase (PI3K)/AKT serine/threonine kinase 1 (AKT)/mammalian target of rapamycin (mTOR) signaling pathway is overactivated or altered in many cancer types, thereby regulating a wide range of cellular processes, such as the cellular survival, proliferation, growth, metabolism, angiogenesis, and metastasis. The overexpression of this signaling pathway also drives the malignant phenotype of DMPM, showing promising potential for developing novel interventional strategies. Further research and understanding of the molecular biology and immunology of this disease might enhance the therapeutic strategies for the long-term survival and quality of life of DMPM patients.

Author contributions

SHG and LBS conceived and designed the study and helped to draft the manuscript. CGL performed the data collection. All authors contributed to the article and approved the submitted version.

References

1. Moolgavkar SH, Meza R, Turim J. Pleural and peritoneal mesotheliomas in SEER: age effects and temporal trends, 1973–2005. *Cancer Causes Control.* (2009) 20:935–44. doi: 10.1007/s10552-009-9328-9

2. Miller J, William H. A malignant tumor arising from the endothelium of peritoneum, and producing mucoid ascetic fluid. *J Pathol Bacteriol.* (1908) 12:267–78. doi: 10.1002/path.1700120212

3. Bianchi C, Bianchi T. Global mesothelioma epidemic: trend and features. Indian J Occup Environ Med. (2014) 18:82-8. doi: 10.4103/0019-5278.146897

4. Bridda A, Padoan I, Mencarelli R, Frego M. Peritoneal mesothelioma: a review. *MedGenMed.* (2007) 9:32.

5. Carbone M, Guo Z, Mao W. Improving the accuracy of mesothelioma diagnosis in China. J Thorac Oncol. (2017) 12:e132. doi: 10.1016/j.jtho.2017.04.020

6. Kusamura S, Kepenekian V, Villeneuve L, Lurvink RJ, Govaerts K, De Hingh IHJT, et al. Peritoneal mesothelioma: PSOGI/EURACAN clinical practice guidelines for diagnosis, treatment and follow-up. *Eur J Surg Oncol.* (2021) 47:36–59. doi: 10.1016/j.ejso.2020.02.011

7. Gazdar AF, Carbone M. Molecular pathogenesis of malignant mesothelioma and its relationship to simian virus 40. *Clin Lung Cancer*. (2003) 5:177–81. doi: 10. 3816/CLC.2003.n.031

8. Yan TD, Deraco M, Elias D, Glehen O, Levine EA, Moran BJ, et al. A novel tumor-node-metastasis (TNM) staging system of diffuse malignant peritoneal mesothelioma using outcome analysis of a multi-institutional database*. *Cancer.* (2011) 117:1855–63. doi: 10.1002/cncr.25640

9. Sugarbaker PH. Successful management of microscopic residual disease in large bowel cancer. *Cancer Chemother Pharmacol.* (1999) 43:S15-25. doi: 10. 1007/s002800051093

10. Park JY, Kim KW, Kwon HJ, Park MS, Kwon GY, Jun SJ, et al. Peritoneal mesotheliomas: clinicopathologic features, CT findings, and differential diagnosis. *AJR Am J Roentgenol.* (2008) 191:814–25. doi: 10.2214/AJR.07.3628

11. Baratti D, Kusamura S, Deraco M. Circulating CA125 and diffuse malignant peritoneal mesothelioma. *Eur J Surg Oncol.* (2009) 35:1198–9. doi: 10.1016/j.ejso. 2009.04.007

12. Liang YF, Zheng GQ, Chen YF, Song H, Yin WJ, Zhang L. CT Differentiation of diffuse malignant peritoneal mesothelioma and

Acknowledgments

The authors would like to thank all the reviewers who participated in the review and MJEditor (www.mjeditor.com) for their linguistic assistance during the preparation of this manuscript.

Conflict of interest

The authors declare that the research was conducted in the absence of any commercial or financial relationships that could be construed as a potential conflict of interest.

Publisher's note

All claims expressed in this article are solely those of the authors and do not necessarily represent those of their affiliated organizations, or those of the publisher, the editors and the reviewers. Any product that may be evaluated in this article, or claim that may be made by its manufacturer, is not guaranteed or endorsed by the publisher.

peritoneal carcinomatosis. J Gastroenterol Hepatol. (2016) 31:709-15. doi: 10. 1111/jgh.13260

13. Kato K, Gemba K, Fujimoto N, Aoe K, Takeshima Y, Inai K, et al. Computed tomographic features of malignant peritoneal mesothelioma. *Anticancer Res.* (2016) 36:1067–72. doi: 10.21873/anticanres.11205

14. Low RN, Barone RM, Lucero J. Comparison of MRI and CT for predicting the peritoneal cancer Index (PCI) preoperatively in patients being considered for cytoreductive surgical procedures. *Ann Surg Oncol.* (2015) 22:1708–15. doi: 10. 1245/s10434-014-4041-7

15. de Bree E, Koops W, Kröger R, van Ruth S, Verwaal VJ, Zoetmulder FAN. Preoperative computed tomography and selection of patients with colorectal peritoneal carcinomatosis for cytoreductive surgery and hyperthermic intraperitoneal chemotherapy. *Eur J Surg Oncol.* (2006) 32:65–71. doi: 10.1016/j. ejso.2005.09.016

16. Koh JL, Yan TD, Glenn D, Morris DL. Evaluation of preoperative computed tomography in estimating peritoneal cancer index in colorectal peritoneal carcinomatosis. *Ann Surg Oncol.* (2009) 16:327–33. doi: 10.1245/s10434-008-0234-2

17. Low RN, Barone RM, Rousset P. Peritoneal MRI in patients undergoing cytoreductive surgery and HIPEC: history, clinical applications, and implementation. *Eur J Surg Oncol.* (2021) 47:65–74. doi: 10.1016/j.ejso.2019.02. 030

18. Laghi A, Bellini D, Rengo M, Accarpio F, Caruso D, Biacchi D, et al. Diagnostic performance of computed tomography and magnetic resonance imaging for detecting peritoneal metastases: systematic review and metaanalysis. *Radiol Med.* (2017) 122:1–15. doi: 10.1007/s11547-016-0682-x

19. Dubreuil J, Giammarile F, Rousset P, Rubello D, Bakrin N, Passot G, et al. The role of 18F-FDG-PET/ceCT in peritoneal mesothelioma. *Nucl Med Commun.* (2017) 38:312–8. doi: 10.1097/MNM.00000000000649

20. Laterza B, Kusamura S, Baratti D, Oliva GD, Deraco M. Role of explorative laparoscopy to evaluate optimal candidates for cytoreductive surgery and hyperthermic intraperitoneal chemotherapy (HIPEC) in patients with peritoneal mesothelioma. *In Vivo.* (2009) 23:187–90. doi: 10.1016/j.poly.2004.04.009

21. Nunez MF, Sardi A, Jimenez W, Nieroda C, Sittig M, MacDonald R, et al. Port-site metastases is an independent prognostic factor in patients with

peritoneal carcinomatosis. Ann Surg Oncol. (2015) 22:1267-73. doi: 10.1245/ s10434-014-4136-1

22. Garofalo A, Valle M. Laparoscopy in the management of peritoneal carcinomatosis. *Cancer J.* (2009) 15:190-5. doi: 10.1097/PPO.0b013e3181a58e93

23. Passot G, Dumont F, Goéré D, Arvieux C, Rousset P, Regimbeau JM, et al. Multicentre study of laparoscopic or open assessment of the peritoneal cancer index (BIG-RENAPE). *Br J Surg.* (2018) 105:663–7. doi: 10.1002/bjs.10723

24. Marchevsky AM. Application of immunohistochemistry to the diagnosis of malignant mesothelioma. *Arch Pathol Lab Med.* (2008) 132:397–401. doi: 10.5858/2008-132-397-AOITTD

25. Turkcu G, AlabalIk U, Keles AN, Ibiloglu I, Küçüköner M, Sen HS, et al. Comparison of SKIP expression in malignant pleural mesotheliomas with ki-67 proliferation index and prognostic parameters. *Pol J Pathol.* (2016) 67:108–13. doi: 10.5114/PJP.2016.61445

26. Ordonez NG. Immunohistochemical diagnosis of epithelioid mesothelioma: an update. *Arch Pathol Lab Med.* (2005) 129:1407–14. doi: 10.5858/2005-129-1407-IDOEMA

27. Facchetti F, Gentili F, Lonardi S, Bercich L, Antin AS. Claudin-4 in mesothelioma diagnosis. *Histopathology.* (2007) 51:261–3. doi: 10.1111/j.1365-2559.2007.02743.x

28. Anttila S. Epithelioid lesions of the serosa. Arch Pathol Lab Med. (2012) 136:241-52. doi: 10.5858/arpa.2010-0216-RA

29. Husain AN, Colby TV, Ordóñez NG, Allen TC, Attanoos RL, Beasley MB, et al. Guidelines for pathologic diagnosis of malignant mesothelioma 2017 update of the consensus statement from the international mesothelioma interest group. *Arch Pathol Lab Med.* (2018) 142:89–108. doi: 10.5858/arpa.2017-0124-RA

30. Chirieac LR, Pinkus GS, Pinkus JL, Godleski J, Sugarbaker DJ, Corson JM. The immunohistochemical characterization of sarcomatoid malignant mesothelioma of the pleura. *Am J Cancer Res.* (2011) 1:14–24.

31. Ren H, Wan X, Wei C, Yang G. Spatiotemporal variations in cardiovascular disease mortality in China from 1991 to 2009. *BMC Cardiovasc Disord*. (2019) 19:159. doi: 10.1186/s12872-019-1128-x

32. Solanki SL, Mukherjee S, Agarwal V, Thota RS, Balakrishnan K, Shah SB, et al. Society of onco-anaesthesia and perioperative care consensus guidelines for perioperative management of patients for cytoreductive surgery and hyperthermic intraperitoneal chemotherapy (CRS-HIPEC). *Indian J Anaesth.* (2019) 63:972–87. doi: 10.4103/ija.IJA_765_19

33. Li J, Wang AR, Chen XD, Zhang YX, Pan H, Li SQ. Effect of hyperthermic intraperitoneal chemotherapy in combination with cytoreductive surgery on the prognosis of patients with colorectal cancer peritoneal metastasis: a systematic review and meta-analysis. *World J Surg Oncol.* (2022) 20:200. doi: 10.1186/s12957-022-02666-3

34. Li Y, Zhou YF, Liang H, Wang HQ, Hao JH, Zhu ZG, et al. Chinese Expert consensus on cytoreductive surgery and hyperthermic intraperitoneal chemotherapy for peritoneal malignancies. *World J Gastroenterol.* (2016) 22:6906–16. doi: 10.3748/wjg.v22.i30.6906

35. Ryan CW, Herndon J, Vogelzang NJ. A review of chemotherapy trials for malignant mesothelioma. *Chest.* (1998) 113:66S–73S. doi: 10.1378/chest.113.1_Supplement.66S

36. Vogelzang NJ, Rusthoven JJ, Symanowski J, Denham C, Kaukel E, Ruffie P, et al. Phase III study of pemetrexed in combination with cisplatin versus cisplatin alone in patients with malignant pleural mesothelioma. *J Clin Oncol.* (2003) 21:2636–44. doi: 10.1200/JCO.2003.11.136

37. Janne PA, Wozniak AJ, Belani CP, Keohan ML, Ross HJ, Polikoff JA, et al. Open-label study of pemetrexed alone or in combination with cisplatin for the treatment of patients with peritoneal mesothelioma: outcomes of an expanded access program. *Clin Lung Cancer.* (2005) 7:40–6. doi: 10.3816/CLC.2005.n.020

38. Carteni G, Manegold C, MartinGarcia G, Siena S, Zielinski CC, Amadori D, et al. Malignant peritoneal mesothelioma-results from the international expanded access program using pemetrexed alone or in combination with a platinum agent. *Lung Cancer.* (2009) 64:211–8. doi: 10.1016/j.lungcan.2008.08.013

39. Simon GR, Verschraegen CF, Jänne PA, Langer CJ, Dowlati A, Gadgeel SM, et al. Pemetrexed plus gemcitabine as first-line chemotherapy for patients with peritoneal mesothelioma: final report of a phase II trial. *J Clin Oncol.* (2008) 26:3567–72. doi: 10.1200/JCO.2007.15.2868

40. Sugarbaker PH, Welch LS, Mohamed F, Glehen O. A review of peritoneal mesothelioma at the Washington cancer institute. *Surg Oncol Clin N Am.* (2003) 12:605–21. doi: 10.1016/S1055-3207(03)00045-0

41. Sugarbaker PH, Chang D. Long-term regional chemotherapy for patients with epithelial malignant peritoneal mesothelioma results in improved survival. *Eur J Surg Oncol.* (2017) 43:1228–35. doi: 10.1016/j.ejso.2017.01.009

42. Cameron RB, Hou D. Intraoperative hyperthermic chemotherapy perfusion for malignant pleural mesothelioma: an in vitro evaluation. *J Thorac Cardiovasc Surg.* (2013) 145:496–504. doi: 10.1016/j.jtcvs.2012.10.042

43. Soulie P, Ruffié P, Trandafir L, Monnet I, Tardivon A, Terrier P, et al. Combined systemic chemoimmunotherapy in advanced diffuse malignant mesothelioma. Report of a phase I-II study of weekly cisplatin/interferon alfa-2a. *J Clin Oncol.* (1996) 14:878–85. doi: 10.1200/JCO.1996.14.3.878

44. Tani M, Tanimura H, Yamaue H, Mizobata S, Yamamoto M, Iwahashi M, et al. Successful immunochemotherapy for patients with malignant mesothelioma: report of two cases. *Surg Today*. (1998) 28:647–51. doi: 10.1007/s005950050200

45. Calabro L, Morra A, Fonsatti E, Cutaia O, Amato G, Giannarelli D, et al. Tremelimumab for patients with chemotherapy-resistant advanced malignant mesothelioma: an open-label, single-arm, phase 2 trial. *Lancet Oncol.* (2013) 14:1104–11. doi: 10.1016/S1470-2045(13)70381-4

46. Hegmans JP, Hemmes A, Aerts JG, Hoogsteden HC, Lambrecht BN. Immunotherapy of murine malignant mesothelioma using tumor lysate-pulsed dendritic cells. Am J Respir Crit Care Med. (2005) 171:1168–77. doi: 10.1164/ rccm.200501-057OC

47. Darnell EP, Mooradian MJ, Baruch EN, Yilmaz M, Reynolds KL. Immune-Related adverse events (irAEs): diagnosis, management, and clinical pearls. *Curr Oncol Rep.* (2020) 22:39. doi: 10.1007/s11912-020-0897-9

48. Winters DA, Soukup T, Sevdalis N, Green J, Lamb BW. The cancer multidisciplinary team meeting: in need of change? History, challenges and future perspectives. *BJU Int.* (2021) 128:271–9. doi: 10.1111/bju.15495

49. Belfiore A, Busico A, Bozzi F, Brich S, Dallera E, Conca E, et al. Molecular signatures for combined targeted treatments in diffuse malignant peritoneal mesothelioma. *Int J Mol Sci.* (2019) 20:5817. doi: 10.3390/ijms20225817