

This is a provisional PDF only. Copyedited and fully formatted version will be made available soon.



P O L I S H G Y N E C O L O G Y

# GINEKOLOGIA

## POLSKA

ORGAN POLSKIEGO TOWARZYSTWA GINEKOLOGICZNEGO  
THE OFFICIAL JOURNAL OF THE POLISH GYNECOLOGICAL SOCIETY

ISSN: 0017-0011

e-ISSN: 2543-6767

## The analysis of the therapeutic decisions in a patient with gigantic ovarian leiomyoma

**Authors:** Tomasz Sylwestrzak, Jaroslaw Debniak, Dariusz Wydra, Tomasz Jastrzebski

**DOI:** 10.5603/GP.a2022.0152

**Article type:** Clinical vignette

**Submitted:** 2022-10-18

**Accepted:** 2022-11-20

**Published online:** 2022-12-15

This article has been peer reviewed and published immediately upon acceptance.  
It is an open access article, which means that it can be downloaded, printed, and distributed freely,  
provided the work is properly cited.

Articles in "Ginekologia Polska" are listed in PubMed.

## **The analysis of the therapeutic decisions in a patient with gigantic ovarian leiomyoma**

Tomasz Sylwestrzak, Jaroslaw Debniak, Dariusz Wydra, Tomasz Jastrzebski

*Department of Gynecological Oncology, Medical University of Gdansk, Poland*

### **Corresponding author:**

Tomasz Sylwestrzak

Department of Gynecological Oncology, Medical University of Gdansk, Poland

e-mail: tsylwest@hotmail.com

### **ABSTRACT**

Complicated or unusual cases appear in clinical practice. It's important to know how to react when we face clinical difficulty. The more unusual the case, the longer or more demanding the decision-making process is. In this case we present a patient with a gigantic ovarian tumor whose diagnosis was overturned, and the choice of the surgical procedure changed, which makes this case a very educative example of why we should consult our patients, whenever we may encounter doubts or difficulties in a therapeutic process.

**Key words:** second opinion; HIPEC; CRS; MCPN

### **CASE REPORT**

A 51-year-old patient was admitted in June 2022 to the Gynecologic Oncology Clinic of the University Clinical Center in Gdańsk with the diagnosis of an inoperable tumor of a gigantic size, histopathological type: MCPN — multicystic peritoneal mesothelioma. Diagnosis was made in February 2022 in a different hospital. Patient reported two years of abdominal pain as an

only symptom, ultrasound, followed by CT examination, revealed a great tumor in the abdominal cavity. Histopathological examination and exploratory laparotomy lead to the MCPN diagnosis. Due to the anatomical conditions the tumor was described as inoperable.

After admission to the Clinic in Gdańsk the case was discussed in a multidisciplinary team of surgical oncologists, general surgeons, gynecologists, radiologists, gynecological oncologists and clinical pathologists. The decision was made to treat patient with CRS and HIPEC (cytoreductive surgery and hyperthermic intraperitoneal chemotherapy).

During the surgical procedure the abdominal cavity was opened from the pubic symphysis to 15 cm above umbilicus revealing an extraperitoneal tumor 35 × 28 × 16 cm in size. Adhesions between the tumor, uterus, sigmoid, peritoneum of the bladder and ilium were removed. Tumor was removed, bilateral oophorectomy, hysterectomy and partial omentectomy were performed. Duration of the surgery 270 min. The HIPEC procedure was not performed as intraoperative histopathological examination revealed that the tumor was not a multicystic peritoneal mesothelioma but an ovarian leiomyoma. After 7 days of recovery, the patient left the hospital without any complications. After two weeks histopathological examination confirmed the diagnosis of an ovarian leiomyoma.

## **DISCUSSION**

The above-presented case clearly illustrates the importance of the careful and detailed decision-making process. The use of second opinion is a well-established part of the decision making process in the American healthcare system, but remains underappreciated in the European healthcare systems [1]. It should be a common practice to search for a consult in a questionable or complicated case as it can provide such benefits for the patient as the described case.

The diagnosis of multicystic peritoneal mesothelioma is very rare (1:1 000 000) and ought not to be made without sufficient experience and the use of immunohistological methods. Due to the insufficient clinical data, there is no standard recommended treatment for MCPN but CRS followed by HIPEC combining cisplatin and doxorubicin remains mostly suggested clinical option in order to improve patient's overall survival and decrease the recurrence rates [2].

In this patient, second opinion and reevaluation of the complicated case led to the change of operability status, removal of the tumor in a relatively short surgery — 4.5 h in comparison to an approximately 8 h CRS and HIPEC procedure and correcting the diagnosis from multicystic peritoneal mesothelioma to the ovarian leiomyoma, all of which was of great importance to the patient's treatment and prognosis.

### ***Financial disclosure***

No financial support for this publication, participation of research institutions, associations and other parties are to be reported.

### ***Conflict of interest***

The authors declare no conflict of interest.

## **REFERENCES**

1. Lehmann V, Smets EMA, de Jong M, et al. Patient-provider communication during second opinion consultations in oncology. *Patient Educ Couns*. 2021; 104(10): 2490–2497, doi: [10.1016/j.pec.2021.03.011](https://doi.org/10.1016/j.pec.2021.03.011), indexed in Pubmed: [33744055](https://pubmed.ncbi.nlm.nih.gov/33744055/).
2. Noiret B, Renaud F, Piessen G, et al. Multicystic peritoneal mesothelioma: a systematic review of the literature. *Pleura Peritoneum*. 2019; 4(3): 20190024, doi: [10.1515/pp-2019-0024](https://doi.org/10.1515/pp-2019-0024), indexed in Pubmed: [31667333](https://pubmed.ncbi.nlm.nih.gov/31667333/).



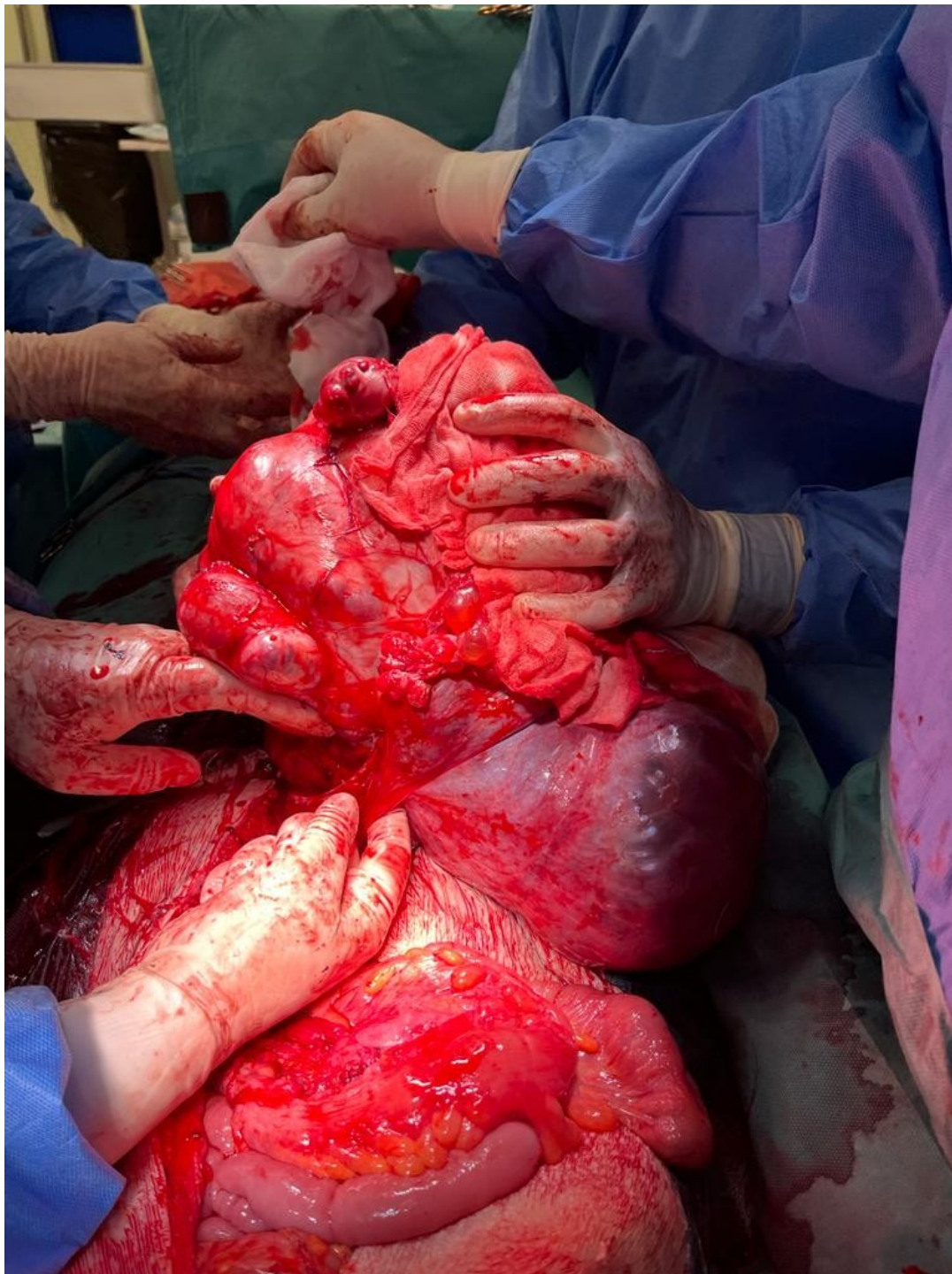

**Figure 1.** An intraoperative view of the tumor being removed from the abdomen after removing adhesions



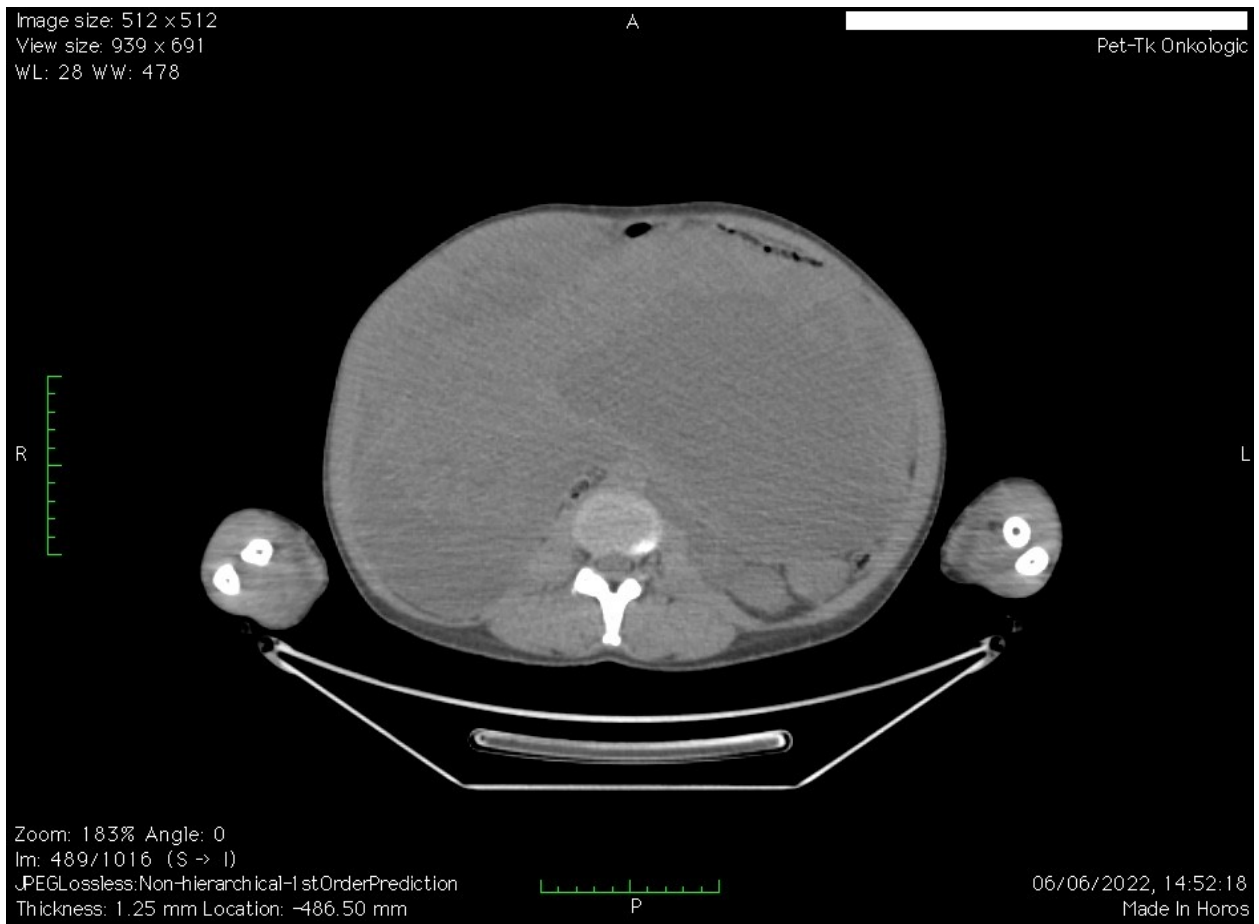

**Figure 2.** A CT scan revealing a gigantic tumor in the abdominal cavity