Original Article



Accuracy of MRI in Diagnosis of Invasive Placenta by Taking Per Operative Findings as Gold Standard

Muhammad Talha¹, Muhammad Wasim Awan², Mashkoor Ahmad³, Mahjabeen Mahmood Kamal⁴

Naila Nasir Usmani⁵, Hassan Mumtaz⁶

¹Resident Radiology, ^{2,4,5} Assistant Professor ³Professor (KRL Hospital Islamabad) ⁶Public Health Scholar, Health Services Academy, Islamabad

| Public Health Scholar, Health Services Academy, Islamabad | | | |
|---|---|--|--|
| Author`s | A B S T R A C T | | |
| Contribution | Objective: To assess the diagnostic accuracy of magnetic resonance imaging | | |
| ^{1,2} Substantial contributions to the conception or design of the work; | (MRI) in detecting invasive placentas using per-operative findings as the gold | | |
| or the acquisition, analysis, or | standard. | | |
| interpretation of data for the work | Methodology: A prospective cross-sectional study was conducted in the | | |
| Manuscript writing | diagnostic radiology department of KRL General Hospital Islamabad during Oct 2019 to Sep 2021. Sixty prenatal individuals were identified as having a high risk of invasive placenta and underwent MRI (Phillips 1.5 T) to confirm the diagnosis. A trainee radiologist and a consultant radiologist reviewed the images. The MRI's sensitivity, specificity, positive predictive value, negative predictive value, and accuracy was calculated using a 2×2 contingency tables. Results: Ten cases of invasive placenta were detected postoperatively (gold standard). The MRI had a sensitivity of 90%, a specificity of 93%, a positive | | |
| ³ Final Approval of the study to be | | | |
| published, ^{4,5,6} Data Collection, | | | |
| data analysis, Manuscript writing, | | | |
| Funding Source: None Conflict of Interest: None | | | |
| Received: Dec 12, 2021 | | | |
| Accepted: June 06, 2022 | | | |
| Address of Correspondent | predictive value of 90%, a negative predictive value of 90%, and an accuracy of 92.3 percent, respectively. | | |
| Dr Hassan Mumtaz | Conclusion: The study concluded that magnetic resonance imaging (MRI) offers | | |
| Public Health Scholar, Health | a good diagnostic accuracy and is a reproducible technology for prenatal | | |
| Services Academy, Islamabad | identification of invasive placentas. | | |
| hassanmumtaz.dr@gmail.com | Keywords: Invasive Placenta, Magnetic Resonance Imaging, Prenatal Diagnosis | | |

Cite this article as: Talha M, Awan MW, Ahmad M, Kamal MM, Usmani NN, Mumtaz H. Accuracy of MRI in Diagnosis of Invasive Placenta by Taking Per Operative Findings as Gold Standard. Ann Pak Inst Med Sci. 2022; 18(2):109-113.doi. 10.48036/apims.v17i4.592

Introduction

Maternal mortality and morbidity are significant risks during pregnancy and childbirth. ¹ More than 10% of all pregnancies are adversely affected by invasive placentation, the most severe form of placental adhesion. A defective decidua basalis layer allows chorionic villi to enter the myometrium in this condition. ² It is estimated that an invasive placenta is responsible for one percent of all pregnancy-related hemorrhage and deaths. There is a significant maternal morbidity and mortality from hysterectomy in more than half of all hemorrhages. ³

There are three types of invasive placenta, each with a different degree of myometrial invasion: "Placenta Accreta" which is confined to the uterine lining and does not penetrate it; "placenta Invaginata" that invades the uterine lining. Myometrium invasion and penetration are referred to as "placenta increta" and "placenta percreta,"

respectively. ⁴ The presence of invasive placenta ranks third on Pakistan's list of reasons for hysterectomy after uterine rupture and atony. At least 10 placentas because of previa and previous uterine procedures, such as caesarean sections or myomectomy, invasive placenta is more likely. ⁵

An increasing number of invasive placentas have been found over the last three decades. C-sections are the most common method of acquiring an invasive placenta, and as a result, the procedure carries an eight-fold risk premium. ⁶ Prior to scheduling a life-threatening C-section in an advanced care centre with newborn and maternal intensive care units, blood products, and multidisciplinary specialists, rapid prenatal diagnosis is important.⁷

Ultrasonography has a sensitivity and specificity of about 90% for diagnosing an invasive placenta. An

inexperienced operator, lack of history, obesity, and a posteriorly-placed placenta can all affect the accuracy of ultrasound imaging.⁸ MRI can detect an invasive placenta, although it is more expensive and less accurate than USG.⁹

This is due to the entire image of placental invasion provided by MRI. There is no issue for MRI with the posterior placenta and obesity, and worldwide guidelines suggest it. ¹⁰ Previa and invasive placenta can both be overestimated by early MRIs, thus it's better to hold out on getting one until 36 weeks. Placental invasion can potentially be exaggerated by future MR studies. ¹¹ The presence of intraplacental dark bands, uterine bulging, changing uterine signal intensity, placental lacunae with hyperintensity, and placental implantation on a previous C-section scar might all be indicators of an invasive placenta. ¹²

Early prenatal identification using MRI is the key to reducing the significant death and morbidity rates that are commonly linked with invasive placenta. Our study aimed to evaluate the diagnostic accuracy of MRI to detect invasive placentas using the gold standard of findings obtained during surgery.

Methodology

Maternal mortality and morbidity are significant risks during pregnancy and childbirth. ¹ More than 10% of all pregnancies are adversely affected by invasive placentation, the most severe form of placental adhesion. A defective decidua basalis layer allows chorionic villi to enter the myometrium in this condition. ² It is estimated that an invasive placenta is responsible for one percent of all pregnancy-related hemorrhage and deaths. There is a significant maternal morbidity and mortality from hysterectomy in more than half of all hemorrhages. ³

There are three types of invasive placenta, each with a different degree of myometrial invasion: "Placenta Accreta" which is confined to the uterine lining and does not penetrate it; "placenta Invaginata" that invades the uterine lining. Myometrium invasion and penetration are referred to as "placenta increta" and "placenta percreta," respectively. ⁴ The presence of invasive placenta ranks third on Pakistan's list of reasons for hysterectomy after uterine rupture and atony. At least 10 placentas because of previa and previous uterine procedures, such as caesarean sections or myomectomy, invasive placenta is more likely. ⁵

An increasing number of invasive placentas have been found over the last three decades. C-sections are the most common method of acquiring an invasive placenta, and as a result, the procedure carries an eight-fold risk premium.⁶ Prior to scheduling a life-threatening Csection in an advanced care centre with newborn and maternal intensive care units, blood products, and multidisciplinary specialists, rapid prenatal diagnosis is important.⁷

Ultrasonography has a sensitivity and specificity of about 90% for diagnosing an invasive placenta. An inexperienced operator, lack of history, obesity, and a posteriorly-placed placenta can all affect the accuracy of ultrasound imaging. ⁸ MRI can detect an invasive placenta, although it is more expensive and less accurate than USG. ⁹

This is due to the entire image of placental invasion provided by MRI. There is no issue for MRI with the posterior placenta and obesity, and worldwide guidelines suggest it. ¹⁰ Previa and invasive placenta can both be overestimated by early MRIs, thus it's better to hold out on getting one until 36 weeks. Placental invasion can potentially be exaggerated by future MR studies. ¹¹ The presence of intraplacental dark bands, uterine bulging, changing uterine signal intensity, placental lacunae with hyperintensity, and placental implantation on a previous C-section scar might all be indicators of an invasive placenta. ¹²

Early prenatal identification using MRI is the key to reducing the significant death and morbidity rates that are commonly linked with invasive placenta. Our study aimed to evaluate the diagnostic accuracy of MRI to detect invasive placentas using the gold standard of findings obtained during surgery.

Results

Sixty-Nine patients who fulfilled inclusion criteria underwent MRI. Patients were between 28 - 40 years of age with a mean age of 32. 2 years. Out of these 30 patients had parity 1-3 (43.46%) and 39 had parity >3 (61.5%). According to this study, as the number of previous cesarean sections increased, so did the prevalence of invasive placentation in those patients who had more previous C sections. Findings were recorded in Table I.

Out of Sixty-Nine patients, the invasive placenta was confirmed per operatively in 53 patients. MRI correctly

diagnosed invasive placenta in 49 patients (True positives) while it falsely diagnosed invasive placenta in 4 patients (false positive). Preoperatively, 5 of 16 patients with negative MRI results was diagnosed with invasive placentation (false negative), even though the scans had ruled out 11 possible scenarios (True negatives), as shown in Table II.

The sensitivity, specificity, PPV, NPV, and diagnostic accuracy of MRI were 90.74%, 73.33%, 92.45%, 68.75%, and 86.95%, as shown in Table III.

Results of MRI features of invasive placenta were also assessed. Lower uterine bulge and focal disruption of the hypointense myometrial layer is seen in Figure I. Reduced myometrial thickness and dark intra placental bands are seen in figure II.

| Table I: Comparison of the number of previous C-sections with the frequency of invasive placentation. | | | | |
|---|-------------------|------------|--|--|
| No. of previous | Invasive placenta | Percentage | | |
| C-Sections | preoperatively | | | |
| 1 | 5 | 7.24% | | |
| 2 | 7 | 10.14% | | |
| 3 | 18 | 26.08% | | |
| 4 | 39 | 56.54% | | |
| Total | 69 | 100% | | |

Table II: Comparison of Preoperative Findings vsMRI

| MRI | Per Operative finding | | Total |
|-------|-----------------------|----|-------|
| | Yes | No | _ |
| YES | 49 | 4 | 53 |
| NO | 5 | 11 | 16 |
| Total | 54 | 15 | 69 |

Table III: Diagnostic Value of MRI in Comparisonof Preoperative Findings

| ¥8 | |
|---------------------------|--------|
| Diagnostic Test | Value |
| Sensitivity | 90.74% |
| Specificity | 73.33% |
| Positive Predictive Value | 92.45% |
| Negative Predictive Value | 68.75% |
| Diagnostic Accuracy | 86.95% |
| | |

Discussion

Prenatal diagnosis of PA using the most commonly used diagnostic tools was the goal of this study. The findings on ultrasound were similar to the findings of an Egyptian study published in 2019.¹⁴

We only used MRI in cases that were high risk due to the high cost and restricted availability of this technique. Also, the MRI results were in accordance with earlier ones. Positive and negative predictive values were high, as were sensitivity, specificity, and negative predictive values for the Ultra Sound. MRI can be a problem-solving tool, although it is most beneficial in the most demanding circumstances. Sensitivity and specificity measurements verified this.

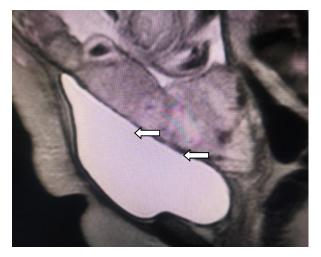

Figure I. Showing T2 weighted sagittal image in one of the patients showing focal disruption of the hypointense myometrial layer.

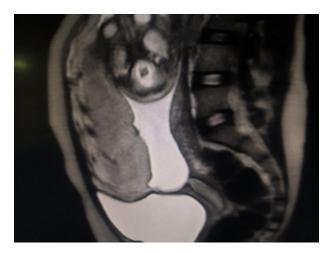

Figure II. Showing T2 weighted sagittal image in a patient showing Intra placental.

In a study at the University of Medical Sciences, Masshad, Iran, MRI sensitivity and specificity were found to be 76 and 83%, while our study found sensitivity of 90.74 percent and specificity of 73.33%. ¹⁵

The US method of prenatal diagnosis was selected as the basis for our prenatal diagnostics because it is widely

available and simple to use. Although MRI is more expensive and does not match the PA criteria, most pregnant women are already familiar with the procedure known as sonography. ¹⁶ On the basis of non-contrast magnetic resonance imaging, our study was conducted (MRI). According to Warshak et al.¹⁷ Sensitivity was 77% and specificity was 96%, however, in our investigation, sensitivity was 90% and specificity was 73%.

Our study reported a sensitivity of 90.74 percent and specificity of 73.33 percent for MR diagnostic accuracy, while a study at Holy Family Hospital ¹⁸ found an overall MR diagnostic accuracy of 86.92 percent. This study's findings are comparable to those of other research.¹⁹

According to a study done at CMH Quetta Pakistan, MRI and ultrasound had good sensitivity and accuracy for detecting placenta accreta in patients with previous scars, which is similar to our results.²⁰

Othman AIA et al ²¹ has shown the sensitivity and specificity of MRI in diagnosing MAP as 100.0% and 85.7% respectively 9 while a local study has shown the sensitivity, specificity and accuracy of the MRI in diagnosing MAP as 71.4%, 72.2%, and 72% respectively.²²

Limitations: Small sample size was a limitation of our study.

Conclusion

Because of its accuracy, magnetic resonance imaging (MRI) can help doctors better diagnose Morbidly Adherent Placenta (MAP) and benefit patients as well. We recommend it as the main screening method for correct detection of MAP because it is accurate and non-invasive.

References

 Jauniaux E, Collins S, Burton GJ. Placenta accreta spectrum: pathophysiology and evidence-based anatomy for prenatal ultrasound imaging. Am J Obstet Gynecol 2018; 218: 75-87.

https://doi.org/10.1016/j.ajog.2017.05.067

- 2. Kaplan CG. Color Atlas of Gross Placental Pathology. 2nd edn: Springer; 2007.
- Creanga AA, Syverson C, Seed K, et al. Pregnancy-Related mortality in the United States, 2011-2013. Obstet Gynecol 2017; 130: 366-73. <u>https://doi.org/10.1097/AOG.00000000002114</u>

- In Peripartum Hysterectomy; A High Alert in Obstetrics. JRMC..2021;25(3):395-9 https://doi.org/10.37939/jrmc.v25i3.1664
- Jakobsson M, Tapper A-M, Colmorn LB, Lindqvist PG, Klungsøyr K, Krebs L, et al. Emergency peripartum hysterectomy: results from the prospective Nordic Obstetric Surveillance Study (NOSS). Acta Obstet Gynecol Scand 2015; 94: 745-754. https://doi.org/10.1111/aogs.12644
- Thurn L, Lindqvist PG, Jakobsson M, et al. Abnormally invasive placenta prevalence, risk factors, and antenatal suspicion: results from a large population-based pregnancy cohort study in the Nordic countries. BLOG 2016, 123: 1348-55123(8).

https://doi.org/10.1111/1471-0528.13547

- Biler A, Ekin A, Ozcan A, Inan AH, Vural T, Toz E. Is it safe to have multiple repeat cesarean sections? A high volume tertiary care center experience. Pak J Med Sci. 2017;33(5):1074-1079. <u>https://doi.org/10.1097/01</u>
- D'Antonio F, lacovella C, Bhide A. Prenatal identification of invasive placentation using ultrasound: systematic review and meta-analysis. Ultrasound Obstet Gynecol 2013; 42: 509-17.<u>https://doi.org/10.1002/uog.13194</u>
- Bowman ZS, Eller AG, Kennedy AM, et al. ultrasound accuracy for the prediction of placenta accreta. Am J Obstet Gynecol 2014; 211: 177.e1-177.e7. <u>https://doi.org/10.1016/j.ajog.2014.03.029</u>
- Cantwell R, Clutton-Brock T, Cooper G. Saving mothers' lives: reviewing maternal deaths to make motherhood safer: 2006-2008. The eighth report of the Confidential inquiries into maternal deaths in the United Kingdom. BJOG 2011;118 Suppl 1: 1-203. DOI: <u>https://doi.org/10.1111/j.1471-0528.2010.02847.x</u>
- 11. Horowitz JM, Berggruen S, McCarthy RJ, et al. When timing is everything: are placental MRI examinations performed before 24 weeks gestational age reliable? AJR Am J Roentgenol 2015; 205: 685-92. https://doi.org/10.2214/AJR.14.14134
- 12. Placenta previa, placenta accreta, and vasa previa. https://www.rcog.org.uk/en/patients/patientleaflets/placenta-praevia/
- Khan N, Mughal HH, Khaliq M, Hanif M. Accuracy of magnetic resonance Imaging in Diagnosing Morbidly Adherent Placenta. J Soc Obstet Gynaecol Pak 2021; 11(1):5-9
- El Gelany, S., Ibrahim, E.M., Mohammed, M. et al. Management of bleeding from morbidly adherent placenta during elective repeat caesarean section: retrospective record -based study. BMC Pregnancy Childbirth.2019; 19: 106 <u>https://doi.org/10.1186/s12884-019-2244-4</u>

- Ayati S, Pourali L, Pezeshkirad M, Toosi FS, Nekooei S, Shakeri MT, Golmohammadi MS.. Accuracy of color Doppler ultrasonography and magnetic resonance imaging in diagnosis of placenta accreta: A survey of 82 cases. Int J Reprod Biomed. 2017;15(4):225-230. https://doi.org/10.29252/ijrm.15.4.225
- 16. Levine D. Ultrasound versus magnetic resonance imaging in fetal evaluation. Top Magn Reson Imaging. 2001

;12(1):25-38. doi: 10.1097/00002142-200102000-00004. PMID: 11215713.

https://doi.org/10.1097/00002142-200102000-00004

 Warshak CR, Eskander R, Hull AD, Scioscia AL, Mattrey RF, Benirschke K, et al. Accuracy of ultrasonography and magnetic resonance imaging in the diagnosis of placenta accreta. Obstet Gynecol. 2006;108:573-81. <u>https://doi.org/10.1097/01.AOG.0000233155.62906.6d</u>