



Suprahyoid Neck: Anatomy and Principle of Pathology

SHORT ABSTRACT

SOFIE VAN CAUTER (D)

u ubiquity press

ABSTRACT

The suprahyoid neck extends from the hyoid bone inferiorly to the skull base, excluding the orbit, sinonasal and oral cavity. The suprahyoid neck is anatomically complex but can be organized into different spaces based on the fascial planes. Multiple systems with slightly different namings are adapted. As a consensus, 5 principal spaces and 2 posterior midline spaces can be recognized. Each space contains unique contents which are subject to a predictable set of disease processes. Localization of lesions to a particular space allows the generation of a limited radiologic differential diagnosis. This is termed a "space-specific diagnosis". The anatomy and related pathology of the pharyngeal mucosal, the parapharyngeal, the carotid space, the masticator space, the parotid space, the retropharyngeal space, and the perivertebral space will be discussed. After the presentation, participants will be able to comprehend the anatomy of the suprahyoid neck, understand the concept of a space- specific diagnosis and formulate a (differential) diagnosis when encountering pathology in the suprahyoid neck region.

CORRESPONDING AUTHOR:

Sofie Van Cauter

Ziekenhuis Oost-Limburg, BE vancautersofie@gmail.com

KEYWORDS:

ENT; suprahyoid neck; spacespecific differential diagnosis

TO CITE THIS ARTICLE:

Van Cauter S. Suprahyoid Neck: Anatomy and Principle of Pathology. *Journal of the Belgian Society of Radiology*. 2022; 106(1): 111, 1–2. DOI: https://doi.org/10.5334/ jbsr.2937 The suprahyoid neck extends from the hyoid bone inferiorly to the skull base, excluding the orbit, sinonasal, and oral cavity. The suprahyoid neck is anatomically complex but can be organized into different spaces based on the fascial planes.

Multiple systems with slightly different namings are adapted. As a consensus, five principal spaces and two posterior midline spaces can be recognized.

Each space contains unique contents which are subject to a predictable set of disease processes. Localization of lesions to a particular space allows the generation of a limited radiologic differential diagnosis. This is termed a *space-specific diagnosis*. The anatomy and related pathology of the pharyngeal mucosal, the parapharyngeal Figure 1, the carotid space, the masticator space, the parotid space, the retropharyngeal space, and the perivertebral

space will be discussed. After the presentation, participants will be able to comprehend the anatomy of the suprahyoid neck, understand the concept of a space-specific diagnosis and formulate a (differential) diagnosis when encountering pathology in the suprahyoid neck region.

COMPETING INTERESTS

Member of the subcomittee "head and neck radiology" in the European Society of Neuroradiology (ESNR).

AUTHOR AFFILIATION

Sofie Van Cauter orcid.org/0000-0002-9537-3795 Ziekenhuis Oost-Limburg, BE

PARAPHARYNGEAL SPACE

Secondary lesions: displacement patterns

Masticator space posteromedially
Parotid space anteromedially
Pharyngeal mucosal space posterolaterally
Carotid space anteriorly
Retropharyngeal space anterolaterally

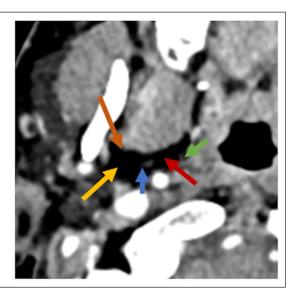

Figure 1 The secondary displacement patterns of the fat in the parapharyngeal place may help to localize pathology in the surrounding spaces and aid in the space-specific diagnosis of pathology in the suprahyoid neck.

TO CITE THIS ARTICLE:

Van Cauter S. Suprahyoid Neck: Anatomy and Principle of Pathology. *Journal of the Belgian Society of Radiology*. 2022; 106(1): 111, 1–2. DOI: https://doi.org/10.5334/jbsr.2937

Submitted: 21 September 2022 Accepted: 29 September 2022 Published: 18 November 2022

COPYRIGHT:

© 2022 The Author(s). This is an open-access article distributed under the terms of the Creative Commons Attribution 4.0 International License (CC-BY 4.0), which permits unrestricted use, distribution, and reproduction in any medium, provided the original author and source are credited. See http://creativecommons.org/licenses/by/4.0/.

Journal of the Belgian Society of Radiology is a peer-reviewed open access journal published by Ubiquity Press.

