Review



Degenerative bony changes in the temporal component of the temporomandibular joint – review of the literature

MARIA JUSTINA ROXANA VÎRLAN¹, DANIELA ELENA COSTEA^{2,3}, DIANA LORETA PĂUN⁴, Adina Zamfir-Chiru-Anton⁵, Alin Gabriel Sterian⁶, Arsenie Dan Spînu^{7,8}, Victor Nimigean⁹, Vanda Roxana Nimigean¹

¹⁾Department of Oral Rehabilitation, Faculty of Dental Medicine, Carol Davila University of Medicine and Pharmacy, Bucharest, Romania

²⁾The Gade Laboratory for Pathology and Centre for Cancer Biomarkers (CCBIO), Department of Clinical Medicine, Faculty of Medicine, University of Bergen, Bergen, Norway

³⁾Department of Pathology, Haukeland University Hospital, Bergen, Norway

⁴⁾Department of Endocrinology, Faculty of Medicine, Carol Davila University of Medicine and Pharmacy, Bucharest, Romania

⁵⁾Department of Otorhinolaryngology, Grigore Alexandrescu Emergency Hospital for Children, Bucharest, Romania

⁶⁾Department of Pediatric Orthopedic Surgery, Grigore Alexandrescu Emergency Hospital for Children, Bucharest, Romania

⁷⁾Department of Urology, Faculty of Medicine, Carol Davila University of Medicine and Pharmacy, Bucharest, Romania

⁸⁾Department of Urology, Dr Carol Davila Central Military Emergency University Hospital, Bucharest, Romania

⁹⁾Department of Anatomy, Faculty of Dental Medicine, Carol Davila University of Medicine and Pharmacy, Bucharest, Romania

Abstract

Temporomandibular joint (TMJ) changes are quite frequent in adults, but not all changes are degenerative. A high prevalence of bone alterations in the TMJs was reported by different research groups. Disturbed remodeling of bony articulating structures occurs because of overloading masticatory forces or because the mechanical loading in the area out-weighs the adaptive capacity of the TMJ structures. Although most of the degenerative TMJ alterations are identified at the level of the condylar process, a complete evaluation of the degenerative modifications encountered in the temporal TMJ region should not be forgotten as they are important for a comprehensive assessment and further management of the clinical situation. Several research groups have described osseous remodeling in the temporal component of the TMJ. Evidence is scarce for degenerative modifications at the level of the articular eminence and thickening of the roof of the glenoid fossa has been associated with osteoarthritis.

Keywords: temporomandibular joint, temporomandibular disorders, degenerative temporomandibular changes, osteoarthritis, osteoarthrosis, temporal bone.

Introduction

The term "temporomandibular disorders" (TMDs) generally refers to afflictions of the masticatory muscles, of the temporomandibular joint (TMJ) or its associated structures, accompanied by some symptoms like myalgia, arthralgia, dysfunction, crepitation, cephalalgia, otalgia, dizziness or even tinnitus [1–6]. Degenerative joint disease (DJD) is a common intra-articular TMD defined by TMJ articular tissue degradation and bony modifications at the level of the condyle and/or articular eminence (AE) of the temporal bone [7].

The temporal component of the TMJ is formed by the glenoid fossa (situated in the inferior part of the squamous region of the temporal bone) and its anterior limit – the AE [8].

The anatomic parts of the temporal component of the TMJ can be observed on routine dental radiographic (Figure 1,

A–D) or on TMJ cone-beam computed tomography (CBCT) examinations (Figure 2).

It was classically established that bone remodeling occurs in regions exposed to high masticatory loads and for the TMJ these areas are the temporal eminence and the condylar process [9]. The AE of the temporal bone is the superoanterior area of the mandibular fossa, on which the condyle travels during mandibular movements [10, 11]. Therefore, it would be normal to suspect or to look for degenerative changes at the level of the temporal component of the TMJ.

It is well known that the progressive joint remodeling of the TMJ leads to bone changes in the mandibular fossa, commonly found in osteoarthritis (OA) [12–15]. However, many research groups have written that the TMJ osseous degenerative features were more frequently encountered in the condyle rather than at the level of the AE or articular fossa [16–23]. Nevertheless, a complex understanding of TMJ degenerative bony modifications is essential for a

This is an open-access article distributed under the terms of a Creative Commons Attribution-NonCommercial-ShareAlike 4.0 International Public License, which permits unrestricted use, adaptation, distribution and reproduction in any medium, non-commercially, provided the new creations are licensed under identical terms as the original work and the original work is properly cited. correct diagnosis and management of the TMD [21, 24].

Alterations in the AE or at the roof of the glenoid fossa (RGF) are also important observations in the diagnostic imaging of the TMJ [25]. Although most of the degenerative TMJ changes are identified at the level of the condylar

process, a complete evaluation of the degenerative modifications encountered in the temporal TMJ region should not be forgotten as they are important for a comprehensive assessment and further management of the case.

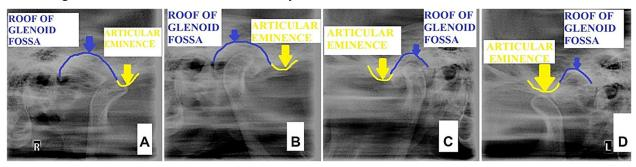

Figure 1 – Visualization of the temporal components of the TMJ on radiographic examinations (plain radiography): (A and C) Sagittal view of the TMJ area in the open mouth; (B and D) Closed mouth position. L: Left; R: Right; TMJ: Temporomandibular joint.

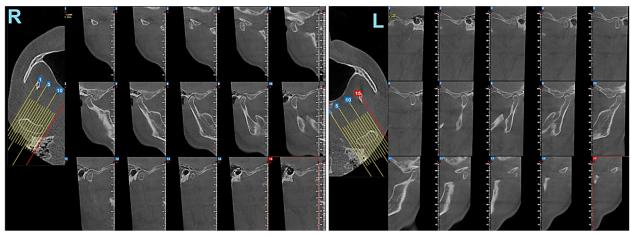

Figure 2 – CBCT analysis in the TMJ region: sagittal oblique CBCT of the right (R) and left (L) TMJs. CBCT: Conebeam computed tomography; TMJ: Temporomandibular joint.

Aim

The aim of this study was to conduct a literature review on the type and occurrence of degenerative changes in the temporal part of the TMJ: in the AE and at the level of the RGF.

A Materials and Methods

References were collected from the *Clarivate Analytics/ISI Thomson Web of Knowledge, PubMed*, and *Google Scholar* databases. The exact search words were "degenerative temporomandibular changes" and temporal bone" or "osteoarthritis" or "osteoarthrosis" and "temporomandibular joint" or "articular eminence" or "roof of the glenoid fossa". The abstracts and titles of the identified articles were manually screened by the same authors. Article duplicates were eliminated, as well as the papers with no full-text availability and the ones that were written in other languages than English. Conference papers were excluded. The time frame of the research ranged from March to December 2021.

The inclusion criteria were: (*i*) papers published in a peer-reviewed scientific journal, (*ii*) available in full text, (*iii*) containing the following words in different combinations: "degenerative temporanadibular changes", "temporal bone", "osteoarthritis", "osteoarthrosis", "temporomandibular joint", "articular eminence", "roof of the glenoid fossa", (*iv*) case

reports, experimental studies, reviews studies, letters to the editors.

The exclusion criteria were: (*i*) full text not available, (*ii*) conference papers, (*iii*) posters and theses.

The titles and abstracts of the retrieved papers were screened manually by two investigators and the articles that did not meet the inclusion criteria were removed. When the two authors did not agree on the inclusion criteria, a third author was requested to reach a decision. Another screening of the references was performed by a third author. The corresponding author carried out a manual selection on the reference list of the selected papers with the aim of adding other relevant studies to the analysis. At the end, the corresponding author completed a final check of all the included papers. The selected papers were analyzed in full-text version.

Finally, a total of 76 publications were identified and selected: 64 articles, seven reviews, two letters to the editor, one case report and three books. The comprehensive analysis is based on references with a wide publication time frame (1979–2021), containing mostly papers which appeared in the last decade.

DJD of the TMJ

The two subclasses of DJD of the TMJ are osteoarthrosis and OA [7], but sometimes there might be a confusion between the two DJD in the dental literature. OA is the most common form of arthritis of the TMJ [26], described by synovial tissue chronic inflammation, progressive degradation of the cartilage and remodeling of the subchondral bone [27]. TMJ osteoarthrosis consists also in progressive alteration of the cartilaginous surface, synovial membrane, and bone [28].

However, the term arthrosis emphasizes the reduction of the cartilage resulting in consequent alterations at the bone level [29]. Earlier articles describe OA as an inflammatory condition within the joint that results from a degenerative condition and osteoarthrosis as a degenerative disorder of the joint with abnormal joint form and structure [9, 30].

In other papers, 'osteoarthritis' was depicted as a lowinflammatory arthritic disorder, generated by a wide variety of factors, either inflammatory or not [29, 31], while TMJ degenerative alterations similar to those seen in OA, caused by any low-inflammatory/non-inflammatory arthritic afflictions were defined as osteoarthrosis [31]. However, as the basic etiology, pathology and even treatment are similar, osteoarthrosis and OA are quite frequently confused with one another or even sometimes used as synonyms in the dental TMJ literature [29, 31].

Degenerative bony changes in the TMJ

TMJ changes are quite frequent in adults, but not all changes are degenerative. A high prevalence of bone alterations in the TMJs was reported by different research groups. TMJ osseous modifications were described in 71% of the patients evaluated by a radiologist in Brazil during an entire year [21].

In addition, a 2012 study on 117 asymptomatic participants also showed that 100 (42.7%) TMJs displayed some visible remodeling in the condyle and articular fossa/AE complex [16]. Furthermore, a paper examining TMD elderly individuals encountered bony modifications in 70% of TMJs [19]. However, the presence of bony modifications is not equal to degenerative changes and the modifications should be analyzed considering the clinical context.

TMJ degenerative joint changes can be associated with pain, but other symptoms could be countered (joint function impairment, ankylosis, reduced facial height) or patients might even be asymptomatic [16, 32–34]. Of uttermost importance is the fact that DJD diagnosis should be formulated corroborating patient's history with clinical examination, while imaging analysis is considered the reference standard for a correct diagnosis [7]. CBCT is considered the standard imaging modality for assessing degenerative bone changes of the TMJ [15, 21, 35–37]. Recently, automated detection of TMJ OA from sagittal CBCT images based on artificial intelligence was made possible and may be used to help in the diagnosis process [38].

However, the delimitation between adaptive joint changes and degenerative ones is not always quite clear [9]. Imaging observations should always be interpreted regarding the clinical context also considering the fact that there is also an ambiguous relationship between osseous TMJ morphology and degenerative bone disease [39–41]. Thus, modifications discovered on imaging analysis are not always correlated with patients' signs and symptoms [8]. For example, flattening or cortical sclerosis may indicate normal variation, ageing, remodeling or can be an intermediate stage leading to DJD [7].

Etiology of degenerative joint changes in the temporomandibular region

Etiology of degenerative joint changes in the temporomandibular region is quite complex, controversial and, perhaps, multifactorial [32, 39-41]. Tanaka et al. (2008) [32] considered that it is not very clear why, when exposed to similar factors, some TMJs degenerate, while others don't. Also, although degenerative TMJ changes were more frequently associated with skeletal jaw discrepancies, wide variations were reported in cases with relatively similar malocclusions [16]. TMJ degenerative changes could be multifactorial and might be caused by a wide variety of possible factors: genetic factors [42], gender, dietary loading [43], tooth loss, tooth attrition, occlusal disturbances, TMJ overloading, congenital abnormality (congenital condyle dysplasia), inflammation [44], trauma, ageing [15], bruxism, unilateral chewing, and internal derangement [23, 28, 29, 45-48].

Quite interestingly, a recent study on 100 TMD patients encountered low bone quality in TMD patients, but bone quality could not be correlated with degenerative bone modifications [49]. The condyle–articular disc–AE complex adapts to forces in the TMJ region [50]. Naturally, the mechanical loading generated during TMJ function is distributed to the condyle and glenoid fossa leading to remodeling of joint's components as an essential adaptation biological response [17, 34, 51]. Therefore, disturbed remodeling of bony articulating structures happens as a failure to adapt appropriately to the mechanical loading in the area, as well as/or because of an increased or persistent overloading functions [17, 32, 52, 53]. Thus, dysfunctional remodeling leads to degenerative changes in the TMJ [34].

Degenerative bony changes in the temporomandibular region and dentofacial morphology

The influence of the changes in craniofacial morphology on the TMJ degenerative mechanism is not quite understood [54]. Some studies argued that there might be a connection between degenerative TMJ changes and dentofacial morphology. Degenerative changes of the TMJ were more frequently associated with skeletal jaw discrepancies, especially Class II skeletal and dental relationship [16].

Recently, observations on orthodontic patients with no complaint for any disease concluded that only a small percentage of the TMJs exhibited no symptoms of OA: 14 out of 210 TMJs [55]. Sagittal skeletal relationships have a major influence on the position of the condylar process and on some bony parts of the temporal component of the TMJ, more specifically the inclination and height of the AE [56]. Furthermore, a 2016 systematic review suggested that degenerative disorders could be often found in Class II profiles and hyperdivergent growth patterns [3]. The hypothesis of an association between TMJ OA/osteoarthrosis and dentofacial morphology was also discussed, as smaller and more posteriorly rotated mandibles were observed in Japanese females with TMJ OA/osteoarthrosis as compared to the control asymptomatic Japanese females [57]. Sagittal skeletal patterns as the Class II anteroposterior maxillomandibular relationship

may predispose to diseases or complications [11, 58]. Nevertheless, a 2019 analysis on CBCT images of 213 asymptomatic participants concluded that the prevalence of degenerative TMJ changes observed in the condyle or the articular fossa/AE did not vary in patients of different skeletal patterns [4].

The idea that dental occlusion plays a role in the occurrence of TMD has been very popular and supported for a long time [59]; the absence of posterior teeth also contributes to TMD [60]. After teeth loss, the mandibular condyles follow an almost horizontal trajectory in the protrusive and lateral movements, pressing through the disc on the AE, which will undergo certain resorptions responsible for the onset of TMD. Atrophic mandibular modifications also emerge, the shape of the mandibular condyles' changes by progressive or regressive remodeling, and so does the trajectory of the mandibular canal [61–63].

However, a significant detail is that all the participants in the study by Walewski *et al.* (2019) [4] were reported to be asymptomatic and further research it is needed to investigate if there is a correlation between symptomatic degenerative TMJ changes, DJD and dentofacial morphology.

Degenerative changes in the temporal component of the TMJ

Several research groups have described osseous remodeling in the temporal component of the TMJ. A CBCT analysis on 319 patients reported only a small number of bone modifications in the temporal part of the TMJ: bone changes at the level of the AE were observed in only five cases, modifications both in the condyle and AE were found in 27 patients and five patients presented alterations of the AE and glenoid cavity [21]. Another investigation on 71 patients with imaging characteristics of degenerative arthritis encountered sclerosis of the mandibular fossa in 48% of the cases, while erosion and resorption of the mandibular fossa were associated with only 7% and 1% of the 142 TMJs [15]. Furthermore, a 2015 study on 76 OA patients found a single joint with articular fossa sclerosis, while flattening and pneumatization of the AE were each noticed in five (4.3%) TMJs [23]. Interestingly, no erosion or resorption of the articular fossa were perceived in any of the 117 joints [23]. In 2012, a CBCT research on the prevalence of TMJ OA in asymptomatic patients with dentofacial anomalies did not discover any detectable erosion in the articular fossa/AE complex [16].

Articular surface flattening of the AE/articular fossa complex were detected in nine out of 56 Class II joints, eight of 88 Class III TMJs and only one from 90 Class I TMJs [16]. Subcortical sclerosis in the AE/articular fossa complex was noticed in two Class II joints, one Class I and a single Class III TMJ [16]. Also, a 2015 evaluation on 30 TMJs of elderly patients remarked alterations in the TMJ temporal bony part in a small percent of cases: 10% in the condylar fossa (sclerosis was encountered in two TMJs and subchondral cyst in a single TMJ) and 6.6% in the AE (erosion in one joint and subchondral cysts in two TMJs) [19]. An examination of magnetic resonance imaging (MRI) scans of 74 symptomatic patients with at least one sign or symptom of TMD reported AE with erosion signs in 13 out of 148 TMJs, but no osseous modifications were observed at the level of glenoid fossa of the temporal bone [22].

Table 1 summarizes the main studies regarding the type and occurrence of degenerative changes at the level of the mandibular fossa and AE.

Study	Year	Method	Total No. of patients	Patients' distribution	Age (No. of cases)	No. of TMJs	Type of patients	Bony modifications observed in the temporal component of the TMJ	No. of TMJs with temporal modifications	Percent of TMJs with temporal component alterations
[21]	2012	CBCT	319 patients	78.26% (250) females 21.63% (69) males	10–29 years (5) 30–39 years (93) 40–49 years	-S	TMJ clinical symptoms or signs	AE	5 TMJs	1%
					(62) 50–59 years (46) 60–69 years	638		AE + condyle	27 TMJs	7%
					(38) 70–79 years (16) 80–89 years (12)			AE + glenoid cavity	5 TMJs	1%
		СВСТ	71 patients	84.5% (60) females 15.5% (11)	48.09 years	142	TMJ degenerative arthritis	MF:		
[15]	2009				mean age			 sclerosis 	68 TMJs	48%
[10]					48.18 years			 erosion 	10 TMJs	7%
				males	mean age			 resorption 	2 TMJs	1%
[23]	2015	CBTC	76 patients	85.5% (65) females	30.75 years mean age	117	OA	AF: sclerosis	1 TMJ	0.9%
[20]	2010			14.5% (11) males				AE: flattening	5 TMJs	4.3%
	2012	CBCT	117 patients	45 Class I	23.5 years mean age	90 Class I	Asymptomatic patients + Dentofacial anomalies	AE/AF:		
								 articular 	1/90 Class I	1.11%
				28 Class II	20.3 years mean age	56 Class II		surfaces	9/56 Class II	16.07%
[16]								flattening	8/88 Class III	9.09%
								 subcortical - sclerosis 	1 Class I	1.11%
				44 Class III	21.3 years	88 Class III			2 Class II	3.57%
					mean age			501010010	1 Class III	1.13%

Table 1 – Occurrence of degenerative changes in the temporal component of the TMJ as described by different studies

Study	Year	Method	Total No. of patients	Patients' distribution	Age (No. of cases)	No. of TMJs	Type of patients	Bony modifications observed in the temporal component of the TMJ	No. of TMJs with temporal modifications	Percent of TMJs with temporal component alterations
	2015	CT Multislice helical CT	15 patients	66.66% (10) females 33.33% (5) males	63.06 years mean age	30	TMD at least on one side, generalized OA, age >50 years	CF (10%):	0.7141	100/
								 sclerosis 	3 TMJs	10%
								 subchondral 	1 TMJ	3.33%
[40]								cyst		
[19]								AE (6.6%):		
								 erosion 	1 TMJ	3.33%
								 subchondral 	2 TMJs	6.66%
								cyst		
[00]	0010	MRI	74 patients	68.9% (51) females	40.4 years mean age	148	Symptomatic patients +		13 TMJs	8.78%
[22]	2012			31.1% (23) males	35.9 years mean age		At least one sign/symptom of TMD	AE: erosion		

AE: Articular eminence; AF: Articular fossa; CBCT: Cone-beam computed tomography; CF: Condylar fossa; CT: Computed tomography; MF: Mandibular fossa; MRI: Magnetic resonance imaging; OA: Osteoarthritis; TMD: Temporomandibular disorder; TMJ: Temporomandibular joint.

Degenerative changes at the level of the AE of the temporal bone

A degenerative process happening at the level of the AE leads to modifications of the ipsilateral AE slope [64] and consequently the articular eminence inclination (AEI) is decreased [65]. Numerous research groups observed that TMD, dysfunctions or osseous changes encountered in the AE or in the condyle were associated with reduced AEI [65-68]. A CBCT analysis on 52 TMJ dysfunction patients and 41 control patients revealed that AEI was steeper in healthy control patients than in patients with TMJ dysfunction [67]. It was also shown that AEI had significantly reduced values on the side with unilateral condylar bone change [69]. Moreover, more severe condyle bony alterations were associated with smaller AEI [50]. However, other research groups found that AEI values did not correlate with bony modifications in the condyle [63, 70]. Nevertheless, the results in the study of Sa et al. (2017) [68] suggested a possible explanation. Although no major differences were observed between AEI values and condyles with or without degenerative bone disease, when the bony alterations in the condyle were reported to be more severe (two or more pathological modifications) the mean AEI was decreased. Thus, it seems that only major bony pathologies (two or more bone disease) in the condyle might cause the AEI values to diminish [68].

Interestingly enough, in patients with chewing side preferences, the AEI of the preferred chewing side was higher than the AEI value in the unpreferred side [71]. However, the forces generated during mastication might be quite variable. The masticatory efficacy is quite different in dentate and edentulous subjects, or even between edentulous patients wearing dentures with adhesives and those wearing dentures without dental adhesive [72].

Also, it was stated that attrition causes OA changes with resulting AE flattening [73]. Though, Magnusson *et al.* (2008) [47] reported no statistically significant association between major attrition and the severity of TMJ degenerative modifications.

Of note is also that degenerative modifications secondary to progressive internal derangement of the TMJ lead to reduced AE angulation [74]. Still, another study found no significant differences between disc displacement and normal disc position concerning AEI values [50]. Furthermore, Gil *et al.* (2012) [22] associated osseous alterations in the posterior part of the AE with the position of the articular disc, whereas bony modifications in the anterior AE were not associated with disc position.

Degenerative changes at the level of the RGF

Modifications at the level of the glenoid fossa can be produced by a wide variety of factors [60]. Several papers stated that the RGF appears to be influenced by degenerative bony changes in the TMJ (Table 2) [25, 75, 76].

Significantly higher RGF thickness was observed in TMJs with condylar bone change [77], degenerative joint changes [25] or OA characteristics [75, 76]. Sagittal condylar morphology, but not coronal condyle morphology seems to impact the RGF thickness [8, 74]. Ilgüy *et al.* (2014) [8] described the thickest RGF values in patients with condylar osteophyte OA, while Tsuruta *et al.* (2003) [77] reported significantly greater RGF thickness in condylar erosion cases. However, another paper concluded that RGF thickness was not correlated with condylar erosion [76]. Still, the presence of OA features in the TMJs, such as osteophyte, sclerosis, pseudocyst, and flattening did seem to influence the thickness of RGF [76].

The lowest RGF thickness was encountered in asymptomatic Class I patients [56]. Besides, RGF thickness may not be affected in the beginning of the OA modifications [76]. Of note, in the study by Derwich *et al.* no statistically significant differences concerning the glenoid fossa were found between control patients and TMJs with two or more OA modifications [55].

Study limitations

Small differences regarding the classification as degenerative bone changes have been encountered in the medical literature. For example, there are authors who do not consider the articular surface flattening as OA change if there is no alteration at the level of the condyle [55]. Most of the imaging analysis assessed in the included papers were based on CBCT interpretations, but we have also included publications reporting data obtained with the help of helical computed tomography (CT) [76] or MRI [25]. Interestingly, Kay *et al.* (2011) [25] emphasized that minimum RGF thickness was greater on MRI than on CBCT.

Table 2 – Relationship of the RGF thickness with the condylar bone changes as described by different studies

Study	Year	Method	Total No. of patients	Sex ratio	Age	Type of patients	Total No. of TMJs	No. of TMJs with bony changes	RGF thickness in TMJs with bone changes
[8]	2014	CBCT	105 patients	61.9% (65) females 38.9% (40) males	47.47 years mean age (18–80 years)	Asymptomatic patients	210	Not specified	Increased RGF thickness in TMJs with condylar osteophyte OA
[76]	2003	Helical CT	37 (41) patients	65.85% (27) females 34.14% (14) males	22.3 years mean age (14–33 years)	Orthognathic surgery patients + TMD	74	50 TMJs with bilateral condylar bone change	Increased RGF thickness in TMJs with condylar erosion (18 TMJs)
[75]	2020	CBCT MRI	68 patients	91.17% (62) females 8.82% (6) males	42.3 years mean age (18–81 years)	Normal disc status or Anterior disc displacement with reduction or Anterior disc displacement without reduction	128	88 TMJs with OA	*Not correlated with condylar erosion *Influenced by osteophyte, sclerosis, pseudocyst, flattening

CBCT: Cone-beam computed tomography; CT: Computed tomography; MRI: Magnetic resonance imaging; OA: Osteoarthritis; RGF: Roof of the glenoid fossa; TMJ: Temporomandibular joint.

Conclusions

TMJ changes are quite frequent in adults, but not all changes are degenerative. Disturbed remodeling of bony articulating structures happens when there is an imbalance between the mechanical loading and the adaptive capacity of the TMJ, as well as/or because of an increased or persistent functional overload. Although most of the degenerative TMJ alterations are identified at the level of the condylar process, a complete evaluation of the degenerative modifications encountered in the temporal TMJ region should not be forgotten as they are important for a comprehensive assessment and further management of the case. Several research groups have described osseous remodeling in the temporal component of the TMJ. Evidence is scarce for degenerative modifications at the level of the AE and thickening of the RGF has been associated with OA.

Conflict of interests

The authors declare no conflict of interests.

Funding

This research received no external funding.

References

- List T, Jensen RH. Temporomandibular disorders: old ideas and new concepts. Cephalalgia, 2017, 37(7):692–704. https://doi. org/10.1177/0333102416686302 PMID: 28068790
- [2] Pinto Fiamengui LMS, Furquim BD, De la Torre Canales G, Fonseca Carvalho Soares F, Poluha RL, Palanch Repeke CE, Bonjardim LR, Garlet GP, Rodrigues Conti PC. Role of inflammatory and pain genes polymorphisms in temporomandibular disorder and pressure pain sensitivity. Arch Oral Biol, 2020, 118:104854. https://doi.org/10.1016/j.archoralbio. 2020.104854 PMID: 32763472
- [3] Manfredini D, Segù M, Arveda N, Lombardo L, Siciliani G, Rossi A, Guarda-Nardini L. Temporomandibular joint disorders in patients with different facial morphology. A systematic review of the literature. J Oral Maxillofac Surg, 2016, 74(1):29–46. https://doi.org/10.1016/j.joms.2015.07.006 PMID: 26255097
- [4] Walewski LÂ, Tolentino ES, Yamashita FC, Iwaki LCV, da Silva MC. Cone beam computed tomography study of osteoarthritic alterations in the osseous components of temporomandibular joints in asymptomatic patients according to skeletal pattern, gender, and age. Oral Surg Oral Med Oral Pathol Oral Radiol, 2019, 128(1):70–77. https://doi.org/10.1016/j.oooo.2019. 01.072 PMID: 30876841

- [5] Moreno-Fernández AM, Jiménez-Castellanos E, Iglesias-Linares A, Bueso-Madrid D, Fernández-Rodríguez A, de Miguel M. Fibromyalgia syndrome and temporomandibular disorders with muscular pain. A review. Mod Rheumatol, 2017, 27(2):210–216. https://doi.org/10.1080/14397595.2016.1221 788 PMID: 27539739
- [6] Stelea CG, Agop-Forna D, Dragomir R, Ancuţa C, Törok R, Forna NC, Iordache C. Recovery of post-traumatic temporomandibular joint after mandibular fracture immobilization: a literature review. Appl Sci, 2021, 11(21):10239. https://doi.org/ 10.3390/app112110239 https://www.mdpi.com/2076-3417/11/ 21/10239
- Schiffman E, Ohrbach R, Truelove E, Look J, Anderson G, [7] Goulet JP, List T, Svensson P, Gonzalez Y, Lobbezoo F, Michelotti A, Brooks SL, Ceusters W, Drangsholt M, Ettlin D, Gaul C, Goldberg LJ, Haythornthwaite JA, Hollender L, Jensen R, John MT, De Laat A, de Leeuw R, Maixner W, van der Meulen M, Murray GM, Nixdorf DR, Palla S, Petersson A, Pionchon P, Smith B, Visscher CM, Zakrzewska J, Dworkin SF; International RDC/TMD Consortium Network, International Association for Dental Research; Orofacial Pain Special Interest Group, International Association for the Study of Pain. Diagnostic Criteria for Temporomandibular Disorders (DC/TMD) for Clinical and Research Applications: recommendations of the International RDC/TMD Consortium Network* and Orofacial Pain Special Interest Group[†]. J Oral Facial Pain Headache, 2014, 28(1):6-27. https://doi.org/10.11607/jop.1151 PMID: 24482784 PMCID: PMC4478082
- [8] İlgüy D, İlgüy M, Fişekçioğlu E, Dölekoğlu S, Ersan N. Articular eminence inclination, height, and condyle morphology on cone beam computed tomography. ScientificWorldJournal, 2014, 2014:761714. https://doi.org/10.1155/2014/761714 PMID: 24696193 PMCID: PMC3947926
- [9] Zarb GA, Carlsson GE. Temporomandibular disorders: osteoarthritis. J Orofac Pain, 1999, 13(4):295–306. PMID: 10823044
- [10] Marková M, Gallo LM. The influence of the human TMJ eminence inclination on predicted masticatory muscle forces. Hum Mov Sci, 2016, 49:132–140. https://doi.org/10.1016/j.humov.2016. 06.012 PMID: 27376178
- [11] Vîrlan MJR, Păun DL, Bordea EN, Pellegrini A, Spînu AD, Ivaşcu RV, Nimigean V, Nimigean VR. Factors influencing the articular eminence of the temporomandibular joint (Review). Exp Ther Med, 2021, 22(4):1084. https://doi.org/10.3892/etm. 2021.10518 PMID: 34447477 PMCID: PMC8355702
- [12] Sato H, Fujii T, Yamada N, Kitamori H. The contribution of frontal tomography to the diagnosis of temporomandibular joint osteoarthritis. Dentomaxillofac Radiol, 1992, 21(2):77–80. https:// doi.org/10.1259/dmfr.21.2.1397461 PMID: 1397461
- [13] Honda K, Larheim TA, Sano T, Hashimoto K, Shinoda K, Westesson PL. Thickening of the glenoid fossa in osteoarthritis of the temporomandibular joint. An autopsy study. Dentomaxillofac Radiol, 2001, 30(1):10–13. https://doi.org/10.1038/sj/dmfr/46 00559 PMID: 11175267

- [14] Sülün T, Cemgil T, Duc JM, Rammelsberg P, Jäger L, Gernet W. Morphology of the mandibular fossa and inclination of the articular eminence in patients with internal derangement and in symptom-free volunteers. Oral Surg Oral Med Oral Pathol Oral Radiol Endod, 2001, 92(1):98–107. https://doi.org/10.1067/ moe.2001.114621 PMID: 11458253
- [15] Alexiou K, Stamatakis H, Tsiklakis K. Evaluation of the severity of temporomandibular joint osteoarthritic changes related to age using cone beam computed tomography. Dentomaxillofac Radiol, 2009, 38(3):141–147. https://doi.org/10.1259/dmfr/59 263880 PMID: 19225084
- [16] Krisjane Z, Urtane I, Krumina G, Neimane L, Ragovska I. The prevalence of TMJ osteoarthritis in asymptomatic patients with dentofacial deformities: a cone-beam CT study. Int J Oral Maxillofac Surg, 2012, 41(6):690–695. https://doi.org/10.1016/ j.ijom.2012.03.006 PMID: 22464854
- [17] Tsai CM, Chai JW, Wu FY, Chen MH, Kao CT. Differences between the temporal and mandibular components of the temporomandibular joint in topographic distribution of osseous degenerative features on cone-beam computerized tomography. J Dent Sci, 2021, 16(3):1010–1017. https://doi.org/10.1016/j. jds.2020.12.010 PMID: 34141117 PMCID: PMC8189869
- [18] de Leeuw R, Boering G, Stegenga B, Lambert LG. Radiographic signs of temporomandibular joint osteoarthrosis and internal derangement 30 years after nonsurgical treatment. Oral Surg Oral Med Oral Pathol Oral Radiol Endod, 1995, 79(3):382– 392. https://doi.org/10.1016/s1079-2104(05)80233-1 PMID: 7621016
- [19] Massilla Mani F, Sivasubramanian SS. A study of temporomandibular joint osteoarthritis using computed tomographic imaging. Biomed J, 2016, 39(3):201–206. https://doi.org/10. 1016/j.bj.2016.06.003 PMID: 27621122 PMCID: PMC6138784
- [20] Campos MIG, Campos PSF, Cangussu MCT, Guimarães RC, Line SRP. Analysis of magnetic resonance imaging characteristics and pain in temporomandibular joints with and without degenerative changes of the condyle. Int J Oral Maxillofac Surg, 2008, 37(6):529–534. https://doi.org/10.1016/j.ijom.2008.02. 011 PMID: 18440778
- [21] dos Anjos Pontual ML, Freire JSL, Barbosa JMN, Frazão MAG, dos Anjos Pontual A. Evaluation of bone changes in the temporomandibular joint using cone beam CT. Dentomaxillofac Radiol, 2012, 41(1):24–29. https://doi.org/10.1259/dmfr/17815139 PMID: 22184625 PMCID: PMC3520276
- [22] Gil C, Santos KCP, Dutra MEP, Kodaira SK, Oliveira JX. MRI analysis of the relationship between bone changes in the temporomandibular joint and articular disc position in symptomatic patients. Dentomaxillofac Radiol, 2012, 41(5):367–372. https:// doi.org/10.1259/dmfr/79317853 PMID: 22241883 PMCID: PMC3520361
- [23] Cömert Kiliç S, Kiliç N, Sümbüllü MA. Temporomandibular joint osteoarthritis: cone beam computed tomography findings, clinical features, and correlations. Int J Oral Maxillofac Surg, 2015, 44(10):1268–1274. https://doi.org/10.1016/j.ijom.2015. 06.023 PMID: 26194774
- [24] Hatcher DC, Aboudara CL. Diagnosis goes digital. Am J Orthod Dentofacial Orthop, 2004, 125(4):512–515. https://doi.org/10. 1016/j.ajodo.2003.12.009 PMID: 15067269
- [25] Kai Y, Matsumoto K, Ejima K, Araki M, Yonehara Y, Honda K. Evaluation of the usefulness of magnetic resonance imaging in the assessment of the thickness of the roof of the glenoid fossa of the temporomandibular joint. Oral Surg Oral Med Oral Pathol Oral Radiol Endod, 2011, 112(4):508–514. https://doi. org/10.1016/j.tripleo.2011.05.013 PMID: 21855373
- [26] de Souza RF, Lovato da Silva CH, Nasser M, Fedorowicz Z, Al-Muharraqi MA. Interventions for the management of temporomandibular joint osteoarthritis. Cochrane Database Syst Rev, 2012, 2012(4):CD007261. https://doi.org/10.1002/14651858. CD007261.pub2 PMID: 22513948 PMCID: PMC6513203
- [27] Wang XD, Zhang JN, Gan YH, Zhou YH. Current understanding of pathogenesis and treatment of TMJ osteoarthritis. J Dent Res, 2015, 94(5):666–673. https://doi.org/10.1177/0022034 515574770 PMID: 25744069
- [28] Levorová J, Machoň V, Guha A, Foltán R. Osteoarthrosis of temporomandibular joint related to the defects of posterior dentition: a retrospective study. Prague Med Rep, 2016, 117(4): 176–184. https://doi.org/10.14712/23362936.2016.18 PMID: 27930895

- [29] Boutault F, Cavallier Z, Lauwers F, Prevost A. Temporomandibular joint arthroplasty for osteoarthrosis: a series of 24 patients that received a uni- or bilateral inter-positional silicone sheet. J Stomatol Oral Maxillofac Surg, 2018, 119(3): 199–203. https://doi.org/10.1016/j.jormas.2018.02.004 PMID: 29471049
- [30] Dworkin SF, LeResche L. Research diagnostic criteria for temporomandibular disorders: review, criteria, examinations and specifications, critique. J Craniomandib Disord, 1992, 6(4):301–355. PMID: 1298767
- [31] Mercuri LG. Osteoarthritis, osteoarthrosis, and idiopathic condylar resorption. Oral Maxillofac Surg Clin North Am, 2008, 20(2): 169–183, v–vi. https://doi.org/10.1016/j.coms.2007.12.007 PMID: 18343323
- [32] Tanaka E, Detamore MS, Mercuri LG. Degenerative disorders of the temporomandibular joint: etiology, diagnosis, and treatment. J Dent Res, 2008, 87(4):296–307. https://doi.org/10.1177/15 4405910808700406 PMID: 18362309
- [33] Morales H, Cornelius R. Imaging approach to temporomandibular joint disorders. Clin Neuroradiol, 2016, 26(1):5–22. https://doi. org/10.1007/s00062-015-0465-0 PMID: 26374243
- [34] Derwich M, Mitus-Kenig M, Pawlowska E. Interdisciplinary approach to the temporomandibular joint osteoarthritis – review of the literature. Medicina (Kaunas), 2020, 56(5):225. https:// doi.org/10.3390/medicina56050225 PMID: 32397412 PMCID: PMC7279162
- [35] Shetty US, Burde KN, Naikmasur VG, Sattur AP. Assessment of condylar changes in patients with temporomandibular joint pain using digital volumetric tomography. Radiol Res Pract, 2014, 2014:106059. https://doi.org/10.1155/2014/106059 PMID: 25332835 PMCID: PMC4190052
- [36] Zain-Alabdeen EH, Alsadhan RI. A comparative study of accuracy of detection of surface osseous changes in the temporomandibular joint using multidetector CT and cone beam CT. Dentomaxillofac Radiol, 2012, 41(3):185–191. https:// doi.org/10.1259/dmfr/24985971 PMID: 22378752 PMCID: PMC3520284
- [37] Jeon KJ, Lee C, Choi YJ, Han SS. Analysis of three-dimensional imaging findings and clinical symptoms in patients with temporomandibular joint disorders. Quant Imaging Med Surg, 2021, 11(5):1921–1931. https://doi.org/10.21037/qims-20-857 PMID: 33936975 PMCID: PMC8047356
- [38] Lee KS, Kwak HJ, Oh JM, Jha N, Kim YJ, Kim W, Baik UB, Ryu JJ. Automated detection of TMJ osteoarthritis based on artificial intelligence. J Dent Res, 2020, 99(12):1363–1367. https://doi.org/10.1177/0022034520936950 PMID: 32609562
- [39] Omami G. Diagnostics of temporomandibular disorder: the good, the bad and the ugly. Oral Surg Oral Med Oral Pathol Oral Radiol, 2015, 120(4):534. https://doi.org/10.1016/j.oooo. 2015.05.103 PMID: 26210169
- [40] Al-Ekrish AA, Alfaleh WM. Comparative study of the prevalence of temporomandibular joint (TMJ) osteoarthritic changes in cone beam computed tomograms of temporomandibular disorder (TMD) and non-TMD patients: authors' reply. Oral Surg Oral Med Oral Pathol Oral Radiol, 2015, 120(4):534–536. https:// doi.org/10.1016/j.oooo.2015.06.024 PMID: 26253957
- [41] Al-Ekrish AA, Al-Juhani HO, Alhaidari RI, Alfaleh WM. Comparative study of the prevalence of temporomandibular joint osteoarthritic changes in cone beam computed tomograms of patients with or without temporomandibular disorder. Oral Surg Oral Med Oral Pathol Oral Radiol, 2015, 120(1):78–85. https://doi.org/10.1016/j.oooo.2015.04.008 PMID: 26093683
- [42] Yamaguchi T, Nakaoka H, Yamamoto K, Fujikawa T, Kim YI, Yano K, Haga S, Katayama K, Shibusawa T, Park SB, Maki K, Kimura R, Inoue I. Genome-wide association study of degenerative bony changes of the temporomandibular joint. Oral Dis, 2014, 20(4):409–415. https://doi.org/10.1111/odi.12141 PMID: 23746317
- [43] Liu YD, Liao LF, Zhang HY, Lu L, Jiao K, Zhang M, Zhang J, He JJ, Wu YP, Chen D, Wang MQ. Reducing dietary loading decreases mouse temporomandibular joint degradation induced by anterior crossbite prosthesis. Osteoarthritis Cartilage, 2014, 22(2):302–312. https://doi.org/10.1016/j.joca.2013.11.014 PMID: 24316289 PMCID: PMC4111231
- [44] Xu L, Guo H, Li C, Xu J, Fang W, Long X. A time-dependent degeneration manner of condyle in rat CFA-induced inflamed TMJ. Am J Transl Res, 2016, 8(2):556–567. PMID: 27158347 PMCID: PMC4846904

- [45] Liu F, Steinkeler A. Epidemiology, diagnosis, and treatment of temporomandibular disorders. Dent Clin North Am, 2013, 57(3):465–479. https://doi.org/10.1016/j.cden.2013.04.006 PMID: 23809304
- [46] Dimitroulis G. The prevalence of osteoarthrosis in cases of advanced internal derangement of the temporomandibular joint: a clinical, surgical and histological study. Int J Oral Maxillofac Surg, 2005, 34(4):345–349. https://doi.org/10.1016/j.ijom.2004. 10.013 PMID: 16053840
- [47] Magnusson C, Ernberg M, Magnusson T. A description of a contemporary human skull material in respect of age, gender, temporomandibular joint changes, and some dental variables. Swed Dent J, 2008, 32(2):69–81. PMID: 18700335
- [48] Magnusson C, Nilsson M, Magnusson T. Degenerative changes in human temporomandibular joints in relation to occlusal support. Acta Odontol Scand, 2010, 68(5):305–311. https://doi.org/10. 3109/00016357.2010.494623 PMID: 20586673
- [49] Ulay G, Pekiner FN, Orhan K. Evaluation of the relationship between the degenerative changes and bone quality of mandibular condyle and articular eminence in temporomandibular disorders by cone beam computed tomography. Cranio, 2020, Dec 3, 1–12. https://doi.org/10.1080/08869634.2020.1853307 PMID: 33272140
- [50] Yamada K, Tsuruta A, Hanada K, Hayashi T. Morphology of the articular eminence in temporomandibular joints and condylar bone change. J Oral Rehabil, 2004, 31(5):438–444. https://doi. org/10.1111/j.1365-2842.2004.01255.x PMID: 15140169
- [51] Murphy MK, MacBarb RF, Wong ME, Athanasiou KA. Temporomandibular disorders: a review of etiology, clinical management, and tissue engineering strategies. Int J Oral Maxillofac Implants, 2013, 28(6):e393–e414. https://doi.org/10.11607/jomi.te20 PMID: 24278954 PMCID: PMC4349514
- [52] Arnett GW, Milam SB, Gottesman L. Progressive mandibular retrusion – idiopathic condylar resorption. Part I. Am J Orthod Dentofacial Orthop, 1996, 110(1):8–15. https://doi.org/10.1016/ s0889-5406(96)70081-1 PMID: 8686682
- [53] Arnett GW, Milam SB, Gottesman L. Progressive mandibular retrusion – idiopathic condylar resorption. Part II. Am J Orthod Dentofacial Orthop, 1996, 110(2):117–127. https://doi.org/10. 1016/s0889-5406(96)70099-9 PMID: 8760837
- [54] Yamada K, Saito I, Hanada K, Hayashi T. Observation of three cases of temporomandibular joint osteoarthritis and mandibular morphology during adolescence using helical CT. J Oral Rehabil, 2004, 31(4):298–305. https://doi.org/10.1046/j.1365-2842.2003. 01246.x PMID: 15089933
- [55] Derwich M, Mitus-Kenig M, Pawlowska E. Morphology of the temporomandibular joints regarding the presence of osteoarthritic changes. Int J Environ Res Public Health, 2020, 17(8): 2923. https://doi.org/10.3390/ijerph17082923 PMID: 32340336 PMCID: PMC7215313
- [56] Lobo F, Tolentino ES, Iwaki LCV, Walewski LÂ, Takeshita WM, Chicarelli M. Imaginology tridimensional study of temporomandibular joint osseous components according to sagittal skeletal relationship, sex, and age. J Craniofac Surg, 2019, 30(5):1462–1465. https://doi.org/10.1097/SCS.0000000000 05467 PMID: 31299744
- [57] Matsumoto R, Ioi H, Nishioka M, Goto TK, Nakata S, Nakasima A, Counts AL. TMJ osteoarthritis/osteoarthrosis and dentofacial morphology in Japanese females. Orthod Waves, 2006, 65(3): 101–106. https://doi.org/10.1016/j.odw.2006.06.001 https://www. tandfonline.com/doi/full/10.1016/j.odw.2006.06.001
- [58] Enache AM, Nimigean VR, Mihältan F, Didilescu AC, Munteanu I, Nimigean V. Assessment of sagittal and vertical skeletal patterns in Romanian patients with obstructive sleep apnea. Rom J Morphol Embryol, 2010, 51(3):505–508. PMID: 20809027
- [59] Manfredini D (ed). Current concepts on temporomandibular disorders. 1st edition, Quintessence Publishing Co., Ltd., New Malden, UK, 2010, 95–97. https://www.quintessence-publishing. com/gbr/en/product/current-concepts-on-temporomandibulardisorders
- [60] Paesani DA (ed). Bruxism: theory and practice. 1st edition, Quintessence Publishing Co., Ltd., New Malden, UK, 2010, 299– 300. https://www.quintessence-publishing.com/gbr/en/product/ bruxism
- [61] Nimigean V (red), Sălăvăstru DI, Ivaşcu RV, Nimigean VR. Anatomia capului şi gâtului pentru medicina dentară. Note de

curs. Cermaprint Publishing House, Bucharest, 2014, 58, 193 (in Romanian). https://librarie-cerma-print.ro/CERMAPRINT/ titluri-si-autori/victor-nimigean/anatomia-capului-si-gatului-pentrumedicina-dentara-note-de-curs.html

- [62] Sîrbu VD, Perlea P, Nimigean VR, Bădiţă DG, Şerban A, Nimigean V. Morphological assessment of the mandibular canal trajectory in dentate subjects. Rom J Morphol Embryol, 2017, 58(4):1401–1408. PMID: 29556634
- [63] Nimigean V, Sîrbu VD, Nimigean VR, Bădiţă DG, Poll A, Moraru SA, Păun DL. Morphological assessment of the mandibular canal trajectory in edentate subjects. Rom J Morphol Embryol, 2018, 59(1):235–242. PMID: 29940633
- [64] Jasinevicius TR, Pyle MA, Nelson S, Lalumandier JA, Kohrs KJ, Sawyer DR. Relationship of degenerative changes of the temporomandibular joint (TMJ) with the angle of eminentia. J Oral Rehabil, 2006, 33(9):638–645. https://doi.org/10.1111/j.1365-2842.2006. 01618.x PMID: 16922736
- [65] Ren YF, Isberg A, Westesson PL. Steepness of the articular eminence in the temporomandibular joint. Tomographic comparison between asymptomatic volunteers with normal disk position and patients with disk displacement. Oral Surg Oral Med Oral Pathol Oral Radiol Endod, 1995, 80(3):258–266. https://doi. org/10.1016/s1079-2104(05)80380-4 PMID: 7489266
- [66] Çağlayan F, Sümbüllü MA, Akgül HM. Associations between the articular eminence inclination and condylar bone changes, condylar movements, and condyle and fossa shapes. Oral Radiol, 2014, 30(1):84–91. https://doi.org/10.1007/s11282-013-0149-x https://link.springer.com/article/10.1007/s11282-013-0149-x
- [67] Sümbüllü MA, Cağlayan F, Akgül HM, Yilmaz AB. Radiological examination of the articular eminence morphology using cone beam CT. Dentomaxillofac Radiol, 2012, 41(3):234–240. https:// doi.org/10.1259/dmfr/24780643 PMID: 22074873 PMCID: PMC3520296
- [68] Sa SC, Melo SLS, Melo DP, Freitas DQ, Campos PSF. Relationship between articular eminence inclination and alterations of the mandibular condyle: a CBCT study. Braz Oral Res, 2017, 31:e25. https://doi.org/10.1590/1807-3107BOR-2017.vol31.0025 PMID: 28380089
- [69] Estomaguio GA, Yamada K, Saito I. Unilateral condylar bone change, inclination of the posterior slope of the articular eminence and craniofacial morphology. Orthod Waves, 2008, 67(3):113– 119. https://doi.org/10.1016/j.odw.2008.04.001 https://www. tandfonline.com/doi/full/10.1016/j.odw.2008.04.001
- [70] Choudhary A, Ahuja US, Rathore A, Puri N, Dhillon M, Budakoti A. Association of temporomandibular joint morphology in patients with and without temporomandibular joint dysfunction: a conebeam computed tomography based study. Dent Res J (Isfahan), 2020, 17(5):338–346. PMID: 33343841 PMCID: PMC7737818
- [71] Jiang H, Li C, Wang Z, Cao J, Shi X, Ma J, Liu H. Assessment of osseous morphology of temporomandibular joint in asymptomatic participants with chewing-side preference. J Oral Rehabil, 2015, 42(2):105–112. https://doi.org/10.1111/joor.12240 PMID: 25316207
- [72] Torres-Sánchez C, Montoya-Salazar V, Torres-Lagares D, Gutierrez-Pérez JL, Jimenez-Castellanos E. Comparison of masticatory efficacy among complete denture wearers with two adhesives and dentate individuals: a randomized, crossover, double-blind clinical trial. J Prosthet Dent, 2017, 117(5):614– 620. https://doi.org/10.1016/j.prosdent.2016.09.020 PMID: 27914670
- [73] Granados JI. The influence of the loss of teeth and attrition on the articular eminence. J Prosthet Dent, 1979, 42(1):78– 85. https://doi.org/10.1016/0022-3913(79)90333-0 PMID: 379311
- [74] Kurita H, Ohtsuka A, Kobayashi H, Kurashina K. Flattening of the articular eminence correlates with progressive internal derangement of the temporomandibular joint. Dentomaxillofac Radiol, 2000, 29(5):277–279. https://doi.org/10.1038/sj/dmfr/ 4600542 PMID: 10980562
- [75] Ejima K, Schulze D, Stippig A, Matsumoto K, Rottke D, Honda K. Relationship between the thickness of the roof of glenoid fossa, condyle morphology and remaining teeth in asymptomatic European patients based on cone beam CT data sets. Dentomaxillofac Radiol, 2013, 42(3):90929410. https://doi. org/10.1259/dmfr/90929410 PMID: 22996395 PMCID: PMC 3667534

- [76] Soydan D, Doğan S, Canger EM, Coşgunarslan A, Akgün IE, Kış HC. Effect of internal derangements and degenerative bone changes on the minimum thickness of the roof of the glenoid fossa in temporomandibular joint. Oral Radiol, 2020, 36(1):25–31. https://doi.org/10.1007/s11282-019-00373-6 PMID: 30687874
- [77] Tsuruta A, Yamada K, Hanada K, Hosogai A, Tanaka R, Koyama J, Hayashi T. Thickness of the roof of the glenoid fossa and condylar bone change: a CT study. Dentomaxillofac Radiol, 2003, 32(4):217–221. https://doi.org/10.1259/dmfr/15476586 PMID: 13679351

Corresponding author

Victor Nimigean, Professor, DMD, MD, PhD, Discipline of Anatomy, Faculty of Dental Medicine, Carol Davila University of Medicine and Pharmacy, 17–23 Plevnei Avenue, Sector 1, 010221 Bucharest, Romania; Phone +40722–368 849, e-mail: victornimigean@yahoo.com

Received: April 11, 2022

Accepted: September 1, 2022