Research Article

DOI: 10.5455/2320-6012.ijrms20150320

Non operative treatment of chronic ankle sprain: a study conducted in teaching general hospital, Telangana, India

Sanjay Mattam¹, Panduranga Rao KR¹, Chinthaparthi Mallikarjuna Reddy²*

¹MNR medical College, Sangareddy, Medak-500037, Telangana, India ²Department of Microbiology, Mallareddy Medical College for Women, Suraram Quthbullapur, Hyderabad-500055, Andhra Pradesh, India

Received: 13 January 2015 Accepted: 8 February 2015

***Correspondence:** Dr. Chinthaparthi Mallikarjuna Reddy, E-mail: cpmreddy@gmail.com

Copyright: [©] the author(s), publisher and licensee Medip Academy. This is an open-access article distributed under the terms of the Creative Commons Attribution Non-Commercial License, which permits unrestricted non-commercial use, distribution, and reproduction in any medium, provided the original work is properly cited.

ABSTRACT

Background: Chronic ankle sprain due to "sprained ankle syndrome" may be particularly troublesome. Some causes of chronic ankle instability may be symptomatic insufficiency of pathologic laxity, arthro-kinematic changes, degenerative changes, decrease of proprioception and inadequate neuromuscular control. This study was conducted to review our experience with footwear correction of chronic ankle sprains of grade 2 and 3.

Methods: Ankles of 280 patients, who had chronic ankle sprains grade 2, grade 3 were considered in this study, to assess results of non-operate treatment. Diagnosis was made with history of pain, swelling on walking, clinical findings of swelling, tenderness on antero-lateral aspect of lateral malleolus. All patients were given 3 days of anti-inflammatories, analgesics and footwear modifications. Later patients were advised exercise program.

Results: Out of 280 patients, who were regularly followed, 92% people had relief, 3.4% of patients continued footwear as they had associated symptoms, 3.9% of patient continued to have pain maybe obscure or not following doctor orders.

Conclusion: The study concludes that lateral elevated foot wear made of micro cellular rubber of 0.75 cm is the choice of treatment for grade 2 and 3 ankle sprains. This foot wear helps in biomechanical correction from varus and also decreases symptoms and signs. Cosmetically acceptable.

Keywords: Sprained ankle syndrome, Footwear, Chronic ankle pain

INTRODUCTION

Chronic ankle sprain is mostly due to anterolateral ligament sprain.^{1,2} The frequency of complications and duration of long standing symptoms after ankle sprain has led to the suggestion of "sprained ankle syndrome".³ There is no simple thing as simple ankle sprain.⁴ Anteriortalo-fibular ligament is almost always the first ligament or only ligament to rupture². Chronic residual symptoms persist² if not treated adequately. After severe ankle sprain, persistent symptoms may be particularly

troublesome.⁵ Persistent ankle pain which doesn't resolve even after six weeks of adequate conservative treatment has been termed as unresolved ankle sprain.⁶ Chronic ankle instability is due to symptomatic insufficiency of pathologic laxity, arthro-kinematic changes, degenerative changes, decrease of proprioception and inadequate neuromuscular control.⁷ In addition some degree of synovitis, variance stretching of peroneal muscles, irritation of nerve endings² would be other contributory causes. Relative tenderness is because of peroneal weakness.² Persistent minimal varus instability of talus in ankle mortise painfully coincides with functional instatbility.⁸ Residual symptoms after ankle sprain affect 55% to 72 % of patients at 6 weeks to 18 months.^{3,9} Treatment ranges from rest to ligament reconstruction. Some physical symptoms are present without much obvious explantion¹⁰ it is termed as "unresolved ankle sprain".⁶ The goal of non-operative treatment of chronic ankle sprain is to decrease arthrosis, pain, swelling and correcting biomechanics of ankle, using footwear corrections, anti-inflammatory drugs and muscle strengthening.

The purpose of retrospective clinical study was to review our experience with footwear correction of chronic ankle sprains of grade 2 and 3.

Study also focused on epidemiology, influence of various corresponding variance viz. age, grade, sex, side and duration of symptoms.

METHODS

The study was conducted at MNR medical college Sangareddy, India. 280 patients were diagnosed having chronic ankle sprain from Jan, 2011 - Feb, 2014. We requested general physicians surrounding to refer us untreated chronic ankle pains. Clinical signs of swelling over anterior lateral aspect by end of the day following injury from day one to 4 months were included in the study. Exclusion criteria being grade 1 and grade 4.

The study group comprised of 190 males, 90 female patients, with mean average age of 32 years. We divided patients into groups according to age. Group one: age less than 20 years (92 patients), group two: 21 to 40 years (146 patients), and third 41 to 60 years (42 patients).

Taking into consideration the duration of symptoms, we separated patients into 3 categories i.e., less than 6 weeks, from 6 weeks to 3 months, more than 3 months.

Patients' history was elicited and they were examined clinically for signs, later with X-ray on stress AP view keeping the ankle in plantar flexion. Follow up was done every month until recovery.

Treatment protocol

All chronic lateral ankle pain patients with grade 2 and grade 3^{14} sprains after x-ray in the stress view in plantar flexion of ankle¹⁵ were advised footwear with lateral elevation, covering lateral half of foot wear, inclination of around 45^0 upto 0.75 cm thickness (as shown in the diagram) (Figure 1). They were custom made which worked out economically and cosmetically. Figure 2 shows foot wear correction.

Patients were advised to have two pairs of footwear, one household and other for workplace which they wore for 6weeks to 12 weeks. 98% of patients recovered of pain. Patients went to their regular activities with regular footwear once they recovered. Physio-rehabilitation was continued with (a) strengthening of peroneal muscles using resistance of wall or thearaband. Alleviates pain tenderness over lateral aspect of ankle, (b) walking on forefoot and walking on heel with toes flexed advised to condition foot and ankle.

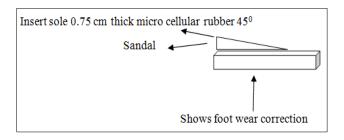

Figure 1: Show line diagram illustration of foot correction.



Figure 2: Shows foot wear correction.

RESULTS

Our study shows 280 patients of 2 years follow up. 257 patients had complete relief. 92% of patients had complete recovery of pain and 3.4% continued wearing footwear they were associated with other symptoms, 3.9% patients were not satisfied may be, they were not following orders or reason being obsure still needs "more evaluation" (Table 1). The right ankle was more commonly involved (Table 2), (Figure 3). Majority were males compared to females, probably injuries in males related to level and type of activity (Figure 4). Most of them had twisting injuries. 4 patients came as late as 6 months, they recovered by 4 months.

Table 1: Table shows results of outcome of footcorrection in ankle sprains.

	Number of patients	Complete recovery	Partial recovery	Not recovered
Number of pts	280	257	10	11
% of patients	100%	92%	3.4%	3.9%

Table 2: Number of patients and ratio of men to
women having ankle sprains.

	Total	Men	Women		
Total No. of patients	280	190	90		
Percentage of patients	100%	68%	32%		
Sales					

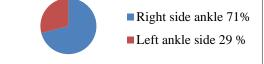

Figure 3: Ratio of patients having right ankle to left ankle sprain.

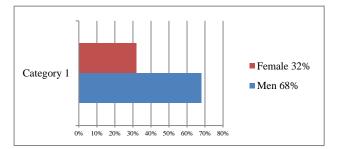

Figure 4: Showing ratio of ankle sprains women to men (Gender ratio).

DISCUSSION

Ankle injuries are common in sports but they are more frequent in leisure activities.¹¹ Our mean average age showed 32.7 years and right ankle being commonly involved as it is the dominant. These observations are similar to other articles^{4,11-13,15} (Table 3). Ankle sprains were more common in young males (20-30 years) and older age females (30-40 years).^{10,11,15,16}

Recalcitrant ankle sprains being more common the treatment of ankle sprain need to be given importance.

Mild Ankle sprains would recover completely with rest for 2-3 days, but moderate injuries with pain would not heal completely, causing pain and swelling. Instability of foot after injury to lateral ligament of ankle persistent minimal varus, instability of talus in ankle mortise was possible cause of functional instability.⁸ Majority of the patients came with swelling and mild pain in anteriolateral aspect of the ankle. Pathophysiology of pain was incomplete healing of ligament, capsule and improper biomechanics of talo-calcaneal (mild subluxation),¹⁷ this causes arthrosis later to peroneal muscle weakness.²

This displayed no radiological/clinical abnormality after injury but noted functional instability over year. Adhesions cause function and biomechanical instabilities.⁸ This lateral wedge foot wear would correct biomechanical instability.

Name author	Mean average age	Side	Sex	Recalcitrant	Max mode of injuries
Rileysbosein et al. ¹⁰	28 years	Rt 79% Lt 21%	Male:female	47%	-
Eric elis ¹⁷	22.7 years	Rt 66% Lt 33%	Male >female	-	Sports
Msyeumgphiletal ¹⁸	28 years	Rt 75% Lt 25%	Male >female	75%	Leisure activities
Malcom Glasgow et al. ¹⁹	30 years	-	Male >female	26%	Leisure activities
Ville Alanen et al. ¹¹	30 years	Rt = Lt	Men >female	-	Leisure activities
Our article	32.7 years	$\begin{array}{l} R=71\%\\ Lt=29\% \end{array}$	Men >female	3.9%	Leisure activities

Table 3: Showing comparative values of different authors' studies.

Subtalar ligament complex may also be injured and is difficult to distinguish contribution of these two joints.¹⁰ stress tomography widely forced dorsi flexion and supination may help. Brodein view may show increased gap between the surfaces of posterior subtalar joint. Repetitive strain has also linked to increase of osteo arthritis and articular degeneration at ankle.²⁰ Static ligaments are restraints. Musculotendinous units which

allow for dynamic stabilization of joints, the functional aspect of each of these as it relates to ankle instability.⁷

Fuller²¹ hypothesized that a foot with its centre of pressure medial to subtalar joint has greater supination movement from the vertical ground reaction force, with a more lateral relationship between the cop and joint axis. Thus increased supination cause excessive inversion and

supination internal rotation of the rare foot in closed chain lead to lateral ligament injury.

Inman²¹ VT descrbed more deviated subtalar joint axis would have greater pressure area over medial joint area tensile lateral surface area. So lateral elevation insert prevents same. So better ligament healing, preventing of ligaments and peroneal muscle lengthing thus prevent lateral deviation. peroneal muscles are active before initial foot contact.²³ It is likely to create stiffness in tendons before initial foot contact with ground.^{13,14} This insert prevents further inversion injury and overlenegthining of peroneal muscles. Some patients showed no laxity of ankles but appropriate radiological techniques should confirm that subtalar joint is site of pathology.²

A few patients displayed no clinical or radiological abnormality after injury but noted functional instability after over year.⁸ Adhesions cause functional and biomechanical instabilities.⁶ Atfl is approximate 45⁰ from frontal plane.⁷

Our view thus foot wear wedge has 45⁰ prevent adhesions and biomechanical arthrosis mimicking Atfl. Thus corrected foot wear prevents pain, helps in healing of ligaments and correct biomechanics.

CONCLUSION

The study concludes that Lateral elevated foot wear made of micro cellular rubber of 0.75 cm is the choice of treatment for grade 2 and 3 ankle sprains. This foot wear helps in biomechanical correction from varus and also decreases symptoms and signs. Cosmetically acceptable.

ACKNOWLEDGMENTS

We are thankful to Mr. Ramesh for alteration of sandals as per our specifications, Dr. Chandrashekar superintendent, for supporting my research.

Funding: No funding sources

Conflict of interest: None declared Ethical approval: The study was approved by the institutional ethics committee

REFERENCES

- 1. O'Neill PJ, Parks BG, Walsh R, Simmons LM, Miller SD. Excursion and strain of superficial nerve during inversion ankle sprain. J Bone Joint Surg Am. 2007;89(5):979-86.
- 2. Klennerman. Chronic ankle injuries, J Bone Joint Surg Br. 1998;80-b:11-2.
- 3. Fallat I, Grimm DJ, Saracco JA. Sprained ankle syndrome prevalence and analysis. J Foot Ankle Surg. 1998;37:280-5.
- 4. Verhagan RA, Keizer G, van Dijik CN. Inversion trauma of ankle. Arch Ortho Trauma Surg. 1995;14:92-6.

- Maffulli N, Uglongo, Denaro V. Lateral ankle instability. Bri Editor J Soc Bone Joint Surg. 2010;1:1-3.
- 6. James D. Sullivan. Unresolved ankle sprain. JBJS Org. 2014;96 b(supp 14):1-5.
- 7. Jay Hertel. Functional anatomy, pathomechanics and pathophysiology of lateral ankle instability. J Athl Train. 2002;37(4) 364-7.
- 8. Mar Freeman. Instability of foot after injury to lateral ligament. J Bone Joint Surg Br. 1965;47b:667-9.
- 9. Gerber JP, Williams GN, Scovillie CR, Arciero RA, Tylor DC. Persistent disability associated with ankle sprain a prospective examination of athlete population. Foot Ankle. 1998;19:653-60.
- William Riley Bosien, O. Sherwin Staples, Stuart W. Rusell. Residual disability following acute ankle injuries. J Bone Joint Surg Am. 1955;37(6)1237-43.
- Ville Alanen, Simo Taimela, Jaakko Kinnunen, Seppo K. Koskinen, Erkki Karaharju. Incidence and clinical significance of bone bruises after inversion supination ankle injury. J Bone Joint Surg Br. 1998;80-b(3):513-5.
- Sinkjaer T, Toft E, Andreassen S, Hornemann BC. Muscle stiffness in human ankle dorsiflexions intrinsics and reflex components. J Neuro Physiol. 1922;60;1110-21.
- 13. Diet Z. Human neurol control of automatcfuntional movements; interaction between central programme and afferent input. Physiol Rev. 1992;72:33-69.
- 14. Ksefton G., George J. Functional anatomy, pathomechanics and pathophysiology of lateral ankle instability c mulle; reconstruction of ATFL ligament for the treatment of unstable ankle. J bone Joint Surg. 1979;61-br(3):322-4.
- 15. Morton H. Leonard. Injuries of lateral ligaments of ankle. J Bone Joint Surg Am. 1949 Apr;31(2)373-7.
- Brian R. Waterman, Brett D. Owans, Shaunett Davey, Micheal H. Zacchull, Epidemiology of ankle injuries. J Bone Joint Surg Am. 2010;692(13):2279-84.
- 17. Eric Eils, Christina Demming, Guido Kollmeier, Lothar Thorwesten, Klaus Volker, Dieter Rosenbaum. Comprehensive testing of 10 different ankle braces evaluation of passive and rapidly induced stability in subjects with chronic ankle instability. Clin Biomech. 2002;17:526-35.
- Yeungm MS, Kai-Mingchanmch, Som CH, Yuan WY. An epidemiological survey on ankle sprain. Br J Sp Med. 1994;28(2):112-6.
- Malcom Glasgow, Andrew Jakson, Angus M, Jameson. Instabilities of the ankle after injury to the lateral ligament. J Bone Joint Surg Br. 1980;62b(2):196-200.
- 20. Harriggtonkd. Degeneration of arthritis of ankle secondary to long standing lateral ligament instability. J Bone Joint Surg Am. 1979;61:354-61.
- 21. Fuller EA. Centre pressure and its theoretical relationship to foot pathology. J Am Podiatr Med Assoc. 1999;89:278-91.

- 22. Inman VT. Joints of ankle. In: Inman VT, eds. A Book. 1st ed. Baltimore Md: William and Wilkins; 1976.
- 23. Green wood R, Hopkins A. Landing unexpected fall and voluntary step. Brain. 1976;99:375-86.

DOI: 10.5455/2320-6012.ijrms20150320 **Cite this article as:** Mattam S, Panduranga Rao KR, Reddy CM. Non operative treatment of chronic ankle sprain: a study conducted in teaching general hospital, Telangana, India. Int J Res Med Sci 2015;3:635-9.