

#### Monaldi Archives for Chest Disease



elSSN 2532-5264

https://www.monaldi-archives.org/

**Publisher's Disclaimer**. E-publishing ahead of print is increasingly important for the rapid dissemination of science. The *Ahead of Print* service lets users access peer-reviewed articles well before print / regular issue publication, significantly reducing the time it takes for critical findings to reach the research community.

These articles are searchable and citable by their DOI (Digital Object Identifier).

The **Monaldi Archives for Chest Disease** is, therefore, e-publishing PDF files of an early version of manuscripts that undergone a regular peer review and have been accepted for publication, but have not been through the copyediting, typesetting, pagination and proofreading processes, which may lead to differences between this version and the final one.

The final version of the manuscript will then appear on a regular issue of the journal.

E-publishing of this PDF file has been approved by the authors.

Monaldi Arch Chest Dis 2022 [Online ahead of print]

To cite this Article:

Patel N, Nicolae R, Geropoulos G, et al. **Pneumomediastinum in the COVID-19 era: to drain or not to drain?** *Monaldi Arch Chest Dis* doi: 10.4081/monaldi.2022.2338

The Author(s), 2022 Licensee PAGEPress, Italy

Note: The publisher is not responsible for the content or functionality of any supporting information supplied by the authors. Any queries should be directed to the corresponding author for the article.

All claims expressed in this article are solely those of the authors and do not necessarily represent those of their affiliated organizations, or those of the publisher, the editors and the reviewers. Any product that may be evaluated in this article or claim that may be made by its manufacturer is not guaranteed or endorsed by the publisher.

Pneumomediastinum in the COVID-19 era: to drain or not to drain?

Nian Patel <sup>1</sup>, Robert Nicolae <sup>2</sup>, Georgios Geropoulos <sup>3</sup>, Pallabhi Mandal <sup>1</sup>, Chrysanthos D.

Christou<sup>2</sup>, Marianna Gavala<sup>2</sup>, Nikolaos Madouros<sup>2</sup>, Michail Papapanou<sup>2</sup>, Rahul Mogal<sup>4</sup>,

Dimitrios Giannis<sup>2</sup>, Konstantinos S. Kechagias<sup>5</sup>, Nikolaos Panagiotopoulos<sup>3</sup>

<sup>1</sup> Department of General Surgery, University College London Hospitals, NHS Foundation

Trust, London, UK.

<sup>2</sup> Surgery Working Group, Society of Junior Doctors, Athens, Greece

<sup>3</sup> Thoracic Surgery Department, University College London Hospitals, NHS Foundation Trust,

London, UK.

<sup>4</sup> Respiratory Medicine Department, Watford General Hospital, West Hertfordshire Hospitals,

NHS Foundation Trust, Hertfordshire, United Kingdom

<sup>5</sup> Department of Metabolism, Digestion and Reproduction, Faculty of Medicine, Imperial

College London, UK

Key words: COVID-19; SARS-CoV-2; Pneumomediastinum; Pneumothorax; Surgical

emphysema

Corresponding Author:

Nian Patel

Tel: +447833375045

Email: nian.patel1@nhs.net

Foundation Doctor

University College London, London, UK

Author's contribution:

Conception and design of the work: NP and RN

Acquisition of data: RN, YMMM, MM, PM

Drafting the work: RN, NP, GG

Revising content. NP, GG, DG, KK

All the authors have read and approved the final version of the manuscript.

All authors report no conflict of interest and no funding received for this study.

#### **Abstract**

Pneumomediastinum (PNM) is a rare clinical finding, usually with a benign course, which is managed conservatively in the majority of cases. However, during the COVID-19 pandemic, an increased incidence of PNM has been observed. Several reports of PNM cases in COVID-19 have been reported in the literature and were managed either conservatively or surgically. In this study, we present our institutional experience of COVID-19 associated PNM, propose a management algorithm, and review the current literature. In total, 43 Case Series were identified, including a total of 747 patients, of whom 374/747 (50.1%) were intubated at the time of diagnosis, 168/747 (22.5%) underwent surgical drain insertion at admission, 562/747 (75.2%) received conservative treatment (observation or mechanical ventilation. Inpatient mortality was 51.8% (387/747), while 45.1% of the population recovered and/or was discharged (337/747). In conclusion, with increased incidence of PNM in COVID-19 patients reported in the literature, it is still difficult to assign a true causal relationship between PNM and mortality. We can, however, see that PMN plays an important role in disease prognosis. Due to increased complexity, high mortality, and associated complications, conservative management may not be sufficient, and a surgical approach is needed.

# Introduction

The outbreak of the respiratory symptoms associated with atypical pneumonia and severe respiratory syndrome that has spread around the globe over the past two years has been extensively described and attributed to the severe acute respiratory syndrome coronavirus 2 (SARS-CoV-2) [1],[2]. SARS-CoV-2 infection has been associated with rapidly progressing respiratory failure, increased oxygen demands, and need for intensive care unit (ICU) level of care, including intubation and mechanical ventilation [3].

Pneumomediastinum (PNM) and associated conditions are well described complications of mechanical ventilation, but they may occur spontaneously as well [4],[5]. PNM may occur more commonly in the presence of underlying lung disease, such as chronic obstructive pulmonary disease (COPD) and asthma, or in hyperventilation states, such as infections, diabetic ketoacidosis, and inhalational drug abuse [6].

PNM is a medical condition characterised by the presence of air within the mediastinal cavity and can be further divided into 2 broad categories: spontaneous and secondary. Spontaneous PNM occurs when air tracks into the mediastinum without any clear identifiable cause. It is a rare condition and has a reported incidence of around 1 in 33,000 hospital admissions [7]. Secondary PNM is more common and is associated with an identifiable cause.

Pathogenetic mechanisms and causes of PNM can be further broken down into 3 categories: Traumatic; Non-Traumatic, and Iatrogenic [8],[9]. The pathogenesis of air leakage into the mediastinum is thought to be due to alveolar rupture leading to air dissecting along the bronchovascular sheaths and to pulmonary interstitial emphysema that spreads into the mediastinum [5],[10], 11].

Diagnosis is usually made radiologically, either by CXR or CT, and management can be either conservative or aimed at the underlying cause. PNM is associated with a good overall prognosis; however increased air accumulation may result in significant complications including subcutaneous emphysema, PTX and pneumopericardium, which may warrant surgical intervention [12].

Chest X-Rays (CXR) are the most easily accessible imaging tests and can be diagnostic for PNM in approximately 48.4% of cases [10]. In addition, CXR may reveal relevant conditions, such as pneumopericardium and surgical emphysema [13] and complicated pneumonias. SARS-CoV-2 most commonly leads to the development of atypical pneumonias, seen as ground glass appearance (due to pulmonary infiltrates), which may develop following an acute lung injury [13].

Currently, computerised tomography (CT) is considered superior to CXR in the evaluation of Acute Lung Injury (ALI); acute respiratory distress syndrome (ARDS); thrombotic phenomena; progression of consolidation; and response to treatment. CT is also useful in defining the extent of PNM and elucidating the potential reasons for its development, due to its ability to assess the parenchymal quality.

The most common radiological findings of COVID-19 pneumonia on CT include multifocal bilateral peripheral ground glass lesions, associated with patchy consolidations predominantly involving the dependent part of the lungs [14]. PNM has been reported in patients with COVID-19 [15] however, previously it was reported as a rare complication of viral pneumonia [16]. Direct visualisation may provide further insight compared to radiologic imaging tests. For example, endoscopy could be a valuable modality to confirm or exclude PNM and has been diagnostic in previous reports unrelated to COVID-19 symptoms (oesophagography (11.0%), oesophagoduodenoscopy (1.1%), and bronchoscopy (5.5%)). However, these should be performed selectively when there is clinical suspicion of tracheal or oesophageal trauma, such as tracheobronchial injury at intubation [4].

The natural progression of COVID-19 and uncertainty among surgeons and intensivists, indicate the need for a surgical algorithm for the management of PNM and associated surgical emphysema (SE) and pneumothorax (PTX). In this paper, we aim to present our own experience of COVID-19 associated PNM and design an appropriate management algorithm based on a comprehensive review of the relevant literature.

#### Methods

A comprehensive literature search was performed, in lines with PRISMA guidelines, including PubMed (Medline), Embase, and Google Scholar. Search terms used were "pneumomediastinum" and "COVID-19" with the associated MeSH terms also included. Eligible studies were included without strict limitations based on type of study, type of publication, language, or date. Institutional data was reviewed retrospectively and cases with PNMs were identified and analysed. Data extracted included: CT findings; intubation status at time of PNM diagnosis; management and mortality.

# The Algorithm

COVID-19 patients often present with shortness of breath and increased oxygen requirements that warrant subsequent imaging studies [15], [17]–[20]. With an increased number of PNM

or complex air space cases, a management algorithm is necessary to deal with the different entities of PNM, PTX, SE distinctly or in combination.

Follow up CT imaging is recommended in all patients with PNM. In the event of cardiorespiratory compromise and progressing PNM, a subxiphoid drain alone may preserve cardiopulmonary function and may prevent further air space accumulation. In this scenario, a subxiphoid drain insertion may be considered as a last resort especially if cardiorespiratory compromise is considered to be attributable to an increase in size of the PNM or pneumopericardium.

In the event of subcutaneous (SC) emphysema, this can be followed up conservatively especially in non-intubated patients. In intubated patients, the progression of both the PNM and the SE has to be monitored closely as these patients are at higher risk. If no improvement on follow-up imaging is seen, a subcutaneous drain insertion is suggested. In this scenario, if follow up imaging reveals an increase in SC emphysema with further respiratory compromise, one should consider a subcutaneous drain which may reduce the size of the emphysema. If PNM or pneumopericardium is also present, a subxiphoid drain as a last resort may be considered.

In the event of PTX, regardless of associated PNM or SC emphysema, a pleural drain and follow up with imaging is advisable [15], [18]–[26].

No intrapleural drains were inserted pre-emptively at our institution, however in high-risk patients, in the eventuality of a pneumothorax occurring, surgical prep and materials necessary for chest insertion were made available at the bed of the patient [15], [18]–[27]. Figure 1 summarises the above management algorithm (Figure 1).

# **Technique and Case Presentations**

In performing a subxiphoid drain insertion we need to consider that some patients receive anticoagulation, normally with low molecular weight heparin, as part of COVID-19 protocols [28] for pulmonary emboli, which increases the risk of periprocedural bleeding. The technique of subxiphoid drains insertion for pneumomediastinum can be adapted from the previously described technique of subxiphoid pericardial drainage techniques first described by Larrey [29] and popularised by Allingham [30]. By making the incision on the xiphoid process and palpating the xiphoid, a tunnel can be made underneath it close to the sternum and above the pericardium through the usual insertions of the diaphragmatic defects described by Larrey [29]. A small diameter drain can be inserted in that space and the channel created is enough for air

to escape, along the path of least resistance, especially with the use of suction (-3kpa to -5kpa) [30], [31].

# Our institutional experience

We report five cases of PNM and associated conditions (surgical emphysema, PTX, pneumopericardium) secondary to COVID-19 in patients with or without mechanical ventilation. (Summarised in Table 1):

Case 1: A 59-year-old male with minimal pneumomediastinum and bilateral consolidated COVID-19 changes, complicated by surgical emphysema which was managed conservatively. Patient acutely deteriorated while in prone position and bedside examination revealed a right sided tension pneumothorax – a chest drain was inserted (figure 2a).

Case 2: A 68-year-old intubated male with massive subcutaneous emphysema and pneumomediastinum associated with bilateral consolidative changes in the dependent areas of the lung. Management with subcutaneous drain insertion resulting in resolution of both the pneumomediastinum and the surgical emphysema (figure 2b and 2c).

Case 3: A 60-year-old intubated woman with pneumomediastinum that resolved with conservative management (figure 2d).

**Case 4**: A 75-year-old intubated female with massive subcutaneous emphysema and COVID-19 related bilateral consolidation associated with pneumomediastinum that resolved after drain insertion (figure 2e).

Case 5: 60-year-old patient with right sided pleural drain and subxiphoid drain inserted for pneumomediastinum associated with pneumothorax (figure 2f).

#### **Discussion**

In our analysis we summarise 43 studies which report PNM in patients with known SARS-CoV-2 infection. These studies report a total of 747 cases diagnosed with PNM and 374/747 (50.1%) were intubated at the time of diagnosis, 168/747 (22.5%) required surgical drainage at admission, 562/747 (75.2%) received conservative treatment (observation or mechanical ventilation), and 17/747 (2.3%) cases had no recorded management. Inpatient death was reported in 387/747 (51.8%) cases and resolution/discharge in 337/747 (45.1%). Given the limitations of the included studies it was often difficult to determine whether the observed deaths were specifically due to the presence of PNM. However, we can see that our observed death rate of 51.8% is higher than the reported mortality rate of 120.3 deaths per 100,000 during the initial pandemic [32]. A summary of the included studies can be found in Table 2.

It is becoming increasingly evident that there is a relatively high incidence of pneumomediastinum in COVID-19 patients compared to the general population [33]. The underlying pathogenetic mechanisms have not been fully elucidated. COVID-19 primarily affects the respiratory system as patients present with a dry cough and shortness of breath being reported as two of the most common symptoms [34]. Typical CT findings include ground glass opacities and/or consolidations. The combination of opacities and septal thickening also gives rise to the characteristic "crazy-paving" pattern often seen on CT imaging [35]. Therefore, this increased incidence could be partially attributed to the pathological lung parenchymal changes caused by COVID-19. Further, severe COVID-19 can lead to ARDS [36], need for invasive or non-invasive mechanical ventilation, which are well documented causes of pneumomediastinum [9].

From the cases identified in the literature, 49.9% and 50.1% were diagnosed with PNM prior to or after intubation respectively. However, it is difficult to confirm whether the increased incidence is due to non-traumatic or traumatic factors and further studies are required. On the other hand, we could postulate that the increased incidence rates observed may be due to diagnostic bias. Acute deterioration of patients may have resulted in increased number of radiological imaging studies. Therefore, the observed increase in incidence may merely be due to increased detection rates of otherwise clinically insignificant PNM. Further study is needed to investigate the severity of PNM and compare the severity and incidence between COVID-19 patients and non-COVID-19 patients.

The majority, 562/747 (75.2%) of PNM cases reported in this study were managed conservatively, whereas only 168/747 (22.5%) received insertion of a surgical drain. The current management for PNM is aimed at symptomatic management and slow spontaneous resolution/reabsorption of the collected air [9]. We found that 564/747 (75.5%) cases present with PNM alongside other air space collections such as: subcutaneous emphysema, PTX, or Pneumopericardium; or embolic phenomena. Therefore, we propose that conservative management may not be sufficient in these cases. Given the high inpatient death rates observed from the studies summarised in Table 2 (51.8%) we should consider whether an early surgical drainage of the air collections may reduce the rate of related complications and decrease mortality rates.

When considering surgical interventions, it is important to mention that some patients are not good surgical candidates. In these patients, the risks of the procedure often outweigh the potential benefits and therefore the intervention would not be safe. The ASA Physical Status Classification System is a critical tool that is used to assess patients' suitability for surgery [37]. For patients that sit higher on the ASA classification, a big risk of surgery is general anaesthesia and often this requires significant pre-operative planning to optimise patients whenever possible. Most included studies report patients with an acute presentation, which precludes adequate preoperative preparation and optimisation prior to surgical intervention. However, drain insertion procedures are relatively simple and can be done with local anaesthetic and sedation [38] at the bedside. Therefore, as general anaesthetic is not required, extensive planning is not needed, and higher ASA patients may receive potentially lifesaving interventions.

In our analysis, data related to confounders, such as patient demographics or background health conditions were missing or not reported in several of the included studies. These variables could have an impact on patient outcomes, and it would be crucial for future studies to explore their effect. Furthermore, many studies included in this paper did not explicitly report mortality classified by treatment. In this paper we highlight the need for a new management algorithm, yet further clinical validation is required to identify potential benefits of the proposed algorithm and its impact on mortality.

#### Conclusion

An increased incidence of pneumomediastinum in COVID-19 patients has been noticed recently in the literature. However, the pathophysiology and pathogenesis of pneumomediastinum in COVID-19 patients may be confounded by a multitude of precipitating factors, meaning that linking causality is still a matter for debate. The presence of pneumomediastinum poses a significant impact on disease prognosis. Therefore, features such as respiratory deterioration and progression of otherwise benign air spaces may be grounds for careful follow up. This could be achieved with higher resolution imaging and treatment with chest drain insertion. For air space complications such as pneumomediastinum, surgical emphysema, pneumothorax, which may be found simultaneously, a proposed treatment algorithm can be applied knowing that these patients belong to a high-risk group. Whether a drain insertion and the proposed algorithm is the key element in the management of this subpopulation of patients' needs to be explored by further studies, considering the complexity of the disease.

# References

- 1. Giannos P, Katsikas Triantafyllidis K, et al. Persistent hiccups as an atypical presentation of SARS-CoV-2 infection: a systematic review of case reports. Front Neurol 2022;13:1–11.
- 2. Katsikas Triantafyllidis K, Giannos P, Mian IT, et al. Varicella zoster virus reactivation following COVID-19 vaccination: a systematic review of case reports. Vaccines 2021;9:1013.
- 3. Dolhnikoff M, Duarte-Neto AN, de Almeida Monteiro RA, et al. Pathological evidence of pulmonary thrombotic phenomena in severe COVID-19. J Thromb Haemos. 2020;18:1517–9.
- 4. Park SJ, Park JY, Jung J, Park SY. Clinical manifestations of spontaneous pneumomediastinum. Korean J Thorac Cardiovasc Surg 2016;49:287–91.
- 5. Takada K, Matsumoto S, Hiramatsu T, et al. Spontaneous pneumomediastinum: an algorithm for diagnosis and management. Ther Adv Respir Dis 2009;3:301–7.
- 6. Iyer VN, Joshi AY, Ryu JH. Spontaneous pneumomediastinum: analysis of 62 consecutive adult patients. Mayo Clin Proc 2009;84:417–21.
- 7. Mondello B, Pavia R, Ruggeri P et al. Spontaneous pneumomediastinum: experience in 18 adult patients. Lun. 2007;185:9–14.
- 8. Melhorn J, Achaiah A, Conway FM et al. Pneumomediastinum in COVID-19: a phenotype of severe COVID-19 pneumonitis? The results of the United Kingdom (POETIC) survey. Eur Respir J 2022;2102522. Online ahead of print.
- 9. Kouritas VK, Papagiannopoulos K, Lazaridis G et al. Pneumomediastinum. J Thorac Dis 2015;7:S44-49.
- 10. Takada K, Matsumoto S, Hiramatsu T, et al. Management of spontaneous pneumomediastinum based on clinical experience of 25 cases. Respir Med 2008;102:1329–34.
- 11. Chu CM, Leung YY, Hui JYH et al. Spontaneous pneumomediastinum in patients with severe acute respiratory syndrome. Eur Respir J 2004;23:802–4.
- 12. Perna V, Vilà E, Guelbenzu JJ, Amat I. Pneumomediastinum: is this really a benign entity? When it can be considered as spontaneous? Our experience in 47 adult patients. Eur J Cardiothorac Surg 2010;37:573–5.
- 13. Gralinski LE, Baric RS. Molecular pathology of emerging coronavirus infections. J Pathol 2015;235:185–95.
- 14. Kooraki S, Hosseiny M, Myers L, Gholamrezanezhad A. Coronavirus (COVID-19) outbreak: what the department of radiology should know. J Am Coll Radiol 2020;17:447-51.
- 15. Mohan V, Tauseen RA. Spontaneous pneumomediastinum in COVID-19. BMJ Case Rep 2020;13:e236519.
- 16. Wang J, Su X, Zhang T, Zheng C. Spontaneous pneumomediastinum: a probable unusual complication of coronavirus disease 2019 (COVID-19) pneumonia. Korean J Radiol 2020;21:627-8.
- 17. Lei P, Mao J, Wang P. Spontaneous pneumomediastinum in a patient with coronavirus disease 2019 pneumonia and the possible underlying mechanism. Korean J Radiol

- 2020;21:929-30.
- 18. Romano N, Fischetti A, Melani EF. Pneumomediastinum related to COVID-19 pneumonia. Am J Med Sci 2020;360:e19–20.
- 19. Eperjesiova B, Hart E, Shokr M et al. Spontaneous pneumomediastinum/pneumothorax in patients with COVID-19. Cureus 2020;12:10–3.
- 20. Kolani S, Houari N, Haloua M, et al. Spontaneous pneumomediastinum occurring in the SARS-COV-2 infection. IDCases 2020;21:e00806.
- 21. Sun R, Liu H, Wang X. Mediastinal emphysema, giant bulla, and pneumothorax developed during the course of COVID-19 pneumonia. Korean J Radiol 2020;21:541–4.
- 22. Spiro JE, Sisovic S, Ockert B, et al. Secondary tension pneumothorax in a COVID-19 pneumonia patient: a case report. Infection 2020;48:941–4.
- 23. Flower L, Carter JPL, Rosales Lopez J, Henry AM. Tension pneumothorax in a patient with COVID-19. BMJ Case Rep. 2020;13:e235861.
- 24. López Vega JM, Parra Gordo ML, Diez Tascón A, Ossaba Vélez S. Pneumomediastinum and spontaneous pneumothorax as an extrapulmonary complication of COVID-19 disease. Emerg Radiol 2020;27:727–30.
- 25. Ucpinar BA, Sahin C, Yanc U. Spontaneous pneumothorax and subcutaneous emphysema in COVID-19 patient: Case report. J Infect Public Health 2020;13:887–9.
- 26. Al-Azzawi M, Douedi S, Alshami A, et al. Spontaneous subcutaneous emphysema and pneumomediastinum in COVID-19 patients: An indicator of poor prognosis? Am J Case Rep 2020;21:1–6.
- 27. Loffi M, Regazzoni V, Sergio P, et al. Spontaneous pneumomediastinum in COVID-19 pneumonia. Monaldi Arch Chest Dis. 2020;90:604–7.
- 28. Cuker A, Peyvandi F. COVID-19: hypercoagulability. UpToDate; 2022. Available from: <a href="https://www.uptodate.com/contents/covid-19-hypercoagulability">https://www.uptodate.com/contents/covid-19-hypercoagulability</a>
- 29. Larrey DJ. New surgical procedure to open the pericardium in case of fluid in its cavity. Clin Chir.1829;2:303–7.
- 30. Ogle C, Allingham H. A suggestion for a method of opening the pericardial sac, founded upon a case of purulent pericarditis. Lancet1900;155:693–5.
- 31. Motas C, Motas N, Rus O, Horvat T. Left paraxiphoidian approach for drainage of pericardial effusions. Interact Cardiovasc Thorac Surg 2010;10:4–5.
- 32. Wang H, Paulson KR, Pease SA, et al. Estimating excess mortality due to the COVID-19 pandemic: a systematic analysis of COVID-19-related mortality, 2020-21. Lancet 2022;399:1513–36.
- 33. Udwadia ZF, Toraskar KK, Pinto L, et al. Increased frequency of pneumothorax and pneumomediastinum in COVID-19 patients admitted in the ICU: A multicentre study from Mumbai, India. Clin Med (Northfield II) 2021;21:e615–9.
- 34. Office of National Statistics. Prevalence of ongoing symptoms following coronavirus (COVID-19) infection in the UK: 1 April 2021. 2021. Available from: <a href="https://www.ons.gov.uk/peoplepopulationandcommunity/healthandsocialcare/conditionsanddiseases/bulletins/prevalenceofongoingsymptomsfollowingcoronaviruscovid19infectionintheuk/1april2021">https://www.ons.gov.uk/peoplepopulationandcommunity/healthandsocialcare/conditionsanddiseases/bulletins/prevalenceofongoingsymptomsfollowingcoronaviruscovid19infectionintheuk/1april2021</a>
- 35. Duzgun SA, Durhan G, Demirkazik FB et al. COVID-19 pneumonia: the great

- radiological mimicker. Insights Imaging 2020;11:1–15.
- 36. Gibson PG, Qin L, Puah SH. COVID-19 acute respiratory distress syndrome (ARDS): clinical features and differences from typical pre-COVID-19 ARDS. Med J Aust 2020;213:54–6.
- 37. Mayhew D, Mendonca V, Murthy BVS. A review of ASA physical status historical perspectives and modern developments. Anaesthesia 2019;74:373–9.
- 38. Fitch MT, Nicks BA, Pariyadath M, et al. Emergency pericardiocentesis. N Engl J Med 2012;366:e17.
- 39. Gorospe L, Ayala-Carbonero A, Ureña-Vacas A, et al. Spontaneous pneumomediastinum in patients with COVID-19: a case series of four patients. Arch Bronconeumol 2020;56:754–6.
- 40. Reyes S, Roche B, Kazzaz F, et al. Pneumothorax and pneumomediastinum in COVID-19: A case series. Am J Med Sci 2022;363:548–51.
- 41. Manna S, Maron SZ, Cedillo MA, et al. Spontaneous subcutaneous emphysema and pneumomediastinum in non-intubated patients with COVID-19. Clin Imaging 2020;67:207–13.
- 42. Volpi S, Ali JM, Suleman A, Ahmed RN. Pneumomediastinum in COVID-19 patients: A case series of a rare complication. Eur J Cardiothorac Surg 2020;58:646–7.
- 43. Suwanwongse K, Shabarek N. Pneumomediastinum in mechanically ventilated coronavirus disease 2019 patients. J Cardiothorac Vasc Anesth 2021;35:686–8.
- 44. Wadhawa R, Thakkar A, Chhanwal H, et al. Spontaneous pneumomediastinum and subcutaneous emphysema in patients with COVID-19. Saudi J Anaesth 2021;15:93–6.
- 45. Oye M, Ali A, Kandah F, Chowdhury N. Two cases of spontaneous pneumomediastinum with pneumothorax in patients with COVID-19 associated pneumonia. Respir Med Case Rep 2020;31:101308.
- 46. Mallick T, Dinesh A, Engdahl R, Sabado M. COVID-19 complicated by spontaneous pneumothorax. Cureus 2020;12:1–6.
- 47. Wali A, Rizzo V, Bille A, et al. Pneumomediastinum following intubation in COVID-19 patients: a case series. Anaesthesia 2020;75:1076–81.
- 48. Brogna B, Bignardi E, Salvatore P, et al. Unusual presentations of COVID-19 pneumonia on CT scans with spontaneous pneumomediastinum and loculated pneumothorax: a report of two cases and a review of the literature. Hear Lung 2020;49:864–8.
- 49. Juárez-Lloclla JP, León-Jiménez F, Urquiaga-Calderón J, et al. Spontaneous pneumopericardium and pneumomediastinum in twelve COVID-19 patients. Arch Bronconeumol 2021;57:86–8.
- 50. Rafiee MJ, Babaki Fard F, Samimi K, et al. Spontaneous pneumothorax and pneumomediastinum as a rare complication of COVID-19 pneumonia: report of 6 cases. Radiol Case Rep 2021;16:687–92.
- 51. Protrka MR, Ivanac G, Đudarić L, et al. Spontaneous pneumomediastinum, pneumothorax and subcutaneous emphysema: radiological aspects of rare COVID-19 complications in 3 patients. Radiol Case Rep 2021;16:3237–43.
- 52. Tacconi F, Rogliani P, Leonardis F, et al. Incidence of pneumomediastinum in COVID-19: a single-center comparison between 1st and 2nd wave. Respir Investig 2021;59:661–

- 53. Iuorio A, Nagar F, Attianese L, et al. Spontaneous pneumomediastinum and pneumothorax in nonintubated COVID-19 patients: A multicenter case series. Am J Case Rep 2021;22:1–5.
- 54. Machiraju PK, Alex NM, Safinaaz, Baby NM. Pneumomediastinum in COVID-19: a series of three cases and review of literature. SAGE Open Med Case Rep 2021;29:1–6.
- 55. Diaz A, Patel D, Sayedy N, Anjum F. COVID-19 and spontaneous pneumomediastinum: a case series. Hear Lung 2021;50:202–5.
- 56. Jamil AK, Alam A, Youssef RM, et al. Pneumothorax and pneumomediastinum in COVID-19 suggest a pneumocystic pathology. Mayo Clin Proc Innov Qual Outcomes 2021;5:827–34.
- 57. Adhikary AB, Udhyachander R, Patel NB, et al. Spectrum of pneumothorax/pneumomediastinum in patients with coronavirus disease 2019. Qatar Med J 2021;2021:1–11.
- 58. Sabharwal P, Chakraborty S, Tyagi N, et al. Spontaneous air-leak syndrome and COVID-19: a multifaceted challenge. Indian J Crit Care Med 2021;25:584–7.
- 59. Sethi SM, Ahmed AS, Hanif S, et al. Subcutaneous emphysema and pneumomediastinum in patients with COVID-19 disease; case series from a tertiary care hospital in Pakistan. Epidemiol Infect 2021;149:1–8.
- 60. Damous SHB, dos Santos Junior JP, Pezzano ÁVA, et al. Pneumomediastinum complicating COVID-19: a case series. Eur J Med Res 2021;26:1–6.
- 61. Edwards J-A, Breitman I, Bienstock J, et al. Pulmonary barotrauma in mechanically ventilated coronavirus disease 2019 patients: a case series. Ann Med Surg 2021;61:24-9
- 62. Rodriguez-Arciniega TG, Sierra-Diaz E, Flores-Martinez JA, et al. frequency and risk factors for spontaneous pneumomediastinum in COVID-19 patients. Front Med 2021;8:1–5.
- 63. Shaikh N, Al Ameri G, Shaheen M, et al. Spontaneous pneumomediastinum and pneumothorax in COVID-19 patients: a tertiary care experience. Health Sci Rep 2021;4:2–7.
- 64. Udi J, Lang CN, Zotzmann V, et al. Incidence of barotrauma in patients with COVID-19 pneumonia during prolonged invasive mechanical ventilation a case-control study. J Intensive Care Med 2021;36:477–83.
- 65. Kalpaxi A, Kalokairinou M, Katseli P, et al. Spontaneous pneumomediastinum and COVID-19 pneumonia: report of three cases with emphasis on CT imaging. Radiol Case Reports. 2021;16:2586–92.
- 66. Kangas-Dick A, Gazivoda V, Ibrahim M, et al. Clinical characteristics and outcome of pneumomediastinum in patients with COVID-19 pneumonia. J Laparoendosc Adv Surg Tech 2021;31:273–8.
- 67. Mangel TP, Madden BP. Acute tracheal tear a potential cause of spontaneous pneumomediastinum in patients with COVID-19. Monaldi Arch Chest Dis 2021;91:1852.
- 68. Kabi A, Kaeley N, Shankar T, et al. COVID-19-associated pneumomediastinum and pneumothorax: a case series. Cureus 2021;13:1–9.

- 69. Haberal MA, Akar E, Dikis OS, et al. Spontaneous pneumomediastinum incidence and clinical features in non-intubated patients with COVID-19. Clinics 2021;76:1–5.
- 70. Cut TG, Tudoran C, Lazureanu VE, et al. Spontaneous pneumomediastinum, pneumothorax, pneumopericardium and subcutaneous emphysema—not so uncommon complications in patients with covid-19 pulmonary infection—a series of cases. J Clin Med 2021;10:1–7.
- 71. Coppola MG, Lugarà M, Tamburrini S, et al. Pneumomediastinum and pneumothorax as relevant complications of sub-intensive care of patients with COVID-19: description of a case series. Medicina (Kaunas) 2021;57:919.
- 72. Chen IE, Roth A, Thomas M, Pahwa A. Isolated spontaneous pneumomediastinum in COVID-19 patients: case series and review of the literature. J Med Imaging Case Rep 2021;5:15-21.
- 73. Gandolfo C, Bonfiglio M, Spinetto G, et al. Pneumomediastinum associated with severe pneumonia related to COVID-19: diagnosis and management. Minerva Med 2022;112:686–8.
- 74. Özdemir S, Bilgi DÖ, Hergünsel GO, Çitak N. Incidence and risk factors for pneumomediastinum in COVID-19 patients in the intensive care unit. Interact Cardiovasc Thorac Surg 2022;34:236–44.
- 75. Reis AE, Emami N, Chand S, et al. Epidemiology, risk factors and outcomes of pneumomediastinum in patients with coronavirus disease 2019: a case-control study. J Intensive Care Med 2022;37:12–20.

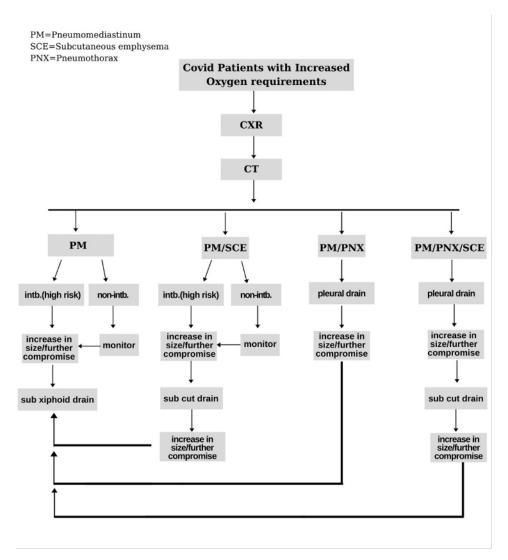

Figure 1. Diagrammatic representation of the proposed management algorithm for different air space collections including subcutaneous emphysema (SCE), Pneumothorax (PTX), Pneumomediastinum (PM)

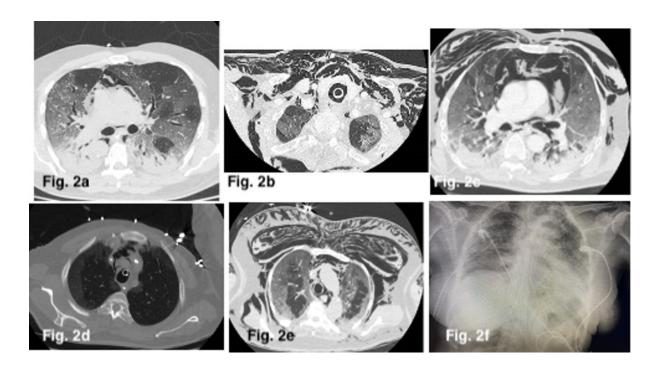

Figure 2. Radiological findings of the 5 cases we report identified from our own institutional experiences. Figures 2a-e show Computed Tomography (CT) images add 2f shows a Chest X-ray demonstrating different air space collections.

Table 1. Summary of COVID-19 cases documented at our institution presenting with pneumomediastinum. Abbreviations: M, Male; F, Female; MV, Mechanical Ventilation; CPAP, Continuous Positive Airway Pressure; PE, Pulmonary Embolism; SC, subcutaneous; PTX, Pneumothorax; PNM, Pneumomediastinum.

			Case			
	1	2	3	4	5	
Age	59	59	68	60	75	
Sex	M	M	M	M	F	
Ventilation	MV	CPAP	CPAP	MV	MV	
PE	Bilateral	-	-	-	-	
SC	+	+	+	_	+	
Emphysema	'	'	'	_	'	
PTX	-	-	-	+	-	
PNM	+	+	+	+	+	
Management	Conservative	MV + Chest	SC + Chest	Conservative	SC drain	
Management	Conscivative	drain	drains	Conscivative	oc drain	
Mortality	+	+	+	-	-	

Table 2. Summary of the reported COVID-19 cases presenting with Pneumomediastinum documented in the literature. Abbreviations: NIV, Non-Invasive Ventilation; MIV, Mechanical Intubated Ventilation; PE, Pulmonary Embolism; SC, subcutaneous; PTX, Pneumothorax; PNM, Pneumomediastinum; ECMO, Extracorporeal Membrane Oxygenation; NR, Not Recorded.

					Outcomes	
Study (year published)	Number of cases	Intubated	Other CT findings	Management	Resolution / Ongoing treatment	Mortality
Gorospe [39] (2020)	4	0	1 + Gas dissection along both main bronchi 1 + Gas in pre-vascular mediastinal fat 1 + PE	4/4 Conservative	3	1
Al-Azzawi [26] (2020)	3	3	2 + SC emphysema (1 prior to intubation) 1 + SC Emphysema & PTX	2/3 Conservative 1/3 Pleural chest tube insertion	1	2
Reyes [40] (2020)	2	0	2 + SC emphysema (1 + PE & PTX)	1/2 Conservative 1/2 Chest drain insertion	0	2
Manna [41] (2020)	10	0	10 + SC emphysema (1+ PTX)	10/10 Conservative (7/10 MIV)	6	4
Volpi [42] (2020)	3	3	3 + SC emphysema (1 + PTX)	3/3 Conservative	3	0
Suwanwongse [43] (2020)	4	4	2 + SC Emphysema (1+ Tension PTX, 1 + PTX) 1 + PTX	4/4 Inter pleural chest drain	0	4
Romano [18] (2020)	2	0	2 + SC Emphysema	2/2 Conservative	2	0
Wadhawa [44] (2020)	4	1	3 + SC Emphysema	4/4 Conservative	2	2
Loffi [27] (2020)	6	0	2 + SC Emphysema 1 + SC Emphysema + Pneumopericardium	6/6 Conservative (3/6 MIV)	5	1
Oye [45] (2020)	2	0	1 + PTX + SE emphysema 1 + Bilateral PTX + pulmonary oedema	2/2 Thoracostomy tube insertion + MIV	NR	NR
López Vega [24] (2020)	3	0	1 + Bilateral HydroPTX 1 + PTX 1 + Bilateral Segmental PE	2/3 Conservative (1/2 NIV) 1/3 Chest drain insertion (PTX)	0	3
Mallick [46] (2020)	2	0	1 + Bilateral PTX + SC Emphysema 1 + PTX + SC Emphysema + thrombosis of pulmonary artery/vein	1/2 Conservative 1/2 Bilateral Chest drain insertion	2	0

Eperjsiova [19] (2020)	5	0	1 + SC Emphysema (extending into the neck) 3 + SC Emphysema 1 + PTX	4/5 Conservative (3/5 MIV) 1/5 Chest tube	5	1
Wali <i>et al.</i> [47] (2020)	5	5	4 + Surgical Emphysema (2/3 + Tamponade) 1 + PTX	1/5 Conservative 2/5 Bilateral Intrapleural chest drain insertion + SC drains 1/5 Intrapleural chest drain insertion 1/5 Bilateral chest drain insertion (+ ECMO)	4	2
Brogna [48] (2020)	2	0	1 + Pneumopericardium 1 + PTX (loculated) + SC emphysema	1/2 Conservative (NIV) 1/2 Intercostal chest drain insertion	2	0
Juárez-Lloclla [49] (2021)	12	0	1 + PTX 5 + pneumopericardium 1 + Pneumopericardium + PTX 2 + pneumopericardium + SC emphysema 3 + Pneumopericardium + PTX + SC emphysema	12/12 Conservative	6	6
Rafiee [50] (2021)	1	0		1/1 Conservative	1	0
Protrka [51] (2021)	3	0	2 + SC Emphysema (1 + PTX)	1/3 Conservative 2/3 Thoracic drainage catheter	2	1
Tacconi [52] (2021)	16	7	4 + PTX	15/16 Conservative 1/16 SC Drainage	2	14
Iuorio [53] (2021)	2	0	1 + PTX	2/2 Conservative	1	1
Machiraju [54] (2021)	3	1	2 + SC Emphysema 1 + Pneumopericardium	3/3 Conservative	1	2
Diaz [55] (2021)	3	0	1 + PTX 1 + Pneumopericardium	2/3 Conservative 1/3 Chest drain insertion	2 (1+ persistent PNM	0
Jamil [56] (2021)	5	5	3 + PTX	3/5 Conservative 2/5 Chest drain insertion	2	3
Adhikary [57] (2021)	5	1	3 + PTX 1 + SC Emphysema	3/5 Conservative 2/5 Chest drain insertion	2	3
Sabharwal [58] (2021)	2	1	2 + SC Emphysema	2/2 Conservative	0	2
Sethi [59] (2021)	10	3	10 + SC Emphysema (4 + PTX)	5/10 Conservative	3	7

				5/10 Chest drain insertion		
Damous [60] (2021)	4	3	1+ SC Emphysema 2+ PTX (1+ Pneumoperitoneum)	1/4 Orotracheal intubation 1/4 Bronchoscopy 1/4 Thoracic drainage (+ bronchoscopy) 1/4 Thoracic drainage	2	2
Edwards [61] (2021)	10	10	2 + PTX + SC Emphysema 7 + SC Emphysema	6/10 Conservative 4/10 Chest drain insertion	5	5
Rodriguez- Arciniega [62] (2021)	9	0	2 + Bilateral PTX	9/9 Conservative (3/9 MIV)	6	3
Shaikh [63] (2021)	21	9	11 + PTX	21/21 Conservative (20/21 MIV)	9	12 (7/12 + PTX)
Udi [64] (2021)	5	5	2 + PTX 1 + SC Emphysema + pneumopericardium 1 + SC Emphysema	3/5 Conservative 2/5 Chest drain insertion	NR	NR
Kalpaxi [65] (2021)	3	0	1 + PE 1 + PE and SC Emphysema and Pneumopericardium	3/3 Conservative (1/3 MIV)	3	0
Kangas-Dick [66] (2021)	36	34	12 + concurrent or subsequent PTX	20/36 Conservative 16/36 Chest drain insertion	3 (7 still ongoing management)	24
Mangel and Madden [67] (2021)	3	0	2 + SC emphysema 1 + tracheal defect (SC Emphysema + Pneumopericardium + worsening PNM post intubation)	3/3 Conservative (MIV)	0	3
Kabi [68] (2021)	4	3	1 + SC Emphysema + Bilateral PTX 1 + Bilateral PTX 1 + PTX + PE	2/4 Conservative 2/4 Chest drain insertion	(1 remain in ICU)	3
Haberal [69] (2021)	7	0	7 + SC Emphysema	7/7 Conservative	6	1
Cut [70] (2021)	7	0	2 + SC Emphysema 1 + SC Emphysema + Pneumopericardium 4 + SC Emphysema + PTX	6/7 Conservative 1/7 ECMO	1	6

Coppola [71] (2021)	6	0	1 + PTX	6/6 Conservative (4/6 NIV)	5	1
Chen [72] (2021)	4	0	2 + SC Emphysema	4/4 Conservative	1	3
Gandolfo [73] (2022)	21	4	20 + SC Emphysema 11 + PTX	17/21 Conservative 4/21 Chest drain insertion	12	9
Ozdemir [74] (2022)	24	22	5 + PTX	1/24 Conservative 4/24 Chest drain insertion 2/24 Mediastinal drain insertion 17/24 NR	4	20
Reis [75] (2022)	87	78	23 + PTX 64 + SC Emphysema	68/87 Conservative 19/87 Chest drain insertion	28	59
Melhorn [8] (2022)	377	172	154 + PTX 280 + SC emphysema	294/377 Conservative (241/253 MIV) 83/377 Chest drain insertion	195 (+ 7 still ongoing treatment)	175
TOTAL	747	374	564 have further CT Findings	Conservative: 562 Drain insertion: 168 (17 NR)	337 (+ 7 NR / + 16 ongoing treatment)	387