Skull base flexion and its influence on chewing

Maria Aparecida Assis Carvalho

Aparecida Carvalho Clinic, Rua das Jaqueiras 4 quadra 54, São Luís, Maranhão, Brazil **E-mail:** *maparecidaac@gmail.com*

Received 8 June 2022; received in revised form 23 June 2022; accepted 6 July 2022 DOI https://doi.org/10.21595/jfocg.2022.22751

Check for updates

Copyright © 2022 Maria Aparecida Assis Carvalho. This is an open access article distributed under the Creative Commons Attribution License, which permits unrestricted use, distribution, and reproduction in any medium, provided the original work is properly cited.

Abstract. Skull base asymmetries can occur in the intrauterine period, manifesting from birth as craniofacial asymmetries and should be investigated both in the maxilla and mandible and in the craniofacial region, as they are related to the base of the skull. The objective of this study was to explain that treatment using Craniofacial Biodynamics (CFBD) enables symmetrical craniofacial growth, being recommended from three to six years of age, when the processes of skull base remodeling cease. This study was based on exploratory bibliographic research, aiming at a better understanding of the concepts presented in this therapeutic approach, to verify the influence that such concepts exert on treatment through CFBD. It was evidenced in this research that these asymmetries may be corrected, or even minimized through the CFBD, which relates the ontogenetic development of the skull base with orofacial development.

Keywords: axial intertemporal asymmetry, dentofacial asymmetry.

1. Introduction

Signs of craniofacial asymmetry in the primary dentition can be seen around three years of age, when the bone structures do not allow dental contacts with symmetrical lateralities and the same amplitude, demonstrating that the joint cavities are not symmetrical. In this case, the inclination of the occlusal plane may also be present, proving the asymmetry of the sphenoid [1].

By symmetrizing the bone bases and masticatory function as early as possible, we allow the neuronal network of such associated orofacial dysfunctions to be "swapped", leading to a new remodeling of the skull base, engendering new landmarks in the cranial skeleton, thus releasing its realignment, with rapid and stable results after treatment [2], [3].

Through studies in the areas of Dentofacial Orthopedics, Osteopathy and Anthropology, the French researcher Marie-Josèphe Deshayes, carried out an investigation in forty-three children's skulls intentionally deformed in Peru, in the year 2005. From this research, was developed the theory of Craniofacial Biodynamics (CFBD) which proposes an early treatment for craniofacial asymmetries.

CFBD behaves as the interface between the primary organization plan of the cranial base and the environmental conditions of development. Hence, it is necessary to understand the correlation between the growth kinetics of the bones of the skull base (occipital, sphenoid and temporal) and the remodeling that occurs in these bones [1].

Throughout ontogenesis, cranial bone pieces grow to the intervention of microscopic cellular currents, their macroscopic trace can be seen in the sutures; these fit into each other through a very specific beveling. By means of the study of sutures, it is possible to define kinetic axes and pivots of microscopic cellular currents. Within a grouping of different kinetic units, fusions, reinforcements or inhibitions are carried out between various cell vortices and these interactions modify the growth direction of the models that support them. This is what happens at the level of the bone complex at the base of the skull. This study refers to vorticity units integrated in the occipital, sphenoid, temporal and, subsequently, in the maxilla and mandible [1].

It is necessary to differentiate the potential for cell multiplication which causes growth and increases the mass, from what makes the bone piece evolve. Therefore, it is necessary to be a morphologist as well as a functionalist with regard to early treatment. CFBD presents a set of regulated means and procedures that tend to re-harmonize the imbalanced skeleton. The correct way of proceeding requires know-how, dexterity and complex knowledge [1].

The methodology of this study was based on exploratory bibliographic research, aiming at a better understanding of the concepts presented in this therapeutic approach of Craniofacial Biodynamics, to verify the influence that such concepts exert on the early treatment of craniofacial asymmetry.

This article aimed to explain that treatment using CFBD enables early symmetrical craniofacial growth, being recommended from three to six years of age, when the processes of remodeling the base of the skull cease.

2. The growth of the base of the skull bones

The skull base is the structural basis of many aspects of craniofacial architecture, being the first region of the skull to reach adult size. Their results indicate that there is a great integration between the skull base and the neurocranium during growth [4].

The dental arches belong to bone units, maxilla and mandible, these have an anatomical connection with the base of the skull: the maxilla is linked to the spheno-ethmoid-frontal unit and the mandible is linked to the occipitotemporal unit (Fig. 1) [1].

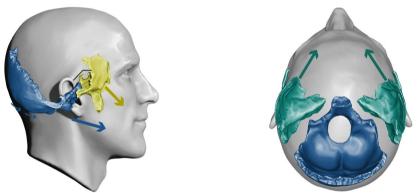

Fig. 1. Influence of base cranium bones on the face and on occlusion

This flexion (Fig. 2) occurs more in the fetal period, continuing rapidly after birth until two years of age, ending its flexion at six years of age when the first permanent molar erupts [5].

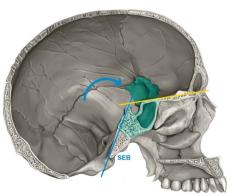

Fig. 2. Base cranium flexion

In phylogeny, the closing of the sphenoid angle and the opening of the angle of the temporal petrous pyramids (Fig. 3) are part of the counterclockwise "occipitotemporal rotation", in lateral view, characteristic of the hominization of the skull, occurring from birth to the first steps, under

the influence of the cervical muscles ensuring the verticalization of the head. Simultaneously with the occipitotemporal rotation, the closure of the sphenoidal angle and an opening of the angle formed by the petrous pyramids of the temporals next to the occipit [6].

With reference to the temporal bone, as the base of the skull flexes, the frontalisation of the temporal petrous pyramids increases, positioning the glenoid cavities (and temporomandibular joints) more forward. At the same time, the remodeling in the Antero External Rotation (AR/ER) of the temporal transforms the bone and causes the glenoid cavity to be constructed, preferably posteromedian and sub squamous; the squamous portion rotates forward and slopes laterally to the outside (AR/ER) [1].

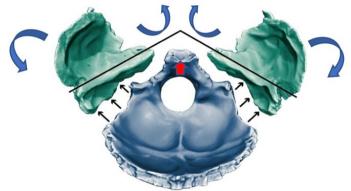

Fig. 3. Anterior rotation of the occipital produces greater transverse development of the squamous part, favoring frontalisation of the temporal petrous pyramids

2.1. Influence of the occipitotemporal unit on the mandible

The ontogenetic remodeling of the temporal bone conditions the repositioning of the glenoid cavity, which in the fetal period is latero-squamous and progressively becomes sub cranial and posteromedial. A rigorously symmetrical positioning of the two glenoid cavities implies, therefore, a symmetrical occipital remodeling.

The occipitotemporal unit affects the position of the mandible (in relation to the maxilla), and its functional capacity to exert lateral displacements. The TMJ is composed of the mandible, adjusted to the mandibular fossae located in the temporal bones [1].

The shape and position of the mandibular fossa reflect pre and postnatal remodeling of the temporal bone that progressively positions it to a more sub cranial and posterolateral position. Therefore, the axial symmetry of the two mandibular cavities will determine the symmetry of the mandibular sliding movement. Therefore, if there is symmetry in the temporal bones, the two heads of the mandible will perform symmetrical masticatory lateralities [7].

If asymmetry occurs in the flexion process, it also reaches the occipitotemporal unit. As a result, the temporal bones will not present a strictly symmetrical vorticity, therefore, the remodeling of future temporomandibular joints (TMJ) will not be symmetrical [8].

The ears sit on the temporal bone, in the anatomical region of the TMJ, and if they are asymmetrical, they indicate intertemporal cranial asymmetry. The asymmetrical positioning and orientation of the glenoid cavities before the age of 3 years poses a risk of inducing asymmetrical masticatory displacements that will secondarily create an asymmetrical remodeling of the mandible (Fig. 4) [7].

The sphenoidal asymmetry may occur earlier than the temporal asymmetry, as it is the cause of the tilt of the occlusal plane, causing a mandibular deviation, without there being a true bone asymmetry yet. Unfortunately, in the absence of early treatment, abnormal mandibular balance will accelerate the process of temporal asymmetry leading to mandibular structural asymmetry (Fig. 5) [1].

SKULL BASE FLEXION AND ITS INFLUENCE ON CHEWING. MARIA APARECIDA ASSIS CARVALHO

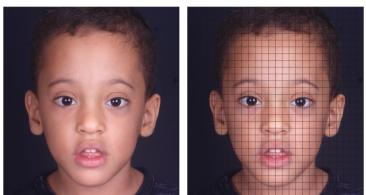

Fig. 4. Asymmetrical face: left hemiface wider than the right hemiface; left ear lower than the right ear and directed more forward in relation to the left ear; left eye lower than the right eye

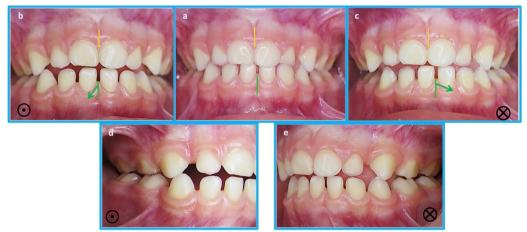

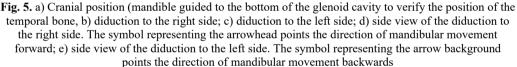

3. Final considerations

Imbalanced mandibular function, that is, lateralities with asymmetrical width and displacement results by accelerating the process of temporal asymmetry, leading to mandibular structural asymmetry.

It is noteworthy that the asymmetry between the temporal bones engenders asymmetry between the glenoid cavities, which is the cause of asymmetry between the mandibular lateralities. Furthermore, when sphenoid asymmetry occurs, the occlusal plane tilt will maintain the asymmetrical mismatch of the growth vorticity centers. By symmetrizing the occlusal plane, leaving it parallel to the foot plane with treatment, postural decompensation is inhibited.

It was evidenced through this bibliographic research that those craniofacial asymmetries may be corrected, or even minimized through CFBD when performed during the deciduous dentition.

The CFBD relates the ontogenetic development of the skull base to orofacial development, reinforcing that skull base flexion influences the masticatory process as a whole.

Acknowledgements

I thank everyone who directly and indirectly contributed to the realization of this scientific article, mainly to graphic designer Leonardo Rubira, to English teacher Luiz Henrique Rezende and to professor Dr. Rogério de Abreu Silva.

Data availability

The datasets generated during and/or analyzed during the current study are available from the corresponding author on reasonable request.

Ethics statement

The research met all applicable standards for the ethics of experimentation. Participants provided written informed consent prior to the study.

References

- [1] M.-J. Deshayes, L'Art de traiter avant 6 ans. 2006.
- [2] M.-J. Deshayes, "The concept of orthopaedic treatment of facial asymmetry before the age of six," *Cranio-Orofacial Growth Guidance Journal*, Vol. 2, No. 1, pp. 2–5, 2014.
- [3] A. Béry, M.-J. Deshayes, and E. Jaunet, "Points de vue sur le traitement précoce. Entretien avec Marie-Josèphe Deshayes et Emmanuelle Jaunet," *L'Orthodontie Française*, Vol. 84, No. 1, pp. 11–14, Mar. 2013, https://doi.org/10.1051/orthodfr/2012032
- [4] Daniel E. Lieberman, Osbjorn M. Pearson, and Kenneth M. Mowbray, "Basicranial influence on overall cranial shape," *Journal of Human Evolution*, Vol. 38, No. 2, pp. 291–315, 2000.
- [5] M.-J. Deshayes, "Biomechanics relative to the process of flexion of the basicranium. Introduction to Cranexplo analysis," *Cranio-Orofacial Growth Guidance Journal*, Vol. 4, No. 1, 2006.
- [6] J. Delaire, "Le développement «adaptatif» de la base du crâne. Justification du traitement précoce des dysmorphoses de classe III," *Revue d'Orthopédie Dento-Faciale*, Vol. 37, No. 3, pp. 243–265, Sep. 2003, https://doi.org/10.1051/odf/2003019
- [7] E. Jaunet, A. Le Guern, P. Le Tacon, C. Thery-Dumeix, and M.-J. Deshayes, "Uncovering and treating asymmetry before 6 years in our daily clinical practice: Option or obligation? Orthodontics or orthopedics?," *International Orthodontics*, Vol. 11, No. 1, pp. 35–59, Mar. 2013, https://doi.org/10.1016/j.ortho.2012.12.013
- [8] M.-J. Deshayes, "Traiter orthopédiquement les asymétries avant six ans oucomment symétriser la croissance cranio-faciale et optimiser le fonctionnementtemporo-mandibulaire," L'Orthodontie Française, Vol. 81, No. 3, pp. 189–207, Sep. 2010, https://doi.org/10.1051/orthodfr/2010021



Maria Aparecida Assis Carvalho received master's degree in Dentistry, Orthodontics from São Leopoldo Mandic, Campinas, Brazil, in 2006; Specialist in Functional Jaw Orthopedics from Federal Council of Dentistry, Brazil, in 2002; Specialist in Temporomandibular Disorders and Orofacial Pain from Federal Council of Dentistry, Brazil, in 2002. She works in private practice since 1981.