KARDIOLOGIA POLSKA

Polish Heart Journal
The Official Peer-reviewed Journal of the Polish Cardiac Society since 1957

Online first
This is a provisional PDF only. Copyedited and fully formatted version will be made available soon

ISSN 0022–9032 e-ISSN 1897–4279

Transcatheter aortic valve replacement in a patient with severe aortic regurgitation following left ventricular assist device implantation

Authors: Jarosław Trębacz, Karol Wierzbicki, Robert Sobczyński, Janusz Konstanty-Kalandyk, Maciej Stąpór, Michał Okarski, Bogusław Kapelak, Jacek Legutko, Paweł Kleczyński

Article type: Clinical vignette

Received: August 29, 2022

Accepted: September 8, 2022

Early publication date: September 15, 2022

Transcatheter aortic valve replacement in a patient with severe aortic regurgitation following left ventricular assist device implantation

Short title: TAVI in a patient with LVAD and severe AR

Jarosław Trębacz[1], Karol Wierzbicki[2, 3], Robert Sobczyński[2], Janusz Konstanty-Kalandyk[2, 3], Maciej Stąpór[1], Michał Okarski[4], Bogusław Kapelak[2, 3], Jacek Legutko[1, 5], Paweł Kleczyński[1, 5]

[1]Clinical Department of Interventional Cardiology, John Paul II Hospital, Kraków, Poland
[2]Clinical Department of Cardiac Surgery and Transplantation, John Paul II Hospital, Kraków, Poland
[3]Jagiellonian University Medical College, Institute of Cardiology, Department of Cardiac Surgery and Transplantation, John Paul II Hospital, Kraków, Poland
[4]Student Scientific Group of Modern Cardiac Therapy at the Department of Interventional Cardiology, Jagiellonian University Medical College, Kraków, Poland
[5]Jagiellonian University Medical College, Institute of Cardiology, Department of Interventional Cardiology, John Paul II Hospital, Kraków, Poland

Correspondence to:
Paweł Kleczyński, MD, PhD, FESC,
Jagiellonian University Medical College, Institute of Cardiology,
Department of Interventional Cardiology, John Paul II Hospital,
Prądnicka 80, 31–202 Kraków, Poland,
phone: +48 12 614 35 01,
e-mail: kleczu@interia.pl

Left ventricular assist devices (LVAD) are used as a bridge to heart transplant or a “destination” therapy in patients with end-stage congestive heart failure (HF) [1]. However, LVAD support may induce hemodynamic and structural variations in the aortic root that may result in aortic regurgitation (AR) in even 30% of patients [2]. Severe AR in patients with LVAD leads to

decompensated HF due to the constant loop of flow between the ascending aorta and the LVAD, resulting in poor cardiac output despite apparent normal device function.

A 55-year-old female was admitted due to cardiac decompensation — IV class of New York Heart Association (NYHA) Functional Classification. At admission, she presented with hypotension, massive leg oedema and ascites despite optimal medical treatment. Electrocardiogram showed sinus rhythm of 80 bpm and left bundle branch block. In transthoracic echocardiogram (TTE) the systolic function of the left ventricle was severely reduced with an ejection fraction (LVEF) of 15% and, additionally, severe AR was found (Figure 1A). The patient underwent implantation of implantable cardioverter defibrillator (ICD) and LVAD (HeartWare, Medtronic, Dublin, Ireland) 3 years before admission. The level of NT-proBNP was elevated up to 8149 pg/ml. The initial treatment was focused on intravenous diuretic therapy, fluid intake reduction and vasoconstrictors (noradrenaline, dobutamine and milrinone) infusion. Nonetheless, AR remained still severe despite treatment, so the patient was discussed with the Heart Team and scheduled to urgent transcatheter aortic valve implantation (TAVI). Computed tomography scan showed favourable anatomy in terms of non-calcified aortic valve and peripheral access. The TAVI procedure was performed in analgosedation using femoral access and TTE guidance. A 23-mm Edwards Sapien S3 valve (Edwards Lifesciences, Irvine, CA, US) was advanced over a Amplatz Ultra-Stiff wire (Cook Medical, Bloomington, IN, US) and positioned within the aortic annulus (Figure 1B–E). Aortic root injections were performed. With rapid pacing, the valve was deployed with repeated aortic root injections. The valve was observed in this position for ca. 5 minutes to check for its eventual migration into the left ventricle. Just before valve implantation the LVAD flow rate was slowed. Over ca. 5 minutes, the LVAD flow rate was ramped up to baseline rotations with continuous observation under echocardiography and cine angiography. The procedure was uneventful, the implanted valve was stable with no perivalvular regurgitation and no coronary obstruction (Figure 1F). The patient was discharged with NYHA II symptoms, LVEF remained unchanged. After six months, the patient presented with NYHA II symptoms and no major cardiovascular events occurred.

Patients with LVADs and severe AR are high-risk candidates for surgical aortic valve replacement due to end-stage HF and frequent medical comorbidities. TAVI can be considered in these patients as a less-risk intervention leading to an immediate and significant improvement in cardiac hemodynamics. However, it is important to recognize the anatomic challenges due to inadequate

calcification for anchoring the prosthesis. Annular dilation along with high flow rates in the ascending aorta from the LVAD outflow cannula [3] significantly increase risk of an inadequate sealing, valve embolization and significant residual PVL.

Article information

Conflict of interest: None declared.

Funding: None.

REFERENCES

1. Teuteberg JJ, Cleveland JC, Cowger J, et al. The Society of Thoracic Surgeons Intermacs 2019 Annual Report: The Changing Landscape of Devices and Indications. Ann Thorac Surg. 2020; 109(3): 649–660, doi: 10.1016/j.athoracsur.2019.12.005, indexed in Pubmed: 32115073.
2. Deo SV, Sharma V, Cho YH, et al. De novo aortic insufficiency during long-term support on a left ventricular assist device: A systematic review and meta-analysis. ASAIO J. 2014; 60(2): 183–188, doi: 10.1097/MAT.0000000000000042, indexed in Pubmed: 24399060.
3. Phan K, Haswell JM, Xu J, et al. Percutaneous transcatheter interventions for aortic insufficiency in continuous-flow left ventricular assist device patients: a systematic review and meta-analysis. ASAIO J. 2017; 63(2): 117–122, doi: 10.1097/MAT.0000000000000447, indexed in Pubmed: 27676407.

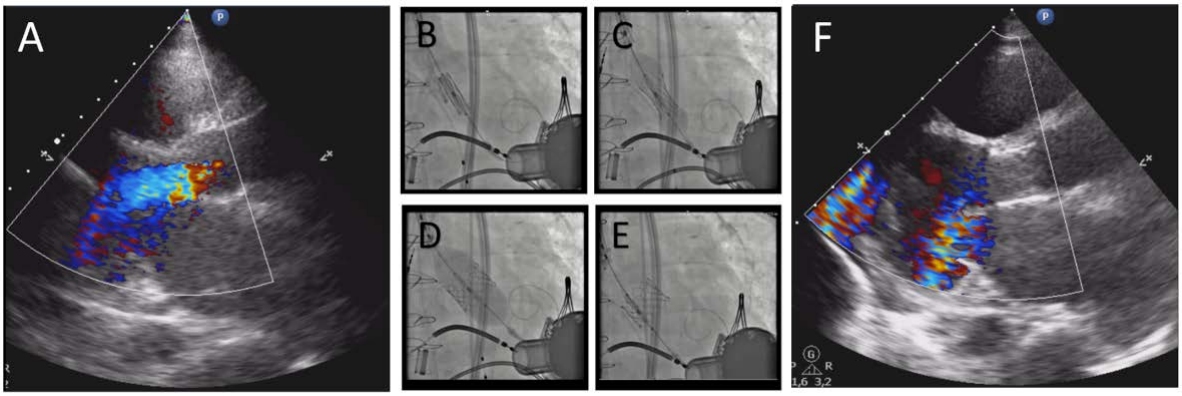

Figure 1. **A.** Severe aortic regurgitation imaged by transthoracic echocardiography. **B–E.** Transcatheter aortic valve implantation in fluoroscopy showing balloon-expandable prosthesis (Edwards S3 23 mm plus 1.5 cm^3) positioning and deployment. **F.** Postprocedural transthoracic echocardiography assessment showing no AR and optimal transcatheter heart valve position