

New bone formation in the mandibular corpus 1 healing in with mucosal a patient after 2 medication related osteonecrosis of the jaw 3 by bisphosphonates after treatment for 4 multiple myeloma: a case report and pictorial 5 review 6

- 9
   Authors:

   10
   Debiève M, MD, DDS<sup>1,\*</sup>,

   11
   Crevecoeur H, MD, DDS<sup>1</sup>

   12
   12
- 13 Affiliations:

7

8

<sup>1</sup> Department of Oral and maxillo-facial surgery, Cliniques et Maternité Sainte
 Elisabeth Namur, UCL Namur, 5000, Namur, Belgium.
 \*Corresponding author: Dr Debieve M, Department of Oral and maxillo-facial
 surgery, Cliniques et Maternité Sainte Elisabeth Namur, UCL Namur, 5000,
 Namur, Belgium. email: maxdebieve@gmail.com ORCID ID :000-0002-3186-4990

Disclaimer: the views expressed in the submitted article are our own and not an of ficial position of the institution or funder.

24

38

39

40 41

42

43

# Abstract

25 Objective: First cases of osteonecrosis of the jawin patient exposed to bisphosphonates were presented in 2003. Bisphosphonates related osteonecrosis of 26 the jaw (BRONJ) was further extended to medication-related osteonecrosis of the 27 jaw (MRONJ) to include antiresorptive and anti-angiogenic drugs. Some directives 28 were described for the treatment of this disease in function of its gravity. Treatments 29 of high stage of MRONJ are subject to discussion because of their morbidity. 30 Complete healing is difficult to reach and often needs combination of invasive and 31 32 non-invasive treatment. 33 34 Case report: We report and illustrate a clinical case of new bone formation after 35 MRONJ on pamidronate and zoledronate treatment for multiple myeloma. The 36 treatment of choice was sequestrectomy and conservative treatment. 37

**Discussion:** The consensus to reach a complete healing after MRONJ is not already known. More studies are needed.

**Keywords:** Medication related osteonecrosis of the jaw, MRONJ, antiresorptive drugs, bisphosphonate, new bone formation

45

### Introduction

4

Both the intravenous (IV) and oral types of bisphosphonates (BPs) and other
antiresorptive drugs (ARDs) are now commonly prescribed to treat osteoporosis,
bone resorption related to metastatic tumours to the bone or osteolytic lesions of
multiple myeloma [1, 2]. Osteolytic lesions and primary hyperparathyroidism are the
main causes of hypercalcemia managed by ARDs. ARDs do not improve cancer
specific survival, but have a significant positive effect on the quality of life for
patient with advanced cancer involving the skeleton.

- In 2014, the American Association of oral and Maxillofacial Surgeons (AAOMS)
  defined medication-related osteonecrosis of the jaw (MRONJ) to encompass BPs
  and other ARDs. MRONJ is an area of exposed bone in the maxillofacial region that
  does not heal within 8 weeks after its identification by a healthcare provider in a
  patient who is receiving or received ARDs and who has not had radiation therapy to
  the cervical-craniofacial region [3].
- In 2014, Ruggiero et al. proposed a classification of MRONJ in five stages. This
  classification is based on patient (ARDs treatment, symptoms), clinical observation
  and on radiological examination. The treatment of MRONJ is based on this
  classification [3]. Because of the difficulty to understand this disease and the role of
  ARDs, discussion is still open between non-invasive and surgical treatment.

### 64 Case report

65 A 75-year-old male patient was referred to our department with pain to the 66 mandible for two years. The patient had never seen a dentist or a general practitioner 67 since two years. The patient was treated by pamidronate (Aredia®) followed by 68 zoledronate (Zometa®) for a multiple myeloma for four years. The patient never 69 received information about dental healthcare in relation with ARDs prescription. At 70 the first consultation, the diagnosis of MRONJ was performed because of the long duration of exposed bone on the left corpus of the mandible. The MRONJ was 71 72 classified stage 3 because of the extension of the lesion to the inferior border of the mandible (Figures 1, 2). 73

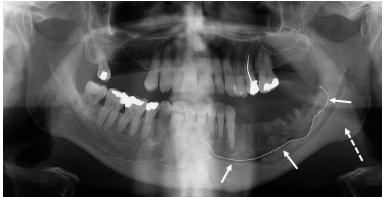

**Fig. 1.** Panoramic X-ray of the osteonecrosis of the left mandibular corpus (August 2018). Arrows and dotted line: limits of the osteonecrosis. Dashed arrow: osteosclerosis of the surrounding bone with lack of trabeculation when compared with the right side.

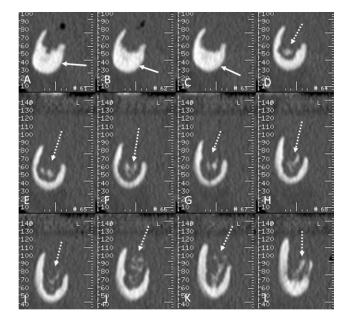

Fig. 2. CT scan of the osteonecrosis of the left mandibular corpus (August 2018). Two-dimensional coronal views through the left mandibular corpus.A-C: osteolytic lesion of the alveolar bone with osteosclerotic surrounding bone (arrows). D-L: sequestration of the alveolar bone (dashed arrows).

The treatment at the first consultation was an atraumatic removing of necrotic bone, and the prescription of a mouth wash with chlorhexidine, three times a day. Follow-up was performed every month. After 4 months of this treatment, no improvement of the MRONJ was detected and oral penicillin was given because of pain and spontaneous discharge of purulent material. The dose of penicillin was 1gr, 2 times a day during 2 weeks. Two months later, small sequestrectomy was achieved without local anaesthesia, and the biopsy was sent to the pathologist. Necrotic bone colonized by actinomyces was identified. The BPs treatment was stopped by the oncologist due to MRONJ. No pain was described by the patient and he acquired a good quality of life. However, the patient presented himself 7 months later, and an intensive sequestrectomy was performed at that time under local anaesthesia (mépivacaïn without adrenaline). This was performed because of mobile bone. No wound closure was needed because of spontaneous healing of mucosa below the necrotic bone. Penicillin was prescribed for a long period of time. During 8 months, patient received oral penicillin (Amoxicillin® 1 gr, 2 times a day) because of the presence of actinomyces and of recurrent disease. After this treatment, clinical examination showed a complete healing of the gingiva and the patient was pain-free (Figure 3). 

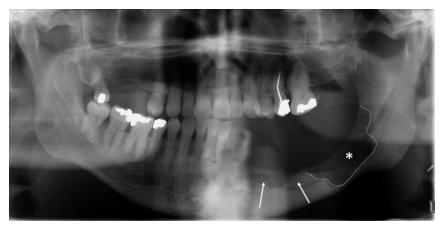

**Fig. 3.** Panoramic X-ray after sequestrectomy (April 2019). \* Bone area after sequestrectomy in the posterior and left mandibular corpus. Arrows: osteonecrosis on the anterior left mandibular corpus. Teeth n°32, and 33 are missing.

The patient came back to our department three years later for painful MRONJ of the upper right maxilla. Follow-up during 3 years after sequestrectomy was organized but patient did not show up. In relation with his MRONJ, a panoramic X-rays and a maxillofacial CT scan were performed to evaluate this new outbreak of MRONJ. The panoramic X-Rays and the CT scan showed complete ossification of the left corpus of the lower mandible (Figures 4, 5).

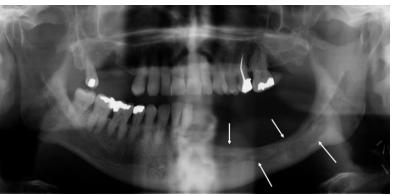

**Fig. 4.** Panoramic X-ray after three years (April 2022). Arrows: new bone formation in all the left mandibular corpus an in the area of the sequestrectomy.

coronal view through left mandibular bone. A-G: osteosclerosis (arrows).

G-K: bone neo-formation with presence of trabecular bone (dotted arrows).

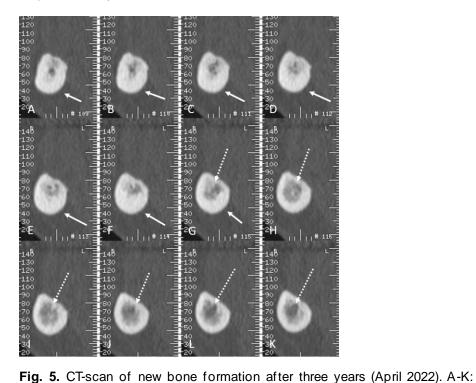

## 131 Discussion

Many hypotheses exist about the relation between ARDs and MRONJ. Some authors proposed that MRONJ is related to a poor bone turnover [2]. The inhibition of bone remodelling and angiogenesis impairs the regenerative capacity of bone [4, 5]. This, in combination with infection, other drugs (chemotherapy, steroids, diseasemodifying antirheumatic drugs), pre-existing diseases (diabetes, rheumatoid arthritis), compromised immune response, and dentoalveolar trauma may lead to MRONJ [3,4].

139 The prevalence of MRONJ for sequential pamidronate/zoledronate therapy is 19% 140 [6]. For cancer treatment, with sequential bisphosphonates/denosumab therapy, the 141 prevalence is 13% while it is 5% for IV BPs alone, and 4% for denosumab alone [6]. 142 computed tomography (CT) without contrast appears to be the best radiological examination method for MRONJ diagnosis and treatment because of its good 143 144 availability and the assessment of the soft tissues [7]. It is useful for the diagnosis of 145 extended necrosis, and to plan the resection and further bone reconstruction [7]. Cone beam CT (CBCT) could be an alternative for bone imaging with lower 146 radiation [7]. We choose the combination of routine panoramic X-Ray and CT scan 147 for the follow-up of the patient (as the CBCT was not available in our hospital) [7]. 148 Ruggiero et al., described in 2014 and modified in 2022 the classification for 149 patients who presented with MRONJ [3] (Table 1). 150

151 152

#### Table 1. Ruggiero classification of patients with MRONJ.

Stage	Description
« Patient at risk »	Patient who received ARDs without necrotic bone
0	No clinical evidence of necrotic bone but symptoms, radiological changes or non-specific clinical discovery
1	Necrotic bone or fistulisation in patient with no symptoms and no infection
II	Necrosing bone or fistulisation with pain or erythema with or without infection
	Necrosing bone or fistulisation with pain, infection and at least one of the following characteristics: necrosing bone which extends beyond the alveolar bone, pathological fracture, oral cavity-mouth-nasal or oral cavity-sinus communication or osteolysis that extends to the lower border of the jaw or to the sinusal floor.

153 154

155

156

157

158 159

160

The treatment of the earlier stages (0, I) is based on medical management (mouthwash with chlorhexidine, antibiotics) [3]. The treatment of the advanced stages (III, IV) is a combination of medical and surgical approach [3]. Because this disease impairs the quality of life, it is important to find the good way to help the patient. In 2020, based on a systematic review, Vanpoecke et al, concluded that for all other stages (I, II) of MRONJ, the best way to help the patient is based on antibiotics, antiseptic mouthwash, and on periodical dental check-ups [8]. For the

161 stage III, conservative treatment alone was insufficient for achieving the full 162 mucosalhealing [8]. The best treatment for MRONJ at the stage III was an extensive bone resection up to 163 164 the viable bleeding margins with or without microvascular flap reconstruction [8]. Conservative treatment alone could be recommended for patient who are ineligible 165 166 for surgery [8]. In our case, a complete mucosal healing and bone remodelling was achieved with 167 conservative surgical treatment (sequestrectomy) alone [8]. 168 In 2015, Khan et al., [9] described that an alternative of conservative therapy must 169 170 be chosen if there is an obvious progression of the disease such as uncontrolled pain 171 during conservative treatment, or for a patient for whom the oncologist must 172 discontinue ARD because of osteonecrosis of the jaw [9]. 173 Conservative treatment is based on antibiotics and mouthwash. In MRONJ, the 174 majority of the infections are based on Actinomyces which is a Gram positive, 175 filamentous, facultative and anaerobic bacterium that exists in the normal flora of oral cavity, gastrointestinal tract and in female genital tract [10]. A lot of studies 176 were performed about which antibiotics are the best to eradicate Actinomyces [10]. 177 178 Kaplan et al., described the improvement of symptoms with clinical evolution after treatment of MRONJ with Actinomyces with long time penicillin treatment [10, 11]. 179 Valour et al., recommended high doses of penicillin G or amoxicillin during 6 to 12 180 months [12]. Penicillin G or amoxicillin are considered drugs of choice for the 181 treatment of actinomycosis [12]. Third-generation cephalosporins are considered to 182 be active on A. israeli but are less frequently used [12]. Piperacillin-tazobactam, 183 184 imipenem, and meropenem are active, but the risk of acquisition of resistant bacteria 185 must limit the use of these large-spectrum antibiotics to few severe cases [12]. 186 The choice between povidone iodine or chlorhexidine (CHX) as a mouthwash is still 187 discussed [13]. The CHX appears to be the most used because of its cationic nature [13]. Hadaya et al., preferred toothbrush dipped in CHX than a mouthwash alone to 188 remove all plaque and debris from the exposed bone [14]. 189 Due to the high morbidity of MRONJ, a lot of new treatments must be explored 190 [15]. The use of low-level laser therapy, ozone, hyperbaric oxygen, mesenchymal 191 stem cell-based therapy shows good result at least but these treatments are not 192 sufficient alone [15]. Only teriparatide alone should be efficient but more studies 193 about this drug are needed and no consensus are published yet. The incidence of 194 195 osteosarcoma after teriparatide treatment is not negligible. For Watanabe et al., 9 196 males rats and 2 females rats developed osteosarcoma after 2 years of treatment 197 (total population of the study consisted of 55 rats) [15,19]. In our case report, complete wound healing was achieved below the sequestrectomy. 198 199 An hypothesis of this wound healing is that sequester could isolate the mucosa from 200 the oral cavity. A combination with mouthwash, antibiotics and isolated mucosa 201 could lead to healing. It is important to obtain this wound healing because of the risk 202 of the exposition of bone to the oral microbiome [16]. Often, there is no wound 203 healing and local or distant flaps are needed. This is due to ARD that impacts the 204 mucosa too. BPs have also been associated with decreased cell proliferation and 205 induction of apoptosis in keratinocytes and fibroblasts resulting in impaired healing

206	and wound differentiation [16].
207	Description of wound healing of the mandible after MRONJ with IV or oral ARDs
208	application has been already published and a systematic review was conducted but
209	with no history of a complete bone healing [17]. In 2015, Wehrhan et al., found that
210	the bone remodelling is related to Msx1 and DL-5 genes expression [18]. Msx1
211	stimulates osteoblast proliferation [18]. BPs inhibits Msx-1 expression [18]. When
212	BPs are stopped for more than their half-life, the expression of Msx-1 may increase,
213	and conduct to new bone formation [18]. The explanation of no more MRONJ is
214	elucidated but the new formation of the bone is not yet completely understood [17].
215	Stage III of MRONJ is a challenge for maxillofacial surgeon because of the high
216	morbidity of this disease. Conservative treatment (mouthwashes and antibiotherapy)
217	is the basis of MRONJ treatment but surgical treatment is often needed.
218	Sequestrectomy appears to be a good treatment and allows to avoid flap
219	reconstruction if mucosal healing is found under the sequester. Even if there is a lot
220	of publication about MRONJ, no consensus is reached yet, and more studies are
221	needed about new therapies. The take-home message in relation with MRONJ is the
222	importance of carry out oral examination before starting ARD treatment, and to
223	perform dental follow-up during and after this treatment.
004	

226	٠	Acknowledgements: none
227	٠	Funding sources statement: this study does not receive any funding
228	•	Competing interests: all authors declare no conflict of interest
229	•	Ethical approval: there was no need for ethical committee approval for this
230		case report
231	•	Informed consent: an oral consent was obtained from the patient but no written
232		consent was obtained before the death of the patient. The patient had no family.
233		All images were anonymized and no private data were provided allowing the
234		patient's identification.

#### 235

## Authors contribution:

Author	Contributor role
Maxime Debiève	Conceptualization, Investigation, Methodology, Data curation, Resources, Validation, Writing original draft preparation, Writing review and editing
Hervé Crevecoeur	Conceptualization, Investigation, Validation, Writing original draft preparation, Supervision, Writing review and editing

### 236

241

251

### 237 **References**

238 1. Fantasia JE. Bisphosphonates--what the dentist needs to know: practical
 239 considerations. J Oral Maxillofac Surg 2009;67:53-60.
 240 <u>http://doi.org/10.1016/j.joms.2009.01.011</u>.

242 2. Stanton DC, Balasanian E. Outcome of surgical management of bisphosphon ate243 related osteonecrosis of the jaws: review of 33 surgical cases. J Oral Maxillofac Surg
244 2009;67:943-950. <u>http://doi.org/10.1016/j.joms.2008.12.057</u>.
245

3. Ruggiero SL, Dodson TB, Aghaloo T, Carlson ER, Ward BB, Kademani D.
American Association of Oral and Maxillofacial Surgeons' position paper on medication-related osteonecrosis of the jaws-2022 Update. J Oral Maxillofac Surg 2022;80:920-943.doi: 10.1016/j.joms.2022.02.008.

4. Ficarra G, Beninati F. Bisphosphonate-related osteonecrosis of the jaws: an

252 update on clinical, pathological and management aspects. Head Neck Pathol 253 2007;1:132-140. http://doi.org/10.1007/s12105-007-0033-2. 254 255 5. Marx RE, Sawatari Y, Fortin M, Broumand V. Bisphosphonate-induced exposed bone (osteonecrosis/osteopetrosis) of the jaws: risk factors, recognition, prevention, 256 Oral 257 Maxillofac 2005;63:1567-1575. and treatment. I Surg 258 http://doi.org/10.1016/j.joms.2005.07.010. 259 260 6. Srivastava A, Nogueras Gonzalez GM, Geng Y, Won AM, Cabanillas ME, Naing A, Myers JN, Li Y, Chambers MS. Prevalence of medication related osteonecrosis of 261 262 the jaw in patients treated with sequential antiresorptive drugs: systematic review 263 and meta-analysis. Support Care Cancer 2021;29:2305-2317. 264 http://doi.org/10.1007/s00520-020-05882-3. 265 266 7. Berg BI, Mueller AA, Augello M, Berg S, Jaquiéry C. Imaging in patients with 267 Bisphosphonate-associated osteonecrosis of the jaws (MRONJ). Dent J (Basel). 2016;4:29. http://doi.org/10.3390/dj4030029. 268 269 270 8. Vanpoecke J, Verstraete L, Smeets M, Ferri J, Nicot R, Politis C. Medication-271 related osteonecrosis of the jaw (MRONJ) stage III: Conservative and conservative 272 surgical approaches versus an aggressive surgical intervention: A systematic review. 273 T Craniomaxillofac Surg 2020;48:435-443. http://doi.org/10.1016/j.jcms.2020.02.017. 274 275 276 9. Khan AA, Morrison A, Hanley DA, Felsenberg D, McCauley LK, O'Rvan F, Reid 277 IR, Ruggiero SL, Taguchi A, Tetradis S, Watts NB, Brandi ML, Peters E, Guise T, 278 Eastell R, Cheung AM, Morin SN, Masri B, Cooper C, Morgan SL, Obermayer-Pietsch B, Langdahl BL, Al Dabagh R, Davison KS, Kendler DL, Sándor GK, Josse 279 RG, Bhandari M, El Rabbany M, Pierroz DD, Sulimani R, Saunders DP, Brown JP, 280 281 Compston J. International task force on osteonecrosis of the jaw. Diagnosis and management of osteonecrosis of the jaw: a systematic review and international 282 consensus. J Bone Miner Res 2015;30:3-23. http://doi.org/10.1002/jbmr.2405. 283 284 285 10. Kaplan I, Anavi K, Anavi Y, Calderon S, Schwartz-Arad D, Teicher S, Hirshberg 286 A. The clinical spectrum of Actinomyces-associated lesions of the oral mucosa and 287 jawbones: correlations with histomorphometric analysis. Oral Surg Oral Med Oral 288 Pathol Endod 2009;108:738-746. Oral Radiol 289 http://doi.org/10.1016/j.tripleo.2009.06.019. 290 11. Arnal Etienne A, van Maanen A, Van Eeckhout P, Magremanne M. 291 292 Actinomycosis and osteonecrosis of the jaw: Every why hides a why. J Stomatol 293 Maxillofac 2022:S2468-7855(22)00158-6. Oral Surg 294 http://doi.org/10.1016/j.jormas.2022.05.023. 295 296 12. Valour F, Sénéchal A, Dupieux C, Karsenty J, Lustig S, Breton P, Gleizal A,

297 Boussel L, Laurent F, Braun E, Chidiac C, Ader F, Ferry T. Actinomycosis: etiology, clinical features, diagnosis, treatment, and management. Infect Drug Resist 298 2014:7:183-197. http://doi.org/10.2147/IDR.S39601. 299 300 301 13. Addy M, Wright R. Comparison of the in vivo and in vitro antibacterial 302 properties of providone iodine and chlorhexidine gluconate mouthrinses. J Clin Periodontol 1978;5:198-205. http://doi.org/10.1111/j.1600-051x.1978.tb02280.x. 303 304 305 14. Hadaya D, Soundia A, Freymiller E, Grogan T, Elashoff D, Tetradis S, Aghaloo 306 TL. Nonsurgical management of medication-related osteonecrosis of the jaws using 307 local wound care. J Oral Maxillofac Surg 2018;76:2332-2339. 308 http://doi.org/10.1016/j.joms.2018.05.025. 309 310 15. On SW, Cho SW, Byun SH, Yang BE. Various therapeutic methods for the 311 treatment of medication-related osteonecrosis of the jaw (MRONJ) and their limitations: A narrative review on new molecular and cellular therapeutic 312 313 approaches. Antioxidants (Basel). 2021;10:680. 314 http://doi.org/10.3390/antiox10050680. 315 16. Jose A, Rawat A, Nagori SA, Arya S, Shukla D. Outcomes of sequestrectomy 316 and buccal fat pad reconstruction in the management of medication-related 317 osteonecrosis of the jaws. Oral Maxillofac Surg 2022;26:147-153. 318 http://doi.org/10.1007/s10006-021-00973-9. 319 320 321 17. Di Fede O, Canepa F, Panzarella V, Mauceri R, Del Gaizo C, Bedogni A, Fusco 322 V, Tozzo P, Pizzo G, Campisi G, Galvano A. The treatment of medication-related 323 osteonecrosis of the jaw (MRONJ): A systematic review with a pooled analysis of only surgery versus combined protocols. Int J Environ Res Public Health 324 2021;18:8432. http://doi.org/10.3390/ijerph18168432. 325 326 18. Wehrhan F, Amann K, Möbius P, Weber M, Preidl R, Ries J, Stockmann P. 327 BRONJ-related jaw bone is associated with increased Dlx-5 and suppressed 328 osteopontin-implication in the site-specific alteration of angiogenesis and bone 329 turnover by bisphosphonates. Clin Oral Investig 2015;19:1289-1298. 330 http://doi.org/10.1007/s00784-014-1354-7. 331 332 333 19. Watanabe A, Yoneyama S, Nakajima M, Sato N, Takao-Kawabata R, Isogai Y, Sakurai-Tanikawa A, Higuchi K, Shimoi A, Yamatoya H, Yoshida K, Kohira T. 334 335 Osteosarcoma in Sprague-Dawley rats after long-term treatment with teriparatide 336 (human parathyroid hormone (1-34)). J Toxicol Sci 2012;37:617-629. 337 http//doi.org/10.2131/jts.37.617. 338 339