

## CASE REPORT

# Immature teratoma in an adolescent with Proteus syndrome: A novel association

John S. Underwood<sup>1</sup>  | Christopher Ours<sup>2</sup>  | R. Cartland Burns<sup>3</sup> | Michael J. Ferguson<sup>4</sup>

<sup>1</sup>Departments of Internal Medicine and Pediatrics, Indiana University School of Medicine, Indianapolis, IN, USA

<sup>2</sup>National Human Genome Research Institute, National Institutes of Health, Bethesda, MD, USA

<sup>3</sup>Department of Surgery, Indiana University School of Medicine, Indianapolis, IN, USA

<sup>4</sup>Department of Pediatrics, Indiana University School of Medicine, Indianapolis, IN, USA

## Correspondence

John S. Underwood, Indiana University School of Medicine, Departments of Internal Medicine and Pediatrics, Indianapolis, IN, USA.  
Email: jsunder@iu.edu

## Funding information

Christopher Ours was supported by NIH grant HG200388. MF used department funding for publication fees. No funding was required for data collection or writing of the manuscript

## Abstract

Proteus syndrome (PS) is a complex disorder characterized by variable clinical findings of overgrowth and tumor susceptibility. This report presents the first known association between PS and an ovarian germ cell tumor in an adolescent with immature teratoma. A review of the diagnosis of PS and associated tumors is included.

## KEYWORDS

abdominal mass, adolescent, immature teratoma, Proteus syndrome, tumor

## 1 | PATIENT HISTORY

Proteus syndrome (PS) is a complex disorder characterized by variable clinical findings of overgrowth and tumor susceptibility. This report presents the first known association between PS and an ovarian germ cell tumor in an adolescent with immature teratoma. A review of the diagnosis of PS and associated tumors is included.

Our patient is a seventeen-year-old girl with previously established diagnosis of Proteus syndrome (PS). Her medical history is notable for neuronal migration disorder, spastic quadriplegic cerebral palsy, intellectual disability, seizures,

vision impairment, scoliosis with subsequent restrictive lung disease, leg-length discrepancy, and hepatic steatosis. She has a history of multiple tumors and overgrowths, briefly summarized as follows: multiple osteomas and cholesteatomas of both ear canals requiring debridement and reconstruction; gingival hypertrophy with biopsy-proven fibrous hyperplasia; jaw bone overgrowth requiring partial resection; abdominal lipoma; and epidermal nevus of the anterior neck. Biological mother and brother are healthy, paternal history is limited, and there is no known history of consanguinity. Using the dyadic genotype-phenotype criteria from Sapp, et al (2019),<sup>1</sup> she meets clinical-molecular diagnostic criteria

This is an open access article under the terms of the Creative Commons Attribution-NonCommercial License, which permits use, distribution and reproduction in any medium, provided the original work is properly cited and is not used for commercial purposes.

© 2021 The Authors. *Clinical Case Reports* published by John Wiley & Sons Ltd.

for PS given bony overgrowth (5 points), dysregulated adipose tissue/lipoma (2 points), linear verrucous epidermal nevi (2 points), vascular malformation (2 points), facial phenotype (2 points) for a total score of 13 as well as a previously identified *AKT1* c.49G>A (p.E17K) variant from a skin biopsy of affected tissue and would receive an additional 5 points for *asymmetric overgrowth or cystic changes of specific organs* due to polycystic left ovary, discussed in addition to a previously identified hemimegalencephaly, for a total score of 18. Given her score was  $\geq 10$ , our patient met criteria for a clinical-molecular diagnosis of PS.

## 2 | CASE PRESENTATION

Our patient presented to the emergency room for acute on chronic abdominal pain following a one-month period of weight gain and progressive abdominal distension. In recent weeks, she had low-grade fevers treated unsuccessfully with a one-week course of cefdinir. At presentation, her review of systems was positive for fevers, fatigue, cough, and abdominal pain. She had no nausea or vomiting and was voiding and stooling normally. She was afebrile. On examination, she was in no acute distress, but her abdomen was distended and diffusely tender with a large mass appreciated best in the right upper and lower quadrants. Dysmorphic features included frontal bossing, protuberant jaw with limited mobility, depressed nasal bridge, and macrocephaly. Eye examination was notable for bilateral exotropia and nystagmus. On neurologic examination, she had low tone with normal strength, and she grunted or clapped to express her needs and could occasionally follow simple commands. Musculoskeletal examination was notable for severe thoracolumbar scoliosis.

CT of the abdomen and pelvis revealed a 35 x 23 x 16 cm mass in the abdomen and pelvis with large cystic components, fat, calcification, and soft tissue attenuation, which was highly suggestive of a large ovarian teratoma (Figure 1A,

Figure 1B). Marked mass effect on surrounding organs of the abdomen and pelvis was noted as well. CBC and CMP were unremarkable, including a normal bilirubin, AST, ALT, LDH, alkaline phosphatase AFP, and  $\beta$ -hCG were also normal. A serum CA125 was elevated at 100.2 units/mL (normal <35.0 units/mL). A urinalysis was unremarkable. COVID testing was not performed as this encounter took place before the coronavirus pandemic.

She had an exploratory laparotomy and was found to have to large ovarian masses requiring bilateral oophorectomy (Figure 2). The right ovarian mass measured 36 x 26 x 13 cm and weighed 6,520 gm. Intraoperatively, the capsule appeared intact with no peritoneal implants and was considered a complete resection with no identified enlarged lymph nodes. No peritoneal washings were obtained. The left ovarian mass measured 14 x 11 x 5 cm and weighed 380 mg. The patient tolerated the procedure well and had an unremarkable postoperative course, during which she was placed on prophylactic enoxaparin given the increased risk of venous thromboembolism in Proteus syndrome.<sup>2</sup> She was discharged after four days and evaluated one month later in oncology clinic, where repeat CT abdomen/pelvis showed no residual disease. Final pathology of the right ovarian mass indicated Grade III immature teratoma based on the extent of primitive neuroepithelial elements (Figure 3A-C). Due to complete resection, she was considered stage I, per Children's Oncology Group (COG) staging, and stage IA by the Fédération Internationale de Gynécologie et d'Obstétrique (FIGO) classification.<sup>3</sup> Final pathology of the left ovarian mass revealed polycystic ovary.

## 3 | DISCUSSION

Proteus syndrome is an uncommon and complex disorder characterized by variable clinical findings of overgrowth and tumor susceptibility. It was first described by Cohen and Hayden in 1979<sup>4</sup> and later termed Proteus syndrome by



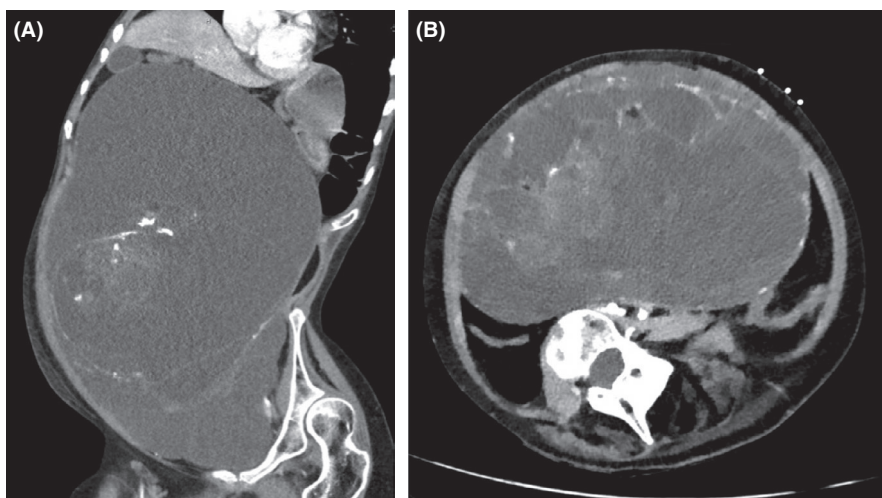

**FIGURE 1** A, CT abdomen/pelvis, sagittal view. B, CT Abdomen/Pelvis, transverse view



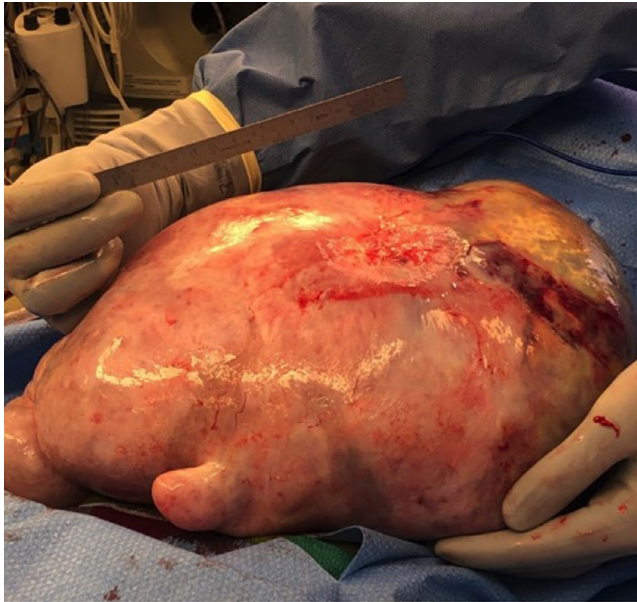

**FIGURE 2** Intraoperative image of tumor

Wiedemann et al in 1983<sup>5</sup> due to its phenotypic heterogeneity. Correct diagnosis is paramount in PS and can be difficult due to the diversity of presentations.<sup>6,7</sup> Since the publication of a revised diagnostic criteria in 2006,<sup>6</sup> an activating mutation in *AKT1* c.49G>A p.E17K of the PI3K-AKT pathway has been associated with PS.<sup>8,9</sup> In order to include genotype in the diagnostic criteria, a dyadic genotype-phenotype approach has been proposed.<sup>1</sup> Our patient meets genotype and phenotype diagnostic criteria, as described previously. In a 2004 review of 205 reported cases of PS, less than half of published cases of PS (47%) met diagnostic criteria, and importantly, reported cases in this study that met the PS criteria had a higher incidence of morbidity and mortality compared to those in the non-Proteus group.<sup>10</sup> The need for molecular testing is further highlighted by phenotypic overlap with similar but distinct syndromes such as *PTEN* hamartoma tumor syndrome and *PIK3CA*-related overgrowth spectrum (PROS).<sup>11-16</sup>

Tumors usually associated with PS have been reviewed elsewhere<sup>6,10,17,18</sup> and include cerebriform connective tissue nevi, bilateral ovarian cystadenomas, parotid gland monomorphic adenomas, lipomas, regional lipohypoplasia, and vascular malformations, all of which are considered in the diagnostic criteria.<sup>19,20</sup> In regard to an association with germ cell tumors, Hong et al (2010)<sup>21</sup> described a girl with PS found to have a pelvic mass at 21 months of age that was later resected at 5 years of age and found to be a mature cystic teratoma of the left ovary. Another case report by Zachariou and Krug, et al (1996)<sup>22</sup> described a young boy with PS and a mature sacrococcygeal teratoma, however a panel of experts later reviewed this case, among others, and determined that this patient did not meet diagnostic criteria for PS and likely had a non-Proteus condition.<sup>10</sup> Our case describes an



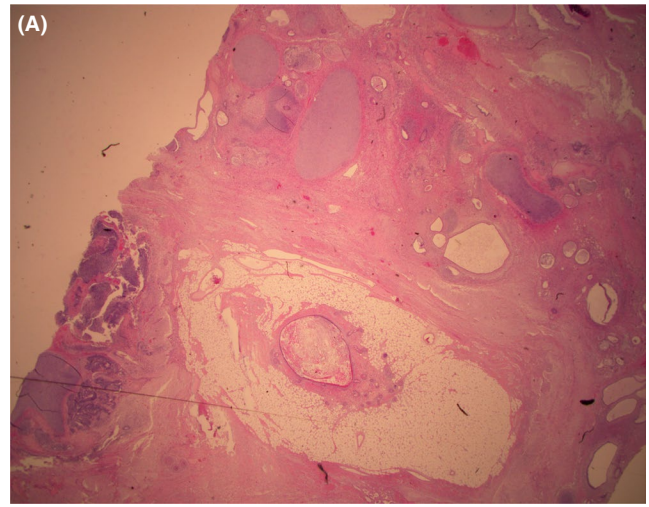

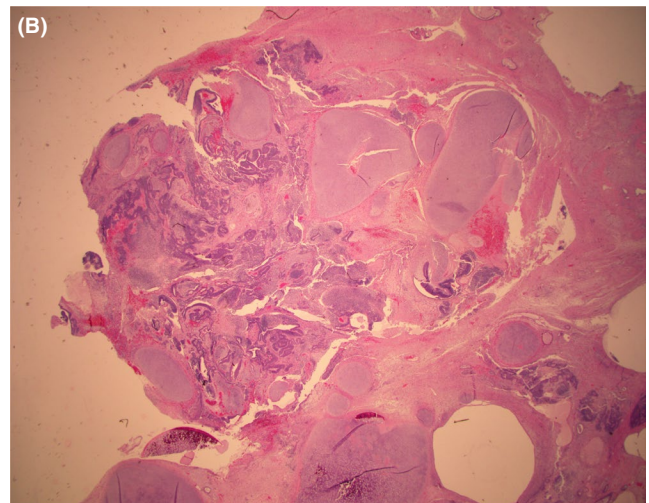

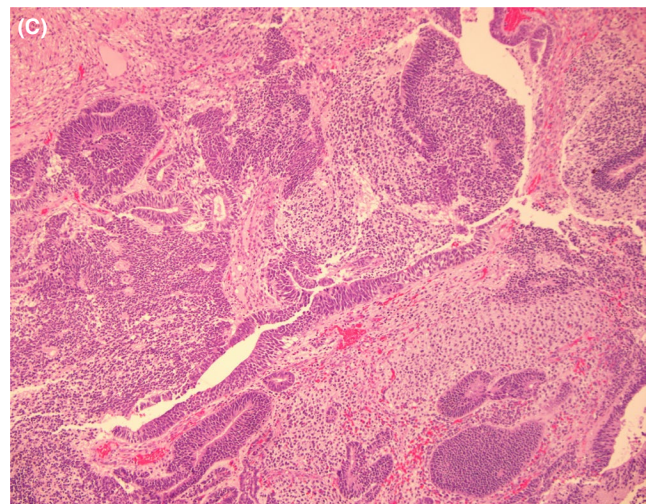

**FIGURE 3** A, tumor pathology showing numbers neuroepithelial elements merging with cellular stroma. B, tumor pathology showing numbers neuroepithelial elements merging with cellular stroma. C, tumor pathology showing immature neuroectodermal tissue

adolescent female with PS who developed a massive immature teratoma, an otherwise rare tumor at 0.05 per 100 000 in the general population,<sup>23</sup> which represents an association

between PS and an ovarian germ cell tumor not previously described in PS.

Recommendations from Children's Oncology Group<sup>24</sup> and the National Comprehensive Cancer Network<sup>25</sup> support surgery-only in stage I patient with periodic surveillance thereafter. There has been debate between adult and pediatric providers regarding the value of chemotherapy should this tumor relapse. Given the activating AKT1 mutations found in PS, there are reports of AKT1 variants in testicular germ cell tumors (GCT),<sup>26</sup> but not ovarian GCT. Though not AKT1 activating mutations, similar pathway proteins, PIK3CA and PTEN, have shown mutations in ovarian GCTs and AKT1 amplification was additionally noted.<sup>27</sup> Additionally, there is a recent case report in Proteus syndrome with different ovarian tumor pathology, low-grade serous ovarian carcinoma, that showed response to the AKT inhibitor, miransertib.<sup>28</sup> These findings collectively argue that treatment with an AKT inhibitor should be explored in ovarian immature teratomas, especially ones associated with Proteus syndrome.

In summary, we report the first known association with PS and development of an immature teratoma. Given the germline AKT1 variant in this case and the lack of chemotherapy response usually observed in pediatric immature teratomas, treatment with an inhibitor of PI3K-AKT-MTOR pathway makes an intriguing option should recurrence occur.

## ACKNOWLEDGMENTS

Published with written consent of the patient.

## CONFLICT OF INTEREST

None declared.

## AUTHOR CONTRIBUTIONS

MF, CO, RCB, and JU: contributed to the medical care of this patient. JU: wrote the manuscript for this case report. CO, MF, and RCB: reviewed and edited the manuscript for accuracy and important intellectual content. All authors gave final approval of the version to be published and agreed to be accountable for all aspects of the work in ensuring that questions related to the accuracy or integrity of any part of the work are appropriately investigated and resolved.

## ETHICAL STATEMENT

The patient's family member and legal guardian signed a document reflecting informed consent and accepted the publication of clinical information for research and scientific purposes.

## DATA AVAILABILITY STATEMENT

Data sharing not applicable to this article as no datasets were generated or analyzed during the current study.

## ORCID

John S. Underwood  <https://orcid.org/0000-0001-7478-2998>

Christopher Ours  <https://orcid.org/0000-0002-7831-1621>

## REFERENCES

- Sapp JC, Buser A, Burton-Akright J, Keppler-Noreuil KM, Biesecker LG. A dyadic genotype-phenotype approach to diagnostic criteria for Proteus syndrome. *Am J Med Genet C Semin Med Genet.* 2019;181(4):565-570.
- Keppler-Noreuil KM, Lozier J, Oden N, et al. Thrombosis risk factors in PIK3CA-related overgrowth spectrum and Proteus syndrome. *Am J Med Genet C Semin Med Genet.* 2019;181(4):571-581.
- Prat J. Staging classification for cancer of the ovary, fallopian tube, and peritoneum. *Int J Gynaecol Obstet.* 2014;124(1):1-5.
- Cohen MM Jr, Hayden PW. A newly recognized hamartomatous syndrome. *Birth Defects Orig Artic Ser.* 1979;15(5b):291-296.
- Wiedemann H-R, Burgio GR, Aldenhoff P, Kunze J, Kaufmann HJ, Schirg E. The proteus syndrome. Partial gigantism of the hands and/or feet, nevi, hemihypertrophy, subcutaneous tumors, macrocephaly or other skull anomalies and possible accelerated growth and visceral affections. *Eur J Pediatr.* 1983;140(1):5-12.
- Biesecker L. The challenges of Proteus syndrome: diagnosis and management. *Eur J Hum Genet.* 2006;14(11):1151-1157.
- Biesecker LG. The multifaceted challenges of Proteus syndrome. *JAMA.* 2001;285(17):2240-2243.
- Carpten JD, Faber AL, Horn C, et al. A transforming mutation in the pleckstrin homology domain of AKT1 in cancer. *Nature.* 2007;448(7152):439-444.
- Lindhurst MJ, Sapp JC, Teer JK, et al. A mosaic activating mutation in AKT1 associated with the Proteus syndrome. *N Engl J Med.* 2011;365(7):611-619.
- Turner JT, Cohen MM Jr, Biesecker LG. Reassessment of the Proteus syndrome literature: application of diagnostic criteria to published cases. *Am J Med Genet A.* 2004;130a(2):111-122.
- Caux F, Plauchu H, Chibon F, et al. Segmental overgrowth, lipomatosis, arteriovenous malformation and epidermal nevus (SOLAMEN) syndrome is related to mosaic PTEN nullizygosity. *Eur J Hum Genet.* 2007;15(7):767-773.
- Cohen MM Jr, Turner JT, Biesecker LG. Proteus syndrome: misdiagnosis with PTEN mutations. *Am J Med Genet A.* 2003;122a(4):323-324.
- Smith JM. Germline mutation of the tumour suppressor PTEN in Proteus syndrome. *J Med Genet.* 2002;39(12):937-940.
- Barker K. PTEN mutations are uncommon in Proteus syndrome. *J Med Genet.* 2001;38(7):480-481.
- Zhou X-P, Hampel H, Thiele H, et al. Association of germline mutation in the PTEN tumour suppressor gene and Proteus and Proteus-like syndromes. *Lancet.* 2001;358(9277):210-211.
- Zhou XP. Germline and germline mosaic PTEN mutations associated with a Proteus-like syndrome of hemihypertrophy, lower limb asymmetry, arteriovenous malformations and lipomatosis. *Hum Mol Genet.* 2000;9(5):765-768.
- Biesecker LG, Happle R, Mulliken JB, et al. Proteus syndrome: diagnostic criteria, differential diagnosis, and patient evaluation. *Am J Med Genet.* 1999;84(5):389-395.
- Gordon PL, Wilroy RS, Lasater OE, Michael MC. Neoplasms in Proteus syndrome. *Am J Med Genet.* 1995;57(1):74-78.

19. Cohen MM Jr. Proteus syndrome review: molecular, clinical, and pathologic features. *Clin Genet*. 2014;85(2):111-119.
20. Nelson AA, Ruben BS. Isolated plantar collagenoma not associated with Proteus syndrome. *J Am Acad Dermatol*. 2008;58(3):497-499.
21. Hong JH, Lee JK, Song SH, et al. Unilateral ovarian dermoid cyst accompanied by an ipsilateral paratubal cyst in a girl with Proteus Syndrome discovered by laparoscopic surgery. *J Pediatr Adolesc Gynecol*. 2010;23(3):e107-e110.
22. Zachariou Z, Krug M, Benz G, Daum R. Proteus syndrome associated with a sacrococcygeal teratoma; a rare combination. *Eur J Pediatr Surg*. 1996;6(4):249-251.
23. Ray-Coquard I, Trama AnnaLisa, Seckl MJ, et al. Rare ovarian tumours: Epidemiology, treatment challenges in and outside a network setting. *Eur J Surg Oncol*. 2019;45(1):67-74.
24. Billmire DF, Cullen JW, Rescorla FJ, et al. Surveillance after initial surgery for pediatric and adolescent girls with stage I ovarian germ cell tumors: report from the Children's Oncology Group. *J Clin Oncol*. 2014;32(5):465-470.
25. Network NCC. NCCN Clinical Practice Guidelines in Oncology. Ovarian cancer. National Comprehensive Cancer Network. 2020; Available from: [https://www.nccn.org/professionals/physician\\_gls/pdf/ovarian.pdf](https://www.nccn.org/professionals/physician_gls/pdf/ovarian.pdf)
26. Feldman DR, Sapp JC, Teer JK, et al. Presence of somatic mutations within PIK3CA, AKT, RAS, and FGFR3 but not BRAF in cisplatin-resistant germ cell tumors. *Clin Cancer Res*. 2014;20(14):3712-3720.
27. Van Nieuwenhuysen E, Busschaert P, Neven P, et al. The genetic landscape of 87 ovarian germ cell tumors. *Gynecol Oncol*. 2018;151(1):61-68.
28. Leoni C, Gullo G, Resta N, et al. First evidence of a therapeutic effect of miransertib in a teenager with Proteus syndrome and ovarian carcinoma. *Am J Med Genet A*. 2019;179(7):1319-1324.

**How to cite this article:** Underwood JS, Ours C, Burns RC, Ferguson MJ. Immature teratoma in an adolescent with Proteus syndrome: A novel association. *Clin Case Rep*. 2021;9:e04143. <https://doi.org/10.1002/ccr3.4143>