Case Report

DOI: http://dx.doi.org/10.18203/2320-6012.ijrms20161836

Lhermitte Duclos disease: a rare cerebellar lesion with characteristic neuroimaging features

Pankaj Kant Gupta*, Sunil Garg, Sharad Thanvi

Department of Neurosurgery, Dr.S N Medical College, Jodhpur, Rajasthan, India

Received: 01 April 2016 Revised: 14 April 2016 Accepted: 09 May 2016

*Correspondence:

Dr. Pankaj Kant Gupta, E-mail: doctorpankajgupta@gmail.com

Copyright: © the author(s), publisher and licensee Medip Academy. This is an open-access article distributed under the terms of the Creative Commons Attribution Non-Commercial License, which permits unrestricted non-commercial use, distribution, and reproduction in any medium, provided the original work is properly cited.

ABSTRACT

Lhermitte-Duclos disease (dysplastic cerebellar gangliocytoma) is a rare disorder of uncertain pathogenesis characterized by disarrangement of the normal cerebellar laminar cytoarchitecture. A case of histopathologically confirmed Lhermitte-Duclos disease with characteristic imaging findings and successful surgical management is reported and our findings are discussed.

Keywords: Lhermitte-Duclos disease/ dysplastic cerebellar gangliocytoma, Hamartomatous, Cowden syndrome

INTRODUCTION

Lhermitte-Duclos disease (dysplastic cerebellar gangliocytoma) is a rare disorder of uncertain pathogenesis characterized by disarrangement of the normal cerebellar laminar cytoarchitecture.^{1,2} There is considerable debate regarding it being a developmental disorder, hamartoma, or a low-grade neoplasm and hence has been described by a variety of terms, including granule cell hypertrophy, ganglioneuroma, purkinjeoma, hamartomoblastoma and granulomolecular hypertrophy of the cerebellum.³⁻⁵

A case of histopathologically confirmed Lhermitte-Duclos disease with characteristic imaging findings and successful surgical management is reported and our findings are discussed.

CASE REPORT

A 26 year old male presented with history of headache, convulsions, altered sensorium and vomiting of one

month duration. Examination of sensory and motor nervous system was normal and there was no history of trauma or other preceding illness.

A contrast enhanced CT scan of the patient was recommended which revealed hydrocephalus secondary to a non-enhancing hypo attenuating right cerebellar mass lesion compressing the fourth ventricle. However no definite imaging diagnosis could be provided. CSF analysis of the patient did not reveal any abnormality and thereafter a ventriculoperitoneal shunt was placed to relieve the hydrocephalus.

Next an MR imaging was done for further characterization of the lesion, which revealed a large nonenhancing area of abnormal signal intensity involving the right cerebellar hemisphere and brachium pontis with prominent widened cerebellar folia having a characteristic striated pattern typical of Lhermitte-Duclos disease/ dysplastic cerebellar gangliocytoma with associated moderate obstructive hydrocephalus (Figure 1 and 2). A small cavernous angioma and a benign developmental venous anomaly were also noted in our patient.

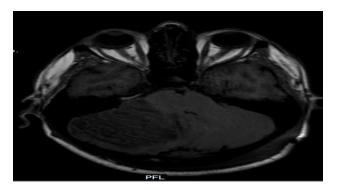

Figure 1: T2W sequences showing prominent widened cerebellar folia with striated pattern of alternating isointense and hyperintense signals.

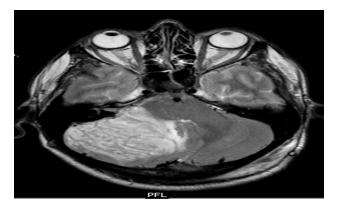

Figure 2: T1W sequences showing prominent widened cerebellar folia with striated pattern of alternating isointense and hypointense signals.

Surgery was then performed with a right paramedian sub occipital craniectomy and debulking of the tumor was done though the entire tumor was not resected due to its close proximity with the brain stem.

Specimen was sent for histopathological evaluation which revealed variable replacement of granule cell layer by a dis organized array of large neurons with attendant expansion and aberrant myelination of the overlying molecular layer which showed coarse spongy change and thinning of folial white matter. Neuronal elements were well differentiated and showed Purkinje cell like forms, with some neurons showing atypical appearance. The axons emanating from these cells were oriented in parallel stacks within the deep molecular zone and in perpendicular stacks more superficially. These features were highly suggestive of dysplastic gangliocytoma of the cerebellum, thereby confirming our imaging diagnosis.

The patient has been under close follow up and is doing well with resolution of his neurological symptoms on his review visit one month after the operative intervention.

DISCUSSION

First described in 1920, by Lhermitte and Duclos as diffuse ganglioneuroma6, Lhermitte Dulcos disease is a lesion of variable neoplastic potential, and a characteristic typical striated folial pattern on MR images.

Exact pathogenesis of this disease remains a matter of debate with speculations of this disease having a hamartomatous, neoplastic, or congenital malformative origin.

Association of LDD, especially the adult onset variety with mutations in PTEN (phosphatase and tensin homologue), a tumor suppressor gene located on chromosome ten, has led to the inclusion of this disease in the PTEN hamartoma tumor syndromes (PHTS) and hence favour its hamartomatous origin. It is also considered as a phenotypic variant of Cowden's syndrome (CS), and in 2004, was recognized as a pathognomonic criterion for CS by international cowden consortium criteria.⁷

Cowden syndrome is a prototypic of PHTS and is characterized by a variety of mucocutaneous lesions, macrocephaly, and increased frequency of hamartomas and neoplasia in the breast, thyroid, colon, genitourinary organs, and central nervous system. And ideally a genetic testing for PTEN mutation should have been carried out in our patient, however the financial constraints of the patient limited further evaluation and we resorted to psychosocial assessment and risk counseling of the patient and have kept the patient in close follow up with a plan for annual screening for thyroid, breast and dermatological manifestations along with annual urinalysis.⁷

Macroscopically, dysplastic gangliocytoma consists of a mixture of normal and enlarged cerebellar folia 8. Histologic examination reveals thickening and hyper myelination of the molecular layer and large pleomorphic cells that replace the Punkinje and granular cell layers.^{2-5,8-10} (Figure 5,6). Demyelination of the central white matter of the folia is also observed.⁸⁻¹⁰ The transition between normal and abnormal cerebellar tissue may be gradual 4. Mitoses, necrosis, and neovascularity are not features of dysplastic gangliocytoma.^{1,9,10}

Neuro imaging plays a vital role in the diagnostic process with characteristic appearance of the disease especially on MR imaging. On computed tomographic (CT) images, dysplastic gangliocytoma presents as a hypo to isoattenuating, non-enhancing posterior fossa mass compressing the fourth ventricle. MR imaging is the modality of choice, and reveals a cerebellar mass with a typical striated or tiger-striped folial pattern that consists of alternating bands on both T1 and T2 weighted images. The bands are hyper- and isointense relative to gray matter on T2 weighted images (Figure 1,2) and iso to hypointense on T1 weighted images¹¹ (Figure 3,4). Calcification is an uncommon finding, but it has been reported.¹² Most dysplastic ganglio cytomas do not enhance; however, enhancement has been reported and is probably due to the presence of anomalous veins.^{13,14} No diffusion restriction is noted in these lesions. Mass effect is common with compression of the fourth ventricle and occlusive hydrocephalus. MR spectroscopy though not performed in our patient reveals reduced N-acetylaspartate-choline and N-acetylaspartate-creatine ratios compared with those of normal cerebellar tissue.¹⁵ Lactate peak may also be present. MR imaging is highly reliable in diagnosing this condition, obviating biopsy in asymptomatic patients and is also invaluable for preoperative planning and to determine the extent of resection.

Imaging differential diagnosis (esp. on CT) can include cerebellar infarction, cerebellar encephalitis, true dysplasia of the cerebellum, dysplastic cerebellar lesions of tuberous sclerosis, cerebellar astrocytoma, medulloblastoma and cerebellar metastases. However, progressive nature of symptoms in a young male with non-enhancing solid posterior fossa mass and typical tiger striped folial pattern on MR imaging, helps us rule out these possibilities and support a confident preoperative diagnosis of Lhermitte Dulcos disease in our patient. The case report thus highlights the role of neuroimaging in a conclusive pre- operative diagnosis of this probably hamartomous cerebellar lesion and hence helps in adequately planning the operative approach.

Funding: No funding sources Conflict of interest: None declared Ethical approval: Not required

REFERENCES

- Dietlein M, Schroder R, Widemann B, Benz-Bohm C. Dysplastic gangliocytoma of cerebellum in a newborn. Pediatr Radiol. 1992;22:131-3.
- Vieco PT, O'Donovan RDC, Melanson D, Montes J, O'Gorman AM, Meagher-Villemure K. Dysplastic gangliocytoma (Lhermitte-Duclos disease): CT and MR imaging. Pediatr Radiol. 1992;22:366-9.
- 3. Marano SR, Johnson PC, Spetzler RF. Recurrent Lhermitte-Duclos disease in a child:case report. J Neurosurg. 1988;69:599-603.

- 4. Ambler M, Pogacar S, Sidman R. Lhermitte-Duclos disease (granular cell hypertrophy of the cerebellum): pathological analysis of the first familial cases. J Neuropathol Exp Neurol. 1969;28:622-47.
- 5. Di Lorenzo N, Lunardi P, Fortuna A. Granulomolecular hypertrophy of the cerebellum (Lhermitte-Duclos disease). J Neurosurg 1984;60:644-6.
- 6. Lhermitte J, Duclos P. Sur un ganglioneurome diffus du cortex du cervelet. Bull Assoc Fr Etude Cancer. 1920;9:99-107.
- 7. PTEN hamartoma tumor syndromes. Eur J Hum Genet. 2008;16:1289-300.
- 8. Milbouw C, Born JD, Martin D. Clinical and radiological aspects of dysplastic gangliocytoma (Lhermitte-Duclos disease): a report of two cases with review of the literature. Neurosurgery 1988;22:124-8.
- 9. Reznik M, Schoenen J. Lhermitte-Duclos disease. Acta Neuropathol. 1983;59:88-94.
- Ashley DC, Zee CS, Chandrasoma PT, Segall HD. Lhermitte-Duclos disease: CT and MR findings. J Comput Assist Tomogr. 1990;14:984-7.
- 11. Meltzer CC, Smirniotopoulos JG, Jones RV. The striated cerebellum: an MR imaging sign in Lhermitte-Duclos disease (dysplastic gangliocytoma). Radiology 1995;194:699–703.
- 12. Kulkantrakorn K, Awwad EE, Levy B. MRI in Lhermitte-Duclos disease. Neurology. 1997;48:725-31.
- 13. Ortiz O, Bloomfield S, Schochet S. Vascular contrast enhancement in Lhermitte-Duclos disease: case report. Neuroradiology. 1995;37:545-8.
- 14. Awwad EE, Levy E, Martin DS, Merenda GO. Atypical MR appearance of Lhermitte- Duclos disease with contrast enhancement. AJNR Am J Neuroradiol. 1995;16:1719-20.
- 15. Nagaraja S, Powell T, Griffiths P, Wilkinson ID. MR imaging and spectroscopy in Lhermitte- Duclos disease. Neuroradiology. 2004;46:355-8.

Cite this article as: Gupta PK, Garg S, Thanvi S. Lhermitte Duclos disease: a rare cerebellar lesion with characteristic neuroimaging features. Int J Res Med Sci 2016;4:2478-80.